



Case Report: "Gourd-Shaped" Heart Strangled by Localized Annular Calcification of the Left Ventricle: A Rare Case of Constrictive Pericarditis

Zhiyun Yang^{1,2}, Hui Wang³, Qiang Lv^{1,2}, Xin Du^{1,2}, Junming Zhu⁴ and Jianzeng Dong^{1,2,5*}

¹ Department of Cardiology, Beijing Anzhen Hospital, Capital Medical University, Beijing, China, ² National Clinical Research Center for Cardiovascular Diseases, Beijing, China, ³ Department of Radiology, Beijing Anzhen Hospital, Capital Medical University, Beijing, China, ⁴ Department of Cardiac Surgery, Beijing Anzhen Hospital, Capital Medical University, Beijing, China, ⁵ Department of Cardiology, The First Affiliated Hospital, Zhengzhou University, Zhengzhou, China

OPEN ACCESS

Edited by:

Emmanuel Androulakis, Royal Brompton and Harefield NHS Foundation Trust, United Kingdom

Reviewed by:

George Lazaros, Hippokration General Hospital, Greece Kensuke Matsumoto, Kobe University, Japan

*Correspondence:

Jianzeng Dong jzdong@ccmu.edu.cn

Specialty section:

This article was submitted to Heart Failure and Transplantation, a section of the journal Frontiers in Cardiovascular Medicine

> Received: 13 December 2021 Accepted: 05 January 2022 Published: 04 February 2022

Citation:

Yang Z, Wang H, Lv Q, Du X, Zhu J and Dong J (2022) Case Report: "Gourd-Shaped" Heart Strangled by Localized Annular Calcification of the Left Ventricle: A Rare Case of Constrictive Pericarditis. Front. Cardiovasc. Med. 9:834262. doi: 10.3389/fcvm.2022.834262 We report a rare case of a 43-year-old woman with calcific annular constrictive pericarditis (CP) encircling the basal segment of the right ventricle and the mid-segment of the left ventricle (LV) lateral wall. Over time, localized calcification has caused LV to be tightly strangled and shaped like a gourd. However, multimodality imaging confirmed no significantly clinical constriction associated with decreased cardiac movement and function. Additionally, cardiac magnetic resonance feature tracking confirmed the relatively preserved diastolic function and the characteristic "plateau" pattern of CP. The treatment strategy of this case is challenging and dialectical.

Keywords: multimodality imaging, heart failure, cardiac magnetic resonance feature tracking, pericardial calcification, constrictive pericarditis

INTRODUCTION

Constrictive pericarditis (CP), caused by primary (idiopathic, posterior pericarditis or linked to rheumatism) or secondary factors (after heart surgery or radiation therapy), is characterized by pericardial adhesions, thickening, or calcification. The inelastic pericardium inhibits cardiac filling, causing cardiac diastolic filling dysfunction and diastolic heart failure (1). CP diagnosis may be challenging and requires multimodality imaging assessment: echocardiography, computed tomography (CT), and cardiac magnetic resonance (CMR) for structural and movement evaluation; catheterization to evaluate hemodynamics; myocardial strain rate analysis to assess myocardial deformation and function, etc. (2, 3). For patients with thickened and calcified pericardium, pericardiectomy is a potentially curable intervention that can improve prognosis. Most pericardial calcifications removed by pericardiectomy were found on the inferior and diaphragmatic surface, anterior right ventricular surface area, and atrioventricular groove posteriorly and over the infundibulum anteriorly (4, 5). While a few cases of pericardial calcification in localized areas have not undergone surgery, lesions of fibrotic or calcified pericardium have been retained in situ (6-8). Here, we present a rare case of a middle-aged woman who had calcified annular constrictive pericarditis with localized strangulation in the mid-segment of the left ventricle (LV) lateral wall and a "gourd-shaped" heart.

CASE REPORT

A 43-year-old woman was referred to Anzhen Hospital (Capital Medical University of Beijing, China) for a definite diagnosis and diastolic function evaluation. With a 7-year history of discovering pericardial calcification, she had no obvious symptoms or signs of systemic congestion and heart failure, only intermittent mild edema of both lower limbs. Laboratory examination showed that she had normal inflammatory marker levels, liver and renal function levels and plasma B-type natriuretic peptide level, and laboratory examination also excluded tuberculosis and rheumatism. Electrocardiogram showed sinus rhythm and secondary ST-segment and T-wave changes caused by pericardial calcification, and chest radiogram demonstrated pericardial calcification was not observed obviously (Figure 1). Transthoracic echocardiography revealed localized cardiac constriction for the right atrioventricular groove and LV lateral wall due to nodular masses (Figure 2A). Additionally, echocardiography indicated that normal size and systolic function of LV; bi-atrial enlargement; paradoxical septal motion with ventricular septal shift during respiration; early to late diastolic transmitral flow velocity (E/A) >1; mitral medial annulus e' velocity >8 cm/s; and mitral lateral annulus e' velocity (14 cm/s) < mitral medial annulus e' velocity (17 cm/s). Pulsed-wave Doppler showed respiratory variation in transmitral flow and the inferior vena cava was dilated (3 cm) without inspiratory collapse. All the above findings were consistent with the diagnosis of pericardial constriction. CT images clearly indicated calcified annular constrictive pericarditis encircling the basal segment of the right ventricle (RV) and the mid-segment of LV. As a result, the heart was tightly strangled and shaped like a gourd in CT imaging (Figure 2B) and 3D volume rendering view (Figure 2C). CMR revealed localized strangulation at the midsegment of LV lateral wall, consistent with echocardiography and computed tomography findings. There was no significant reduction in the movement of each LV segment in cine imaging; no obvious abnormal findings in delayed enhanced imaging; and LVEF remained at 58% in CMR (Figures 2D,E).

To provide a more accurate assessment of myocardial deformation and LV diastolic function, we performed cardiac magnetic resonance feature tracking (CMR-FT) strain rate analysis for this patient. We analyzed LV global myocardial strain rate and LV global and regional basal-mid-apical segment time-strain curves, and obtained a three-dimensional LV feature tracking model. CMR-FT analysis indicated that the peak global longitudinal strain (GLS) was -11.9%, the peak global circumferential strain (GCS) was -19.1%, and the peak global radial strain (GRS) was 32.3%. Additionally, the characteristic "plateau" pattern of CP could be observed in LV global and regional mid-segment time-strain curves (Figure 3). In addition, there was localized strangulation in the mid-segment of LV lateral wall and a "gourd-shaped" heart in LV feature tracking model (Figure 2F). Hemodynamic evaluation elucidated and corroborated the effect of constrictive pericarditis on left ventricular filling. Multimodality imaging confirmed that the patient was definitely diagnosed with calcified annular constrictive pericarditis caused by constriction due to ring-shaped and localized calcified pericardium. Due to the location and shape of the calcification, relatively preserved diastolic function, and patient's desires, pericardiectomy has not yet been performed, and diuretic therapy (temporary oral torasemide 20 mg) has been prudently permitted when lower limbs edema occurs. Regular visits will follow up with this patient, and surgical treatment will be performed if necessary.

DISCUSSION

The uniqueness of this case is that calcified annular constrictive pericarditis is an extremely rare form of localized constrictive pericarditis. More precisely, the calcification, in this case, surrounds the right atrioventricular groove and the mid-segment of the LV lateral wall, rather than typically encircling the bilateral atrioventricular groove as reported by Carabelli et al. (9). Gradually, localized pericardial calcification, in this case, has resulted in an obvious stranglehold and altered shape of LV, but did not cause significant clinical constriction with decreased cardiac movement and function. For most patients with chronic and progressive CP, the radical treatment is surgical pericardiectomy. In ESC Guidelines, pericardiectomy is recommended for highly symptomatic patients of CP [New York Heart Association (NYHA) functional class III-IV] (recommendation I-C) and should be cautiously considered in patients of CP with mild symptoms or those with an advanced stage of the disease (cachexia, atrial fibrillation, low cardiac output, hypoalbuminemia, liver dysfunction), those showing myocardial dysfunction or significant kidney failure, and those with a disease secondary to radiotherapy (10). Pericardiectomy is a relatively safe procedure and a potentially curative treatment with an average perioperative mortality rate of 6% (11) and a reported 5-7 years survival rate over 80% (12). The best surgical procedure for pericardiectomy is median sternotomy which allows for easy dissection of diaphragmatic, posterior pericardium to the left phrenic nerve, vena cava, right atrium, and ventricle (13). Although anterior pericardiectomy makes dissecting LV easier than median sternotomy, it is not recommended yet (14). Unfortunately, this patient's LV calcification is as narrow as a ring, tightly attached to LV lateral wall and straddling the coronary arteries. The above-mentioned factors may increase the difficulty and risk of the operation, such as difficulty in peeling off pericardial calcification, bleeding, coronary artery damage, and myocardial atrophy following prolonged constriction.

On the other hand, multimodality imaging evaluation of this patient confirmed that LVEF and myocardial movement were not significantly reduced, and no evidence of necrosis or fibrosis was observed in the myocardium. Through CMR-FT strain rate analysis, we found that LV global strain rate of the patient demonstrated the relatively preserved diastolic function (the patient vs. age- and sex-matched healthy volunteers: peak GLS: -11.9 vs. $-15.2 \pm 3.7\%$; peak GCS: -19.1 vs. $-23.4 \pm 2.27\%$; peak GRS: 32.3 vs. $43.5 \pm 9.8\%$). For most cases of CP, during the process of diastolic filling, LV stiffness and

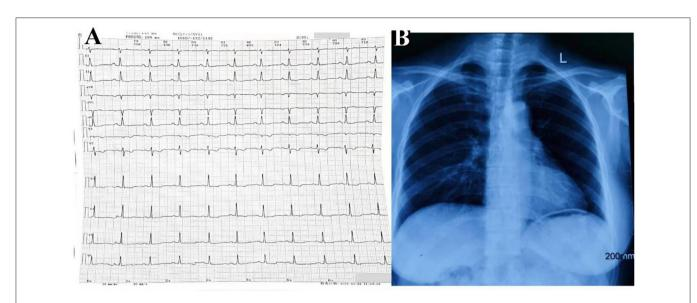

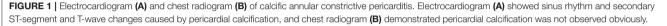

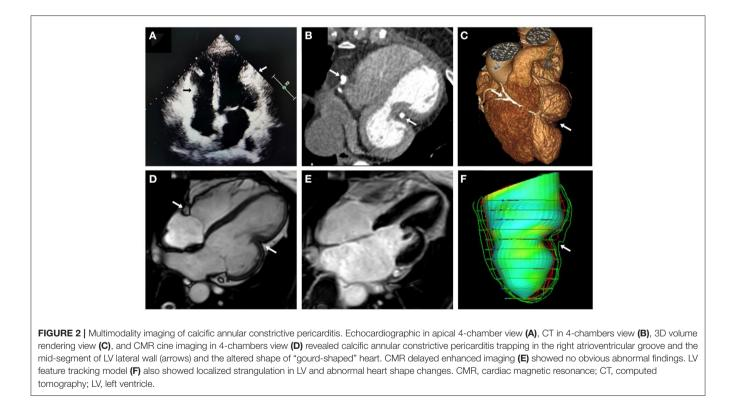

pericardial restraint will lead to increased LV afterload and impaired motor function, which ultimately leads to a significant reduction in circumferential deformation (presented as GCS, reflects subepicardial myofibres). However, due to the relatively preserved myocardial motion and function, this patient did not have a significant decrease in global strain rate. In addition, the characteristic "plateau" pattern of CP in LV global and regional mid-segment time-strain curves corresponded to the location of calcified pericardium (15). Balancing risks and benefits of this patient, we decided to postpone the operation, follow up the patient regularly, and pay close attention to the progressive course.

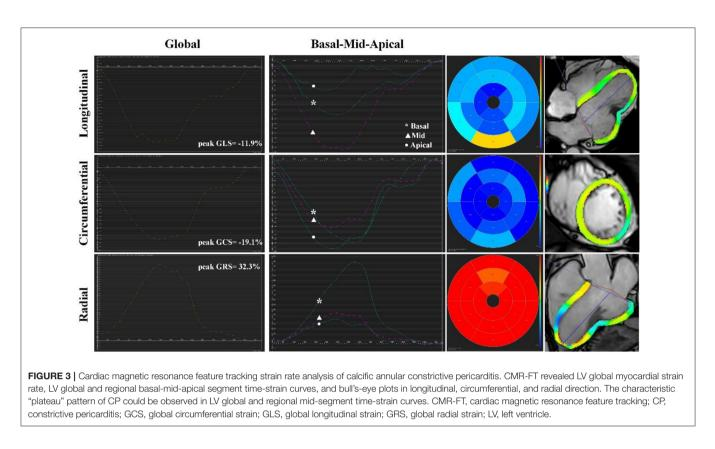

CONCLUSIONS

Our case highlights the critical role of multimodality imaging in CP definite diagnosis, observation of the location and shape of pericardial calcification, and evaluation of myocardial movement and function. In addition, for chronic CP patients with a rare location of calcification and relatively preserved diastolic function, the timing and postoperative prognosis of pericardiectomy are unclear, which requires additional research to confirm.

DATA AVAILABILITY STATEMENT

The original contributions presented in the study are included in the article/supplementary material, further inquiries can be directed to the corresponding author/s.

ETHICS STATEMENT

The studies involving human participants were reviewed and approved by the Institutional Ethics Committee of

REFERENCES

- 1. Welch TD. Constrictive pericarditis: diagnosis, management and clinical outcomes. *Heart*. (2018) 104:725–31. doi: 10.1136/heartjnl-2017-311683
- Miranda WR, Oh JK. Constrictive pericarditis: a practical clinical approach. *Prog Cardiovasc Dis.* (2017) 59:369–79. doi: 10.1016/j.pcad.2016.12.008

Anzhen Hospital, Capital Medical University of Beijing, China (Approval No. 2006003x). The patients/participants provided their written informed consent to participate in this study.

AUTHOR CONTRIBUTIONS

JD was the guarantors of the integrity of the entire study. HW and QL are responsible for the study concepts and design. ZY prepared the first draft of the manuscript, which was critically revised by XD, JZ, and JD. All authors contributed to the article and approved the submitted version.

FUNDING

This work was supported by the National Natural Science Foundation of China (Grant No. 82170381).

- Kusunose K, Dahiya A, Popovic ZB, Motoki H, Alraies MC, Zurick AO, et al. Biventricular mechanics in constrictive pericarditis comparison with restrictive cardiomyopathy and impact of pericardiectomy. *Circ Cardiovasc Imaging*. (2013) 6:399–406. doi: 10.1161/CIRCIMAGING.112.000078
- 4. Zhu P, Mai M, Wu R, Lu C, Fan R, Zheng S. Pericardiectomy for constrictive pericarditis: single-center experience in China.

J Cardiothorac Surg. (2015) 10:34. doi: 10.1186/s13019-015-0 237-6

- 5. Hamdulay ZA, Kumar P, Ali M, Bhojraj SS, Jain SB, Patwardhan AM. Localized pericardial constriction resulting in a "dumbbell" heart. *Ann Thorac Surg*, (2007) 83:2222–4. doi: 10.1016/j.athoracsur.2006.12.053
- Zacharaki A, Patrianakos AP, Pagonidis K, Parthenakis FI, Vardas PE. Localized constrictive pericarditis mimicking a cardiac apex diverticulum. *Int J Cardiol.* (2015) 184:366–8. doi: 10.1016/j.ijcard.2015.02.049
- Sliman H, Sharoni E, Adawi S, Leviner DB, Karkabi B, Zissman K, et al. Pericardial constriction with calcified cystic mass compressing the right ventricle and right coronary artery. J Cardiol Cases. (2021) 24:118– 21. doi: 10.1016/j.jccase.2021.02.010
- Sumimoto K, Matsumoto K, Izawa Y, Mori S, Tanaka H, Hirata KI. An imprisoned heart arrested by pillory of calcified ring surrounding both ventricles: An extremely rare case of constrictive pericarditis. *Echocardiography*. (2019) 36:2265–7. doi: 10.1111/echo.14548
- Carabelli A, Jankowski A, Porcu P, Mann H, Barone-Rochette G. Multimodality imaging of the atrioventricular groove for the diagnosis of annular constrictive pericarditis. *Circ Cardiovasc Imaging*. (2018) 11:e008128. doi: 10.1161/CIRCIMAGING.118.008128
- Adler Y, Charron P, Imazio M, Badano L, Baron-Esquivias G, Bogaert J, et al. 2015 ESC Guidelines for the diagnosis and management of pericardial diseases: The Task Force for the Diagnosis and Management of Pericardial Diseases of the European Society of Cardiology (ESC)Endorsed by: The European Association for Cardio-Thoracic Surgery (EACTS). *Eur Heart J.* (2015) 36:2921–64. doi: 10.5603/KP.2015.0228
- Szabo G, Schmack B, Bulut C, Soos P, Weymann A, Stadtfeld S, et al. Constrictive pericarditis: risks, aetiologies and outcomes after total pericardiectomy: 24 years of experience. *Eur J Cardiothorac Surg.* (2013) 44:1023–8. doi: 10.1093/ejcts/ez t138

- George TJ, Arnaoutakis GJ, Beaty CA, Kilic A, Baumgartner WA, Conte JV. Contemporary etiologies, risk factors, and outcomes after pericardiectomy. *Ann Thorac Surg.* (2012) 94:445–51. doi: 10.1016/j.athoracsur.2012.03.079
- Gopaldas RR, Dao TK, Caron NR, Markley JG. Predictors of in-hospital complications after pericardiectomy: a nationwide outcomes study. J Thorac Cardiovasc Surg. (2013) 145:1227–33. doi: 10.1016/j.jtcvs.2012.03.072
- Syed FF, Schaff HV, Oh JK. Constrictive pericarditis–a curable diastolic heart failure. Nat Rev Cardiol. (2014) 11:530–44. doi: 10.1038/nrcardio.2014.100
- Yang Z, Wang H, Chang S, Cui J, Zhou L, Lv Q, et al. Left ventricular strain-curve morphology to distinguish between constrictive pericarditis and restrictive cardiomyopathy. *ESC Heart Fail.* (2021) 8:4863– 72. doi: 10.1002/ehf2.13679

Conflict of Interest: The authors declare that the research was conducted in the absence of any commercial or financial relationships that could be construed as a potential conflict of interest.

Publisher's Note: All claims expressed in this article are solely those of the authors and do not necessarily represent those of their affiliated organizations, or those of the publisher, the editors and the reviewers. Any product that may be evaluated in this article, or claim that may be made by its manufacturer, is not guaranteed or endorsed by the publisher.

Copyright © 2022 Yang, Wang, Lv, Du, Zhu and Dong. This is an open-access article distributed under the terms of the Creative Commons Attribution License (CC BY). The use, distribution or reproduction in other forums is permitted, provided the original author(s) and the copyright owner(s) are credited and that the original publication in this journal is cited, in accordance with accepted academic practice. No use, distribution or reproduction is permitted which does not comply with these terms.