

CASE REPORT

Open Access

Communicating carotid-cavernous sinus fistula following minor head trauma

Joshua B Kaplan, Aakash N Bodhit* and Michael L Falgiani

Abstract

Introduction: A case of communicating carotid-cavernous sinus fistula (CCF) after minor closed head injury is presented.

Case presentation: A 45-year-old Caucasian male presented to the emergency department of a tertiary care hospital with the chief complaint of blurred vision and facial numbness. The patient had experienced a minor head injury 1 month ago with loss of consciousness. After a 2-week symptom-free period, he developed scalp and facial numbness, along with headache and vision problems. His vital signs were within normal limits, but on examination the patient was noted to have orbital and carotid bruits with several concerning neurological findings. CT and MRI confirmed the suspicion of carotid-cavernous sinus fistula, which was managed by cerebral angiography with coil embolization of this fistula. The patient was symptom free at the 8-month follow-up.

Discussion: Carotid-cavernous sinus fistula is a rare condition that is usually caused by blunt or penetrating trauma to the head, but can develop spontaneously in about one fourth of patients with CCF. The connection between the carotid artery and cavernous sinus leads to increased pressure in the cavernous sinus and compression of its contents, and thereby produces the clinical symptoms and signs seen. Diagnosis depends on clinical examination and neuroimaging techniques. The aim of management is to reduce the pressure within the cavernous sinus, which results in gradual resolution of symptoms.

Introduction

A carotid-cavernous sinus fistula (CCF) is a rare condition well known in the neurosurgical field, but not well published in emergency medicine literature. Whether post-traumatic or spontaneous in nature, the symptoms related to CCFs are insidious and potentially severe. From chronic headaches and diplopia, to intracranial hemorrhage [1] and permanent vision loss [2,3], the ability to identify and manage this disease is essential. The clinical presentations of CCFs can be varied as well, mimicking diseases like multiple sclerosis, brain tumors, or stroke, making it imperative that emergency physicians in the right setting include this disease in their differential diagnosis. We report a case of a patient with a communicating CCF that presented to our Emergency Department (ED) 1 month after suffering a closed head injury at a party.

Case presentation

A 45-year-old Caucasian male presented to the emergency department with the chief complaint of “blurred vision and facial numbness.” The patient recalled that a month ago he had been drinking with friends when he was either punched or struck in the back of the head by an unknown object. He lost consciousness but did not seek medical attention at the time, stating that he “felt fine.” He remained symptom-free for the next 2 weeks, until he developed left scalp and left facial numbness, and noted that he could not clench his jaw tightly on that side.

Over the next week his symptoms had increased to include: right-sided scalp and forehead numbness, right-sided droopy eyelid, light sensitivity, double vision, difficulty walking in a straight line, bilateral pulsating tinnitus, and a throbbing occipital to retro-orbital headache. With increasing difficulty performing his job as an electrician, he presented to the ED seeking medical attention for the first time.

* Correspondence: aakashnb@ufl.edu

Department of Emergency Medicine, University of Florida College of Medicine, 1329 SW 16th Street, PO Box 100186, Gainesville, FL 32610, USA

His past medical history was significant for alcoholism and an old frontal bone fracture suffered as a child. He was not on any medications and had no significant family history. Comprehensive review of systems was otherwise noncontributory.

On physical examination, the patient was wearing sunglasses, in no acute distress. Vital signs were unremarkable. He appeared clinically sober. His visual acuity was 20/30 in each eye, and there were bilateral orbital bruits. The patient declined fundoscopic examination because of significant photophobia. The right eye exhibited: ptosis, inability to adduct, limited elevation and depression. He also could not abduct his left eye. He had decreased sensation to soft touch over the entire forehead, nose, and left cheek, but his corneal reflexes were intact. There was no facial asymmetry. The rest of the cranial nerve examination was intact. Motor strength bilaterally did not reveal any focal neurological deficits, and deep tendon reflexes (DTRs) were 2/4 symmetrical in both the upper and lower extremities. The cerebellar

examination was unremarkable except for abnormal tandem gait. Other systemic examinations were unremarkable except for bilateral carotid bruits.

The initial workup in the ED included a complete blood count (CBC), basic metabolic panel (BMP), coagulation studies [prothrombin time (PT), partial thromboplastin time (PTT), international normalization ratio (INR)], and a urine toxicology screen. Each of these studies was without abnormality. A computed tomography (CT) scan of the head without contrast was performed, showing a significantly dilated left ophthalmic vein, seen in Figure 1.

Subsequent brain magnetic resonance imaging (MRI) confirmed the suspicion of a carotid artery-cavernous sinus fistula (Figure 2). Neurosurgery was consulted. The following day, cerebral angiography with coil embolization of the carotid fistula was performed without complication (Figure 3). The patient was discharged the next day. An 8-month follow-up in the neurosurgery clinic revealed complete resolution of his symptoms.



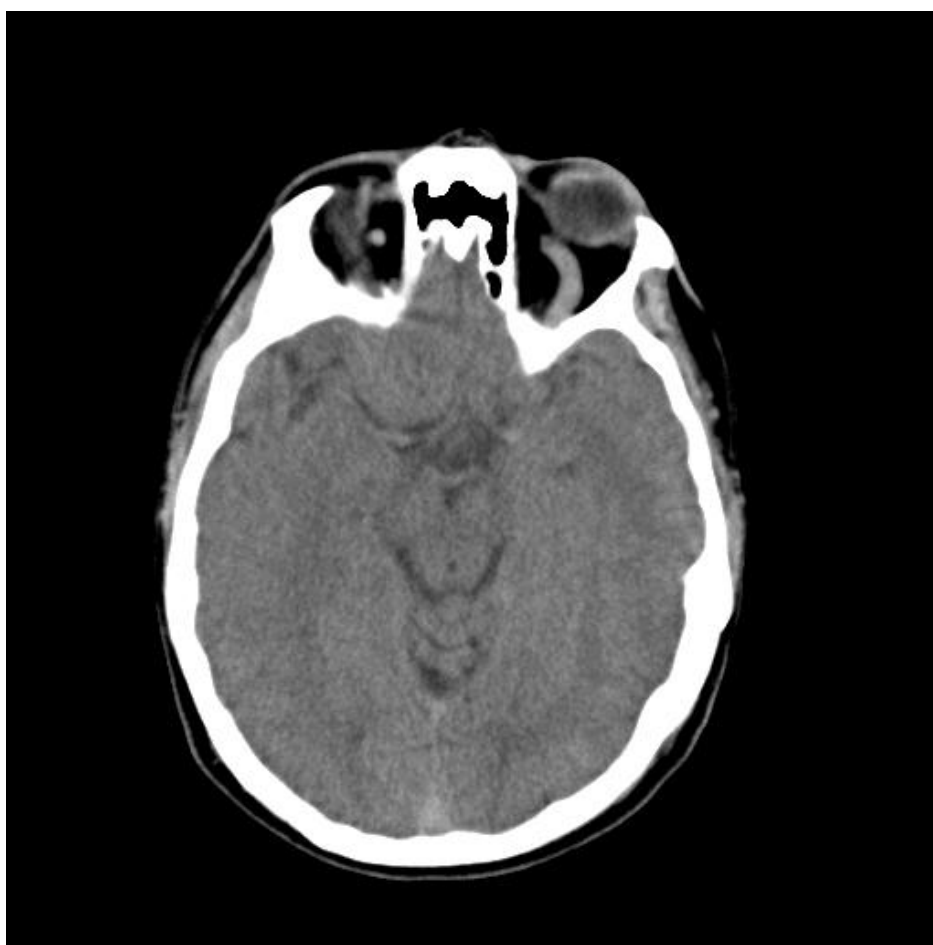

Figure 1 CT of the head without contrast. Left ophthalmic vein is dilated.



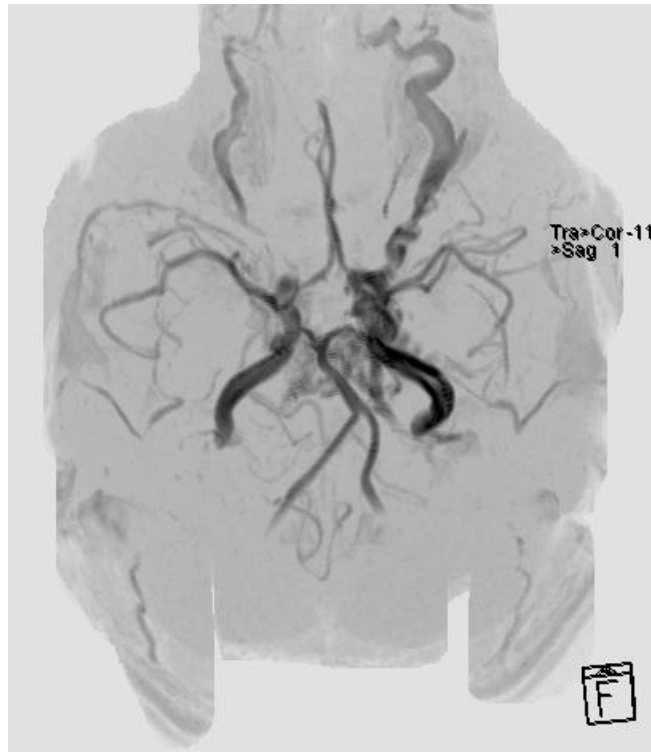

Figure 2 MRI of the brain with contrast. Increased flow in the left cavernous sinus and engorgement of the left ophthalmic vein.

Discussion

We report a rare condition encountered in the emergency department of a post-traumatic carotid-cavernous fistula.

CCFs are formed when there is leakage of arterial flow from the carotid artery into the venous system of the cavernous sinus. This pathological connection leads to

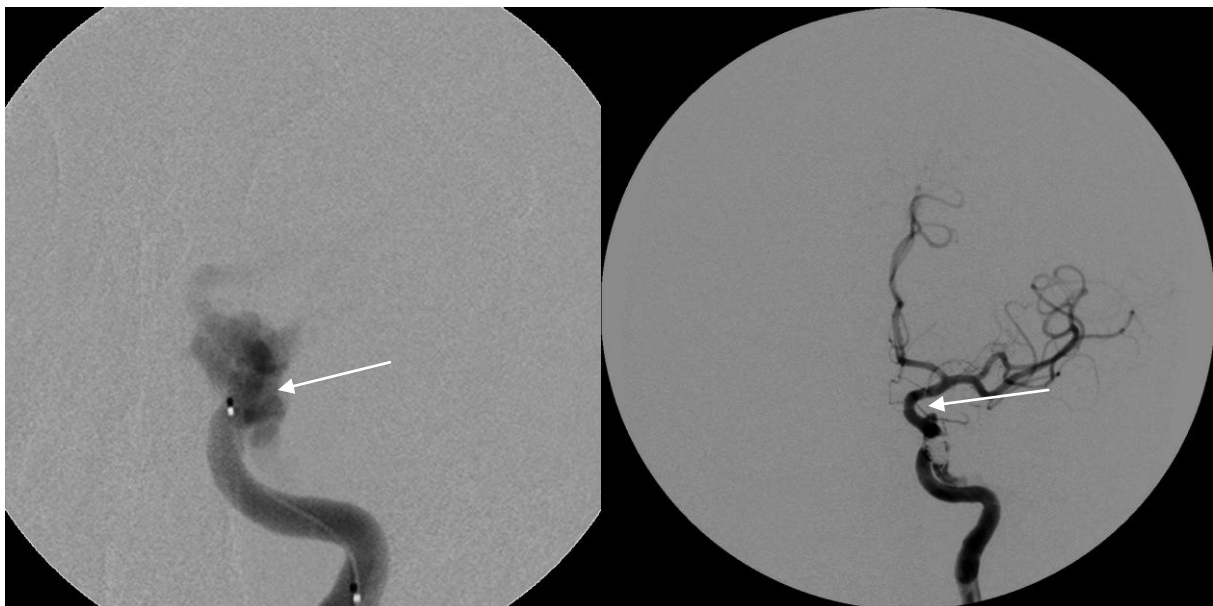

Figure 3 Cerebral angiography images. (Left) Angio-catheterization of the left internal carotid artery (ICA) showing a CCF (arrow). (Right) Post-coil embolization (arrow) of the left CCF.

rising pressure within the cavernous sinus and compression of its contents, including cranial nerves (CN) III, IV, V, and VI. Involvement of these nerves results in ophthalmoplegia, facial sensory deficits, ptosis, and photophobia. Mounting venous hypertension causes engorgement of the ophthalmic vessels leading to the classic triad of CCFs: orbital bruit, chemosis, and pulsating exophthalmos [4-7]. Pressure can also be transmitted to the contralateral cavernous sinus via the presence of intercavernous bridging vessels [8], resulting in bilateral CN deficits and ocular findings, as is seen in this case report.

The vast majority of CCFs follow blunt or penetrating trauma to the head [7,9,10], with only one quarter occurring spontaneously (often from ruptured aneurysms) [11]. Most cases described in the literature are secondary to closed head injuries related to motor vehicle accidents [7,12], but as seen in this case, any type of closed head injury can result in a CCF. Symptom onset is typically delayed until venous hypertension reaches a critical level, often days to weeks following the initial insult.

CCFs can be categorized using the Barrow Classification System. Type A fistulas involve a direct communication between the intercavernous portion of the internal carotid artery (ICA) and the cavernous sinus, whereas types B, C, and D are indirect communications between either dural branches of the ICA or external carotid artery (ECA) and the cavernous sinus [7,13]. Type A CCFs are common in young males, as this demographic has a higher incidence of closed head injuries, whereas indirect CCFs occur more often in the elderly [13].

It is important to distinguish between direct (type A) and indirect (types B-D) fistulas because of the prognostic implications. Direct CCFs are typically high flow and result in significant venous hypertension, while indirect fistulas tend to be low flow [7,14]. These low-flow lesions generally have fewer and less severe symptoms [7], they improve with time, and often can be medically managed [1,15]. In contrast, it is recommended that all high-flow lesions receive surgical treatment as these can progress to intracranial hemorrhage [1], vision loss [2,3], and even life-threatening epistaxis [16].

The diagnosis of CCFs is based on clinical presentation as well as neuroimaging. A CT scan of the head without contrast may show proptosis, engorgement, and tortuosity of the superior ophthalmic vein, and enlargement of the affected cavernous sinus. MRI images will typically show similar but more pronounced findings compared to CT, and are particularly useful in classifying CCFs [7,13]. If a direct, high-flow CCF is identified, the treatment of choice is endovascular embolization [13,14]. Once the lesion has been embolized, pressure

within the cavernous sinus will normalize and symptoms will begin to resolve.

Consent

The patient has given consent to present the case and for the use of images of diagnostic procedures.

Abbreviations

CCF: Carotid-cavernous sinus fistula; ED: emergency department; DTR: deep tendon reflexes; CBC: complete blood count; BMP: basic metabolic panel; PT: prothrombin time; PTT: partial thromboplastin time; INR: international normalized ratio; CT: computed tomography; MRI: magnetic resonance imaging; CN: cranial nerves; ICA: internal carotid artery; ECA: external carotid artery.

Authors' contributions

JBK and MLF did the clinical examination and clinically managed the patient. JBK drafted the case report manuscript. ANB edited and formatted the manuscript and drafted the abstract for the case report, and prepared the final draft for submission. All authors read and approved the final manuscript.

Authors' information

JBK is the Chief Resident Physician in the Department of Emergency Medicine, University of Florida College of Medicine at Gainesville, FL. ANB is the Research Fellow/Coordinator in the Department of Emergency Medicine, University of Florida. MLF is the Clinical Assistant Professor at the Department of Emergency Medicine, University of Florida College of Medicine, Gainesville, Florida.

Competing interests

The authors declare that they have no competing interests.

Received: 22 July 2011 Accepted: 13 February 2012

Published: 13 February 2012

References

1. Halbach W, Higashida RT, Hieshima GB, et al: Dural fistulas involving the cavernous sinus: results of treatment in 30 patients. *Radiology* 1987, **163**:437-442.
2. Vinuela F, Fox AJ, Debrun GM, et al: Spontaneous carotid-cavernous fistulas: clinical, radiological, and therapeutic considerations: experience with 20 cases. *J Neurosurg* 1984, **60**:976-984.
3. Halbach W, Hieshima GB, Higashida RT, et al: Carotid cavernous fistulae: indications for urgent treatment. *Am J Roentgenol* 1987, **149**:587-593.
4. Lewis AI, Tomsick TA, Tew JM Jr: Management of 100 consecutive direct carotid-cavernous fistulas: results of treatment with detachable balloons. *Neurosurgery* 1995, **36**:239-245.
5. Lewis AI, Tomsick TA, Tew JM Jr, Lawless MA: Long-term results in direct carotid-cavernous fistulas after treatment with detachable balloons. *J Neurosurgery* 1996, **84**:400-404.
6. DeBrun G, Lacour P, Vinuela F, et al: Treatment of 54 traumatic carotid-cavernous fistulas. *J Neurosurg* 1981, **55**:678-692.
7. Chaudry AI: Carotid cavernous fistula: ophthalmological implications. *Middle East Afr J Ophthalmology* 2009, **16**(2):57-63.
8. Aquini M, et al: Intercavernous venous communications in the human skull base. *Skull Base Surgery* 1994, **4**(3):145-150.
9. Abrahamson IA Jr, Bell LB Jr: Carotid-cavernous fistula syndrome. *Am J Ophthalmol* 1955, **39**:521-526.
10. Keltner JL, Satterfield D, Dublin AB, et al: Dural and carotid cavernous sinus fistulas: Diagnosis, management, and complications. *Ophthalmology* 1987, **94**:1585-1600.
11. Barrow DL, Spector RH, Braun IF: Classification and treatment of spontaneous carotid cavernous sinus fistulas. *J Neurosurg* 1985, **62**:248-256.
12. Locke CE: Intracranial arteriovenous aneurism or pulsating exophthalmos. *Ann Surg* 1924, **80**:1-24.

13. Gemmete J, Chaudhary N, Pandey A, et al: **Treatment of carotid cavernous fistulas.** *Current Treatment Options in Neurology* 2010, **12**:43-53.
14. Corradino G, Gellad FE, Salcman M: **Traumatic carotid cavernous fistula.** *South Med J* 1988, **81**:660-663.
15. Higashida RT, Hieshima GB, Halbach VV, et al: **Closure of carotid cavernous sinus fistulae by external compression of the carotid artery and jugular vein.** *Acta Radiol Suppl* 1986, **369**:580-583.
16. Jiamsripong P, Mookadam M, Mookadam F: **An uncommon cause of epistaxis: carotid cavernous fistula.** *Emerg Med J* 2007, **24**:e28.

doi:10.1186/1865-1380-5-10

Cite this article as: Kaplan et al.: Communicating carotid-cavernous sinus fistula following minor head trauma. *International Journal of Emergency Medicine* 2012 **5**:10.

Submit your manuscript to a SpringerOpen[®] journal and benefit from:

- ▶ Convenient online submission
- ▶ Rigorous peer review
- ▶ Immediate publication on acceptance
- ▶ Open access: articles freely available online
- ▶ High visibility within the field
- ▶ Retaining the copyright to your article

Submit your next manuscript at ▶ springeropen.com
