# Pictorial essay: Role of ultrasound in failed carpal tunnel decompression

#### Rajesh Botchu, Aman Khan, Kanagaratnam Jeyapalan

Department of Musculoskeletal Radiology, University Hospitals of Leicester, UK

Correspondence: Dr. Rajesh Botchu, 11 Jackson Way, Kettering, UK NN15 7DL. E-mail: drrajeshb@gmail.com

## Abstract

USG has been used for the diagnosis of carpal tunnel syndrome. Scarring and incomplete decompression are the main causes for persistence or recurrence of symptoms. We performed a retrospective study to assess the role of ultrasound in failed carpal tunnel decompression. Of 422 USG studies of the wrist performed at our center over the last 5 years, 14 were for failed carpal tunnel decompression. Scarring was noted in three patients, incomplete decompression in two patients, synovitis in one patient, and an anomalous muscle belly in one patient. No abnormality was detected in seven patients. We present a pictorial review of USG findings in failed carpal tunnel decompression.

Key words: Carpal tunnel decompression; failed; ultrasound

# Introduction

Carpal tunnel syndrome (CTS) is the most common peripheral entrapment neuropathy, with an incidence of 0.1%-1%.<sup>[1-3]</sup> Surgical carpal tunnel decompression is quite effective and remains the preferred modality of treatment in the management of symptomatic carpal tunnel syndrome.<sup>[4]</sup> The recurrence rate following surgical carpal tunnel decompression varies from 0% to 19%.<sup>[5]</sup>

The causes of recurrence include fibrosis, tenosynovitis, and incomplete release of the flexor retinaculum.<sup>[5–8]</sup> Accessory muscle belly and tumor have also been reported as causes of recurrent CTS.<sup>[7,9]</sup>

A thorough clinical examination should be performed to look for any synchronous pathologies or mimics.<sup>[6,10]</sup> Imaging of the wrist enables analysis of the wrist for possible causes of recurrence. Various modalities have been used to diagnose recurrence, including USG, electromyography and MRI.<sup>[11,12]</sup>

Access this article online		
Quick Response Code:		
	Website: www.ijri.org	
	DOI: 10.4103/0971-3026.95401	

USG has become the first-line investigation for failed carpal tunnel decompression.<sup>[13–15]</sup> It is a dynamic, cost-effective, and simple way to assess the carpal tunnel [Figure 1]. We present a pictorial review of the sonographic appearances in cases of failed carpal tunnel decompression.

# **Materials and Methods**

We had 14 patients, of 422 USGs of the wrist performed over the last 5 years, who came with recurrence of carpal tunnel syndrome. The mean age of this cohort was 54 years

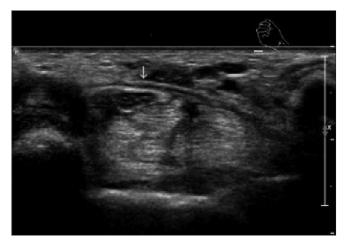

**Figure 1:** A 44-year-old female with symptoms of carpal tunnel syndrome. Transverse USG shows the transverse carpal ligament (arrow) superficial to a normal median nerve

(range: 35-81 years) All examinations were performed by a musculoskeletal radiologist.

A dynamic examination of the wrist was performed using a linear-array 17.5-MHz transducer on a Philips iU-22 (Philips Medical Systems, DA Best, The Netherlands). The wrist was initially scanned in the neutral position, both in sagittal and axial planes. A dynamic examination looking for movement of the median nerve was also performed in both planes. In those patients with lack of free movement of the median nerve in the carpal tunnel, an attempt was made to identify the site and extent of adhesion/fibrosis. The flexor tendons within the carpal tunnel were analyzed for the presence of an accessory muscle belly and tenosynovitis. Color and power Doppler were used to identify tenosynovitis more effectively. The flexor retinaculum was examined for adequacy of decompression. Persistent visualization of the flexor retinaculum after decompression, associated with flattening of the median nerve and reduced transverse subluxation, was considered as inadequate or incomplete decompression.

#### **Results**

We found adhesion with scarring in three cases [Figure 2], exudative tenosynovitis within the carpal tunnel and proximal synovial bulge in one patient [Figure 3], inadequate decompression of the flexor retinaculum in two patients [Figures 4 and 5], and an anomalous muscle belly of the flexor digitorum superficialis tendon causing compression of the median nerve in one patient [Figure 6]. No cause was identified in 50% of the patients [Table 1].

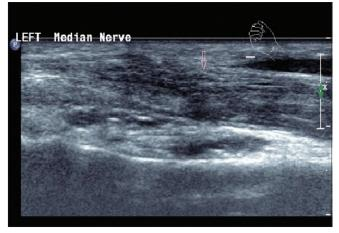

Figure 2: A 36-year-old male with symptoms of CTS. Transverse USG shows scar tissue (arrow) at the site of decompression

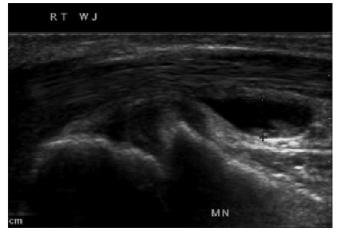

**Figure 3:** A 63-year-old female with symptoms of CTS. Longitudinal USG shows proximal synovial bulge (arrow) with hypoechoic exudative tenosynovitis

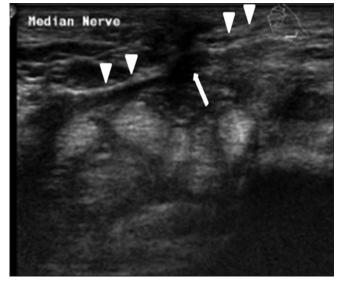

Figure 4: A 57-year-old male with symptoms of CTS. Transverse USG shows scar tissue at the site of surgery (arrow) and incomplete division of the flexor retinaculum (arrowheads)

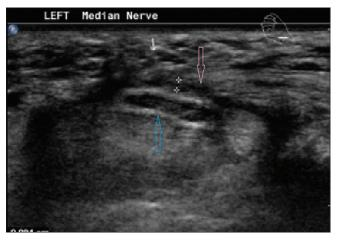

**Figure 5:** 57 year male with symptoms of carpal tunnel syndrome. Transverse sonogram showing reformed flexor retinaculum (pink arrow) and flattened median nerve (blue arrow)

Indian Journal of Radiology and Imaging / February 2012 / Vol 22 / Issue 1

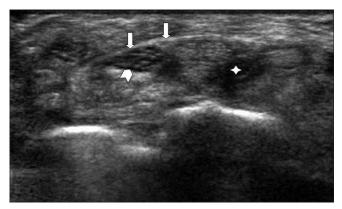

Figure 6: A 54-year-old female with symptoms of CTS. Transverse USG shows reformed flexor retinaculum (arrow), median nerve (arrow head), and the muscle belly of the flexor digitorum profundus (star)

 Table 1: List of patients who had ultrasound for failed carpal tunnel decompression

Age	Sex	Diagnosis
81	М	Partial excision
63	F	Synovitis
84	Μ	Normal
51	F	Extension of muscle belly
57	Μ	Incomplete release
57	Μ	Adhesion
57	Μ	Adhesion
36	F	Adhesion
44	F	Normal
20	F	Normal
76	F	Normal
48	F	Normal
48	Μ	Normal
35	М	Normal

# Discussion

The recurrence rate following surgical decompression (open or endoscopic release) varies from 0% to 6%.<sup>[16]</sup>

Fibrosis accounts for the majority of cases of recurrence (up to 60%). Fibrosis that is superficial to the median nerve (superficial fibrosis) and the fibrosis that is deep to the median nerve (deep fibrosis) may both be associated with tethering of the nerve to the scar.<sup>[11]</sup> Dynamic USG with dorsiflexion and volar flexion of the wrist enables the radiologist to assess the median nerve in the sagittal plane. Transverse subluxation of the median nerve can also be assessed with flexion and extension of the fingers while scanning. Normally, one can appreciate free movement of the nerve within the carpal tunnel. The presence of fibrosis tethers the nerve to the scar or deeper structures, hampering the free gliding of the nerve. USG helps to guide the surgeon by identifying the site and the extent of fibrosis and demonstrating the tethering/adhesions.

Tenosynovitis of the flexor tendons is also one of the causes for recurrence of symptoms after carpal tunnel release. USG can demonstrate swollen and edematous flexor tendons with synovial prominence within the carpal tunnel. Hypervascularity is demonstrated on power and color Doppler study. USG helps to manage these patients without surgical intervention.

USG also quizzes the flexor tendons and enables one to detect accessory muscles. Schon *et al.* have described an anomalous muscle belly of the flexor digitorum superficialis (FDS) causing carpal tunnel syndrome.<sup>[9]</sup> Extrinsic compression of the nerve due to tumor, cyst, or ganglion can also be identified by ultrasound.

In conclusion, radiologists should acquaint themselves with the common USG findings in these cases as these findings can accurately guide the surgeon during re-exploration and help in resolution of the symptoms with as low morbidity as possible.

# References

- 1. Ho PC. Carpal tunnel syndrome. Hong Kong Med J 2007;13:340-1.
- Nordstrom DL, Vierkant RA, DeStefano F, Layde PM. Risk factors for carpal tunnel syndrome in a general population. Occup Environ Med 1997;54:734-40.
- Kamolz LP, Schrögendorfer KF, Rab M, Girsch W, Gruber H, Frey M. The precision of ultrasound imaging and its relevance for carpal tunnel syndrome. Surg Radiol Anat 2001;23:117-21.
- Gerritsen AA, de Krom MC, Struijs MA, Scholten RJ, de Vet HC, Bouter LM. Conservative treatment options for carpal tunnel syndrome: A systematic review of randomized controlled trials. J Neurol 2002;249:272-80.
- Botte MJ, von Schroeder HP, Abrams RA, Gellman H. Recurrent carpal tunnel syndrome. Hand Clin 1996;12:731-43.
- Steyers CM. Recurrent carpal tunnel syndrome. Hand Clin 2002;18:339-45.
- Stutz N, Gohritz A, van Schoonhoven J, Lanz U. Revision surgery after carpal tunnel release: Analysis of the pathology in 200 cases during a 2 year period. J Hand Surg Br 2006;31:68-71.
- 8. Frick A, Baumeister RG. [Re-intervention after carpal tunnel release]. Handchir Mikrochir Plast Chir 2006;38:312-6,
- Schon R, Kraus E, Boller O, Kampe A. Anomalous muscle belly of the flexor digitorum superficialis associated with carpal tunnel syndrome: Case report. Neurosurgery 1992;31:969-70.
- Buchberger W, Judmaier W, Birbamer G, Lener M, Schmidauer C. Carpal tunnel syndrome: Diagnosis with high resolution sonography. AJR Am J Roentgenol 1992;159:793-8.
- 11. Campagna R, Pessis R, Feydy A, Guerini H, Le Viet D, Corlobé P, *et al.* MRI assessment of recurrent carpal tunnel syndrome after open surgical release of the median nerve. AJR Am J Roentgenol 2009;193:644-50.
- Wong KC, Hung LK, Ho PC, Wong JM. Carpal tunnel release. A prospective randomised study of endoscopic versus limited open methods. J Bone Joint Surg Br 2003;85:863-8.
- 13. Pinilla I, Martín-Hervás C, Sordo G, Santiago S. The usefulness

of ultrasonography in the diagnosis of carpal tunnel syndrome. J Hand Surg Eur Vol 2008;33:435-9.

- 14. Iannicelli E, Almberger M, Chianta GA, Salvini V, Rossi G, Monacelli G, *et al*. High resolution ultrasonography in the diagnosis of the carpal tunnel syndrome. Radiol Med 2005;110:623-9.
- Keleş I, Karagülle Kendi AT, Aydin G, Zöğ SG, Orkun S. Diagnostic precision of ultrasonography in patients with carpal tunnel syndrome. Am J Phys Med Rehabil 2005;84:443-50.
- Ya'ish F, Power DM. Carpal Tunnel Release: Endoscopic or open? Internet J Hand Surg 2007;1.

Cite this article as: Botchu R, Khan A, Jeyapalan K. Pictorial essay: Role of ultrasound in failed carpal tunnel decompression. Indian J Radiol Imaging 2012;22:31-4.

Source of Support: Nil, Conflict of Interest: None declared.

# Author Help: Reference checking facility

The manuscript system (www.journalonweb.com) allows the authors to check and verify the accuracy and style of references. The tool checks the references with PubMed as per a predefined style. Authors are encouraged to use this facility, before submitting articles to the journal.

- The style as well as bibliographic elements should be 100% accurate, to help get the references verified from the system. Even a single spelling error or addition of issue number/month of publication will lead to an error when verifying the reference.
- Example of a correct style Sheahan P, O'leary G, Lee G, Fitzgibbon J. Cystic cervical metastases: Incidence and diagnosis using fine needle aspiration biopsy. Otolaryngol Head Neck Surg 2002;127:294-8.
- Only the references from journals indexed in PubMed will be checked.
- Enter each reference in new line, without a serial number.
- Add up to a maximum of 15 references at a time.
- If the reference is correct for its bibliographic elements and punctuations, it will be shown as CORRECT and a link to the correct
  article in PubMed will be given.
- If any of the bibliographic elements are missing, incorrect or extra (such as issue number), it will be shown as INCORRECT and link to
  possible articles in PubMed will be given.