Brief Communication

Panhypopituitarism with empty sella a sequel of pituitary hyperplasia due to chronic primary hypothyroidism

Deep Dutta, Indira Maisnam, Sujoy Ghosh, Pradip Mukhopadhyay, Satinath Mukhopadhyay, Subhankar Chowdhury

Department of Endocrinology and Metabolism, IPGMER & SSKM Hospital, Kolkata, India

ABSTRACT

Asymptomatic reversible pituitary hyperplasia is common in patients with untreated primary hypothyroidism. Occurrence of empty sella (ES) in this scenario is extremely rare (only three reports till the date) and panhypopituitarism has not been reported in such patients. We report a 27 year man with severe short stature (height-133 cm; standard deviation score-7.36) and delayed puberty who had symptoms suggestive of hypothyroidism along with chronic persistent headache since 6 years of age. Pituitary imaging done for headache at 11 years age showed pituitary hyperplasia. He was diagnosed of primary hypothyroidism for the 1st time at 21 year age, a diagnosis which was likely missed for 15 years. Levothyroxine therapy leads to resolution of all symptoms and a height gain of 28 cm over last 6 years. Evaluation for lack of progression of puberty along with chronic nausea, vomiting, fatigue and weight loss for the last 1 year revealed secondary hypocortisolism (9 am cortisol-4.8 mcg/dl; ACTH-3.2 pg/ml), growth hormone deficiency (IGF-1: 65 ng/ml; normal: 117-325 ng/ml) and hypogonadotrophic hypogonadism (9 am testosterone: 98 ng/dl; [280-1500] LH-0.01 mIU/L [1.14-5.75]) with ES on magnetic resonance imaging (MRI) brain. Uncontrolled thyrotroph hyperplasia due to chronic untreated primary hypothyroidism for 15 years may have been damaging the adjacent corticotrophs, somatotrophs and gonadotrophs resulting in panhypopituitarism and empty sella. This is perhaps the first report of panhypopituitarism with empty sella syndrome developing in a patient with pituitary hyperplasia, a sequel of chronic untreated primary hypothyroidism.

Key words: Empty sella, feedback adenoma, panhypopituitarism, pituitary hyperplasia, primary hypothyroidism

INTRODUCTION

Empty sella (ES) is a rare disorder which can be due to pituitary surgery for tumours, spontaneous infarction in pituitary tumours, benign intracranial hypertension, lymphocytic hypophysitis, Sheehan's syndrome, cranial irradiation, trauma or idiopathic^[1] Patients with ES may be asymptomatic or present with features of one or more pituitary hormone deficiencies. Presence of three or

Access this article online				
Quick Response Code:				
	Website: www.ijem.in			
	DOI: 10.4103/2230-8210.104060			

more anterior pituitary hormone deficiency is known as panhypopituitarism.

Asymptomatic pituitary hyperplasia in patients with primary hypothyroidism varies from 25% to 81%,^[2] and is especially common in patients with thyroid stimulating hormone (TSH) levels \geq 50 µIU/ml (70%),^[2] which is usually reversible within weeks to months of levothyroxine replacement. Symptoms of raised intracranial tension (ICT) due to growing sellar/suprasellar mass are uncommon in these patients and their usual presenting feature is overt symptoms of primary hypothyroidism. Occasionally pituitary adenomas have been described in patients with primary hypothyroidism, which resolved with levothyroxine therapy.^[2]

We present a man with severe short stature due to chronic untreated hypothyroidism who initially had features of

Corresponding Author: Dr. Deep Dutta, Department of Endocrinology and Metabolism, IPGMER & SSKM Hospital, Kolkata - 700 020, India. E-mail: deepdutta2000@yahoo.com

raised ICT and subsequently over 21 years developed ES along with multiple pituitary hormone deficiency (MPHD).

CASE REPORT

A 27-year-old man, born of non-consanguineous marriage, with normal perinatal history and milestones, complained of recurrent episodes of vomiting with headache since 6 years of age along with generalized weakness, fatigue ability, malaise and swelling of the body. There was history of cold intolerance, constipation and proximal weakness. However, he did not seek formal medical advice at that time due to lack of awareness and poverty. Evaluation for the persisting headache at 11 years of age (1995) lead to a Computerized tomography (CT) brain, which showed a homogenously enhancing midline mass in the pituitary fossa suggestive of pituitary hyperplasia [Figure 1]. However, he did not come back for further evaluation and treatment.

He presented to us for the first time 6 years back (in 2005, 21 years age) with persistence of the previous complaints. Examination at that time was significant for Grade-2 soft goitre, depressed nasal bridge, absent axillary and public hair, and bilateral testicular volume of 8 ml each. Biochemical

evaluation revealed severe primary hypothyroidism, a diagnosis which was likely missed all these years [Table 1]. Levothyroxine replacement was started at 50 mcg/day. Patient responded dramatically to treatment, with rapid resolution of all symptoms within months along with a height gain of 28 cm in 6 years (from 105 cm to 133 cm) [Table 1].

He now complained of progressively worsening nausea, vomiting and fatigue for the last 1 year, along with weight loss. Examination was significant for severe short stature (height-133 cm; standard deviation score-7.36), normal blood pressure (90/60 mm Hg), lack of facial hair and signs of masculinization, normal phallus, Tanner-II stage public hair and bilateral testicular volume of 8 ml [Figure 2]. Hormonal evaluation this time was significant for secondary hypocortisolism, low IGF-1 and hypogonadotropic hypogonadism [Table 2]. T1 Weighted (T1W) MRI brain (after 6 years of levothyroxine therapy) revealed an ES with intact posterior pituitary signal [Figure 3].

Hydrocortisone supplementation was started at 15 mg per day. Levothyroxine replacement was continued. Testosterone propionate 20 mg, testosterone phenlypropionate 40 mg

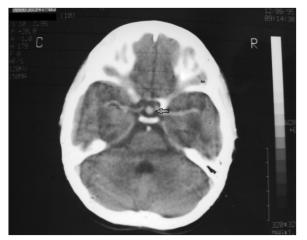

Figure 1: Computerized tomography brain with contrast showing homogenously enhancing mass in the sella suggestive of pituitary hyperplasia (11 years age; 1995)

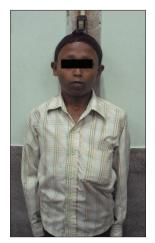

Figure 2: Profile of the patient showing short stature, with pre-pubertal facial features; Stadiometer showing sever short stature (height 133 years at 27 years age)

Table 1: Changes in height, bone age and thyroid function with levothyroxine replacement over 6 years									
Month-year	Chronological age (years)	Height (cm)	Height age# (years)	Height SDS	Bone age (years)	T ₄ (µg/dl)	TSH (mIU/L)	LT₄ dose (µg/day)	
Jan 2005	20.5	105	4.5-5	-12.75	3	1.8	>50	50	
Aug 2006	22	118	6.5-7	-10.25	-	13.9	0.55	125	
Aug 2007	23	124.6	8-8.5	-8.98	12-13	7.18	4.74	150	
Sept 2008	24	128	9	-8.32	-	12.1	0.03	125	
Dec 2009	25	131.4	9.5	-7.67	16-17	11.4	0.15	100	
Mar 2011	27	133	10	-7.36	>18	11.6	1.82	88.5	

*Height Age: Age at which the height corresponds to the 50th percentile on the growth chart (adapted from Aggarwal's growth chart), SDS: standard deviation score, T4: thyroxine, LT4: levothyroxine, TSH: Thyroid stimulating hormone

Table 2: Hormonal analysis showing multiple pituitary hormone deficiency

Parameter	Value
9 am cortisol (μg/dl) (5-25)	4.8
Cortisol: 1 h post 250 μg ACTH iv.(μg/dl) (>20)	11.2
Adrenocorticotrophic hormone (pg/ml) (5-15)	3.2
9 am testosterone (ng/dl) (280-1500)	98
Luteinizing hormone (mIU/mI) (1.14-5.75)	0.01
Follicle stimulating hormone (mIU/mI) (1.37-13.56)	1.5
Insulin like growth factor-1 (ng/ml) (117-329)	65
Prolactin (ng/ml) (2.5-17)	12
Free thyroxine (ng/dl) (0.9-1.92)	1.84
Thyroid stimulating hormone (mIU/L) (0.4-4.8)	0.03

All hormonal assays have been done using chemiluminescence (Immulite-100, SIEMENS, Gwynedd, UK), ACTH: Adrenocorticotrophic hormone

and testosterone isocaprote 40 mg injection (Sustanon-100, Organon, India) was started every 3 weekly. He could not afford growth hormone replacement.

DISCUSSION

The loss of thyroxine feedback inhibition and the subsequent overproduction of thyrotropin-releasing hormone (TRH) in a patient with long-standing primary hypothyroidism results in hyperplasia of the thyrotroph cells and subsequent enlargement of the pituitary gland.^[1] Regression of pituitary enlargement following thyroxine therapy in these patients is the usual phenomenon. Occurrence of ES following treatment of primary hypothyroidism is extremely uncommon and only three cases reported to the best of our knowledge.^[3-5] Panhypopituitarism as a sequel of pituitary hyperplasia secondary to untreated primary hypothyroidism has not been reported to the best of our knowledge.

Our patient likely had primary hypothyroidism since 6 years of age, a diagnosis which was missed until 21 years of age. Pituitary hyperplasia [Figure 1] was a result of this lack of feedback inhibition of TRH mediated TSH release. Treatment of primary hypothyroidism even at 21 years of age leads to significant height improvement (28 cm) [Table 1]. Severely delayed bone age with open epiphyses facilitated this height gain. The protracted phase of untreated hypothyroidism (15 years) may have led to uncontrolled thyrotroph hyperplasia, damaging the adjacent somatotrophs, corticotrophs and gonadotrophs, leading to MPHD and ES.

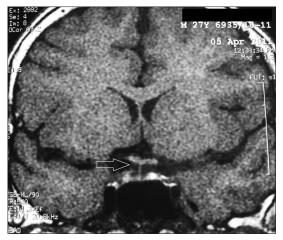

Figure 3: T1W MRI brain (saggital section) showing empty sella (arrow); Coronal section showing ES with stalk visible till the floor of sella (arrow) (27 years age, 2011)

This is perhaps the first report of panhypopituitarism developing in a patient of primary hypothyroidism who had pituitary hyperplasia. Evaluation of anterior pituitary function is advisable in patients of chronic untreated primary hypothyroidism, especially those who have headache or visual disturbances.

REFERENCES

- Melmed S, Kleinberg D, Ho K. Pituitary evaluation and diagnostic evaluation. In: William's Textbook of Endocrinology. 12th ed. Saunders Elsevier; 2011. p. 216.
- Khawaja NM, Taher BM, Barham ME, Naser AA, Hadidy AM, Ahmad AT, *et al.* Pituitary enlargement in patients with primary hypothyroidism. Endocr Pract 2006;12:29-34.
- Jawadi MH, Ballonoff LB, Stears JC, Katz FH. Primary hypothyroidism and pituitary enlargement. Radiological evidence of pituitary regression. Arch Intern Med 1978;138:1555-7.
- Semple CG, Beastall GH, Teasdale G, Thomson JA. Hypothyroidism presenting with hyperprolactinaemia. Br Med J (Clin Res Ed) 1983;286:1200-1.
- Kelestimur F, Selçuklu A, Ozcan N. Empty sella developing during thyroxine therapy in a patient with primary hypothyroidism and hyperprolactinaemia. Postgrad Med J 1992;68:589-91.

Cite this article as: Dutta D, Maisnam I, Ghosh S, Mukhopadhyay P, Mukhopadhyay S, Chowdhury S. Panhypopituitarism with empty sella a sequel of pituitary hyperplasia due to chronic primary hypothyroidism. Indian J Endocr Metab 2012;16:S282-4.

Source of Support: Nil, Conflict of Interest: None declared