Original Paper

The Role Played by Growth Factors TGF-β1, EGF and FGF7 in the Pathogeny of Oral Pseudoepitheliomatous Hyperplasia

Roxana Maria Pascu¹, Ștefania Crăițoiu², Monica Mihaela Crăițoiu¹, Alma Maria Florescu¹, Luminița Dăguci¹, Ileana Cristiana Petcu¹, C.L. Pătru³

¹Dental Prosthetics Department, University of Medicine and Pharmacy of Craiova, Romania ²Histology Department, University of Medicine and Pharmacy of Craiova, Romania ³Obstetrics-Gynecology Department, University of Medicine and Pharmacy of Craiova, Romania

ABSTRACT: Pseudoepitheliomatous hyperplasia is an epithelial proliferation that develops in the dermis or lamina propria. It is a lesion associated to another pathology, which appears as a response to a great variety of infectious, neoplastic, inflammatory or traumatic stimuli. The etiopathogeny of this lesion is not clear yet. Therefore, we performed an immunohistochemical study on a group of 20 cases of pseudoepitheliomatous hyperplasia cases associated with inflammatory and neoplastic conditions, by investigating TGFβ1 (Beta growth and transformation factor), EGF (Epidermal growth Factor), and FGF7 (Fibroblast growth factor) expressions during in its development. The TGF-β1 expression was recorded in all the layers of the oral hyperplastic epithelium, going from the basal to the superficial layers, but with a different immunoreactive pattern, according to the region. Our study showed the absence of EGF immunoexpression in the carcinomatous proliferation areas associated to pseudoepitheliomatous hyperplasia and an almost exclusive presence in the hyperplasia lesions associated with inflammatory conditions (in about 30% of the investigated lesions) of a expression varying from poor to moderate for EGF. According to our investigations, we observed the presence of an immunolabeling for FGF7 in 80% of the investigated cases of pseudoepitheliomatous hyperplasia, a maximum of intensity being observed within the cases associated with inflammatory conditions.

KEYWORDS: pseudoepitheliomatous hyperplasia, immunohistochemistry, TGF-β1, FGF7

Introduction

Pseudoepitheliomatous hyperplasia is a reactive benign lesion characterized by the epithelium hyperplasia as "tongue-like" projections in the dermis or lamina propria, sometimes having a pseudoinvasive aspect lesion [1,2,3]. The was also called pseudocarcinomatous hyperplasia [1,3]. In time, this entity was also reported as: "invasive acanthosis", "verrucous epidermis hyperplasia" and "carcinomatoid hyperplasia".

This lesion develops as a response to a great diversity of infectious, neoplastic, inflammatory or traumatic stimuli [2,3], being associated to different pathologies. Zayour and Lazova (2011) the etiopathogenic conditions grouped associated to pseudoepitheliomatous hyperplasia into 4 large categories: infectious, neoplastic, with chronic irritations and dermatoses inflammations, and various other pathological processes [4].

The association of pseudoepitheliomatous hyperplasia with multiple etiopathogenic conditions suggests the involvement of various intra-cellular signaling within the pathogeny of these lesions, which is why we proposed to investigate the role played by markers TGF β 1 (Beta growth and transformation factor), EGF (Epidermal growth Factor), FGF7 (Fibroblast growth factor) in the development of hyperplasia.

Material and Method

An immunohistochemical study was performed on the material collected from a group of 20 patients, the histopathological samples coming from the cases of the Pathology Department within the Clinical Emergency County Hospital of Craiova, being represented by paraffin blocks from which there were first cut seriate sections for confirming the pathology and then for immunohistochemistry analysis. Tissue samples were taken from the patients admitted to the Oro-Maxillo-Facial Surgery Clinic within the Clinical Emergency County Hospital of Craiova, between 2012 and 2014. Every patient included in the study gave his/her written consent to participate in this study, the whole protocol being subjected to the corresponding ethical procedures. The patients included in the study were aged between 26 and 86 years old, the average age being of 46 years old. The patients were mainly males, the men-women ratio being of 3:1. Topographically, 10 lesions of pseudoepitheliomatous hyperplasia were located in the tongue, 6 in the jugal area and 4 in the gums. 7 lesions were associated with inflammatory conditions, 10 with oral squamous carcinoma and 3 with granular cell tumor.

The immunohistochemical study utilized primary antibodies raised in mouse or rabbit against human epitopes (Table 1). The serial 4μ m-thick sections were subjected to microwaving in citrate buffer for antigen retrieval, endogenous peroxidase inhibition by incubating them for 5 minutes in 3% oxygenated water, and blocking of non-specific antigenbinding sites with skimmed milk. The sections were subsequently incubated with the primary antibody overnight at 4°C, followed by a wash in a Tween-Phosphate buffer solution. The primary antibodies were then amplified with a LSAB (Labelled Streptavidin-Biotin2 System, Dako, Redox, Romania code K0675), and the result of these reactions was visualized with the 3,3'-diaminobenzidine tetrahydrochloride (DAB) chromogene (Dako, 3467).

The images were captured using Nikon Eclipse 55i microscope (Nikon, Apidrag, Bucharest), equipped with a video camera with a 5-megapixel cooling system and the Image-Pro Plus software.

Antibody	Clone/Manufacturer	Dilution	Antigen retrieval	Positive control
TGFβ1	3C11/ Santa Cruz	1:250	Citrate, pH 6	Kidney
	Biotechnology			
EGF	Polyclonal / SDIX	1:100	Citrate, pH 6	Salivary gland
FGF7	Polyclonal / Sigma-Aldrich	1:40	Citrate, pH 6	Appendix

Results

Expression of TGF-β1

In the lesions of pseudoepitheliomatous hyperplasia we observed the existence of two different types of immunoexpression for the TGF-\beta1 factor. Thus, in the spinous layer, from the acanthosis areas, the reaction pattern was a membranous and pericellular, the expression being more important in the superficial layers. In the epithelial elongated growths that descend deeply in the lamina propria, the immunoreaction pattern mainly became a cytoplasmatic one (Fig. 1).

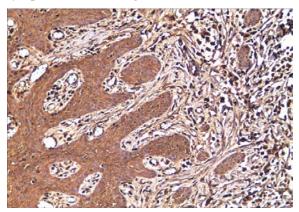

Fig. 1. Pseudoepitheliomatous hyperplasia-positive TGF-β1 reaction with cytoplasmic pattern in the epithelial apexes. IHC-TGF-β1 staining (brown), x100

This type of immunoexpression was present more frequent especially in the cases of pseudoepitheliomatous hyperplasia associated with inflammatory conditions. In these cases, there was also present an intense cytoplasmic expression in the vascular endothelial cells and in the inflammatory cellular elements from the underlying lamina propria of these lesions (Fig. 2).

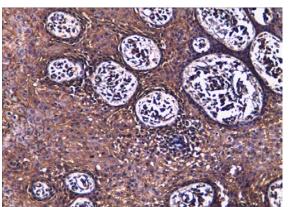

Fig. 2. Pseudoepitheliomatous hyperplasia-positive TGF-β1 reaction in the vascular endothelial cells and inflammatory cellular elements in the underlying lamina propria. IHC-TGF-β1 staining (brown) x100

In the pseudoepitheliomatous hyperplasia lesions associated with oral squamous carcinoma, strictly in the carcinomatous proliferation areas, TGF- β 1 expression was higher than in the hyperplasia lesions. The

expression of carcinomatous cells was a membranary and diffusely cytoplasmic one (Fig. 3), the cytoplasmic positivity being also present in the tumor stromal cells.

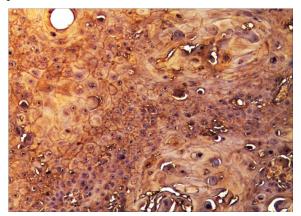

Fig. 3. Pseudoepitheliomatous hyperplasiamembranary and cytoplasmic positive TGF-β1 reaction in the carcinomatous proliferation areas associated with oral squamous carcinoma. IHC-TGF-β1 staining (brown) x100

Expression of EGF

In the immunoreactive cases, the reactions for EGF was present in the spinous layer, commonly in the superficial part of the hyperplastic lesions (Fig. 4) and more rarely in the epithelial cusps and within the lamina propria (Fig. 5). The immunoreaction pattern was a granular cytoplasmic one.

In the cases associated with oral squamous carcinoma we did not observe the presence of the EGF immunoexpression in the carcinomatous proliferation areas. Still, both in the lamina propria from the hyperplasia lesions, as well as in the tumor stroma or in the lamina propria of the lesions associated with inflammatory conditions, we observed a variable expression for EGF in the fibroblasts and in some of the present inflammatory cells.

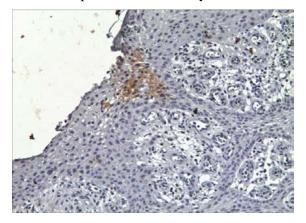

Fig. 4. Pseudoepitheliomatous hyperplasiamoderately positive EGF reaction in the spinous layer of the superficial area of the lesions. IHC-EGF staining (brown) x100

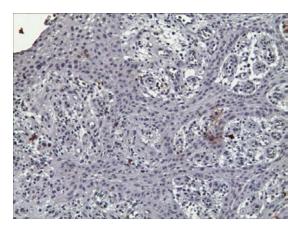

Fig. 5. Pseudoepitheliomatous hyperplasia-poorly positive EGF reaction in the epithelial networks of the sublesional lamina propria. IHC-EGF staining (brown) x100

Expression of FGF7

We observed the presence of immunolabeling for the FGF7 growth factor in the areas of pseudoepitheliomatous hyperplasia (80% of the lesions).

The most intense immunoexpression was observed in the spinous layer, namely in the lower and upper layers of the spinous layer, especially the superficial layer (Fig. 6).

In the lower layers, the expression was much more prominent in the acanthosis areas. The immunoexpression pattern was mainly a membranous and nuclear one. The nuclear expression was present in almost the entire thickness of the lesion epithelium, except for the basal and parabasal layer.

The immunoexpression was also evident in the sublesional lamina propria, namely at cytoplasmic level in the fibroblasts, vascular endothelial cells and some of the inflammatory cells present at this level (Fig. 7).

In the cases associated with oral squamous carcinoma, the FGF7 expression was also observed in the carcinomatous proliferation areas, still with a much lower intensity than in the pseudoepitheliomatous hyperplasia areas (Fig. 8).

The reaction pattern was a mainly membranous one. Still, an expression comparable with the one from the hyperplastic lesions was observed in the tumor stroma of fibroblasts, macrophages and endothelial cells of the tumor vessels.

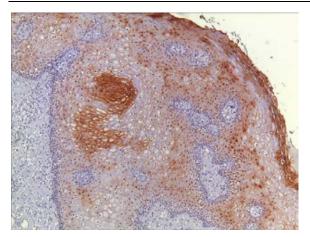

Fig. 6. Pseudoepitheliomatous hyperplasia-intensely positive FGF7 reaction in the cells of the spinous and superficial layer. IHC-FGF7 staining (brown) x40

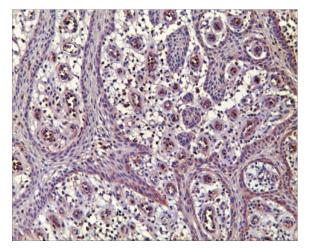

Fig. 7. Pseudoepitheliomatous hyperplasia-positive FGF7 reaction in the fibroblasts, vascular endothelial cells and some of the inflammatory cells in the sublesional lamina propria. IHC-FGF7 staining (brown) x100

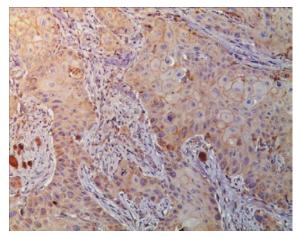

Fig. 8 Pseudoepitheliomatous hyperplasia associated with oral squamous carcinoma-cytoplasmic positive FGF7 reaction in the tumor stromal fibroblasts and macrophages, and a poor membranary reaction in the carcinomatous cells. IHC-FGF7 staining (brown) x100

Discussion

Not until now there were clarified the etiopathogeny and molecular mechanisms on which pseudoepitheliomatous hyperplasia etiopathogeny is based.

Grunwald and colleagues were among the first to suggest that the lesion may develop from the skin appendix, more exactly from the follicular infundiblum and eccrine glands [1]. The problem of the glandular or follicular origin seems to have been clarified a lot later by Hanly and colleagues, who showed the glandular origin of the hyperplastic lesion, as in the mucous surfaces such lesions develop in the areas rich in minor salivary glands, and, as a consequence, at skin level, this lesion would develop from the eccrine glands [5]. Still, Tuttle and colleagues described 25 cases of basocellular carcinoma with infiltrative and morpheaform variants associated with pseudoepitheliomatous hyperplasias that presented a differentiation pattern of the follicular type [6]. The authors concluded that skin pseudoepitheliomatous hyperplasia could have its origin both at skin level and in skin appendices.

The association of pseudoepitheliomatous hyperplasia with a variety of etiopathogenic conditions suggests the involvement of various ways of intracellular signaling in the pathogeny of these lesions [7]. Thus, a series of studies suggested the intervention of some growth factors in the etiopathogeny of these lesions, namely of EGF and of TGFa (Alpha Transformation and Growth Factor) [8,9,10]. Other authors suggested the intervention of the TNF- α factor and of interferon- γ in the genesis of hyperplastic lesions associated with skin leishmaniosis, taking into consideration their sub-expression in the papillary dermis underlying to hyperplastic lesions [11].

Expression of TGF-β1 in oral pseudoepitheliomatous hyperplasia

TGF β and the TGF β -similar molecules are members of a large super family of over 40 secreted cytokines, including, alongside TGF β , the bony morphogenic proteins (BMPs), activin, nodal, lefty, myostatin, the antimulerian hormone and the growth differentiation factors (GDFs) [12]. These cytokines control numerous biological functions, among which: proliferation, apoptosis, embryo development, stem cell survival, cellular differentiation, migration cellular and immune system regulation [13,14]. TGF- β is found as 3 isoforms called TGF-\u00b31, TGF-\u00b32 and TGF-\u00b33, scattered ubicuitary and that may influence most of the juman tissue types.

Strictly regarding the localization in the head and neck, Lu and colleagues showed a super expression of TGF- β 1 factor in squamous carcinomas of the head and neck and in their adjacent tissues, in comparison to the level of its expression in the normal tissues at this level [15].

In the normal oral epithelium, almost similar to our results, Karatsaidis and colleagues found a expression for the active form of the TGF- β 1 factor only in the granular layer and the upper layers of the spinous layer, the maximum of intensity being recorded in the upper part of the spinous layer [16].

In the study performed by us, the TGF- β 1 expression was recorded in all the layers of the hyperplastic oral epithelium, going from the basal one until the superficial layers, still with a different immunoreactive pattern according to the region involved. Thus, in the spinous and superficial layers, the expression was a membranous and pericellular one, the maximum of expression being recorded at this level. In the basal and parabasal layers, the membranous expression was lower and a diffuse cytoplasmic expression was also present. The latter pattern was more highlighted in the elongation areas of the epithelial apexes. Moreover, the maximum of expression was observed in the cases of pseudoepitheliomatous hyperplasia associated with inflammatory conditions, the cytoplasmic expression for TGF-B1 being present in these cases also in the vascular endothelial cells and the inflammatory cellular elements of the underlying lamina propria.

Expression of EGF in oral pseudoepitheliomatous hyperplasia

EGF is the main representative of the growth factor family derived from the epidermis, also including the EGF-similar growth factor that binds heparin (HB-EGF), TGF- α , amphiregulin, epiregulin, epigenin, betacellulin, neuregulin-1,2,3 and 4 (NRG1,2,3 and 4) [17]. EGF is a low molecular weight polypeptide that was purified for the first time in the mouse submandibular gland and plays major parts in the proliferation, differentiation and survival of cells [18].

A series of studies showed that EGF modulate the growth and differentiation of various cancer cells, as well as of normal epithelial cells [19,20].

In the study performed by Christensen, there was highlighted the presence of an immunoexpression for the growth factors EGF and TGF- α in the normal oral mucosa adjacent to oral squamous carcinomas from 55 patients, especially in the cellular layers above the basal layer [21]. In the study performed by Kannan and colleagues, there was shown that the EGF immunoexpression in the oral mucosa was significantly correlated with tumor progression [22].

Shirasuna observed a poor expression and even it absence for the EGF factor, both in the normal oral epithelial mucosa and in the epithelium from the leukoplasia areas or of the squamous carcinomatous proliferation areas. Still, the expression was present as a line in the subepithelial lamina propria, the reaction intensity growing together with the increase of the malignity degree, the maximum of expression being recorded in the stroma of invasive squamous carcinomas [23].

Somehow similar to these results, our study absence of showed the the EGF immunoexpression in the carcinomatous proliferation areas, in those cases associated with pseudoepitheliomatous hyperplasia. Still, we highlighted the almost exclusive presence in the hyperplastic lesions associated with inflammatory conditions (in about 30% of the investigated lesions) of a reactivity varying from poor to moderate for EGF, with a cytoplasmic pattern, granular in the spinous layer cells and most highlighted in the superficial region of hyperplastic lesions.

Expression of FGF7 in oral pseudoepitheliomatous hyperplasia

FGF7 is one of the 22 members of the polypeptidic growth factors FGF, factors involved in the regulation of the cellular proliferation, migration and differentiation during the vertebrate development, as well as in the homeostasis regulation, of the aggression response and the recovery of the tissues in adult animals [24]. Also known as the keratinocyte growth factor (KGF), it is released by the mesenchymal cells [25].

A series of *in vitro* and *in vivo* studies showed that the FGF7 factor has cytoprotective and regenerative effects over the epithelial tissues exposed to a great variety of toxic substances [26,27,28,29].

FGF7 proved to have mytogenic effects for numerous epithelial cell populations [30,31,32,33]. Moreover, this growth factor increases the migration of normal keratinocytes [34], most probably in association with the lesion healing response [35].

Strictly at oral level, there was proven that the oral fibroblasts are responsible for the FGF7 synthesis [36] and it was suggested that these would be much more potent in the synthesis of this growth factor in comparison to their correspondents at skin level [37]. In an experiment about the effects of fibroblasts and the FGF7 factor over the morphogenesis of reconstructed human oral epithelium, there was proven that the fibroblasts determined the thickness growth of the entire epithelium and the increase of the proliferation rate of basal cells, their presence deeply influencing the epithelial differentiation pattern, and it induced a commutation of the cell death pattern from the spontaneous one that takes place mainly in the basal layer to the one secondarily induced to the terminal differentiation in the superbasal layer [38].

According to our investigations, we observed the presence of an immunolabeling for FGF7 in 80% investigated of the cases of pseudoepitheliomatous hyperplasia, the maximum of intensity being observed in the cases associated with inflammatory conditions. In the pseudoepitheliomatous hyperplasia areas, the pattern of immunoexpression was a mainly membranous and nuclear one in the acanthosis and dyskeratosis areas, and also in the superficial parakeratosis layers, while in the epithelial apexes, the expression pattern was a mainly cytoplasmic one in the basal layer cells. The immunoexpression was also highlighted in the lamina propria, especially in the cases associated with inflammatory conditions, the cytoplasmic expression being highlighted in the fibroblasts, blood endothelial cells and some of the inflammatory cells. The immunolabeling intensity was higher in the hyperplasia lesions, comparison to the expression in the in proliferative carcinomatous islands, where the immunoreaction pattern mainly was а membranary one.

Conclusions

Our study highlighted different expressions for the studied growth factors. While the low EGF expression proves its limited involvement, the presence of and extended expression for TGF- β 1 and FGF7 proves a clear involvement in the pathogeny of oral pseudoepitheliomatous hyperplasia.

The existence of certain intense reactions for the studied growth factors (TGF- β 1, EGF and FGF7) in the sublesional lamina propria, the expression being more intense especially in the areas where the epithelial apexes deeply descend into the lamina propria, and especially in those cases associated with inflammatory etiopathogenuc conditions, suggests the presence of some epithelial-mesenchymal intricate mechanisms in the genesis of such lesions.

References

- 1. Grunwald MH, Lee JY, Ackerman AB. Pseudocarcinomatous hyperplasia, Am J Dermatopathol; 1988; 10(2):95-103.
- 2. Ju DM. Pseudoepitheliomatous hyperplasia of the skin, Dermatol Int; 1967; 6(2):82-92.
- 3. Zarovnaya E, Black C. Distinguishing Pseudoepitheliomatous Hyperplasia From Squamous Cell Carcinoma in Mucosal Biopsy Specimens From the Head and Neck, Arch Pathol Lab Med; 2005; 129(8):1032-1036.
- 4. Zayour M, Lazova R. Pseudoepitheliomatous hyperplasia: a review, Am J Dermatopathol; 2011; 33(2):112-122.
- 5. Hanly AJ, Jorda M, Elgart GW. Cutaneous malignant melanoma associated with extensive pseudoepitheliomatous hyperplasia. Report of a case and discussion of the origin of pseudoepitheliomatous hyperplasia, J Cutan Pathol; 2000; 27(3):153-156.
- 6. Tuttle MS, Rosenberg AS, Winfield HL, Somach SC. Pseudocarcinomatous hyperplasia with follicular differentiation overlying basal cell carcinoma, Am J Dermatopathol; 2009; 31(6):557-560.
- El-Khoury J, Kibbi AG, Abbas O. Mucocutaneous pseudoepitheliomatous hyperplasia: a review, Am J Dermatopathol; 2012; 34(2):165-175.
- Mott RT, Rosenberg A, Livingston S, Morgan MB. Melanoma associated with pseudoepitheliomatous hyperplasia: a case series and investigation into the role of epidermal growth factor receptor, J Cutan Pathol; 2002; 29(8):490-497.
- Barkan GA, Paulino AF. Are epidermal growth factor and transforming growth factor responsible for pseudoepitheliomatous hyperplasia associated with granular cell tumors?, Ann Diagn Pathol; 2003; 7(2):73-77.
- Courville P, Wechsler J, Thomine E, Vergier B, Fonck Y, Souteyrand P, Beylot-Barry M, Bagot M, Joly P. Pseudoepitheliomatous hyperplasia in cutaneous T-cell lymphoma. A clinical, histopathological and immunohistochemical study with particular interest in epithelial growth factor expression. The French Study Group on Cutaneous Lymphoma. Br J Dermatol; 1999; 140(3):421-426.
- 11. Akilov OE, Donovan MJ, Stepinac T, Carter CR, Whitcomb JP, Hasan T, McDowell MA. T helper type 1 cytokines and keratinocyte growth factor play a critical role in pseudoepitheliomatous hyperplasia initiation during cutaneous leishmaniasis, Arch Dermatol Res; 2007; 299(7):315-325.
- 12. Papageorgis P. TGFβ Signaling in Tumor Initiation, Epithelial-to-Mesenchymal Transition, and Metastasis, J Oncol; 2015; 2015:587193.
- 13. Derynck R, Akhurst RJ. Differentiation plasticity regulated by TGF-beta family proteins in development and disease, Nat Cell Biol; 2007; 9(9):1000-1004.

- 14. Wakefield LM, Hill CS. Beyond TGFβ: roles of other TGFβ superfamily members in cancer, Nat Rev Cancer; 2013; 13(5):328-341.
- 15. Lu SL, Reh D, Li AG, Woods J, Corless CL, Kulesz-Martin M, Wang XJ. Overexpression of transforming growth factor beta1 in head and neck epithelia results in inflammation, angiogenesis, and epithelial hyperproliferation, Cancer Res; 2004; 64(13):4405-4410.
- Karatsaidis A, Schreurs O, Axéll T, Helgeland K, Schenck K. Inhibition of the transforming growth factor-beta/Smad signaling pathway in the epithelium of oral lichen, J Invest Dermatol; 2003; 121(6):1283-1290.
- 17. Dreux AC, Lamb DJ, Modjtahedi H, Ferns GA. The epidermal growth factor receptors and their family of ligands: their putative role in atherogenesis, Atherosclerosis; 2006; 186(1):38-53.
- Herbst RS. Review of epidermal growth factor receptor biology, Int J Radiat Oncol Biol Phys; 2004; 59(2 Suppl):21-26.
- 19. Balicki R, Grabowska SZ, Citko A. Salivary epidermal growth factor in oral cavity cancer, Oral Oncol; 2005; 41(1):48-55.
- 20. Harari PM, Allen GW, Bonner JA. Biology of interactions: antiepidermal growth factor receptor agents, J Clin Oncol; 2007; 25(26):4057-4065.
- 21. Christensen ME. The EGF receptor system in head and neck carcinomas and normal tissues. Immunohistochemical and quantitative studies, Dan Med Bull; 1998; 45(2):121-134.
- 22. Kannan S, Chandran GJ, Balaram P, Chidambaram S, Nair MK. Potential biological markers for the staging of tumor progression in oral mucosa: a multivariate analysis, Int J Biol Markers; 1996; 11(2):67-76.
- 23. Shirasuna K, Hayashido Y, Sugiyama M, Yoshioka H, Matsuya T. Immunohistochemical localization of epidermal growth factor (EGF) and EGF receptor in human oral mucosa and its malignancy, Virchows Arch A Pathol Anat Histopathol; 1991; 418(4):349-353.
- 24. Ornitz DM, Itoh N. Fibroblast growth factors, Genome Biol; 2001; 2(3):REVIEWS3005.
- 25. Finch PW, Rubin JS, Miki T, Ron D, Aaronson SA. Human KGF is FGF-related with properties of a paracrine effector of epithelial cell growth, Science; 1989; 245(4919):752-755.
- 26. Barazzone C, Donati YR, Rochat AF, Vesin C, Kan CD, Pache JC, Piguet PF. Keratinocyte growth factor protects alveolar epithelium and endothelium from oxygen-induced injury in mice, Am J Pathol; 1999; 154(5):1479-1487.

- 27. Farrell CL, Rex KL, Kaufman SA, Dipalma CR, Chen JN, Scully S, Lacey DL. Effects of keratinocyte growth factor in the squamous epithelium of the upper aerodigestive tract of normal and irradiated mice, Int J Radiat Biol; 1999; 75(5):609-620.
- Panos RJ, Bak PM, Simonet WS, Rubin JS, Smith LJ. Intratracheal instillation of keratinocyte growth factor decreases hyperoxia-induced mortality in rats, J Clin Invest; 1995; 96(4):2026-2033.
- 29. Ulich TR, Whitcomb L, Tang W, O'Conner Tressel P, Tarpley J, Yi ES, Lacey D. Keratinocyte growth factor ameliorates cyclophosphamide-induced ulcerative hemorrhagic cystitis, Cancer Res; 1997; 57(3):472-475.
- 30. Finch PW, Rubin JS. Keratinocyte growth factor/fibroblast growth factor 7, a homeostatic factor with therapeutic potential for epithelial protection and repair, Adv Cancer Res; 2004; 91:69-136.
- 31. Housley RM, Morris CF, Boyle W, Ring B, Biltz R, Tarpley JE, Aukerman SL, Devine PL, Whitehead RH, Pierce GF. Keratinocyte growth factor induces proliferation of hepatocytes and epithelial cells throughout the rat gastrointestinal tract, J Clin Invest; 1994; 94(5):1764-1777.
- 32. Ulich TR, Yi ES, Longmuir K, Yin S, Biltz R, Morris CF, Housley RM, Pierce GF. Keratinocyte growth factor is a growth factor for type II pneumocytes in vivo, J Clin Invest; 1994; 93(3):1298-1306.
- 33. 33. S, Housley RM, Danilenko DM, Benson W, Cohen AM, Pierce GF, et al. Keratinocyte growth factor causes proliferation of urothelium in vivo, J Urol; 1995; 154(4):1566-1570.
- 34. Putnins EE, Firth JD, Lohachitranont A, Uitto VJ, Larjava H. Keratinocyte growth factor (KGF) promotes keratinocyte cell attachment and migration on collagen and fibronectin, Cell Adhes Commun; 1999; 7(3):211-221.
- 35. Marchese C, Chedid M, Dirsch OR, Csaky KG, Santanelli F, Latini C, LaRochelle WJ, Torrisi MR, Aaronson SA. Modulation of keratinocyte growth factor and its receptor in reepithelializing human skin, J Exp Med; 1995; 182(5):1369-1376.
- 36. Sanale AR, Firth JD, Uitto VJ, Putnins EE. Keratinocyte growth factor (KGF)-1 and -2 protein and gene expression in human gingival fibroblasts, J Periodontal Res; 2002; 37(1):66-74.
- 37. Grøn B, Stoltze K, Andersson A, Dabelsteen E. Oral fibroblasts produce more HGF and KGF than skin fibroblasts in response to co-culture with keratinocytes, APMIS; 2002; 110(12):892-898.
- Costea DE, Loro LL, Dimba EA, Vintermyr OK, Johannessen AC. Crucial effects of fibroblasts and keratinocyte growth factor on morphogenesis of reconstituted human oral epithelium, J Invest Dermatol; 2003; 121(6):1479-1486.

Corresponding Author: Pascu Roxana Maria, Department of Prosthetic Dentistry, Faculty of Dental Medicine, University of Medicine and Pharmacy of Craiova, 2 Petru Rareş Street, 200349 Craiova, Romania, e-mail: pascuroxana81@yahoo.com