

Case report

Spontaneous hemorrhagic strokes during pregnancy: case report and review of the literature

Meriem Laadioui^{1,&}, Wail Bouzoubaa¹, Sofia Jayi¹, Fatima Zohra Fdili¹, Hakima Bouguern¹, Hikmat Chaara¹, My Abdelilah Melhouf¹

¹Sidi Mohammed Ben Abdellah University, Department of Gynecology and Obstetrics, University Hospital of Fez, Morocco

[&]Corresponding author: Meriem Laadioui, Sidi Mohammed Ben Abdellah University, Department of Gynecology and Obstetrics, University Hospital of Fez, Morocco

Key words: Hemorrhagic stroke, Pregnancy, Post partum, Brain scan

Received: 16/09/2014 - Accepted: 30/09/2014 - Published: 11/12/2014

Abstract

Hemorrhagic stroke is responsible for significant morbidity and mortality. Postpartum and pregnancy are risk period. Only urgent care in intensive care units may improve prognosis. We report the case of 22 years old's Morrocan, who presented to our department with an intense headache headset followed a few hours later by consciousness disorder. Clinical examination at admission has objectified a woman obsessed with a GCS 13, normotensive, the labstix is negative. A brain scan was performed showing left temporal intra parenchymal hematoma with ventricular flooding and subfalcine herniation. An external ventricular shunt was made. The patient was extubated on day 2 of hospitalization, with progressive neurological improvement. Concerning obstetrical care, the pregnancy has evolved harmoniously without any growth retardation or other abnormalities, with full-term vaginal delivery of a healthy 3kg200 baby. although Hemorrhagic stroke during pregnancy is rare, the prognosis is reserved. An adequate care in intensive care unit is required.

Pan African Medical Journal. 2014; 19:372 doi:10.11604/pamj.2014.19.372.5422

This article is available online at: http://www.panafrican-med-journal.com/content/article/19/372/full/

© Meriem Laadioui et al. The Pan African Medical Journal - ISSN 1937-8688. This is an Open Access article distributed under the terms of the Creative Commons Attribution License (http://creativecommons.org/licenses/by/2.0), which permits unrestricted use, distribution, and reproduction in any medium, provided the original work is properly cited.



Introduction

Although rare during pregnancy, the hemorrhagic strokes are responsible for significant maternal mortality. These accidents usually occur in the last days of pregnancy and the first few weeks postpartum. The etiological investigation must be as rigorous as outside the pregnancy period, only a rational diagnostic approach can provide an appropriate therapeutic management. Pregnancy does not contraindicate complementary examinations, including those using X-rays if they are deemed necessary. Further studies are needed to specify the cerebrovascular risk for a woman who had a stroke associated with pregnancy or postpartum.

Patient and observation

Mrs. N. T parturient aged 22, without any significant medical history, namely no hypertension or smoking, second pregnancy, having a living 8 months child, the current pregnancy is estimated at 7 months, unmonitored, normal, the day of her admission, the patient had sudden intense headache headset followed a few hours later by consciousness disorder. Clinical examination at admission has objectified a woman obsessed with a GCS 13, normotensive, the labstix is negative, obstetrical examination revealed a uterine height corresponding to gestational age, and BCFs are present and regular contractions bleeding. without uterine or Given symptomatology, laboratory tests including preeclampsia were requested, whose results were normal, a brain scan was performed showing left temporal intra parenchymal hematoma with ventricular flooding and subfalcine herniation (Figure 1). Given this table, the surgical indication of an external ventricular shunt was present. The patient was transferred to intensive care; she was put under antiepileptic treatment. During her stay, she received an angio-MRI which has not objectified arterio-venous malformation. The follow up scanner done 48h after admission revealed that the hematoma was in resorption with regression of the ventricular flooding. The patient was extubated on day 2 of hospitalization, with progressive neurological improvement. Concerning obstetrical care, the pregnancy has evolved harmoniously without any growth retardation or other abnormalities, with full-term vaginal delivery of a healthy 3 kg 200 baby.

Discussion

Stroke during pregnancy is a rare event (23/474 women of childbearing age). Strokes represent 4 to 11% of the causes of maternal deaths. Sudden onset of this disease is a therapeutic emergency, only early care within a specialized care unit helps to reduce the morbidity and mortality. It is secondary to intraparenchymal rupture of an intracranial vessel causing hematoma to be responsible for brain lesions that are explained by arterial ischemia or compressive failure of blood supply artery broken with release of molecules nerve [1]. It is usually an intracerebral hematoma, subarachnoid hemorrhage or cerebral subarachnoid hemorrhage [2]. Currently, it is difficult to relate the effects of pregnancy and postpartum to a stroke occurrence, however it seems that the post partum and pregnancy are risk periods. According to Kittner and all, the ischemic and hemorrhagic stroke is more likely to occur during the puerperal period and not the pregnancy [3, 4]. Hypertension is a major risk factor for stroke during pregnancy and the postpartum period, in fact, 44% of HIP pregnancy and postpartum are associated with preeclampsia and eclampsia syndrome. [5] The vascular risk factors of stroke among

young people, especially smoking and obesity are often found [6]. However, none of the above mentioned factors have been found in the case of our patient, which allows us to think that the physiological changes associated with pregnancy may increase the risk of hemorrhagic stroke, namely the one secondary to rupture of an arterial aneurysm or arterio-venous malformation. The diagnosis of stroke is based on a brain scan without injection of contrast medium, which allows the diagnosis of a cerebral hematoma or cerebral hemorrhage in the acute phase [7]. This examination is not counter-indicated in gravid-postpartum state because the radiation doses of a brain scan are well below the threshold of risk of fetal exposure [8]. Although MRI is the chosen modality of medical imaging explorations in the case of pregnant women, its safety in the first quarter is not currently demonstrated. This examination remains of interest to research as a possible cause (dissection, atheroma) [8]. The therapeutic care of hemorrhagic stroke occurring during pregnancy or postpartum should be identical to that conducted outside these periods, particularly regarding symptomatic and preventive measures. Emphasis should be on the control of blood pressure and the research and correction of causative factors. It is mainly to find out intracerebral vascular malformation, which may require urgent surgical care [5]. The maintenance of pregnancy is often compromised in the most serious cases, requiring admission to ICU or neurosurgical intervention to evacuate the hematoma or exclude a vascular malformation cases

Whether it is the case of a hemorrhagic brain strokes or medullar ones, where there is a serious array of intracranial pressure or compression of the spinal cord, cesarean section is mandatory in late pregnancy before any necessary urgent neurosurgical treatment [9]. When a vascular malformation or aneurysm arterio-venous malformation type is diagnosed, the decision must be involving multidisciplinary neurologists, anesthesiologists, neurosurgeons and neuro-radiologists. The choice will be between endovascular treatment and first neurosurgical lesion [2]. In the case of our patient, the stroke occurred in the 7th month of pregnancy; our attitude was conservative after consultation with the resuscitators. In the absence of obvious etiology of stroke and the favorable evolution, vaginal delivery is accepted. Fetal morbidity seems to be more associated with the occurrence of gestational intra-parenchymal hemorrhage, particularly due to the induced prematurity it generates. However, there is no data in the literature that allow us to confirm this observation [5]. A study conducted by Aya and all has revealed 4 neonatal deaths in 23 pregnancies including 2 related to maternal mortality, 2 related to abortion. The prognosis of hemorrhagic strokes occurring during pregnancy or postpartum seems to be more severe than ischemic strokes. Only an adequate care in intensive care environment can ensure a better prognosis.

Conclusion

Hemorrhagic stroke is a therapeutic emergency. During pregnancy the maternal and fetal prognosis are involved. The multidisciplinary management allows you to find the best compromise between the requirements imposed by the state of the mother and those related to the presence of fetus.

Competing interests

The authors declare no competing interests

Authors' contributions

ML was the principal author and major contributor in writing the manuscript. WB reviewed the literature. SJ, FZF, HB, HC analyzed and interpreted the data from our patient. MAM corrected the manuscript. All authors read and approved the final version of the manuscript.

Figure

Figure 1: temporal intra parenchymal hematoma with ventricular flooding and subfalcine herniation

References

- Leys D, Lucas L. Pathologie vasculaire cérébrale de la grossesse et du post partum. EMC neurologie. 2006 ; 6 (17) : P 3-8. PubMed | Google Scholar
- Dias M, Sekhar L. Intracranial hemorrhage from aneuvrysm and art ériovenous malformations during pregnancy and the puerperuim. Neurosurgery. 1990 Dec; 27(6):855-65. PubMed | Google Scholar

- Moatti Z, Gupta M, Yadava R, Thamban S. A review of stroke and pregnancy: incidence, management and prevention. Eur J Obstet Gynecol Reprod Biol. 2014 Jul 29; 181C:20-27.
 PubMed | Google Scholar
- Tanguay JJ, Allegretti PJ. Postpartum intracranial hemorrage disguised as preeclampsia. Am J Emerg Med. 2008 Feb; 26(2):24. PubMed | Google Scholar
- Da Silva E, Simon O. Accidents vasculaires cérébraux, grossesse et post-partum. La revue sage femme. 2006; 5(1): 7-17. PubMed | Google Scholar
- Lee S, Shafe AC, Cowie MR. UK stroke incidence, mortality and cardiovascular risk management 1999-2008: time-trend analysis from the General Practice Research Database. BMJ Open. 2011 Jan 1; 1(2):e000269. PubMed | Google Scholar
- Sibai B, Coappage K. Diagnosis and management of women with stroke during pregnancy/postpartum. Clin Perinatol. 2004 Dec; 31(4):853-68. PubMed | Google Scholar
- Turan T, Barney J, Stern. Strok in pregnancy. Neurol Clin. 2004 Nov; 22(4):821-40. PubMed | Google Scholar
- Wang ZL, Bai HX, Yang L. Spontaneous spinal epidural hematoma during pregnancy: case report and literature review. Neurol India. 2013 Jul-Aug; 61(4):436-7. PubMed | Google Scholar

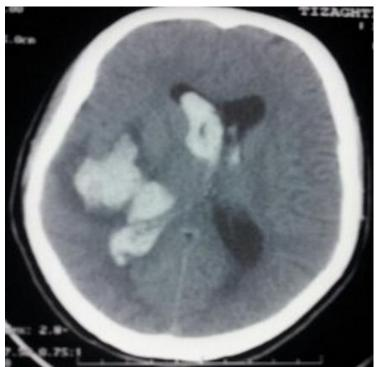

Figure 1: temporal intra parenchymal hematoma with ventricular flooding and subfalcine herniation