

Wolf–Hirschhorn syndrome: A case demonstrated by a cytogenetic study

Yamini S. Pokale, Ajinkya M. Jadhav, Ushang Kate

Department of Cytogenetic, PreventiNe Life Care, 2nd Floor, RPT House, Plot No.6, Sector 24, Turbhe, Navi Mumbai-400705, India

We present a case with a 4p terminal deletion, evidenced in GTG-banded chromosome study. Phenotypic signs described in the classical Wolf–Hirschhorn syndrome were found on clinical examination of our patient.

Key words: Chromosomes, chromosome deletion, karyotyping, 4p, micrognathia, Wolf–Hirschhorn syndrome

Introduction

The Wolf–Hirschhorn syndrome (WHS) is a rare chromosomal disorder associated with a partial deletion of the short arm of chromosome 4. The syndrome is named after K. Hirschhorn and German U. Wolf who independently found the 4p-chromosome abnormality in the 1960s^[1] and was first independently published in 1965 by Wolf *et al.* and Hirschhorn *et al.*^[2]

Wolf–Hirschhorn syndrome is a condition that affects many parts of the body. The major features of this disorder include a characteristic facial appearance such as a high forehead, highly arched eyebrows, epicanthal folds, fish-like mouth, low set ears, micrognathia, delayed growth and delayed developmental milestones, intellectual disability and seizures. It is characterized by congenital hypotonia, low birth weight, dental problems

including missing teeth, and cleft lip or cleft palate.^[3]

Case Report

The proband was the third child of non-consanguineous parents. The proband was born at term by normal delivery. He did not cry immediately after birth. Unfortunately proband died after 3 days of birth. He presented with distinctive facial features: he had low set ears, cleft palate (an opening in the roof of the mouth), and micrognathia (a small chin). Genitalia was observed male, but the infant had un-descended testes with no regular or well-developed scrotal sac. Examination shows foot deformity.^[4,5]

Ultrasound examination of abdomen was reported to show a small kidney measuring 2 × 2 cm. According to Ballard gestational score, he corresponds to 32 weeks of gestation.

Cytogenetic analysis from peripheral blood lymphocyte culture showed the proband having a terminal deletion of chromosome 4 at p14 region large enough to be detected using standard GTG-banding method. The karyotype revealed 46,XY,del(4)(p14)] [Figure 1].

Discussion

Wolf–Hirschhorn syndrome is a malformation syndrome associated with a terminal deletion of chromosome 4. This chromosomal change is also reported as 4p-. The size of the deletion varies among affected individuals; studies suggest that larger deletions

Access this article online	
Quick Response Code:	Website: www.ijhg.com
	DOI: 10.4103/0971-6866.96677

Address for correspondence: Ms. Yamini S. Pokale, PreventiNe Life Care, RPT House, 2nd Floor, Turbhe, Navi Mumbai – 400 705, India.
E-mail: yamini.pd@gmail.com



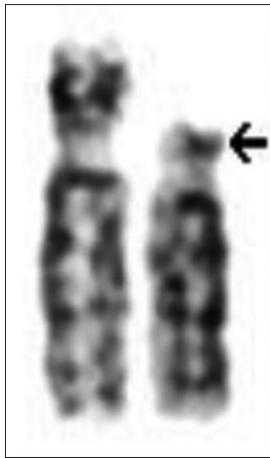

Figure 1: Partial karyotype of the proband- 46,XY,del(4)(p14)

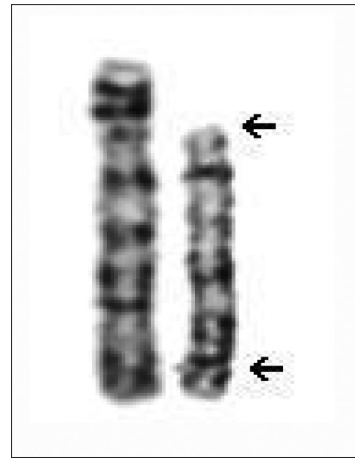

Figure 2: Partial karyotype of proband's mother- 46,XX,inv(4)(p14;q35)

tend to result in more severe intellectual disability and physical abnormalities than smaller deletions.

WHS is a contiguous gene syndrome, in which the phenotype depends on the deletion of several different genes present in the homologous chromosome regions. Conventional G-banded cytogenetic studies detect a deletion in the distal portion of the short arm of one chromosome 4 involving band 4p14 in approximately 50%–60% of individuals with WHS.^[6]

The prevalence of WHS is estimated at approximately 1:50,000 births. Wolf–Hirschhorn syndrome is more common in females than in males, with a male-to-female ratio of 1:2.^[2] Usually, the condition is detected in the newborn period because of dysmorphic features.

The proband having a terminal 4p deletion large enough to be detected using standard GTG- banding method.

Cytogenetic investigation of both the parents was done. Paternal karyotype was normal but maternal karyotype was found to be abnormal 46,XX,inv(4)(p14;q35) [Figure 2].

Structural chromosomal rearrangements can have various reproductive outcomes ranging from infertility to a fetus with a normal karyotype or a fetus with unbalanced chromosomal rearrangements resulting in monosomy or trisomy of the these chromosomes or fetus can also inherit the apparently balanced rearranged chromosome of mother.^[6] Structural chromosomal aberrations can lead to a wide variety of serious clinical manifestations, including mental retardation (MR) and congenital malformations.

Chromosomal microarray technology as well as FISH (Fluorescence *in situ* hybridization) and/or G-banded cytogenetic studies may be necessary for complete characterization of the chromosome rearrangement associated with WHS.^[6] The genetic counseling, prenatal diagnosis can be offered to determine the chromosomal status of subsequent pregnancies along with monitoring for fetal anomaly scan in all viable future pregnancy.

References

1. Engbers H, van der Smagt JJ, van't Slot R, Vermeesch JR, Hochstenbach R, Poot M. Wolf- Hirschhorn syndrome facial dysmorphic features in a patient with a terminal4p16.3 deletion telomeric to the WHSCR and WHSCR2 region. *Eur J Hum Genet* 2009;17: 129-32.
2. Coles K, Mackenzie M, Crolla J, Harvey J, Starr J, Howard F, *et al*. A complex rearrangement associated with sex reversal and the Wolf- Hirschhorn syndrome: A cytogenetic and molecular study. *J Med Genet* 1992;29:400-6.
3. Available from: <https://www.ncbi.nlm.nih.gov/bookshelf/br.fcgi?book=gene&part=whs>. [Last accessed on 2010 Oct 25].
4. Aslan H, Karaca N, Basaran S, Ermis H, Ceylan Y. Prenatal diagnosis of Wolf- Hirschhorn syndrome (4p-) in association with congenital hypospadias and foot deformity. *BMC Pregnancy Childbirth* 2003;3:1.
5. Available from: <https://www.medterms.com/script/main/art.asp?articlekey=9086>. [Last accessed on 2010 Oct 25].
6. Wiczorek D. Wolf-Hirschhorn syndrome. *Orphanet encyclopedia*. September 2003. Available from: http://www.orpha.net/data/patho/GB/uk-W_HS.pdf. [Last accessed on 2010 Oct 25].

Cite this article as: Pokale YS, Jadhav AM, Kate U. Wolf-Hirschhorn syndrome: A case demonstrated by a cytogenetic study. *Indian J Hum Genet* 2012;18:117-8.

Source of Support: Nil, **Conflict of Interest:** None declared.