DOI: 10.1111/echo.14814

# Cardiac involvement in a pediatric patient with COVID-19: Looking beyond the nonspecific global cardiac injury

Suneet Bhansali MD<sup>1</sup> | Prashant Minocha MD<sup>1</sup> | Colin Phoon MPhil, MD<sup>1</sup> | Gillian Henry MD<sup>1</sup> | Sujata Chakravarti MD<sup>1</sup> | Michelle Ramirez MD<sup>1</sup> | Puneet Bhatla MD<sup>1,2</sup>

<sup>1</sup>Division of Pediatric Cardiology, Department of Pediatrics, NYU Langone Health, New York, New York

<sup>2</sup>Department of Radiology, NYU Langone Medical Center, New York, New York

### Correspondence

Puneet Bhatla, MD, Division of Pediatric Cardiology, Department of Pediatrics, NYU Langone Health, 430 E 34th St, Rivergate (Room 407), New York, NY 10016. Email: Puneet.Bhatla@nyulangone.org

### Abstract

We report a case of a 17-year-old healthy male presenting with multisystem hyperinflammatory shock temporally associated with COVID-19. Cardiac involvement was suspected based on evidence of significant cardiac injury (elevated cardiac biomarkers, electrocardiographic and echocardiographic abnormalities). Cardiac magnetic resonance imaging was performed demonstrating global biventricular systolic dysfunction, as well as a small area of T2 hyperintensity and mid-wall late gadolinium enhancement. This case discusses the varied cardiac involvement in pediatric patients with COVID-19 infection and highlights that cardiac injury is not just limited to hyperinflammatory syndrome related global dysfunction but a more focal myocarditis can also be seen.

### KEYWORDS

cardiac MRI, COVID-19, hyperinflammatory shock, myocarditis, pediatrics

# 1 | INTRODUCTION

The highly infectious 2019 novel coronavirus disease (COVID-19) is currently devastating populations around the world, affecting patients of all ages. Commonly, this disease presentation ranges from mild flu-like illnesses and pneumonia to severe acute respiratory distress syndrome and death.<sup>1,2</sup> Cardiovascular involvement has been described in adults with direct and indirect cardiac injury.<sup>3-6</sup> There have been several reports of myocarditis in the adult population.<sup>3,6</sup> Most recently, there have been reports of clusters of pediatric patients presenting with severe multisystem inflammatory disease related to COVID-19 infection. These patients were noted to have cardiac involvement including ventricular systolic dysfunction and coronary artery aneurysms.<sup>7</sup> We herein describe a case of an adolescent male presenting with COVID-19 related hyperinflammatory shock syndrome with a combination of diffuse and focal cardiac involvement.

# 2 | CASE PRESENTATION

A 17-year-old male with no significant comorbidities presented to the emergency department with 7 days of fever, abdominal pain, diarrhea, emesis, and neck pain. There was no reported cough, dyspnea, chest pain, palpitations, or syncope. On presentation, he was febrile to 39.5°C, tachycardic with a heart rate of 150 beats/min, and hypotensive with blood pressure 79/66 mm Hg. His oxygen saturation was greater than 96% in room air, and he was in no distress. Heart and lung examinations were normal. He had diffuse abdominal tenderness without hepatomegaly.

Blood tests demonstrated elevated levels of markers of myocardial damage and inflammation, including serum troponin, N-terminal pro-brain natriuretic peptide (NT-proBNP), C-reactive protein, D-dimer, and Interleukin-6. Other routine blood tests were performed (Table 1). The 2019 novel coronavirus SARS-CoV-2 was detected by nasopharyngeal swab polymerase chain reaction assay.

Suneet Bhansali and Prashant Minocha contributed equally to this work.

### TABLE 1 Clinical laboratory values

# Clinical laboratory values

-WILEY

| Clinical laboratory values                  |                     |                    |                         |       |       |       |       |       |       |
|---|---------------------|--------------------|-------------------------|-------|-------|-------|-------|-------|-------|
| Test  | Units               | Reference<br>range | Emergency<br>department | Day 0 | Day 1 | Day 2 | Day 3 | Day 4 | Day 5 |
| Troponin I                                  | ng/mL               | <0.04              | 2.97                    | 6.17  | 2.26  | 0.77  | 0.31  | 0.12  | 0.07  |
| B-type natriuretic<br>peptide               | pg/mL               | <100               |                         |       |       | 399   |       |       |       |
| N-terminal pro-brain<br>natriuretic peptide | pg/mL               | 5-125              | 2124                    |       |       |       |       |       |       |
| Creatinine kinase total                     | U/L                 | 29-168             |                         | 761   | 646   | 305   | 140   | 103   | 111   |
| D-dimer                                     | ng/mL DDU           | <230               | 1218                    | 918   | 975   | 786   | 2572  | 737   | 510   |
| Lactate dehydrogenase                       | IU/L                | 84-246             | 382                     | 355   | 346   | 342   |       |       |       |
| C-reactive protein                          | mg/L                | 0-5                | 167                     |       | 220.6 | 214.7 | 199   | 113.6 | 68.6  |
| Ferritin                                    | ng/mL               | 8-388              | 1274.6                  |       |       | 1051  | 1493  | 1082  | 740   |
| Interleukin-6                               | pg/mL               | <5                 | 28                      |       |       |       |       |       |       |
| Aspartate<br>aminotransferase               | IU/L                | 5-34               | 52                      |       | 43    | 44    | 64    | 97    | 149   |
| Alanine<br>aminotransferase                 | IU/L                | 0-50               | 44                      |       | 39    | 43    | 67    | 115   | 192   |
| Sodium                                      | mmol/L              | 136-145            | 128                     | 138   | 141   | 142   | 137   | 140   | 137   |
| Potassium                                   | mmol/L              | 3.5-4.8            | 3.4                     | 3.6   | 3.6   | 4     | 3.8   | 4.2   | 3.8   |
| Calcium                                     | mg/dL               | 8.8-10.4           | 8.7                     | 8.3   | 8.2   | 8.1   | 7.9   | 8.2   | 8.6   |
| Creatinine                                  | mg/dL               | 0.7-1.3            | 1.25                    | 1.00  | 0.92  | 0.78  | 0.69  | 0.70  | 0.71  |
| White blood cell count                      | 10 <sup>3</sup> /µL | 3.8-9.8            | 8.6                     | 9.3   | 8.2   | 9.0   | 8.7   |       | 7.8   |
| Neutrophil                                  | %                   | 33-75              | 80                      | 70    | 77    | 74    | 71    |       | 52    |
| Lymphocyte                                  | %                   | 16-53              | 11                      | 20    | 16    | 20    | 20    |       | 37    |

Pertinent miscellaneous tests including urine Legionella antigen and gastrointestinal adenovirus, Ebstein–Barr virus, human herpesvirus-6, enterovirus, and cytomegalovirus yielded no positive results. 12-lead electrocardiogram showed normal sinus rhythm with T-wave inversions in the inferior leads (Figure 1). Cardiac point of care ultrasound (CPOCUS) showed left ventricular (LV) dysfunction. Chest radiograph revealed a normal cardio-thymic silhouette and no infiltrates or focal consolidations.

Three normal saline boluses were administered with improvement in tachycardia and hypotension. Broad spectrum antibiotics (piperacillin and tazobactam) were administered for presumed sepsis. The patient was transferred to the pediatric intensive care unit (PICU) for management of suspected hyperinflammatory syndrome related to cardiac dysfunction and shock.

Upon admission to the PICU, another CPOCUS study was performed using a Philips Lumify transducer which showed mildly decreased LV systolic function (LVEF of 43% by 5/6 area length method) and regional wall-motion abnormalities predominantly involving the mid-ventricular level inferior wall as well as the inferior septum (Movie S1). Cardiac magnetic resonance imaging (CMRI) was performed to further evaluate myocardial function and characterization; this confirmed the diminished LVEF of 40% and regional hypokinesia, but also showed mild systolic dysfunction of the right ventricle (RVEF of 39%). Additionally, CMRI showed a small area of mid-wall late gadolinium enhancement (LGE) involving the mid-ventricular level inferior septum at the inferior LV-RV junction (Figure 2A). This corresponded with the area of increased myocardial signal on T2-weighted fast spin-echo images (Figure 2B), suggestive of myocardial edema. Overall findings were consistent with global cardiac dysfunction but also confirmed focal inflammation of the myocardium. Hydroxychloroquine was initiated empirically for COVID-19 once the QTc was confirmed to be normal but was discontinued on Day 3 given QTc prolongation. He remained hemodynamically stable during his hospitalization without the use of vasopressors. His electrocardiographic abnormalities resolved, and troponin levels that peaked at 6.170 ng/mL were near normal by hospital Day 5 (Table 1). He was discharged home on Day 5 of hospitalization with outpatient follow-up by cardiology.

# 3 | DISCUSSION AND REVIEW OF LITERATURE

The 2019 novel coronavirus disease is caused by the SARS-CoV-2. The virus replicates in symptomatic and asymptomatic people and has resulted in more than 323 000 deaths worldwide as of May 20th, 2020 (https://coronavirus.jhu.edu/map.html). Disease presentation varies from nonspecific symptoms (fever, cough, sore throat, malaise,

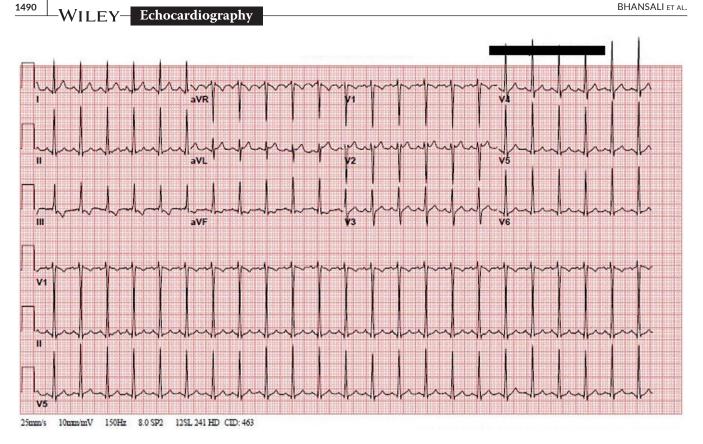

FIGURE 1 Admission 12-lead electrocardiogram with sinus tachycardia and T-wave inversion in inferior leads

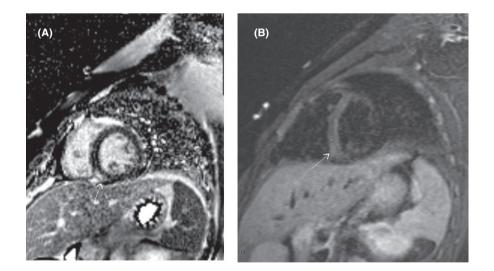

FIGURE 2 A, Phase-sensitive inversion recovery (PSIR) sequences in short-axis view show mid-wall late gadolinium enhancement involving the inferior septum at the mid-ventricular level (annotated by arrow). B, Turbo inversion recovery (TIRM) sequences in short-axis view shows small area of increased signal in the myocardium involving the inferior septum at the mid-ventricular level corresponding to the area of mid-wall late gadolinium enhancement (see Figure 2A) suggestive of myocardial edema

abdominal pain, diarrhea, vomiting)<sup>1,7</sup> to pneumonia and acute respiratory distress syndrome (ARDS).<sup>2</sup> Cardiovascular involvement is increasingly recognized in critically ill adult patients; the spectrum varies from myocarditis to acute heart failure/cardiomyopathy and may increase the risk of acute myocardial infarction.<sup>4</sup> In adults, indirect cardiac injury related to a hyperinflammatory process and cytokine storm has been noted.<sup>8</sup>

On April 27th, 2020, the Paediatric Intensive Care Society released a statement describing a rise in critically ill pediatric patients presenting with severe multisystem inflammatory disease related to COVID-19 infection. A recently published report,<sup>7</sup> together with numerous anecdotal reports from Spain, France, the United Kingdom, and the Unites states, has described patients presenting with COVID-19 related hyperinflammatory shock syndrome. These patients had a range of clinical presentations including classic Kawasaki disease, atypical Kawasaki disease, and toxic shock syndrome, with and without cardiac dysfunction. The mechanism of the cardiac injury is unclear but may be associated with a dramatic inflammatory response and cytokine storm.<sup>7,8</sup> The clinical presentations reported are very similar to our patient, with unrelenting fever, severe gastrointestinal symptoms, hypotension, tachycardia, and minimal to no respiratory involvement. Elevated markers of cardiac injury have also been commonly reported in these patients pointing toward a more global cardiac involvement as part of the hyperinflammatory shock syndrome.<sup>7</sup> None of these reports in children however describe concomitant focal myocarditis. Our case presented with focal electrocardiographic abnormalities (T-wave inversion in inferior leads) as well as regional wall-motion abnormalities on echocardiography prompting further investigation for other potential mechanisms of cardiac involvement, such as inflammation.

Inflammation of cardiac muscle, or myocarditis, may be due to direct virus related injury to cardiomyocytes or as a consequence of indirect injury from systemic inflammatory response syndrome or ARDS-induced hypoxemia.9 Currently, CMRI is the noninvasive gold standard to detect myocardial dysfunction, edema, and fibrosis, and to diagnose myocarditis.<sup>10</sup> Since its emergence in December 2019, there have been few reported cases of COVID-19 related myocarditis in adults.<sup>6</sup> but none in children. Due to focal electrocardiographic abnormalities, regional dysfunction on echocardiography, and reports of varying cardiovascular involvement in adults with COVID-19, we obtained a CMRI to further delineate the mechanism of cardiovascular involvement in our patient. CMRI confirmed a diagnosis of focal myocarditis (suggested by T2 hyperintensity and mid-wall LGE) apart from a previously well-described phenomenon of global cardiac dysfunction related to hyperinflammatory syndrome. In addition, CMRI provided other useful information in terms of diagnosing RV dysfunction (not well visualized by Lumify), and ruling out acute coronary syndrome, reported in adult patients.<sup>6</sup> In contrast to coronary involvement in children with multisystem inflammatory disease related to COVID-19 infection,<sup>7</sup> our patient had no coronary involvement, but rather cardiac dysfunction and features consistent with focal myocarditis.

# 4 | CONCLUSION

This is the first reported pediatric case of COVID-19 related hyperinflammatory shock with cardiac dysfunction and associated focal myocarditis, suspected based on elevated cardiac injury related biomarkers, electrocardiographic and echocardiographic abnormalities, and confirmed using CMRI. A high index of suspicion for myocardial involvement should be maintained in children with COVID-19. Focal myocarditis can be concomitantly seen in these pediatric patients who present with hyperinflammatory syndrome related global cardiac dysfunction. If logistically feasible, CMRI should be considered in these pediatric patients as it may provide significant insights into possible mechanisms of cardiovascular involvement and allow for improved risk stratification. Echocardiography

### CONFLICT OF INTEREST

The authors have no conflicts of interest relevant to this article to disclose.

# ORCID

Suneet Bhansali D https://orcid.org/0000-0002-3166-2870

### REFERENCES

- 1. Velavan TP, Meyer CG. The COVID-19 epidemic. Trop Med Int Health. 2020;25(3):278-280.
- Kannan S, Shaik S, Ali P, Hemalatha K. COVID-19 (Novel Coronavirus 2019) - recent trends. *Eur Rev Med Pharmacol Sci.* 2020;24(4):2006–2011.
- Zheng YY, Ma YT, Zhang JY, Xie X. COVID-19 and the cardiovascular system. Nat Rev Cardiol. 2020;17(5):259–260.
- Li B, Yang J, Zhao F, et al. Prevalence and impact of cardiovascular metabolic diseases on COVID-19 in China. *Clin Res Cardiol.* 2020;109(5):531–538.
- Bansal M. Cardiovascular disease and COVID-19. Diabetes Metab Syndr Clin Res Rev. 2020;14(3):247–250.
- Hendren NS, Drazner MH, Bozkurt B, Cooper LT. Description and proposed management of the acute COVID-19 cardiovascular syndrome. *Circulation*. 2020;141(23):1903–1914.
- Riphagen S, Gomez X, Gonzalez-Martinez C, Wilkinson N, Theocharis P. Hyperinflammatory shock in children during COVID-19 pandemic. *Lancet*. 2020;395(10237):1607–1608.
- Mehta P, McAuley DF, Brown M, Sanchez E, Tattersall RS, Manson JJ. COVID-19: consider cytokine storm syndromes and immunosuppression. *Lancet*. 2020;395(10229):1033–1034.
- Tunuguntla H, Jeewa A, Denfield S. Acute myocarditis and pericarditis in children. *Pediatr Rev.* 2019;40(1):14–25.
- Friedrich M, Sechtem U, Schulz-Menger J, et al International consensus group on cardiovascular magnetic resonance in myocarditis. Cardiovascular magnetic resonance in myocarditis: a JACC White Paper. J Am Coll Cardiol. 2009;53(17):1475–1487.

### SUPPORTING INFORMATION

Additional supporting information may be found online in the Supporting Information section.

**Movie S1.** Echocardiographic short axis imaging plane at the mid ventricular level showing the regional ventricular systolic dysfunction

How to cite this article: Bhansali S, Minocha P, Phoon C, et al. Cardiac involvement in a pediatric patient with COVID-19: Looking beyond the nonspecific global cardiac injury. *Echocardiography*. 2020;37:1488–1491. <u>https://doi.</u> org/10.1111/echo.14814

-WILEY