CASE REPORT

Open Access



It is no longer the time to disregard thyroid metastases from breast cancer: a case report and review of the literature

Matilde Pensabene^{1*}, Brigida Stanzione², Ivana Cerillo¹, Giuseppe Ciancia³, Immacolata Cozzolino³, Raffaella Ruocco¹, Caterina Condello¹, Giuseppe Di Lorenzo¹, Mario Giuliano¹, Valeria Forestieri¹, Grazia Arpino¹, Sabino De Placido¹ and Rossella Lauria¹

Abstract

Background: Metastases to the thyroid gland are more frequent than previously thought, although most of them are occult or not clinically relevant. Overall, only 42 cases of metastases to thyroid from breast cancer have been reported thus far. Here we report the case of a patient with breast cancer metastatic to the thyroid. We also review the 42 previously reported cases (published between 1962 and 2012). This is the first review about metastases to thyroid gland from breast cancer.

Case presentation: A 64-year-old woman of Caucasian origin was diagnosed with a lobular invasive carcinoma of the breast (luminal A, stage II). She received adjuvant chemotherapy, followed by endocrine therapy. During follow-up, fine-needle cytology of a thyroid nodule revealed malignant cells that were estrogen-positive, which suggested a diagnosis of metastases to the thyroid. Imaging did not reveal any other metastatic site and showed only enlargement of the left thyroid lobe and an inhomogeneous pattern of colloid and cystic degeneration and calcifications. The patient underwent left hemithyroidectomy. Histology of thyroid tissue showed a colloid goitre containing dispersed small atypical neoplastic cells with eccentric nuclei. Immunohistochemistry showed cytokeratin-19 and oestrogen receptor, but not tireoglobulin, e-cadherin or cytokeratin-7, thereby confirming metastases from a lobular breast carcinoma. Hormonal treatment is ongoing.

Conclusion: This case report and first review of the literature on metastases to thyroid from breast cancer highlight the importance of a correct early diagnostic work-up in such cases. Indeed, a primary lesion should be distinguished from metastases given the different treatment protocol related to primary cancer and the clinical impact on prognosis.

Keywords: Breast cancer, Metastases to thyroid, Lobular breast cancer, Goitre

Background

Metastatic cancer in the thyroid is uncommon and accounts for about 1.4–3% of malignant solid tumours [1–6]. The most frequent primary cancers are renal cell (48.1%), colorectal (10.4%), lung (8.3%) and breast (7.8%) cancers, and soft tissue sarcoma (4.0%) [1]. Large series reported also lymphoma as primary cancer or metastases from lung cancer other than usual epithelial thyroid cancers [7]. Also

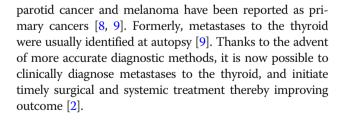

Case report

We report the case of a 64-year-old woman who was diagnosed with left breast cancer in June 2011. The comorbidities were multinodular goitre of the thyroid



© The Author(s). 2018 **Open Access** This article is distributed under the terms of the Creative Commons Attribution 4.0 International License (http://creativecommons.org/licenses/by/4.0/), which permits unrestricted use, distribution, and reproduction in any medium, provided you give appropriate credit to the original author(s) and the source, provide a link to the Creative Commons license, and indicate if changes were made. The Creative Commons Public Domain Dedication waiver (http://creativecommons.org/publicdomain/zero/1.0/) applies to the data made available in this article, unless otherwise stated.

^{*} Correspondence: matrod@libero.it

¹Department of Clinical Medicine and Surgery, University of Naples "Federico II", via Sergio Pansini, 80131 Naples, Italy

Full list of author information is available at the end of the article

gland, obstructive pulmonary disease (i.e. emphysema), left atrial enlargement with severe pulmonary hypertension, carotid stenosis (60-65%) and severe obesity. Clinical staging by chest X-ray, abdominal ultrasound and bone scan was negative, except for CEA = 10.7 (normal value < 5). The patient underwent wide excision of the breast lesion with axillary node dissection. Histology revealed a G2 invasive lobular carcinoma with lymph node metastasis, stage pT1cN3 (21/24 nodes), with positive staining for oestrogen receptor (ER 90%) and progesterone receptor (PgR 80%), a very low proliferation index (Ki67 < 10%), and without amplification of HER2-neu, suggesting a luminal A phenotype. Adjuvant chemotherand cyclofosfamide apy with docetaxel was administered, followed by endocrine therapy with aromatase inhibitor. At the first follow-up, clinical examination showed enlarged thyroid lobes with a multinodular structure; a thyroid function test was normal. Ultrasound revealed an enlarged thyroid with retrosternal development; the glandular structure was finely inhomogeneous in the right lobe, and the entire left lobe was occupied by a large nodule that had a mixed echo-pattern and areas of cystic and colloid degeneration and calcifications.

Fine needle cytology was performed with a 23-G needle without suction. Smears taken from both lobes were Diff-Quik-stained and evaluated on-site. Cellularity was deemed to be satisfactory, and additional smears were taken and alcohol-fixed for Papanicolaou stain and for ancillary techniques. The right lobe smear was moderately cellular and showed only colloid and benign thyrocytes. Conversely, the left lobe smears revealed a second cellular population in a colloidal background mixed with small groups of benign thyrocytes (Fig. 1A). This second population was constituted by small cells, dispersed or aggregated into small, loosely formed groups; individual cells had a plasmacytoid-like aspect (Fig. 1A, inset) and occasionally a secretion vacuole. Given the patient's history, we decided to use two smears fixed in alcohol to evaluate oestrogen receptor expression in the second cell population. Immunocytochemistry revealed positive oestrogen receptor staining (Fig. 1B), which suggested a diagnosis of metastases of the breast cancer to the thyroid. Positron emission tomography and total body tomography did not reveal other metastatic sites, and showed only enlargement of the left thyroid lobe and an inhomogeneous pattern of colloid and cystic degeneration and calcifications. Therefore, the patient underwent left hemithyroidectomy in February 2012. Histology revealed thyroid tissue with a colloid goitre containing dispersed neoplastic cells constituted by small atypical cells with eccentric nuclei (Fig. 1C).

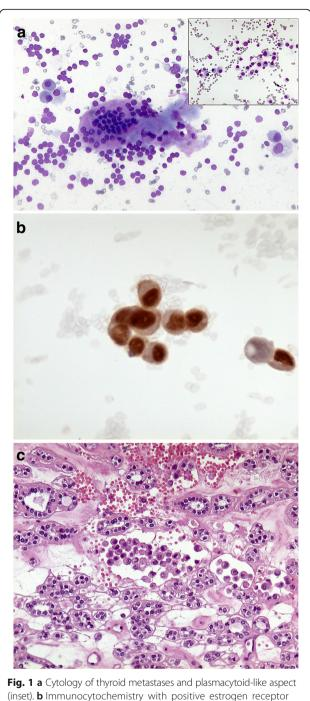

staining. c Histology of thyroid metastases

Immunohistochemistry revealed cytokeratin-19 and oestrogen receptor (Fig. 2 a, b), but not tireoglobulin, e-cadherin or cytokeratin-7, thereby suggesting metastases from a lobular breast carcinoma. Thirty-two months after hemithyroidectomy, the patient is alive, although in May 2014, there was evidence of recurrence in bone. Hormonal treatment with fulvestrant is ongoing. She died in July 2015.

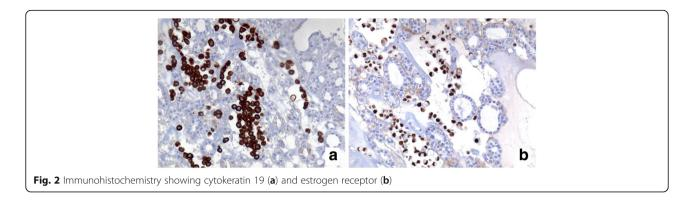

Discussion and conclusions

Methods of review

We searched PubMed to identify studies about metastases to thyroid from different primary tumours, including breast cancer. Searches were made using the terms 'breast cancer' and 'metastases to thyroid', with no limitation of language, publication date, or journal of publication. Eighteen articles were eligible according to our criteria; these were published between 1962 and 2012. Given the rarity of metastases to the thyroid and the limited number of reported cases, we performed only a descriptive analysis.

Epidemiology

Metastases to the thyroid gland are rare, but not as rare as previously thought. This is not surprising because the thyroid gland is the second most richly arterialized organ in the body. The probability of finding metastases in the thyroid gland depends on the method of investigation [3]. Large autopsy studies found that the incidence of thyroid metastases in patients with a history of cancer ranges from 1.9% to 24% [1, 3, 8, 9]. Two of these studies suggested that thyroid metastases are more common than primary thyroid cancer [1, 3]. On the other hand, the incidence of thyroid metastases in clinical and surgical series was 3% [4]. Reports of thyroid metastases have increased in recent years consequent to more sophisticated diagnostic methods, i.e. fine needle cytology and proton emission tomography with 18F-fluorodeoxyglucose [1, 10].

In autopsy series, breast cancer, lung cancer and melanoma were found to be the most frequent malignancies to metastasize to the thyroid [11]. Clinical and surgical series of patients showed that breast carcinoma is the second most common primary tumour to result in symptomatic thyroid metastases, the first being clear cell renal cancer [5, 11, 12].

Clinical and pathological presentation

The characteristics of breast cancer patients with thyroid metastases are reported in Table 1. We analyzed sex, age

at diagnosis, histology, primary treatment, treatment failure, time between primary diagnosis and thyroid metastases and follow-up in 42 women with thyroid metastases from breast cancer reported between 1962 and 2012 [1–20]. The development of metastases of the thyroid gland does not appear to be age-dependent, and seems to be more frequent in women [1]. The median age at diagnosis of metastases to the thyroid gland is 51 years (range: 22–83 years) [9, 12]. Time-to-detection and time from presentation to death differ among reports. The former ranges from 2 months to more than 15 years after the diagnosis of the primary cancer [3, 5], and the latter from 1 to 34 months [13]. In one case, thyroid metastases were synchronous to primary breast cancer [10].

As shown in Table 1, the clinical presentation of thyroid metastases is very heterogeneous. They are clinically evident only in a minority of patients and are frequently found incidentally during postoperative follow-up by ultrasonography. Thyroid metastases usually present in the context of widespread metastatic disease, and manifestations in the thyroid are not clinically significant. On the other hand, when thyroid metastases are the first presentation of recurrent disease, they usually appear as a palpable neck mass or, albeit less often, with dysphagia, massive tracheal involvement or dysphonia. Often, patient presented with painless neck mass [21].

In the reports containing histological information, breast cancer is generically referred to as "adenocarcinoma" [3, 14, 15]. Where indicated, the most prevalent breast cancer is ductal infiltrating carcinoma [6, 8, 10], reported in seven cases, while invasive lobular carcinoma was reported in only our case and in a case described by Egana et al. [12]. Not all the studies reviewed reported the site of recurrence. In six cases. The thyroid was the first and only site of recurrence [2–4, 6, 13]. As shown in Table 1, other sites of widespread disease were lung, liver and bone. In eleven cases, breast cancers recurred in different sites, but the metastatic site other than thyroid was not reported [5, 14, 16].

| | | כוק וט טעו | Sex | Age | Histology | Primary treatment | lreat Local | Treatment failure Local Distant | lime between BC diagnosis and thyroid metastasis | LUIUW-4D |
|--|------|--|-----|----------|-----------------------------|-------------------|----------------|--|---|--|
| er al, | | , - | ш | 4 | carcinoma | CI | ou | LN, bone, liver, skin, CNS | 5 yrs | 4 months |
| ē | 962 | m | ш | 38 | adenocarcinoma | S | OL | lung, bone | 13 yrs | 4 yrs. died of the disease |
| e | | | ш | 51 | adenocarcinoma | S + RT | Yes | NR | 3 yrs | 5 months lost to FU |
| e. | | | ш | 51 | adenocarcinoma | S + RT | NR | NR | Synchronous (0 months) | 1 yr. lost to FU |
| ; | | 2 | ш | 56 | adenocarcinoma | S | ОЦ | liver, bone | | |
| ; | | | ш | 50 | adenocarcinoma | S | | | | |
| ł | 976 | 2 | ш | 58 | adenocarcinoma | | ОЦ | yes | | |
| | | | ш | 58 | | | | | | |
| Nakhjavani MK et 1985–1994 al. 1997 [5] | 994 | 7 | ш | 67 | adenocarcinoma | NR | NR | NR | from 2 months to 22 yrs | 3 patients <3 months 4 pts. 3–23 months |
| Chung SY et al., 1995–2000 | 000 | 9 | ш | 49 | NR | | No | lung, bone | | |
| 2001 [17] | | | ш | 61 | | | | lung | | |
| | | | ш | 51 | | | | lung, bone, liver | | |
| | | | ш | 32 | | | | lung, liver | | |
| | | | шш | 22 33 | | | | bone, peritoneum Iung | | |
| De Ridder M et al. 1982–2002 2003 [13] | 002 | — | | | NR | НТ | No | QL | 0 months | Died after 2 years for disseminated disease |
| Loo CK, Burchett IJ, 2003 [18] | | . | ш | 52 | neuroendocrine carcinoma | НТ | No | bone | 8 yrs | |
| Wood K et al., 1985–2002 2004 [3] | 002 | . | ш | 72 | adenocarcinoma | | No | ОЦ | 15 yrs | 36 months alive |
| Owens CL et al, 2005 2005 [19] | | — | ш | 64 | NR | | No | shoulder subcutaneous nodule, liver | 5 yrs | |
| Kim TY et al. 2005 1997–2003 | 003 | 5 | ш | 36 | ductal | CT | No | Neck LN, lung | 18 months | 6 months alive |
| [10] | | | ш | 34 | ductal | C | | lung, ax LN, scal | 25 months | 17 months alive |
| | | | ш | 4 | ductal | CT | | Nil | 37 months | 4 months alive |
| | | | ш | 55 | ductal | CT | | lung, ax LN, neck | 68 months | 26 months alive |
| | | | ш | 45 | ductal | CT | | Neck LN, lung, bone | 85 months | 8 months alive |
| Gerges AS et al. 1989–2004 2006 [8] | 2004 | , | ш | 45 | ductal | S + CT + RT | No | bone | 63 months | 37 months alive post-thyroidectomy |
| Cichon A et al., 1984–2003 2006 [2] | 003 | | ш | 50 | | S | No | ou | 10 yrs | 24 months alive |

| Table 1 Characteristics of breast cancer patients with m | istics of brea | ist cancer pa | tients : | with me | etastases to thyroid | netastases to thyroid in a clinical series (Continued) | Contin | (pan | | |
|--|----------------|---------------|----------|---------|----------------------|--|-------------------|------------------------------------|---|------------------------------------|
| Authors | Study yrs | No of pts | Sex | Age | Histology | Primary treatment | Treatm Local [| Treatment failure Local Distant | Time between BC diagnosis Follow-up and thyroid metastasis | Follow-up |
| Molina Garrido MJ et al, 2006 [11] | 2005 | - | ш | 43 | Я | mastectomy, lymphadenectomy CT + RT | No | No lung, liver | 30 months | 1 month |
| Papi G et al., 2007 | 1993-2003 | 5 | ш | | ductal | | No | no | | 5 yrs. 1 alive |
| [9] | | | ш | | NR | | | | | |
| | | | ш | | NR | | | | | |
| | | | ш | | NR | | | | | |
| | | | ш | | NR | | | | | |
| Calzolari F et al., 2008 [4] | 1995-2005 | - | ш | | NR | | N | DO | | 60 months died of the r disease |
| Saber A et al. 2007 [20] | NR | - | ш | | NR | S + CT | NR | ОП | 60 (range: 13–135 months) | |
| Egaña N et al, 2012 [12] | 2007 | - | ш | 83 | R | mastectomy, lymphadenectomy HT | No | bone, liver and pelvic mass | 3 yrs | 1 month |
| Current report | 2011 | - | ш | 64 | ILC | S + CT + RT | No | bone | 6 months | 18 months alive |

Current report 2011 1 F 64 ILC S+CI+KI NO DONE UNITED TO THE COMPANY FU follow-up, LN nodes, yrs. years, HT hormonal treatment, S surgery, RT radiotherapy, NR not reported, ILC infiltrating lobular carcinoma, CNS Central Nervous System

Diagnostic work-up

Figure 3 shows a diagnostic and therapeutic work-flow of patients with suspected metastases to the thyroid from breast cancer. Thyroid nodules in a patient with a history of malignancy should be investigated particularly if they appear many years after the primary tumour. In fact, a malignant thyroid nodule in such patients is much more likely to be metastatic than a new primary tumour. Thyroid metastases cannot be differentiated from a primary thyroid cancer based on clinical features, therefore fine needle cytology must be included in the diagnostic work-up, particularly given its low morbidity and cost, and its high negative predictive value [22-24]. Cytology generally shows abundant cellularity and the cells may be typical of the original site, especially when specific immunohistochemical stains are used. Negative staining with antithyroglobulin and anti-calcitonin antibodies would favour a diagnosis of metastatic tumour.

When papillary and follicular carcinomas have a complex pathological pattern, cytology alone cannot reveal the origin of the metastatic tumour. The diagnosis is particularly difficult in case of less common primary thyroid cancers such as small cell, giant cell and spindle cell carcinomas, anaplastic cancer and the clear cell variant of follicular carcinoma. Therefore, biopsy is needed to reach a definitive diagnosis. In all the series reported so far, the diagnosis was confirmed cytologically and histologically [1]. Regarding the cytological differential diagnosis, a non-cohesive cell population and a plasmacytoid-like aspect can mimic a medullary carcinoma of the thyroid. In medullary carcinoma, cytological smears are usually more cellular in a background without colloid, and frequently contain amorphous material consistent with amyloid. Tumour cells are predominantly isolated, but clusters and rosettes may also be seen. Cells have a plasmocytoid appearance and are uniform in size and shape with moderate or abundant, finely granular cytoplasm and eccentrically placed nuclei. Many

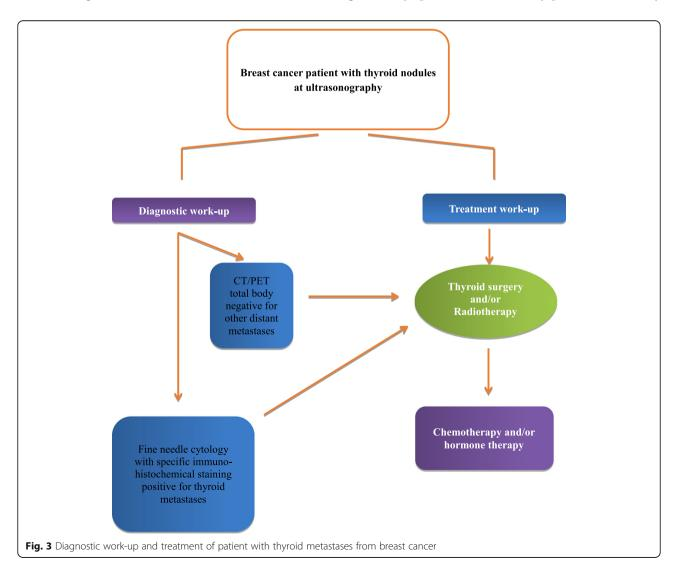

smears show large cells with nuclear megaly, and binucleated and multinucleated cells. These aspects were not observed in our patient. Indeed, in our case, the history of breast cancer, the absence of typical findings of papillary or follicular carcinoma, positive staining of oestrogen and progesterone receptors, negative staining of both thyroglobin and calcitonin, and the histological pattern of the primary and metastatic tumour enabled us to establish a diagnosis of metastases from thyroid. In particular, the following immunocytochemical markers were analyzed: cytokeratin 7, cytokeratin 19, E-cadherin, CD34, besides estrogen and progesterone receptors.

When thyroid metastases are found, it is important to re-evaluate the diagnosis of the primary tumour and search for other metastatic sites. Because breast cancer has been associated with thyroid disease and because thyroid nodules are more frequently found in women [25], it is important to examine the thyroid during breast ultrasonography. Ultrasonography generally shows lesions with irregular shape and inhomogeneus [21]. At computer tomography, metastases to thyroid are hypodense; while they look iso-hyperintense in comparison to the normal thyroid tissue at magnetic resonance imaging [21]. Thyroid examination in the work-up of patients with breast cancer and goitre or nodules can reveal thyroid metastases in an early phase. The oncologist should consider that thyroid functional tests and radioiodine uptake are normal in most patients [1].

Management of thyroid metastases

The treatment of thyroid metastases depends on the site of the primary tumour, presence of other metastases and symptoms caused by the thyroid mass. Surgery is considered the gold standard treatment for thyroid metastases. Radical treatment of an isolated metastasis to the thyroid can be curative, and an aggressive surgical approach has been recommended especially in case of slow growing tumours such as breast or kidney carcinomas [3]. The extension of surgical resection does not seem to significantly impact on survival. In fact, no significant differences in survival were found between total thyroidectomy and conservative surgery [5]. Surgical treatment of isolated metastasis may prolong survival [5]. However, more data are necessary regarding the best surgical approach in patients with a single thyroid metastasis [4].

Patients with single metastases to the thyroid should be treated surgically, whereas patients with multiple metastases in different organs should be treated with a hormonal or chemotherapeutic approach in accordance with international advanced breast cancer guidelines for extensive disease [26]. For patients with metastatic sites other than thyroid, surgery is generally performed to reduce pressure, which causes discomfort, and to avoid airway obstruction and skin ulceration [4]. Data concerning radiotherapy or chemotherapy for metastatic disease are fragmentary and limited. Wychulis et al. [14] reported that radiotherapy relieved symptoms, and should thus be considered an option, particularly in patients with high anaesthetic risk and a clinical condition that precludes surgery. Radioactive iodine 131I has not been found to be effective [27].

Prognosis

Reports of thyroid metastases span over more than four decades. It is not feasible to make a global evaluation of the outcome of patients because of the heterogeneity of treatments and some systemic therapies that have become obsolete. However, numerous case reports suggest that metastases to the thyroid gland are associated with a poor prognosis [28]. Multifocal metastases seem to adversely affect prognosis. Indeed, a significantly worst survival has been reported in patients with multiple foci. Survival after surgical treatment is variable with some patients succumbing to metastatic disease within a few months, while others have a long-term survival. Data on prognosis cannot be extrapolated also in view of the many advances made in systemic treatment and in the identification of distinctive biological features of breast cancer from the first published case in 1962 until now. In particular, the introduction of taxanes as well as targeted therapies, such as trastuzumab and pertuzumab for HER2-positive tumours and bevacizumab for HER2-negative tumours, which have had an enormous positive effect on outcome. There are no case reports that describe the type of systemic treatment used, and patients were often treated with surgery, so that outcomes cannot be extrapolated to define the prognosis of breast cancer with metastases to the thyroid gland.

Conclusions

In this review and case report we examine aspects of breast cancer metastases to the thyroid going from the diagnostic workup to the treatment. Metastases to the thyroid gland can present many years after treatment of a distant primary tumour; however, in a patient with a history of malignancy, a neoplastic thyroid nodule is more likely to be a metastasis than a new thyroid malignancy. Fineneedle aspiration biopsy of the thyroid gland should be performed in patients with breast cancer and a nodular goitre, even in the absence of clinical signs of metastatic disease. Biological features are important for treatment decision-making. Given the availability of targeted biological therapies, i.e. transtuzumab, pertuzumab and bevacizumab, that modify the natural history of metastatic breast cancer, it is no longer the time to disregard the thyroid metastases from breast cancer and other primary malignancies.

The history of our patient suggested thyroid goitre and showed no clinical feature suggestive of metastasis. Our case report highlights that metastases, also such an unusual site as the thyroid, should be considered in patients diagnosed with breast cancer. Studies dealing with thyroid metastases are very heterogeneous in terms of the primary cancer, which makes it difficult to evaluate the impact of thyroid metastases on prognosis. Most patients with thyroid metastases have widespread metastatic disease but occasionally the thyroid may be the only site of disease. Although therapy of metastatic malignancies is often considered to be palliative, aggressive surgical treatment in isolated cases may be curative and may benefit survival. This highlights the importance of early recognition and management of thyroid metastases in prolonging survival in some patients and in preventing the onset of life-threatening complications.

Acknowledgements

The authors thank Jean Ann Gilder (Scientific Communication) for editing the manuscript.

Funding

No specific funding has been used for data collection, analyses, results reporting or manuscript writing.

Availability of data and materials

The datasets used and/or analysed during the current study are available from the corresponding author on reasonable request.

Authors' contributions

SB, PM, and RL give a relevant contribution to conception of the review and interpretation of published data; SB, IC, RR and PM have involved in drafting the manuscript. FV, GC and IC were involved in diagnostic flow. CC, MG have been involved in patient follow-up. DPS, AG, GDL and LR have been involved in revising the manuscript critically for important content. All the authors read and gave their final approval of the version to be published.

Ethics approval and consent to participate

Not applicable.

Consent for publication

Written informed consent was obtained from the patient for the publication of this case report and any accompanying images. A copy of the written consent is available for review by the Editor-in-Chief of this journal.

Competing interests

The authors declare that they have no competing interests.

Publisher's Note

Springer Nature remains neutral with regard to jurisdictional claims in published maps and institutional affiliations.

Author details

¹Department of Clinical Medicine and Surgery, University of Naples "Federico II", via Sergio Pansini, 80131 Naples, Italy. ²Department of Medical Oncology, National Cancer Institute, Aviano, PN, Italy. ³Department of Advanced Biomedical Sciences, Pathology Unit, University of Naples "Federico II", via Sergio Pansini, 80131 Naples, Italy.

Received: 3 November 2016 Accepted: 25 January 2018 Published online: 06 February 2018

References

 Chung AY, Tran TB, Brumund KT, Weisman RA, Bouvet M. Metastases to the thyroid: a review of the literature from the last decade. Thyroid. 2012;22(3): 258–68. Page 8 of 8

- Cichon S, Anielski R, Konturek A, Barczynski M, Cichon W. Metastases to the thyroid grand: seventeen cases operated on in an single clinical center. Langenbeck's Arch Surg. 2006;391(6):581–7.
- Wood K, Vini L, Harmer C. Metastases to the thyroid gland: the Royal Marsden experience. Eur J SurgOncol. 2004;30(6):583–8.
- Calzolari F, Sartori PV, Talarico C, Parmeggiani D, Beretta E, Pezzullo L, Bovo G, Sperlongano P, Monacelli M, Lucchini R, Misso C, Gurrado A, D'Ajello M, Uggeri F, Puxeddu E, Nasi P, Testini M, Rosato L, Barbarisio A, Avenia N. Surgical treatment of intrathyroid metastases: preliminary results of a multicentric study. Anticancer Res 2008 Sep-Oct;28(5B):2885–8.
- Nakhjavani M, Gharib H, Coellner JR, van Heerden J. Metastases to the thyroid gland, a report of 43 cases. Cancer. 1997;79:574–8.
- Papi G, Fadda G, Corsello SM, Corrado S, Rossi ED, Radighieri E, Miraglia A, Carani C, Pontecorvi A. Metastases to the thyroid gland: prevalence, clinicopathological aspects and prognosis: a 10-year experience. Clin Endocrinol. 2007 Apr;66(4):565–71.
- Diaconescu MR, Costea I, Glod M, Grigorovici M, Diaconescu S. Unusual malignant tumors of the thyroid gland. Chirurg. 2013;108:482–9.
- Gerges AS, Shehata SR, Gouda IA. Metastasis to the thyroid gland: unusual site of metastasis. J Egypt Natl Canc Inst. 2006;18(1):67–72.
- Shimaoka K, Sokal JE, Pickren JW. Metastatic neoplasms in the thyroid gland. Pathological and clinical findings. Cancer. 1962 May-Jun;15:557–65.
- Kim TY, Kim WB, Gong G, Hong SJ, Shong YK. Metastasis to the thyroid diagnosed by fine-needle aspiration biopsy. Clin Endocrinol. 2005, Feb;62(2): 236–41.
- Molina Garrido MJ, Guillén Ponce C, Maciá Escalante S, Martínez Y Sevila C, Carrato Mena A. Dysphagia and dysphonia in a woman with a previous breast cancer. Clin Transl Oncol. 2006, Jul;8(7):533–5.
- 12. Egaña N, Socias C, Matteucci T, Bilbao I, Alvarez-Coca M. Thyroid metastasis of lobular breast carcinoma. Endocrinol Nutr. 2012, Mar;59(3):219–20.
- De Ridder M, Sermeus AB, Urbain D, Storme GA. Metastases to the thyroid gland-a report of six cases. Eur J Intern Med. 2003;14(6):377–9.
- 14. Wychulis AR, Beahrs OH, Woolner LB. Metastasis of carcinoma of the thyroid gland. Ann Surg. 1964 Aug;160:169–77.
- Secondary H-WJN. Neoplasm of the thyroid presenting as a goiter. J Clin Pathol. 1965;18:282–7.
- Angorn IB, Baker LW. Tumour metastasis to the thyroid gland. S Afr Med J. 1977 Apr 9;51(15):509–12.
- Chung SY, Kim EK, Kim JH, Oh KK, Kim DJ, Lee YH, An HJ, Kim JS. Sonographic findings of metastatic disease to the thyroid. Yonsei Med J. 2001 Aug;42(4):411–7.
- Loo CK, Burchett IJ. Fine needle aspiration biopsy of neuroendocrine breast carcinoma metastatic to the thyroid. A case report. Acta Cytol. 2003 Jan-Feb;47(1):83–7.
- Owens CL, Basaria S, Nicol TL. Metastatic breast carcinoma involving the thyroid gland diagnosed by fine-needle aspiration: a case report. Diagn Cytopathol. 2005 Aug;33(2):110–5.
- Saber A, Ramzy S, Gouda I. Metastasis to the thyroid gland; unusual site of metastasis. Gulf J Oncolog. 2007 Jan;1(1):51–7.
- Surov A, Machens A, Holzhausen HJ, Spielmann RP, Dralle H. Radiological features of metastases to the thyroid. Acta Radiol. 2016 Apr;57(4):444–50.
- Chaco MS, Greenebaum E, Moussouris HF, Schreiber K, Koss LG. Value of aspiration cytology of the thyroid in metastatic disease. Acta Cytol. 1987;31: 705–12.
- Ménégaux F, Chigot JP. Les metastases thyroïdiennes. Ann Chir. 2001;126: 981–4.
- 24. Michelow PM, Leiman GM. Metastases to the thyroid gland: diagnosis by aspiration cytology. Diagn Cytopathol. 1995;13:209–13.
- Hardefeldt PJ, Eslick GD, Edirimanne S. Benign thyroid disease is associated with breast cancer: a meta-analysis. Breast Cancer Res Treat. 2012 Jun;133(3): 1169–77.
- 26. https://www.nccn.org/professionals/physician_gls/pdf/breast.pdf (last accessed 31/01/2017).
- Vini L, Harmer C. Radioiodine treatment for differentiated thyroid cancer. Clin Oncol. 2000;12(6):365–72.
- Lam KY, Lo CY. Metastatic tumours of the thyroid gland: a study of 79 cases in Chinese patients. Arch Pathol Lab Med. 1998;122(1):37–41.
- Pillay SP, Angorn IB, Baker LW. Tumour metastasis to the thyroid gland. S Afr Med J. 1977;Apr;51(15):509–12.