# SHORT COMMUNICATION

## Elevated Granulysin Expression in Cytotoxic Lymphocytes from the Blood and Lesions of Patients with Lichen Planus

Marijana VIČIù, Ines BRAJAC¹, Marija KAŠTELAN¹, Vlatka SOTOŠEK² and Larisa PRPIĆ MASSARI¹\*
¹Department of Dermatovenerology, Medical Faculty University of Rijeka, Clinical Hospital Center Rijeka, Krešimirova 42, HR-51000 Rijeka and ¹Department of Anesthesia, Resuscitation and Intensive Care, Medical Faculty University of Rijeka, Clinical Hospital Center Rijeka, Rijeka, Croatia. \*E-mail: larisa.prpic@medri.uniri.hr
Accepted Jul 1, 2021; Epub ahead of print Jul 5, 2021

Lichen planus is a chronic inflammatory mucocutaneous disorder commonly affecting the skin, nails, hair, and mucous membranes (1). Although its main cause is still unclear, lichen planus is defined as a T cell-mediated inflammatory disease (2). CD8<sup>+</sup> T lymphocytes activate their cytotoxic armamentarium and induce basal keratinocyte apoptosis (2). The susceptibility of basal keratinocytes to CD8<sup>+</sup> T lymphocytes is enhanced through MHC class I expression on keratinocytes triggered by interferon (IFN)gamma (3). The cytotoxic process is mainly mediated by the release of lytic molecules, such as perforin, granzyme B, and granulysin (GNLY) (4–8). The upregulation of perforin and granzyme B has been previously demonstrated in the peripheral blood and lesional skin of patients with lichen planus (4–8). GNLY is a member of the saposin-like lipid-binding protein (SAPLIP) family and has a cytotoxic effect on tumour cells and a variety of microorganisms (9, 10). It is located in the cytotoxic granules of T cells, which are released upon antigen stimulation, and in the cytotoxic granules of natural killer (NK) cells. GNLY presence has only recently been observed in lichen planus lesions, but the expression level of this molecule in peripheral blood and subsequent determination of cells that express this molecule in blood and lesions remains unknown (8). In this study we examined the dynamics of GNLY expression in different cytotoxic subtypes of peripheral blood lymphocytes and in the skin lesions of patients with lichen planus.

### MATERIALS, METHODS AND RESULTS

A total of 30 patients (age 31–70 years, mean age 56 years) with clinically defined and histopathologically confirmed lichen planus were included in study. The control group comprised 20 healthy volunteers, matched by age and sex with an examined group. The study was approved by the local ethics committee and all patients provided informed consent. Mononuclear cells were isolated from peripheral venous blood samples, then fixed, permeabilized and simultaneously labelled with conjugated monoclonal antibodies against surface antigens and GNLY molecule (anti-CD3, anti-CD4, anti-CD8, anti-CD56, anti GNLY; BD Biosciences, Erembodegen, Belgium) according to the protocol (11). Two skin biopsies were obtained from each patient; 1 from the inner border of the lichen planus lesions and the other from uninvolved skin at least 3 cm away from the affected skin. According to the protocol (11), the slides were blocked and then incubated with mouse anti-GNLY monoclonal antibody (Leica Biosystems, Novocastra, UK). Specific binding was detected using the EnVision/DAB+ System (DAKO, Glostrup, Denmark). Diaminobenzidine (DAB) was dispensed on the slides and the slides were then stained with monoclonal antibodies (anti-CD8, anti-CD56; DAKO, Glostrup, Denmark), followed by biotinylated secondary goat anti-mouse antibodies and streptavidin conjugated with alkaline phosphatase. Positive cells were counted under 400× magnification in 5 fields. The results are shown as a percentage of double positively stained cells among all CD8+ T lymphocytes and NK cells, respectively. Statistical analysis was performed using the Statistica 13.2 data analysis software system (StatSoft, Inc., Tulsa, OK, USA). Differences in the values of quantitative variables between the 2 groups were assessed using the Mann-Whitney Utest, whereas differences between 3 groups were evaluated using the Kruskal–Wallis test. Statistical significance was set at p < 0.05. Data are presented as median values and as 25<sup>th</sup>/75<sup>th</sup> percentile.

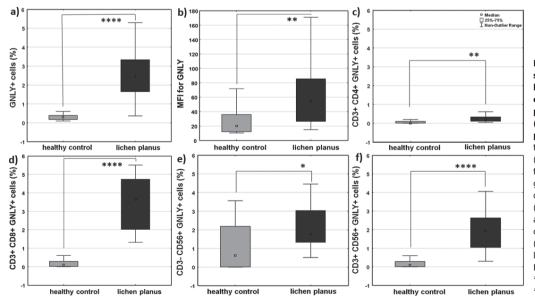

Fig. 1. Granulysin expression in peripheral blood lymphocytes and their cytotoxic subpopulations in patients with lichen planus (median values: 25<sup>th</sup>/75<sup>th</sup> percentile). Boxplots show (a) the percentage of granulysin (GNLY)+ lymphocytes, (b) mean fluorescence intensity (MFI) of granulysin, (c) CD3+CD4+GNLY+ cells, (d) CD3+CD8+GNLY+ cells, (e) CD3<sup>-</sup>CD56<sup>+</sup>GNLY<sup>+</sup> NK cells, and (f) CD3+CD56+GNLY+ NKT cells in healthy volunteers (grey bar) and patients with lichen planus (black bar). Levels of significance: \*p < 0.05, \*p < 0.01, \*\*\*p < 0.001,\*\*\*\*p<0.0001.

This is an open access article under the CC BY-NC license. www.medicaljournals.se/acta Society for Publication of Acta Dermato-Venereologica

doi: 10.2340/00015555-3863 Acta Derm Venereol 2021; 101: adv00499

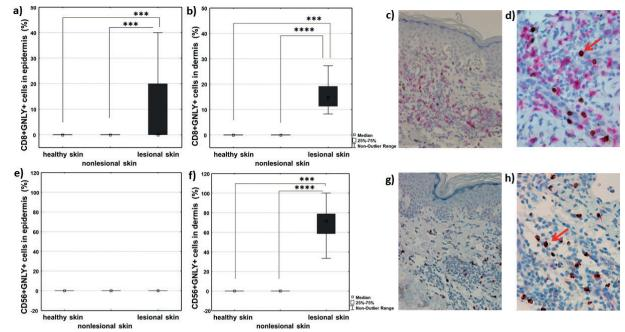

**Fig. 2.** Immunohistochemical evaluation of double-positive (GNLY+CD8+ and GNLY+CD56+) cells in lesional lichen planus skin compared with uninvolved skin and healthy skin. Frequency of CD8+GNLY+ T lymphocytes and CD56+GNLY+ NK cells in healthy skin (*white bar*) non-lesional skin (*grey bar*), and healthy skin (*black bar*) of patients with lichen planus in (a, e) epidermis and (b, f) dermis (median value – 25<sup>th</sup>/75<sup>th</sup> percentile) Levels of significance: \*p < 0.05, \*\*p < 0.01, \*\*\*p < 0.001, \*\*\*\*p < 0.001. Tissue distribution of CD8+GNLY+ (c, d; magnification × 200 and × 400) and CD56+GNLY+ cells (g, h; magnification × 200 and × 400) in lichen planus lesional skin. Surface markers CD8 and CD56 are stained red and granulysin is stained brown. Double-positive CD8+GNLY+ cells and CD56+GNLY+ cells are stained with both colours and indicated by *red arrows*.

The frequency of GNLY+ cells and the mean fluorescence intensity (MFI) for GNLY (representing the mean number of molecules per cell) were higher in the peripheral blood of patients with lichen planus compared with the healthy individuals (Fig. 1a, b). Furthermore, the frequency of cytotoxic cell populations; that is, CD3+CD4+GNLY+ cells, CD3+CD8+GNLY+ cells, CD56+GNLY+ NK cells and CD3<sup>+</sup>CD56<sup>+</sup>GNLY<sup>+</sup> NKT cells was also significantly higher in the peripheral blood of patients with lichen planus (Fig. 1c-f). Interestingly, the frequency of CD3<sup>+</sup>CD8<sup>+</sup>GNLY<sup>+</sup> cells was 5 times higher than that of CD3+CD4+GNLY+ cells in lichen planus, suggesting the importance of CD8+GNLY+ cells in disease pathogenesis (Fig. 1c, d). In lesional skin, there was a significantly higher number of CD8+ cells expressing GNLY in both the epidermis and dermis compared with the complete absence of these cells in the epidermis and dermis of non-lesional and healthy skin (Fig. 2a-d). On the other hand, CD56+GNLY+ cells were not found in the epidermal compartment of lesional lichen planus skin, n or in the non-lesional and healthy skin (Fig. 2e). However, they were abundantly present in dermal lesional infiltrates (Fig. 2f-h), while absent in the dermis of non-lesional and healthy skin (Fig. 2f).

## **DISCUSSION**

The most important event in the pathogenesis of lichen planus is the cytotoxic attack of immune cells on epidermal basal keratinocytes, leading to basal layer disruption (6). Mononuclear cells located close to apoptotic keratinocytes mainly consist of CD8+ T lymphocytes that express the cytolytic molecules perforin and granzyme B (5, 6, 12). Perforin is abundantly found in the epidermis of lichen planus lesional skin, and a significant correlation between the apoptotic index and perforin+ cells has been demonstrated (13). Granzyme B is predominantly

expressed in the epidermis and dermal infiltrates, mainly in CD8<sup>+</sup> T lymphocytes that undergo exocytosis (6). Immunoelectron microscopy has shown that granzyme B molecules are located in the intercellular space adjacent to apoptotic keratinocytes (6). However, the number of granzyme B<sup>+</sup> cells is smaller in lichen planus lesions than in other skin diseases that are also characterized by vacuolar degeneration of the basal epidermal layer, supporting the hypothesis that cytolytic molecules other than granzyme B could also play a role in keratinocyte apoptosis (14).

GNLY has been detected in the skin lesions of Stevens-Johnson syndrome and toxic epidermal necrolysis, both of which are characterized by the vacuolar degeneration of basal keratinocytes (15). It is thus speculated that GNLY could serve as a key mediator of disseminated keratinocyte death (15). Ammar et al. (8) found a significant increase in the expression of GNLY mRNA in lesional lichen planus. In the current study we specified higher abundance of GNLY-expressing CD8+ T lymphocytes in both epidermis and dermis and GNLY-expressing NK cells in dermis in the lesional skin of lichen planus compared with non-lesional and healthy skin, supporting the hypothesis that GNLY could be involved in basal keratinocyte lysis. Systemic upregulation of the cytotoxic armamentarium, specifically of perforin, in the peripheral blood of patients with lichen planus, was demonstrated previously (7). In this study, for the first time, we showed elevated values of GNLY, especially in CD8<sup>+</sup> T lymphocytes, CD56<sup>+</sup> NK cells, and CD3<sup>+</sup>CD56<sup>+</sup> NKT cells in the peripheral blood of patients with lichen planus than in the healthy

controls, suggesting that peripheral blood is a good source of GNLY<sup>+</sup> cytotoxic cells moving towards skin lesions.

In conclusion, the results of this study showed the prevalence of GNLY-expressing cytotoxic cells in the blood and lesions of patients with lichen planus. These results indicate that keratinocyte lysis mediated by GNLY could contribute to basal cell disruption and subsequent disease development, although the exact mechanism needs to be elucidated.

### **ACKNOWLEDGEMENTS**

This work was financially supported by the University of Rijeka Foundation (grant number: biomed-uniri-18-43, investigator: Larisa Prpić Massari, MD, PhD).

The authors have no conflicts of interest to declare.

### **REFERENCES**

- Tziotzios C, Lee JYW, Brier T, Saito R, Hsu CK, Bhargava K, et al. Lichen planus and lichenoid dermatoses: clinical overview and molecular basis. J Am Acad Dermatol 2018; 79: 789–804.
- Carozzo M. Understanding the pathobiology of oral lichen planus. Curr Oral Health Rep 2014; 1: 173–179.
- Shao S, Tsoi LC, Sarkar MK, Xing X, Xue K, Uppala R, et al. IFN-gamma enhances cell-mediated cytotoxicity against keratinocytes via JAK2/STAT1 in lichen planus. Sci Transl Med 2020; 25; 11: eaav7561.
- Lage D, Pimentel VN, Soares TC, Souza EM, Metze K, Cintra ML. Perforin and granzyme B expression in oral and cutaneous lichen planus – a comparative study. J Cutan Pathol

- 2011; 38: 973-978.
- 5. Kaštelan M, Prpić Massari L, Gruber F, Zamolo G, Zauhar G, Coklo M, et al. The role of perforin-mediated apoptosis in lichen planus lesions. Arch Dermatol Res 2004; 296: 226–230.
- Shimizu M, Higaki Y, Higaki M, Kawashima M. The role of granzyme B-expressing CD8-positive T cells in apoptosis of keratinocytes in lichen planus. Arch Dermatol Res 1997; 289: 527–532.
- 7. Prpić Massari L, Kaštelan M, Gruber F, Laskarin G, Sotosek Tokmadzić V, Strbo N, et al. Perforin expression in peripheral blood lymphocytes and skin-infiltrating cells in patients with lichen planus. Br J Dermatol 2004; 151: 433–439.
- Ammar M, Mokni M, Boubaker S, Gaied AE, Osman AB, Luozir H. Involvement of granzyme B and granulysin in the cytotixic response in lichen planus. J Cutan Pathol 2008; 35: 630–634.
- 9. Krensky AM, Clayberg C. Granulysin: a novel host defence molecule. Am J Transplant 2005; 5: 1789–1792.
- Krensky AM, Clayberg C. Biology and clinical relevance of granulysin. Tissue Antigens 2009; 73: 193–198.
- Vicic M, Kastelan M, Sotosek Tokmadžic V, Prpic Massari L. Systemic and local increase of granulysin expression in cytotoxic lymphocytes in severe psoriasis. Acta Derm Venereol 2019; 99: 1136–1142.
- Zhou XJ, Sugerman PB, Savage NW, Walsh LJ, Seymour GJ. Intra-epithelial CD8+ T cells and basement membrane disruption in oral lichen planus. J Oral Pathol Med 2002; 31: 23–27.
- Santoro A, Majorana A, Bardellini E, Gentili F, Festa S, Sapelli P, et al. Cytotoxic molecule expression and epithelial cell apoptosis in oral and cutaneous lichen planus. Am J Clin Pathol 2004; 121: 758–764.
- Hussein MR, Aboulhagag NM, Atta HS, Atta SM. Evaluation of the profile of the immune cell infiltrate in lichen planus, discoid lupus erythematosus, and chronic dermatitis. Pathology 2008; 40: 682–693.
- Chung WH, Hung SI. Recent advances in the genetics and immunology of Stevens-Johnson syndrome and toxic epidermal necrosis. J Dermatol Sci 2012; 66: 190–196.