

A report of orbital metastasis from a urinary bladder adenocarcinoma

*Deepti Yadav, Manpreet Singh, Kirti Gupta¹,
Manpreet Kaur, Pankaj Gupta*

A 60-year-old man presented with sudden-onset proptosis of the left eye and intermittent diplopia of 2 months duration. Ophthalmic examination revealed bilateral eyelid retraction, left eye proptosis and a firm, non-tender mass (2 cm × 1.5 cm) in left supero-medial orbit with restricted extraocular movements. Contrast-enhanced computed tomography showed a well-defined, enhancing antero-medial orbital mass which was removed via anterior orbitotomy approach. The histopathology/immunohistochemistry showed adenocarcinoma; metastasis of urothelial origin. The oncology consultation and metastatic workup revealed a urinary bladder carcinoma with distant metastasis. Our patient expired within 6 months of diagnosis. The ophthalmic symptoms due to orbital metastasis may be the first presentation of some cancer patients.

Key words: Eyelid retraction, orbital metastasis, proptosis, restriction of extraocular movements, urinary bladder adenocarcinoma

Access this article online	
Quick Response Code:	Website: www.ijo.in
	DOI: 10.4103/ijo.IJO_1699_18

Departments of Ophthalmology and ¹Histopathology, Post Graduate Institute of Medical Education and Research, Chandigarh, India

Correspondence to: Dr. Manpreet Singh, Department of Ophthalmology, Advanced Eye Center, Post Graduate Institute of Medical Education and Research, Chandigarh - 160 012, India. E-mail: drmanu83@gmail.com

Manuscript received: 11.10.18; **Revision accepted:** 14.03.19

Orbital metastasis is an uncommon clinical entity present in 2%-5% of cancer patients.^[1-3] Approximately 25% of orbital metastasis present with an occult primary, that is, before the diagnosis of primary malignancy is established.^[1-3] The presenting ophthalmic features include proptosis, diplopia, orbital mass and reduced visual acuity. In males, the prostatic (12%) and lung carcinoma (8%) are common primary sites, whereas in females, the breast carcinoma (53%) tops the list.^[1-3]

The orbital metastasis of urinary bladder carcinoma is rare and occurs late in the disease process.^[4-6] Additionally, the delayed diagnosis imposes a greater management challenge which is frequently associated with a poorer prognosis.^[1,7] Moreover, the trivial systemic symptoms of the patients often get missed, adding to this perplexing scenario.^[4-7] This necessitates a detailed clinical history, thorough local and systemic examination with radiological support, specifically in elderly, presenting with acute onset of orbital features.

Our patient was an elderly male with unilateral proptosis of short duration and restriction of ocular movements with a contrast-enhancing anterior orbital mass. The histopathology of the excised mass revealed a tumor of metastatic origin enabling us to diagnose the primary cancer.

Case Report

A 60-year-old male patient presented with left eye protrusion, diminution of vision and redness of 2 months duration. It was associated with pain, watering and intermittent double vision since 2 weeks. There was no history of significant weight loss, abdominal pain or swellings over other parts of body. He was chronic smoker, occasional alcoholic and was under treatment for hypertension and coronary artery disease. On ophthalmic examination, the best corrected visual acuity was

This is an open access journal, and articles are distributed under the terms of the Creative Commons Attribution-NonCommercial-ShareAlike 4.0 License, which allows others to remix, tweak, and build upon the work non-commercially, as long as appropriate credit is given and the new creations are licensed under the identical terms.

For reprints contact: reprints@medknow.com

Cite this article as: Yadav D, Singh M, Gupta K, Kaur M, Gupta P. A report of orbital metastasis from a urinary bladder adenocarcinoma. *Indian J Ophthalmol* 2019;67:1377-80.

6/6 and 6/12 in right and left eyes, respectively. The left eye showed proptosis of 4 mm (Leudde's exophthalmometry), widened vertical palpebral fissure and mild inferolateral globe dystopia [Fig. 1a and b]. The patient had bilateral upper and left lower eyelid retraction. The palpation revealed a firm, non-tender, localized and immobile mass of 2×1.5 cm in the left superomedial orbit. The adduction and elevation of the left eye were limited [Fig. 1c and d].

At presentation, a contrast-enhanced computed tomography scan of orbits revealed a well-defined, homogenous mass, abutting left globe with marked contrast enhancement [Fig. 2a]. The anterior portion of medial rectus appeared thickened and the optic nerve was not discernible [Fig. 2b]. A working diagnosis of orbital lympho-proliferative disease was kept and a left anterior orbitotomy with in-toto mass excision was performed. The excised mass was sent for histopathological examination.

The slides showed tumor cells arranged in nests and clusters with interconnected trabeculae and intervening fibrovascular tissue [Fig. 3a and b] with morphologic features of an epithelial malignancy. On immunohistochemistry, the cells showed strong expression for cytokeratin 7 [Fig. 3c] and diffuse, strong nuclear positivity for GATA 3 [Fig. 3d], thereby confirming urinary bladder as the likely primary origin. The cells were negative for prostate specific antigen (PSA) excluding prostate gland as primary [Fig. 3e].

A metastatic workup including a chest X-ray, ultrasound abdomen and a positron-emission tomography (PET) scan was subsequently requested. The PET scan showed high metabolic activity and FDG uptake in left orbit, para-aortic lymph nodes, urinary bladder and prostate region, suggestive of metastasis. The oncology opinion revealed a urinary bladder carcinoma. The bilateral eyelid retraction was thought to be part of a paraneoplastic syndrome leading to the thyroid associated ophthalmopathy like effects of antibodies on the orbital receptors.^[8] The patient expired within 6 months of the diagnosis of orbital malignancy.

Discussion

The median survival of patients with orbital metastasis is 6-9 months.^[1,2,7] Transitional cell carcinoma (TCC) is a common urinary bladder malignancy of which, 10%-15% are invasive.^[4,7] Of the invasive TCC, around 50% cause distant metastasis



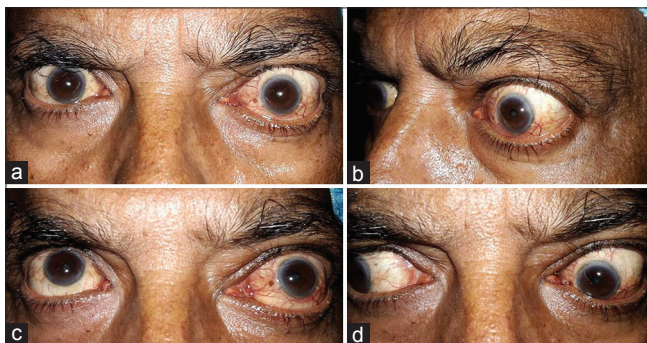

Figure 1: (a) Primary gaze photograph shows bilateral upper eyelid retraction, down and out protrusion of left eye, conjunctival congestion and bilateral temporal flare. (b) Oblique view shows the degree of protrusion and eyelid retraction of left eye. (c) The elevation of the left eye appears limited. (d) The adduction of the left eye appears limited

to the common sites such as lymph nodes, lungs, bones and rarely to orbit, via the Batson valveless venous plexus.^[7,9] Urinary bladder adenocarcinoma is the third most common histological variant accounting for 0.5%-2.0% of all urinary bladder carcinomas.^[10] The adenocarcinomas are almost always invasive, have a poorer prognosis and regardless of the treatment modality; the five-year survival rate is 0%-31%.^[10]

To the best of our knowledge based on the review of literature (English language), this is possibly the first case report of urinary bladder adenocarcinoma with orbital metastasis. We have compiled the previous reported cases of orbital metastasis from urinary bladder carcinoma (urothelial origin) [Table 1]. Of total 17 patients (including our case), 14 (82.4%) were males. The mean age at presentation was 67 years (range 45-78 years) and the time period between the onset of ophthalmic symptoms and detection of primary urinary bladder carcinoma ranged from 3 days to 11 years. However, in six cases, the ophthalmic symptoms appeared prior to or simultaneously with the primary carcinoma.

The clinical presentation of orbital metastasis depends on the orbital or periorbital structures involved. The common symptoms include pain, globe protrusion, diplopia, redness and decreased visual acuity all in rapid progress.^[1,3] Diplopia (88.2%) was the most common presenting complaint followed by proptosis (70.6%) and diminution of vision or vision loss in 8 (47.1%). The other prominent features were limitation of ocular movements, blepharoptosis and pain while occasionally optic disc edema, exudative retinal detachment, uveitis, choroiditis, secondary glaucoma and widening of palpebral fissure.^[3] Of 17 patients mentioned in Table 1, the majority ($n = 12$) died at a mean duration of 3.2 months after the diagnosis of orbital metastasis, and 5 have not clear final status.

A high index of suspicion is critical for an early diagnosis of the orbital metastasis. The above mentioned ophthalmic features, tailored laboratory investigations, appropriate radiology (for extent, dimensions and vascularity) and metastatic workup may provide sufficient diagnostic clues. A PET scan provides sufficient radiological evidence of a metabolically active lesion or tumor with its possible sites of metastasis.

Minimally invasive diagnostic techniques such as ultrasonography guided a fine needle aspiration cytology or an incisional tissue biopsy, from the primary and/or metastatic site, may provide conclusive evidence of the suspected condition. The pathological diagnosis is necessary for initiating anti-cancer treatment in the form of chemotherapy, radiotherapy or immunotherapy.^[7,9,10] The immunohistochemical studies

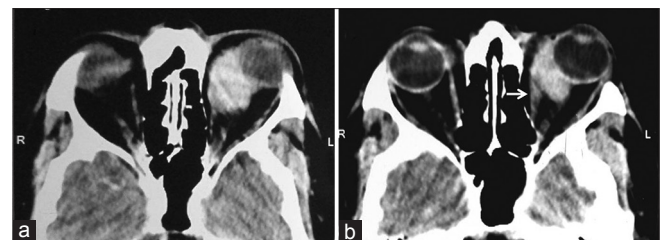

Figure 2: (a) Axial section of contrast-enhanced CT scan (superior orbit) shows a well-defined mass of $2.3 \times 2.7 \times 8.0$ cm abutting left globe with marked contrast enhancement. (b) Mid-orbit level axial scan shows thickened proximal medial rectus muscle with an intraconal retrobulbar component of mass lesion

from the metastatic tumor site and its comparison with the primary tumor may be necessary for a definitive diagnosis.^[6] In conclusion, a sudden-onset proptosis with ocular movement restriction should incite a high-index of suspicion for orbital metastasis, especially in elderly.

Acknowledgements

Professor Jagat Ram, Director, Post Graduate Institute of Medical Education and Research, Chandigarh, India, for his guidance and support.

Table 1: Reported cases of orbital metastasis from urinary bladder carcinoma

Sl. No.	Author/year	Age (years)/gender	Time interval between onset of ophthalmic symptoms and detection of urinary bladder carcinoma	Ophthalmic features	Treatment	Period from ophthalmic symptoms to death	Results/final outcome
1	Smiley/1965	75/M	Orbital lesions appeared simultaneously	Diplopia, proptosis, vision loss	Not mentioned	Not mentioned	Not mentioned
2	Seimiya/1971	55/M	5 months	Left sided swelling, pain (bilateral)	Radiotherapy	8 months	Death
3	Krauss/1982	64/F	15 months	Diplopia, proptosis, pain	Radiotherapy	1 month	Death
4	Prats/1989	58/M	Orbital lesions appeared simultaneously	Diplopia, proptosis, ptosis, hypoesthesia of trigeminal nerve, vision loss	Not mentioned	4 months	Death
5	Anguro/1991	61/M	11 months	Diplopia, proptosis	Not mentioned	1 month	Death
6	Felip/1991	58/M	Orbital lesions appeared simultaneously	Diplopia, ptosis, hypoesthesia of trigeminal nerve, vision loss	Radiotherapy	3 months	Death
7	Felip/1991	62/M	3 years	Diplopia, proptosis, vision loss	Refused for treatment	Not mentioned	Not mentioned
8	Hugkulstone/1994	45/M	Orbital lesions appeared simultaneously	Diplopia, left conjunctival mass, red eye (bilateral)	Not mentioned	5 months	Death
9	Scott/1995	73/M	3 years	Diplopia, proptosis, pain	Radiotherapy + retrobulbar alcohol injection + steroid	13 days	Death
10	Fynn-Thompson/2003	68/M	11 years	Diplopia, proptosis, vision loss	Not mentioned	1 month	Death
11	Chua/2004	78/F	4 years	Diplopia, red eye	Radiotherapy + Chemotherapy	1 month	Death
12	Souza Filho/2004	53/M	3 weeks	Diplopia, proptosis, vision loss	Not mentioned	1 month	Death
13	Shikishima/2006	74/M	3 years	Diplopia, proptosis, red eye, pain, vision loss	Radiotherapy + Chemotherapy	7 months	Death
14	Lin/2007	60/M	8 months	Diplopia, blurred vision, proptosis, chemosis of conjunctiva, global extraocular movements restriction	Chemotherapy	Not mentioned	Not mentioned
15	Magrath/2014	57/F	3 days	Proptosis, decreased vision, global extraocular movements restriction	Palliative care	Not mentioned	Not mentioned
16	Genc 2017	67/M	Orbital lesions appeared simultaneously	Limitation of movements, diminution of vision	Palliative chemotherapy + radiotherapy	Not mentioned	Not mentioned
17	Current case	60/M	1 year	Decreased vision, proptosis, widened palpebral fissure, restriction in ocular motility, diplopia, palpable orbital mass	Chemotherapy	6 months	Death

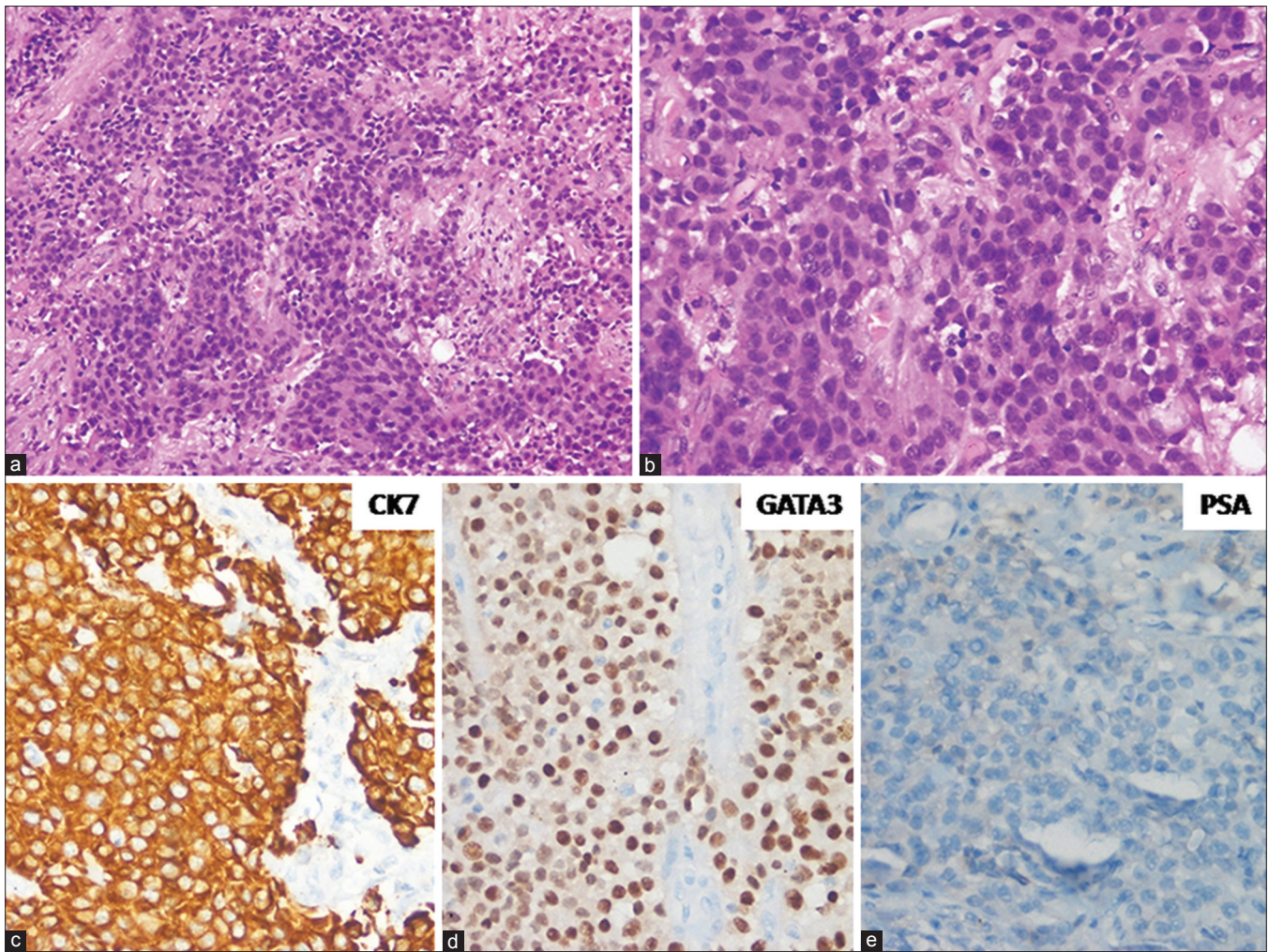

Figure 3: (a) Low magnification demonstrating tumor cells arranged in nest and trabeculae (H and E \times 200). (b) Moderately pleomorphic, round to oval cells with moderate cytoplasm (H and E \times 400). (c) Diffuse strong positivity for cytokeratin 7 (immunoperoxidase \times 400). (d) Diffuse nuclear positivity for GATA 3 (immunoperoxidase \times 400). (e). Tumor cells were negative for PSA (immunoperoxidase \times 400)

Declaration of patient consent

The authors certify that they have obtained all appropriate patient consent forms. In the form the patient(s) has/have given his/her/their consent for his/her/their images and other clinical information to be reported in the journal. The patients understand that their names and initials will not be published and due efforts will be made to conceal their identity, but anonymity cannot be guaranteed.

Financial support and sponsorship

Nil.

Conflicts of interest

There are no conflicts of interest.

References

- Ahmad SM, Esmali B. Metastatic tumors of the orbit and ocular adnexa. *Curr Opin Ophthalmol* 2007;18:405-13.
- Shields JA, Shields CL, Brotman HK, Carvalho C, Perez N, Eagle RC Jr. Cancer metastatic to the orbit: The 2000 Robert M. Curtis Lecture. *Ophthalm Plast Reconstr Surg* 2001;17:346-54.
- Garrity JA, Henderson JW, editors. *Henderson's Orbital Tumors*. 4th ed. Lippincott Williams and Wilkins; 2007; Chapter 17. p. 317-8.
- Smiley SS. An orbital metastasis from the urinary bladder. *Arch Ophthalmol* 1965;74:809-10.
- SooHoo JR, Gonzalez MO, Siomos VJ, Durairaj VD. Urothelial carcinoma with orbital metastasis. *Urology* 2012;80:e45-6.
- Wettach GR, Steele EA. Urothelial cell carcinoma of the bladder presenting as orbital metastasis. *Arch Pathol Lab Med* 2008;132:1224.
- Souza Filho JP, Odashiro AN, Pereira PR, Al-Buloushi A, Codere F, Burnier MN Jr. Orbital metastasis of urinary bladder carcinoma: A clinicopathologic report and review of the literature. *Orbit* 2005;24:269-71.
- Kumar S, Diamond T. Paraneoplastic syndrome-A rare but treatable cause of non-thyroid-related extraocular muscle enlargement. *Orbit* 2018;7:1-6.
- Magrath GN, Proctor CM, Reardon WA, Patel KG, Lentsch EJ, Eiseman AS. Esophageal adenocarcinoma and urothelial carcinoma orbital metastases masquerading as infection. *Orbit* 2015;34:51-5.
- Bennett JK, Wheatley JK, Walton KN. 10-year experience with adenocarcinoma of the bladder. *J Urol* 1984;131:262-3.