# Potential diagnostic pitfalls of bone scintigraphy in transthyretin-related amyloidosis

Dear Editor,

We read with interest the article by Kuria et al. titled, "Bone scintigraphy imaging of cardiac amyloidosis,"[1] in which scintigraphic findings lend credence to the diagnosis of clinically suspected amyloid transthyretin (ATTR)-related cardiac amyloidosis (CA). Nevertheless, several potential pitfalls should be emphasized in the imaging of ATTR-CA by bone scintigraphy (BS) with technetium-99m (99mTc)-labeled bone-seeking radiopharmaceuticals. The tracer methylene diphosphonate (99mTc-MDP) is not recommended for such imaging due to its low sensitivity for detecting ATTR-CA. In the largest multicenter study involving 1217 patients, BS with 3,3-diphosphono-1,2-propanodicarboxylic acid (99mTc-DPD), pyrophosphate (99mTc-PYP), or hydroxy MDP (99mTc-HMDP) had >99% sensitivity and 86% specificity for detecting ATTR-CA, with false-positive scans in patients with light chain (AL) CA (lowering the overall accuracy to 88.2%–89.8%) [Figure 1].<sup>[2]</sup> Besides amyloidosis, abnormal diffuse cardiac

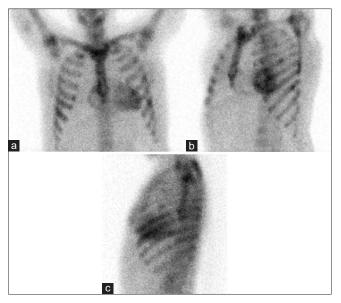

Figure 1: Bone scan performed 3-h after the administration of technetium-99m-hydroxy methylene diphosphonate in a 58-year-old female with systemic/cardiac involvement due to AL amyloidosis associated with multiple myeloma. Moderate diffuse myocardial uptake is seen on anterior (a), left anterior oblique (b), and left lateral (c) planar views of the thorax, presumably due to the high calcium content of amyloid, although this is not common in cardiac amyloidosis-AL. In addition, uptake in the ribs is noted, which was considered to represent bone lesions from multiple myeloma

radiotracer accumulation during BS has been attributed to extensive myocardial infarction, unstable angina pectoris, alcoholic cardiomyopathy, adriamycin-induced cardiotoxicity, pericarditis, pericardial tumors, and hypercalcemia.[3] In addition to uptake in the heart, whole-body BS, especially with <sup>99m</sup>Tc-DPD or <sup>99m</sup>Tc-HMDP, enables localization of extracardiac sites of amyloid deposition. However, abnormal soft tissue and/ or organ uptake of bone-seeking radiopharmaceuticals can be seen in diseases other than amyloidosis.[3] Moreover, it should also be noted that increased extraskeletal accumulation in the region of the heart and/or other soft tissues is not necessarily pathological. In general, diffusely increased soft tissue uptake on BS (including blood-pool activity and accompanied by diffusely decreased skeletal uptake) is observed in chronic renal failure, osteoporosis, bisphosphonate therapy or infiltrated injection, and to problems with the radiopharmaceuticals per se.[3,4] Indeed, a well-known pitfall of 99mTc-PYP imaging is residual/prolonged cardiac blood-pool activity probably due to its slower blood and soft tissue clearance. Single-photon emission computed tomography imaging should be routinely performed to discern myocardial from extracardiac uptake. Radiochemical impurities in 99mTc-labeled radiopharmaceuticals may also cause persistent activity in the cardiac blood pool. Apparent cardiac retention of bone imaging agents accompanied by visualization of other organs has been described in the setting of altered biodistribution, either related to improper radiopharmaceutical preparation (after the addition of dextrose water instead of normal saline) or to drug-radiopharmaceutical interactions following intravenous iron therapy. [4,5] These conditions may lead to erroneous diagnoses [Figures 2 and 3]. A rather underestimated issue, albeit significant in clinical praxis, is that in many articles published in the literature using radiopharmaceuticals, quality control testing of radiopharmaceuticals is not mentioned. Finally, and perhaps most importantly, the exact mechanism of localization of 99mTc-labeled bone-seeking radiopharmaceuticals in ATTR-CA remains unknown (although it has been theorized to be associated with high calcium content in ATTR amyloid).

It is important to emphasize that BS should be used in patients with a high index of suspicion for ATTR-CA, based on clinical data and paraclinical test results; otherwise, the posttest probability may be diluted significantly.

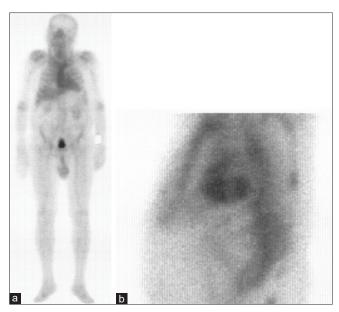

Figure 2: Total-body anterior (a) technetium-99m-hydroxy methylene diphosphonate bone image at 3-h after radiopharmaceutical preparation with dextrose water in an 89-year-old male demonstrates altered distribution with increased uptake in the heart and major blood vessel, liver, and spleen accompanied by decreased bone uptake. The static left lateral image (b) showed cardiac uptake that conformed to the morphology of the left ventricle

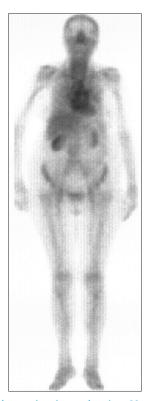

Figure 3: Whole-body anterior view technetium-99m-hydroxy methylene diphosphonate images at 3-h after iv injection in an 82-year-old female who had recently been treated with parenteral iron chelation, shows unexpected findings of significant cardiac, major blood vessel, hepatic, renal, and splenic activity with a reduction in skeletal activity

### Financial support and sponsorship

Nil.

### **Conflicts of interest**

There are no conflicts of interest.

## GEORGIOS MERISTOUDIS, IOANNIS ILIAS<sup>1</sup>, GEORGIA KERAMIDA<sup>2</sup>

Department of Nuclear Medicine, Hippokration General Hospital, Thessaloniki, <sup>1</sup>Department of Endocrinology, Elena Venizelou General Hospital, Athens, Greece, <sup>2</sup>Department of Nuclear Medicine, Royal Brompton and Harefield Hospital, London, United Kingdom

#### Address for correspondence:

Dr. Georgios Meristoudis, Department of Nuclear Medicine, Hippokration General Hospital, Thessaloniki, Greece. E-mail: meristoudis@yahoo.gr

Submission: 03-Mar-20, Revised: 31-Mar-20, Accepted: 14-Apr-20, Published: 22-Jul-20

### **REFERENCES**

- Kuria IM, Gitau SN, Makhdomi KB. Bone scintigraphy imaging of cardiac amyloidosis. World J Nucl Med 2019;18:314-6.
- Gillmore JD, Maurer MS, Falk RH, Merlini G, Damy T, Dispenzieri A, et al. Nonbiopsy Diagnosis of Cardiac Transthyretin Amyloidosis. Circulation 2016;133:2404-12.
- Gnanasegaran G, Cook G, Adamson K, Fogelman I. Patterns, variants, artifacts, and pitfalls in conventional radionuclide bone imaging and SPECT/CT. Semin Nucl Med 2009;39:380-95.
- Vallabhajosula S, Killeen RP, Osborne JR. Altered biodistribution of radiopharmaceuticals: Role of radiochemical/pharmaceutical purity, physiological, and pharmacologic factors. Semin Nucl Med 2010;40:220-41.
- Qutbi M, Shafiei B, Khoshbakht S, Asadi A, Neshandar Asli I. An unexpected and less recognized altered distribution on bone scintigraphy; possibility of 99mTc dextrose complex as a cause. Clin Nucl Med 2017;42:952-7.

This is an open access journal, and articles are distributed under the terms of the Creative Commons Attribution-NonCommercial-ShareAlike 4.0 License, which allows others to remix, tweak, and build upon the work non-commercially, as long as appropriate credit is given and the new creations are licensed under the identical terms.

Access this article online	
Website:	Quick Response Code
www.wjnm.org	
<b>DOI:</b> 10.4103/wjnm.WJNM_25_20	

**How to cite this article:** Meristoudis G, Ilias I, Keramida G. Potential diagnostic pitfalls of bone scintigraphy in transthyretin-related amyloidosis. World J Nucl Med 2020;19:313-4.

© 2020 World Journal of Nuclear Medicine | Published by Wolters Kluwer - Medknow