



OPEN

Beneficial effects of manually assisted chiropractic adjusting instrument in a rabbit model of osteoarthritis

F. M. Conesa-Buendía¹, A. Mediero¹, R. Fujikawa², P. Esbrit¹, F. Mulero³, I. Mahillo-Fernández⁴ & Arantxa Ortega-De Mues²✉

Osteoarthritis (OA) is a degenerative disease characterized by injury of all joint tissues. Our previous study showed that in experimental osteoporosis, chiropractic manipulation (CM) exerts protective effects on bone. We here assessed whether CM might ameliorate OA by improving subchondral bone sclerosis, cartilage integrity and synovitis. Male New-Zealand rabbits underwent knee surgery to induce OA by anterior cruciate ligament injury. CM was performed using the chiropractic instrument ActivatorV 3 times/week for 8 weeks as follows: force 2 setting was applied to the tibial tubercle of the rabbit right hind limb (TM-OA), whereas the corresponding left hind limb received a false manipulation (FM-OA) consisting of ActivatorV firing in the air and slightly touching the tibial tubercle. After sacrifice, subchondral bone integrity was assessed in the tibiae by microCT and histology. Cartilage damage and synovitis were estimated by Mankin's and Krenn's scores, respectively, and histological techniques. Bone mineral density and content in both cortical and trabecular compartments of subchondral bone decreased in OA rabbits compared to controls, but partially reversed in the TM-OA group. Trabecular bone parameters in the latter group also showed a significant improvement compared to FM-OA group. Moreover RANKL, OPG, ALP and TRAP protein expression in subchondral bone significantly decreased in TM-OA rabbits with respect to FM-OA group. CM was associated with lower Mankin's and Krenn's scores and macrophage infiltrate together with a decreased protein expression of pro-inflammatory, fibrotic and angiogenic factors, in TM-OA rabbits with respect to FM-OA. Our results suggest that CM may mitigate OA progression by improving subchondral bone as well as cartilage and synovial membrane status.

Osteoarthritis (OA) is one of the most common chronic diseases affecting all anatomical structures of the joint, namely cartilage, subchondral bone and synovial membrane¹. This disease affects about 15% of the population aged 25–75 years, and its prevalence significantly increases with age, affecting 70% of the population over 65 years².

Although OA has been described as a cartilage disorder, changes in the underlying (subchondral) bone also occur in this disease³. In this sense, different molecular alterations associated with the latter bone remodeling, e.g., in expression of nuclear factor ligand receptor kappa B (RANKL) and osteoprotegerin (OPG), have been described in OA^{4–7}.

Preclinical and clinical studies point to the observed alterations in subchondral bone as an important OA pathogenic factor⁸. In fact, studies in animal models of combined osteoporosis (OP) and OA (OPOA) demonstrate that OP induces cartilage damage⁹. In this setting, the observed significant correlation between deterioration of subchondral bone and cartilage injury indicates that alterations in subchondral microstructure aggravate cartilage damage¹⁰.

¹Bone and Joint Research Unit, Institute of Health Research (IIS-Fundación Jiménez Díaz), Madrid, Spain. ²Madrid College of Chiropractic-Real Centro Universitario Escorial-María Cristina, Paseo de los Alamillos, 2, 28200 San Lorenzo de El Escorial, Madrid, Spain. ³Molecular Imaging Unit, Spanish National Cancer Research Center (CNIO), Madrid, Spain. ⁴Epidemiology and Biostatistics Unit (IIS-Fundación Jiménez Díaz), Madrid, Spain. ✉email: aortega@rcumariacristina.com

Currently, no effective pharmacotherapy is available for OA, and the treatment of OA patients is based on established guidelines for structural conservation of the joints by correcting postures and avoiding joint overloads¹¹. Likewise, good physical activity is recommended since mechanical stimulation can improve the initial stages of OA¹¹.

Extracorporeal shock wave therapy (ESWT) has been described as a novel alternative for the treatment alternative in OA¹². By mechanisms still poorly understood, application of shock waves appears to exert beneficial effects on both chondrocytes and subchondral bone remodeling¹³. However, the intensity of the shock waves applied as well as the duration and pattern of the treatment are variable, thus being difficult to analyze and compare the results obtained in different studies¹⁴. In fact, degenerative effects in joint tissue have been described when using ESWT intensity¹⁵. In this regard, low energy shock wave devices, such as ActivatorV Adjusting Instrument (Activator Methods International, Phoenix, AZ) used for chiropractic manipulation (CM)¹⁶ might be an alternative to ESWT in OA treatment. Compared to ESWT generators, the peak amplitude of the pressure waves generated by ActivatorV is 20-fold smaller¹⁷.

Previous data in cells cultures¹⁷ and synthetic blocks analogous to spinal tissues¹⁸ have demonstrated that the input force exerted by ActivatorV produces a maximum kinetic energy of 0.3 J; which is below the energy necessary to induce tissue damage¹⁹.

Recently, we reported that CM, using ActivatorV, induces an improvement in bone mineral density (BMD) and bone microarchitecture in an experimental rat model of OP²⁰. Considering these previous findings and given the impact of subchondral bone in cartilage damage in OA, we hypothesized that ActivatorV-based CM might prevent the evolution of OA at least in part through the improvement of this bony tissue. In this study, we used male New-Zealand rabbits undergoing knee surgery to induce OA, as a well- characterized animal model²¹.

Materials and methods

Animals. Thirteen male New Zealand rabbits (12–13 weeks of age) (Granja San Bernardo, Pamplona, Spain), were included in the study. Rabbits were placed in cages under standard conditions (room temperature 20 ± 0.5 °C, relative humidity $55 \pm 5\%$, and under 12 h/12 h light/dark photoperiod), given food and water ad libitum and allowed to move without restriction²².

Animal procedures. After 2 weeks of adaptation to our facilities, OA was induced in both knees of each of ten rabbits by anterior cruciate ligament section²¹. The remaining three rabbits were used as healthy controls. The surgery was performed under general anesthesia (intramuscular administration of 20 mg/ml xylazine (Rompun, Bayer, Kiel, Germany) and 50 mg/ml ketamine (Ketolar, Pfizer, Hameln, Germany) at 3:1 ratio), under aseptic conditions in the operating room^{22–24}. After 2 weeks of surgery, CM was performed using ActivatorV at setting 2 with preload of 3.705 lb/inch spring rate applied to the tibial tubercle of the rabbit right hind limb (true manipulation, TM) at a 90° angle from medial to lateral side^{20,25}. The contralateral left hind limb received a false manipulation (FM) consisting of ActivatorV firing in the air and gently touching the tibial tubercle. These procedures were repeated 3 times/week for 8 weeks (Supplementary Fig. S1). At the end of the treatments, animals were sacrificed by an intracardiac injection of 50 mg/kg pentobarbital (Tiobarbital, B. Braun Medical, Barcelona, Spain). Femoral condyles, tibial plateaus and synovial membranes were collected for further histological, immunohistochemical and Western blot analysis or microstructural studies.

Microcomputerized tomography (microCT) analysis of rabbit tibiae. Left and right rabbit tibiae were scanned using a high-resolution microCT system (GE eXplore Locus ICT scanner, GE Healthcare, London, Canada), as previously described²⁰. For subchondral cortical bone, regions of interest (ROIs) were analyzed, starting in the cortical bone edge until the appearance of the first trabeculae, corresponding to approximately 20 slides per sample. For subchondral trabecular bone, a characteristic region in medial posterolateral position was selected²⁶. The reconstructed images of both subchondral cortical and trabecular bone were analyzed using MicroView software, version 2.2 with Advanced Bone Analysis Plus (GE Healthcare, London, Canada)²⁰. Both BMD and bone mineral content (BMC) were evaluated in subchondral cortical and trabecular bone. Moreover, different trabecular parameters, namely bone volume/tissue volume (BV/TV), trabecular thickness (Tb. Th), trabecular number (Tb. N) and trabecular separation (Tb. S) were assessed²⁰.

Macroscopic tissue analysis. Degenerative changes of medial and lateral femoral condyles in the rabbit cartilage were analyzed macroscopically and classified into four grades: 0 = intact surface, 1 = irregular surface; 2 = surface fibrillation, 3 = erosion according to the modified Laverty's grading system²⁷.

Cartilage histopathological alterations. After microCT was performed, left and right tibiae were decalcified with 10% EDTA, pH 7.7, solution for 4 months. Then, the tibiae were cleaved in a sagittal plane along the central portion of the articular surface of each medial tibial plate corresponding to the weight-bearing area, and subsequently embedded in paraffin. Five- μ m tibial sections were stained with safranin O-fast green for histological analysis as previously described²³. Stained sections were evaluated by two independent observers using a modified Mankin's grading score system which analyses four different parameters with a total score up to 21: structure (0–8), proteoglycan staining (0–6), loss of chondrocytes (0–4), and clone formation (0–3)²⁸. The final score of each sample was the average of two independent scores.

Histological synovitis grading. Synovial membranes from both knees of each rabbit were sectioned (5 μ m) and stained with hematoxylin and eosin. Synovitis was evaluated according to the Krenn's score²⁹, assess-

ing lining hyperplasia, activation of synovial stroma related to fibrosis, and tissue infiltration. Each item was evaluated by two blind observers using a subscale of 0–3 points, where 0 indicated absence, 1 mild, 2 intermediate and 3 strong evidence of synovitis, as previously described²⁴. The total score was obtained from the sum of partial grades with a maximum total score of 9^{24,29}.

Immunohistochemical localization of RANKL, OPG and alkaline phosphatase ALP. The distribution pattern of cells expressing RANKL, OPG and ALP was also assessed in paraffin-embedded tibia sections. Briefly, after deparaffination, sections were rehydrated in graded ethanol and incubated in 4% bovine serum albumin (BSA) and 3% sheep serum to block unspecific immunobinding, based on Pérez-Baos et al.²⁴. Mouse monoclonal antibodies against RANKL, ALP (Santa Cruz Biotech, Santa Cruz, CA, USA) or OPG (R&D Systems, Minneapolis, MN, USA) (at 1:200 dilution) were added overnight, at 4 °C. This was followed by incubation with corresponding biotinylated goat anti-mouse IgG (GE Healthcare, Little Chalfont, Buckinghamshire, UK), at 1:200 dilution, and peroxidase ABC with 3,3'-diaminobenzidine tetra-hydrochloride as chromogen (Dako, Glostrup, Denmark). Sections were counterstained with hematoxylin, mounted in DPX medium (VWR International, Leuven, Belgium) and photographed using an automated iScan Coreo slide scanner (Ventana Medical Systems, Oro Valley, AR, USA) as previously described²⁴. Three random areas per slide were selected blinded to group assignment and quantified with Image J software²⁴. Results are expressed as a percentage of positive stained area in relation to the total tissue area. The negative controls involved incubation with an IgG isotype.

Tartrate-resistant acid phosphatase (TRAP) staining. TRAP staining was performed as previously described³⁰. In brief, after deparaffination and 0.1 M acetate buffer, pH 5, washing, sections were incubated with TRAP buffer consisting of: 0.1 M acetate buffer pH 5, 0.3 M sodium tartrate, naphthol AS-MX phosphate (10 mg/ml), 0.1% Triton X-100 and fast red violet LB staining reagent (0.3 mg/ml) for 30 min³⁰. Samples were counterstained with fast green reagent for 45 s, and mounted in DPX (VWR International Ltd, Leuven, Belgium). TRAP-positive cells with three or more nuclei were counted as multinucleated osteoclasts in 5 random high-power fields (400×, bone area 0.04 mm²) per sample in the subchondral bone of each rabbit³¹. Total osteoclasts were expressed as the mean of TRAP positive cells per mm² in each experimental group.

Immunohistochemistry of rabbit macrophages and endothelial cells in synovial membrane. Macrophages were identified in the synovial membrane, using a mouse monoclonal anti-rabbit macrophage antibody (RAM11; Dako, Glostrup, Denmark), according to a previously described protocol³²; whereas endothelial cells were identified with mouse monoclonal CD31 antibody (Abcam, Cambridge, UK), as reported³³. To evaluate both RAM-11 and CD31 positive immune reactivity, sections were photographed using an automated iScan Coreo slide scanner and five random areas per slide were selected, blinded to group assignment, and quantified with Image J software, as previously reported^{24,34}. The results were expressed as percentage of positive area in relation to the total tissue area. An IgG isotype was used as negative control.

Western blot. Proteins from synovial membranes were extracted and processed as described elsewhere^{32,35,36}. Briefly, tissue proteins were extracted with mechanical disintegration of tissue in RIPA buffer, pH 8 (Sigma-Aldrich, St. Louis, MO, USA), supplemented with protease inhibitor cocktail P8340 (Sigma-Aldrich) and phosphatase inhibitor cocktail Set II (Calbiochem, La Jolla, CA, USA). Protein content was determined by bicinchoninic acid (BCA) (Thermo Fisher Scientific, Rockford, IL, USA). Protein extracts (25–60 µg) were separated on 10–15% polyacrylamide-SDS gels under reducing conditions. After electrophoresis, samples were transferred onto nitrocellulose membranes, followed by blocking with 3% BSA in 50 mM Tris-HCl, pH 7.6, and 150 mM NaCl with 0.05% Tween-20. After overnight incubation with mouse polyclonal anti-rabbit VEGF-164 (1:1,000, Abcam, Cambridge, UK), mouse monoclonal anti-rabbit MMP3 (1:1,000, Santa Cruz Biotechnology, Santa Cruz, CA, USA), guinea pig monoclonal anti-rabbit IL1-β (1:150, Cloud-Clone, Houston, TX), mouse polyclonal anti-rabbit TNFα (1:200, Cloud-Clone, Houston, TX, USA) and mouse monoclonal anti-rabbit COX-2 (1:1,000, Santa Cruz Biotechnology, Santa Cruz, CA, USA) at 4 °C; horseradish peroxidase-conjugated anti-mouse IgG (GE Healthcare, Little Chalfont, Buckinghamshire, UK), or anti-guinea pig IgG (Abcam, Cambridge, UK) for appropriate primary antibodies was added for 1 h, at room temperature. As loading control, mouse monoclonal anti-β-actin antibody (Santa Cruz Biotechnology, Santa Cruz, CA, USA) was used. Protein bands were developed with Luminata Crescendo Western HRP detection (Millipore, Billerica, MA, USA), and analyzed by densitometric scanning using Amersham Imager 600 (GE Healthcare Life Sciences, London, Canada).

Statistical analysis. Results were expressed as median and interquartile range (IQR) throughout the text. We used non-parametric Kruskal–Wallis test with a post-hoc correction (Dunn's procedure) for comparison between multiple groups, and Mann–Whitney U test for comparison between two groups. Each limb was analyzed as an independent sample for the studies. $P < 0.05$ was considered significant. Statistical analysis was performed using GraphPad Prism V 5.01 software (GraphPad, La Jolla, CA, USA).

Ethical approval. Animal procedures and experimental protocols followed the guidelines of European Union directives (2010/63/EU), Spanish regulation (RD 53/2013), as well as the Community of Madrid Administration (PROEX REF. 135/16), and were approved by the Animal Research Committee at the IIS-Fundación Jiménez Díaz.

Parameters	Control (n = 6)	FM-OA (n = 10)	TM-OA (n = 10)
Subchondral cortical bone			
BMD (g/cm ³)	5.25 (0.57)	4.64 (0.81)*	4.96 (0.74) [†] *
BMC (g)	0.0075 (0.001)	0.0051 (0.004)*	0.0068 (0.003) [†] *
Subchondral trabecular bone			
BMD (g/cm ³)	2.61 (0.27)	2.16 (0.29)**	2.42 (0.30) [†] *
BMC (g)	0.044 (0.006)	0.035 (0.004)**	0.042 (0.006) [†] *
BV/TV (%)	0.321 (0.027)	0.169 (0.021)*	0.274 (0.095) [†] *
Tb. Th (mm)	0.172 (0.010)	0.146 (0.019)**	0.137 (0.009) [†] ***
Tb. N (mm ⁻¹)	1.848 (0.352)	1.189 (0.168)*	2.009 (0.479) [†]
Tb. Sp (mm)	0.314 (0.136)	0.699 (0.102)*	0.362 (0.139) [†] *

Table 1. Changes in subchondral cortical and trabecular bone measured by microCT. Analysis by microCT of the subchondral cortical and trabecular compartments of subchondral bone in the metaphysis of proximal tibiae of healthy and OA rabbits with false manipulation (FM-OA) or true manipulation (TM-OA). Values are median (IQR). * $p < 0.05$, ** $p < 0.01$, *** $p < 0.001$ vs healthy control, [†] $p < 0.05$ vs FM-OA. P values were obtained using non-parametric Kruskal–Wallis test with a post-hoc correction (Dunn's procedure) for comparison among multiple groups, and Mann–Whitney U test for comparison among two groups.

Results

CM improves microstructural parameters of subchondral bone in OA rabbits. A significant loss of subchondral bone mass was observed in the tibia of the OA group of rabbits compared to control animals at time of sacrifice, as confirmed by microCT. Thus, both BMD and BMC in cortical and trabecular compartments of subchondral bone were lower in FM-OA rabbits than in control rabbits (Table 1). ActivatorV adjustment (TM-OA group) produced an increase in BMD and BMC in both skeletal compartments, without reaching the corresponding values in control animals (Table 1). In addition, in subchondral trabecular tibia of FM-OA rabbits, we found a significant decrease in BV/TV as well as in Tb.N, Tb.S and Tb. Th values, compared to those in healthy controls, which was partially reversed by CM (TM-OA group) (Table 1).

CM counteracts the increase of subchondral bone remodelling in OA rabbits. Immunostaining of ALP, a bone formation marker, increased significantly in the subchondral tibia of FM-OA rabbits, with regards to that in healthy controls, but it significantly decreased—without reaching normal values— in the TM-OA group (Fig. 1A and Supplementary Table 1). Moreover, a similar trend of changes in the number of subchondral bone osteoclasts, as determined by TRAP staining, was revealed in these three groups of rabbits (Fig. 1B and Supplementary Table 1).

Since the RANKL/OPG system has a key role in bone remodelling³⁷, and it has previously been found to be dysregulated in the subchondral bone of OA rabbits^{10,11}, we here explored possible changes in this system induced by CM in our experimental OA model. In the subchondral bone of the tibiae of FM-OA animals, a significant increase in immunostaining for both RANKL and OPG was observed compared to that of healthy rabbits, but it was lower for both factors in the TM-OA group (Fig. 2A and Supplementary Table 1). As a consequence, a significant increase of the RANKL/OPG ratio was observed in the FM-OA rabbit subcondral tibiae, compared to that in healthy controls, which partially normalized in the TM-OA group (Fig. 2B and Supplementary Table 1).

CM modifies cartilage and synovial membrane damage in OA rabbits. We next assessed whether CM was able to modify cartilage damage in this rabbit model of OA, using a macroscopical grading in femoral condyles. Morphological changes such as discoloration due to loss of proteoglycan matrix and erosion were visible in the medial and lateral femoral condyles in OA rabbits, being more pronounced in the medial condyle (Fig. 3A and Supplementary Table 1). However, the severity of this damage was significantly lower in the TM-OA group, compared to the FM-OA group (Fig. 3A and Supplementary Table 1). Furthermore, tibial cartilage degradation was evaluated by Mankin's grading score. As expected, OA rabbit tibiae showed higher Mankin's scores than control rabbits, but this increase was less pronounced in the TM-OA group (Fig. 3B and Supplementary Table 1).

The Krenn's score analysis revealed characteristic lesions in the OA rabbit synovial membrane, including lining thickening, an increment in stromal cellularity and presence of infiltrating cells in the synovial stroma (Fig. 4). Interestingly, the FM-OA group showed a significantly higher Krenn' score than the TM-OA group (Fig. 4A and Supplementary Table 1), mainly at the expense of a decrease in inflammatory cells in the latter group (Fig. 4B and Supplementary Table 1).

CM affects macrophage infiltration in synovial membrane of OA rabbits. Inflammatory infiltration was further confirmed by assessing the presence of macrophages in synovial membrane of OA rabbits. In contrast to healthy controls, FM-OA rabbits showed distinct and abundant RAM11-positive cells in both the synovial stroma and intimal layer (Fig. 5A and Supplementary Table 1). However, this RAM11 positivity in the

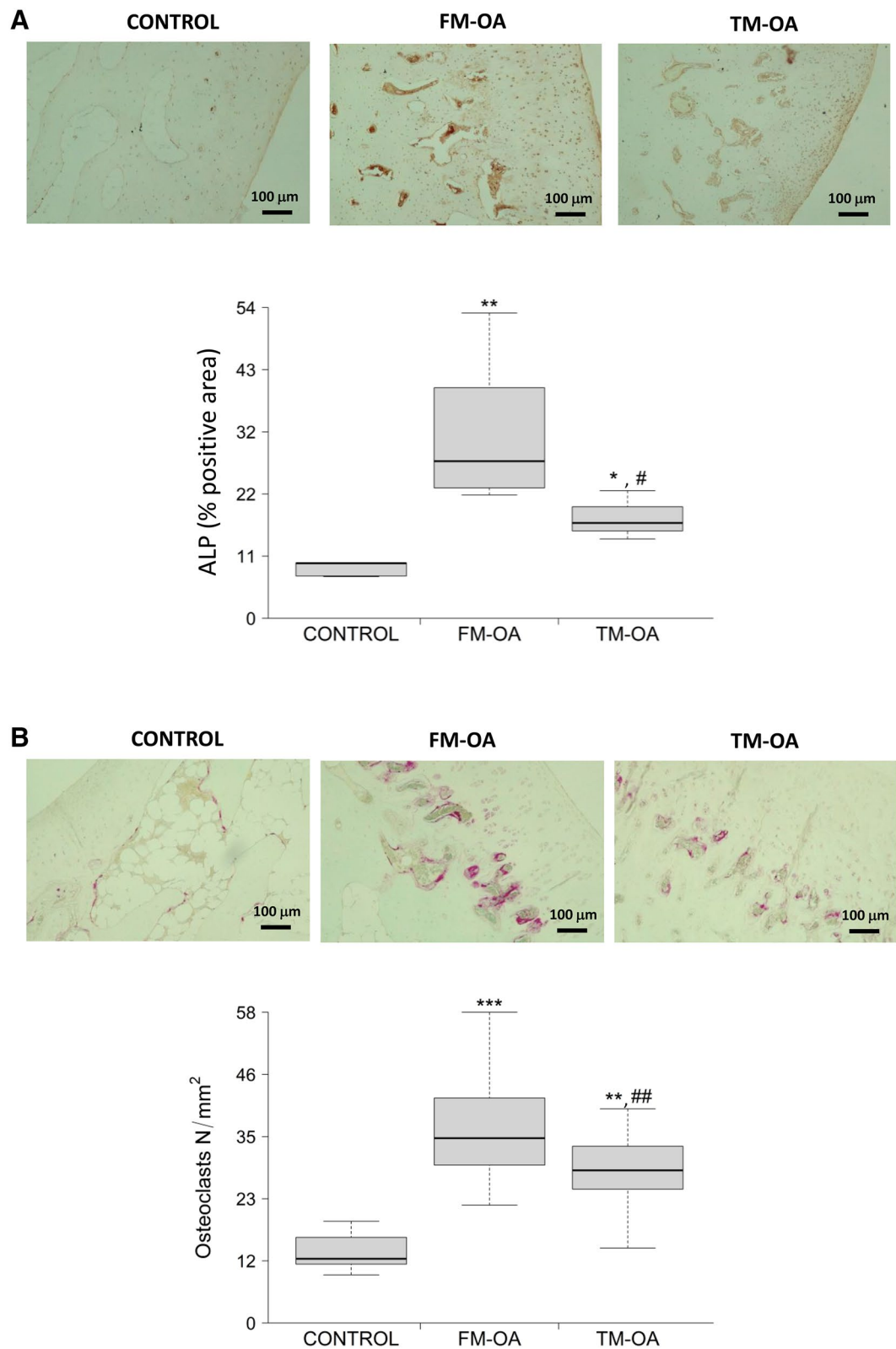

Figure 1. Immunohistochemical evaluation of ALP and TRAP in rabbit subchondral tibia. Immunohistochemistry of ALP (A) and TRAP (B) was performed on paraffin-embedded samples of the subchondral tibia from each group of rabbits as described in the text. Magnification, $\times 10$, scale: 100 μm . Densitometry values of each type of immunostaining are also shown. Values are median (IQR) (Control, $n=6$; FM-OA, $n=10$; and TM-OA, $n=10$). * $p < 0.05$, ** $p < 0.01$, *** $p < 0.001$ vs Control; # $p < 0.05$, ## $p < 0.01$ vs FM-OA. P values were obtained using non-parametric Kruskal–Wallis test with a post-hoc correction (Dunn's procedure) for comparison among multiple groups, and Mann–Whitney U test for comparison between two groups.

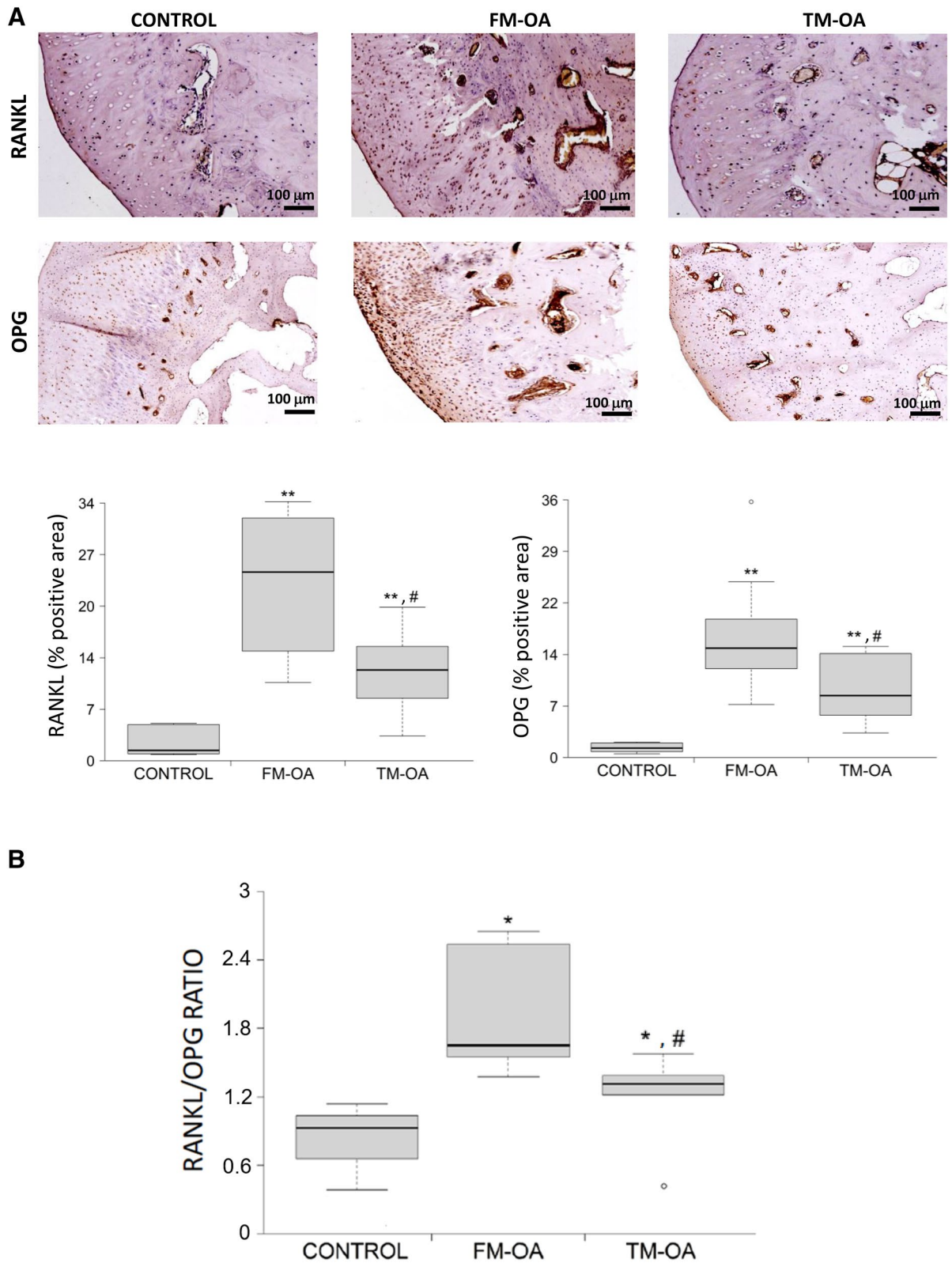

Figure 2. Immunohistochemical analysis of RANKL and OPG in rabbit subchondral tibia. (A) Immunohistochemistry of RANKL and OPG was performed on paraffin-embedded samples of the subchondral tibia from each group of rabbits as described in the text. Magnification, $\times 10$, scale: 100 μm . Corresponding densitometry values are also shown. (B) RANKL/OPG positivity ratio in the subchondral bone of each rabbit group studied. Values are median (IQR) (Control, $n = 6$; FM-OA, $n = 10$; and TM-OA, $n = 10$). * $p < 0.05$, ** $p < 0.01$ vs Control; # $p < 0.05$ vs FM-OA. P values were obtained using non-parametric Kruskal–Wallis test with a post-hoc correction (Dunn’s procedure) for comparison among multiple groups, and Mann–Whitney U test for comparison between two groups.

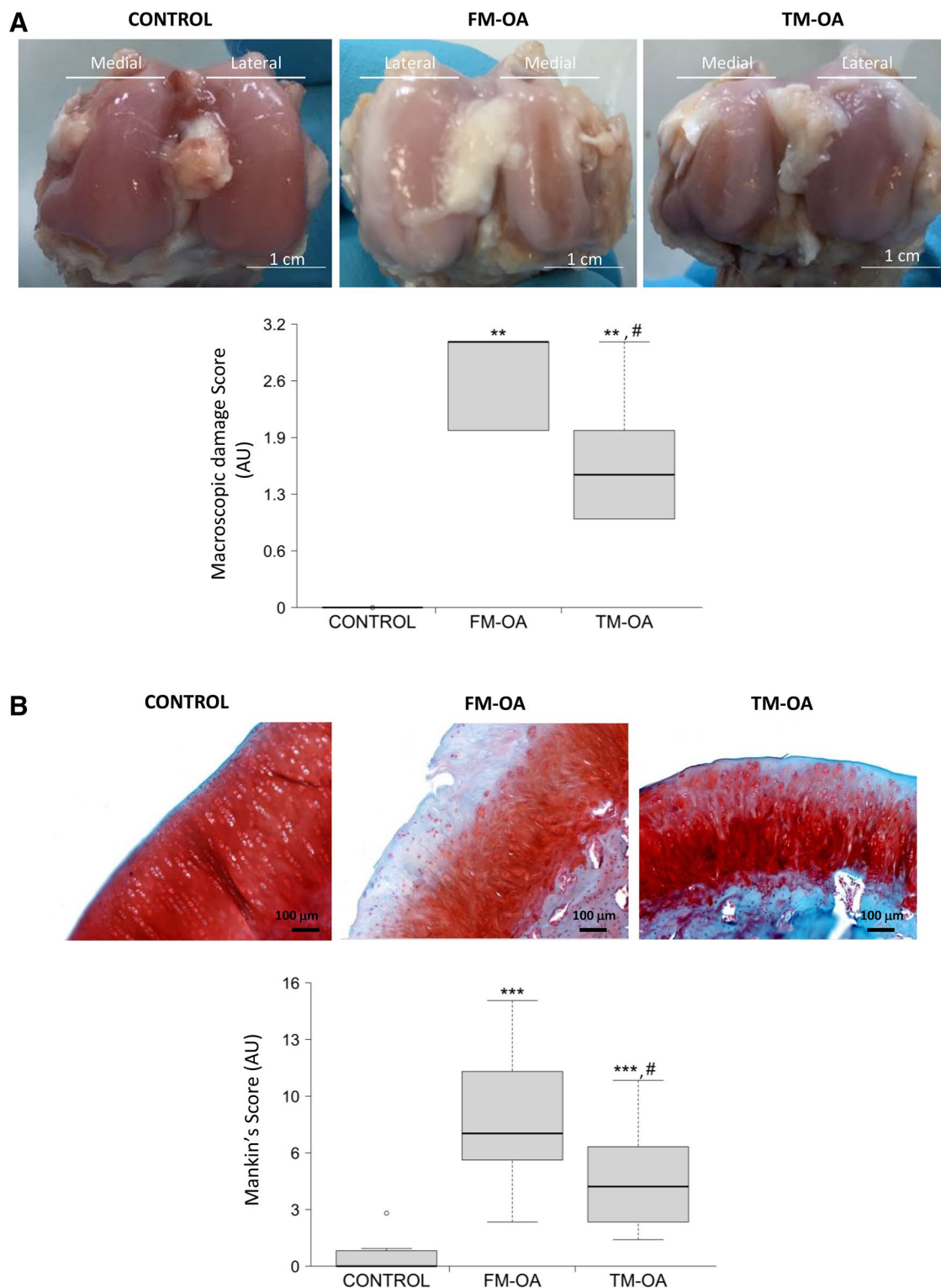

Figure 3. Macroscopic and histological analysis of rabbit cartilage. **(A)** Representative images of femoral cartilages of each group tested. The erosive aspect and brilliance, as well as the presence of osteophytes or other irregularities were assessed in the cartilage tissue. The medial and lateral condyles of each femur are indicated. **(B)** Tibia samples were immunostained with safranin and evaluated by Mankin's score. Damage was evaluated according to the following parameters: proteoglycan loss (by safranin staining), tissue erosion, chondrocytes organization or clone formation, and vascular infiltrate. Mankin's values are shown in the corresponding bar graphic. Values are median (IQR) (Control, $n=6$; FM-OA, $n=10$; and TM-OA, $n=10$). * $p < 0.05$, ** $p < 0.01$, *** $p < 0.001$ vs control; # $p < 0.05$ vs FM-OA. P values were obtained using non-parametric Kruskal–Wallis test with a post-hoc correction (Dunn's procedure) for comparison among multiple groups, and Mann–Whitney U test for comparison between two groups.

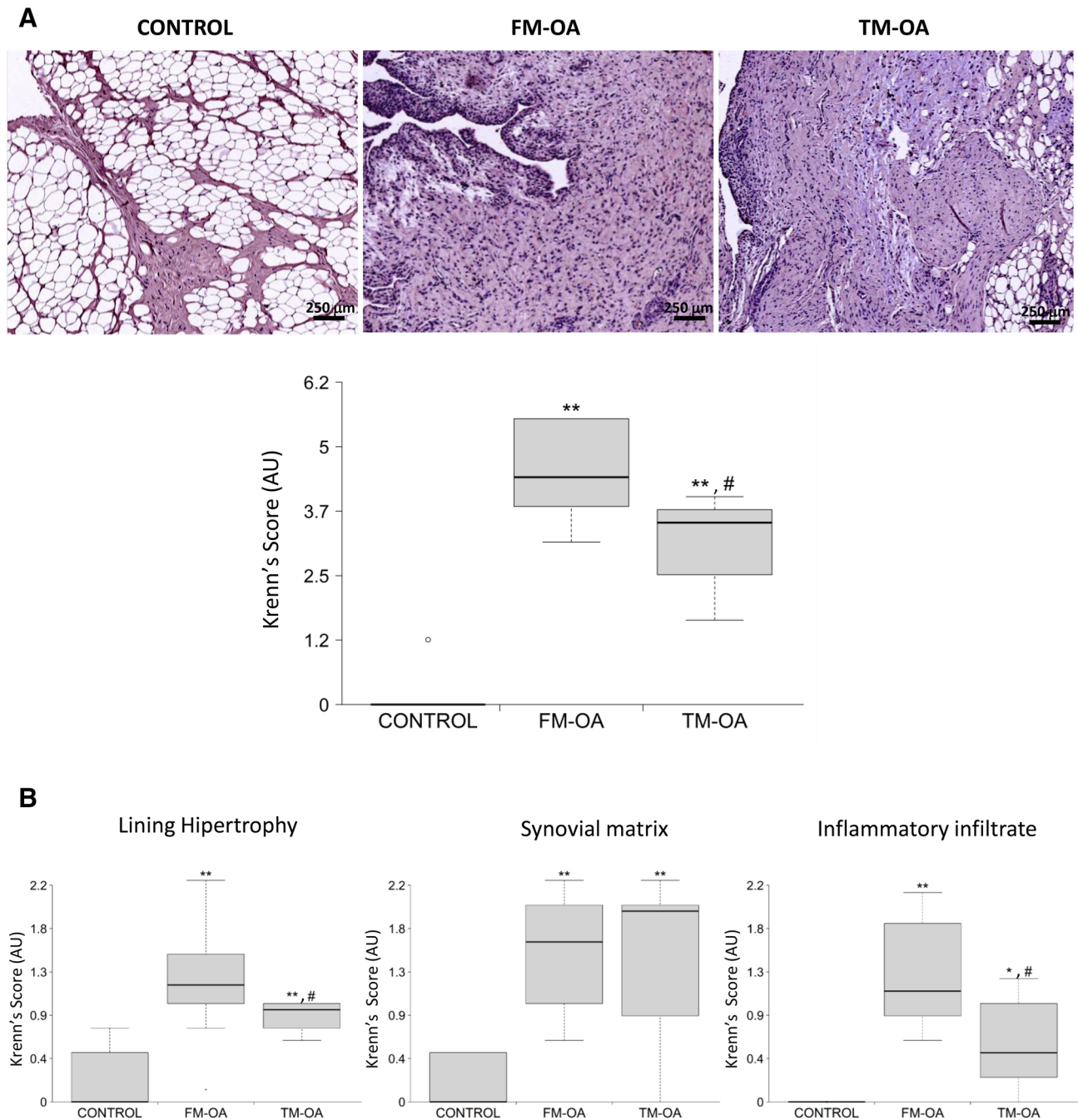

Figure 4. Synovitis grading in rabbit synovial membrane. **(A)** Representative sections of synovium stained with hematoxylin and eosin. Magnification: $\times 4$, scale: 250 μ m. Global synovitis score quantification according to Krenn's score is shown. **(B)** Changes in different parameters analyzed separately according to Krenn's score. Values are median (IQR) (Control, n = 6; FM-OA, n = 10; and TM-OA, n = 10). *p < 0.05, **p < 0.01 vs control; #p < 0.05 vs FM-OA. P values were obtained using non-parametric Kruskal–Wallis test with a post-hoc correction (Dunn's procedure) for comparison among multiple groups, and Mann–Whitney U test for comparison between two groups.

synovial membrane significantly decreased in the TM-OA group, although it was still significantly higher than in healthy rabbits (Fig. 5B and Supplementary Table 1).

We next explored whether CM might be able to modify the expression of pro-inflammatory cytokines, namely IL1- β , TNF α and COX-2, in the synovial membrane of OA rabbits. Using Western blot analysis, OA was found to induce a marked increase of all these pro-inflammatory mediators in comparison to those in control animals, but this increase was significantly attenuated in the TM-OA group (Fig. 6, Supplementary Fig. S2 and Supplementary Table 1).

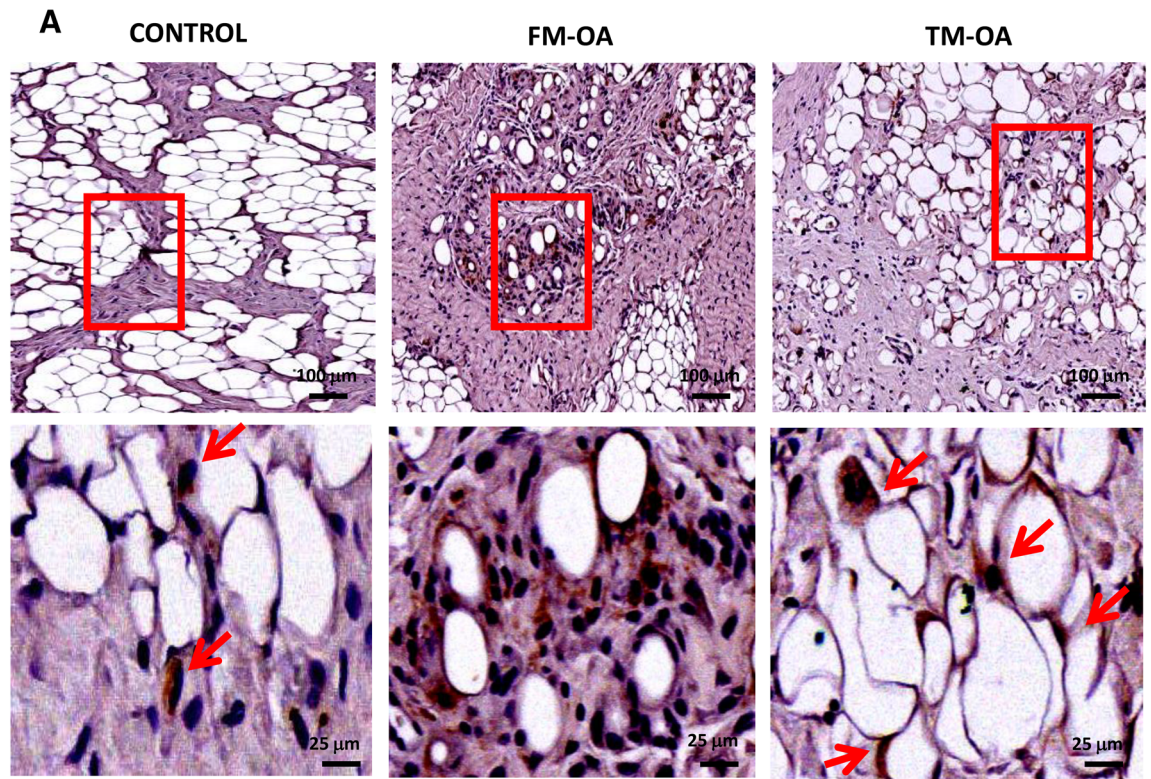

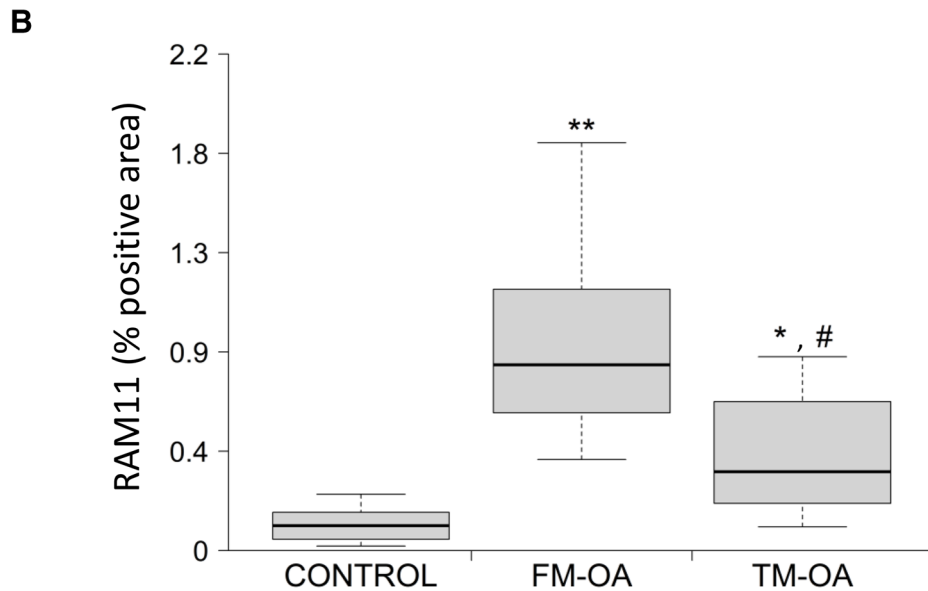

Figure 5. Evaluation of macrophage infiltrate in the rabbit synovial membrane. (A) Immunohistochemistry of representative synovium sections from each rabbit group studied, using anti-rabbit macrophage antibody RAM11. Magnification: $\times 10$ (top images), $\times 40$ (bottom images). Scale: 100 μm (top images), 25 μm (bottom images). (B) Corresponding densitometric analysis of RAM11 staining in the synovium of each group of animals. Values are median (IQR) (Control, $n = 6$; FM-OA, $n = 10$; and TM-OA, $n = 10$). * $p < 0.05$, ** $p < 0.01$ vs control; # $p < 0.05$ vs FM-OA. P values were obtained using non-parametric Kruskal–Wallis test with a post-hoc correction (Dunn’s procedure) for comparison among multiple groups, and Mann–Whitney U test for comparison between two groups.

CM effects on synovial fibrosis and angiogenesis of OA rabbits. We also investigated the putative effects of CM on extracellular matrix formation and remodelling in synovial membrane of OA rabbits. We found an enhanced protein expression of MMP-3 and Col VI in OA animals compared to the control group, which

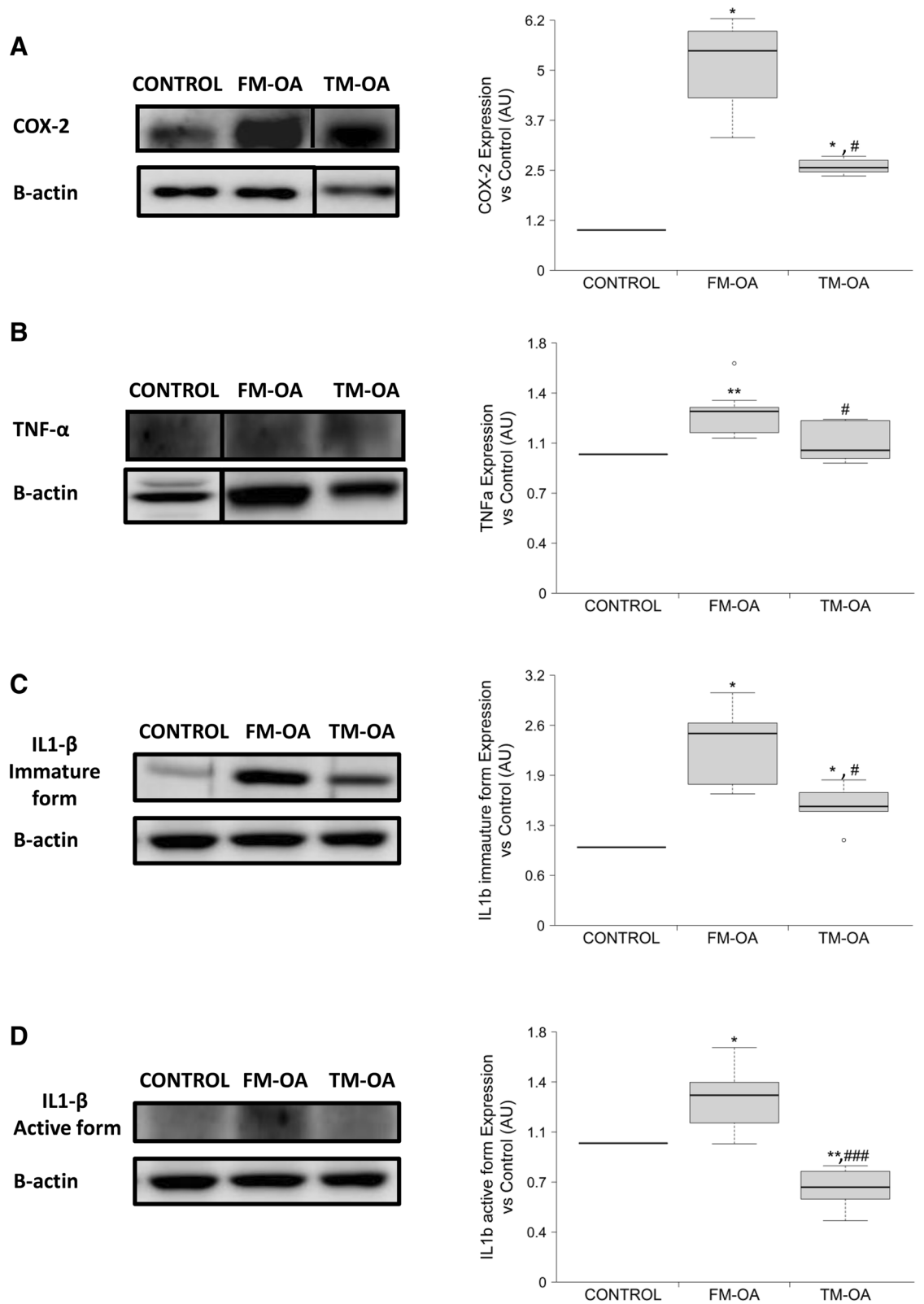

Figure 6. Presence of several proinflammatory mediators in rabbit synovial membrane. COX-2 (A), TNF α (B), and immature (C) and active (D) IL-1 β protein expression were analyzed by Western blot in synovial membrane protein extracts from each experimental group studied. The dividing line (A,B) indicates that the samples derive from the same experiment and that gels/blots were processed in parallel. For simplicity, full-length blots are presented separately in Supplementary Fig. S2. Data are relative intensities of each protein signal normalized to that of β -actin for each experimental group, compared to the corresponding value in control (expressed as n-fold). Values are median (IQR) (Control, n=6; FM-OA, n=10; and TM-OA, n=10). * $p < 0.05$, ** $p < 0.01$ vs Control; # $p < 0.05$, ### $p < 0.001$ vs FM-OA. P values were obtained using non-parametric Kruskal–Wallis test with a post-hoc correction (Dunn’s procedure) for comparison among multiple groups, and Mann–Whitney U test for comparison between two groups.

was significantly lower in the TM-OA group than in the FM-OA group (Fig. 7A,B, Supplementary Fig. S3 and Supplementary Table 1).

Inflammation and angiogenesis in the synovium are closely integrated processes in the pathogenesis of OA progression³⁸. In OA rabbits, we found that synovial membranes exhibited an increased protein expression of VEGF—an angiogenic factor—in comparison to that in control rabbits; this increase was significantly attenuated in the TM-OA group (Fig. 7C, Supplementary Fig. S3 and Supplementary Table 1). Moreover, the presence of vessels in the synovial tissue of OA rabbits was studied by CD31 immunostaining. A significant increase of CD31-positivity was found to occur in both OA groups studied, compared to that in control animals, but it was more dramatic in FM-OA rabbits (Fig. 7D and Supplementary Table 1).

Discussion

The anterior cruciate ligament transection model is a well-known model in OA research³⁹. The joint destabilization induced by this procedure leads to a rapid and severe degradation of articular cartilage, and also to subchondral bone changes³⁹. In the present study, the observed positive effects of CM in this OA model in rabbits seem to support the association between subchondral bone remodeling and cartilage tissue integrity. Moreover, CM positively affected several OA-related changes in the synovial membrane, including inflammation and angiogenesis and extracellular matrix remodeling, in this animal model.

In this rabbit model, demineralization of the subchondral bone associated with OA was found to be reversed by CM, in agreement with our previous findings in a rat osteoporosis model²⁰. Consistent results have previously been reported by using EWST in postmenopausal women with lumbar and femoral OP⁴⁰. In the latter study, it was hypothesized that EWST stimulation would induce the expression of osteogenic growth factors, enhancing the activity of osteoblasts and/or inhibiting the differentiation of osteoclasts and bone resorption⁴⁰. In this regard, the present study shows a CM-related increase in ALP, an osteoblastic marker, but a reduction of TRAP-positive osteoclasts together with a decreased RANKL/OPG ratio in subchondral bone of the TM-OA group as compared to the FM-OA group. Of note, the latter ratio has been suggested to be a possible target in OA therapy⁴¹. Our findings in this OA model thus suggest that the beneficial effects of CM on subchondral bone remodeling can be exerted by affecting both osteoblasts and osteoclasts.

In the present OA model, subchondral bone microarchitecture was also positively affected by CM as shown when comparing TM-OA and FM-OA groups at this tissue level. Specifically, an increase in Tb.N and a reduction in Th.S in the trabecular compartment were observed in the former group compared to the latter group of rabbits. This was consistent with our previous findings in trabecular bone of osteoporotic rats undergoing a similar ActivatorV treatment²⁰. In contrast to the aforementioned study in rats, though, in the present OA model we also observed a decreased Tb.Th in the subchondral tibiae of FM-OA rabbits, which failed to improve in the TM-OA group. However, Tb.Th is a parameter that tends to be overestimated in rats^{42,43}. The apparent inefficiency of CM on affecting Tb.Th in our present OA model might be related to the fact that a large voxel size in the case of the rabbit tibia determines image pixelation, which imposes uncertainty when measuring the binarized surface thickness⁴³. Moreover, the anatomical differences between the rabbit and rat tibia is another factor which might explain the differences in the CM-induced changes observed in trabecular bone structure by microCT between our earlier report and the present study⁴⁴. In any case, the observed increase in the number of trabeculae induced by CM in OA rabbits could compensate the reduction in their thickness, producing a general improvement in the mechanical properties of the subchondral bone in this setting. In this regard, some studies have reported that subchondral bone provides structural support to the overlying articular cartilage and plays an important role in the development of cartilage lesions associated to OA¹. Indeed, the improvement of subchondral bone following administration of anti-resorptive agents, namely bisphosphonates, has been shown to prevent cartilage damage progression in OA⁴⁵. In the present rabbit model, the positive effects of CM on subchondral bone were associated with less cartilage deterioration, both at macroscopic level in the femur and by Mankin's score in the tibia, in OA rabbits. This chondroprotective effect associated with ActivatorV treatment is consistent with previous data using ESWT in rats⁴⁶.

The true mechanisms whereby CM could exert these observed beneficial effects on damaged cartilage are unknown. Likely candidates as signaling molecules for a cross-talk between subchondral bone and articular cartilage in OA include bone remodeling factors targeting chondrocytes⁴⁷. A previous study has suggested that the antiresorptive and chondroprotective effects of ESWT are a consequence of changes in mechanotransduction triggering different biological responses, such as anti-inflammatory processes, promotion of cell proliferation and neovascularization, thus favoring tissue regeneration and repair⁴⁸. In addition, it has been speculated that the mechanical impulse generated by ActivatorV and the associated joint movement during spinal manipulative therapy could modulate the entry of sensory afferences (mechanoreceptors) to the central nervous system with subsequent modulation of muscle tension¹⁹. This muscular tension could achieve considerable articular reconditioning, relieving the overload to which the knee is exposed and thus, improving the status of the damaged cartilage in the context of OA.

The joint structure improvement triggered by CM in OA rabbits might be related to the parallel decreased synovitis, as shown by less macrophage infiltrate and lower levels of pro-inflammatory cytokines in the synovial membrane of these treated animals. In this regard, it has been proposed that components of the extracellular matrix might leak from the damaged cartilage into the synovial fluid and activate synovial macrophages⁴⁹. This activation would lead to the release of proinflammatory cytokines and matrix metalloproteinases, generating a vicious circle of inflammation and cartilage breakdown⁴⁹. In addition, recent data have shown that activated macrophages in the synovial membrane produce growth factors and chemokines promoting endothelial cell adhesion, and angiogenesis⁵⁰. We here found that CM reduced neo-vascularization of synovial membrane associated with a reduction of inflammatory cells and an improvement of the deteriorated articular cartilage in OA rabbits.

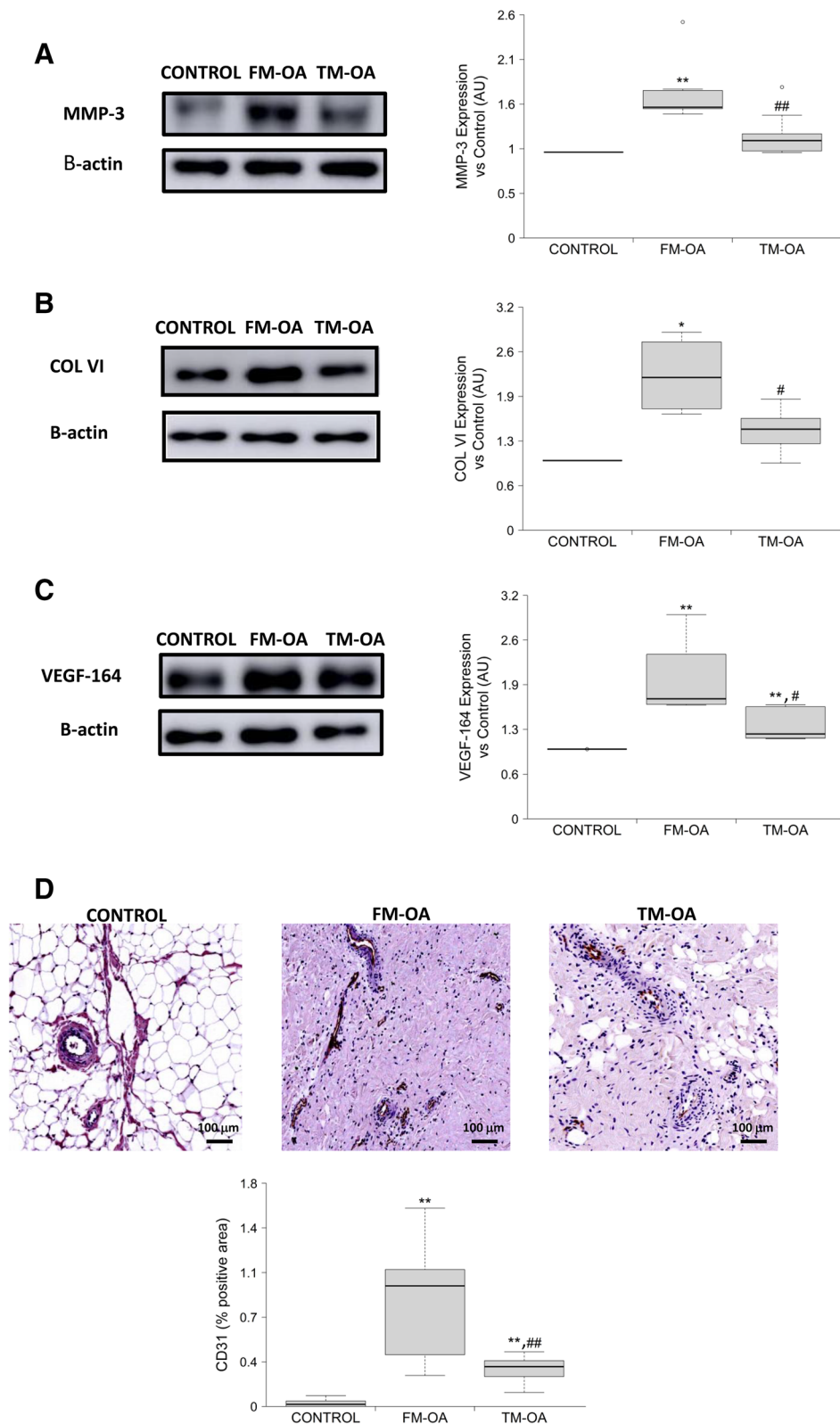

Figure 7. Protein expression of fibrotic and angiogenic markers in rabbit synovial membrane. MMP-3 (A), COL VI (B) and VEGF-164 (C) protein expression in synovial membranes from each animal group of rabbits studied in synovial protein extracts by Western blot. For simplicity, full-length blots are presented separately in Supplementary Fig. S3. Data are relative intensities of the protein signal normalized to that of β -actin for each experimental group, compared to the corresponding value in control (expressed as n-fold). (D) Immunohistochemistry of CD31 in representative synovium sections from each rabbit group studied. Magnification: $\times 10$, scale: 100 μ m. Quantitative results of corresponding densitometric analysis are shown in the bar graphic. Values are median (IQR) (Control, $n = 6$; FM-OA, $n = 10$; and TM-OA, $n = 10$) * $p < 0.05$, ** $p < 0.01$ vs Control; * $p < 0.05$, ** $p < 0.01$ vs FM-OA. P values were obtained using non-parametric Kruskal–Wallis test with a post-hoc correction (Dunn’s procedure) for comparison among multiple groups, and Mann–Whitney U test for comparison between two groups.

Recent studies have also shown that cytokines such as IL1- β and TNF- α produced by activated synoviocytes regulate the expression of metalloproteinases⁵¹. Our findings demonstrate that the observed elevated collagen VI and MMP-3 in the synovium of OA rabbits were significantly diminished by CM. As a note of interest in this respect, a recent study has shown that ESWT protected cartilage from biomechanical damage and prevented subchondral sclerosis through regulation of metalloproteinases in another model of OA⁵². Taken together, present data suggest that CM contributes to maintaining the synovial membrane structure through the combined reduction of metalloproteinases, angiogenesis and inflammatory infiltration, resulting in an improvement of the damaged joint in OA rabbits.

This study, however, presents some weaknesses and limitations. Thus, the results of the current study obtained in rabbits may not be translatable to humans due to the marked differences in joint biomechanics and gait of these animals compared to humans⁵³. In addition, the number of animals used in this study was small, which may cause bias in statistical analysis and limits the statistical power in some analyzed parameters. In line with the above, further studies are strongly recommended to establish the role of CM in OA improvement as suggested by our present data.

In conclusion, the present study in rabbits suggests that CM may retard the progression of OA through an improvement of subchondral bone status and cartilage damage, associated with an ameliorated synovial damage.

Received: 3 December 2019; Accepted: 20 July 2020

Published online: 06 August 2020

References

- Sellam, J., Herrero-Beaumont, G. & Berenbaum, F. Osteoarthritis: Pathogenesis, clinical aspects and diagnosis. In *EularCompendium on Rheumatic Diseases* (eds Bijlsma, J. W. J. *et al.*) 444–463 (BMJ Group, London, 2009).
- Guilak, F. Biomechanical factors in osteoarthritis. *Best Pract. Res. Clin. Rheumatol.* **25**, 815–823 (2011).
- Muraoka, T., Hagino, H., Okano, T., Enokida, M. & Teshima, R. Role of subchondral bone in osteoarthritis development: A comparative study of two strains of guinea pigs with and without spontaneously occurring osteoarthritis. *Arthritis Rheum.* **56**, 3366–3374 (2007).
- Chappard, C. *et al.* Subchondral bone micro-architectural alterations in osteoarthritis: A synchrotron micro-computed tomography study. *Osteoarthr. Cartil.* **14**, 215–223 (2006).
- Messent, E. A., Ward, R. J., Tonkin, C. J. & Buckland-Wright, C. Cancellous bone differences between knees with early, definite and advanced joint space loss; a comparative quantitative macroradiographic study. *Osteoarthr. Cartil.* **13**, 39–47 (2005).
- Karsdal, M. A. *et al.* Should subchondral bone turnover be targeted when treating osteoarthritis?. *Osteoarthr. Cartil.* **16**, 638–646 (2008).
- Tat, S. K. *et al.* The differential expression of osteoprotegerin (OPG) and receptor activator of nuclear factor kappaB ligand (RANKL) in human osteoarthritic subchondral bone osteoblasts is an indicator of the metabolic state of these disease cells. *Clin. Exp. Rheumatol.* **26**, 295–304 (2008).
- Cake, M. A. *et al.* Ovariectomy alters the structural and biomechanical properties of ovine femoro-tibial articular cartilage and increases cartilage iNOS. *Osteoarthr. Cartil.* **13**, 1066–1075 (2005).
- Oestergaard, S. *et al.* Effects of ovariectomy and estrogen therapy on type II collagen degradation and structural integrity of articular cartilage in rats: Implications of the time of initiation. *Arthritis Rheum.* **54**, 2441–2451 (2006).
- Bellido, M. *et al.* Improving subchondral bone integrity reduces progression of cartilage damage in experimental osteoarthritis preceded by osteoporosis. *Osteoarthr. Cartil.* **19**, 1228–1236 (2011).
- Anwer, S., Alghadir, A., Zafar, H. & Brismée, J. M. Effects of orthopaedic manual therapy in knee osteoarthritis: A systematic review and meta-analysis. *Physiotherapy.* **104**, 264–276 (2018).
- Mittermayr, R. *et al.* Extracorporeal shock wave therapy (ESWT) for wound healing: Technology, mechanisms, and clinical efficacy. *Wound Repair Regen.* **20**, 456–465 (2012).
- Wang, C. J., Sun, Y. C., Siu, K. K. & Wu, C. T. Extracorporeal shockwave therapy shows site-specific effects in osteoarthritis of the knee in rats. *J. Surg. Res.* **183**, 612–619 (2013).
- Ji, Q., Wang, P. & He, C. Extracorporeal shockwave therapy as a novel and potential treatment for degenerative cartilage and bone disease: Osteoarthritis. A qualitative analysis of the literature. *Prog. Biophys. Mol. Biol.* **121**, 255–265 (2016).
- Wang, C. J., Hsu, S. L., Weng, L. H., Sun, Y. C. & Wang, F. S. Extracorporeal shockwave therapy shows a number of treatment related chondroprotective effect in osteoarthritis of the knee in rats. *BMC Musculoskelet. Disord.* **28**, 14–44 (2013).
- Song, X. J., Gan, Q., Cao, J. L., Wang, Z. B. & Rupert, R. L. Spinal manipulation reduces pain and hyperalgesia after lumbar intervertebral foramen inflammation in the rat. *J. Manip. Physiol. Ther.* **29**, 5–13 (2006).
- Liebschner, M. A., Chun, K., Kim, N. & Ehni, B. In vitro biochemical evaluation of single impulse and repetitive mechanical shock wave devices utilized for spinal manipulative therapy. *Ann. Biomed. Eng.* **42**, 2524–2536 (2014).
- Colloca, C. J. *et al.* Comparison of mechanical force of manually assisted chiropractic adjusting instruments. *J. Manip. Physiol. Ther.* **28**, 414–422 (2005).
- Fuhr, A. W. & Smith, D. B. Accuracy of piezoelectric accelerometers measuring displacement of a spinal adjusting instrument. *J. Manip. Physiol. Ther.* **9**, 15–21 (1986).
- López-Herradón, A. *et al.* Impact of chiropractic manipulation on bone and skeletal muscle of ovariectomized rats. *Calcif. Tissue Int.* **101**, 519–529 (2017).
- Li, F. *et al.* Section of the anterior cruciate ligament in the rabbit as animal model for osteoarthritis progression. *Int. Orthop.* **40**, 407–416 (2016).
- Bellido, M. *et al.* Subchondral bone microstructural damage by increased remodelling aggravates experimental osteoarthritis preceded by osteoporosis. *Arthritis Res. Ther.* **12**(4), R152 (2010).
- Lugo, L. *et al.* Effects of PTH [1–34] on synoviopathy in an experimental model of osteoarthritis preceded by osteoporosis. *Osteoarthr. Cartil.* **20**(12), 1619–1630 (2012).
- Pérez-Baos, S. *et al.* Inhibition of pSTAT1 by tofacitinib accounts for the early improvement of experimental chronic synovitis. *J. Inflamm. (Lond.)* **16**, 2 (2019).
- Trierweiler, J., Gottert, D. N. & Gehlen, G. Evaluation of mechanical allodynia in an animal immobilization model using the von Frey method. *J. Manip. Physiol. Ther.* **35**, 18–25 (2012).
- Serink, R. T., Nachemson, A. & Hansson, G. The effect of impact loading on rabbit knee joints. *Acta Orthop. Scand.* **48**, 250–262 (1977).

27. Laverty, S., Girad, C. A., Williams, J. M., Hunziker, E. B. & Pritzker, K. P. The OARSI histopathology initiative—recommendations for histological assessments of osteoarthritis in the rabbit. *Osteoarthr. Cartil.* **18**, 53–65 (2010).
28. Tiralocche, G. *et al.* Effect of oral glucosamine on cartilage degradation in a rabbit model of osteoarthritis. *Arthritis Rheum.* **52**, 1118–1128 (2005).
29. Krenn, V. *et al.* Grading of chronic synovitis—a histopathological grading system for molecular and diagnostic pathology. *Pathol. Res. Pract.* **198**, 317–325 (2002).
30. Conesa-Buendía, F. M. *et al.* Tenofovir causes bone loss via decreased bone formation and increased bone resorption, which can be counteracted by dipyridamole in mice. *J. Bone Miner. Res.* **34**, 923–938 (2019).
31. Yasuda, H. *et al.* A novel molecular mechanism modulating osteoclast differentiation and function. *Bone* **25**(1), 109–113 (1999).
32. Larrañaga-Vera, A. *et al.* Increased synovial lipodystrophy induced by high fat diet aggravates synovitis in experimental osteoarthritis. *Arthritis Res. Ther.* **19**, 264–277 (2017).
33. Naredo, E. *et al.* Validation of musculoskeletal ultrasound in the assessment of experimental gout synovitis. *Ultrasound. Med. Biol.* **44**, 1516–1524 (2018).
34. Pérez-Baos, S. *et al.* Tofacitinib restores the inhibition of reverse cholesterol transport induced by inflammation: Understanding the lipid paradox associated with rheumatoid arthritis. *Br. J. Pharmacol.* **174**(18), 3018–3031 (2017).
35. Alvarez-Soria, M. A. *et al.* Long term NSAID treatment inhibits COX-2 synthesis in the knee synovial membrane of patients with osteoarthritis: Differential proinflammatory cytokine profile between celecoxib and aceclofenac. *Ann. Rheum. Dis.* **65**, 998–1005 (2006).
36. Prieto-Potín, I. *et al.* Hypercholesterolemia boosts joint destruction in chronic arthritis. An experimental model aggravated by foam macrophage infiltration. *Arthritis Res. Ther.* **15**, R81 (2013).
37. Pilichou, A. *et al.* High levels of synovial fluid osteoprotegerin (OPG) and increased serum ratio of receptor activator of nuclear factor- κ B ligand (RANKL) to OPG correlate with disease severity in patients with primary knee osteoarthritis. *Clin. Biochem.* **41**, 746–774 (2008).
38. Walsh, D. A. *et al.* Angiogenesis in the synovium and at the osteochondral junction in osteoarthritis. *Osteoarthr. Cartil.* **15**, 743–751 (2007).
39. Naveen, S. V. *et al.* Histology, glycosaminoglycan level and cartilage stiffness in monoiodoacetate-induced osteoarthritis: Comparative analysis with anterior cruciate ligament transection in rat model and human osteoarthritis. *Int. J. Med. Sci.* **11**(1), 97–105 (2013).
40. Shi, L. *et al.* Short-term effects of extracorporeal shock wave therapy on bone mineral density in postmenopausal osteoporotic patients. *Osteoporos. Int.* **28**, 2945–2953 (2017).
41. Tat, S. K., Pelletier, J. P., Velasco, C. R., Padrines, M. & Martel-Pelletier, J. New perspective in osteoarthritis: The OPG and RANKL system as a potential therapeutic target?. *Keio. J. Med.* **58**, 29–40 (2009).
42. Longo, A. B., Salmon, P. L. & Ward, W. E. Comparison of ex vivo and in vivo micro-computed tomography of rat tibia at different scanning settings. *J. Orthop. Res.* **35**, 1690–1698 (2017).
43. Christiansen, B. A. Effect of micro-computed tomography voxel size and segmentation method on trabecular bone microstructure measures in mice. *Bone Rep.* **5**, 136–140 (2016).
44. Bagi, C. M., Berryman, E. & Moalli, M. R. Comparative bone anatomy of commonly used laboratory animals: Implications for drug discovery. *Comp. Med.* **61**, 76–85 (2011).
45. Hayami, T. *et al.* The role of subchondral bone remodeling in osteoarthritis: Reduction of cartilage degeneration and prevention of osteophyte formation by alendronate in the rat anterior cruciate ligament transection model. *Arthritis Rheum.* **50**, 1193–1206 (2004).
46. Wang, C. J., Cheng, J. H., Chou, S. L., Chen, J. H. & Huang, C. Y. Changes of articular cartilage and subchondral bone after extracorporeal shockwave therapy in osteoarthritis of the knee. *Int. J. Med. Sci.* **14**, 213–223 (2017).
47. Pan, J. *et al.* Elevated cross-talk between subchondral bone and cartilage in osteoarthritic joints. *Bone* **51**, 212–217 (2012).
48. Wang, C. J. *et al.* Shock wave therapy induces neovascularization at the tendon-bone junction. A study in rabbits. *J. Orthop. Res.* **21**, 984–989 (2003).
49. Berkelaar, M. H. M., Korthagen, N. M., Jansen, G. & van Spil, W. E. Synovial macrophages: Potential key modulators of cartilage damage, osteophyte formation and pain in knee osteoarthritis. *J. Rheum. Dis. Treat.* **4**, 059 (2018).
50. Szekanecz, Z. & Koch, A. E. Vascular involvement in rheumatic diseases: “Vascular rheumatology”. *Arthritis Res. Ther.* **10**, 224 (2008).
51. Fernandes, J. C., Martel-Pelletier, J. & Pelletier, J. P. The role of cytokines in osteoarthritis pathophysiology. *Biorheology* **39**, 237–246 (2002).
52. Chou, W. Y. *et al.* Shockwave targeting on subchondral bone is more suitable than articular cartilage for knee osteoarthritis. *Int. J. Med. Sci.* **16**, 156–166 (2019).
53. McCoy, A. M. Animal models of osteoarthritis: Comparisons and key considerations. *Vet. Pathol.* **52**, 803–818 (2015).

Acknowledgements

AODM was supported by grants from the Spanish Chiropractic Association (AEQ). AM was supported by grants from Spanish Ministry of Economy and Competitiveness and Carlos III Institute of Health (CP15/00053 and PI16/00991). We thank Dr. Carlos Guillén-Viejo (School of Pharmacy, Universidad Complutense de Madrid) for his help in advising in molecular biology methods. The authors are also grateful to Mark S. Davis for his assistance with editing and proofreading the article.

Author contributions

F.M.C.B., A.O.D.M., A.M. and R.F. designed the experiments. F.M.C.B., A.O.D.M. and A.M. analyzed and interpreted the results, and wrote the manuscript. F.M.C.B. was primarily responsible for carrying out all experimental procedures and data analysis. F.M. has performed bone scanning by microCT. P.E. and R.F. critically revised and edited the manuscript. I.M.F. highly contributed to the statistical analysis.

Competing interests

AM has filed a patent on use of adenosine A2AR agonists to prevent prosthesis loosening (pending) and a separate patent on use of A2AR agonists and agents that increase adenosine levels to promote bone formation/regeneration.

Additional information

Supplementary information is available for this paper at <https://doi.org/10.1038/s41598-020-70219-3>.

Correspondence and requests for materials should be addressed to A.O.-D.M.

Reprints and permissions information is available at www.nature.com/reprints.

Publisher's note Springer Nature remains neutral with regard to jurisdictional claims in published maps and institutional affiliations.



Open Access This article is licensed under a Creative Commons Attribution 4.0 International License, which permits use, sharing, adaptation, distribution and reproduction in any medium or format, as long as you give appropriate credit to the original author(s) and the source, provide a link to the Creative Commons license, and indicate if changes were made. The images or other third party material in this article are included in the article's Creative Commons license, unless indicated otherwise in a credit line to the material. If material is not included in the article's Creative Commons license and your intended use is not permitted by statutory regulation or exceeds the permitted use, you will need to obtain permission directly from the copyright holder. To view a copy of this license, visit <http://creativecommons.org/licenses/by/4.0/>.

© The Author(s) 2020