



Citation: Charfeddine C, Laroussi N, Mkaouar R, Jouini R, Khayat O, Redissi A, et al. (2021) Expanding the clinical phenotype associated with *NIPAL4* mutation: Study of a Tunisian consanguineous family with erythrokeratodermia variabilis—Like Autosomal Recessive Congenital Ichthyosis. PLoS ONE 16(10): e0258777. https://doi.org/10.1371/journal.pone.0258777

Editor: Hela Azaiez, University of Iowa, UNITED STATES

Received: February 3, 2021

Accepted: October 5, 2021

Published: October 20, 2021

Copyright: © 2021 Charfeddine et al. This is an open access article distributed under the terms of the Creative Commons Attribution License, which permits unrestricted use, distribution, and reproduction in any medium, provided the original author and source are credited.

Data Availability Statement: All relevant data are within the manuscript and its Supporting Information files. The novel identified mutation (g.157472394C>G; c.835C>G; p.(Pro279Ala) in exon 6 of Nipa-Like Domain-Containing 4 (NIPAL4/Ichthyin, RefSeq NM_001099287) has been completely submitted in ClinVar database under the accession number: SCV001733618.1 (https://www.ncbi.nlm.nih.gov/medgen/C4551486/). We

RESEARCH ARTICLE

Expanding the clinical phenotype associated with *NIPAL4* mutation: Study of a Tunisian consanguineous family with erythrokeratodermia variabilis—Like Autosomal Recessive Congenital Ichthyosis

Cherine Charfeddine 1,2*, Nadia Laroussi¹, Rahma Mkaouar¹, Raja Jouini³, Olfa Khayat³, Aladin Redissi⁴, Amor Mosbah⁴, Hamza Dallali¹, Achraf Chedly Debbiche³, Anissa Zaouak⁵, Sami Fenniche⁵, Sonia Abdelhak¹, Houda Hammami-Ghorbel⁵

1 University Tunis El Manar, Institut Pasteur de Tunis, Biomedical Genomics and Oncogenetics Laboratory, LR20IPT05, Tunis, Tunisia, 2 Université de la Manouba, Institut de Biotechnologie de Sidi Thabet, Ariana, Tunisia, 3 Department of Pathology, Habib Thameur Hospital, Tunis, Tunisia, 4 BVBGR-LR11ES31, ISBST, Université de la Manouba, Institut de Biotechnologie de Sidi Thabet, Ariana, Tunisia, 5 Department of Dermatology, Genodermatosis and Cancers Laboratory LR12SP03, Habib Thameur Hospital, Tunis, Tunisia

* cherine.charfeddine@gmail.com

Abstract

Erythrokeratodermia variabilis (EKV) is a rare disorder of cornification usually associated with dominant mutations in the GJB3 and GJB4 genes encoding connexins (Cx)31 and 30.3. Genetic heterogeneity of EKV has already been suggested. We investigated at the clinical and genetic level a consanguineous Tunisian family with 2 sisters presenting an autosomal recessive form of EKV to better characterize this disease. Mutational analysis initially screened the connexin genes and Whole-exome sequencing (WES) was performed to identify the molecular aetiology of the particular EKV phenotype in the proband. Migratory shaped erythematous areas are the initial presenting sign followed by relatively stable hyperkeratotic plaques are the two predominates characteristics in both patients. However, remarkable variability of morphological and dominating features of the disease were observed between patients. In particular, the younger sister (proband) exhibited ichthyosiform-like appearance suggesting Autosomal Recessive Congenital Ichthyosis (ARCI) condition. No causative mutations were detected in the GJB3 and GJB4 genes. WES results revealed a novel missense homozygous mutation in NIPAL4 gene (c.835C>G, p. Pro279Ala) in both patients. This variant is predicted to be likely pathogenic. In addition, in silico analysis of the mutated 3D domain structure predicted that this variant would result in NIPA4 protein destabilization and Mg²⁺ transport perturbation, pointing out the potential role of NIPAL4 gene in the development and maintenance of the barrier function of the epidermis. Taken togheter, these results expand the clinical phenotype associated with NIPAL4 mutation and reinforce our hypothesis of NIPAL4 as the main candidate gene for the EKVlike ARCI phenotype.

have submitted the sequence corresponding to the mutated exon and associated phenotype.

Funding: This work was supported by the Tunisian Ministry of Public Health and the Ministry of Higher Education and Scientific Research (LR20IPT05). Laroussi N. is recipient of a Mobidoc Fellowship under the Programme d'Appui au Système de recherche et d'Innovation (PASRI funded by the European Commission Program-Europe Aid). The funders had no role in the study design, data collection and analysis, decision to publish, or preparation of the manuscript.

Competing interests: The authors have no conflict of interest to declare.

Introduction

The Erythrokeratodermias are refers to a heterogeneous group of rare inherited disorders of cornification characterized by erythematous, hyperkeratotic, sharply demarcated plaques, which are often transient or migratory [1]. Clinically, erythrokeratodermias can be divided into two main groups, erythrokeratodermia variabilis (EKV) and progressive symmetric erythrokeratodermia (PSEK), despite phenotypic overlaps reported between these two entities [2]. However, there is a debate as to whether these two presentations are distinct entities and, later, the designation of erythrokeratodermia variabilis et progressiva (EKVP, MIM 133200) has been proposed to encompass the diversity of the clinical phenotypes of both EKV and PSEK (van Steensel 2004). The hallmark of the EKV (is the occurrence of transient erythematous patches and localized or generalized hyperkeratotic plaques, both of which might appear and regress within minutes to hours [3, 4]. Palmoplantar keratosis is often present, characterized by fine erythematous scaling rather than the thick hyperkeratosis. The condition tends to present at birth or during the first year, more rarely occurs later in childhood and even in early adulthood [5]. Because of its rarity and considerable clinical variability, the classification of EKV tends to be difficult particularly as there is phenotypic overlap with other erythrokeratodermas and also the existence of several rare variants of EKV [6–9]. The disease is usually inherited in an autosomal dominant trait. Mutations in Connexin (Cx) genes, GJB3 (Cx31) and GJB4 (Cx30.3) have been identified in most families or sporadic cases presenting classical EKV phenotype [10-16]. So far, only two recessive cases, both caused by homozygous mutations in GJB3, have been reported in patients with EKV [15, 16]. However, the EKV disorder is clinically heretogenous even among patients harboring the same GJB3 or GJB4 mutations. In addition, same disease-causing GJB4 or GBJ3 mutations may cause either an EKV or a PSEK, make challenging the clinical and molecular diagnosis of these conditions [17–19]. More recently, the genotypic landscape of EKV has been extended by the application of next-generation sequencing (NGS) and it has been demonstrated that mutations in ichthyosis-related genes involving ABHD5, ELOVL4 and PNPLA1 are associated with rare clinical variants of EKV or EKV-like syndromes that can occur with or without typical clinical presentation of ichthyosis [20-22]. This observation demonstrates the extensive genetic heterogeneity of EKV. Nevertheless, the molecular aetiology of many other EKV cases do not have identifiable pathogenic mutations in the two mainly involved epidermal connexin genes and likely represent a heterogeneous group of other disorders that remain to be better defined on a clinical and molecular level [7, 23, 24]. In this paper, we describe the clinical phenotype and molecular analysis of a consanguineous Tunisian family with two patients presenting EKV phenotype in autosomal recessive inheritance pattern without mutations in the GJB3 and GJB4 genes. The clinical characterization of the younger patient (the proband) highlights the presence of ichthyosiform-like lesions phenotypically. Exome sequencing reveals a novel homozygous likely pathogenic variant in NIPAL4 gene, that might underlines the EKV-like Autosomal Recessive Congenital Ichthyosis (ARCI) phenotype in this family. So far, pathogenic variants in NIPAL4 have been associated with ARCI phenotypes. Our study shows the utility of NGS in unravelling the molecular aetiology of rare diseases with genetic heterogeneity and overlapping phenotypes.

Patients and methods

Patients and material

This study was conducted according to the principles of the declaration of Helsinki and approved by the biomedical ethics committee of Institut Pasteur de Tunis (2017/31/I/LR16IPT05).

A consanguineous family designed (EKV-ICH1) including two affected siblings, their unaffected mother and brother were enrolled in this study. Verbal and written informed consent was obtained from the mother.

Genomic DNA was extracted from peripheral blood leucocytes from the proband case, the affected sister and 2 unaffected family members using standard extraction procedures [25].

A 3-mm punch biopsy specimen of one of the plaques on the upper right thigh was taken for histological examination from the proband.

Genetic investigation

Screening *GJB3* and *GJB4* genes. The proband and affected sister from family (EKV-ICH1) were assessed for disease-causing mutations in *GJB3* and *GJB4* genes. PCR conditions and direct sequencing analysis of the exon and flanking introns regions of *GJB3* (NM_024009) and *GJB4* genes (NM_153212) were conducted as described [12, 26].

Whole-exome sequencing and bioinformatic analysis. Whole exome sequencing (WES) was performed for the proband (EKV-ICH1.2) by IntegraGen (Evry, France). Exome was captured from genomic DNA using Agilent SureSelect Human All Exon V5 kit d. Libraries were sequenced on an Illumina HiSeq 2000 sequencer using 100-bp paired-end reads [26].

Alignment to the human genome reference sequence was carried out using the Burrows-Wheeler Aligner-MEM (BWA-MEM version 1.1.1; https://bio-bwa.sourceforge.net). The human genome reference version GRCh38 was used to align Fastq files. Duplicates were removed from BAM files using PICARD tool (www.picard.sorceforge.net). Genome Analysis Tool Kit (GATK, www.broadinstitute.org/gatk/) was used for Indels realignment by the Realigner Target Creator tool. GATK was also used for base quality score recalibration. Variant Calling was performed by the GATK package Haplotype Caller.

Variants were filtered to include only those with >20× read depth and mapping quality score > = 30. Functional annotation of variants wascarried out using VarAft software version 2.06 (varaft.eu/index.php).

The likely pathogenicity of annotated genetic variants was evaluated according to the following pipeline: 1-Synonymous genetic variants were filtered out, keeping only nonsense, missense, frameshift insertions/deletions and splice-site variants, as they are more likely to have functional effect. 2-Genetic variants with minor allele frequency (MAF) >1% in the Exome Aggregation Consortium (ExAC.BroadInstitute.org), the 1,000 Genomes Database (thousand-genomes.org), and gnomAD (gnomad.broadinstitute.org) were excluded. 3-Deleteriousness prediction of the missense variants was assigned using several bioinformatics programs in Var-Aft including MutationTaster (mutationtaster.org/; PolyPhen (genetics.bwh.harvard. edu/pph2/), fathmm (http://fathmm.biocompute.org.uk), SIFT (sift.bii.a-star.edu.sg/), PROVEAN v1.1 (provean.jcvi.org/), and MutationAssessor 1.0 (mutationassessor.org/r3/), MetaLR, MetaSVM and Combined Annotation Dependent Depletion (CADD) (http://cadd.gs.washington.edu/home). The potential effect of splice-site variants was predicted *in silico* by the Human Splicing Finder [27].

Variants were interpreted and classified according to the guidelines from the American College of Medical Genetics and Genomics (ACMG) [28]. Variants classified as pathogenic and likely pathogenic were also considered causative when in accordance with the inheritance pattern and clinical presentation.

Among all potential pathogenic variants identified in the current datasets, we mainly focused on variants in known causative genes involved in Autosomal Recessive Congenital Ichthyosis (ARCI) based on the clinical overlapping features with the proband's phenotype, those related to EKVP based on the phenotypic heterogeneity of the erythrokeratodermias, as

well as, genes associated with the differential diagnosis of EKVP based on the previously cases reports [12, 29–32].

According to the Online Mendelian Inheritance in Men database (https://www.ncbi.nlm. nih.gov/omim/) and the literature review, we established a list of the most common mutated genes in ARCI, EKVP and the differential diagnosis of EKVP that might contribute to the disease phenotype of the proband in family EKV-ICH1. The list of prioritized candidate genes included 14 genes and one disease locus interval on 12p11.2–q13 known to be associated with ARCI phenotypes, 8 EKVP related-genes and 6 genes were considered in the differential diagnosis of EKVP. The full list of genes and their associated diseases screened in this work can be found in Table 1. If no significant sequence variations were detected in the selected genes, we extended the mutational search to all WES data.

In silico structural analysis

The sequence alignment. A blast homology search was performed using the program BLAST2SEQ available at the National Center for Biotechnology Information Website to compare amino acids sequences with wild-type sequences (https://blast.ncbi.nlm.nih.gov/Blast)). The evolutionary conservation of residues was performed using the Clustal Omega program (https://www.ebi.ac.uk/Tools/msa/clustalo/), by the alignment of the NIPA4 protein sequences of different species obtained from the Uniprot database (https://www.uniprot.org/uniprot/Q0D2K0) based on multiple sequence alignment (MSA).

Secondary structure prediction. The prediction of the secondary structure of NIPA4 protein was performed using Secondary Structure Prediction Server (APSSP) (http://crdd.osdd.net/raghava/apssp/). In addition, Protter server was used to predict the transmembrane helices (http://wlab.ethz.ch/protter/start/). The functional motif analysis (including the mutated amino acid residue) was performed using MOTIF search (http://www.genome.jp/tools/motif).

Structural protein modeling. To study the effect of a missense mutation on the structure of the human NIPA4 also known ichthyin protein encoded by the *NIPAL4* gene, we used a newly GPCR-I-Tasser described approach for the Human protein G modeling combining the homology modeling and the *ab-initio* prediction approach [33]. The amino acid sequence of the NIPA4 protein (NP_001092757) was obtained from the UniprotKB database (http://www.uniprot.org accession no: Q0D2K0) and no three-dimensional resolved structure was available in the Protein Data Bank. Previous works demonstrated that the NIPA4 protein, as ichthyinlike proteins share homology to both membrane Drug/Metabolite transporters (DMT superfamily) and G-protein-coupled receptors [34].

Molecular docking. Docking study was performed between the two NIPA4 proteins (wild-type and mutated p.Pro279Ala) and Mg²⁺ (ligand) using AutoDock 1.5.7rc1 [35]. The three-dimensional coordinates of each receptor were extracted from the resulting structures obtained following GPCR-I-Tasser modeling method as described above, the three-dimensional structures of Mg²⁺ were obtained from the PubChem Compound Organic Database in SDF format and then converted to PDB format using the PyMOL tool [51].

During the docking procedure, Mg²⁺ was used as the ligand, both proteins were held rigid. Grid maps representing the target proteins were constructed with different dimensions depending on the volume of the loop as well as the structural modification generated by the mutation at position 279 (S1 Table). The resulting ligand-protein complex interaction was visualized by Discovery Studio Visualizer 20.1.0 (BIOVIA, Discovery studio visualizer, San Diego, CA, USA, 2020).

Molecular dynamics simulation. A molecular dynamic (MD) study was carried out in order to examine the local three dimensional variation in the loop comprised between the two

Table 1. List of potential disease causative genes of EKV phenotype of the proband (EKV-ICH1.2).

Disease phenotype	Phenotype (MIM)	Inheritance mode	Gene	Locus	Protein/enzyme	
Autosomal Recessive Congenital Ichthyosis associated genes						
ARCIA4A	601277	AR	ABCA12	(2q34)	ATP-binding cassette sub-family A member 12 (ABCA12)	
ARCI4B (HI)	242500					
ARCI2	242100	AR	ALOX12B	(17p13.1)	12R-lipoxygenase (12R-LOX)	
(LI), (CIE)						
ARCI3	606545	AR	ALOXE3	(17p13.1)	Epidermal lipoxygenase-3 (eLOX-3)	
(LI), (CIE)						
ARCI12	617320	AR	CASP14	(19p13)	cysteinyl aspartate-specific proteinase 14 (CASP14)	
ARCI9	615023	AR	CERS3	(15q26.3)	Ceramide synthase-3 (CERS-3)	
ARCI5	604777	AR	CYP4F22	(19p13.12)	Cytochrome P450 4F22 (CYP4F22)	
(LI)						
ARCI8	613943	AR	LIPN	(10q23.31)	Lipase member (LIPN)	
(LI)						
ARCI6	612281	AR	NIPAL4	(5q33.3)	Magnesium transporter NIPA4 (NIPAL4, ichthyin)	
(LI), (CIE), (CI)						
ARCI10	615024	AR	PNPLA1	(6p21.31)	Patatin-like phospholipase domain-containing protein 1 (PNPLA1)	
(CI), (LI)						
ARCI13	617574	AR	SDR9C7	(12q13.3)	Short-chain dehydrogenase/reductase family 9C member 7 (SDR-O)	
Ichthyosis prematurity syndrome	608649	AR	SLC27A4	(9q34.11)	Long-chain fatty acid transport protein 4 (FATP4)	
ARCI14	617571	AR	SULT2B1	(19q13.33)	Sulfotransferase family 2B member 1 (SULT2B1)	
ARCI11	602400	AR	ST14	(11q24.3)	Transmembrane Serine Protease Matriptase (ST14)	
ARCI1	242300	AR	TGM1	(14q11.2)	Transglutaminase-1 (TGm-1)	
(LI), (CIE)						
ARCI7	615022	AR	-	(12p11.2-q13.1)	-	
Erythrokeratoderma variabilis et p	progressive (EKVP)					
ISQMR	614457	AR	ELOV4	(6q14.1)	Elongation of very long chain fatty acids 4	
EKVP3	617525	AD	GJA1	(6q22.31)	Connexin 43 (Cx43)	
EKVP1	133200	AD, AR	GJB3	(1p34.3)	Connexin 31 (Cx30.3)	
EKVP2	617524	AD	GJB4	(1p34.3)	Connexin 30.3 (Cx30.3)	
EKVP4	617526	AR	KDSR	(18q21.33)	3-ketodihydrosphingosine reductase	
EKVP5	617756	AD	KRT83	(12q13.13)	Keratin 83	
EKVP7	619209	AR	PERP	(6q23.3)	p53/p63 tetraspan	
EKVP6	618531	AD	TRPM4	(19q13.33)	Transient receptor potential cation channel, subfamily M, member 4	
Differential diagnosis of EKVP						
Chanarin-Dorfman syndrome	275630	AR	ABHD5	(3p21.33)	Abhydrolase domain containing 5 (ABDH5)	
KID	148210	AD	GJB2	(13q12.11)	Connexin 26 (Cx26)	
Annular epidermolytic ichthyosis	607602	AD	KRT1/KRT10	(12q13.13-7q21.2)	Cytokeratin 1/Cytokeratin 10	
Loricrin keratoderma	604117	AD	LOR	(1q21.3)	Loricrin	
Netherton syndrome	256500	AR	SPINK5	(5q32)	Serine protease inhibitor Kazal-type 5 protein (LEKTI)	

 $\ensuremath{\mathsf{AR}}\xspace$ autosomal recessive, AD: autosomal dominant

Genes are listed in alphabetic order.

LI: lamellar ichthyosis, CIE: congenital ichthyosiform erythroderma, ARIH: autosomal recessive ichthyosis with hypotrichosis, IFAH: ichthyosis and follicular atrophoderma with hypotrichosis, EKVP: erythrokeratodermia variabilis et progressiva, ISQMR: Ichthyosis, spastic quadriplegia, and mental retardation. Reference sequences (GenBank): ABCA12 (NM_173076); ALOX12B (NM_001139); ALOXE3 (NM_001165960); CASP14 (NM_012114); CERS3 (NM_001378789); CYP4F22 (NM_173483); LIPN (NM_001102469); NIPAL4 (NM_001099287); PNPLA1 (NM_001374623); SDR9C7 (NM_148897); SLC27A4 (NM_005094), SULT2B1 (NM_177973); ST14 (NM_021978); TGM1 (NM_000359); ELOV4 (NM_022726), GJA1 (NM_000165), GJB3 (NM_024009), GJB4 (NM_153212), KDSR (NM_002035), KRT83 (NM_002282), PERP (NM_022121), TRPM4 (NM_017636), GJB2 (NM_004004), KRT1 (NM_006121), KRT10 (NM_000421), LOR (NM_000427), SPINK5 (NM_006846).

https://doi.org/10.1371/journal.pone.0258777.t001

 α - helices H5 and H6 including the p.Pro279Ala variant and to measure the conformational stability of the wild-protein NIPA4 with respect to the one mutated in position 279 (Pro279Ala).

The VMD software was used to generate the protein.psf files and the solvation box needed to initiate the MD. The molecules were solvated using the water box model that encompasses the entire proteins using VMD software [36–38].

Three steps were assessed for the wild-type protein and the p.Pro279Ala variant. The time step was set to 2 fs. The simulations were performed in the NpT conditions at a constant temperature of 310K at constant pressure 1, using the Langevin dynamics with a damping constant of 1 ps–1. Energy minimization was performed for 20,000 steps. After minimization step a second step water were equilibrated for 50 000 steps around proteins, which were restrained using harmonic forces with a spring constant of 2 kcal/(mol °A2). The last frames of restrained equilibration were used to start MD simulations for 140 ps were performed for both proteins (wild type/mutated) using Charm++ in NAMD [37, 39].

The root mean square deviation (RMSD) and root mean square fluctuation (RMSF) were calculated using the VMD tools [36, 38]. The plots were made using excel software.

Results

Case presentations and clinical history

The proband, an 18-month-old girl (EKV-ICH1.2) was the second child of consanguineous parents originating from Northern Tunisia (Fig 1). She was referred to our Dermatology Department for the investigation of migratory erythematous and brownish plaques over the body. On inquiry, her mother (EKV-ICH1.m) revealed that these lesions started initially when her daughter was 5 months old. Over a period of 1 year, the lesions tented to change in shape and gradually migrate over time to various body areas frequently occurring on the lower extremities. A relatively sparing of the face was also noted. There was no history of collodion membrane at birth, alopecia, nail involvement and dental abnormalities in the family. The first physical examination of the proband (2016) revealed geographic, symmetric, well-demarcated, brownish, hyperkeratotic plaques localized mainly in the dorsa of the hands, wrists, elbows, knees, and the intertriginous areas (Fig 1b1 and 1b2). A mild erythematous scaly palmoplantar keratoderma was noted (Fig 1b3). The mucous membranes, scalp, hair, teeth and nails were normal, and no other physical abnormalities were noted. Two weeks later, the girl presented with migratory erythematous patches with circinate borders over the body (Fig 1b4) and extension of the hyperkeratotic pigmented plaques (Fig 1b5). A clinical diagnosis of EKV was made in view of the characteristic skin lesions and supported by the histological findings (Fig 1b9).

Based on this clinical presentation, and considering the age of the proband, topical application of 20% urea-containing keratolytics ointment combined with tretinoin cream 0.01% applied nightly were advised and followed by partial resolution of the hyperkeratotic plaques leaving a smooth surface and decreasing the itching sensation after 2 weeks.

Over a relatively short period, a diffuse xerosis was observed and the patient's skin was covered by widespread, fine adherent scales, sparing the folds giving an ichtyosiform-like appearance (Fig 1b6).

During the last follow-up (until 2020), numerous new multiple, migratory, sharply demarcated, scaly, annular erythematous areas erupted on her four extremities in a diffuse pattern. Fixed hyperkeratotic lesions on the forearms, knees, and dorsa of the hands (Fig 1b7 and 1b8) were also noted. Erythema was induced by upset and warm conditions, and it can be accompanied by stinging or burning sensation.

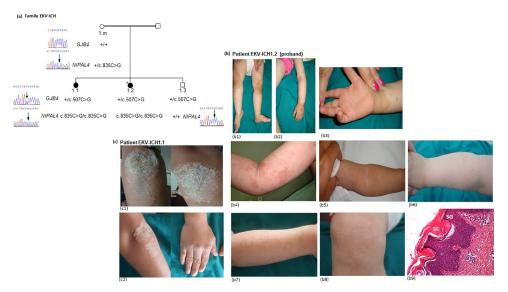

Fig 1. Pedigree, clinical and histological features of Erythrokeratodermia variabilis (EKV) in family EKV-ICH1. (a) Pedigree of the family segregating with autosomal recessive inheritance of EKV phenotype. The proband (EKV-ICH1.2) is indicated with a blue triangle. The sequence chromatograms illustrate the genotypes of tested family members for GJB4 and NIPAL4 genes. The likely polymorphism c.507C>G, (C169W) within the GBJ4 gene (RefSeq NM_001005752) is identified at heterozygous state in both affected sisters (EKV-ICH1.1, 2) and the unaffected brother (EKV-ICH1.3). The c.835C>G (p.Pro279Ala) mutation within the NIPAL4 gene (RefSeq NM_001099287) is identified at homozygous state in both affected sisters (EKV-ICH1.1, 2). Pedigree shows the cosegregation of the c.835C>G (p. Pro279Ala) mutation with EKV phenotype in a recessive mode. (b) The proband showed symmetric, well demarcated, brownish hyperkeratotic plaques localized on the knees, the feet (b1) and the dorsa of the hands (b2, b3) at the age of 18 months (first physical examination). Note the circinate borders of the erythematous plaques and the slight erythematous hyperkeratotic palmar keratoderma (b3). At the second visit, two weeks later, diffuse, migratory, figurative, erythematous spots and patches on the trunk and extremities (b4). Note the progression of the hyperkeratotic plaques and the variability of the distribution of hyperkeratotic plaques between the different clinical examination one month later (b5, b6). Widespread, large, adherent scale on extremities and trunk suggestive of ichtyosiform-lesions (b7). Two years later, fixed hyperkeratotic lesions on the forearms, knees, and dorsa of the hands (b7, b8). Histological findings from skin biopsy taken from the proband EKV-ICH1.2 showed hyperkeratosis associated with a compact, thickened stratum corneum (SC), hypogranulosis with a mild thinning stratum granulosum (SG) layer, papillomatosis, dilated follicles containing large keratin plugs, and a mild perivascular lymphocytic infiltrate (b9) (HE, x100). (c) The patient (EKV-ICH1.1) showed symmetric thick hyperkeratotic psoriasiform plaques over the knees at the age of 11 years. Two years later, symmetric hyperkeratotic squamous plaques with erythematous circinate borders on the elbows and erythematous and squamous plaques on the dorsa of the hands.

Case EKV-ICH1.1. In 2016, during clinical assessment of the proband, the mother revealed that the elder sister (EKV-ICH1.1, Fig 1A) had a history of recurring and fluctuating migratory erythematous patches during childhood as her sister. There was spontaneous complete clearing of the eruption for several months followed by gradual progression in severity since 6 years of age. The mother also described that in contrast to her young, affected sister, the erythema progressively decreased in intensity, whereas diffusion of hyperkeratotic areas increased. The patient was seen by different physicians and was treated with various topical and fungal treatments that were not effective in controlling the disease.

At the time of this study, the elder sister (EKV-ICH1.1) was 11-years old when she was invited for further clinical evaluation. Examination disclosed massive, thickened and dark-coloured hyperkeratotic plaques over the knees and elbows for 2 months, leading to psoriasiform scales appearance (Fig 1c1). Her palms, soles, hair, nails, and teeth were not involved. The patient was instructed to apply keratolytics and topical corticosteroids once a day that was effective removing the scale within 10 days.

During the last follow-up (June 2020), the patient (EKV-ICH1.1) presented slowly progressive erythematous plaques symmetrically distributed on the elbows, dorsa of the hands and the knees (Fig 1c2). These hyperkeratotic plaques tended to be stabilized.

Audiometric studies and ophthalmological examination revealed no associated abnormalities in both patients. Normal clinical examinations were found for both the mother and the sibling (EKV-ICH1.3). The father did not show EKV or ichthyosis-like lesions throughout his lifetime according to his wife. Unfortunately, he refused to undergo clinical and genetic investigations. The family has limited access to medical care and become lost to follow-up.

Absence of causative mutations in *GJB3* and *GJB4* known mutated EKV-related genes

The proband (EKV-ICH1.2) and her affected sister (EKV-ICH1.2) from family (EKV-ICH1.1) were initially screened for disease-causing mutations in the *GJB3* and *GJB4* genes, without finding causative mutations. This result further underlines the genetic heterogeneity of this disorder.

However, sequence analysis of the *GJB4* gene identified the c.507C>G, (C169W) at heterozygous state in both affected sisters and the unaffected brother. The mother did not present this nucleotide change, suggesting that it must be paternally inherited (Fig 1A). The pathogenic role of (C169W) mutation was previously described in various population associate with hearing impairment phenotype [40]. However, several investigations have concluded that C169W most likely represents a polymorphism [12, 41, 42]. According to the gnomAD database, the C169W variant numbered rs755931 (GRCh37) in dbSNP, is very common in African (frequency 26.4%) and East Asian (frequency 13%) populations. Additionally, we checked for the occurrence of the C169W in 50 in-house control exomes. The C169W was found in heterozygote state (CG) (2/50 (4%)) and in homozygote state (GG) (3/50 (6%)), this proved that this mutation represents a common neutral polymorphism in Tunisian population. Thus, C169W is less likely to have a contributory effect on EKV phenotype in this case.

Novel missense mutation in NIPAL4 gene

Sample from the proband (EKV-ICH1.2) was subjected to WES, in order to identify the genetic defect underlying the EKV phenotype. Given the known consanguinity in this family and the likely autosomal recessive mode of inheritance according to the pedigree, we expected a homozygous as well as compound heterozygous disease-causing variants. Meanwhile, the occurrence of ichthyosiform-like lesions in the proband leads us to investigate known causative genes for distinct forms of inherited dermatoses with erythematous and hyperkeratotic components including non-syndomic ARCI and erythrokeratodermias, more specifically EKVP. In view of the variability and the overlap clinical manifestations of erythrokeratodermias disorders, we also analyzed the genes that have been previously implicated in the clinical differential diagnosis of EKVP. The list of the prioritized candidate genes including a total of 28 genes was screened for putative pathogenic variants: the 14 genes known as the most common mutated genes (ABCA12, ALOX12B, ALOXE3, CASP14, CERS3, CYP4F22, LIPN, NIPAL4, PNPLA1, SDR9C7, SLC27A4, SULT2B1, ST14, TGM1) for about 85% of non-syndromic ARCI cases, the 8 relevant genes (ELOV4, GJA1, GJB3, GJB4, KDSR, KRT83, PERP, TRPM4) involved in the EKVP phenotypes and the 6 already known genes (ABHD5, GJB2, KRT1/KRT10, LOR, SPINK5) to be associated with the clinical differential diagnosis of EKVP (Table 1). The summary of the bioinformatics workflow of this study is presented in Table 2. The filtering/prioritization pipeline resulted in 30,428 rare potential functionally relevant variants, among them 42 were present in analysed candidate genes. Out of those, only one

Total number of variants	105,744	
Number of functionally relevant variants (Exonic, splicing, 3'UTR, 5'UTR, upstream, downstream)	30,428	
Number of variants in prioritized genes	42	
Number of predicted deleterious variants (SIFT, POLYPHEN2, Mutation Taster, Mutation Assessor, FATHMM, PROVEAN, MetaSVM, MetaLR)	36	
Number of deleterious variants in ClinVAR	3	
Number of deleterious variants in prioritized genes	1 NIPAL4 (RefSeq NM_001099287) (ch 5: g.157472394C>G; c.835C>G; p.(Pro279Ala)) (exon 6)*	

Table 2. Number of variants at the different stages of filtration in the exome sequencing data of the proband (EKV-ICH1.2).

homozygous nonsynonymous variant (g.157472394C>G; c.835C>G; p.(Pro279Ala)) in exon 6 of *Nipa-Like Domain-Containing 4* (*NIPAL4/Ichthyin*, RefSeq NM_001099287, 5q33.3) is predicted to be deleterious and damaging according to SIFT, PolyPhen2, MutationTaster, PROVEAN, MetaSVM, MetaLR, MutationAssessor, fathmm-MKL and CADD (25.4) prediction tools. Direct sequencing confirmed the presence of this same genetic variant in homozygous state in the older affected sister (EKV-ICH1.1), in heterozygous state in unaffected mother (EKV-ICH1.m) and its absence in the unaffected sibling (EKV-ICH1.3). Therefore, (*NIPAL4*, c.835C>G p.(Pro279Ala) could possibly represent a potential disease-causing variant of EKV phenotype most likely inherited in an autosomal recessive pattern. In addition, the *NIPAL4* gene has never been involved in EKV phenotype according to the currently literature.

Compound heterozygosity in all the prioritized genes was also checked without finding convincing results (S2 Table). On theses bases, the (c.835C>G p.Pro279Ala) variant has been classified as "likely pathogenic" supporting by the ACMG pathogenicity criteria PM2, PM5, PP2 and PP3. Thus, we considered that the mutation of *NIPAL4* was probably the relevant genetic cause of the disease phenotype in the EKV-ICH1 family.

Computational analysis of NIPAL4 variant

Structural effect of proline 279 mutation on NIPA4. Multiple sequence alignments of NIPA4 protein were performed by comparing several sequences of the NIPA4 protein obtained from the different target species available in the Uniprot database via Clustal Omega Tools (https://www.ebi.ac.uk/Tools/msa/clustalo/). Our results showed that the proline at position 279 is an evolutionarily residue across different species, providing evidence of the crucial function of this amino acid residue (Fig 2).

The conserved proline residues (P) at position 279 are in red color. The letters represent the single-letter codes for amino acids. The c.835C>G p.(Pro279Ala) (NP_001092757) variant is included in the A-P-R-Y-G-Q-R-N motif and occurred in the predicted region connecting the helix 5 to transmembrane helix 6 according to Protter. Three motifs were introduced into the MOTIF2 routine, the first corresponds to the native sequence of NIPA4 (A-P-R-Y-G-Q-R-N), the second motif containing a random amino acid (A-x-R-Y-G-Q-R-N), x corresponds to the position 279 containing the mutated variant, finally the third pattern corresponds to the new pattern including the mutated Ala residue (A-A-R-Y-G-Q-R-N). The three patterns were tested in different protein databases (GenBank, UniProt, RefSeq and PDBSTR).

^{*} The novel identified mutation (g.157472394C>G; c.835C>G; p.(Pro279Ala) in exon 6 of Nipa-Like Domain-Containing 4 (NIPAL4/Ichthyin, RefSeq NM_001099287) has been submitted in ClinVar database under the accession number (SCV001733618.1) and reported in https://www.ncbi.nlm.nih.gov/medgen/C4551486/.

Species/Uniprot sequence code	270	279	289
H.sapiens/Q0D2K0	CLILIFV	IA <mark>P</mark> RYGQRN	ILIY
M.musculus/Q8BZF2	CLILIFI	VA <mark>P</mark> RYGQRN	ILIY
R.norvegicus/D3ZA72	CLILIFI	VA <mark>P</mark> RYGQRN	ILIY
M.mulatta/A0A1D5RDZ6	CLILIFV	IA <mark>P</mark> RYGQRN	ILIY
C.familiaris/F1PV77	CLILIFV	IA <mark>P</mark> RYGQRN	LLVY
E.caballus/F7D7J5	CLILIFV	IA <mark>P</mark> RYGQRN	LLVY
O.cuniculus/G1SF09	CLILIFV	VA <mark>P</mark> RYGQRN	ILIY
D.rerio/Q6DG01	CLILIFV	VA <mark>P</mark> RYGQRN	ILIY

Fig 2. Multiple alignment of the NIPA4 protein sequences in different species showing the conserved nature of the proline residue at position 279 throughout species.

The prediction of the 3D structure of NIPA4 was performed by GPCR-I-Tasser server using the best alignment template obtained from Protein Data Bank database. Five models were generated with C-scores ranging from -4.51 to -2.89 for the NIPA4 wild -type and -4.67 to -2.33 for the p.Pro279Ala mutation. The one with the highest C-score represents the best model. The highest values for predicted models of the wild-type and the missense mutation p. Pro279Ala were -3.72, and -3.79 respectively. Those models were selected for this study. Predicted models for NIPA4 were described in Fig 3A and 3B.

According to the structural prediction by GPCR-I-Tasser, the protein wild-type is located in the transmembrane region with a cytoplasmic N-terminal extremity and extracellular C-terminal one. Nine transmembrane helices were displayed by the GPCR-I-Tasser program as predicted by Phobus, Protter and Uniprot servers. The overall model structure showed the potential transport channel delimited by the transmembrane helices (Fig 3B).

The 3D model structure of the p.Pro279Ala mutation of NIPA4 protein is well superimposed on the wild-type protein except the turn linking H5 to H6 helices (Fig 3C and 3D). In the wild-type protein, Pro279 is located at the end of the predicted transmembrane H5 of the hypothetical transport channel cavity that may play a key role in the function of the channel. This suggestion is reinforced by the model designed and by the conservation of the 279 amino acid in most of the protein sequences of the NIPA4. More precisely, Pro279 forms the first residue of the turn connecting the transmembrane helices H5 and H6. This turn is also highly conserved between species suggesting a key role in the function of the NIPA4 protein.

In the p.Pro279Ala mutant protein model, H5 is elongated by three residues including alanine 279 (Fig 3C). The p.Pro279Ala mutation seems to shift and reduce the turn connecting the predicted transmembrane helices H5 and H6. Consequently, the end of the channel becomes accessible, which in turn could disrupt the proper functioning of the channel and alter the flow of Mg^{2+} in the absence of a regulator. In order to further demonstrate the effect of the p.Pro279Ala mutation on the Mg^{2+} flow, docking study was carried out via AutoDock tool considering the wild-type and the mutated NIPA4 proteins against Mg^{2+} . As shown in the

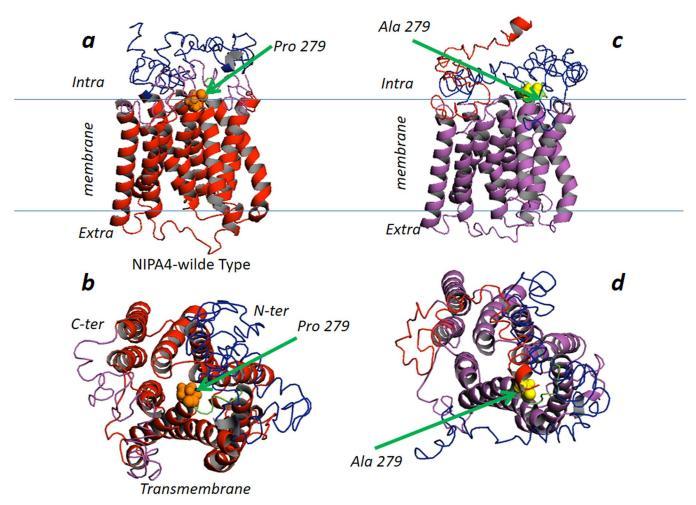

Fig 3. Structural representation of the wild-type and mutated p.(Pro279Ala) NIPA4 protein. Left: top and bottom; Two perpendicular views (a and b) are shown. Top (a): Side view in ribbon cartoon of the wild-type. The helical transmembrane region colored in red, the N-terminal region colored in magenta, the C-terminal region colored in blue, proline 279 in CPK and colored in orange. The central transmembrane core of NIPA4 protein (amino acid: 116–411) is formed by nine transmembrane α-helices noted H1 to H9 (H1 (116–140); H2 (162–186); H3 (190–211); H4 (217–237); H5 (251–277); H6 (285–313); H7 (322–349); H8 (353–374); H9 (380–411) and a random coiled N- (1–115) and C-terminal (412–466) regions. This allows flexibility to the N-terminus and C-terminus regions independently of the transmembrane region. The model of NIPA4 protein was built based on herpesvirus fusion regulator complex gH-gL (PDB: 3m1c) and the structure of the membrane transporter YddG (PDB: 5i20) belonging to the large superfamily of the ubiquitous drug/metabolite transporter, export drugs and metabolites (DMT) [43]. The NIPA4 model presents a similar fold and topology of the template: the nine α-helices are organized like the predicted transmembrane helices, with a large substrate-binding cavity at the center of the receptor. The bottom view (b) highlights the intracellular gate and the cavity that accommodates the Mg²⁺ ion channel. Right: top and bottom (c and d); Two perpendicular views are shown. Top (c): Side view in ribbon cartoon of the p.Pro279Ala mutation. The helical transmembrane region colored in magenta, the N-terminal region colored in blue, the C-terminal region colored in red, Ala 279 in CPK and colored in yellow. The bottom view (d) highlights the intracellular gate and the cavity that accommodates the Mg²⁺ ion channel.

Fig 4, the presence of proline at position 279 promotes the formation of a loop for which the conformational status has a higher affinity for the Mg^{2+} ions compared to the loop including the alanine at position 279 in the NIPA4 mutated protein. This conformation change induces the reduction of the six binding sites of Mg^{2+} ions observed in the wild-type protein to only two sites in the mutated protein, leading to the alteration of the Mg^{2+} flow trough the NIPA4 potential channel due to the p.Pro279Ala mutation (Fig 4).

Molecular dynamics simulations of wild-type and mutated NIPAL4. We performed molecular dynamics (MD) simulations of the wild-type and mutated NIPA4 protein in order to examine the structural consequence and the stability aspects of the p.Pro279Ala mutation.

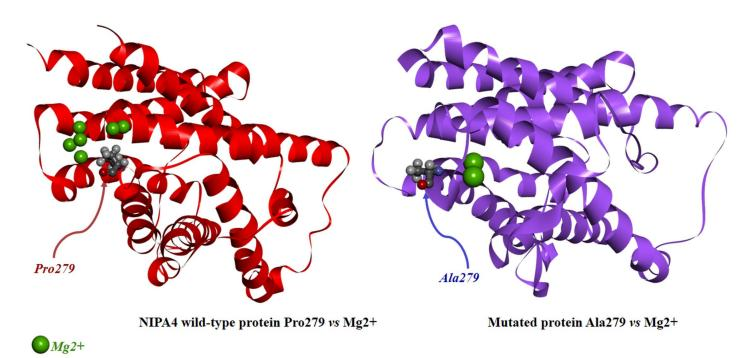

Fig 4. Docking analysis of the wild-type and the mutated p.(Pro279Ala) NIPA4 proteins against Mg²⁺.

The potential of each trajectory produced was thoroughly analyzed after MD simulations. Once the 70,000 calculation cycles were completed, 140 frames corresponding to 140 ps (time of stimulation) were obtained for the native protein as well as for the mutated protein. The RMSD plot is displayed in Fig 5A. With the aim of determining whether the mutation affects the dynamic behavior of residues, the RMSF values of wild-type and mutant structures were compiled. The superimposed RMSF plots of the wild-type NIPA4 and mutated protein show a fluctuation pattern that does not exceed 3.5 Å for the majority of the residues (Fig 5B). The difference was visualized at residues 277–280 where the fluctuation is no more than 0.7 Ű for the wild-type protein while for the mutated protein values above 1.2 Ű were obtained. Otherwise, Pro279 in the wild-type protein shows an RMSF of 0.672Ű compared to Ala279 in the mutated protein which shows an RMSF of 1.260Ű.

The RMSD variation of the wild-type protein predominates in the range of 0.196 to 2.672Å. However, for the mutated protein, it ranges from 0.660A° to 3.112 Å. The wild-type protein showed deviations during the initial simulations up to about 100 ps but over time it was stable around 2.5 Å while the mutated protein shows a strong variability and the RMSD values remain increased throughout the simulation.

Discussion

To the best of our knowledge, we describe here the first clinical and molecular report of a Tunisian family with 2 sisters displaying clinical features of EKV. Migratory shaped erythematous areas are the initial presenting sign followed by relatively stable hyperkeratotic plaques are the two predominates characteristics in both patients. However, remarkable variability of morphological and dominating features of the disease were observed between the two affected sisters, but also during the disease course of each individual patient.

In the older sister, the erythematous lesions become fixed, thickened symmetric hyperkeratotic plaques largely confined to areas exposed to mechanical stress. While, in the younger

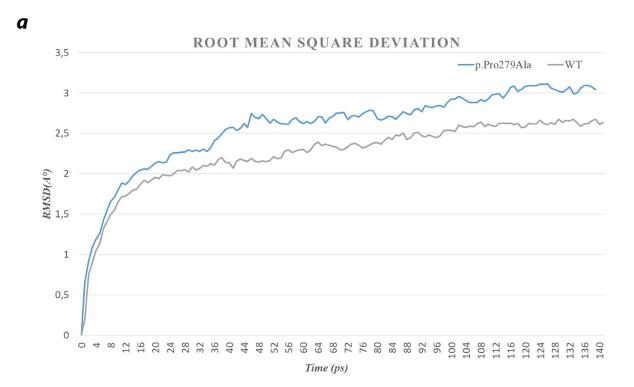

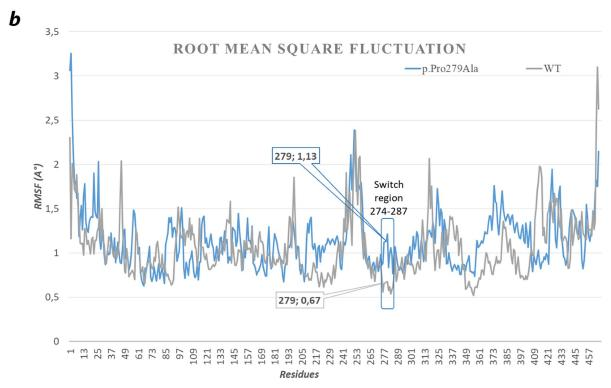

Fig 5. Analysis of simulation trajectory of the wild-type and mutated (p. Pro279Ala) NIPA4 protein for 140 ps. (a) Time evolution of backbone RMSD as a function of time, (b) RMSF of the $C\alpha$ atoms as a function of residue. A lesser value was found in RMSD for the wild-type (blue) than that the mutant protein (grey indicating a more stability for the wild-type than the altered protein. These results indicate that the flexibility of NIPA4 was improved due to the mutation on Pro279Ala. The superimposition of the RMSF of all amino acids of the wild-type with the p.Pro279Ala mutation indicates a strong modification in the region containing the mutation. This region was surrounded by a rectangle in (b). The fluctuation of the loop (274–287) clearly demonstrates the mobility of the mutated region compared to the wild-type, probably leading to the dysfunction of the Mg^{2+} ion channel.

patient, the erythematous lesions remain migratory accompanied by relatively stable hyperkeratotic plaques on the extremities.

The clinical pattern of the younger patient (proband) showed the coexistence of migratory erythematous component with scaly, annular patches and the manifestation of a diffuse xerosis clinically resembling ichthyosiform-like lesions, distinct from those in classical EKV. Although, annular erythematous lesions with scaling have been described only rarely in patients with typical features of EKV [6], the ichthyosis appearance raised the question of whether the EKV phenotype exhibited by the younger patient is distinct from ichthyosiform genodermatoses that may involve erythematous and hyperkeratotic components [18, 44]. The annular epidermolytic ichthyosis (MIM 607602) variant of bullous congenital ichthyosiform erythroderma was excluded based on the absence of epidermolytic hyperkeratosis in histology [45]. Keratitis-ichthyosis-deafness syndrome (MIM 148210) was also ruled out because the absence of characteristic clinical criteria (i.e, alopecia, sensorineural hearing loss, photophobia, corneal vascularization), as well as the absence of histological findings of cobblestone-like hyperkeratosis. The neutral lipid storage disease with the clinical appearance of ichthyosis (Chanarin-Dorfman syndrome (MIM 275630)) was excluded based on the absence of lipid droplets in basal and granular keratinocytes [20]. Netherton syndrome (MIM 256500) is considered the most frequent ichthyosis syndrome, it is typically characterized by migratory, serpiginous red plaques with double-edged scaly borders. However patients usually have other manifestations including hair shaft abnormalities that are not observed in the studied case [46]. Loricrin keratoderma (MIM 604117) designed as ichthyotic variant form of Vohwinkel's syndrome without hearing loss is clinically characterized by erythematous hyperkeratotic plaques similar to those seen in PSEK but it differs by the presence of mutilating palmoplantar keratoderma [32]. The possible diagnosis of loricrin keratoderma is unlike due to the lack of palmoplantar keratoderma with pseudoainhum in the proband. Hence, the clinical presentation of family EKV-ICH1 may probably be a phenotypic variant of EKV with ichthyosiform appearance in one affected member.

Mutational screening initially performed of the *GJB3* and *GJB4* genes underlying EKV failed to disclose pathogenic mutations in the studied family, confirming further genetic heterogeneity of the condition. This result also suggests that mutations in another gene could give rise to a similar phenotype of EKV involving ichthyosiform erythrokeratodermia. We subsequently decided to perform WES for the proband. Our analysis focused on variants located in a list of the most common mutated genes associated with ARCI, EKVP and the differential diagnosis of EKVP taking into consideration the proband's phenotype (Table 1).

The ARCI is a rare, clinically, and etiologically heterogeneous group of cornification. It defines three clinical subtypes which include the spectrum of Lamellar Ichthyosis (LI), Congenital Ichthyosis Erythroderma (CIE°) and Harlequin Ichthyosis (HI). It is mainly characterized by localized or generalized hyperkeratosis and scaling, often accompanied by erythema, fissures and erosions [47, 48]. In most cases of ARCI, infants are born with a collodion membrane. Over the last decade at least ten different genes have been implicated in the etiology of ARCI [29, 30]. All of these genes encode proteins that are involved in the formation of the cornified lipid envelope in the stratum corneum and ceramide formation and processing in the epidermis [49]. With the exception of the severe HI, which is mainly due to *ABCA12* mutations, LI and CIE phenotypes may occur as a consequence of pathogenic variants in most of the known ARCI genes, thereby making difficult clinical and molecular classification of the different subtypes of ARCI [50].

In this study, WES analysis revealed a novel likely pathogenic homozygous nonsynon-ymous variant (c.835C>G, p.Pro279Ala) within *NIPAL4* gene in family EKV-ICH1. *Nipa-Like Domain-Containing 4* (*NIPAL4* also known as ICHTHYIN) is the second most commonly

mutated gene in ARCI [47, 51]. The NIPA4 works as Mg²⁺ transporter, which appears to be involved in epidermal lipid processing and the lamellar body formation and traffic [47]. However, the role of NIPA4 in skin barrier formation and the mechanism of NIPA4-mediated ARCI pathogenesis remain unclear [52]. Mutations in *NIPAL4* gene are associated with the phenotypes of both LI and CIE. The scales are large, adherent, dark and pigmented, with an absence of skin erythema in LI. In contrast, in CIE, the scales are fine and white on an erythematous background, although they are larger and grayish on the limbs [48]. Despite this clinical distinction, clinical overlap can occur between LI and CIE, and patients frequently have manifestations of both conditions in addition to other features, such as nail clubbing, alopecia and ectropion. LI is considered as more severe than CIE. The presence of collodion membrane at birth is variable and can be absent in up to 60% of patients with ARCI linked to *NIPAL4* mutations [34].

In this study, the clinical features of the proband present partial similarity to those of the phenotype associated with *NIPAL4* mutations including fine, brown scaling with variable erythroderma and mild palmoplantar keratoderma. However, they differ by the absence hypohidrosis or ectropion and the absence of generalized skin scaling that are major manifestations in patients with ARCI harboring *NIPAL4* mutations. Neither of the two affected sisters in our study was a collodion baby at birth (Table 3).

So far, 34 disease-causing mutations have been reported in *NIPAL4* including the highly recurrent mutation c.527C>A, p.(Ala176Asp) which is a possible hot spot [29, 34, 53–57]. Recently, a large international cohort of 101 families affected with ARCI carrying mutations in *NIPAL4* was reported, among them 25 families were from Morocco, Algeria and Tunisia and 7 families were from Turkey and Syria [29]. This report in accordance with previous studies suggest that ARCI phenotype associated with *NIPAL4* is relatively frequent in the Mediterranean basin particularly in North Africa probably in relation with the high rate of consanguinity in those populations [58]. In the same large international cohort, a French patient genotyped p. (Ala176Asp)/p.(Pro279Leu) involving the identical mutated codon Pro279 as described here, exhibited moderate LI phenotype with erythema. There are no available detailed clinical and histological findings of this patient to establish the phenotypic spectrum associated with the Pro279 mutation.

To evaluate the effect of the p.(Pro279Ala) mutation, we performed a comprehensive analysis of the structural change of the NIPA4 protein. Initially, the mutation affected a highly conserved residue. Next, the predicted 3D structure of NIPA4 protein revealed that the p. Pro279Ala mutation is located at the end of the transmembrane α -helix H5 of the hypothetical transport channel cavity that could affect its Mg²⁺-transporter activity in skin cellular compartments (Fig 3A). *In silico* analysis predicted that the Pro279 would probably act as a regulator of the inflow and outflow of Mg²⁺ cations due to its cis/trans isomerization effect. Therefore, the p.(Pro279Ala) mutation may lead to an alteration of the conformational change on the ion channel. Molecular dynamics simulation study has further supported our hypothesis and provided a detailed idea about the structural aspects of the p.(Pro279Ala) and its effects on NIPA4. It is shown that the occurrence of the mutation leads to a more flexible conformation compared to the wild-type structure.

Therefore, all above-mentioned facts support the possibility that a defect in NIPA4 might disturb its transporter function, which in turn might lead to an alteration of pathways requiring NIPA4 as an Mg²⁺ recruitment. Previous studies have demonstrated the involvement of NIPA4 in transportation of epidermal lipids processing that is essential for maintaining the permeability and barrier function [59]. The histological findings of hyperkeratosis and reduced intercellular gaps in the cornified layers of the epidermal skin of the proband EKV-ICH1.2 demonstrated disturbance of keratinocytes differentiation as well as impairment of the

Table 3. Specific clinical symptoms of EKV and ARCI reported in the literature and clinical features of patients EKV-ICH1.1 and 2.

Common clinical symptoms to EKV	Patient EKV-ICH 1.1	Patient EKV-ICH1.2
Generalized hyperkeratosis	-	-
Localized hyperkeratosis	+	+
Fixed keratosis	++	+
Palmoplantar Keratoderma	+	+
Variable, transient erythema	-	++
Xerosis with fine scale	-	++
Hyperpigmentation	-	++
Hypertrichosis	-	-
Trunk lesions	-	++
Flexural predominant	-	++
Facial lesions	-	-
Others		
Circinate erythema	+	+
Gyrate erythema	+	++
Common clinical symptoms to ARCI	Patient EKV-ICH 1.1	Patient EKV-ICH 1.2
Collodion baby	-	-
Scaling type/color	+ (thick gray scales on the elbows and the dorsa of the hands)	+++ (large brown scales on extremities, forearms, knees and trunk)
Erythroderma	-	-
Keratoderma	+	+
Diffuse yellowish keratoderma	-	-
Ectropion	-	-
Eclabium	-	-
Alopecia	-	-
Heat intolerance	-	-
Hyperlinearity	+	+
Clubbing of nails	-	-
Moucosae	-	-
Photophobia	-	-
Lacrimination	-	-

⁺ patient positive for characteristic, ++ pronounced effect, +++ intense effect, - characteristic not observed.

intercellular lipid layers (Fig 1b9). The defective formation of the lipid layers is thought to result in serious loss of the epidermal barrier function and to abnormal hyperkeratosis. Interestingly, histological analyses in the epidermis of Nipal4-knockout mice model showed several morphological abnormalities including hyperkeratosis, impairment of lipid multilayer structure formation, immature keratohyalin granules as well as decreasing level of the skin barrier lipid acylceramide that further support the histological observations in the proband [52]. Hence, the defective NIPA4 may result in the formation of an abnormal stratum corneum, the outermost epidermal layer with defective intercellular lipid layers, thus leading to compromised permeability barrier functions and ARCI-like manifestations observed in the proband [60]. Furthermore, it has demonstrated that Mg²⁺ concentration in differentiated Nipal4-knockout mice keratinocytes was reduced compared than that to the wild-type keratinocytes, causing aberration in the proper chromatin remodeling process, which in turn leads to failure of differentiation-dependent gene induction in keratinocytes [52]. It is highly likely that the

reduction of the Mg^{2+} binding sites in the mutated NIPA4 protein caused by the p.(Pro279Ala) mutation and supported by the docking study, might explain the clinical presentation of ichthyosis observed in the proband.

Conclusion

Overall, this result expands the current knowledge of the clinical phenotype associated with *NIPAL4* mutation.

While additional patients are needed to fully delineate the phenotype of the disease and its underlying mechanism, the family presented in this report supports the existence of a recessive form of EKV-like ARCI related to an ichthyosis gene. This study provides additional insights into the value of precise clinical evaluation and a patient follow-up in combination with WES approach to identify the causative gene and variant associated with a specific phenotype of very rare inherited skin disorder characterizing by genetic heterogeneity, overlapping phenotypes, and with causal genes involved in common disease-related pathways. Nevertheless, future consideration must also be given to other types of variants, such as copy number variations (CNVs), which could influence gene expression and thereby phenotypic variation, thus providing new and clinically relevant insight into the EKV disease. Further experiments are also needed to determine the function role of NIPA4 in keratinocytes differentiation and the relationship in the pathogenesis of ichthyosiform dermatosis.

Supporting information

S1 Table. Different dimensions of the Grid box according to the volume of the loop containing the mutation in position 279.

(DOCX)

S2 Table. Additional WES data of patient EKV-ICH1.2. (XLSX)

Acknowledgments

We would like to warmly acknowledge the patients and the family members for their collaboration and all clinicians involved the care of the patients.

Author Contributions

Conceptualization: Cherine Charfeddine, Nadia Laroussi.

Data curation: Cherine Charfeddine, Nadia Laroussi, Houda Hammami-Ghorbel.

Formal analysis: Rahma Mkaouar, Aladin Redissi.

Funding acquisition: Sonia Abdelhak.

Investigation: Cherine Charfeddine, Nadia Laroussi, Raja Jouini.Methodology: Cherine Charfeddine, Amor Mosbah, Hamza Dallali.

Project administration: Sonia Abdelhak.

Resources: Raja Jouini, Olfa Khayat, Hamza Dallali, Achraf Chedly Debbiche, Anissa Zaouak, Sami Fenniche, Houda Hammami-Ghorbel.

Software: Rahma Mkaouar, Aladin Redissi, Amor Mosbah.

Supervision: Sonia Abdelhak.

Validation: Amor Mosbah, Houda Hammami-Ghorbel.

Visualization: Cherine Charfeddine.

Writing – original draft: Cherine Charfeddine.

Writing - review & editing: Amor Mosbah, Sonia Abdelhak, Houda Hammami-Ghorbel.

References

- Ishida-Yamamoto A, Mcgrath JA, Lam H, Lizuka H, Friedman RA, Christiano AM3. The Molecular Pathology of Progressive Symmetric Erythrokeratoderma: A Frameshift Mutation in the Loricrin Gene and Perturbations in the Cornified Cell Envelope. Am J Hum Genet. 1997. https://doi.org/10.1086/ 515518 PMID: 9326323
- Fuchs-Telem D, Stewart H, Rapaport D, Nousbeck J, Gat A, Gini M, et al. CEDNIK syndrome results from loss-of-function mutations in SNAP29. Br J Dermatol. 2011; 164: 610–616. https://doi.org/10. 1111/j.1365-2133.2010.10133.x PMID: 21073448
- Richard G, Smith LE, Bailey RA, Itin P, Hohl D, Epstein EH, et al. Mutations in the human connexin gene GJB3 cause erythrokeratodermia variabilis. Nat Genet. 1998; 20: 366–9. https://doi.org/10.1038/ 3840 PMID: 9843209
- Morley SM, White MI, Rogers M, Wasserman D, Ratajczak P, Mclean WHI, et al. A new, recurrent mutation of GJB3 (Cx31) in erythrokeratodermia variabilis. Br J Dermatol. 2005; 152: 1143–1148. https://doi.org/10.1111/j.1365-2133.2005.06610.x PMID: 15948974
- Hohl D. Towards a better classification of erythrokeratodermias. Br J Dermatol. 2000; 143: 1133–7. https://doi.org/10.1046/j.1365-2133.2000.04001.x PMID: 11122011
- Cram DL. Erythrokeratoderma variabilis and variable circinate erythrokeratodermas. Arch Dermatol. 1970; 101: 68–73. Available: http://www.ncbi.nlm.nih.gov/pubmed/5416797 PMID: 5416797
- Itin PH, Moschopulos M, Richard G. Reticular erythrokeratoderma: A new disorder of cornification. Am J Med Genet. 2003; 120 A: 237–240. https://doi.org/10.1002/ajmg.a.20036 PMID: 12833406
- Saba TG, Montpetit A, Verner A, Rioux P, Hudson TJ, Drouin R, et al. An atypical form of erythrokeratodermia variabilis maps to chromosome 7q22. Hum Genet. 2005; 116: 167–171. https://doi.org/10.1007/ s00439-004-1193-8 PMID: 15668823
- Rogers M. Erythrokeratodermas: a classification in a state of flux? Australas J Dermatol. 2005; 46: 127–41; quiz 142. https://doi.org/10.1111/j.1440-0960.2005.00165.x PMID: 16008642
- Richard G, Smith LE, Bailey RA, Itin P, Hohl D, Epstein EH, et al. Mutations in the human connexin gene GJB3 cause erythrokeratodermia variabilis. Nat Genet. 1998; 20: 366–369. https://doi.org/10. 1038/3840 PMID: 9843209
- Richard G, Brown N, Smith LE, Terrinoni A, Melino G, MacKie RM, et al. The spectrum of mutations in erythrokeratodermias—Novel and de novo mutations in GJB3. Hum Genet. 2000; 106: 321–329. https://doi.org/10.1007/s004390051045 PMID: 10798362
- Richard G, Brown N, Rouan F, Van Der Schroeff JG, Bijlsma E, Eichenfield LF, et al. Genetic heterogeneity in erythrokeratodermia variabilis: Novel mutations in the connexin gene GJB4 (Cx30.3) and Genotype-phenotype correlations. J Invest Dermatol. 2003; 120: 601–609. https://doi.org/10.1046/j.1523-1747.2003.12080.x PMID: 12648223
- Wilgoss A, Leigh IM, Barnes MR, Dopping-Hepenstal P, Eady RAJ, Walter JM, et al. Identification of a novel mutation R42P in the gap junction protein β-3 associated with autosomal dominant erythrokeratoderma variabilis. J Invest Dermatol. 1999; 113: 1119–1122. https://doi.org/10.1046/j.1523-1747.1999. 00792.x PMID: 10594760
- Macari F, Landau M, Cousin P, Mevorah B, Brenner S, Panizzon R, et al. Mutation in the gene for connexin 30.3 in a family with erythrokeratodermia variabilis. Am J Hum Genet. 2000; 67: 1296–1301. https://doi.org/10.1016/S0002-9297(07)62957-7 PMID: 11017804
- Gottfried I, Landau M, Glaser F, Di WL, Ophir J, Mevorah B, et al. A mutation in GJB3 is associated with recessive erythrokeratodermia variabilis (EKV) and leads to defective trafficking of the connexin 31 protein. Hum Mol Genet. 2002; 11: 1311–1316. https://doi.org/10.1093/hmg/11.11.1311 PMID: 12019212
- Fuchs-Telem D, Pessach Y, Mevorah B, Shirazi I, Sarig O, Sprecher E. Erythrokeratoderma variabilis caused by a recessive mutation in GJB3. Clin Exp Dermatol. 2011; 36: 406–411. https://doi.org/10. 1111/j.1365-2230.2010.03986.x PMID: 21564177
- van Steensel M. Does progressive symmetric erythrokeratoderma exist? Br J Dermatol. 2004; 150: 1043–1045. https://doi.org/10.1111/j.1365-2133.2004.05965.x PMID: 15149533

- Ishida-Yamamoto A. Erythrokeratodermia variabilis et progressiva. Journal of Dermatology. Blackwell Publishing Ltd; 2016. pp. 280–285. https://doi.org/10.1111/1346-8138.13220 PMID: 26945536
- 19. van Steensel MAM, Oranje AP, van der Schroeff JG, Wagner A, van Geel M. The missense mutation G12D in connexin30.3 can cause both erythrokeratodermia variabilis of Mendes da Costa and progressive symmetric erythrokeratodermia of Gottron. Am J Med Genet A. 2009; 149A: 657–61. https://doi. org/10.1002/ajmg.a.32744 PMID: 19291775
- Pujol RM, Gilaberte M, Toll A, Florensa L, Lloreta J, González-Enseñat MA, et al. Erythrokeratoderma variabilis-like ichthyosis in Chanarin-Dorfman syndrome. Br J Dermatol. 2005; 153: 838–841. https:// doi.org/10.1111/j.1365-2133.2005.06828.x PMID: 16181472
- Youssefian L, Touati A, Vahidnezhad H, Saeidian AH, Sotoudeh S, Zeinali S, et al. Erythrokeratoderma: a manifestation associated with multiple types of ichthyoses with different gene defects. British Journal of Dermatology. Blackwell Publishing Ltd; 2018. pp. e219–e221. https://doi.org/10.1111/bjd.16053 PMID: 29023646
- 22. Cadieux-Dion M, Turcotte-Gauthier M, Noreau A, Martin C, Meloche C, Gravel M, et al. Expanding the clinical phenotype associated with ELOVL4 mutation: Study of a large French-Canadian family with autosomal dominant spinocerebellar ataxia and erythrokeratodermia. JAMA Neurol. 2014; 71: 470–475. https://doi.org/10.1001/jamaneurol.2013.6337 PMID: 24566826
- Ishida-Yamamoto A, Kelsell D, Common J, Houseman MJ, Hashimoto M, Shibaki H, et al. A case of erythrokeratoderma variabilis without mutations in connexin 31. Br J Dermatol. 2000; 143: 1283–1287. https://doi.org/10.1046/j.1365-2133.2000.03902.x PMID: 11122035
- Common JEA, O'Toole EA, Leigh IM, Thomas A, Griffiths WAD, Venning V, et al. Clinical and genetic heterogeneity of erythrokeratoderma variabilis. J Invest Dermatol. 2005; 125: 920–927. https://doi.org/ 10.1111/j.0022-202X.2005.23919.x PMID: 16297190
- Miller SA, Dykes DD, Polesky HF. A simple salting out procedure for extracting DNA from human nucleated cells. Nucleic Acids Res. 1988; 16: 1215. https://doi.org/10.1093/nar/16.3.1215 PMID: 3344216
- 26. Charfeddine C, Dallali H, Abdessalem G, Ghedira K, Hamdi Y, Elouej S, et al. Identification of a CDH12 potential candidate genetic variant for an autosomal dominant form of transgrediens and progrediens palmoplantar keratoderma in a Tunisian family. J Hum Genet. 2020; 65: 397–410. https://doi.org/10.1038/s10038-019-0711-4 PMID: 31911611
- Desmet F-O, Hamroun D, Lalande M, Collod-Béroud G, Claustres M, Béroud C. Human Splicing Finder: an online bioinformatics tool to predict splicing signals. Nucleic Acids Res. 2009; 37: e67. https://doi.org/10.1093/nar/gkp215 PMID: 19339519
- Richards S, Aziz N, Bale S, Bick D, Das S, Gastier-Foster J, et al. Standards and guidelines for the interpretation of sequence variants: A joint consensus recommendation of the American College of Medical Genetics and Genomics and the Association for Molecular Pathology. Genet Med. 2015; 17: 405–424. https://doi.org/10.1038/gim.2015.30 PMID: 25741868
- Ballin N, Hotz A, Bourrat E, Küsel J, Oji V, Bouadjar B, et al. Genetical, clinical, and functional analysis
 of a large international cohort of patients with autosomal recessive congenital ichthyosis due to mutations in NIPAL4. Hum Mutat. 2019; 40: 2318–2333. https://doi.org/10.1002/humu.23883 PMID:
 31347739
- Sitek JC, Kulseth MA, Rypdal KB, Skodje T, Sheng Y, Retterstøl L. Whole-exome sequencing for diagnosis of hereditary ichthyosis. J Eur Acad Dermatol Venereol. 2018; 32: 1022–1027. https://doi.org/10.1111/jdv.14870 PMID: 29444371
- Boyden LM, Craiglow BG, Zhou J, Hu R, Loring EC, Morel KD, et al. Dominant De Novo Mutations in GJA1 Cause Erythrokeratodermia Variabilis et Progressiva, without Features of Oculodentodigital Dysplasia. J Invest Dermatol. 2015; 135: 1540–1547. https://doi.org/10.1038/jid.2014.485 PMID: 25398053
- Ishida-Yamamoto A. Loricrin keratoderma: A novel disease entity characterized by nuclear accumulation of mutant loricrin. Journal of Dermatological Science. 2003. pp. 3–8. https://doi.org/10.1016/s0923-1811(02)00143-3 PMID: 12615358
- Zhang J, Yang J, Jang R, Zhang Y. GPCR-I-TASSER: A Hybrid Approach to G Protein-Coupled Receptor Structure Modeling and the Application to the Human Genome. Structure. 2015; 23: 1538–1549. https://doi.org/10.1016/j.str.2015.06.007 PMID: 26190572
- Lefèvre C, Bouadjar B, Karaduman A, Jobard F, Saker S, Özguc M, et al. Mutations in ichthyin a new gene on chromosome 5q33 in a new form of autosomal recessive congenital ichthyosis. Hum Mol Genet. 2004; 13: 2473–2482. https://doi.org/10.1093/hmg/ddh263 PMID: 15317751
- Forli S, Huey R, Pique ME, Sanner M, Goodsell DS, Olson AJ. Computational protein-ligand docking and virtual drug screening with the AutoDock suite. https://doi.org/10.1038/nprot.2016.051 PMID: 27077332
- Humphrey W, Dalke A, Schulten K. VMD: Visual molecular dynamics. J Mol Graph. 1996; 14: 33–38. https://doi.org/10.1016/0263-7855(96)00018-5 PMID: 8744570

- Phillips JC, Braun R, Wang W, Gumbart J, Tajkhorshid E, Villa E, et al. Scalable molecular dynamics with NAMD. Journal of Computational Chemistry. John Wiley and Sons Inc.; 2005. pp. 1781–1802. https://doi.org/10.1002/jcc.20289 PMID: 16222654
- **38.** Wong AKL, Goscinski AM. A VMD plugin for NAMD simulations on Amazon EC2. Procedia Comput Sci. 2012; 9: 136–145. https://doi.org/10.1016/j.procs.2012.04.015
- Brooks BR, Brooks Iii CL, Mackerell AD, Nilsson L, Petrella RJ, Roux B, et al. CHARMM: The Biomolecular Simulation Program NIH Public Access. J Comput Chem. 2009; 30: 1545–1614. https://doi.org/10.1002/jcc.21287 PMID: 19444816
- 40. Laleh MA, Naseri M, Zonouzi AAP, Zonouzi AP, Masoudi M, Ahangari N, et al. Diverse pattern of gap junction beta-2 and gap junction beta-4 genes mutations and lack of contribution of DFNB21, DFNB24, DFNB29, and DFNB42 loci in autosomal recessive nonsyndromic hearing loss patients in Hormozgan, Iran. J Res Med Sci. 2017; 22. https://doi.org/10.4103/jrms.JRMS_976_16 PMID: 28900455
- López-Bigas N, Rabionet R, Arbonés ML, Estivill X. R32W variant in Connexin 31: mutation or polymorphism for deafness and skin disease? Eur J Hum Genet. 2001; 9: 70. https://doi.org/10.1038/sj.ejhg.5200569 PMID: 11175305
- Kooshavar D, Tabatabaiefar MA, Farrokhi E, Abolhasani M, Noori-Daloii M-R, Hashemzadeh-Chaleshtori M. Digenic inheritance in autosomal recessive non-syndromic hearing loss cases carrying GJB2 heterozygote mutations: assessment of GJB4, GJA1, and GJC3. Int J Pediatr Otorhinolaryngol. 2013; 77: 189–93. https://doi.org/10.1016/j.ijporl.2012.10.015 PMID: 23141803
- Tsuchiya H, Doki S, Takemoto M, Ikuta T, Higuchi T, Fukui K, et al. Structural basis for amino acid export by DMT superfamily transporter YddG. Nature. 2016; 534: 417–420. https://doi.org/10.1038/ nature17991 PMID: 27281193
- Landau M, Cohen-Bar-Dayan M, Hohl D, Ophir J, Wolf CR, Gat A, et al. Erythrokeratodermia variabilis with erythema gyratum repens-like lesions. Pediatr Dermatol. 2002; 19: 285–292. https://doi.org/10.1046/j.1525-1470.2002.00085.x PMID: 12220269
- Jha A, Taneja J, Ramesh V, Singh A. Annular epidermolytic ichthyosis: A rare phenotypic variant of bullous congenital ichthyosiform erythroderma. Indian Journal of Dermatology, Venereology and Leprology. Medknow Publications; 2015. pp. 194–197. https://doi.org/10.4103/0378-6323.152299 PMID: 25751346
- Saral S, Vural A, Wollenberg A, Ruzicka T. A practical approach to ichthyoses with systemic manifestations. Clinical Genetics. Blackwell Publishing Ltd; 2017. pp. 799–812. https://doi.org/10.1111/cge.12828 PMID: 27377997
- Vahlquist A, Fischer J, Törmä H. Inherited Nonsyndromic Ichthyoses: An Update on Pathophysiology, Diagnosis and Treatment. American Journal of Clinical Dermatology. Springer International Publishing; 2018. pp. 51–66. https://doi.org/10.1007/s40257-017-0313-x PMID: 28815464
- Oji V, Tadini G, Akiyama M, Blanchet Bardon C, Bodemer C, Bourrat E, et al. Revised nomenclature and classification of inherited ichthyoses: Results of the First Ichthyosis Consensus Conference in Sorze 2009. J Am Acad Dermatol. 2010; 63: 607–641. https://doi.org/10.1016/j.jaad.2009.11.020 PMID: 20643494
- 49. Eckl KM, Tidhar R, Thiele H, Oji V, Hausser I, Brodesser S, et al. Impaired epidermal ceramide synthesis causes autosomal recessive congenital ichthyosis and reveals the importance of ceramide acyl chain length. J Invest Dermatol. 2013; 133: 2202–2211. https://doi.org/10.1038/jid.2013.153 PMID: 23549421
- Fioretti T, Auricchio L, Piccirillo A, Vitiello G, Ambrosio A, Cattaneo F, et al. diagnostics Multi-Gene Next-Generation Sequencing for Molecular Diagnosis of Autosomal Recessive Congenital Ichthyosis: A Genotype-Phenotype Study of Four Italian Patients. [cited 7 May 2021]. https://doi.org/10.3390/diagnostics10120995 PMID: 33255364
- Fischer J. Autosomal recessive congenital ichthyosis. J Invest Dermatol. 2009; 129: 1319–21. https://doi.org/10.1038/jid.2009.57 PMID: 19434086
- 52. Honda Y, Kitamura T, Naganuma T, Abe T, Ohno Y, Sassa T, et al. Decreased Skin Barrier Lipid Acylcramide and Differentiation-Dependent Gene Expression in Ichthyosis Gene Nipal4-Knockout Mice. J Invest Dermatol. 2018; 138: 741–749. https://doi.org/10.1016/j.jid.2017.11.008 PMID: 29174370
- Laadhar S, Ben Mansour R, Marrakchi S, Miled N, Ennouri M, Fischer J, et al. Identification of a novel missense mutation in NIPAL4 gene: First 3D model construction predicted its pathogenicity. Mol Genet Genomic Med. 2020; 8. https://doi.org/10.1002/mgg3.1104 PMID: 31876100
- 54. Kusakabe M, Nagai M, Nakano E, Jitsukawa O, Nishigori C, Yamanishi K. A japanese case of ichthyosiform erythroderma with a novel mutation in NIPAL4/ichthyin. Acta Dermato-Venereologica. Medical Journals/Acta D-V; 2017. pp. 397–398. https://doi.org/10.2340/00015555-2550 PMID: 27868142

- 55. Maier D, Mazereeuw-Hautier J, Tilinca M, Cosgarea R, Jonca N. Novel mutation in NIPAL4 in a Romanian family with autosomal recessive congenital ichthyosis. Clin Exp Dermatol. 2016; 41: 279–282. https://doi.org/10.1111/ced.12740 PMID: 26456858
- 56. Dahlqvist J, Klar J, Hausser I, Anton-Lamprecht I, Pigg MH, Gedde-Dahl T, et al. Congenital ichthyosis: mutations in ichthyin are associated with specific structural abnormalities in the granular layer of epidermis. J Med Genet. 2007; 44: 615–20. https://doi.org/10.1136/jmg.2007.050542 PMID: 17557927
- Wajid M, Kurban M, Shimomura Y, Christiano AM. NIPAL4/ichthyin is expressed in the granular layer of human epidermis and mutated in two Pakistani families with autosomal recessive ichthyosis. Dermatology. 2010; 220: 8–14. https://doi.org/10.1159/000265757 PMID: 20016120
- 58. Bastaki F, Mohamed M, Nair P, Saif F, Mustafa EM, Bizzari S, et al. Summary of mutations underlying autosomal recessive congenital ichthyoses (ARCI) in Arabs with four novel mutations in ARCI-related genes from the United Arab Emirates. Int J Dermatol. 2017; 56: 514–523. https://doi.org/10.1111/ijd. 13568 PMID: 28236338
- Li H, Vahlquist A, Törmä H. Interactions between FATP4 and ichthyin in epidermal lipid processing may provide clues to the pathogenesis of autosomal recessive congenital ichthyosis. J Dermatol Sci. 2013; 69: 195–201. https://doi.org/10.1016/j.jdermsci.2012.11.593 PMID: 23290633
- **60.** Lee AY. Molecular mechanism of epidermal barrier dysfunction as primary abnormalities. Int J Mol Sci. 2020; 21. https://doi.org/10.3390/ijms21041194 PMID: 32054030