

# AMPA Receptor Encephalitis in a Patient With Metastatic Breast Cancer Receiving Palbociclib

## A Case Report

Elizabeth Matthews, MD, Barrie Schmitt, MD, Michlene Passeri, MD, Christopher Mizenko, MS, Karen Orjuela, MD, and Amanda Piquet, MD

*Neurol Neuroimmunol Neuroinflamm* 2022;9:e200012. doi:10.1212/NXI.0000000000200012

### Correspondence

Dr. Matthews  
elizabeth.2.matthews@  
cuanschutz.edu

## Abstract

### Objective

To report a case of  $\alpha$ -amino-3-hydroxy-5-methyl-4-isoxazolepropionic acid receptor encephalitis (AMPARE) as a potential immune-mediated complication of palbociclib (a cyclin-dependent kinase 4/6 inhibitor).

### Background

Medication-induced autoimmune encephalitis is an increasingly recognized entity. To date, cases have been reported with immune checkpoint inhibitors (ICIs), typically within 3 months and while cancer is responding to immunotherapy.

### Results

A 55-year-old woman with metastatic breast cancer presented with new-onset neurologic symptoms. After diagnosis and treatment in 2008, she was in remission from 2010 to 2021. In April 2021, she developed metastatic recurrence. She started palbociclib in June 2021. PET scan in August 2021 showed improved metastases without new lesions. In September 2021, she developed encephalopathy, vertical nystagmus, and ataxia. Workup revealed AMPA-R antibodies. Palbociclib was stopped, and she received steroids, IVIg, and rituximab with marked improvement in her neurologic symptoms.

### Discussion

AMPARE is a well-described paraneoplastic syndrome. However, it is now understood that paraneoplastic syndromes can be driven by immunomodulatory medications, namely ICIs. Although palbociclib primarily prevents tumor proliferation, emerging data suggest that it may also be immunomodulatory. Given that our patient's AMPARE developed shortly after initiation of palbociclib while her cancer was responding to therapy, we postulate that it may have been unmasked by palbociclib, similarly to what has been reported with ICIs.

---

From the Department of Neurology, University of Colorado Anschutz Medical Campus, Aurora.

Go to [Neurology.org/NN](https://www.neurology.org/NN) for full disclosures. Funding information is provided at the end of the article.

The Article Processing Charge was funded by the authors.

This is an open access article distributed under the terms of the Creative Commons Attribution-NonCommercial-NoDerivatives License 4.0 (CC BY-NC-ND), which permits downloading and sharing the work provided it is properly cited. The work cannot be changed in any way or used commercially without permission from the journal.

## Glossary

**AIE** = autoimmune encephalitis; **AMPA-R** =  $\alpha$ -amino-3-hydroxy-5-methyl-4-isoxazolepropionic acid receptor; **AMPARE** =  $\alpha$ -amino-3-hydroxy-5-methyl-4-isoxazolepropionic acid receptor encephalitis; **CDK** = cyclin-dependent kinase; **ICI** = immune checkpoint inhibitor; **irAE** = immune-related adverse event.

It is increasingly recognized that autoimmune encephalitis (AIE) may be induced or unmasked by immunomodulatory medications. To date, cases have been reported with immune checkpoint inhibitors (ICIs).<sup>1</sup> Palbociclib is a cyclin-dependent kinase 4/6 (CDK4/6) inhibitor, which primarily works by arresting tumor cells from entering the G1 cell cycle phase, as opposed to through immune system activation.<sup>2,3</sup> However, there is growing evidence that palbociclib may have previously unrecognized immunomodulatory effects and thus may also carry the risk of immune-related adverse events (irAEs).<sup>2,3</sup> We present a case of possible palbociclib-mediated AIE.

## Case Report

A 55-year-old woman with metastatic breast cancer presented with new-onset neurologic symptoms. She initially developed breast cancer in 2008 (ER+/PR+/HER2-, treated with lumpectomy, radiation, and tamoxifen), followed by contralateral breast cancer in 2009 (ER+/PR+/HER2+, treated with lumpectomy, chemotherapy [docetaxel/carboplatin/cyclophosphamide/trastuzumab], and hormonal therapy). She had no evidence of disease from 2010 until April 2021, when she developed facial swelling and was found to have bone and lymph node metastases. She received radiation from April 2021 to June 2021 and started palbociclib in June 2021. A PET scan in August 2021 showed improvement in her metastases without new lesions. In September 2021, she developed confusion, blurry vision, vertical nystagmus, ataxia, constipation, and urinary retention. MRIs are shown in the Figure. CSF showed a lymphocytic pleocytosis, and antibody evaluations (Mayo Clinic) revealed serum and CSF  $\alpha$ -amino-3-hydroxy-5-methyl-4-isoxazolepropionic acid receptor (AMPA-R) antibodies. She was switched from palbociclib to capecitabine and treated with steroids, IV immunoglobulin, and rituximab with marked improvement in her neurologic symptoms. At neurology follow-up, she had complete resolution of her nystagmus and ataxia and markedly improved cognitive (Montreal Cognitive Assessment was 8/30 during her admission, 27/30 at 2-month follow-up, and 29/30 at 6-month follow-up). Her cancer remains stable on capecitabine.

## Discussion

AMPA-R encephalitis has been well described as a paraneoplastic syndrome associated with breast (among other) cancers.<sup>4</sup>

However, it is increasingly recognized that paraneoplastic syndromes may be driven or unmasked by medications, notably ICIs.<sup>5</sup>

The mechanism behind ICI-associated encephalitis is quite logical. By inhibiting regulatory immune checkpoints, ICIs lead to increased antitumor immunity. However, this effect nonspecific, and unregulated immune activity can affect nearly every organ system, leading to a variety of irAEs. This can include exacerbation of underlying immunologic conditions unrelated to the cancer or can present as tumor antigen-driven paraneoplastic syndromes that are unmasked when exposed to ICIs—which has been demonstrated eloquently in mouse models.<sup>1</sup> When this unmasking occurs, the majority of cases occur within 3 months of ICI therapy.

Palbociclib has not historically been considered immunomodulatory. It is a CDK4/6 inhibitor, which primarily works by arresting tumor cells from entering the G1 cell cycle phase, thus preventing tumor proliferation. However, emerging data suggest that palbociclib may have significant immunomodulatory effects as well.<sup>2,3</sup> T regulatory cells are particularly dependent on CDK4/6 for proliferation and are disproportionately depleted compared with T effector cells, tipping the immune system balance toward autoimmunity.<sup>3</sup> Preclinical studies have shown that palbociclib also increases tumor antigen presentation and enhances cytotoxic T-cell activity.<sup>6,7</sup> A similar phenomenon has been described with cyclophosphamide; at low doses, it preferentially depletes T regulatory cells and increases cytotoxic T-cell activity, leading to enhanced antitumor immunity.<sup>8</sup>

In addition to preclinical studies, there is growing real-world evidence that palbociclib may have both beneficial and detrimental immunomodulatory effects. A combined analysis of 2 phase I clinical trials suggests that clinical response to palbociclib in combination with ICIs is driven by immune priming by palbociclib.<sup>9</sup> Palbociclib has also been associated with multiple systemic complications, a number of which are known to be immune mediated. Reports have included palbociclib-induced pneumonitis, hepatitis, nephritis, alopecia, vitiligo-like lesions, vasculitis, cutaneous lupus erythematosus, and Sweet syndrome.<sup>10-14</sup> Many of these cases improved with discontinuation of palbociclib plus corticosteroids.

Although it is possible that our patient's AMPA-R encephalitis was purely due to her underlying malignancy, her neurologic symptoms developed while her cancer was responding



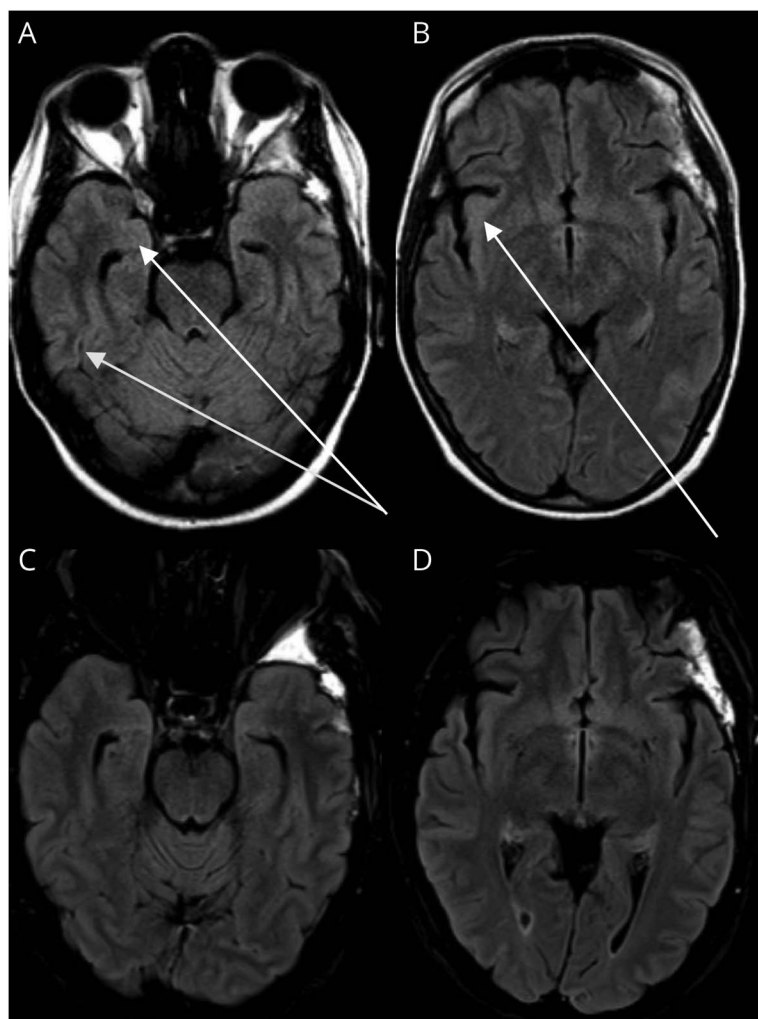

(A-B) T2/FLAIR images demonstrate subtle temporal and insular hyperintensities (arrows). (C-D) T2/FLAIR sequences six months posttreatment. Accounting for differences in technique, the subtle asymmetries on initial MRI are less apparent.

clinically and radiographically to treatment, whereas paraneoplastic syndromes are often described in the setting of tumor progression or recurrence.<sup>15,16</sup> Conversely, ICI-associated AIE is more likely to occur when cancer is responding to therapy.<sup>1,5</sup> Given that palbociclib has a distinct mechanism to ICIs, it is difficult to directly compare their complications. However, it does make plausible sense that successful antitumor activity and detrimental autoimmunity would be likely to co-occur due to an overall robust immune response to palbociclib. Based on this biologic plausibility, the timing of our patient's presentation, the state of her cancer, and her rapid recovery after discontinuation of palbociclib and initiation of immunotherapy, we postulate that palbociclib may have induced or unmasked her AMPAR encephalitis.

### Acknowledgment

The authors acknowledge the patient and her family for consenting to the publication of this case report, as well as the

University of Colorado oncology team for their collaboration in this patient's care.

### Study Funding

No targeted funding reported.

### Disclosure

A.L. Piquet has received research funding from the University of Colorado and Rocky Mountain MS Center, consulting fees from Genentech/Roche and Alexion, honorarium from MedLink, and publication royalties from Springer. E.A. Matthews, B. Schmitt, M.R. Passeri, C. Mizenko, and K.D. Orjuela report no disclosures. Go to [Neurology.org/NN](https://www.neurology.org/NN) for full disclosures.

### Publication History

Received by *Neurology: Neuroimmunology & Neuroinflammation* January 28, 2022. Accepted in final form May 17, 2022.

## Appendix Authors

Name	Location	Contribution
<b>Elizabeth Matthews, MD</b>	Department of Neurology, University of Colorado Anschutz Medical Campus, Aurora	Drafting/revision of the manuscript for content, including medical writing for content; major role in the acquisition of data; study concept or design; and analysis or interpretation of data
<b>Barrie Schmitt, MD</b>	Department of Neurology, University of Colorado Anschutz Medical Campus, Aurora	Drafting/revision of the manuscript for content, including medical writing for content, and analysis or interpretation of data
<b>Michlene Passeri, MD</b>	Department of Neurology, University of Colorado Anschutz Medical Campus, Aurora	Drafting/revision of the manuscript for content, including medical writing for content, and analysis or interpretation of data
<b>Christopher Mizenko, MS</b>	Department of Neurology, University of Colorado Anschutz Medical Campus, Aurora	Drafting/revision of the manuscript for content, including medical writing for content, and major role in the acquisition of data
<b>Karen Orjuela, MD</b>	Department of Neurology, University of Colorado Anschutz Medical Campus, Aurora	Drafting/revision of the manuscript for content, including medical writing for content, and analysis or interpretation of data
<b>Amanda Piquet, MD</b>	Department of Neurology, University of Colorado Anschutz Medical Campus, Aurora	Drafting/revision of the manuscript for content, including medical writing for content; major role in the acquisition of data; study concept or design; and analysis or interpretation of data

## References

- Zivelonghi C, Zekeridou A. Neurological complications of immune checkpoint inhibitor cancer immunotherapy. *J Neurol Sci.* 2021;424:117424. doi: 10.1016/j.jns.2021.117424
- Petroni G, Formenti SC, Chen-Kiang S, Galluzzi L. Immunomodulation by anticancer cell cycle inhibitors. *Nat Rev Immunol.* 2020;20(11):669-679. doi: 10.1038/s41577-020-0300-y
- Ameratunga M, Kipps E, Okines AFC, Lopez JS. To cycle or fight—CDK4/6 inhibitors at the crossroads of anticancer immunity. *Clin Cancer Res.* 2019;25(1):21-28. doi: 10.1158/1078-0432.CCR-18-1999
- Höftberger R, van Sonderen A, Leyboldt F, et al. Encephalitis and AMPA receptor antibodies: novel findings in a case series of 22 patients. *Neurology.* 2015;84(24):2403-2412. doi: 10.1212/WNL.0000000000001682
- Sechi E, Markovic SN, McKeon A, et al. Neurologic autoimmunity and immune checkpoint inhibitors: autoantibody profiles and outcomes. *Neurology.* 2020;95(17):e2442-e2452. doi: 10.1212/WNL.00000000000010632
- Deng J, Wang ES, Jenkins RW, et al. CDK4/6 inhibition augments anti-tumor immunity by enhancing T cell activation. *Cancer Discov.* 2018;8(2):216-233. doi: 10.1158/2159-8290.CD-17-0915
- Goel S, DeCristo MJ, Watt AC, et al. CDK4/6 inhibition triggers anti-tumor immunity. *Nature.* 2017;548(7668):471-475. doi: 10.1038/nature23465
- Abu Eid R, Razavi GSE, Mkrtichyan M, Janik J, Khleif SN. Old-school chemotherapy in immunotherapeutic combination in cancer: a low-cost drug repurposed. *Cancer Immunol Res.* 2016;4(5):377-382. doi: 10.1158/2326-6066.CIR-16-0048
- Egelston C, Guo W, Yost S, et al. Pre-existing effector T-cell levels and augmented myeloid cell composition denote response to CDK4/6 inhibitor palbociclib and pembrolizumab in hormone receptor-positive metastatic breast cancer. *J Immunother Cancer.* 2021;9(3):e002084. doi: 10.1136/jitc-2020-002084
- Gupta S, Caza T, Herrmann SM, Sakhiya VC, Jhaveri KD. Clinicopathologic features of acute kidney injury associated with CDK4/6 inhibitors. *Kidney Int Rep.* 2022;7(3):618-623. doi: 10.1016/j.ekir.2021.11.033
- Finnsdottir S, Sverrisdottir A, Björnsson ES. Hepatotoxicity associated with ribociclib among breast cancer patients. *Acta Oncol.* 2021;60(2):195-198. doi: 10.1080/0284186X.2020.1853228
- Jazieh KA, Budd GT, Dalpiaz N, Abraham J. Can CDK4/6 inhibitors cause fatal lung injury?. *Expert Rev Anticancer Ther.* 2019;19(11):917-919. doi: 10.1080/14737140.2019.1674651
- Silvestri M, Cristaudo A, Morrone A, et al. Emerging skin toxicities in patients with breast cancer treated with new cyclin-dependent kinase 4/6 inhibitors: a systematic review. *Drug Saf.* 2021;44(7):725-732. doi: 10.1007/s40264-021-01071-1
- Md LO, Md PE, Md SY, et al. Fatal palbociclib-related interstitial pneumonitis. *Arch Clin Med Case Rep.* 2019;3(4):162-166.
- Linke R, Schroeder M, Helmberger T, Voltz R. Antibody-positive paraneoplastic neurologic syndromes: value of CT and PET for tumor diagnosis. *Neurology.* 2004;63(2):282-286. doi: 10.1212/01.WNL.0000129983.06983.4E.
- Pelosof LC, Gerber DE. Paraneoplastic syndromes: an approach to diagnosis and treatment. *Mayo Clin Proc.* 2010;85(9):838-854. doi: 10.4065/mcp.2010.0099