

LETTER TO THE EDITOR

Pyoderma gangrenosum associated with Behçet's disease

Sertaç Ketenci¹, Ender Salbaş²

¹Rheumatology, Çiğli Training and Research Hospital, Izmir, Turkey

²Department of Physical Medicine and Rehabilitation, Ömer Halisdemir University Training and Research Hospital, Nigde, Turkey

A 26-year-old female patient was diagnosed with Behcet's disease in an off-center clinic due to the complaints of oral aphthae, genital ulceration, erythema nodosum, pathergy and human leukocyte antigen-B51 positivity. Her complaints decreased following treatment with colchicine and methylprednisolone. After a one-year interval without treatment, she was diagnosed as soft tissue infection on the front side of the leg. As there was no response to the intravenous (IV) antibiotherapy on the fifth day, a consultation was sought from the rheumatology department. In the examination, highly painful ulcerative lesions were considered to be a potential case of pyoderma gangrenosum (Figure 1a and b). Active oral aphthae and genital ulceration were also detected. The erythrocyte sedimentation rate was 110 mm/h. Symptoms were not compatible with inflammatory bowel disease. In the dermis biopsy, severe mixedtype perivascular inflammat ory reaction and focal abscess formation were reported, which was in line with the pyoderma gangrenosum diagnosis. After a three-day 100 mg/day IV methylprednisolone administration, 48 mg/day methylprednisolone and azathioprine 100 mg/day orally were initiated. Her ulcerative lesions started to heal and acute phase responses began to normalize.

Very few cases of pyoderma gangrenosum associated with Behçet's disease are available in the literature. In the identified cases, mostly intestinal involvement of Behçet's disease is observed. In our case, a pyoderma gangrenosum during the course of isolated mucocutaneous Behçet's disease was detected. While pyoderma gangrenosum is often associated with inflammatory bowel diseases, rheumatoid arthritis and vasculitis, conditions such as oral aphthae and genital ulceration, which may be overlooked, must be kept in mind and a potential Behçet's disease should not be ignored.

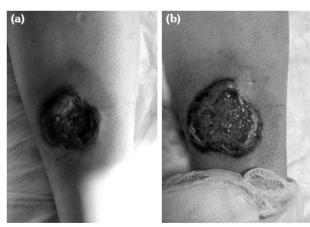

Figure 1. (a) Early view of pyoderma gangrenosum. **(b)** Established lesion of pyoderma gangrenosum.

Received: January 13, 2020 Accepted: March 16, 2020 Published online: December 10, 2020

Correspondence: Sertaç Ketenci, MD. Çiğli Eğitim ve Araştırma Hastanesi Romatoloji Bölümü, 35620 Çiğli, İzmir, Türkiye.

Tel: +90 507 - 866 55 33 e-mail: drsertacketenci@hotmail.com

Citation:

Ketenci S, Salbaş E. Pyoderma gangrenosum associated with Behçet's disease. Arch Rheumatol 2021;36(1):140-141.

This is an open access article under the terms of the Creative Commons Attribution-NonCommercial License. which permits use. distribution and reproduction in any medium. provided the original work is properly cited and is not used for commercial purposes (http://creativecommons.org/licenses/by-nc/4.0/).

Declaration of conflicting interests

The authors declared no conflicts of interest with respect to the authorship and/or publication of this article.

Funding

The authors received no financial support for the research and/or authorship of this article.

REFERENCES

- Ozuguz P, Kacar SD, Manav V, Karaca S, Aktepe F, Ulu S. Genital Ulcerative Pyoderma Gangrenosum in Behçet's Disease: A Case Report and Review of the Literature. Indian J Dermatol 2015;60:105.
- 2. Türsen Ü, Türsen B. Ulcerative lesions in Behcet's disease. Ulcers 2012;146797:1-9.