## Iranian Journal of Neurology

### **Original Paper**

Iran J Neurol 2016; 15(1): 34-45

# Spatial distance between anatomically- and physiologicallyidentified targets in subthalamic nucleus deep brain stimulation in Parkinson's disease

Received: 23 Aug 2015 Accepted: 07 Nov 2015

Mansour Parvaresh-Rizi<sup>1</sup>, Alireza Tabibkhoei<sup>1</sup>, Gholamali Shahidi<sup>1</sup>, Janardan Vaidyanathan<sup>2</sup>, Amirreza Tabibkhoei<sup>1</sup>, Mohammad Rohani<sup>1</sup>

<sup>1</sup> Department of Neurosurgery, School of Medicine AND Rasoul-E-Akram Hospital, Iran University of Medical Sciences, Tehran, Iran

<sup>2</sup> Neuromodulation, Medtronic, Mumbai, India

#### Keywords

Parkinson's Disease; Deep Brain Stimulation; Intraoperative Monitoring; Anatomic Target; Physiologic Target

#### Abstract

**Background:** Subthalamic nucleus (STN) stimulation is the treatment of choice for carefully chosen patients with idiopathic Parkinson's disease (PD) and refractory motor fluctuations. We evaluated the value of intraoperative electrophysiology during STN deep brain stimulation (DBS) procedures in refining the anatomically-defined target.

**Methods:** We determined the spatial distance between the anatomical and physiological targets along x, y and z axes in 50 patients with PD who underwent bilateral subthalamic nucleus DBS surgery.

**Results:** The mean spatial distance between anatomical and functional targets was  $1.84 \pm 0.88$  mm and the least distances in different methods were 0.66 mm [standard error (SE): 0.07], 1.07 mm (SE: 0.08) and 1.01 mm (SE: 0.08) on x, y and z axes, respectively, for the

combined method.

**Conclusion:** The most physiologically-accurate anatomical targeting was achieved via a combination of multiple independent methods. There was a statistically significant difference between the anatomical and functional targets in all methods (even the combined) on the y coordinate, emphasizing the need for intraoperative electrophysiological monitoring to refine the anatomico-radiologically-defined target.

#### Introduction

Subthalamic nucleus (STN) stimulation is an effective therapy for the amelioration of Parkinson's disease (PD) motor symptomatology and drug-induced dyskinesias.<sup>1-7</sup>

STN deep brain stimulation (DBS) is the surgical treatment of choice for medically refractory PD in carefully selected patients.<sup>6,8,9</sup> However, the best means of targeting this nucleus still remains a matter of discussion. This is partly because of the small size of the STN, its biconvex shape, and triple oblique orientation.<sup>8,10</sup> Due to lack of contrast between the

Iranian Journal of Neurology © 2016 Email: ijnl@tums.ac.ir

Corresponding Author: Mansour Parvaresh-Rizi Email: m\_parvaresh@yahoo.com STN and surrounding structures on regular computed tomography (CT) and T1 weighted magnetic resonance imaging (MRI) sequences, information from these modalities are often complemented with T2 weighted MR images, printed and digitalized anatomical brain atlases, high-resolution T1-T2 maps, functional atlases, and databases. In addition, integration of multiple functional and anatomical references may also be employed to facilitate surgical targeting.<sup>11</sup>

The accuracy of DBS lead placement and electrode location planning is the key factor for therapeutic efficacy.<sup>4,10,12,13</sup> A small deviation in the electrode positioning may cause severe side effects such as speech disorders, muscle contractions, ocular deviations, or visual defects to name a few. Hence, it is critical to perform precise surgical target localization, reduce error at every stage of the procedure and perform electrode location planning to achieve optimal surgical outcomes.

The specific objectives of this cross-sectional retrospective study were to identify the distance between the anatomical and functional target based on each targeting method, evaluate the confidence provided by each anatomical targeting method and defining the spatial position of the functional target without performing post-operative conditionally safe MRI scans.

#### **Materials and Methods**

This retrospective cross-sectional study included data from 50 idiopathic PD patients referred to our department (41 males and 9 females) from July 2006 to September 2009, aged between 31 and 72 years for bilateral STN-DBS (a total of 100 procedures). Each patient was carefully selected by a team of specialists consisting of a movement disorder neurologist, a functional stereotactic neurosurgeon, psychologist and a neuropsychiatric.

Patients were selected as per the following criteria: age under 75 years, disabling motor fluctuations and drug-induced dyskinesia refractory to medical therapy. The exclusion criteria were as follows: the presence of cognitive impairment, major depression or marked cerebral (both cortical and ventricular) atrophy on neuroimaging studies.

The scope of the study is as shown in figure 1. It includes the pre-operative targeting based on multiple independent methods (direct, indirect and combined methods) which are compared to the intra-operative results of microelectrode recording (MER) and macroelectrode stimulation (MES). Postoperatively the spatial position of the functional target is calculated using a mathematical model without performing a post-operative MRI.

#### Acquisition of image data

Placement of the Leksell G stereotactic frame (Elekta Instruments AB, Stockholm, Sweden) with an attached MRI compatible localizer was performed prior to MRI for each patient. The frame was placed parallel to the orbitomeatal line using ear bars inserted into the patient's external auditory meatus that were attached to the base ring and then pivoting the base ring into the desired alignment.

General anesthesia was maintained during imaging and with the head frame fixed within the head coil. The patient remained immobilized during the MRI acquisition reducing potential movementrelated artifacts. The following stereotactic brain MRI sequences were obtained using a 1.5 tesla Philips Gyroscan MRI scanner:

• Pre-operative three-dimensional (3D) T1 weighted volumetric sequence with an isotropic voxel  $(1 \times 1 \times 1 \text{ mm})$  acquired using an intravenous contrast to enhance the definition of blood vessels

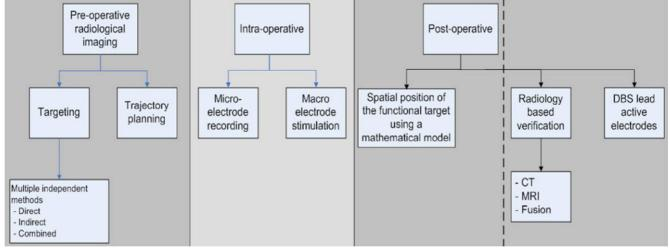

Figure 1. Scope of the study

• Two sets of coronally and axially oriented two-dimensional T2 weighted fast spin echo sequences (TR: 2800 ms, TE: 110 ms, flip angle 90°, NEX 4, square pixel of size: 1 × 1 mm, slice thickness 1.5 mm, inter-slice spacing 0 mm, matrix 256 × 256).

None of the above sequences had gantry angulation (zero tilt), and the sequences were strictly axial or coronal. The radiology department shimmed the magnets on a regular basis to minimize the distortion in MRI sequences.

#### Anatomical targeting

The coordinates were calculated with respect to the Leksell stereotactic system with the arc used in the lateral right configuration. No fusion was used in this approach to minimize the error of the fusion algorithms. The following six independent anatomical targeting methods were used:

Atlas-based targeting: We used the digitalized version of the Schaltenbrand and Wahren stereotactic brain atlas reformatted and linearly scaled to the anterior commissure-posterior commissure to fit the individual patient's anatomy (e.g., width of the third ventricle). The center of the motor part of STN on each side was chosen and its coordinates were determined.<sup>14</sup>

T2 weighted MRI-based direct targeting with manual calculations on axial and coronal orientations: The STN is located lateral to the red nucleus (RN), dorsal to the substantia nigra (SN) and medial to the posterior limb of the internal capsule, has a hypointense signal intensity on T2 weighted MRI. The anterior and lateral boundaries of the RN can be best visualized on an axial T2 weighted MRI. The anatomical relationship between these three structures can assist in the identification of the surgical target location within the STN. We used the axial and coronal planes of T2 weighted images separately to define the dorsolateral part of the STN for targeting and two sets of coordinates (X, Y, and Z) were determined. Calculations on the axial and coronal plane were done manually on the MRI console.

T2 weighted MRI-based targeting by Stereonauta software: Using above relationships between the three structures (SN, RN, and STN), after registration of the stereotactic images on the Stereonauta software (Estudios e Investigaciones Neurológicas, S.L., Madrid, Spain), we determined the target on axial and coronal T2 weighted images separately. Two sets of coordinates (X, Y, and Z) were determined. In all the 50 patients, we considered a mean error of < 0.5 mm for registration of the Leksell stereotactic frame in Stereonauta software.

Combined method: The last set of coordinates was a combination of the aforementioned five

methods, which was defined by the stereotactic neurosurgeon as an average of all previous coordinates, heuristically considering outliers.

After defining the anatomical target, the safest trajectory for electrophysiological exploration (with five simultaneous trajectories) was determined on the 3D T1 weighted contrast enhanced MRI with a 6 mm circle of safety. A look ahead up to 10 mm beyond the target was done to reaffirm safety. These trajectory settings were arc and ring angles on the Leksell stereotactic system with the arc used in the lateral right configuration.

#### Surgical procedure

All patients gave their informed consent. Antiparkinsonian medications were withdrawn the night before surgery (the long acting medications withdrawn earlier as deemed appropriate by the movement disorder neurologist). Under general anesthesia, in semi sitting position the stereotactic frame was fixed, imaging and targeting performed and then attached to the Mayfield head holder. Under strict sterile conditions, a C-shaped incision on the coronal suture was made after marking the entry points on the skin with the stereotactic guidance and a cutaneous flap reflected. Two 14 mm burr holes were made on the uppermost part of the cranium according to planned trajectory about 4 cm from the midline and anterior to the coronal suture. The dura was opened in a circular shape of about 5 mm in diameter first on the left side. After completion of the procedure on the left side, the dura was opened in a similar manner on the right side. Continuous irrigation with normal saline minimized entry of intracranial air and possible brain shift.

Using a stereotactic micro-drive (microTargeting drive, FHC Inc., Bowdoin, MI, USA) five parallel platinum-iridium microelectrodes were inserted through the dural opening directed to the location of the combined anatomical target. These five electrodes were arranged in a "+ plus" configuration resulting in central, anterior posterior, medial and lateral parallel trajectories. The distance between the central trajectory to others was 2 mm, measured center to center. MER was started 10 mm above the anatomical target and continued in incremental steps of 0.5 mm, and the discharge pattern of neurons was identified. Below the thalamus we usually found some cells with a low firing rate that probably belong to a thin strip of gray matter located between the thalamic and lenticular fasciculi, the zona incerta. After this, a marked increase in the background noise defined the STN which cells have large amplitudes and an irregular firing pattern with a firing rate of around

25-50 Hz. Finally, without a clear border the electrodes entered the SN with low background noise and high-frequency tonic discharge.

The length of MER recordings along each was determined, trajectory and а 3D electrophysiological view of the STN was inferred. After that the recording electrodes, were withdrawn by 10 mm and the overlying macroelectrode in the selected trajectory was introduced (other macroelectrodes remained withdrawn to prevent a possible microsubthalamotomy effect). The therapeutic window (the difference between the intensity of electrical current thresholds of best clinical effects and side-effects) predicts clinical longterm efficacy and determines which trajectory and to which point along this trajectory, the permanent DBS lead should be implanted for optimal clinical results. This point is our gold standard (the physiological/functional target) according to which, the accuracy of other anatomical targeting methods could be assessed. The permanent DBS lead contains four electrodes, centered on this functional target each measuring 1.5 mm in width with 0.5 mm spacing in between them and a diameter of 1.27 mm (model-3389, Medtronic Inc., Minneapolis, USA).

Using propofol and dexmedetomidine for maintenance of general anesthesia with bispectral index (BIS) monitoring we could lighten the patients just before initiation of recording and stimulation. Clinical effects of stimulation were monitored with contralateral hand tremor, wrist rigidity, and bradykinesia. The beneficial effects of acute test stimulation were observed in the 1-3 mAmp range. Side effects secondary to stimulation included contralateral muscle contractions and/or eye deviation among others as mentioned in literature. MES up to a supramaximal threshold of 5 mAmps was considered acceptable to choose a trajectory for implanting the DBS lead with intra-operative fluoroscopic guidance using lateral crosshairs. A synopsis of side-effects of acute macro-stimulation in the STN region are summarized in table 1.

The day after both DBS leads were placed we implanted the implantable neurostimulator (model Kinetra, Medtronic Inc., Minneapolis, USA) in the left infraclavicular area subcutaneously. All patients underwent a post-operative brain CT scan to rule out possible complications especially intracerebral hemorrhage (ICH). We followed them for a minimum of 1 year for the onset of delayed complications such as infection.

#### Calculation of target deviation

As depicted in figure 2, plane P is the axial plane

through combined anatomical point (A). Plane P' is the plane of "arc" (=) and line AE is the central trajectory in this plane defined with "ring" angle =  $\beta$ . Point F is the functional target along the trajectory AE.

According to the angle between plane P' and plane P, normal vector of P' is:

$$\overrightarrow{N_1} = 0\hat{i} - \sin\alpha\hat{j} + -\cos\alpha\hat{k}$$
(1)

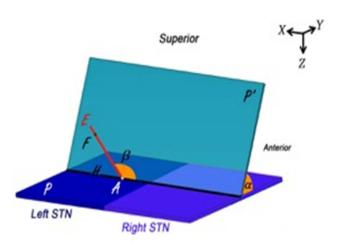

Figure 2. Schematic for calculation of target deviation

Since point A is in the plane P' and its coordinates are defined, the equation of plane p' could be expressed as:

 $-z \cos \alpha - y \sin \alpha = -z_A \cos \alpha - y_A \sin \alpha$  (2) Now, by equating dot product  $\overrightarrow{AE}$ .  $\overrightarrow{AH}(|\overrightarrow{AH}| = 1)$  with cosine of the angle between them:

$$\cos(\pi - \beta) = -\cos\beta = \overline{AE}. \overline{AH} =$$

$$\frac{(X_E - X_A)\hat{i} + (Y_E - Y_A)\hat{j} + (Z_E - Z_A)\hat{k}}{\sqrt{(X_E - X_A)^2 + (Y_E - Y_A)^2 + (Z_E - Z_A)^2}}. (\hat{II} - \hat{OI} + \hat{OK})$$

$$\begin{cases} \text{with considering P normal:} \frac{(Y_E - Y_A)}{(Z_E - Z_A)} = \cot\alpha \\ \text{E is an arbitrary point of line AE} \end{cases}$$

line equation AE:  $\frac{(X-X_A)}{-\cos\beta} = \frac{(Y-Y_A)}{\sin\beta\cos\alpha} = \frac{(Z-Z_A)}{-\sin\beta\sin\alpha}$ (3)

And direction vector of line AE can be also derived:

$$\overrightarrow{\mathbf{N}_2} = -\cos\beta \hat{\mathbf{i}} + \sin\beta\cos\alpha \hat{\mathbf{j}} - \sin\beta\sin\alpha \hat{\mathbf{k}}$$
(4)

As portrayed in figure 3 points  $A_1$ ,  $A_2$ ,  $A_3$  and  $A_4$  are respective to point A on other trajectories at the same level on the microdriver and the functional target could be also on trajectories other than central (points  $F_1$ ,  $F_2$ ,  $F_3$  and  $F_4$ ) with defined distance to points  $A_i$  (d). The functional target may be inferior than the anatomical target (–d), which is not shown in figure 3.

Iran J Neurol 2016; 15(1)

Anatomic and physiologic spatial distance in STN-DBS surgery

Table 1. The side-effects of synopsis acute macro-stimulation in the subthalamic nucleus region for Parkinson's disease (PD)

Motor	Occulomotor	Sensory	Autonomic	Affective	Limbic
Tonic at high frequency and	Extrinsic	Contralateral hemibody	Heat sensation,	Feeling electric current	
tetanic at low frequency, used to	Ipsilateral eye adduction, upward or downward	transient parasthesias could	flushing, sweating,	initially, dizziness,	or acute depressive
distinguish between off-phase	deviation or lid retraction	be the sensory-motor part of	piloerection, nausea,	anxiety, breathing	states may occur time
and stimulation-induced dystonia	Side effects related to current spread to third cranial	STN	vomiting,	difficulties, discomfort	locked with
Evoked by current spreading to	nerve fibers which pass ventromedially to the STN,	Dysesthesias at low	vasoconstriction,	in the chest,	stimulation rarely
the corticobulbar and	close to the posterior border of the red nucleus and to	stimulation intensities in the	changes in	uncomfortable feeling	Pathologic or mirthful
corticospinal tracts which	the medial part of the substantia nigra, before leaving	upper or lower limb could	hemodynamics	in the head or with	laughter or
surround the STN anterolaterally	the brainstem	be due to stimulation of the	Could be because of	vision	pseudobulbar crying
passing through the posterior limb	Usually do not habituate	red nucleus (which is more	current spreading to		
of the internal capsule	If these occur at low or medium stimulation intensities	medial and posterior).	the limbic part of	cannot be related	current spreading in
No habituation, consider a more	consider a more lateral trajectory for evaluation	Consider an anteriolateral	STN or to the	specifically to any	the limbic part of
medial or posterior trajectory if	Reduced voluntary ipsilateral conjugate eye deviation	trajectory	descending	anatomical sub-	STN or substantia
the threshold is very low resulting	progressively resulting in conjugate controversive eye	Persistent parasthesias	sympathetic fibers	structure	nigra
in a narrow therapeutic window	deviation (to the stimulation side) at higher intensities	could be due to current	passing in the zona	Usually tolerate and	
Usually present as tonic	are related to stimulation of the occulomotor	spreading to the medial	incerta (dorsomedial	the trajectory can be	
contraction and phasic	corticoganglionic loop inside the STN or the activation	leminscus located	to the STN) or to the	used if there is optimal	
fasciculation contralaterally or	of the prefrontal-occulomotor projections to	posterioventral to the STN	posterior part of the hypothalamus	benefit on Parkinson's	
bilaterally to stimulation in the	diecephalic and brainstem structures in the lateral part		(anterior to the STN)	symptoms	
face (forehead, eyebrow, eyelid	of the STN.		These symptoms do		
muscles, cheek, lip or chin muscles), contractions of the	Stimulation-induced conjugate ocular deviation rapidly		not persist in the long		
contralateral upper limb intrinsic	habituates and even if elicited at low-intensity thresholds		term		
muscles more than the lower	does not imply the need to explore another trajectory.		Stimulation site		
limb	Intrinsic		acceptable if there are		
Dysarthia and dysphonia usually	Bilateral asymmetric mydriasis more marked for the		optimal benefits on		
time locked with stimulation	ipsilateral side of stimulation can be induced by		Parkinson's		
une rocked with summation	stimulation of the descending sympathetic fibers in the		symptoms		
	zona incerta (dorsomedially to the STN) or by		5 1		
	stimulation of posteroventral hypothalamus, the so-				
	called sympathetic hypothalamic area of Hess (anteriorly to the STN)				
	These symptoms are rapidly adapting and usually these				
	side-effects do not require a change in trajectory.				
	Unilateral change in pupil diameter, homolateral to the				
	stimulation side with or without an ipsilateral eye				
	deviation occurs with the stimulation of the				
	parasympathetic component of the third cranial nerve				
	If the above occurs at low stimulation intensities a				
	lateral trajectory has to be considered (as the trajectory				
	may be located too medially)				
STN: Subthalamic nucleus	may be rocated too mediany)				
5117. Submananie nucleus					

38

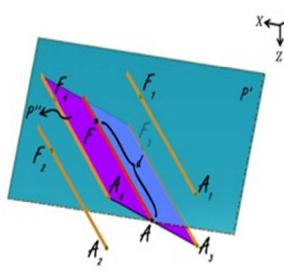

Figure 3. Anatomical and functional targets

According to figure 3, plane P" is orthogonal to plane P' and AF is the intersection of these two planes.

By using the cross product of direction vector of line AF and normal vector of plane P', the normal vector of plane P'' would be determined as:

$$\begin{vmatrix} i & j & k \\ -\cos\beta & \sin\beta\cos\alpha & -\sin\beta\sin\alpha \\ 0 & -\sin\alpha & -\cos\alpha \end{vmatrix} = (-\sin\beta)\hat{i} + (-\cos\beta\cos\alpha)\hat{j} + (=\cos\beta\sin\alpha)\hat{k}$$
(5)

By using normal vector of plane P", equation of plane P" passing through point A could be expressed as:  $(-\sin \beta) (x-x_A) + (-\cos \beta \cos \alpha) (y-y_A) + (+\cos \beta \sin \alpha) (z-z_A) = 0$  (6)

Coordinates of points A1 and A2 are considered as:

$$A_i = (X_{A_i}, Y_{A_i}, Z_{A_i}), i = 1, 2$$

The distance between points  $A_1$  and  $A_2$  to point A is 2 mm, so,

$$(x_{A_i} - x_A)^2 + (y_{A_i} - y_A)^2 + (z_{A_i} - z_A)^2 = 2^2$$
 (7)

Points A,  $A_1$ ,  $A_2$ ,  $A_3$  and  $A_4$  are on the same plane. Plane P' passes through points  $A_1$  and  $A_2$ , thus:

$$-z_{A_i} \cos \alpha - y_{A_i} \sin \alpha = i z_A \cos \alpha - y_A \sin \alpha \quad (8)$$

Direction vector of line  $AA_i$  is perpendicular to normal vector of line AF:

$$(X_{A_i} - X_A)(-\cos\beta) + (Y_{A_i} - Y_A)(\sin\beta\cos\alpha) + (Z_{A_i} - Z_A)(-\sin\beta\sin\alpha) = 0$$
(9)

By solving simultaneous equations 7, 8 and 9, parametric values of  $A_1$  and  $A_2$  could be expressed as:

$$\begin{cases} x_{A_1} = x_A - 2\sin\beta \\ y_{A_1} = y_A - 2\cos\beta.\cos\alpha \\ z_{A_1} = z_A + 2\cos\beta.\sin\alpha \end{cases}$$
(10)
$$\begin{cases} x_{A_2} = x_A + 2\sin\beta \\ y_{A_2} = y_A + 2\cos\beta.\cos\alpha \end{cases}$$

Coordinates of points A<sub>3</sub> and A<sub>4</sub> are considered as:

(11)

 $A_i(X_{A_i}, Y_{A_i}, Z_{A_i}), i = 3, 4$ 

 $|z_{A_{\alpha}} = z_{A} - 2\cos\beta.\sin\alpha$ 

The distance between points  $A_3$  and  $A_4$  to point A is 2 mm, plane P" passes through points  $A_3$  and  $A_4$ and direction vector of line  $AA_i$  is perpendicular to normal vector of line AF.

Similarly to  $A_1$ ,  $A_2$ , parametric values of  $A_3$ ,  $A_4$  could be expressed as:

$$\begin{cases} x_{A_{3}} = x_{A} \\ y_{A_{3}} = y_{A} + 2\sin\alpha \\ z_{A_{3}} = z_{A} + 2\cos\alpha \end{cases}$$
(12)  
$$\begin{cases} x_{A_{4}} = x_{A} \\ y_{A_{4}} = y_{A} - 2\sin\alpha \\ z_{A_{4}} = z_{A} - 2\cos\alpha \end{cases}$$
(13)

Note that direction vectors of all trajectories  $A_iF_i$ (i = 1, 2, 3, 4) are equal to direction vector of line AF and their length is 1 mm and also all points  $F_i$  (i = 1, 2, 3, 4) are on the respective lines  $A_iF_i$  (i = 1, 2, 3, 4), so to clarify coordinates of points  $F_i$ :

$$\begin{cases} \overline{A_{1}F_{1}} \| \overline{N_{2}} \\ | \overline{N_{2}} | = 1 = | \overline{AF_{1}} | = d | \overline{N_{2}} | \rightarrow \overline{A_{1}F_{1}} = d \overline{N_{2}} \rightarrow \\ \begin{cases} (X_{F_{1}} - X_{A_{1}}) = d\cos\beta \\ (Y_{F_{1}} - Y_{A_{1}}) = +dsin\betacos\alpha \rightarrow \\ (Z_{F_{1}} - Z_{A_{1}}) = -dsin\betasin\alpha \\ \end{cases} \\ \begin{cases} X_{F_{1}} = X_{A_{1}} - dcos\beta \\ Y_{F_{1}} = Y_{A_{1}} + dsin\betacos\alpha \\ Z_{F_{1}} = Z_{A_{1}} - dsin\betasin\alpha \end{cases}$$
(14)

Using all of equations 10, 11, 12 and 13 in equation 14 we determined parametric values of  $F_1$ ,  $F_2$ ,  $F_3$  and  $F_4$  respectively:

Right lateral trajectory and left medial trajectory:

$$\begin{cases} x_{F_1} = x_{A_1} - 2\sin\beta - d\cos\beta \\ y_{F_1} = y_{A_1} - \cos\alpha (2\cos\beta - d\sin\beta) \\ z_{F_2} = z_{A_2} + \sin\alpha (2\cos\beta - d\sin\beta) \end{cases}$$
(15)

Iran J Neurol 2016; 15(1)

Right medial trajectory and left lateral trajectory:

$$\begin{cases} x_{F_2} = x_{A_2} + 2\sin\beta - d\cos\beta \\ y_{F_2} = y_{A_2} + \cos\alpha (2\cos\beta + d\sin\beta) \\ z_{F_1} = z_{A_1} - \sin\alpha (2\cos\beta + d\sin\beta) \end{cases}$$
(16)

Right or left anterior trajectory:

$$\begin{cases} x_{F_3} = x_{A_3} - d\cos\beta \\ y_{F_3} = y_{A_3} + 2\sin\alpha + d\sin\beta\cos\alpha \\ z_{F_3} = z_{A_3} + 2\cos\alpha - d\sin\beta\sin\alpha \end{cases}$$
(17)

Right or left posterior trajectory:

$$\begin{cases} x_{F_4} = x_{A_4} - d\cos\beta \\ y_{F_4} = y_{A_4} - 2\sin\alpha + d\sin\beta\cos\alpha \\ z_{F_4} = z_{A_4} - 2\cos\alpha - d\sin\beta\sin\alpha \end{cases}$$
(18)

Right or left central trajectory:  $\begin{cases}
x_F = x_A - d\cos\beta \\
y_F = y_A + d\sin\beta\cos\alpha \\
z_F = z_A - d\sin\beta\sin\alpha
\end{cases}$ (19)

Finally the spatial distance between anatomical (A) and functional (F<sub>i</sub>) targets (delta) was calculated as:

$$\Delta = \sqrt{\left(x_{F_{i}} - x_{A}\right)^{2} + \left(y_{F_{i}} - y_{A}\right)^{2} + \left(z_{F_{i}} - z_{A}\right)^{2}}$$
(20)

To determine the significance of the difference between the anatomical and functional targets along the three axes (X, Y, and Z) an analysis was carried out using SPSS software (version 16, SPSS Inc., Chicago, IL, USA). We used Wilcoxon and paired t-tests for analyzing this difference. Pearson's correlation coefficient defined the strength of linear dependence between coordinates of two targets on each axes for comparing accuracy of targeting between different methods. Furthermore, independent t-test and analysis of variance (ANOVA) compared the "delta" between right and left sides on the five different trajectories (anterior,

central, medial, lateral and posterior).

#### Results

Of the 50 bilaterally implanted patients in this study, 9 were females and 41 were males. The mean age was  $50.45 \pm 9.17$  years. We recorded STN signals in 1 and 5 trajectories in 1 and 22% of STNs respectively (Figure 4). Table 2 shows the mean lengths of STN recorded on various trajectories on the right and left sides.

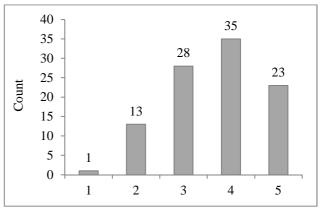

Figure 4. Number of trajectories in which subthalamic nucleus signal was recorded

In each case, we selected one of the five trajectories (anterior, central, medial, lateral or posterior) for placement of the permanent DBS lead on either sides and most frequently it was the central trajectory (Figure 5).

We determined the anatomical target (by six different methods) and the functional target along the three axes(X, Y, and Z). We evaluated the normal distribution of the parameters with one-sample Kolmogorov-Smirnov along each coordinate axes. Parameters of Y and Z coordinates had normal distributions and for X coordinate, the distribution was not normal.

For the X coordinate, using non-parametric Wilcoxon test, we compared the statistical difference between anatomical and the functional targeting methods. Only in the atlas-based method, we found a statistical difference between them along the X axis (Table 3).

Table 2. Mean lengths of subthalamic nucleus recorded on various trajectories on right and left sides

Trajectory (mm)	Central	Anterior	Posterior	Medial	Lateral
Target					
Right STN (mean length $\pm$ SD )	$4.02\pm2.30$	$3.10\pm2.72$	$3.44\pm2.16$	$3.16\pm2.34$	$2.43 \pm 2.53$
Left STN (mean length $\pm$ SD )	$4.20\pm2.06$	$3.61 \pm 2.81$	$2.65\pm2.42$	$2.08 \pm 2.18$	$2.42 \pm 2.22$
CD. Stondard deviation, CTN, Subthalamia nucleus					

SD: Standard deviation; STN: Subthalamic nucleus

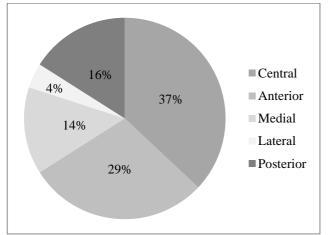

Figure 5. Trajectory selection distribution

Using paired t-test, there was a statistical difference between functional and all six anatomical targeting methods on Y axis; but on the Z axis, just in the manual/axial plane we found a statistically significant difference (Table 2).

Comparing the distances between functional and anatomical targets in six methods on three coordinates which can show the accuracy and partial error of targeting between these anatomical methods (Table 4 and Figure 6).

The less the mean distance and the range of confidence interval, the more accurate is the targeting method, so we also defined the correlation between coordinates of functional and anatomical targets in six methods on each axis (Table 5).

Coordinate axis		Combined	Manual coronal	Manual axial	Stereonauta coronal	Stereonauta axial	Atlas based
Significance	X (Wilcoxon)	0.950	0.340	0.190	0.580	0.720	0.047
(two-tailed)	Y (paired t-test)	0.010	< 0.001	0.037	0.002	< 0.001	0.001
	Z (paired t-test)	0.710	0.180	0.040	0.920	0.290	0.650

Coordinate axes	Combined	Manual coronal	Manual axial	Stereonauta coronal	Stereonauta axial	Atlas based
Х						
Mean	0.66	2.63	2.65	2.87	2.68	3.4
Range of 95% CI	0.51-0.81	1.35-3.9	1.39-3.9	1.54-4.2	1.4-3.9	2-4.8
SE	0.07	0.64	0.63	0.66	0.62	0.7
Y						
Mean	1.07	2.06	1.52	1.50	1.60	1.84
Range of 95% CI	0.91-1.23	1.75-2.37	1.2-18	1.21-1.78	1.29-1.92	1.53-2.1
SE	0.08	0.15	0.16	0.14	0.15	0.15
Z						
Mean	1.01	1.55	1.48	1.26	1.53	1.76
Range of 95% CI	0.85-1.18	1.17-1.92	1.13-1.82	0.98-1.54	1.05-2.01	1.16-2.37
SE	0.08	0.18	0.17	0.13	0.24	0.30

SE: Standard error; CI: Confidence interval

The mean difference between combined method of anatomical targeting and functional target chosen is defined as "delta" was  $1.84 \pm 0.88$  mm (range: 0-4.25 mm). Using the independent t-test, we compared delta on the right and left sides ( $1.83 \pm 0.91$  and  $1.75 \pm 0.86$  mm, respectively) and found no statistical difference between them (P = 0.680).

Identifying delta for each trajectory separately (Table 6), the central trajectory was the least (0.98  $\pm$  0.74 mm) with an interesting statistical difference with others (using least significant difference-post-hoc test of ANOVA, P < 0.001).

The pre-operative unified PD rating scale III

scores OFF and ON medication was  $54.52 \pm 5.40$  and  $18.22 \pm 2.88$ , respectively. Post-operative score yielded was  $12.80 \pm 3.14$  in stimulation ON and medication ON (with a 40% decrease in L-dopa equivalent dosage) state that showed significant difference comparing with both pre-operative scores (P < 0.001).

This study was conducted to evaluate the accuracy and precision of six anatomical targeting methods in comparison with intra-operative localization using MER and MES. This is arranged according to Pearson's correlation coefficient between coordinates of two targets along each axes in table 7.

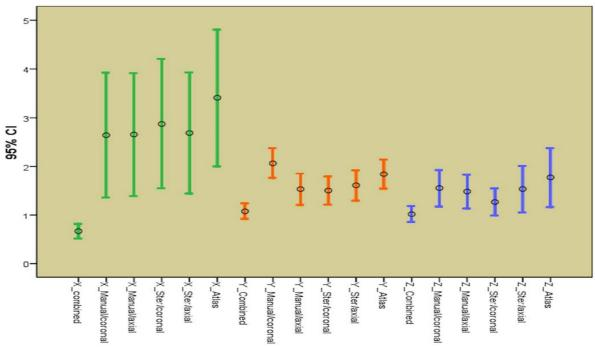

Figure 6. Comparing distances between anatomical and functional targets

Table 5. Pearson's correlation coefficient between coordinates of two targets on each axes for six different methods

Axes	Combined	Manual coronal	Manual axial	Stereonauta coronal	Stereonauta axial	Atlas based
Х	0.990	0.790	0.800	0.780	0.82	0.760
Y	0.920	0.814	0.751	0.792	0.818	0.775
Ζ	0.970	0.820	0.839	0.857	0.856	0.775

Table 6. Descriptive analysis of "delta" on five dif	fferent trajectories
--	----------------------

Electrode	Mean ± SD	SE	95% CI	for mean	Minimum	Maximum	
Lietti oue	Wieali ± SD	SE	Lower bound	Upper bound	Iviiiiiiuiii		
Posterior	$2.551 \pm 0.629$	0.157	2.216	2.886	2.00	4.25	
Central	$0.986 \pm 0.743$	0.122	0.739	1.234	0.00	2.50	
Anterior	$2.292\pm0.322$	0.060	2.169	2.415	2.00	3.40	
Medial	$2.315 \pm 0.491$	0.131	2.032	2.599	2.00	3.61	
Lateral	$2.160 \pm 0.228$	0.114	1.797	2.522	2.02	2.50	
Total	$1.848\pm0.879$	0.088	1.674	2.023	0.00	4.25	

SD: Standard deviation; CI: Confidence interval; SE: Standard error

Different methods	X	Y	Z
The most accurate	Combined	Combined	Combined
$2^{nd}$	Stereonauta/axial	Stereonauta/axial	Stereonauta/coronal
3 <sup>rd</sup>	Manual/axial	Manual/coronal	Stereonauta/axial
$4^{\text{th}}$	Manual/coronal	Stereonauta/coronal	Manual/axial
5 <sup>th</sup>	Stereonauta/coronal	Atlas based	Manual/coronal
The least accurate	Atlas based	Manual/axial	Atlas based

#### Discussion

The most accurate targeting method on each coordinate axes was a combination of all six methods by an experienced functional stereotactic neurosurgeon and the second most accurate method was using the Stereonauta software in coronal plane for Z and in axial plane for Y and X coordinates. Overall the combination of all methods is the closet

anatomical estimate of the physiological target. The spatial position of the functional target is calculated later in this section.

Several prior studies using atlases for targeting are known to be not accurate enough and have remarkable limitations, as they are extracted from limited brain specimens and also with degeneration antero-supero-lateral transposition of the STN

Parvaresh-Rizi et al.

occurs with aging chronologically and in the disease life cycle itself.<sup>11,15-17</sup>

On the other hand, in a study performed by Zonenshayn et al.<sup>18</sup> to compare different anatomical targeting methods, the most precise was a combined approach and followed by an mid-commissural point based method using the Schaltenbrand and Wahren Atlas. Interestingly MRI-guided targeting had the least accuracy.

In the current study, anatomical atlas-based indirect targeting presented among the two least accurate methods on three axes. Direct targeting using T2 MRI was the second most accurate method.

In some other studies, MER and MES were reported to be time-consuming procedures, which were associated with complications such as ICH and infection. They were not helpful in improving accuracy of targeting either.<sup>3,6</sup>

Foltynie et al.<sup>19</sup> studied different targeting methods on 79 patients and emphasized that the ideal method remains unknown but MER may lead to increased complications and even death. They attribute increase in surgery time, dural opening and consequently prolonged cerebrospinal fluid leakage may itself exacerbate brain shift; however precise anatomical targeting without dural opening is sufficient to obtain optimal results.

In the current study, the time required for five simultaneous MER trajectories and subsequent MES per STN was about 60 minutes. In a 1-year follow-up after surgery, no superficial or deep infection was observed. During the procedure, a semi-sitting position was used (as close as possible to the MRI acquisition position), placement of the frontal burr holes on the uppermost part of the skull and also continuous irrigation with normal saline minimized intracranial air penetration and possible brain shift.<sup>17</sup>

In addition, it merits consideration that comparison of anatomical-functional target distances on each coordinate axes revealed statistical difference on Y coordinate between all six pre-operative localization methods and on X and Z coordinates, in Atlas and manual/axial methods respectively.

It is worthwhile noting that among our 100 STN DBS procedures, non-central trajectories were chosen for permanent stimulation as the functional target in 63%. Thus, although accurate pre-operative anatomical targeting may reduce the need for invasive intra-operative exploration and thereby decrease the surgical duration and procedure-related complications, certain intra-operative electrophysiological measurements are still required to compensate for the possible inadequacy of these targeting methods.

A review article, which was published by Benabid,<sup>20</sup> emphasizes on efficacy of MER despite the presence of some potential complications. In a study by Molinuevo et al.<sup>3</sup>, on 15 PD patients who underwent bilateral STN DBS, a significant difference between location of pre-operative anatomical target and final surgical target was found  $(2.1 \pm 1.3 \text{ mm}, \text{more than 4 mm in 10\% of patients})$ . In the current study, the difference between these two targets in 100 procedures was  $1.84 \pm 0.88 \text{ mm}$  (more than 3 mm in 7% of cases).

In the current study, we determined the mean "delta" for each trajectory and found a significant difference between the central trajectory (0.99 mm) and other trajectories which might be due to a measurement bias. In fact, "delta" on the central trajectory could be any value but the least it could be on other trajectories is 2 mm, as the distance between central and other four parallel trajectories is 2 mm.

Many previously published studies emphasize on beginning the procedure on the contralateral side of the patient's dominant symptoms because between the two STN (left and right) procedures, targeting accuracy may significantly decrease on the second side due to brain shift and even perform more comprehensive MER on this side.<sup>21</sup> Despite beginning the surgical procedure on the left side in all patients at our center, we found no statistically significant difference between "delta" on both sides which were  $1.75 \pm 0.86$  and  $1.83 \pm 0.92$  mm on right and left STN's respectively (P = 0.680).

Finally, we used the following formulae as a mathematical model for composition of inaccuracy of anatomical targeting and probable intra-operative brain shift to identify X, Y, and Z coordinates of the final (functional) target for the right/left STN according to the coordinates of the anatomical target, depth at which the permanent DBS lead was placed (distal end of the distal most electrode) and arc and ring angles on the Leksell stereotactic system.

Right lateral trajectory and left medial trajectory:

$$\begin{cases} x_{F_{I}} = x_{A_{I}} - 2\sin\beta - d\cos\beta \\ y_{F_{I}} = y_{A_{I}} - \cos\alpha(2\cos\beta - d\sin\beta) \\ z_{F_{2}} = z_{A_{2}} + \sin\alpha(2\cos\beta - d\sin\beta) \end{cases}$$

Right medial trajectory and left lateral trajectory:

$$\begin{cases} x_{F_2} = x_{A_2} + 2\sin\beta - d\cos\beta \\ y_{F_2} = y_{A_2} + \cos\alpha(2\cos\beta + d\sin\beta) \\ z_{F_1} = z_{A_1} - \sin\alpha(2\cos\beta + d\sin\beta) \end{cases}$$

Right or left anterior trajectory:

Anatomic and physiologic spatial distance in STN-DBS surgery

 $\begin{cases} x_{F_3} = x_{A_3} - d\cos\beta \\ y_{F_3} = y_{A_3} + 2\sin\alpha + d\sin\beta\cos\alpha \\ z_{F_3} = z_{A_3} + 2\cos\alpha - d\sin\beta\sin\alpha \end{cases}$ 

Right or left posterior trajectory:  $\begin{cases}
x_{F_4} = x_{A_4} - d\cos\beta \\
y_{F_4} = y_{A_4} - 2\sin\alpha + d\sin\beta\cos\alpha
\end{cases}$ 

 $z_{\rm E} = z_{\rm A} - 2\cos\alpha - d\sin\beta\sin\alpha$ 

Right or left central trajectory:

$$\begin{cases} x_F = x_A - d\cos\beta \\ y_F = y_A + d\sin\beta\cos\alpha \end{cases}$$

 $\left(z_{\rm F}=z_{\rm A}-d\sin\beta\sin\alpha\right)$ 

We could not identify any formulae for calculating these parameters according to pre- and intra-operative findings during the literature review. These could easily be incorporated in a simple program like Microsoft Excel (version 2010). In studies that used post-operative MRI for determining the exact location of permanent electrode to compare it with pre-operative target, magnetic artifact of the electrode itself, represented as the origin of errors in this process.<sup>22-25</sup>

Limitations in the above study can be addressed in future research. It would have been more purposeful to perform a post-operative conditionally safe MRI brain scan to compare the anatomical location with the final lead location as guided by the intra-operative electrophysiology. This would be relevant to identify systematic errors that can be

#### References

- Accolla E, Caputo E, Cogiamanian F, Tamma F, Mrakic-Sposta S, Marceglia S, et al. Gender differences in patients with Parkinson's disease treated with subthalamic deep brain stimulation. Mov Disord 2007; 22(8): 1150-6.
- Amirnovin R, Williams ZM, Cosgrove GR, Eskandar EN. Experience with microelectrode guided subthalamic nucleus deep brain stimulation. Neurosurgery 2006; 58(1 Suppl): ONS96-102.
- Molinuevo JL, Valldeoriola F, Valls-Sole J. Usefulness of neurophysiologic techniques in stereotactic subthalamic nucleus stimulation for advanced Parkinson's disease. Clin Neurophysiol 2003; 114(10): 1793-9.
- Nowinski WL, Liu J, Thirunavuukarasuu A. Quantification and visualization of the three-dimensional inconsistency of the subthalamic nucleus in the Schaltenbrand-Wahren brain atlas. Stereotact Funct Neurosurg 2006; 84(1): 46-55.
- O'Gorman RL, Shmueli K, Ashkan K, Samuel M, Lythgoe DJ, Shahidiani A, et al. Optimal MRI methods for direct stereotactic targeting of the subthalamic nucleus and

globus pallidus. Eur Radiol 2011; 21(1): 130-6.

- Patel NK, Plaha P, O'Sullivan K, McCarter R, Heywood P, Gill SS. MRI directed bilateral stimulation of the subthalamic nucleus in patients with Parkinson's disease. J Neurol Neurosurg Psychiatry 2003; 74(12): 1631-7.
- Pinto S, Le Bas JF, Castana L, Krack P, Pollak P, Benabid AL. Comparison of two techniques to postoperatively localize the electrode contacts used for subthalamic nucleus stimulation. Neurosurgery 2007; 60(4 Suppl 2): 285-92.
- Ashkan K, Blomstedt P, Zrinzo L, Tisch S, Yousry T, Limousin-Dowsey P, et al. Variability of the subthalamic nucleus: the case for direct MRI guided targeting. Br J Neurosurg 2007; 21(2): 197-200.
- Odekerken VJ, van Laar T, Staal MJ, Mosch A, Hoffmann CF, Nijssen PC, et al. Subthalamic nucleus versus globus pallidus bilateral deep brain stimulation for advanced Parkinson's disease (NSTAPS study): a randomised controlled trial. Lancet Neurol 2013; 12(1): 37-44.

corrected by a dynamic correction factor which can be used to recalculate the stereotactic coordinates.

#### Conclusion

The most physiologically accurate method for anatomical targeting is a combination of multiple independent methods with experience of a stereotactic neurosurgeon and it is ideal to refine the same with intra-operative neurophysiological recording (MER) and stimulation (MES) to identify the optimal functional target in real time.

A question to be answered in future studies is the significance of a number of recording trajectories (single sequential vs. multiple simultaneous) and whether a correlation is present between intraoperative neurophysiological monitoring and better clinical outcome?

#### **Conflict of Interests**

The authors declare no conflict of interest in this study.

#### Acknowledgments

We thank M. Hamidifard MD. and B. Helli for their help in preparing mathematical model.

**How to cite this article:** Parvaresh-Rizi M, Tabibkhoei A, Shahidi Gh, Vaidyanathan J, Tabibkhoei A, Rohani M. Spatial distance between anatomically- and physiologically-identified targets in subthalamic nucleus deep brain stimulation in Parkinson's disease. Iran J Neurol 2016; 15(1): 34-45.

- Patel NK, Khan S, Gill SS. Comparison of atlas- and magnetic-resonance-imagingbased stereotactic targeting of the subthalamic nucleus in the surgical treatment of Parkinson's disease. Stereotact Funct Neurosurg 2008; 86(3): 153-61.
- Guo T, Parrent AG, Peters TM. Surgical targeting accuracy analysis of six methods for subthalamic nucleus deep brain stimulation. Comput Aided Surg 2007; 12(6): 325-34.
- Andrade-Souza YM, Schwalb JM, Hamani C, Eltahawy H, Hoque T, Saint-Cyr J, et al. Comparison of three methods of targeting the subthalamic nucleus for chronic stimulation in Parkinson's disease. Neurosurgery 2008; 62(Suppl 2): 875-83.
- Koike Y, Shima F, Nakamizo A, Miyagi Y. Direct localization of subthalamic nucleus supplemented by single-track electrophysiological guidance in deep brain stimulation lead implantation: techniques and clinical results. Stereotact Funct Neurosurg 2008; 86(3): 173-8.
- 14. Starr PA. Placement of deep brain stimulators into the subthalamic nucleus or

Iran J Neurol 2016; 15(1)

Globus pallidus internus: technical approach. Stereotact Funct Neurosurg 2002; 79(3-4): 118-45.

- den Dunnen WF, Staal MJ. Anatomical alterations of the subthalamic nucleus in relation to age: a postmortem study. Mov Disord 2005; 20(7): 893-8.
- 16. Goodman RR, Kim B, McClelland S, Senatus PB, Winfield LM, Pullman SL, et al. Operative techniques and morbidity with subthalamic nucleus deep brain stimulation in 100 consecutive patients with advanced Parkinson's disease. J Neurol Neurosurg Psychiatry 2006; 77(1): 12-7.
- Patel NK, Plaha P, Gill SS. Magnetic resonance imaging-directed method for functional neurosurgery using implantable guide tubes. Neurosurgery 2007; 61(5 Suppl 2): 358-65.
- Zonenshayn M, Rezai AR, Mogilner AY, Beric A, Sterio D, Kelly PJ. Comparison of anatomic and neurophysiological methods

for subthalamic nucleus targeting. Neurosurgery 2000; 47(2): 282-92.

- Foltynie T, Zrinzo L, Martinez-Torres I, Tripoliti E, Petersen E, Holl E, et al. MRIguided STN DBS in Parkinson's disease without microelectrode recording: efficacy and safety. J Neurol Neurosurg Psychiatry 2011; 82(4): 358-63.
- Benabid AL. Deep brain stimulation for Parkinson's disease. Curr Opin Neurobiol 2003; 13(6): 696-706.
- 21. Hamid NA, Mitchell RD, Mocroft P, Westby GW, Milner J, Pall H. Targeting the subthalamic nucleus for deep brain stimulation: technical approach and fusion of pre- and postoperative MR images to define accuracy of lead placement. J Neurol Neurosurg Psychiatry 2005; 76(3): 409-14.
- 22. Chen SY, Lee CC, Lin SH, Hsin YL, Lee TW, Yen PS, et al. Microelectrode recording can be a good adjunct in magnetic resonance image-directed subthalamic

nucleus deep brain stimulation for parkinsonism. Surg Neurol 2006; 65(3): 253-60.

- 23. Starr PA, Christine CW, Theodosopoulos PV, Lindsey N, Byrd D, Mosley A, et al. Implantation of deep brain stimulators into the subthalamic nucleus: technical approach and magnetic resonance imaging-verified lead locations. J Neurosurg 2002; 97(2): 370-87.
- 24. Yelnik J, Damier P, Demeret S, Gervais D, Bardinet E, Bejjani BP, et al. Localization of stimulating electrodes in patients with Parkinson disease by using a threedimensional atlas-magnetic resonance imaging coregistration method. J Neurosurg 2003; 99(1): 89-99.
- 25. Zonenshayn M, Sterio D, Kelly PJ, Rezai AR, Beric A. Location of the active contact within the subthalamic nucleus (STN) in the treatment of idiopathic Parkinson's disease. Surg Neurol 2004; 62(3): 216-25.