

Research

Open Access

Quantification of angiogenesis in estrogen receptor-positive and negative breast carcinoma

JB Parentes-Vieira¹, PV Lopes-Costa¹, CG Pires¹, AR dos Santos¹, JD Pereira-Filho¹ and BB da Silva*^{1,2}

Address: ¹Department of Gynecology, Federal University of Piauí, Teresina, Piauí, Brazil and ²Avenida Elias João Tajra, 1260, Apt. 600, Bairro Jockey Club, CEP: 64049-300, Teresina, Piauí, Brazil

Email: JB Parentes-Vieira - joaparentes@uol.com.br; PV Lopes-Costa - pvlcosta@uol.com.br; CG Pires - cleicilene@ig.com.br; AR dos Santos - alessa@terra.com.br; JD Pereira-Filho - joaodedeusmast@hotmail.com; BB da Silva* - beneditoborges@globo.com

* Corresponding author

Published: 24 August 2007

Received: 18 July 2007

International Seminars in Surgical Oncology 2007, **4**:22 doi:10.1186/1477-7800-4-22

Accepted: 24 August 2007

This article is available from: <http://www.issoonline.com/content/4/1/22>

© 2007 Parentes-Vieira et al; licensee BioMed Central Ltd.

This is an Open Access article distributed under the terms of the Creative Commons Attribution License (<http://creativecommons.org/licenses/by/2.0>), which permits unrestricted use, distribution, and reproduction in any medium, provided the original work is properly cited.

Abstract

Background: The objective of this study was to evaluate angiogenesis according to CD34 antigen expression in estrogen receptor (ER)-positive and negative breast carcinomas.

Methods: This study comprised 64 cases of infiltrating ductal carcinoma in postmenopausal women divided into two groups: Group A: ER-positive, n = 35; and Group B: ER-negative, n = 29. The anti-CD34 monoclonal antibody was used as a marker for endothelial cells. Microvessel count was carried out in 10 fields per slide using a 40× objective lens (magnification 400×). Statistical analysis of the data was performed using Student's t-test ($p < 0.05$).

Results: The mean number of vessels stained with the anti-CD34 antibody in the estrogen receptor-positive and negative tumors was 23.51 ± 1.15 and 40.24 ± 0.42 , respectively. The number of microvessels was significantly greater in the estrogen receptor-negative tumors ($p < 0.001$).

Conclusion: ER-negative tumors have significantly greater CD34 antigen expression compared to ER-positive tumors.

Background

There has been growing interest in the important role played by the estrogen receptor in the clinical care of patients with breast cancer [1]. Only around 6 – 10% of normal breast epithelial cells express estrogen receptors (ER), while around 60% of primary breast cancers are ER-positive [2,3]. This possibility makes the definition of estrogen receptor status a routine procedure in the management of a patient with breast cancer, primarily as a predictive and then as a prognostic factor [4]. A relatively better prognosis may be expected in patients whose

tumors express estrogen receptors compared with tumors that do not [5,6].

Estrogen, by interacting with ER, plays an important role not only in the regulation and differentiation of the normal breast epithelium but also in breast tumorigenesis [7]. Estrogen deprivation has been shown to result in a marked reduction in angiogenesis, which returns to pre-treatment levels following estrogen replacement [8,9].

There is considerable experimental evidence showing that tumor growth is dependent on angiogenesis; moreover, a

tumor will not grow to more than 1–2 mm, around 10⁶ cells, nor metastasize if neovascularization from preexisting capillaries fails to occur [10,11].

In general, malignant tumors with poor prognosis were found to have high microvessel density (MVD) [12]. Several papers have shown that the quantification of angiogenesis by counting blood vessels provides an independent assessment of prognosis [13]. A correlation between ER status and microvessel count (MVC) in a breast tumor would be of great interest, useful not only for defining prognosis but also for the selection of patients with initial breast cancer for hormone therapy [7]. Some authors have reported a reduction in the expression of vascular endothelial growth factor (VEGF) in ER-positive breast tumors, principally in those with high levels of ER-alpha [14,15]. Other investigators have found no difference and others even same an increase in the MVC of ER-positive compared to ER-negative tumors [16,17]. Therefore, in view of these controversies, the present study evaluated angiogenesis and ER status in biopsy samples from pretreatment breast carcinomas.

Methods

This study included tumor samples from 64 patients, who had been postmenopausal for at least two years and who were receiving care at the Mastology Department of the Federal University of Piauı. These patients were submitted to surgical treatment between 2004 and 2006 for estrogen receptor-positive and negative infiltrating ductal breast carcinoma. None of these patients had undergone any prior treatment. The study was approved by the Institutional Review Board of the Federal University of Piauı and the patients signed an informed consent form prior to undergoing diagnostic biopsy. The samples were obtained from incisional biopsy carried out prior to definitive treatment. The biopsy samples were fixed in buffered formalin and stained with hematoxylin-eosin for confirmation of the diagnosis of invasive ductal carcinoma. All samples were then submitted to immunohistochemical analysis to evaluate estrogen receptor status. Tumors with nuclear staining that was semiquantitatively classified as high (>10% immunoreactive cells) were considered positive [18].

The cases were then divided into two groups: Group A: ER-positive, n = 35; and Group B: ER-negative, n = 29. Patients ranged in age from 47 to 82 years (mean 52.40 years) in Group A and from 46 to 88 years (mean 58.38 years) in Group B. The size of the tumors in the two groups ranged from 2.5 to 5 cm, stage II, mean tumor size 3.36 and 3.26 in groups A and B, respectively. The groups were considered homogeneous with respect to age and to the size and histological grade of the tumor (Table 1). For CD34 antigen immunostaining, specific primary mono-

clonal antibody for CD34 was used (Anti-human Hematopoietic Progenitor Cell, CD34 Class II, Clone QBEnd 10, Code M 7165, DAKO Corporation, Carpinteria, CA, USA) at a dilution of 1:25 with bovine serum albumin (BSA). Antigen retrieval was carried out in a steamer containing sodium citrate buffer (pH = 6) at 90°C for 30 minutes. Sections were then incubated overnight with the primary specific antibody at 4°C. Color was developed using DAB (3-3' diaminobenzidine, SIGMA code 5637), a chromogenic substrate. Liver hemangiomas were used to test positive and negative controls for the immunohistochemical reaction.

Microvessel count was performed by two independent observers, who were blinded with respect to the patients' identities. A Nikon Eclipse E400 light microscope was used to count microvessels and was coupled to a color video camera that transmitted the image to a microcomputer and hence to a monitor, counting being performed with the aid of an image analysis software program (Imagelab). Initially, the areas with greater microvessel density were identified at a magnification of 40×. Microvessel count was performed in 10 fields in each of these areas of highest density (40× objective lens, 10× ocular lens), total magnification 400×. Units of vessel counts were identified according to the criteria established by Weidner et al [19], who described them as a group of brown-stained endothelial cells, clearly separated from the adjacent microvessels, tumoral cells and other conjunctive tissues. The vessel lumen, although usually

Table 1: Characteristics of the patients in the study groups

Age (years)	Group A	Group B
Mean	52.40	58.38
SE	2.32	2.26
SD	13.75	12.18
P = 0.070: Student's t-test; P = 0.204: Mann-Whitney's non-parametric test		
Tumor size (cm)		
Mean	3.36	3.26
SE	0.21	0.22
SD	1.25	1.19
P = 0.746: Student's t-test; P = 0.833: Mann-Whitney's non-parametric test		
Histological grade	n (%)	n (%)
1	12 (34.29)	8 (27.59)
2	16 (45.71)	11 (37.93)
3	7 (20.00)	10 (34.48)
total	35 (100.00)	29 (100.00)
P = 0.426: Chi-square test		

Group A: ER-positive, n = 35; Group B: ER-negative, n = 29
SD: standard derivation; SE: standard error

present, was not a criterion used to define a microvessel, and red blood cells were not used to define vessel lumens. Partially identified vessels that were not completely contained within the fields under analysis were not considered in the vessel count. In each case, microvessel density consisted of the mean number of vessels counted in ten fields.

Student's t-test and the Mann-Whitney non-parametric test were used to establish homogeneity between the two groups with respect to age and tumor volume. The Chi-square test was used to evaluate the difference between the two groups with respect to histological grade (Table 1). Student's t-test was used to compare the mean number of vessels in the two groups ($p < 0.05$).

Results

Under light microscopy, varying degrees of vascular neoformation were found in the two groups. There were greater concentrations of microvessels stained brown by the anti-CD34 antibody in the tumor samples from the estrogen receptor-negative group compared to the estrogen receptor-positive tumors (Figures 1 and 2). Quantitative analyses of the microvessels in the 10 fields revealed a mean vessel count of 23.51 ± 0.72 in the estrogen receptor-positive tumors and 40.24 ± 1.54 in the estrogen receptor-negative tumors (Table 2). This difference was statistically significant ($p < 0.001$). There was excellent agreement and low interobserver variance between the two observers for the 64 specimens ($R^2 = 0.99$).

Discussion

The growth and proliferation of tumor cells, as well as their metastatic dissemination, have been shown to be preceded and facilitated by the formation of new blood vessels from preexisting capillaries [11]. Angiogenesis has been considered an independent prognostic factor [8]; therefore, its assessment may provide additional information on the biological profile of the tumor, and may have applications in prognostic evaluation and as a therapeutic target in human breast carcinoma [13,20]. Nevertheless, although a higher density of microvessels is generally found in malignant breast tumors with the worst prognosis and estrogen receptor-negative tumors have a relatively poorer prognosis, conflicting reports have been published on the correlation between tumoral angiogenesis and ER status [5-7,12,15,16].

In the present study, microvessel count in estrogen receptor-negative breast carcinomas of postmenopausal women was significantly greater compared to estrogen receptor-positive breast carcinomas. The women in the two groups were homogenous with respect to age and to the size and histological grade of the tumor, which made comparison between the two groups feasible. The tumor

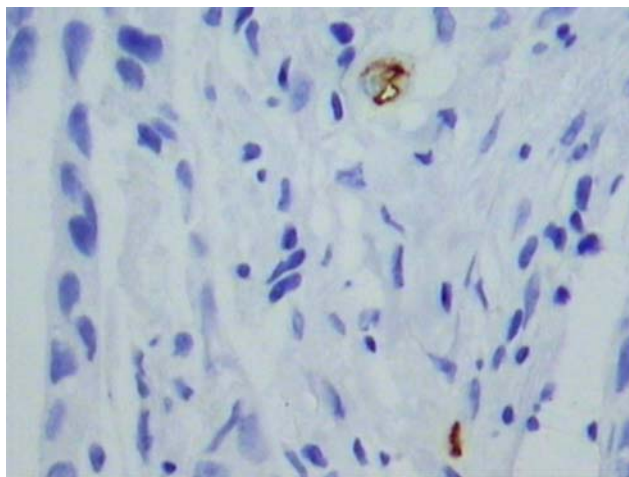

Figure 1

Microphotograph of a histological section of estrogen receptor-positive breast carcinoma (patient #5), showing sparse vessels stained with anti-CD34 (Original magnification, 400 \times).

specimens in the present study were obtained from wedge biopsy; therefore, it is unlikely that the results obtained simply reflect tumor heterogeneity, which is a recognized methodological problem [17]. Studies carried out to evaluate the effect of tumor heterogeneity in microvessel count in breast cancer specimens have focused on the use of core biopsies [17], which contain less tumor volume than the preoperative wedge biopsies used in this study.

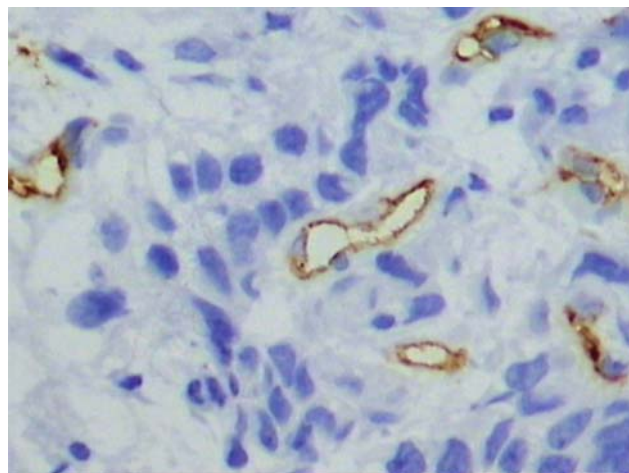

Figure 2

Microphotograph of a histological section of estrogen receptor-negative breast carcinoma (patient #8), showing a high concentration of microvessels stained with anti-CD34 (Original magnification, 400 \times).

Table 2: Mean number of microvessels in estrogen receptor-positive (A) and estrogen receptor-negative (B) breast carcinoma.

Group	n	Mean	SE	SD	Maximum	Minimum
A	35	23.51	0.72	4.31	34.00	14.00
B	29	40.24*	1.54	8.31	61.00	21.00

* The difference was statistically significant ($p < 0.001$).

CD34 was selected from the available markers because it is a sensitive marker that stains the neoplastic endothelium more strongly than the normal endothelium [21].

The presence of a significantly lower number of vessels in the ER-positive breast tumors observed in the present study indicates a correlation between tumor angiogenesis and estrogen receptor status. Moreover, in an *in vivo* study using nude female mice, Ali et al. [15] showed that high levels of ER-alpha downregulate angiogenic factors VEGF and integrin alphavbeta3 ($\alpha v \beta 3$), leading to inhibition of tumor angiogenesis.

On the other hand, Erdem et al. [16] failed to show any difference between mean MVD values in estrogen receptor-positive and negative tumors. The samples in that study consisted of archival specimens collected around 7–10 years previously. However, for some investigators, material kept in storage for a long time may result in loss of antigenicity for some markers [22]. Likewise, in samples obtained by core needle biopsy from breast tumors of 158 patients, Vamesu [7] showed that a high microvessel density was significantly more common in patients with ER-positive/PR-negative tumors. Nevertheless, the possible effect of tumor heterogeneity on microvessel counts in specimens originating from core biopsies should be emphasized [17] as well as the overexpression of variants of the subtypes of estrogen receptor that affect the regulation of tumor angiogenesis [23].

Of the multitude of growth factors that regulate angiogenesis, VEGF is believed to be the most important, whereas exon-deleted variants of ER-alpha, such as ERDelta3, a variant frequently overexpressed in breast cancer, may exert an undesirable effect, contributing significantly to VEGF production and thus exacerbating tumor growth *in vivo* [23]. Therefore, a better understanding of the correlation between VEGF and the subtypes of estrogen receptors and their variants in breast cancer, in combination with their prognostic importance, may lead to the development of therapeutic strategies directed against VEGF or its receptor.

References

- Hanstein B, Djahansouzi S, Dall P, Beckmann MW, Bender HG: **Insights into the molecular biology of the estrogen receptor define novel therapeutic targets for breast cancer.** *Eur J Endocrinol* 2004, **150**:243-255.
- Dickson RB, Lippman ME: **Control of human breast cancer by estrogen, growth factors, and oncogenes.** *Cancer Treat Res* 1988, **40**:119-165.
- Jacquemier JD, Hassoun J, Torrente M, Martin PM: **Distribution of estrogen and progesterone receptors in healthy tissue adjacent to breast lesions at various stages – immunohistochemical study of 107 cases.** *Breast Cancer Res Treat* 1990, **15**:109-117.
- Fitzgibbons PL, Page DL, Weaver D, Thor AD, Allred DC, Clark GM, Ruby SG, O'Malley F, Simpson JF, Connolly JL, Hayes DF, Edge SB, Lichter A, Schnitt SJ: **Prognostic factors in breast cancer. College of American Pathologists Consensus Statement 1999.** *Arch Pathol Lab Med* 2000, **124**:966-978.
- Teixeira C, Reed JC, Pratt MA: **Estrogen promotes chemotherapeutic drug resistance by a mechanism involving Bcl-2 proto-oncogene expression in human breast cancer cells.** *Cancer Res* 1995, **55**:3902-3907.
- Putti TC, El-Rehim DM, Rakha EA, Paish CE, Lee AH, Pinder SE, Ellis IO: **Estrogen receptor-negative breast carcinomas: a review of morphology and immunophenotypical analysis.** *Mod Pathol* 2005, **18**:26-35.
- Vamesu S: **Angiogenesis and ER/PR Status in Primary Breast Cancer patients: an Analysis of 158 Needle Core Biopsies.** *Rom J Morphol Embryol* 2007, **48**:25-31.
- Folkman J: **Seminars in Medicine of the Beth Israel Hospital, Boston. Clinical applications of research on angiogenesis.** *N Engl J Med* 1995, **333**:1757-1763.
- Spyridopoulos I, Sullivan AB, Kearney M, Isner JM, Losordo DW: **Estrogen-receptor-mediated inhibition of human endothelial cell apoptosis. Estradiol as a survival factor.** *Circulation* 1997, **95**:1505-1514.
- Liotta LA, Kleinerman J, Sidel GM: **Quantitative relationships of intravascular tumor cells, tumor vessels, and pulmonary metastasis following tumor implantation.** *Cancer Res* 1974, **34**:997-1004.
- Folkman J: **Angiogenesis in cancer, vascular, rheumatoid, and other disease.** *Nat Med* 1995, **1**:27-31.
- Augustin HG: **Antiangiogenic tumour therapy: will it work?** *Trends Pharmacol Sci* 1998, **19**:216-222.
- Bottini A, Berruti A, Bersiga A, Brizzi MP, Allevi G, Bolsi G, Aguggini S, Brunelli A, Betri E, Generali D, Scaratti L, Bertoli G, Alquati P, Dogliotti L: **Changes in microvessel density as assessed by CD34 antibodies after primary chemotherapy in human breast cancer.** *Clin Cancer Res* 2002, **8**:1816-1821.
- Ludovini V, Sidoni A, Pistola L, Bellezza G, De Angelis V, Gori S, Mosconi AM, Bisagni G, Cherubini R, Bian AR, Rodino C, Sabbatini R, Mazzocchi B, Bucciarelli E, Tonato M, Colozza M: **Evaluation of the prognostic role of vascular endothelial growth factor and microvessel density in stages I and II breast cancer patients.** *Breast Cancer Res Treat* 2003, **81**:159-168.
- Ali SH, O'Donnell AL, Balu D, Pohl MB, Seyler MJ, Mohamed S, Mousa S, Dandona P: **Estrogen receptor-alpha in the inhibition of cancer growth and angiogenesis.** *Cancer Res* 2000, **60**:7094-7098.
- Erdem O, Dursun A, Coskun U, Gunel N: **The prognostic value of p53 and c-erbB-2 expression, proliferative activity and angiogenesis in node-negative breast carcinoma.** *Tumori* 2005, **91**:6-52.
- Marson LP, Kurian KM, Miller WR, Dixon JM: **The effect of tamoxifen on breast tumour vascularity.** *Breast Cancer Res Treat* 2001, **66**:9-15.
- Tan PH, Bay BH, Yip G, Selvarajan S, Tan P, Wu J, Lee CH, Li KB: **Immunohistochemical detection of Ki67 in breast cancer correlates with transcriptional regulation of genes related to apoptosis and cell death.** *Mod Pathol* 2005, **18**:374-381.
- Weidner N, Semple JP, Welch WR, Folkman J: **Tumor angiogenesis and metastasis – correlation in invasive breast carcinoma.** *N Engl J Med* 1991, **324**:1-8.
- da Silva BB, da Silva Júnior RG, Borges US, da Silveira Filho MA, Pimentel IC, Gebrim LH, Simões Mde J, Baracat EC: **Quantification of angiogenesis induced in rabbit cornea by breast carcinoma of women treated with tamoxifen.** *J Surg Oncol* 2005, **90**:77-80.
- Leek RD: **The prognostic role of angiogenesis in breast cancer.** *Anticancer Res* 2001, **21**:4325-4331.
- Gerdes J, Li L, Schlueter C, Duchrow M, Wohlenberg C, Gerlach C, Stahmer I, Kloth S, Brandt E, Flad HD: **Immunobiochemical and**

molecular biologic characterization of the cell proliferation-associated nuclear antigen that is defined by monoclonal antibody Ki-67. *Am J Pathol* 1991, **138**:867-873.

23. Koduri S, Goldhar AS, Vonderhaar BK: **Activation of vascular endothelial growth factor (VEGF) by the ER-alpha variant, ERDelta3.** *Breast Cancer Res Treat* 2006, **95**:37-43.

Publish with **BioMed Central** and every scientist can read your work free of charge

"BioMed Central will be the most significant development for disseminating the results of biomedical research in our lifetime."

Sir Paul Nurse, Cancer Research UK

Your research papers will be:

- available free of charge to the entire biomedical community
- peer reviewed and published immediately upon acceptance
- cited in PubMed and archived on PubMed Central
- yours — you keep the copyright

Submit your manuscript here:
http://www.biomedcentral.com/info/publishing_adv.asp

