

Myelomatous pleural effusion

Silvia Escribano Serrat¹  | Javier Cucharero Martín¹ | Fiorella Medina Salazar¹ |
Estefanía Bolaños Calderón¹ | Isabel Ortega Madueño² | Celina Benavente Cuesta¹ |
Fernando Ataulfo González Fernández¹

¹Hematology and Hemotherapy Department, Hospital Clínico San Carlos, IdISSC, Madrid, Spain

²Clinical Analysis Department, Hospital Clínico San Carlos, Madrid, Spain

Correspondence

Silvia Escribano Serrat, Hematology and Hemotherapy Department, Hospital Clínico San Carlos, Calle del Profesor Martín Lagos s/n, 28040, Madrid, Spain.
Email: silvia.escribano.serrat@gmail.com

KEYWORDS

infiltration, multiple myeloma, myelomatous pleural effusion, plasma cells, pleural effusion

A 66-year-old woman was admitted to the emergency department reporting 1 week of asthenia and fever that had persisted despite antibiotherapy. She had been diagnosed of smoldering multiple myeloma (MM) IgG kappa 11 years before. However, treatment with bortezomib, lenalidomide and dexamethasone (VRd) was not started until the previous year, when the patient presented with rib pain and the diagnostic workup was repeated. Bone marrow aspirate showed infiltration of clonal plasma cells, and bone disease was demonstrated in positron emission tomography/computed tomography scan. After the fourth cycle of VRd, an increase in serum monoclonal component was observed.

Urgent laboratory tests showed hemoglobin, white blood cell and platelet counts of 110 g/L, 7.5×10^9 /L and 190×10^9 /L, respectively, with 1570 mg/dl of IgG, 643 mg/dl of kappa light chain, 933 U/L of LDH, and 6.5 mg/L of beta2-microglobulin. Chest X-ray revealed left pleural effusion (PE). A thoracocentesis was performed. Cytological examination of PE and peripheral blood smear showed plasma cell infiltration (Figure 1A–F). PE flow cytometry revealed 96% infiltration of abnormal cells expressing CD38, CD138, CD56^{dim} and CD19 loss expression (Figure 2A–E). Pleural fluid electrophoresis and immunofixation revealed monoclonal IgG kappa (Figure 2F–G) and bone marrow aspirate showed 90% infiltration of plasma cells. Blood and bone marrow cultures were negative. A diagnosis of myelomatous pleural effusion (MPE) was made. Treatment with daratumumab, carfilzomib and dexamethasone was started. However, 10 days later the patient died.

MM is a malignant plasma cell disorder that accounts for approximately 10% of all hematologic malignancies. Only 6% of these patients develop pleural effusion, mostly benign [1]. MPE is a very rare finding, present in less than 1% of all cases. Cytological identification of malignant plasma cells within pleural effusion is considered the most accurate diagnostic method. There is no standardized therapy. The prognosis is dismal, with an overall median survival ranging from 2 to 4 months [2–4].

ACKNOWLEDGMENT

None.

CONFLICT OF INTEREST

The authors declare no conflict of interest.

ETHICS STATEMENT

All procedures performed in studies involving human participants were in accordance with the ethical standards of the institutional and/or national research committee and with the 1964 Helsinki declaration and its later amendments or comparable ethical standards.

PATIENT CONSENT STATEMENT

Informed consent was obtained from a first degree relative of the patient included in the study.

This is an open access article under the terms of the [Creative Commons Attribution](https://creativecommons.org/licenses/by/4.0/) License, which permits use, distribution and reproduction in any medium, provided the original work is properly cited.

© 2022 The Authors. *eJHaem* published by British Society for Haematology and John Wiley & Sons Ltd.

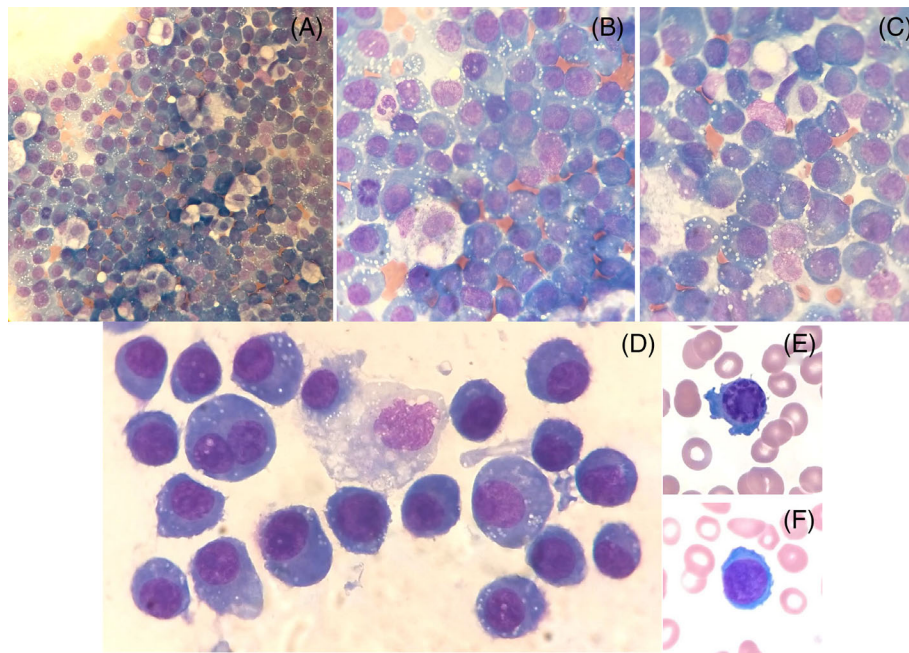

FIGURE 1 (A) Wright–Giemsa stain, 400× objective. (B–F) Wright–Giemsa stain, 1000× objective. (A–D) Pleural effusion microscopic findings. (E–F) Plasma cells in peripheral blood smear

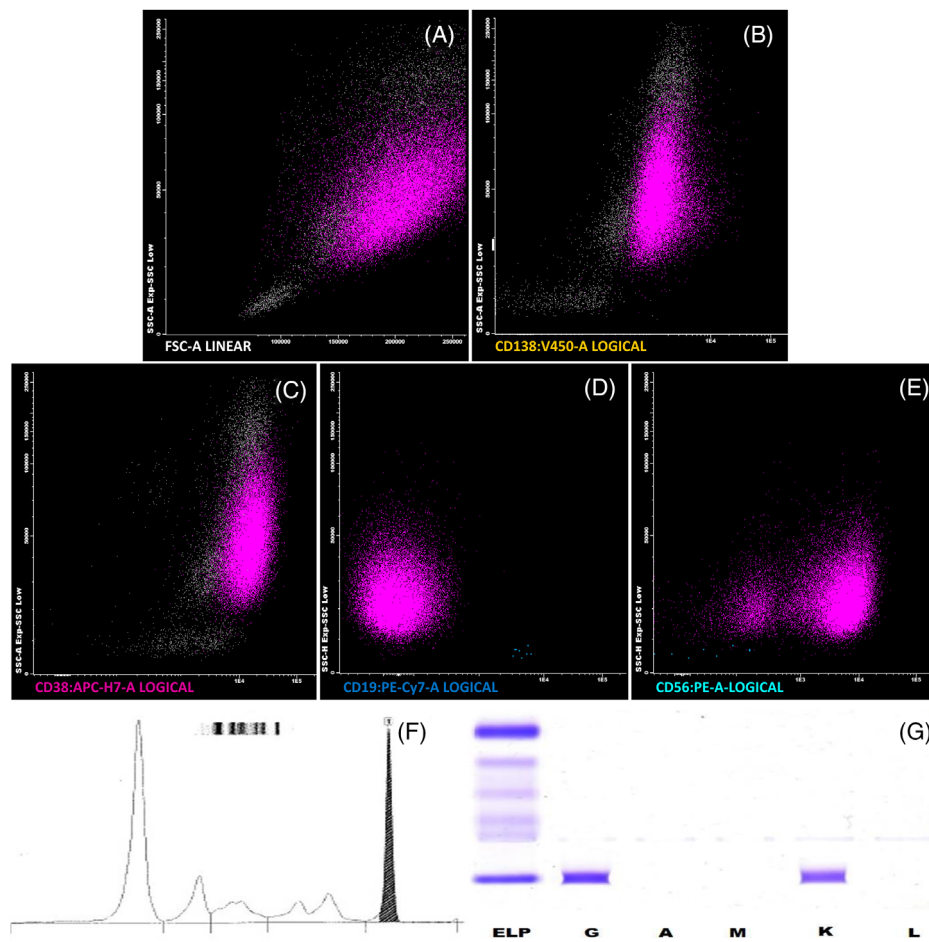

FIGURE 2 (A–E) Pleural effusion flow cytometry. (F–G) Pleural effusion electrophoresis and immunofixation

AUTHOR CONTRIBUTIONS

All authors contributed to the study conception and design. Material preparation, data collection and analysis were performed by Silvia Escribano Serrat, Javier Cucharero Martín, Fiorella Medina Salazar, Estefanía Bolaños Calderón, Isabel Ortega Madueño and Fernando Ataúlfo González Fernández. The first draft of the manuscript was written by Silvia Escribano Serrat and all authors commented on previous versions of the manuscript. All authors read and approved the final manuscript.

FUNDING INFORMATION

None.

ORCID

Silvia Escribano Serrat  <https://orcid.org/0000-0001-9499-8999>

REFERENCES

1. Kyle R, Rajkumar S. Multiple myeloma. *Blood* 2008;111(6):2962–72.

2. Yanamandra U, Deo P, Sahu KK, Nampoothiri RV, Gupta N, Prabhakaran A, et al. Clinicopathological profile of myelomatous pleural effusion: single-center real-world experience and review of literature. *Clin Lymph Myeloma Leukemia*. 2019;19(3):183–9.e1.
3. Chen H, Li P, Xie Y, Jin M. Cytology and clinical features of myelomatous pleural effusion: three case reports and a review of the literature. *Diagn Cytopathol*. 2018;46(7):604–9.
4. Wang Z, Xia G, Lan L, Liu F, Wang Y, Liu B, et al. Pleural effusion in multiple myeloma. *Intern Med*. 2016;55(4):339–345.

How to cite this article: Escribano Serrat S, Cucharero Martín J, Medina Salazar F, Bolaños Calderón E, Ortega Madueño I, Benavente Cuesta C, et al. Myelomatous pleural effusion. *eJHaem*. 2022;3:1073–1075.
<https://doi.org/10.1002/jha2.446>