

Since January 2020 Elsevier has created a COVID-19 resource centre with free information in English and Mandarin on the novel coronavirus COVID-19. The COVID-19 resource centre is hosted on Elsevier Connect, the company's public news and information website.

Elsevier hereby grants permission to make all its COVID-19-related research that is available on the COVID-19 resource centre - including this research content - immediately available in PubMed Central and other publicly funded repositories, such as the WHO COVID database with rights for unrestricted research re-use and analyses in any form or by any means with acknowledgement of the original source. These permissions are granted for free by Elsevier for as long as the COVID-19 resource centre remains active.







Brain & Development 43 (2021) 230-233

www.elsevier.com/locate/braindev

Original article

# Reversible splenial lesion syndrome associated with SARS-CoV-2 infection in two children

Gonca Bektaş<sup>a,\*</sup>, Nihal Akçay<sup>b</sup>, Kübra Boydağ<sup>b</sup>, Esra Şevketoğlu<sup>b</sup>

<sup>a</sup> Division of Pediatric Neurology, Bakırköy Dr. Sadi Konuk Research and Training Hospital, University of Health Sciences, Istanbul, Turkey

<sup>b</sup> Department of Pediatric Intensive Care Unit, Bakırköy Dr. Sadi Konuk Research and Training Hospital, University of Health Sciences,

Istanbul, Turkey

Received 22 July 2020; received in revised form 26 September 2020; accepted 4 October 2020

#### Abstract

*Background:* Reversible splenial lesion syndrome (RESLES) is characterized by a temporary lesion in the splenium of the corpus callosum, emerging related to encephalitis, seizures, antiepileptic drug withdrawal, or metabolic disturbances. Among RESLES, mild encephalitis/encephalopathy with reversible splenial lesion (MERS) has been defined as a distinct clinicoradiologic syndrome associated with viral infections.

*Case presentation:* We report two children with multisystem inflammatory syndrome-children related to severe acute respiratory syndrome coronavirus 2 (SARS-CoV-2) who developed RESLES during the disease course. Encephalopathy was the main central nervous system symptom. Both of the children showed a rapid recovery, and brain magnetic resonance imaging revealed complete resolution of the splenial lesion within 1 week.

*Conclusion:* The complete resolution of the splenial lesion and rapid recovery from encephalopathy in RESLES associated with SARS CoV-2 were similar to observed in MERS.

© 2020 The Japanese Society of Child Neurology. Published by Elsevier B.V. All rights reserved.

Keywords: Coronavirus; Corpus callosum; Child; Encephalitis

#### 1. Introduction

Coronavirus disease 2019 (COVID-19), caused by severe acute respiratory syndrome coronavirus 2 (SARS-CoV-2), has been defined as a pandemic since March 11, 2020, by the World Health Organization [1]. On the same days, the first case with COVID-19 was confirmed in Turkey, and as of Sep 7, 2020, 279,806 confirmed cases and 6673 deaths related to the COVID-19 pandemic were reported [2]. Besides

respiratory symptoms, neurological disturbances consisted of acute cerebrovascular events, Guillain-Barre syndrome. hemophagocytic lymphohistiocytosis, encephalitis, acute necrotizing hemorrhagic encephalopathy, and mild encephalitis/encephalopathy with reversible splenial lesion (MERS) were defined related to COVID-19 in adults [3-5]. In children with COVID-19, an immune-mediated syndrome called pediatric multisystem inflammatory syndrome was described, and some of these children developed neurological symptoms and splenial changes on brain imaging [6].

Reversible splenial lesion syndrome (RESLES) is characterized by a temporary lesion in the splenium of

<sup>\*</sup> Corresponding author at: Division of Pediatric Neurology, Bakırköy Dr. Sadi Konuk Research and Training Hospital, University of Health Sciences, Istanbul 34093, Turkey.

E-mail address: gonca.bektas@saglik.gov.tr (G. Bektaş).

https://doi.org/10.1016/j.braindev.2020.10.002

<sup>0387-7604/© 2020</sup> The Japanese Society of Child Neurology. Published by Elsevier B.V. All rights reserved.

the corpus callosum, emerging related to encephalitis, seizures, antiepileptic drug withdrawal, or metabolic disturbances [7]. Among RESLES, MERS has been defined as a distinct clinicoradiologic syndrome associated with viral infections, including mumps, influenza A, adenovirus, varicella-zoster virus, dengue virus, and echovirus 6 [8–10]. MERS is the most common form of RESLES in childhood [11]. The pathophysiology of the disease is unclear. However, the clinical spectrum of the disease seems highly identical irrespective of causative microorganism [8]. Herein, we aim to define the clinical and radiologic features of two children with RESLES related to SARS-CoV-2 infection.

## 2. Case report

The written informed consent to publication has been obtained from the parents on behalf of the patients.

#### 2.1. Case 1

A 10-year-old previously healthy boy presented with visual hallucinations and diarrhea after 2 days of fever, diffuse rash, swelling in his hands and feet. His immunization status was appropriate to his age. There was no sick contact history.

On admission, he was agitated and disoriented in time and place. Physical examination showed a diffuse erythematous rash that localized on his trunk, bilateral axillary and inguinal regions spreading up to his thighs and arms. The nasopharyngeal swab for SARS CoV-2 with real-time polymerase chain reaction (RT-PCR) with one week apart remained negative. Clinical, laboratory, and imaging findings are shown in Table 1.

An echocardiogram revealed a reduction of ventricular systolic functions and mitral insufficiency. Brain magnetic resonance imaging (MRI) showed hyperintensity on T2-weighted images in the splenium of the corpus callosum with restricted diffusion (Fig. 1). Electroencephalography revealed diffuse slowed background activity. He was admitted to the pediatric intensive care unit (PICU) with a diagnosis of multisystem inflammatory syndrome in children (MIS-C). Intravenous immunoglobulin (IVIG) (2 g/kg) was administered, which was followed by subfebrile fever. He was started on a 7-day course of oral prednisone (1 mg/kg/day for 1 week) on day 3, then prednisone was tapered over 1 week. His hallucinations, agitation, and personality changes regressed on day 3. Rashes and fever regressed after methylprednisolone treatment. Repeated brain MRI on day 7 was normal, indicating the resolution of the lesion in the splenium of the corpus callosum. He discharged from the hospital on day 11, recovering completely. One week after discharge, anti-SARS-CoV-2 IgM and IgG were detected in his serum.

2.2. Case 2

A previously healthy 11-year-old girl presented with personality changes following 6 days of fever, 3 days of diarrhea, and rash. Her immunization status was appropriate for her age. There was no sick contact history.

On admission, she was conscious but agitated. She had conjunctivitis, diffuse rash on her trunk and extremities, and decreased breath sounds at the lung bases. On admission, she was negative for SARS CoV-2 on nasopharyngeal swab with RT-PCR but positive for anti-SARS CoV-2 IgM and IgG.

Reduction in systolic functions and mitral insufficiency were detected with echocardiography. Brain MRI revealed hyperintensity on T2-weighted images in the splenium of the corpus callosum with restricted diffusion (Figure I). She was hospitalized in PICU with a diagnosis of MIS-C. Milrinone (0.5 µg/kg/min) and noradrenaline (0.05 µg/kg/min) infusion was started due to diastolic hypotension. She was treated with IVIG (2 g/kg), then fever persisted. Methylprednisolone (20 mg/kg/day, 2 days) therapy was administered due to the persistence of fever and myocardial dysfunction despite increased infusion rate of milrinone treatment  $(0.75 \ \mu g/kg/min)$  on day 3. Agitation and personality changes resolved on day 4. She treated with low-dose methylprednisolone (2 mg/kg/day) for 1 week, then the dose was reduced gradually. She improved gradually. Brain MRI showed no abnormalities on day 7. She discharged home on day 10, recovering completely.

### 3. Discussion

We,herein,describetwochildrenwithRESLESwhilesufferingfromMIS-CassociatedwithSARSCoV-2.Bothcases were diagnosed with SARS CoV-2 infection based on the detection of anti-SARS-CoV-2 IgG and IgM. In a singlecenter case-series study focusing on neuroimaging findings ofchildrenwithSARSCoV-2infection, the presence of splenial lesions was notified in 4 children with MIS-C. In this report, all 4 children had neurologic findings, and the main central nervous system manifestation was encephalopathy [6]. The encephalopathy presenting with agitation, visual hallucinations, and personality changes were the common finding in our cases, in keeping with the previous report.

We did not observe any difference between RESLES associated with SARS CoV-2 infection and MERS in terms of clinical and radiological features. The typical findings were the complete resolution of the splenial lesion, relatively rapid and complete recovery from encephalopathy [8]. However, our patients received immune therapy due to MIS-C which makes it is difficult to interpret whether the spontan resolution of the splenial lesion will occur in children with SARS CoV-2. Hayashi et al. reported an adult patient with

Table 1	
Clinical, laboratory and imaging findings of children with SARS CoV	-2.

		Patient 1	Patient 2
Age (years)		10	11
Sex		Male	Female
Initial central nervous system		Personality changes	Personality changes
manifestations		Hallucinations	, ,
Respiratory symptoms		Dyspnea, tachypnea	Dyspnea, tachypnea, subcostal retractions
Blood pressure (mm HG)		99/62	91/45
Pulse rate (per min)		136	140
SaO <sub>2</sub>		98	98
Laboratory findings	White blood cell	8990	6920
	(per μL)	8330	0920
	Platelet (per µL)	124.000	113,000
	CRP (mg/L)		/
	Procalcitonin	392 114	456 32
		114	32
	(ng/mL)		
	(N: 0-0.5)		000
	IL-6 $(pg/mL)$	66	898
	(N: 0–7)	241	522
	Ferritin ( $\mu$ g/L)	341	533
	(N: 24–336)	221	102
	Troponin I (ng/ml)	321	182
	(N: 0–17.5)	12 000	25.000
	Pro-BNP (ng/L)	13,800	35,000
	(N: 0–133)		
	Fibrinogen (mg/dL)	615	794
	(N: 200–400)		
	D-dimer (µg FEU/	1.19	1.7
	mL)		
	(N: 0–0.5)		
	Albumin (g/L)	33	21
	Natrium (mmol/L)	131	132
	AST (U/L)	34	37
	ALT (U/L)	24	37
CSF	Glucose (mg/dL)	92	N/A
	Protein (mg/dL)	20	N/A
	Cell count (/mm <sup>3</sup> )	none	N/A
	Oligoclonal band	negative	N/A
Chest X-ray		Prominent bronchovascular markings	Prominent bronchovascular markings
EEG		Diffuse slowing	Diffuse slowing
Brain MRI	on admission	Hyperintensity in the splenium of the	Hyperintensity in the splenium of the
		corpus callosum	corpus callosum
	on day 7	normal	normal
Immune treatment	-	IVIG (2 g/kg, 1 dose)	IVIG (2 g/kg, 1 dose)
		MP (1 mg/kg/day)	MP (20 mg/kg/day, 2 days)MP
			(1 mg/kg/day)

Abbreviations: AST = Aspartate aminotransferase, ALT = Alanine aminotransferase, CSF = Cerebrospinal fluid, CRP = C-reactive protein, EEG = Electroencephalography, IL-6 = Interleukin 6, IVIG = Intravenous immunoglobulin, MP = Methylprednisolone, MRI = Magnetic resonance imaging, N/A = not available, pro-BNP = Pro-B-type natriuretic peptide.

preceding neurologic comorbidities developing MERS associated with COVID-19. They notified the resolution of neurologic symptoms in 1 week [4]. EL Aoud S et al. described the improvement in neurologic disturbances in 1 week in an adult patient with MERS related to SARS CoV-2 infection and show the resolution of the splenial lesion at 1-month follow-up MRI without any immune-modulatory therapy [5].

In our study, the children with RESLES already had a diagnosis of MIS-C related to SARS CoV-2. Besides

various microbial agents, children developing MERS as a neurologic complication of Kawasaki disease (KD) were reported [13]. MIS-C, characterized by multisystem involvement, is associated with prolonged fever and rash, resembling KD [14]. One could be hypothesized that the underlying pathophysiologic mechanism of the occurrence of the splenial lesion in the corpus callosum for both KD and MIS-C may be similar. However, it is unknown whether the splenial lesion in the corpus callosum emerges without any neurologic

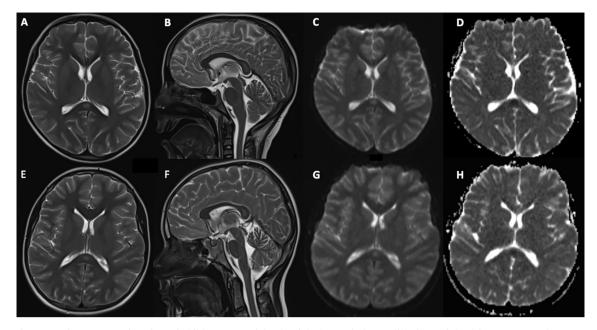

Fig. 1. Brain magnetic resonance imaging of children. T2-weighted axial (A), sagital (B), diffusion-weighted image (C), and apparent diffusion coefficient (D) images of patient 1 show hyperintensity and restricted diffusion in the splenium of the corpus callosum. T2-weighted axial (E), sagital (F), and diffusion-weighted image (G), and apparent diffusion coefficient (H) images of patient 2 reveal hyperintensity and restricted diffusion in the splenium of the corpus callosum.

symptoms in children with MIS-C, as described in patients with KD [13].

Our case series has a limitation. Both cases were diagnosed with SARS CoV-2 infection based on the detection of anti-SARS-CoV-2 IgG and IgM. Single IgG and IgM tests have been defined as efficient to diagnose SARS CoV-2 infection in the clinical practice [12]. However, it should be stated that the SARS CoV-2 infection was confirmed neither by RT-PCR nor paired serology.

In conclusion, we described the clinical course of children with RESLES associated with SARS CoV-2 infection in the spectrum of MIS-C. The complete resolution of the splenial lesion and rapid recovery from encephalopathy in RESLES associated with SARS CoV-2 were similar to observed in MERS.

# **Conflict of interest**

The authors declare no conflict of interest.

#### References

- World Health Organization (WHO) Coronavirus disease (COV-ID-19) Situation Report 2020-104 [Internet]. [cited 2020 May 7]. Available at https://www.who.int/docs/default-source/coronaviruse/situation-reports/20200503-covid-19-sitrep-104.pdf? sfvrsn=53328f46 2.
- [2] World Health Organization (WHO) Coronavirus Disease (COV-ID-19) Dashboard-Turkey [Internet]. [cited 2020 Sep 7]. Available at https://covid19.who.int/region/euro/country/tr.
- [3] Bridwell R, Long B, Gottlieb M. Neurologic complications of COVID-19. Am J Emerg Med 2020;38:1549.e3–e7.

- [4] Hayashi M, Sahashi Y, Baba Y, Okura H, Shimohata T. COVID-19-associated mild encephalitis/encephalopathy with a reversible splenial lesion. J Neurol Sci 2020;415:116941.
- [5] El Aoud S, Sorial D, Selmaoui A, Menif I, Lazard M, Si Hocine M, et al. A first case of Mild Encephalitis with Reversible Splenial Lesion (MERS) as a presenting feature of SARS-CoV-2. Rev Neurol 2020 S0035-3787(20)30606-8.
- [6] Abdel-Mannan O, Eyre M, Löbel U, Bamford A, Eltze C, Hameed B, et al. Neurologic and radiographic findings associated With COVID-19 infection in children. JAMA Neurol 2020. <u>https://doi.org/10.1001/jamaneurol.2020.2687</u> in press.
- [7] Garcia-Monco JC, Cortina IE, Ferreira E, Martinez A, Ruiz L, Cabrera A, et al. Reversible splenial lesion syndrome (RESLES): what's in a name?. J Neuroimaging 2011;21:e1–e14.
- [8] Tada H, Takanashi J, Barkovich AJ, Oba H, Maeda M, Tsukahara H, et al. Clinically mild encephalitis/encephalopathy with a reversible splenial lesion. Neurology 2004;63:1854–8.
- [9] Fong CY, Khine MM, Peter AB, Lim WK, Rozalli FI, Rahmat K. Mild encephalitis/encephalopathy with reversible splenial lesion (MERS) due to dengue virus. J Clin Neurosci 2017;36:73–5.
- [10] Masiello E, Gatto A, Lazzaresc I, Rigante D, Mariotti P, Valentini P. Mild encephalopathy with reversible splenial lesion associated with echovirus 6 infection: a case report and review of the literature. Turk J Pediatr 2020;62:293–309.
- [11] Chen WX, Liu HS, Yang SD, Zeng SH, Gao YY, Du ZH, et al. Reversible splenial lesion syndrome in children: Retrospective study and summary of case series. Brain Dev 2016;38:915–27.
- [12] Zhang ZL, Hou YL, Li DT, Li FZ. Diagnostic efficacy of anti-SARS-CoV-2 IgG/IgM test for COVID-19: a meta-analysis. J Med Virol 2020;22.
- [13] Sato T, Ushiroda Y, Oyama T, Nakatomi A, Motomura H, Moriuchi H. Kawasaki disease-associated MERS: Pathological insights from SPECT findings. Brain Dev 2012;34:605–8.
- [14] Dufort EM, Koumans EH, Chow EJ, Rosenthal EM, Muse A, Rowlands J, et al. Multisystem inflammatory syndrome in children in New York State. N Engl J Med 2020. <u>https://doi.org/10.1056/NEJMoa2021756</u> in press.