Submitted: 3.6.2021 Accepted: 22.7.2021



Constanze Jonak Finanzielle Interessen: Nein Erklärung zu nicht-finanziellen Interessen: Mitglied ÖGDV, EORTC, ISCL

Emmanuella Guenova Finanzielle Interessen: Nein Erklärung zu nicht-finanziellen Interessen: Mitglied SGDV, ÖGDV, EORTC, ISCL

Julia Tittes Finanzielle Interessen: Nein Erklärung zu nicht-finanziellen Interessen: ARGE DermPath, ÖGDV

Patrick M. Brunner Finanzielle Interessen: Nein Erklärung zu nicht-finanziellen Interessen: ÖGDV, EORTC, ISCL

Constanze Jonak¹, Julia Tittes¹, Patrick Manfred Brunner¹, Emmanuella Guenova²

 (1) Department of Dermatology, Medical University of Vienna, Austria
 (2) Department of Dermatology, Faculty of Biology and Medicine, University of Lausanne, Switzerland

Section Editor Prof. Dr. Trautinger, St. Pölten

Mycosis fungoides and Sézary syndrome are primary cutaneous T-cell lymphomas and are rare diseases.

Mycosis fungoides and Sézary syndrome

Summary

Mycosis fungoides (MF) and Sézary syndrome (SS) are primary cutaneous T-cell lymphomas (CTCL) with not yet fully understood etiology and pathogenesis. Conceptually, MF and SS are classified as distinct entities arising from different T helper cell subsets. MF is the most common CTCL entity, while SS is very rare. MF presents clinically with patch, plaque and/or tumor stages, but can also evolve as erythroderma, which in turn is pathognomonic for SS. SS is characterized by a detectable tumor-cell burden (Sézary cells) in the peripheral blood consistent with advanced-stage disease and a poor prognosis. In early-stage disease of MF, which is the predominant form, the prognosis is generally favorable. However, in up to 30 % of patients, there is progression of skin lesions, which can ultimately lead to visceral involvement. The histological manifestation of MF can be subtle in early-stage disease and therefore a careful clinicopathological correlation is paramount. The treatment of MF/SS is dependent on the disease stage. Therapeutic options include both skin-directed and systemic regimens. Apart from allogeneic stem cell transplantation (alloSCT), there is as yet no curative therapy for MF/SS. Accordingly, the treatment approach is symptom oriented and aims to reduce the tumor burden and improve health-related quality of life. However, the therapeutic landscape for CTCL is constantly being expanded by the discovery of novel therapeutic targets.

Introduction and epidemiology

Primary cutaneous lymphomas are extranodal non-Hodgkin lymphomas (NHL) and constitute a heterogeneous group of lymphoproliferative diseases with clonal origin from T cells or B cells. Mycosis fungoides (MF) and Sézary syndrome (SS) have been classified as separate entities within the primary cutaneous T-cell lymphomas (CTCL) [1]. Since 1975, the cognisance that neoplastic T cells share not only the same morphology (cerebriform nucleus) but also a common "T-cell phenotype" has been essential for understanding this group of diseases [2, 3]. By definition, CTCL primarily originate from the expansion of clonal T lymphocytes in the skin and are in most cases limited to this organ. However, up to 30 % of patients will experience skin disease progression that can ultimately lead to extracutaneous manifestations [4]. On the other hand, nodal or other extranodal lymphomas may also disseminate into the skin. Such lesions are defined as secondary cutaneous lymphomas [5]. Both the clinical appearance and the histology of some cutaneous lymphomas may show morphological similarities to nodal lymphomas with secondary skin involvement, but there are clear differences as to prognosis and therapeutic options. Separate classification thus remains necessary [1, 6].

CTCL are rare diseases (*orphan diseases*; ORPHA: 171901), and also rare tumors. After the gastrointestinal MALT lymphomas, though they constitute the second most frequent group of extranodal NHL [7]. CTCL patients experience significant impairment of their health-related quality of life (HRQoL), due to the

Mycosis fungoides is the most common form of cutaneous lymphoma, accounting for approximately 39 %. Sézary syndrome is much less common, at about 2 %.

The WHO-EORTC classification of cutaneous T-cell lymphomas is based on clinical, histological, immunohistological, and molecular biological criteria, and is essential for the classification and exact diagnosis of cutaneous lymphomas.

The etiology of mycosis fungoides and Sézary syndrome is still unclear and is currently under intense scientific research. cancer diagnosis itself and the visible stigma of skin lesions with often agonizing pruritus [8–11].

The peak of diagnosis is between 55 and 60 years of age, with male preponderance (m : w = 2 : 1) [12]. CTCL constitute 83 % of all cutaneous lymphomas. Regional differences have been reported, with a 15–17 % higher frequency in Asia and South America as compared to Europe [13]. The incidence of all cutaneous lymphomas has been reported to be about $0.64-0.87/100\,000$ per year for the USA [14–19], and $0.29-0.39/100\,000$ in Europe [20–23]. Current registry data from France, however, show an incidence of $0.96/100\,000$ for cutaneous lymphomas, which is near the incidence in the USA [24]. The joint Dutch and Austrian cutaneous lymphoma registry reports MF as the most common entity of CTCL with a frequency of about 39%, while SS is a very rare variant with a frequency of only 2% [5]. Future variations of the incidence rates of subtypes can be attributed to improved diagnostics and classification [24].

Classification

The introduction of the original umbrella term "CTCL" in 1975 led to the disadvantage that subsequent publications often did not clearly distinguish between subtypes regarding clinical presentation and prognosis. At the same time, the classifications used for lymphomas back then (WHO 1976, Kiel 1988, REAL 1994) proved to be completely unsuitable for cutaneous lymphomas [2]. The publication of the common WHO-EORTC classification for cutaneous T-cell and B-cell lymphomas in 2005 was indeed the start of a new era [1]. It became possible to distinguish between CTCL subtypes based on clinical, histological, immunohistological, and molecular criteria, and even achieve a basic classification with regard to prognosis.

An update was incorporated in the WHO classification in 2008, and another updated version with small revisions was published in 2016 [7]. The current classification for cutaneous lymphomas, WHO-EORTC 2018 [5], is an updated version of the original gold standard published in 2005 [1]. Combined assessment of clinical presentation and histopathology (clinicopathological correlation, CPC) is essential for the classification and exact diagnosis of cutaneous lymphomas. Examples include acral CD8⁺ T-cell lymphoma, aggressive epidermotropic CD8⁺ CTCL, and CD8⁺ MF as these can only be distinguished in correlation with the clinical presentation [5]. It should be mentioned that CD8⁺ MF is actually not listed as a distinct MF variant [25]. Table 1 shows the current classification of CTCL, including MF and SS, according to the updated WHO-EORTC classification 2018. This classification allows a differentiation of about 95 % of all cutaneous lymphomas [5].

Etiology and pathogenesis

The etiology of CTCL is largely unknown. Infectious agents, ultraviolet (UV) radiation, or occupational exposure are being discussed as possible triggers [26–30].

There does not appear to be a familial accumulation [31]. There is evidence of genomic alterations in putative oncogenes and tumor suppressor genes, including NF- κ B and the Jak-STAT pathway, though with significant heterogeneity between patients [32–39]. An integrated genomic database of CTCL showed exclusive and individual mutations that influence p53 or NF- κ B/KIT genes and pathways. In cases without p53 or NF κ -B/KIT anomalies, other aberrant genomic characteristics influencing transcription and epigenetic regulation (resulting in mutation) were

	Frequency (%)	Disease-specific five-year survival (%)
Mycosis fungoides (MF)	39	88
Mycosis fungoides variants		
– Folliculotropic MF	5	75
 Pagetoid reticulosis 	< 1	100
– Granulomatous slack skin	< 1	100
Sézary syndrome	2	36
Adult T-cell leukemia/lymphoma	< 1	NDA
Primary cutaneous CD30-positive lymphoproliferative diseases		
 Primary cutaneous anaplastic large-cell lymphoma 	8	95
 Lymphomatoid papulosis 	12	99
Subcutaneous panniculitis-like T-cell lymphoma	1	87
Extranodal NK/T-cell lymphoma, nasal type	< 1	16
Chronic active EBV infection	< 1	NDA
Primary cutaneous peripheral T-cell lymphomas, rare subtypes		
– Primary cutaneous γ/δ T-cell lymphoma	< 1	11
 Primary cutaneous CD8-positive epidermotropic aggressive T-cell lymphoma (preliminary) 	< 1	31
 Primary cutaneous CD4-positive small to medium cell lymphoproli- feration (preliminary) 	6	100
- Primary cutaneous acral CD8-positive T-cell lymphoma (preliminary)	< 1	100
Primary cutaneous peripheral T-cell lymphomas, NOS	2	15

Table 1 Classification of CTCL adapted from the WHO-EORTC classification of cutaneous T-cell lymphomas (update 2018) [5].

Abbr.: EBV, Epstein-Barr virus; NDA, no data available; NK, natural killer cells; NOS, not otherwise specified.

Listed here are only CTCL, with partially modified terminology, new provisional entities and an update regarding incidence and 5-year survival rate. Both the frequency and the prognosis were determined based on the joint Dutch and Austrian registry for cutaneous lymphomas.

Mycosis fungoides and Sézary syndrome originate from different T-cell types. Thus, the two diseases constitute different entities. detected [40]. Epigenetic modification (pathological gene methylation and histone deacetylation) as well as dysfunctional regulation of cytokines and other signaling molecules are thought to play a decisive role in the malignant transformation of CTCL [32, 41, 42]. MF tumor cells have been identified as skin-resident CD4+ effector memory T cells of clonal origin. They are part of the local cutaneous immune response [43]. These cells are long-lived and stay in their "home tissue" – which may explain the fact that MF remains limited to the skin for many years or even decades. In contrast, SS cells have been classified as central memory T cells with expression of the lymph node homing molecules CCR7 and L-selectin [43, 44]. These cells circulate between the skin, lymph nodes, and blood, and are important for the communication between these compartments. Sézary cells infiltrate the skin in a diffuse manner, which is clinically reflected as erythroderma. Those cells are also more often and easier detected in the blood and lymph nodes [44, 45].

CTCL cells express cytokines from various T helper cell subtypes, including T helper 2 (Th2), Th17, and regulatory T cells [46–49]. According to recent evidence, in early MF the tumor micromilieu mainly consists of benign Th1 cells, regulatory T cells, and cytotoxic CD8⁺ T cells (tumor infiltrating lymphocytes or TILs),

which appear to control the malignant T cells, at least initially. In cases of disease progression, a shift from benign "bystander" infiltration with a Th1 phenotype towards a preponderance of the Th2 phenotype including blood eosinophilia and increased IgE has been reported [32]. Reversal of this shift (from Th2 to Th1) has been demonstrated, independently of tumor cell burden, after successful treatment of MF lesions, such as with PUVA in vivo (psoralen plus UVA therapy), and after checkpoint blockade in vitro [50, 51]. The Th1 immune signature is traditionally considered to be protective in early stages (due to the accompanying "anti-tumor" infiltration), while its gradual loss with increase of Th2 mediators is ascribed to disease progression [49]. Here, Th2 cytokines are thought to suppress proliferation of benign T cells and inhibit maturation of dendritic cells (DC) [49, 52, 53]. Immature DC can induce tolerance by presenting antigens to T cells without appropriate co-stimulation, thus promoting a tumor-tolerant (micro-)environment [54]. Correspondingly, increased numbers of immature DC have been observed in MF lesions. This may constitute an important mechanism for tolerance towards malignant T cells [55, 56]. Current data also indicate that skin colonization with Staphylococcus aureus in MF patients (a common complication) may actually promote disease progression via positive selection of CD4⁺ tumor cells by staphylococcal alpha-toxin [57].

Clinical presentation: Mycosis fungoides versus Sézary syndrome

MF clinically presents with stages from patches to plaques, and tumors. These stages may co-exist and individual stages may be skipped. Patches are defined as erythematous macules with varying desquamation and size. They can be either localized or generalized mainly in skin areas without sun exposure (Figure 1). Although patches are usually considered a clinical sign of early disease, they may also occur in advanced-stage MF (Figure 2), or during recurrence after successful treatment of plaques or tumors. In contrast, plaques are infiltrated, erythematous or brownish lesions with irregular margins and varying epidermal involvement (Figure 3). They must be differentiated from flat tumors [58]. Tumors are defined as having a diameter of \geq 1 cm; they develop from existing patches or plaques (Figure 4a) but may also occur *de novo* (Figure 4b). This variant of MF had previously been

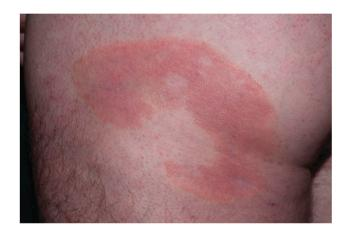

Figure 1 Mycosis fungoides: Patch-stage. Patch.

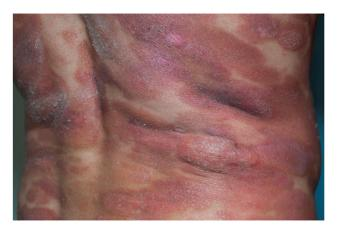

Figure 2 Mycosis fungoides: tumor-stage. Co-existing patches, plaques, and tumors.

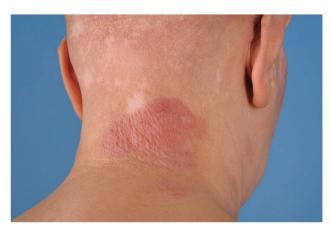

Figure 3 Mycosis fungoides: plaque-stage. Recurrence of a plaque after total skin electron beam therapy.

Mycosis fungoides presents with various clinical stages.

termed "MF *tumour d'emblee*", though improved immunohistochemical and/or molecular diagnostic measures of today might identify some of these cases as non-MF or even B-cell lymphomas [59].

MF tumors tend to ulcerate, but growth may be variable. Rapid growth over a period of a few weeks, relatively stable tumor sizes for months, as well as partial regression of tumors may be observed. Apart from "classic" MF, the following variants have been officially recognized based on clinical and histopathological features: folliculotropic MF (Figure 5), pagetoid reticulosis (Figure 6), and granulomatous slack skin (Figure 7). Hypopigmented MF (Figure 8) is currenlty not yet recognized as an independent disease variant. The two latter entities are very rare, but folliculotropic MF occurs in about 10 % of cases. Clinically, folliculotropic MF presents with characteristic follicular (usually clustered) papules mostly in the head and neck region, as well as acneiform lesions and associated alopecia [60].

Apart from the patch, plaque, and tumor stages, there is a fourth skin stage for MF characterized by erythroderma (erythrodermic MF). This must be differentiated from SS since prognosis and therapeutic recommendations differ [58].

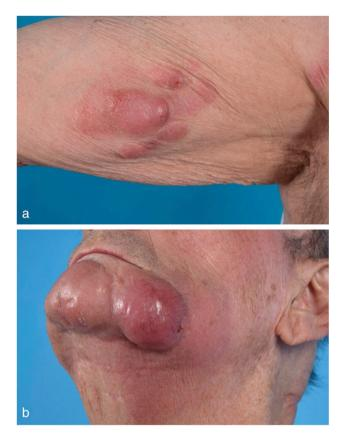

Figure 4 Mycosis fungoides: tumor-stage. Tumors developed in close vicinity to preexisting patches and plaques (a). Mycosis fungoides: tumor-stage, showing a single tumor (b).

The clinical presentation of SS is characterized by the triad of erythroderma (\geq 80 % of the body surface area affected) (Figure 9), lymphadenopathy, and Sézary cells (atypical T cells with cerebriform nuclei) in the skin, lymph nodes, and peripheral blood [61, 62]. A recent study reports the following additional clinical features of SS: palmoplantar hyperkeratoses (37.6 %), onychodystrophy (15.6 %), alopecia (10.9 %), leonine facies (3.6 %), and ectropion (3.4 %) [61].

In addition to circulating Sézary cells, the blood also shows an increased absolute number of CD4⁺ T lymphocytes resulting in a shifted/increased CD4⁺:CD8⁺ ratio. The percentage of CD4⁺/CD7⁻ and CD4⁺/CD26⁻ circulating T cells is determined to assess tumor blood burden, and recently threshold values for absolute tumor cell counts have been discussed – especially for evaluating therapeutic success [63, 64]. Since the clinical presentation and histopathology may sometimes be non-specific, it is essential to evaluate peripheral blood involvement and the medical history in order to differentiate between erythrodermic MF and SS. According to the current classification, at least one of the following criteria must be fulfilled to diagnose SS an absolute Sézary cell count of > 1000/µl or an increased CD4⁺ T-cell population, a CD4⁺/CD8⁺ ratio ≥ 10, CD4⁺/CD7⁻ cells ≥ 40 % or CD4⁺/CD26⁻ cells ≥ 30 %. Recent studies have described new biomarkers such as PD-1 (CD279), KIR3DL2 (CD158k), T-plastin and Twist. These should facilitate differentiation between SS and benign erythrodermic dermatoses both in the skin and peripheral blood [5, 64].

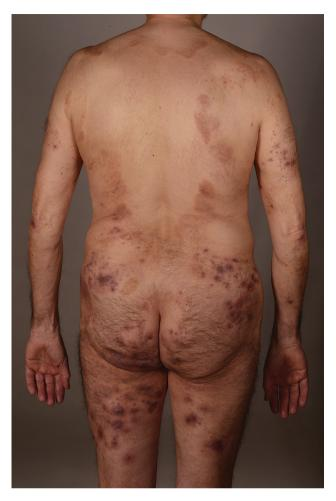

Figure 5 Folliculotropic mycosis fungoides: erythematous plaques with follicular accentuation and hair loss, combined with comedones and solitary, follicular erythematous papules.

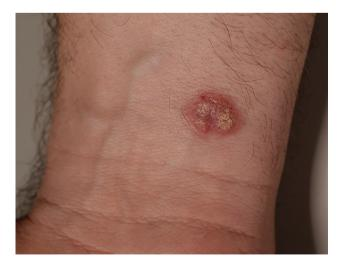

Figure 6 Mycosis fungoides variant: pagetoid reticulosis. Solitary scaly plaque located on the ventral forearm.

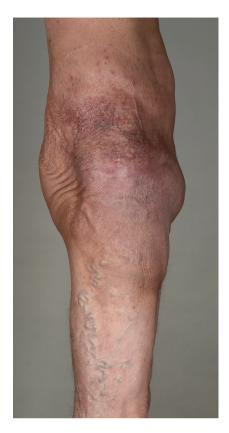

Figure 7 Mycosis fungoides variant: granulomatous slack skin. Large, slack, partially pendulous, erythematous-violaceous plaque in the right inguinal region, extending over the right hip and buttock.

Differential diagnoses for Mycosis fungoides and Sézary syndrome

Early stage MF must be differentiated from small-patch parapsoriasis, microbial or atopic eczema, psoriasis vulgaris, and pityriasis rosea. In the plaque stage of MF, differential diagnoses include pseudolymphoma of the skin, leukemia of the skin, lupus erythematosus tumidus, urticaria pigmentosa, and tinea corporis. MF in the tumor stage must be differentiated from other cutaneous T-cell lymphomas as well as cutaneous B-cell lymphomas [65]. Other, non-neoplastic differential diagnoses of SS include psoriatic erythroderma, atopic dermatitis, pityriasis rubra pilaris, and drug rashes. Differentiating between MF/SS and inflammatory dermatoses can be challenging [66, 67].

Histopathology: Mycosis fungoides versus SS

Especially in early stages, histopathological diagnosis of MF is often difficult in spite of clearly defined criteria. It usually requires meticulous correlation with the clinical presentation [68, 69].

In cases of morphologically different clinical lesions, multilateral biopsies are recommended. Any specific topical treatments (such as topical corticosteroids)

Differentiating between mycosis fungoides/Sézary syndrome and inflammatory dermatoses can be challenging.

In early stages of mycosis fungoides, histopathological diagnosis is often difficult and relies on clinicopathological correlation.

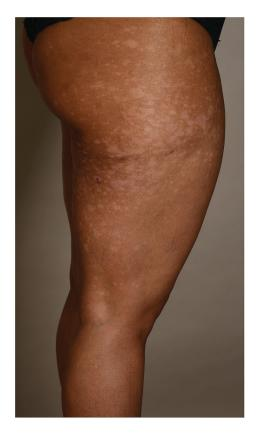

Figure 8 Hypopigmented mycosis fungoides: partly confluent, partly solitary hypopigmented patches.

must be discontinued about two weeks in advance. Repeat biopsies should always be performed in cases of recurrence and/or lesions with altered morphology, so changes can be detected early (for example large-cell transformation, for therapeutic option of brentuximab vedotin if CD30 positive) [70]. In the patch stage of early MF, infiltrates contain mostly small lymphocytes with only a small number of atypical cells. In this case, epidermotropism of individual lymphocytes is usually considered "disproportionate epidermotropism", signifying the presence of several intraepidermal, usually solitary lymphocytes without pronounced epidermal spongiosis. Conversely, intraepidermal lymphocytes may also be found in eczema, but in these cases they will occur in distinctly spongiotic areas. In MF, intraepidermal lymphocytes often show a halo nucleus. Pautrier's micro-abscesses are intraepidermal clusters of numerous lymphocytes. They are considered a diagnostic clue; however, they are rare in early MF. Other diagnostic indications include solitary epidermotropic lymphocytes as well as lymphocytes lined up along the basement membrane in a "string-of-pearls" pattern (basal epidermotropism or "lining up" phenomenon) (Figure 10) [58, 71]. In about 5 % of early MF cases, no epidermotropism can be detected. Lymphocytic infiltrations in the dermis are either patchy-lichenoid or band-like. The papillary dermis may show mild fibrosis and/or coarse collagen fiber bundles with wire-like thickening ("wiry bundles of collagen") (Figure 10).

The classic histological findings during the patch or plaque stages (Figure 11a) show a dense band-like infiltration in the upper dermis, consisting of small or medium-sized lymphocytes, some of which may have a larger, pleomorphic

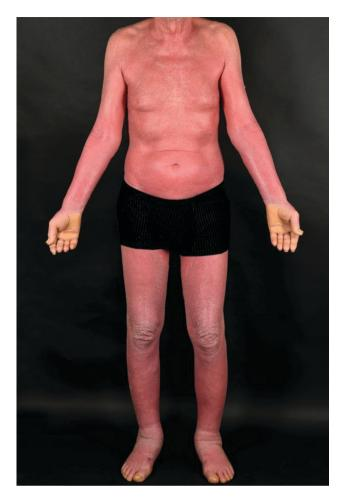

Figure 9 SS erythroderma und palmo-plantar hyperkeratosis.

nucleus. Pronounced epidermotropism with Pautrier's micro-abscesses is typical (Figure 11b). The epidermis is frequently acanthotic, with parakeratosis. During the tumor stage (Figure 12a), dense, diffuse or nodular infiltrations of lymphocytic cells can be detected in the dermis, and the subcutaneous fat may also be affected. Eosinophilic granulocytes as well as histiocytes accumulate with varying density [58]. High mitotic activity is typical, and solitary blastic tumor cells can be found. Epidermotropism may sometimes be lost during this stage, but in many cases pronounced epidermotropism with Pautrier's micro-abscesses is still present. The epidermis shows either acanthosis with parakeratosis, or atrophy. Follicles are frequently destroyed. Large-cell transformation (LCT) is considered a histological criterion and is defined by large lymphocytes constituting more than 25 % of the infiltration (Figure 12b) or accumulating in nodular aggregations. LCT may be either CD30⁺ or CD30⁻ and is mainly observed during the tumor stage. However, accumulation of large lymphocytes is sometimes detected in plaques and more rarely even in patches [58].

The histopathological signs of SS are similar to MF. The two entities cannot be distinguished with certainty on the basis of dermatopathology only. In recently developed SS, epidermotropism is less pronounced, and the histopathological findings are mainly non-specific, with a "pseudo-dermatitis" pattern [72].

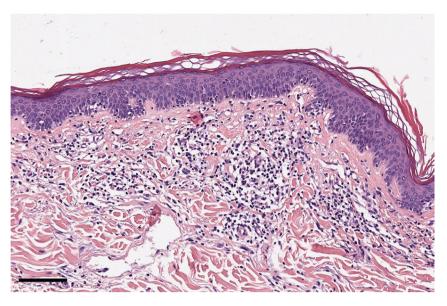

Figure 10 Early mycosis fungoides: lining-up of lymphocytes along the basal layer. Fibrosis of the papillary dermis (hematoxylin eosin stain, scale bar: 200 µm).

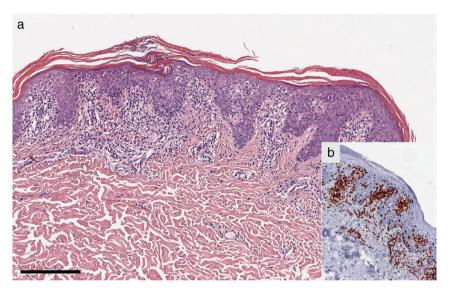

Figure 11 Histopathologic features of clear-cut mycosis fungoides at the patch or plaque stage. Band-like infiltrate of lymphocytes within the superficial dermis and epidermotropism with Pautrier's microabscesses (hematoxylin eosin stain, scale bar: 200 μ m) (a). Immunohistochemical staining of CD3 shows Pautrier's microabscesses within the epidermis (b).

Solitary large lymphocytes can be found in many cases, but their diagnostic relevance is unclear since they may also occur in benign inflammatory infiltrates. In advanced-stage disease, dense infiltrations of Sézary cells show numerous cerebriform nuclei (Figure 13). Immunohistochemistry, as well, cannot detect clear differences between SS and MF. Both entities typically show a T helper cell phenotype (CD3⁺, CD4⁺, CD8⁻), and in SS, PD1 is usually strongly positive [51]. CD30-positivity is mainly found in LCT.

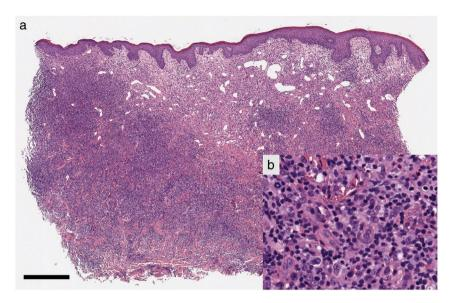

Figure 12 Histopathology in tumors of mycosis fungoides with large cell transformation. Deep, diffuse infiltrates of lymphocytes within the dermis. Loss of epidermotropism. (hematoxylin-eosin stain, scale bar: 500μ m) (a). Magnification of large immunoblastic cells intermingled with medium sized lymphocytes (b).

Diagnostics, staging, and prognosis

Diagnostics, staging, and also the subsequent planning of treatment for MF/SS are based on a careful medical history, a meticulously documented examination of the skin lesions, histological investigations (including immune phenotyping

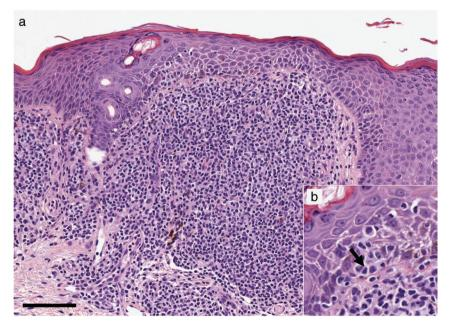

Figure 13 Sézary syndrome. Dense, band-like infiltrate of medium-sized, pleomorphic lymphocytes (hematoxylin-eosin stain, scale bar: 100 μ m) (a). Marking of a Sézary cell with a cerebriform nucleus (arrow) (b).

It is important not to put too much emphasis on molecular and histological findings as compared with the clinical presentation and medical history, since this might lead to overtreatment. Staging of mycosis fungoides/Sézary syndrome is performed according to the TNMB classification, which includes the primary tumor (T), lymph node involvement (N), organ metastases (M), and the number of tumor cells in the peripheral blood (B).

Involvement of the peripheral blood (number of Sézary cells > 1000/µl) is a diagnostic prerequisite for Sézary syndrome.

Factors that aggravate prognosis in mycosis fungoides and Sézary syndrome, apart from the clinical stage, include advanced age, male gender, increased LDH, and large-cell transformation.

Skin-directed treatment options for mycosis fungoides or Sézary syndrome include topical steroids, mechlorethamine, UVB irradiation, PUVA, radiotherapy, and total skin electron beam. and if appropriate clonality testing), laboratory investigations (including flow cytometry) which in special cases may also include immune phenotyping and/ or molecular testing of blood or bone marrow, as well as diagnostic imaging such as lymph node sonography and whole-body CT. It is important not to put too much emphasis on the molecular and histological findings as compared with the clinical presentation and medical history, since this might lead to overtreatment.

Monoclonality, as assessed by TCR rearrangement, for example, may also be found in inflammatory diseases, so detection of this feature is of limited significance for diagnosis and prognosis [73]. The current Sk2 guideline "Cutaneous Lymphomas" published by the German Working Group on Dermatological Oncology (ADO, Arbeitsgemeinschaft Dermatologische Onkologie), the German Cancer Society (DKG, Deutsche Krebsgesellschaft) and the German Dermatological Society (DDG, Deutsche Dermatologische Gesellschaft) recommends the procedure shown in Table 2 for diagnostics and staging of MF and SS [74].

Staging of MF and SS is based on the revised, internationally established TNM classification published by the International Society of Cutaneous Lymphomas (ISCL) and the European Organization for Research and Treatment of Cancer (EORTC). Apart from the skin findings – primary tumor (T), involvement of lymph nodes (N), and remote metastases (M) – this classification also includes detection of atypical lymphocytes/Sézary cells in peripheral blood (B). It is therefore referred to as the TNMB classification [59] (Table 3).

The classification identifies four clinical stages of the disease (Table 4). Each of the stages is associated with a specific estimated survival rate (five-year survival) and is thus prognostically relevant since validated (bio)markers are currently lacking (Table 4) [59, 75]. SS with confirmed involvement of the blood (Sézary cells > $1000/\mu$ l in the peripheral blood) is therefore at least assigned stage IVA,.

As to the few known prognostic factors apart from the clinical stage, a univariate retrospective analysis found that advanced age, male gender, increased levels of lactate dehydrogenase (LDH), and LCT decreased survival and increased the risk of disease progression [76]. Recent data on sex-related differences in MF found that the five-year overall survival was 76.9 % in women versus 70.7 % in men. Estrogen effects on the differentiation of lymphoma cells and the antitumor immune response were discussed as underlying reasons [77].

Conversely, patients with hypopigmented, poikilodermal MF or with MF associated with lymphomatoid papulosis, show better survival rates and a decreased risk of disease progression [75, 78]. A multivariate analysis has also shown that tumor clonality without Sézary cells in the peripheral blood, as well as folliculotropic MF, constitute independent predictors for a poor survival rate and increased risk of disease progression [79]. Folliculotropism, however, has also been associated with a favorable prognosis [80].

Treatment of Mycosis fungoides and Sézary syndrome

Treatment for both MF and SS is based on guidelines, in Europe usually the EORTC consensus recommendations [81]. All guidelines on the treatment of CTCL agree that in the face of current incurability (despite of allogeneic stem cell transplantation) patients should receive palliative treatment. Skin-directed therapy (SDT) should be administered as a first-line treatment in early stages of the disease, and systemic (more aggressive) therapies should be introduced only after disease progression.

	Investigation		Method/procedure
Medical history	 Duration, type, and development of skir 	extent as well as temporal h lesions	
Clinical examination	 Careful examinatior Lymph node status Palpation of liver an B symptoms 		Recommendation: use data entry form and photographic documentation
Laboratory investigations	creatinine, lactate del – Immunoelectropho – Borrelia serology if i – Special hematologic		 For erythrodermic T-cell lymphomas: Blood smear for detection of Sézary cells FACS, CD4/CD8 ratio, assessment of CD4⁺/CD7⁻ cells and/or CD4⁺/CD26⁻ cells Clonality analysis in the blood (PCR, BIOMED-2 protocol [19]) Bone marrow biopsies are not indicated for diagnostics.
Biopsy	 Histology, immunohistochemistry, and molecular diagnostics of skin lesions as well as suspicious enlarged lymph nodes, and if indicated also in cases of suspected organ involvement (clonality analysis according to BIOMED-2 protocol if indicated) 		For T-cell lymphomas: – Molecular investigations with PCR for the T-cell receptor chain (TCR-gamma PCR, BIOMED-2 protocol)
Staging investigations			
Clinical presentation		Diagnostic imaging	
Mycosis fungoides		 chest X-ray abdominal and lymph not 	de ultrasound
Mycosis-fungoides variants: – Folliculotropic mycosis fungoides – Pagetoid reticulosis – Granulomatous slack skin		 chest X-ray abdominal and lymph node ultrasound 	
Mycosis fungoides stage IIB and above		 Whole-body CT** Lymph node ultrasound If indicated: PET-CT*** 	
Sézary syndrome		 Whole-body CT** Lymph node ultrasound If indicated PET-CT*** 	

 Table 2
 Diagnosis and staging examinations for mycosis fungoides and Sézary syndrome modified according to the S2k

 guideline – Cutaneous lymphomas Update 2016 – Part 1: Classification and diagnostics (ICD10 C82 - C86) [74].

Abbr.: FACS Fluorescence Activated Cell Sorting; PCR: Polymerase Chain Reaction); PET-CT, Positron emission tomography-computed tomography; 18F-FDG, 18 F-fluordesoxyglucose.

*The recommendations apply to first-time staging. Individually adapted investigations should be performed after treatment, in case of disease progression, and yearly in cases of aggressive lymphomas.

**Whole-body CT: CT of the neck, chest, abdomen and pelvic area with intravenous contrast agent.

***Retrospective investigations with small numbers of cases mostly showed clear superiority of 18F-FDG PET/CT as compared with conventional diagnostic imaging, particularly in detecting lymph node and organ involvement. At the present time, large prospective studies with sufficient evidence are lacking. As a rule, costs for PET-CT investigations for this indication are not covered by statutory health insurance companies in Germany.

TNMB stage	Descriptions	
Skin (T)		
T1	Macules, papules and/or plaques (≤ 10 % of the skin surface area)	
Т1а	Only macules	
T1b	Plaques ± macules	
T2	Macules, papules, or plaques (≥ 10 % of the skin surface area)	
T2a	Only macules	
T2b	Plaques ± macules	
T3	≥ 1 tumors (diameter ≥ 1 cm)	
T4	Erythroderma (≥ 80 % of the skin surface area)	
Lymph nodes (N)		
No	No palpable peripheral lymph nodes	
N1	Palpable lymph nodes, no histological evidence of CTCL (NCILN ₀₋₂)	
N1a	Clone negative	
N1b	Clone positive	
N2	Palpable lymph nodes, histology shows sparse T-cell lymphoma infiltrations (NCILN ₃)	
N2a	Clone negative	
N2b	Clone positive	
N ₃	Palpable lymph nodes, histology shows extensive T-cell lymphoma infiltrations (NCILN $_4$), clone positive or negative	
Visceral/metastases		
Мо	No involvement of visceral organs	
M1	Visceral involvement (with histological evidence and specification of the organs involved)	
Peripheral blood (B)		
Во	No significant involvement of the blood (< 5 % atypical lymphocytes/Sézary cells)	
Воа	Clone negative	
Bob	Clone positive	
B1	Atypical lymphocytes in the peripheral blood (\leq 5 %)	
В1а	Clone negative	
B1b	Clone positive	
B2	Sézary cells > 1000/l or increased CD4 ⁺ -T-cell population, CD4 ⁺ /CD8 ⁺ ratio \ge 10, CD4 ⁺ /CD7 ⁻ cells \ge 40 % or CD4 ⁺ /CD26 ⁻ cells \ge 30 %	

Table 3 TNMB-classification of mycosis fungoides and Sézary syndrome according to the revision of the ISCL/EORTC [59].

An exact diagnosis with detailed staging is the prerequisite for adequate therapeutic management. Individual treatment depends not only on staging but also on previous therapies. Patients' preferences and HRQoL, as well as availability and expertise are important considerations [82].

The various therapeutic approaches available in Europe are described below. Recommendations for the use of the respective treatment modalities according to

Stage	т	Ν	М	В	Prognosis: 5-year survival rate (%)
IA	1	О	0	o or 1	98
IB	2	0	0	o or 1	89
IIA	1 OF 2	1 OF 2	0	o or 1	89
IIB	3	0-2	0	o or 1	56
IIIA	4	0-2	0	0	54
IIIB	4	0-2	0	1	48
IVA1	1-4	0-2	0	2	41
IVA2	1-4	3	0	o or 2	23
IVB	1-4	0-3	1	o or 2	18

 Table 4
 Clinical stages of mycosis fungoides and Sézary syndrome and the respective prognosis and the disease-specific 5-year survival rate [59].

clinical stage (stage-appropriate therapy) and indication (MF or SS) are listed in Tables 5 (MF) and 6 (SS).

Skin-directed therapies

The SDT available in Europe include topical corticosteroids, topical mechlorethamine (chlormethine), phototherapy, and radiotherapy. Topical corticosteroids are mainly recommended for localized lesions in the patch and plaque stages. As for the evidence level, an overall response rate of 94 % with twice daily use has been shown in a single study, with 85 % of patients receiving a class IV steroid [83]. Topical mechlorethamine gel (0.016 %) is approved in Europe as a first-line treatment for all stages of the disease. The EORTC consensus also recommends mechlorethamine as maintenance therapy after remission has been achieved, with an evidence level of II [82, 84]. The pivotal study showed a total response rate of 58.5 % after six months of once-daily application, with index lesions responding after about 26 weeks. Burning, pruritus, and contact dermatitis occurred in 50 % of cases and resulted in discontinuation of this treatment in 20 % [85]. Narrow-band UVB (NB-UVB) is used for MF patients in the patch stage (T1a undT2a), and 8-methoxypsoralen plus UVA (PUVA) in the plaque stage, due to better dermal penetration. Phototherapy can be combined with other systemic treatments such as retinoids or interferon alpha (IFNa) [82]. Since MF tumor cells is particularly sensitive to radiation, local radiotherapy is recommended as an effective palliative treatment option for solitary thick plaques or tumors, but also for unilesional MF/pagetoid reticulosis [86, 87]. Total skin electron beam (TSEB) irradiation at a standard dose of 30-36 Gy over a period of 8-10 weeks gave complete remission (CR) rates of 47 % in T2 and 75 % in T3, and also a decreased peripheral tumor cell burden in SS [88]. Recent data on the efficacy of low-dose TSEB with 12 Gy showed a total response rate of 88 % with 24 % CR, no toxicity above grade III, and a significant improvement of HRQoL with decreased disease burden [89].

Mycosis fungoides	First-line treatment	Second-line treatment
IA–IIA	 Watch and wait (particularly IA) Topical corticosteroids (particularly T1a and T2a) Topical mechlorethamine (IA/IB) UVB PUVA Localized radiotherapy (unilesional MF/pagetoid reticulosis) 	– Retinoids/IFNα2b – TSEB (particularly T2b) – Low-dose MTX
IIB	 Retinoids/IFNα2b TSEB Monochemotherapy (gemcitabine, pegylated liposomal doxorubicine) Low-dose MTX Localized radiotherapy 	 Polychemotherapy (CHOP/CHOP- like chemotherapy) Allogeneic stem cell transplant
IIIA and IIIB	 Retinoids/IFNα2b ECP, in combination as indicated Low-dose MTX TSEB 	 Monochemotherapy (gemcitabine, pegylated liposomal doxorubicine) Allogeneic stem cell transplant
IVA and IVB	 Chemotherapy (gemcitabine, pegylated liposomal doxorubicine, CHOP, CHOP-like chemotherapy) Radiotherapy (localized, TSEB) Alemtuzumab (particularly B2) Allogeneic stem cell transplant 	

Table 5 EORTC recommendations for the treatment of mycosis fungoides [82].

Abbr.: CHOP, chemotherapy with cyclophosphamide, hydroxydaunomycin, vincristine, prednisolone; ECP, extracorporeal photopheresis; IFN α , interferon alpha; MTX, methotrexate; PUVA, psoralen plus UVA-irradiation; TSEB, total skin electron beam; UVB, UVB-phototherapy.

Systemic treatment

Systemic treatment options for mycosis fungoides or Sézary syndrome include extracorporeal photopheresis, IFNα2b, retinoids, chemotherapies, and antibodies. The systemic treatment options available in Europe include extracorporeal photo pheresis (ECP), retinoids/rexinoid, IFN α 2b, as well as chemotherapies and antibody treatments. Retinoids (acitretin and isotretinoin) are vitamin A derivatives. They

Table 6 EORTC recommendations for the treatment of Sézary syndrome [82].

Sézary syndrome	First-Line treatment	Second-Line treatment
IVA1–IVB	 – ECP – Chlorambucil and corticosteroids – ECP/PUVA + Retinoids/IFNα2b – Low-dose MTX 	 Chemotherapy (gemcitabine, pegylated liposomal doxorubici- ne, CHOP, CHOP-like chemotherapy) Alemtuzumab Allogeneic stem cell transplant

Abbr.: CHOP, chemotherapy with cyclophosphamide, hydroxydaunomycin, vincristine, prednisolone; ECP, extracorporeal photopheresis; IFNα2b, interferon alpha; MTX, methotrexate; PUVA, psoralen plus UVA-irradiation.

have been successfully used for treating CTCL as monotherapy or in combination but are not approved for this indication [82]. However, bexarotene, which specifically binds to the retinoid-X receptor (rexinoid), is approved for treating CTCL in the skin tumor stage (stage IIB) if the disease has been refractory to at least one systemic therapy [90]. Previously, only recombinant IFNa2b was approved for treating MF/SS. Since this is currently no longer available, pegylated IFNa2b is now being used in clinical practice, despite the limited data available [91]. Total response rates of 0-80 % have been observed with recombinant IFN α 2b. A combination of treatments is feasible (acitretin, bexarotene, PUVA) and is well tolerated, though evidence in support of the superiority of retinoid combinations over IFNa2b monotherapy is lacking [92, 93]. Thus, a combination of IFNa2b with retinoids is recommended for patients with inadequate monotherapy success, or when combination with PUVA is contraindicated or unavailable [82]. Low-dosed methotrexate (MTX; 5 to 25 mg/week) is recommended for stage IIB or higher. It may be used as monotherapy or combined with bexarotene or IFNa2b [82, 94]. Intravenous chemotherapy, as monochemotherapy with pegylated liposomal doxorubicine or gemcitabine, is recommended for patients in the tumor stage with visceral involvement, for treatment of refractory/recurrent disease, or for "debulking" (reduction of tumor burden, a priori). Monochemotherapy is a preferred option because of lower toxicity, since polychemotherapy (such as cyclophosphamide-hydroxydaunorubicine-vincristine-prednisone, CHOP) has an unfavorable side effect profile without any proven survival benefit [95, 96]. Studies show total response rates of 67-75 % for gemcitabine and 41-88 % for liposomal doxorubicine [97-100]. The combination of chlorambucil, an alkylating agent, and low-dosed systemic prednisone (Winkelmann treatment scheme) is utilized for SS. Due to myelosuppression and an increased risk of leukemia, however, this is only recommended for short-term counselling [82].

Antibody therapy

Brentuximab vedotin (BV) is an antibody/cytostatic conjugate. In 2017, it was approved in Europe for treating recurrent or refractory CD30-positive CTCL. It consists of a monoclonal anti-CD30 IgG1 antibody and the antimitotic agent monomethylauristatin E. After incorporation into the tumor cell, it leads to cell cycle arrest and apoptosis. The primary endpoint of the licensing study for BV was the objective overall response rate for at least four months (ORR4) and was achieved by 56.3 % of patients. Progression free survival (PFS) was 63.9 % after twelve months and 28.8 % after 24 months. Total response rates of 55–70 % for CD30-positive CTCL (MF, SS, CD30⁺ lymphoproliferative diseases) have been reported in the literature, with lower success rates when CD30 expression < 5 % [101–104].

Alemtuzumab, a monoclonal anti-CD52 antibody, is currently approved in Europe for treating multiple sclerosis. It was, however, initially designed for treating hematological disease. This antibody can be obtained free of charge for individual patients with erythroderma (T4) or involvement of the blood (B \geq 1) via a special access program (www.clinigengroup.com) [82]. The standard dose is associated with a high rate of opportunistic infections, so low-dose treatment regimens have been established (such as 3–15 mg s.c. every other day). Response rates are comparable to the high-dose regimen, and the side effect profile is more acceptable [105].

Mogamulizumab, another monoclonal antibody, targets the CC chemokine receptor 4 (CCR4), which is expressed by tumor cells in CTCL. It works via antibody-dependent cell-mediated cytotoxicity (ADCC), defined as the destruction

Mycosis fungoides and Sézary syndrome are increasingly treated with antibody-based therapies, such as brentuximab vedotin or mogamulizumab. Extracorporeal photopheresis is the first therapy specifically developed and approved for treating cutaneous T-cell lymphomas.

Allogeneic stem cell transplants are currently the only potentially curative therapeutic option for advanced mycosis fungoides and Sézary syndrome. of antibody-laden tumor cells by endogenous immune effector cells. This therapeutic antibody was approved in Europe in 2018 for treating patients with recurrent or refractory MF/SS after at least one previous systemic therapy. The pivotal study showed a significantly improved progression-free survival (PFS) for mogamulizumab as compared with the controls who received vorinostat (a histone-deacetylase inhibitor, not approved in the EU). Subgroup analysis showed better total response rates in SS patients with blood involvement than in MF patients [106].

Extracorporeal Photopheresis

ECP, a leukapheresis-based immunomodulatory treatment, has been approved in Europe since 1987. Total response rates of about 60 % have been reported for erythrodermic MF/SS [107]. Historically speaking, ECP was the first therapy specifically developed and approved for treating CTCL. Leukocytes are enriched with 8-methoxypsoralen during extracorporeal circulation, and directly irradiated with UVA (365 nm). About 10–15 % of all nucleated cells are thus irradiated, usually on two consecutive days with two to four-week intervals [108, 109]. Re-infusion of the treated cell fraction is associated with systemic response after six to nine months; however, the mechanism of action is still unclear [110]. Recent data suggest that in Sézary syndrome, increased ADCC is associated with the response to ECP [111]. Combination of ECP with IFN α 2b, retinoids, or phototherapy is common due to the excellent safety profile [82].

Allogeneic stem cell transplant

AlloSCT is currently the only potentially curative therapeutic option for advanced MF/SS [82].

Published data indicate an overall survival of 44 % and a PFS of 30 % seven years after alloSCT, which is encouraging [112–114]. In the absence of data regarding a standardized conditioning regimen (myeloablative vs. reduced intensity), there is currently no consensus on suitable patient characteristics for alloSCT. Nevertheless, this option should be considered in a timely/early manner for young patients, in cases with a high risk of disease progression, and/or in cases with a poor prognosis. For both indication and patient information, the search for a suitable donor as well as the occasionally high procedure-associated mortality must be taken into consideration [82].

Maintenance treatment

Apart from recent data on PUVA maintenance treatment [115] there is currently no clear evidence that maintenance treatment may offer a benefit. However, it should be considered especially for stage \geq IIB patients with a high risk of recurrence and/ or disease progression. Suitable options for maintenance treatment include topical corticosteroids, phototherapy, retinoids, IFN α 2b, low-dosed MTX, and ECP. The choice of an appropriate maintenance treatment depends on efficacy, alleviation of symptoms, availability, handling, safety profile, and the lowest possible impairment of HRQoL [82].

In conclusion, one paradigm has remained constant in the treatment of CTCL for three decades: early, aggressive treatment, such as chemotherapy, does not improve prognosis compared to a sequential, stage-adapted treatment [116, 117]. However, the recent introduction of brentuximab vedotin as well as mogamulizumab has fundamentally and positively impacted the therapeutic options for CTCL. Clinical studies are currently investigating further therapeutic antibodies for MF/SS, including promising candidates targeting KIR3DL2, CD47, or CD70, a bi-specific antibody targeting CD30 and CD16A, as well as a new IL-2 fusion toxin [118]. New discoveries on molecular characteristics, signal transduction, and tumor microenvironments in CTCL will most likely identify additional therapeutic targets in the future [102, 103].

Conclusion

CTCL are rare diseases. Adequate treatment requires a correct diagnosis, which in turn requires sufficient expertise regarding clinical presentation and dermatohistopathology. MF and its variants are the most common forms of CTCL. The prognosis for early-stage MF, the most common form, is usually good. SS per se is an advanced disease stage with a poor prognosis. It has been defined as an independent leukemic entity and is very rare. MF and SS are differentiated by clinical presentation (patch, plaque, tumor, erythroderma) and involvement of the peripheral blood. Apart from differing prognosis, the therapeutic approach also varies between MF and SS. Stage-appropriate, sequential treatment is generally recommended. SDT such as topical corticosteroids, topical chemotherapy, phototherapy, and radiotherapy are typically used in early-stage disease. Retinoids, IFN α 2b, ECP, chemotherapy, and antibodies are administered for advanced or refractory disease. Ideally, these patients should be managed at specialized centers and, if required, on an interdisciplinary basis. This also facilitates or enables access to clinical studies. To date, alloSCT remains the only curative therapeutic option for MF/SS. Of note, alloSCT is associated with a high treatment-induced mortality and is currently only performed in a small number of patients. Thus, therapeutic palliation with the best possible HRQoL are the ultimate treatment goals for the majority of CTCL patients.

Disclosures

CJ is employed by the Medical University of Vienna and has received personal remunerations from AbbVie, Almirall, Amgen, Eli Lilly, Janssen, Kyowa Kirin, LEO Pharma, Mallinckrodt/Therakos, Pfizer, Novartis, Recordati Rare Diseases, Sandoz, Takeda, and UCB Pharma independently of this work. CJ has conducted clinical trials for Eli Lilly, Novartis, and 4SC (financial support for her employer). JT is employed by the Medical University of Vienna and has received personal remunerations from AbbVie, Almirall, Eli Lilly, Janssen, LEO Pharma, and Novartis independently of this work. JT has conducted clinical trials for Eli Lilly (financial support for her employer). PMB is employed by the Medical University of Vienna and has received personal remunerations from LEO Pharma, Pfizer, Sanofi Genzyme, Eli Lilly, Novartis, Celgene, UCB Pharma, Biotest, Boehringer Ingelheim, AbbVie, Amgen, Arena Pharmaceuticals, GSK, and Regeneron independently of this work. PMB has conducted clinical trials for Novartis (financial support for his employer). EG is employed by the University Hospital of Lausanne and a member of the Scientific Advisory Board for Scailyte AG. EG has reported research grants and personal remunerations from Helsinn Healthcare SA, Kyowa Hakko Kirin Co., Ltd., and Takeda Pharmaceutical Company Limited, as well as personal remunerations from Mallinckrodt Pharmaceuticals, Recordati Rare Diseases, Novartis, and Sanofi independently of this work.

References

- Willemze R, Jaffe ES, Burg G et al. WHO-EORTC classification for cutaneous lymphomas. Blood 2005; 105: 3768–85.
- 2 Willemze R, Meijer CJ. Classification of cutaneous T-cell lymphoma: from Alibert to WHO-EORTC. J Cutan Pathol 2006; 33 Suppl 1: 18–26.
- 3 Lutzner M, Edelson R, Schein P et al. Cutaneous T-cell lymphomas: the Sézary syndrome, mycosis fungoides, and related disorders. Ann Intern Med 1975; 83: 534–52.
- 4 Kim YH, Liu HL, Mraz-Gernhard S et al. Long-term outcome of 525 patients with mycosis fungoides and Sézary syndrome: clinical prognostic factors and risk for disease progression. Arch Dermatol 2003; 139: 857–66.
- 5 Willemze R, Cerroni L, Kempf W et al. ES. The 2018 update of the WHO-EORTC classification for primary cutaneous lymphomas. Blood 2019; 133: 1703–14.
- 6 Bruggen MC, Kerl K, Haralambieva E et al. Aggressive rare T-cell lymphomas with manifestation in the skin: a monocentric cross-sectional case study. Acta Dermato-Venereologica 2018; 98: 835–41.
- 7 Swerdlow SH, Campo E, Pileri SA et al. The 2016 revision of the World Health Organization classification of lymphoid neoplasms. Blood 2016; 127: 2375–90.
- 8 Jonak C, Porkert S, Oerlemans S et al. Health-related quality of life in cutaneous lymphomas: past, present and future. Acta Derm Venereol 2019; 99: 640–6.
- 9 Molloy K, Jonak C, Woei AJF et al. Characteristics associated with significantly worse quality of life in mycosis fungoides/Sézary syndrome from the Prospective Cutaneous Lymphoma International Prognostic Index (PROCLIPI) study. Br J Dermatol 2020; 182: 770–9.
- 10 Porkert S, Lehner-Baumgartner E, Valencak J et al. Patients' illness perception as a tool to improve individual disease management in primary cutaneous lymphomas. Acta Dermato-Venereologica 2018; 98: 240–5.
- 11 Demierre MF, Gan S, Jones J, Miller DR. Significant impact of cutaneous T-cell lymphoma on patients' quality of life: results of a 2005 National Cutaneous Lymphoma Foundation Survey. Cancer 2006; 107: 2504–11.
- 12 Criscione VD, Weinstock MA. Incidence of cutaneous T-cell lymphoma in the United States, 1973–2002. Arch Dermatol 2007; 143: 854–9.
- 13 Dobos G, Pohrt A, Ram-Wolff C et al. Epidemiology of cutaneous T-cell lymphomas: a systematic review and meta-analysis of 16,953 patients. Cancers (Basel) 2020; 12(10): 2921.
- Willemze R, Hodak E, Zinzani PL et al. Primary cutaneous lymphomas: ESMO Clinical Practice Guidelines for diagnosis, treatment and follow-up. Ann Oncol 2013; 24 (Suppl 6): vi149–54.
- 15 Bradford PT, Devesa SS, Anderson WF, Toro JR. Cutaneous lymphoma incidence patterns in the United States: a population-based study of 3884 cases. Blood 2009; 113: 5064–73.
- 16 Wilson LD, Hinds GA, Yu JB. Age, race, sex, stage, and incidence of cutaneous lymphoma. Clin Lymphoma Myeloma Leuk 2012; 12: 291–6.
- 17 Ghazawi FM, Netchiporouk E, Rahme E et al. Comprehensive analysis of cutaneous Tcell lymphoma (CTCL) incidence and mortality in Canada reveals changing trends and geographic clustering for this malignancy. Cancer 2017; 123: 3550–67.
- 18 Litvinov IV, Tetzlaff MT, Rahme E et al. Demographic patterns of cutaneous T-cell lymphoma incidence in Texas based on two different cancer registries. Cancer Medicine 2015; 4: 1440–7.
- 19 Dores GM, Anderson WF, Devesa SS. Cutaneous lymphomas reported to the National Cancer Institute's surveillance, epidemiology, and end results program: applying the new WHO-European Organisation for Research and Treatment of Cancer classification system. J Clin Oncol 2005; 23: 7246–8.
- 20 Saunes M, Nilsen TI, Johannesen TB. Incidence of primary cutaneous T-cell lymphoma in Norway. Br J Dermatol 2009; 160: 376–9.
- 21 Abbott RA, Aldridge C, Dojcinov S, Piguet V. Incidence of primary cutaneous T-cell lymphoma in Wales. Br J Dermatol 2013; 169: 1366–7.
- 22 Ottevanger R, de Bruin DT, Willemze R et al. Incidence of mycosis fungoides and Sézary syndrome in the Netherlands between 2000 and 2020. Br J Dermatol 2021 Mar 10 [Epub ahead of print].

Correspondence to

Assoc. Prof. Priv.-Doz. Dr. med. Constanze Jonak Department of Dermatology Medical University of Vienna

Währinger Gürtel 18–20 1090 Wien, Austria

E-mail: constanze.jonak@meduniwien.ac.at

- 23 Vermeer M. Epidemiology of cutaneous lymphoma. Br J Dermatol 2021.
- 24 Dobos G, de Masson A, Ram-Wolff C et al. Epidemiological changes in cutaneous lymphomas: an analysis of 8593 patients from the French Cutaneous Lymphoma Registry. Br J Dermatol 2021; 184(6): 993–4.
- 25 Jonak C. CD8⁺ mycosis fungoides: a wolf in sheep's clothing? Br J Dermatol 2019; 181(6): 1126–7.
- 26 Damsky WE, Choi J. Genetics of cutaneous T cell lymphoma: from bench to bedside. Curr Treat Options Oncol 2016; 17: 33.
- 27 Dereure O, Levi E, Vonderheid EC, Kadin ME. Infrequent Fas mutations but no Bax or p53 mutations in early mycosis fungoides: a possible mechanism for the accumulation of malignant T lymphocytes in the skin. J Invest Dermatol 2002; 118: 949–56.
- 28 Larocca C, Kupper T. Mycosis fungoides and Sézary Syndrome: an update. Hematol Oncol Clin North Am 2019; 33: 103–20.
- 29 Morales MM, Olsen J, Johansen P et al. Viral infection, atopy and mycosis fungoides: a European multicentre case-control study. Eur J Cancer 2003; 39: 511–6.
- 30 Willerslev-Olsen A, Krejsgaard T, Lindahl LM et al. Bacterial toxins fuel disease progression in cutaneous T-cell lymphoma. Toxins (Basel) 2013; 5: 1402–21.
- 31 Odum N, Lindahl LM, Wod M et al. Investigating heredity in cutaneous T-cell lymphoma in a unique cohort of Danish twins. Blood Cancer J 2017; 7: e517.
- 32 Brunner PM, Jonak C, Knobler R. Recent advances in understanding and managing cutaneous T-cell lymphomas. F1000Res 2020 May 5; 9: F1000.
- 33 Bobrowicz M, Fassnacht C, Ignatova D et al. Pathogenesis and therapy of primary cutaneous T-cell lymphoma: Collegium Internationale Allergologicum (CIA) Update 2020. Int Arch Allergy Immunol 2020; 181: 733–45.
- 34 Gaydosik AM, Tabib T, Geskin LJ et al. Single-cell lymphocyte heterogeneity in advanced cutaneous t-cell lymphoma skin tumors. Clin Cancer Res 2019; 25(14): 4443–54.
- 35 Park J, Yang J, Wenzel AT et al. Genomic analysis of 220 CTCLs identifies a novel recurrent gain-of-function alteration in RLTPR (p.Q575E). Blood 2017; 130: 1430–40.
- 36 Wang L, Ni X, Covington KR et al. Genomic profiling of Sézary syndrome identifies alterations of key T cell signaling and differentiation genes. Nat Genet 2015; 47: 1426– 34.
- 37 da Silva Almeida AC, Abate F, Khiabanian H et al. The mutational landscape of cutaneous T cell lymphoma and Sézary syndrome. Nat Genet 2015; 47: 1465–70.
- 38 Choi J, Goh G, Walradt T et al. Genomic landscape of cutaneous T cell lymphoma. Nat Genet 2015; 47: 1011–9.
- 39 Borcherding N, Voigt AP, Liu V et al. Single-cell profiling of cutaneous T-cell lymphoma reveals underlying heterogeneity associated with disease progression. Clin Cancer Res 2019; 25: 2996–3005.
- 40 Chang LW, Patrone CC, Yang W et al. An integrated data resource for genomic analysis of cutaneous t-cell lymphoma. J Invest Dermatol 2018; 138: 2681–3.
- Ohmatsu H, Humme D, Gonzalez J et al. IL-32 induces indoleamine
 2,3-dioxygenase+CD1c+ dendritic cells and indoleamine 2,3-dioxygenase+CD163+
 macrophages: Relevance to mycosis fungoides progression. Oncoimmunology 2017;
 6: e1181237.
- 42 Wolk K, Mitsui H, Witte K et al. Deficient cutaneous antibacterial competence in cutaneous T-cell lymphomas: role of Th2-mediated biased Th17 function. Clin Cancer Res 2014; 20: 5507–16.
- 43 DeSimone JA, Sodha P, Ignatova D et al. Recent advances in primary cutaneous T-cell lymphoma. Curr Opin Oncol 2015; 27: 128–33.
- 44 Campbell JJ, Clark RA, Watanabe R, Kupper TS. Sézary syndrome and mycosis fungoides arise from distinct T-cell subsets: a biologic rationale for their distinct clinical behaviors. Blood 2010; 116: 767–71.
- 45 Clark RA, Watanabe R, Teague JE et al. Skin effector memory T cells do not recirculate and provide immune protection in alemtuzumab-treated CTCL patients. Sci Transl Med 2012; 4: 117ra7.
- 46 Krejsgaard T, Ralfkiaer U, Clasen-Linde E et al. Malignant cutaneous T-cell lymphoma cells express IL-17 utilizing the Jak3/Stat3 signaling pathway. J Invest Dermatol 2011; 131: 1331–8.

- 47 Berger CL, Tigelaar R, Cohen J et al. Cutaneous T-cell lymphoma: malignant proliferation of T-regulatory cells. Blood 2005; 105: 1640–7.
- 48 Geskin LJ, Viragova S, Stolz DB, Fuschiotti P. Interleukin-13 is overexpressed in cutaneous T-cell lymphoma cells and regulates their proliferation. Blood 2015; 125: 2798–805.
- 49 Guenova E, Watanabe R, Teague JE et al. TH2 cytokines from malignant cells suppress TH1 responses and enforce a global TH2 bias in leukemic cutaneous T-cell lymphoma. Clinical Cancer Research. 2013; 19: 3755–63.
- 50 Vieyra-Garcia P, Crouch JD, O'Malley JT et al. Benign T cells drive clinical skin inflammation in cutaneous T cell lymphoma. JCl Insight 2019; 4(1): e124233.
- 51 Saulite I, Ignatova D, Chang YT et al. Blockade of programmed cell death protein 1 (PD-1) in Sézary syndrome reduces Th2 phenotype of non-tumoral T lymphocytes but may enhance tumor proliferation. Oncoimmunology 2020; 9: 1738797.
- 52 Guenova E, Skabytska Y, Hoetzenecker W et al. IL-4 abrogates T(H)17 cell-mediated inflammation by selective silencing of IL-23 in antigen-presenting cells. Proc Natl Acad Sci U S A. 2015; 112: 2163–8.
- 53 Guenova E, Volz T, Sauer K et al. IL-4-mediated fine tuning of IL-12p70 production by human DC. Eur J Immunol 2008; 38: 3138–49.
- 54 Lüftl M, Feng A, Licha E, Schuler G. Dendritic cells and apoptosis in mycosis fungoides. Br J Dermatol 2002; 147: 1171–9.
- 55 Schlapbach C, Ochsenbein A, Kaelin U et al. High numbers of DC-SIGN⁺ dendritic cells in lesional skin of cutaneous T-cell lymphoma. J Am Acad Dermatol 2010; 62: 995–1004.
- 56 Schwingshackl P, Obermoser G, Nguyen VA et al. Distribution and maturation of skin dendritic cell subsets in two forms of cutaneous T-cell lymphoma: mycosis fungoides and Sézary syndrome. Acta Derm Venereol 2012; 92: 269–75.
- 57 Blümel E, Willerslev-Olsen A, Gluud M et al. Staphylococcal alpha-toxin tilts the balance between malignant and non-malignant CD4⁺ T cells in cutaneous T-cell lymphoma. Oncoimmunology 2019; 8: e1641387.
- 58 Cerroni L. Mycosis fungoides-clinical and histopathologic features, differential diagnosis, and treatment. Semin Cutan Med Surg 2018; 37: 2–10.
- 59 Olsen E, Vonderheid E, Pimpinelli N et al. Revisions to the staging and classification of mycosis fungoides and Sézary syndrome: a proposal of the International Society for Cutaneous Lymphomas (ISCL) and the cutaneous lymphoma task force of the European Organization of Research and Treatment of Cancer (EORTC). Blood 2007; 110: 1713–22.
- 60 Mitteldorf C, Stadler R, Sander CA, Kempf W. Folliculotropic mycosis fungoides. J Dtsch Dermatol Ges 2018; 16: 543–57.
- 61 Morris L, Tran J, Duvic M. Non-classic signs of Sézary syndrome: a review. Am J Clin Dermatol 2020; 21: 383–91.
- 62 Mangold AR, Thompson AK, Davis MD et al. Early clinical manifestations of Sézary syndrome: A multicenter retrospective cohort study. J Am Acad Dermatol 2017; 77: 719–27.
- 63 Scarisbrick JJ, Hodak E, Bagot M et al. Blood classification and blood response criteria in mycosis fungoides and Sézary syndrome using flow cytometry: recommendations from the EORTC cutaneous lymphoma task force. Eur J Cancer 2018; 93: 47–56.
- 64 Dobos G, De Cevins C, Ly Ka So S et al. The value of five blood markers in differentiating mycosis fungoides and Sézary syndrome: a validation cohort. Br J Dermatol 2020 Dec 14 [Epub ahead of print].
- 65 Hodak E, Amitay-Laish I. Mycosis fungoides: A great imitator. Clin Dermatol 2019; 37: 255–67.
- 66 Spicknall KE. Sézary syndrome-clinical and histopathologic features, differential diagnosis, and treatment. Semin Cutan Med Surg 2018; 37: 18–23.
- 67 Saulite I, Hoetzenecker W, Weidinger S et al. Sézary syndrome and atopic dermatitis: comparison of immunological aspects and targets. Biomed Res Int 2016; 2016: 9717530.
- 68 Pimpinelli N, Olsen EA, Santucci M et al. Defining early mycosis fungoides. J Am Acad Dermatol 2005; 53: 1053–63.
- 69 Vandergriff T, Nezafati KA, Susa J et al. Defining early mycosis fungoides: validation of a diagnostic algorithm proposed by the International Society for Cutaneous Lymphomas. J Cutan Pathol 2015; 42: 318–28.

- 70 Cerroni L. Skin Lymphoma: The Illustrated Guide, fifth edition. John Wiley & Sons Ltd, 2020.
- 71 Massone C, Kodama K, Kerl H, Cerroni L. Histopathologic features of early (patch) lesions of mycosis fungoides: a morphologic study on 745 biopsy specimens from 427 patients. Am J Surg Pathol 2005; 29: 550–60.
- 72 Hristov AC, Tejasvi T, Wilcox RA. Mycosis fungoides and Sézary syndrome: 2019 update on diagnosis, risk-stratification, and management. Am J Hematol 2019; 94: 1027–41.
- 73 Moczko A, Dimitriou F, Kresbach H et al. Sensitivity and specificity of T-cell receptor PCR BIOMED-2 clonality analysis for the diagnosis of cutaneous T-cell lymphoma. Eur J Dermatol 2020; 30: 12–5.
- 74 Dippel E, Assaf C, Becker JC et al. S2k-Leitlinie Kutane Lymphome Update 2016 Teil 1: Klassifikation und Diagnostik (ICD10 C82 – C86). J Dtsch Dermatol Ges 2017; 15: 1266–73.
- 75 Agar NS, Wedgeworth E, Crichton S et al. Survival outcomes and prognostic factors in mycosis fungoides/Sézary syndrome: validation of the revised International Society for Cutaneous Lymphomas/European Organisation for Research and Treatment of Cancer staging proposal. J Clin Oncol 2010; 28: 4730–9.
- 76 Scarisbrick JJ, Prince HM, Vermeer MH et al. Cutaneous Lymphoma International Consortium Study of Outcome in Advanced Stages of Mycosis Fungoides and Sézary Syndrome: Effect of specific prognostic markers on survival and development of a prognostic model. J Clin Oncol 2015; 33: 3766–73.
- 77 Behbahani S, Yeh CJ, Fernandez JM, Chen ST. Gender differences in clinical presentation, treatment, and outcomes in mycosis fungoides. J Am Acad Dermatol 2021.
- 78 Wohlmuth-Wieser I. Primary cutaneous T-cell lymphomas in childhood and adolescence. J Dtsch Dermatol Ges 2021; 19: 563–81.
- 79 Scarisbrick JJ, Kim YH, Whittaker SJ et al. Prognostic factors, prognostic indices and staging in mycosis fungoides and Sézary syndrome: where are we now? Br J Dermatol 2014; 170: 1226–36.
- 80 van Santen S, Roach RE, van Doorn R et al. Clinical staging and prognostic factors in folliculotropic mycosis fungoides. JAMA Dermatol 2016; 152: 992–1000.
- 81 Trautinger F, Knobler R, Willemze R et al. EORTC consensus recommendations for the treatment of mycosis fungoides/Sézary syndrome. Eur J Cancer 2006; 42: 1014–30.
- 82 Trautinger F, Eder J, Assaf C et al. European Organisation for Research and Treatment of Cancer consensus recommendations for the treatment of mycosis fungoides/Sézary syndrome – Update 2017. Eur J Cancer 2017; 77: 57–74.
- Zackheim HS, Kashani-Sabet M, Amin S. Topical corticosteroids for mycosis fungoides.
 Experience in 79 patients. Arch Dermatol 1998; 134: 949–54.
- 84 Wehkamp U, Jost M, Gosmann J et al. Management of chlormethine gel treatment in mycosis fungoides patients in two German skin lymphoma centers. J Dtsch Dermatol Ges 2021; 19(7): 1057–9.
- 85 Lessin SR, Duvic M, Guitart J et al. Topical chemotherapy in cutaneous T-cell lymphoma: positive results of a randomized, controlled, multicenter trial testing the efficacy and safety of a novel mechlorethamine, 0.02 %, gel in mycosis fungoides. JAMA Dermatol 2013; 149: 25–32.
- 86 Lovgren ML, Scarisbrick JJ. Update on skin directed therapies in mycosis fungoides. Chin Clin Oncol 2019; 8: 7.
- 87 DeSimone JA, Guenova E, Carter JB et al. Low-dose high-dose-rate brachytherapy in the treatment of facial lesions of cutaneous T-cell lymphoma. J Am Acad Dermatol 2013; 69: 61–5.
- 88 Introcaso CE, Micaily B, Richardson SK et al. Total skin electron beam therapy may be associated with improvement of peripheral blood disease in Sézary syndrome. J Am Acad Dermatol 2008; 58: 592–5.
- 89 Song A, Gochoco A, Zhan T et al. A prospective cohort study of condensed low-dose total skin electron beam therapy for mycosis fungoides: Reduction of disease burden and improvement in quality of life. J Am Acad Dermatol 2020; 83: 78–85.
- 90 Duvic M, Martin AG, Kim Y et al. Worldwide Bexarotene Study G. Phase 2 and 3 clinical trial of oral bexarotene (Targretin capsules) for the treatment of refractory or persistent early-stage cutaneous T-cell lymphoma. Arch Dermatol 2001; 137: 581–93.

- 91 Walker CJ, Espinosa ML, Mehta-Shah N et al. Clinical trial of high-dose pegylatedinterferon-alfa-2b combined with phototherapy in advanced stage mycosis fungoides. J Drugs Dermatol 2021; 20: 349–50.
- 92 Olsen EA. Interferon in the treatment of cutaneous T-cell lymphoma. Dermatol Ther 2003; 16: 311–21.
- 93 Straus DJ, Duvic M, Kuzel T et al. Results of a phase II trial of oral bexarotene (Targretin) combined with interferon alfa-2b (Intron-A) for patients with cutaneous T-cell lymphoma. Cancer 2007; 109: 1799–803.
- 94 Wain T, Pavli A, Wells J, Fernandez-Penas P. The efficacy and safety of methotrexate versus interferon in cutaneous T-cell lymphomas. J Dermatolog Treat 2018; 29: 715–9.
- 95 Hughes CF, Khot A, McCormack C et al. Lack of durable disease control with chemotherapy for mycosis fungoides and Sézary syndrome: a comparative study of systemic therapy. Blood 2015; 125: 71–81.
- 96 Dummer R, Rozati S, Guenova E, Cozzio A. Less can be more: the impact of chemotherapy on cutaneous T-cell lymphomas. Future Oncol 2013; 9: 1061–4.
- 97 Dummer R, Quaglino P, Becker JC et al. Prospective international multicenter phase II trial of intravenous pegylated liposomal doxorubicin monochemotherapy in patients with stage IIB, IVA, or IVB advanced mycosis fungoides: final results from EORTC 21012. J Clin Oncol 2012; 30: 4091–7.
- 98 Marchi E, Alinari L, Tani M et al. Gemcitabine as frontline treatment for cutaneous Tcell lymphoma: phase II study of 32 patients. Cancer 2005; 104: 2437–41.
- 99 Wollina U, Dummer R, Brockmeyer NH et al. Multicenter study of pegylated liposomal doxorubicin in patients with cutaneous T-cell lymphoma. Cancer 2003; 98: 993–1001.
- 100 Duvic M, Talpur R, Wen S et al. Phase II evaluation of gemcitabine monotherapy for cutaneous T-cell lymphoma. Clin Lymphoma Myeloma 2006; 7: 51–8.
- 101 Prince HM, Kim YH, Horwitz SM et al. Brentuximab vedotin or physician's choice in CD30-positive cutaneous T-cell lymphoma (ALCANZA): an international, open-label, randomised, phase 3, multicentre trial. Lancet 2017; 390: 555–66.
- 102 Khan S, Sawas A. Antibody-directed therapies: toward a durable and tolerable treatment platform for CTCL. Front Oncol 2019; 9: 645.
- 103 Welborn M, Duvic M. Antibody-based therapies for cutaneous T-cell lymphoma. Am J Clin Dermatol 2019; 20: 115–22.
- 104 Mehra T, Ikenberg K, Moos RM et al. Brentuximab as a treatment for CD30⁺ mycosis fungoides and Sézary syndrome. JAMA Dermatol 2015; 151: 73-7.
- 105 Bernengo MG, Quaglino P, Comessatti A et al. Low-dose intermittent alemtuzumab in the treatment of Sézary syndrome: clinical and immunologic findings in 14 patients. Haematologica 2007; 92: 784–94.
- 106 Kim YH, Bagot M, Pinter-Brown L et al. Mogamulizumab versus vorinostat in previously treated cutaneous T-cell lymphoma (MAVORIC): an international, open-label, randomised, controlled phase 3 trial. Lancet Oncol 2018; 19: 1192–204.
- 107 Edelson R, Berger C, Gasparro F et al. Treatment of cutaneous T-cell lymphoma by extracorporeal photochemotherapy. Preliminary results. N Engl J Med 1987; 316: 297– 303.
- 108 Knobler R, Arenberger P, Arun A et al. European dermatology forum: Updated guidelines on the use of extracorporeal photopheresis 2020 – Part 2. J Eur Acad Dermatol Venereol 2021; 35: 27–49.
- 109 Knobler R, Arenberger P, Arun A et al European dermatology forum updated guidelines on the use of extracorporeal photopheresis 2020 – part 1. J Eur Acad Dermatol Venereol 2020; 34: 2693–716.
- 110 Zic JA. The treatment of cutaneous T-cell lymphoma with photopheresis. Dermatol Ther 2003; 16: 337–46.
- 111 Iselin C, Chang YT, Schlaepfer T et al. Enhancement of antibody-dependent cellular cytotoxicity is associated with treatment response to extracorporeal photopheresis in Sézary syndrome. Oncoimmunology 2021; 10: 1873530.
- 112 Duarte RF, Schmitz N, Servitje O, Sureda A. Haematopoietic stem cell transplantation for patients with primary cutaneous T-cell lymphoma. Bone Marrow Transplant 2008; 41: 597–604.

- 113 Dimitriou F, Schanz U, Nair G et al. Long-term disease control after allogeneic hematopoietic stem cell transplantation in primary cutaneous T-cell lymphoma; results from a single institution analysis. Front Med (Lausanne) 2020; 7: 290.
- 114 Ritchie S, Qureshi I, Molloy K et al. Evaluation of haematopoietic stem cell transplantation in patients diagnosed with cutaneous T-cell lymphoma at a tertiary care centre: should we avoid chemotherapy in conditioning regimes? Br J Dermatol 2020; 182: 807–9.
- 115 Vieyra-Garcia P, Fink-Puches R, Porkert S et al. Evaluation of low-dose, low-frequency oral psoralen-UV-a treatment with or without maintenance on early-stage mycosis fungoides: a randomized clinical trial. JAMA Dermatol 2019; 155: 538–47.
- 116 Kaye FJ, Bunn PA Jr, Steinberg SM et al. A randomized trial comparing combination electron-beam radiation and chemotherapy with topical therapy in the initial treatment of mycosis fungoides. N Engl J Med 1989; 321: 1784–90.
- 117 Quaglino P, Maule M, Prince HM et al. Global patterns of care in advanced stage mycosis fungoides/Sézary syndrome: a multicenter retrospective follow-up study from the Cutaneous Lymphoma International Consortium. Ann Oncol 2019; 30: 494.
- 118 Ramelyte E, Dummer R, Guenova E. Investigative drugs for the treatment of cutaneous T-cell lymphomas (CTCL): an update. Expert Opin Investig Drugs 2019; 28: 799– 809.

CME Questions/Lernerfolgskontrolle

1. Welche Aussage für primär kutane Lymphome ist **falsch**?

- a) Primär kutane T-Zell Lymphome (CTCL) machen 83 % aller kutanen Lymphome aus mit höherer Frequenz in Asien und Südamerika verglichen mit Europa.
- b) Sie sind als seltene Erkrankungen (orphan diseases) klassifiziert und bilden nach den gastrointestinalen Magen-MALT-Lymphomen die zweithäufigste Gruppe der extranodalen Non-Hodgkin Lymphome.
- c) Epigenetische Modifikation und dysfunktionale Regulation von Zytokinen und anderen Signalmolekülen werden diskutiert, bei der malignen Transformation von CTCL beteiligt zu sein.
- d) Die aktuelle Klassifikation f
 ür kutane Lymphome, die WHO-EORTC Klassifikation 2018, ist eine Aktualisierung des Goldstandards aus dem Jahr 2005.
- e) Bei CTCL weisen die neoplastische T-Zellen nicht nur die gleiche Morphologie (cerebriformer Nukleus), sondern auch einen gemeinsamen "T-Zell- Phänotyp" auf.

2. Welche Aussage für die Mycosis fungoides (MF) ist richtig?

- a) Klinisch ist f
 ür die MF ein stadienhafter Verlauf von Patches
 über Plaques bis hin zu Tumoren dokumentiert, eine Erythrodermie kommt niemals vor.
- b) Patienten, die sich im Patch-Stadium der Erkrankung befinden, wechseln in der Regel nach wenigen Monaten ins Plaque-Stadium und anschließend ins Tumor-Stadium.
- c) Die Prognose der MF ist im Frühstadium der Erkrankung vorteilhaft.
- d) Die pagetoide Retikulose ist keine Variante der MF.
- e) Die histologischen Merkmale der MF sind stets in jeder Hautbiopsie eindeutig.

3. Welche Aussage zum

Sézary-Syndrom (SS) ist falsch?

- a) Das SS ist klassischerweise durch eine Erythrodermie, Lymphadenopathie und Sézary-Zellen in Blut gekennzeichnet.
- b) Als Symptome des SS wurden auch palmoplantare Hyperkeratosen, Onychodystrophie, Alopezie, Facies leonina und Ektropium angeführt.
- Beim SS handelt es sich um ein leukämisches kutanes T-Zell-Lymphom mit ungünstiger Prognose.
- Central-Memory-T-Zellen wurden als Ursprungszellen des SS identifiziert, diese zirkulieren zwischen Haut, Lymphknoten und Blut und spielen eine wichtige Rolle für die Kommunikation dieser Kompartimente.
- e) Das SS ist die leukämische Variante des MF und somit als MF-Subtyp klassifiziert.

4. Welche der folgenden Aussagen zu Diagnostik und Staging bei Mycosis fungoides (MF) und Sézary-Syndrom (SS) gemäß der S2-k-Leitlinie ist **falsch**?

- a) Diagnostik und Staging von MF und SS basieren auf Anamnese, klinischer, histologischer und hämatologischer Untersuchung sowie bildgebenden Verfahren.
- b) Zur Diagnosestellung sind Knochenmarksbiopsien stets indiziert.
- c) Wichtige Methoden bei Laboruntersuchungen sind unter anderem, Durchflusszytometrie und Klonalitätsanalyse im Blut.
- Bei Staging-Untersuchungen kommen als bildgebende Verfahren unter anderem chest X-ray, Abdomen- und Lymphknotensonographie sowie Ganzkörper-CT zum Einsatz.
- e) Zu den klinischen Untersuchungen gehören unter anderem detaillierte Erfassung des Hautbefunds und den Lymphknotenstatus.

5. Welche Differenzialdiagnosen müssen bei Sézary-Syndrom (SS) **nicht** berücksichtigt werden?

- a) erythrodermatische MF
- b) Psoriasis
- c) atopische Dermatitis
- d) Pityriasis rubra pilaris
- e) Small-Patch-Parapsoriasis

6. Welche Aussage zur Ausbreitungsdiagnostik (*Staging*) von Mycosis fungoides (MF) und Sézary-Syndrom (SS) gemäß ISCL/EORTC ist **falsch**?

- a) Die Stadieneinteilungen der beiden Erkrankungen basieren auf der TNMB-Klassifikation.
- b) Das SS wird aufgrund seiner zwingenden Blutbeteiligung (Sézary-Zellen > 1000/µl im peripheren Blut) immer mindestens dem Stadium IVA1 zugeordnet.
- c) B2 ist definiert durch: eine absolute Sézary Zellzahl von > 1000/l oder eine erhöhte CD4⁺-T-Zellpopulation, CD4⁺/CD8⁺-Verhältnis ≥ 10, CD4⁺/ CD7⁻-Zellen ≥ 40 % oder CD4⁺/ CD26⁻-Zellen ≥ 30 %.
- d) Der Nachweis von Sézary-Zellen im peripheren Blut spielt eine nur untergeordnete Rolle.
- e) Wird die Blutbeteiligung als Bo klassifiziert, sind weniger als 5 % atypische Lymphozyten beziehungsweise Sézary-Zellen im peripheren Blut nachweisbar.

7. Welche Aussage zur Prognose bei Patienten mit Mycosis fungoides (MF) beziehungsweise Sézary-Syndrom (SS) trifft zu?

- a) Die mittlere krankheitsspezifische
 5-Jahres-Überlebensrate bei MF im Stadium IA beträgt 89 %.
- b) Männliches Geschlecht ist ein günstiger Prognosefaktor.
- c) Für Patienten mit hypopigmentierter MF oder einer MF mit lymphomatoider Papulose wurde ein besseres Gesamtüberleben beziehungsweise

ein reduziertes Progressionsrisiko belegt.

- d) Alter und Geschlecht beeinflussen die Prognose nicht.
- e) Die mittlere krankheitsspezifische
 5-Jahres-Überlebensrate bei MF im
 Stadium IIIB liegt noch bei über 50 %.

8. Welche *First-Line*-Therapien werden von der EORTC in ihrer aktuellen Leitlinie zur Behandlung des Sézary-Syndroms (SS) empfohlen?

- a) ECP, Chlorambucil und Kortikosteroid, ECP/PUVA plus Retinoide/IFNα, niedrig dosiertes MTX
- b) ECP, Chlorambucil und Kortikosteroid, ECP/PUVA plus Retinoide/IFNα, Alemtuzumab
- c) ECP, Chlorambucil und Kortikosteroid, Chemotherapie, Alemtuzumab
- d) niedrig dosiertes MTX, Chemotherapie
- e) ECP, Chlorambucil und Kortikosteroid, Alemtuzumab

 a) Haut-gerichtete Therapieschemata erfolgen nur im frühen Stadium der Erkrankung.

- b) Systemische Therapien kommen nur im fortgeschrittenen Stadium der Erkrankung zum Einsatz.
- c) Jede MF wird ausnahmslos nach der Diagnosesicherung therapiert.
- d) Die Therapie der MF erfolgt stadiengerecht mit Berücksichtigung bereits verabreichter Vortherapien, der Präferenz und der gesundheitsbezogenen Lebensqualität der Patienten.
- e) Methotrexat in niedriger Dosierung wird als First-Line-Therapie bei einer MF im Stadium IA bis IIA empfohlen.

 Welche Aussage zum Management von Patienten mit Mycosis fungoides (MF) beziehungsweise Sézary-

- Syndrom (SS) ist **falsch**?
- a) Die korrekte Diagnosestellung von MF/SS setzt eine ausreichende Expertise hinsichtlich Klinik und Dermatohistopathologie voraus.
- b) In frühen Stadien der MF kommen vorwiegend SDT wie topische Kortikosteroide, topische Chemotherapie, Photo- und Radiotherapie zum Einsatz. Bei fortgeschrittener oder refraktärer Krankheit werden Retinoide, IFNα2b, ECP, Chemotherapie und Antikörper angewendet.
- c) Aktuell ist bei MF/SS die allogene Stammzelltransplantation die einzig

kurative Therapieoption und wird daher bei der Mehrheit der Patienten durchgeführt.

- d) Der Therapieansatz für MF/SS ist mehrheitlich palliativ.
- e) Die Betreuung von MF/SS-Patienten in spezialisierten Zentren ermöglicht den Zugang zu klinischen Studien.

Liebe Leserinnen und Leser, der Einsendeschluss an die DDA für diese Ausgabe ist der 30. November 2021. Die richtige Lösung zum Thema "Die (neue) Berufskrankheit Nr. 5101: "Schwere oder wiederholt rückfällige Hauterkrankungen" in Heft 5 (Mai 2021) ist: (1a, 2d, 3d, 4c, 5b, 6e, 7c, 8e, 9a, 10b).

Bitte verwenden Sie für Ihre Einsendung das aktuelle Formblatt auf der folgenden Seite oder aber geben Sie Ihre Lösung online unter http://jddg. akademie-dda.de ein.

^{9.} Welche Aussage zur Therapie der Mycosis fungoides (MF) gemäß EORTC trifft zu?