

Ann Rehabil Med 2020;44(3):256-259 pISSN: 2234-0645 • eISSN: 2234-0653 https://doi.org/10.5535/arm.19148



Rare Occurrence of Internal Auditory Canal Stenosis Accompanied With Congenital Facial Palsy in a 3-Month-Old Infant: A Case Report

Se-Heum Park, MD¹, Woo-Jin Kim, MD, PhD², Yun-Jung Lim, MD³, Cheol-Won On, MD¹, Ji-Ho Park, MD¹, Eun-Ho Min, MD¹

¹Department of Physical Medicine and Rehabilitation, Haeundae Paik Hospital, Inje University College of Medicine, Busan, Korea; ²Department of Rehabilitation Medicine, Epworth HealthCare Epworth Richmond, Melbourne, Australia; ³Department of Radiology, Haeundae Paik Hospital, Inje University College of Medicine, Busan, Korea

Internal auditory canal (IAC) stenosis with hypoplasia of the facial and vestibulocochlear nerves is a rare cause of congenital facial palsy. In this case report, a 3-month-old female infant was referred for a neurological developmental assessment for developmental delay and congenital facial palsy. Upon evaluation of developmental delay, hearing loss was detected. Following a magnetic resonance imaging scan of the brain and a computed tomography scan of the temporal bone, IAC stenosis with hypoplasia of facial and vestibular nerves was diagnosed. This is a rare case of IAC stenosis in an infant with initial presentations of left facial palsy and developmental delay associated with hearing loss in the left ear. We strongly suggest that IAC stenosis be considered a cause of congenital facial palsy in infants, especially in patients with developmental delay. In infants with congenital facial palsy, a thorough physical examination and neurological developmental assessment should be performed.

Keywords Developmental delay disorder, Facial paralysis, Internal auditory canal

INTRODUCTION

Congenital facial palsy is clinically defined as facial palsy that is present at birth or one that develops shortly thereafter [1]. It is rare and is estimated to occur in approximately 2.1 of 1,000 live births [2]. As treatment strategies and prognoses vary with the etiology, it is important to determine the cause of facial palsy [3].

Internal auditory canal (IAC) stenosis is a temporal bone anomaly associated with congenital hearing loss,

Copyright © 2020 by Korean Academy of Rehabilitation Medicine

Received September 3, 2019; Revised September 23, 2019; Accepted October 2, 2019; Published online June 30, 2020 Corresponding author: Woo-Jin Kim

Department of Rehabilitation Medicine, Epworth HealthCare Epworth Richmond, 89 Bridge Road, Richmond VIC 3121, Melbourne, Australia. Tel: +61-3-9415-5760, Fax: +61-3-9415-5607, E-mail: cyctaz@gmail.com

ORCID: Se-Heum Park (https://orcid.org/0000-0002-0349-4865); Woo-Jin Kim (https://orcid.org/0000-0001-6172-2750); Yun-Jung Lim (https://orcid.org/0000-0002-7643-5399); Cheol-Won On (https://orcid.org/0000-0001-9840-8474); Ji-Ho Park (https://orcid.org/0000-0002-9903-4205); Eun-Ho Min (https://orcid.org/0000-0002-3357-652X).

This is an open-access article distributed under the terms of the Creative Commons Attribution Non-Commercial License (http://creativecommons.org/licenses/by-nc/4.0) which permits unrestricted noncommercial use, distribution, and reproduction in any medium, provided the original work is properly cited.

usually occurring unilaterally. In addition, it is frequently accompanied with other inner ear anomalies [4-6]. However, in most IAC stenosis cases, the facial nerve is preserved and facial palsy is very rare [6].

In this report, we describe an infant who initially presented with congenital facial palsy and developmental delay associated with hearing loss. The facial palsy was later discovered to be caused by IAC stenosis.

CASE REPORT

A 3-month-old female infant was referred to the rehabilitation outpatient clinic for assessment and management of developmental delay. She was born at a gestational age of 40 weeks by natural spontaneous vaginal delivery. At birth, she weighed 2,840 g and had a head circumference of 33.5 cm. With the exception of persistent left facial palsy since birth, there was no cranial or body dysmorphism observed at birth. Three days after her birth, the patient was admitted to the neonatal intensive care unit (NICU) to manage pulmonary edema and was provided with ventilator support. Patent ductus arteriosus and potential coarctation of the aorta were detected, and the patient was transferred to another hospital for surgical treatment, where a hearing screening test was missed out.

At the initial presentation, the patient's facial palsy with right-sided mouth angle deviation and incomplete closure of the left upper eyelid was classified as a grade IV palsy, according to the House-Brackmann grading system [7]. These findings appeared from birth and persisted as the infant grew (Fig. 1). Most congenital facial palsies caused due to birth trauma have a good prognosis, and as a result, the patient's facial palsy was initially allowed to recover spontaneously with conservative treatment and oral steroids. In addition, further evaluation was not performed.

During her first presentation to the pediatric rehabilitation clinic at 3 months of age, the developmental assessment was performed using the Bayley Scales of Infant Development. The mental development index and psychomotor index were 50 (significantly delayed performance) and 58 (significantly delayed performance), respectively. Overall, she was unable to perform age ap-

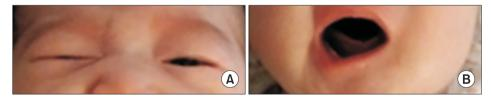

Fig. 1. A 3-month-old infant with left facial palsy is shown. An incomplete closure of the left eye (A) and a deviation of the mouth angled to the right (B) are seen when she is crying.

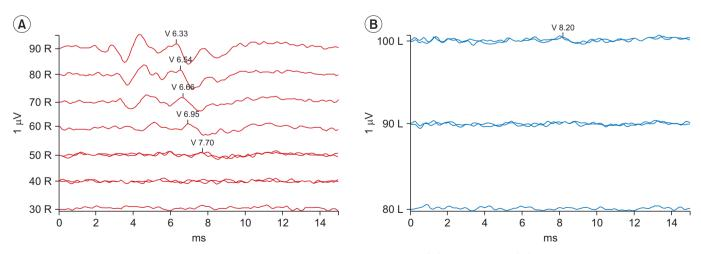

Fig. 2. Audio brainstem response data are shown: the patient's right ear (A) and left ear (B). The data show conduction thresholds of 50 dB nHL (right ear) and 100 dB nHL (left ear).

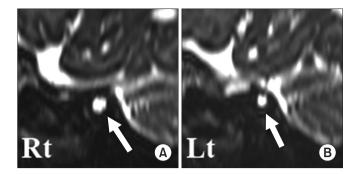

Fig. 3. An oblique sagittal magnetic resonance (MR) image of the both internal auditory canal (IAC), right (A) and left (B). The MR image shows poor delineation of the left facial and vestibulocochlear nerves and a relatively small diameter of nerves; this suggests hypoplasia of the left facial and vestibulocochlear nerves in the IAC. Each arrow indicates IAC with facial and vestibulocochlear nerves.

propriate developmental tasks. In addition, the patient's response to auditory stimulation from left side, including responding to a person's voice and visual tracking of the source of the sound, was significantly impaired. These findings strongly suggested the possibility of hearing loss.

Auditory brainstem response (ABR) indicated conduction thresholds of 50 dB nHL (right) and 100 dB nHL (left) (Fig. 2). An magnetic resonance imaging scan of the brain revealed unexpected findings including hypoplasia of the left facial and vestibulocochlear nerves, aplasia of the cochlear nerve, incomplete partition of the left bony cochlea (Mondini deformity), and dysplasia of bilateral semicircular canal (Fig. 3). For a more precise evaluation of the bony lesions, we further conducted a computed tomography scan of the temporal bone. It was observed that the left IAC (2.8 mm in diameter) was relatively narrow as compared to the right IAC (3.9 mm in diameter) (Fig. 4).

From these findings, we suspected that the developmental delay may be attributed to profound hearing loss on the left side. The hearing loss was, in turn, caused due to the anatomical anomalies elucidated in the images, including IAC stenosis with aplasia of cochlear nerve.

An otolaryngologist was unable to detect any anatomical causes for the elevated ABR threshold of right side. Consequently, perinatal insult due to management in the NICU was presumed to be the cause, and a hearing aid was prescribed to preserve the residual hearing of right side.

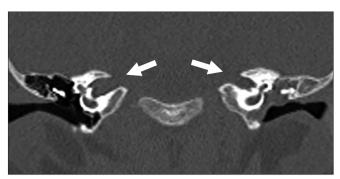

Fig. 4. A coronal computed tomography (CT) image of the patient's right and left internal auditory canal (IAC). The CT image shows a narrowing of the left IAC (2.8 mm) compared with the right IAC (3.9 mm); this suggests congenital IAC stenosis. Arrows indicate bilateral IACs.

In addition, comprehensive rehabilitation was commenced for improving cognition, language, and motor skills. As the facial palsy was caused by hypoplasia of facial nerve associated with IAC stenosis, the aim was to slow down ipsilateral facial muscle atrophy and facial asymmetry, rather than to restore the functional movement of facial muscles. After undergoing rehabilitation therapy for 8 months, the infant attained the developmental milestones at 11 months of age. However, as predicted, the movement of her facial muscles was not noticeably improved. Informed consent was obtained from the parent

DISCUSSION

In very rare cases of congenital facial palsies, temporal bone anomalies, including IAC stenosis, occur with peripheral facial nerve anomalies. These anomalies are associated with congenital hearing loss [1]. The IAC is a bony canal that opens from the posterior cranial fossa to the auditory and vestibular apparatus and transmits to the facial and vestibulocochlear nerves [8]. Radiographically, IAC stenosis is diagnosed when the IAC diameter is less than 3 mm on plain film or temporal bone tomography [9].

According to normal neural and IAC development, the facial nerve development is separate from that of the vestibulocochlear nerve in IAC. As a result, in most IAC stenosis cases, the facial nerve function is preserved [4]. The association between the IAC stenosis and facial palsy is unclear. However, a few case reports suggest that facial

258

palsy may be caused due to inflammation, compression, or ischemia of the facial nerve within the IAC [4,5,10].

In most cases of IAC stenosis with facial palsy, the diagnosis is made after infancy and the initial presentation at the time of diagnosis is congenital facial palsy combined with hearing loss [4,5]. On the contrary, in our case, the primary complaint was developmental delay, whilst facial palsy was regarded as sequela of birth trauma. Following the developmental assessment, unrecognized hearing loss associated with facial palsy and developmental delay was detected. IAC stenosis was later identified as the cause for the developmental delay.

Furthermore, based on our diagnosis, we provided appropriate rehabilitation treatment for facial palsy and developmental delay. Facial palsy associated with hypoplasia of facial nerve in stenosed IAC has a poor prognosis as compared to that for traumatic facial palsy. Despite this, physiotherapy for facial palsy, including massaging and stretching of the facial muscles, was initiated to minimize the facial asymmetry and atrophy of the ipsilateral facial muscles. In addition, comprehensive rehabilitation was carried out to improve the developmental delay associated with hearing loss to prevent further delay and to enable the achievement of normal developmental milestones.

We suggest that IAC stenosis be considered as one of the causes of congenital facial palsy with developmental delay in an infant. Moreover, a thorough physical and neurological examination may play an important role in determining its cause and finding the appropriate management and prognosis.

CONFLICT OF INTEREST

No potential conflict of interest relevant to this article was reported.

AUTHOR CONTRIBUTION

Conceptualization: Kim WJ. Visualization: Park SH.

Writing - original draft: Park SH, On CW, Park JH, Min EH. Writing - review and editing: Kim WJ, Lim YJ. Approval of final manuscript: all authors

REFERENCES

- 1. Jemec B, Grobbelaar AO, Harrison DH. The abnormal nucleus as a cause of congenital facial palsy. Arch Dis Child 2000;83:256-8.
- 2. Falco NA, Eriksson E. Facial nerve palsy in the newborn: incidence and outcome. Plast Reconstr Surg 1990;85:1-4.
- 3. da Fonseca Filho GG, de Medeiros Cirne GN, Cacho RO, de Souza JC, Nagem D, Cacho EW, et al. Neonatal peripheral facial paralysis' evaluation with photogrammetry: a case report. Int J Pediatr Otorhinolaryngol 2015;79:2473-5.
- 4. Baek SK, Chae SW, Jung HH. Congenital internal auditory canal stenosis. J Laryngol Otol 2003;117:784-7.
- 5. Lin KM, Huang CC, Leung JH. Congenital unilateral facial palsy and internal auditory canal stenosis. Pediatr Neurol 2008;39:116-9.
- 6. Yates JA, Patel PC, Millman B, Gibson WS. Isolated congenital internal auditory canal atresia with normal facial nerve function. Int J Pediatr Otorhinolaryngol 1997;41:1-8.
- 7. House JW, Brackmann DE. Facial nerve grading system. Otolaryngol Head Neck Surg 1985;93:146-7.
- 8. Sakashita T, Sando I. Postnatal development of the internal auditory canal studied by computer-aided three-dimensional reconstruction and measurement. Ann Otol Rhinol Laryngol 1995;104:469-75.
- 9. Pagani JJ, Thompson JW, Hanafee WN. Pitfalls in the radiographic diagnosis of stenosis of the internal auditory canal. Laryngoscope 1980;90:322-5.
- Sakina MS, Goh BS, Abdullah A, Zulfiqar MA, Saim L. Internal auditory canal stenosis in congenital sensorineural hearing loss. Int J Pediatr Otorhinolaryngol 2006;70:2093-7.