Contents lists available at ScienceDirect



Case report

# International Journal of Surgery Case Reports

journal homepage: www.elsevier.com/locate/ijscr



# Mesenteric textiloma early discovery in a 31-year-old female: A case report



# Jeannot Baanitse Munihire<sup>a, b, \*, \*\*</sup>, Moise Muhindo Valimugighe<sup>c</sup>, Nyundo W. Martin<sup>d</sup>

<sup>a</sup> Faculty of Clinical Medicine and Dentistry, Department of Surgery, Kampala International University Western Campus, Ishaka-Bushenyi, Uganda

<sup>b</sup> Faculty of Medicine, Université Catholique la Sapientia de Goma, Goma, Democratic Republic of the Congo

<sup>c</sup> Faculty of Medicine, Université catholique du Graben, Butembo, Democratic Republic of the Congo

<sup>d</sup> Associate Professor of Surgery, Department of Surgery, University Teaching Hospital of Kigali, University of Rwanda, Rwanda

ARTICLE INFO	A B S T R A C T
<i>Keywords:</i> Textiloma Abdominal surgery Sponge Goma	Introduction and importance: Textilloma or Gossypiboma refers as surgical sponges left behind in the surgical field during surgery. Although rare, occur commonly in practice and such cases are rarely encountered in the liter- ature due to their under-reporting. A retained surgical sponge is an avoidable surgical complication that can lead to patient morbidity, mortality and profound medico-legal implications. <i>Case presentation:</i> We report a case of intra-abdominal textiloma discovered early in a 31-year-old woman who underwent cesarean section due to placenta previa. <i>Discussion:</i> This complication in our surgical practice is still relevant despite the popularization of the World Health Organization checklist. <i>Conclusion:</i> The purpose of reporting this case is to awaken practitioners to be more vigilant and avoid such circumstances.

# 1. Introduction

The term textiloma or corpus alienum also called gossypiboma, derived from the Latin word 'gossypium' meaning cotton and the Swahili word 'boma' meaning place of concealment or hiding place, commonly designates a foreign body, sponge or compress left involuntarily during a surgical intervention [1].

This oversight of a foreign body in the peritoneal cavity represents a formidable iatrogenic surgical complication whose frequency varies from 1 in 1000 to 1 in 5000 in the literature [2].

It is an infrequent complication of abdominal and pelvic surgery, which is difficult to estimate [3].

The incidence of gossypiboma is unclear due to the medico-legal ramifications of reporting. Its presenting symptoms vary from mild abdominal pain to significant complications including bowel perforation, bowel obstruction, inta-abdominal abscess, peritonitis, sepsis or fistula formation [4].

There are two physiological responses leading to detection of retained sponge. The first type is an exudative inflammatory reaction with abscess formation and usually leads to early detection and surgical removal. The second type is aseptic with a fibrotic reaction to the cotton material and the development of a mass [1].

We are reporting a case of mesenteric textilome on 31 years old female who underwent cesarean section due to placenta praevia with an underlying uterine fibroid. Patient was operated 3 weeks ago prior to this discovery. This case report has been reported in line with the SCARE 2020 criteria [5].

# 2. Case presentation

A 31-year-old patient, consulted, at the emergency room, for abdominal and pelvic pain (pelvic and right iliac fossa) 22 days after a cesarean section for placenta previa in December 2021.

The patient reported that the pain started 2 weeks after a cesarean section and was mainly localized on the right iliac fossa, without any associated gastrointestinal symptoms, consequently the apparition of fever and pain resistant to analgesics motivated the patient to consult the emergency room on night.

On physical examination, the patient was stable with a sicking look and a fever (38.1  $^\circ C$ ). The abdomen was not distended, but a palpable

E-mail address: jeannotb001@gmail.com (J.B. Munihire).

https://doi.org/10.1016/j.ijscr.2022.107439

Received 20 June 2022; Received in revised form 16 July 2022; Accepted 17 July 2022 Available online 21 July 2022

2210-2612/© 2022 The Authors. Published by Elsevier Ltd on behalf of IJS Publishing Group Ltd. This is an open access article under the CC BY-NC-ND license (http://creativecommons.org/licenses/by-nc-nd/4.0/).

<sup>\*</sup> Corresponding author at: Faculty of Medicine, Université Catholique la Sapientia de Goma, Democratic Republic of the Congo.

<sup>\*\*</sup> Corresponding author at: Faculty of Clinical Medicine and Dentistry, Department of Surgery, Kampala International University Western Campus, P.O. Box 70, Ishaka-Bushenyi, Uganda.

mass was found in the right iliac fossa with rebound tenderness. Otherwise, the rest of the examination was unremarkable.

The laboratory workup showed an inflammatory syndrome with a CRP at 24 mg/l with a hyperleukocytosis at  $14,000/\text{mm}^3$  PN at 79 %. The rest of the biological workup was normal.

The abdominopelvic ultrasound performed the same day reported an atypical heterogeneous calcified formation with multiple curvilinear echogenic stripes surrounded by a hypo echogenic zone suggesting a mesenteric dermoid cyst or an appendicular abcess.

There was any history of chronic disease, the patient was counselled for relaparotomy and investigations.

The patient denied any allergy to any anesthesia and consented for relaparotomy under general anesthesia. Intraoperatively a 7 cm gauze enveloped by the omentum at the level of the mesentery was discovered [Fig. 1]. The intestinal loops were normal and removal of the gauze was carried out without any incident [Fig. 2].

The patient received 1 g of ceftriaxone 30 min prior to the surgery while in post-operative period, twice daily for 7 days and pain was controlled by 75 mg of diclofenac suppository per rectal twice daily for three days. She reported being satisfied with the intervention done and on 10th days post-operative, she was reviewed and reported no complaint.

The postoperative period was uneventful.

#### 3. Discussion

Gossypiboma is a rare occurrence with a reported incidence of 1:1000–1:10,000 in intra-abdominal operations. Our case describes a mesenteric gossipiboma after cesarean section, which symptoms presented after three weeks.

The interval between the operation and presentation of gossypiboma depends on the anatomical location and pathological process. [1] Sponges may remain asymptomatic for a variable period depending on the size, site, and inflammatory response of body to it and may be detected incidentally. [6]

The possibility of a retain foreign body should be in the differential diagnosis of any postoperative condition where patient presents with pain, fever, or palpable mass. [4] Two different types of pathological foreign body reactions can occur: a fibrinous response creating adhesions and encapsulation or an exudative process leading to abscess formation. [7]

The most commonly affected site is the small intestine due to its relatively large surface area and thin walls that offer little resistance to invasion. [1]

In the abdominal cavity, the sponge may be covered by omentum and intestinal loops, which attempt to encapsulate it. The pressure and irritation exerted on the intestinal loops can lead to necrosis of the intestinal wall and the sponge erodes partially or entirely into the lumen of the intestine and this process can lead to an obstruction or a fistula.

Patients can develop symptoms including abdominal pain, nausea, vomiting, anorexia, and weight loss resulting from obstruction or malabsorption-like syndrome caused by multiple intestinal fistulas or intraluminal bacterial overgrowth [8,9].

Prevention is an important part of disease management. Risk factors for retained surgical materials include patients with high body mass index, long operations, inexperienced staff or unexpected change in the procedure [1]. Simple precautions such as staff education, performing the WHO (World Health Organization) checklist, tagging the sponges with markers or multiple perioperative counts of sponges and materials reduce the incidence of gossypiboma [10].

Laparotomy was used for the removal of the sponge in our case and traditionally, the open approach for the removal of the sponge was more accepted compared to the laparoscopic approach. This was due to the belief that intense foreign body reaction and dense adhesions around the sponge may make the laparoscopic approach difficult [9]. Open surgery is a common approach; however, depending on location, size of foreign

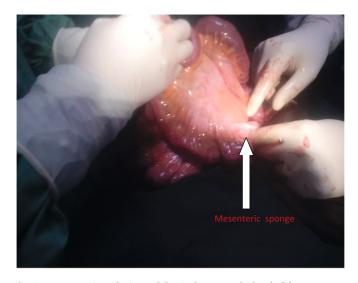

Fig. 1. Intraoperative: The intra-abdominal gauze at the level of the mesentery.

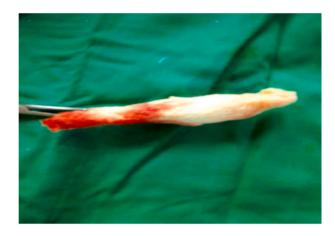

Fig. 2. The abdominal gauze on the surgical field after its removal from the abdominal cavity.

body and skill of the operator. Gossypiboma should be removed urgently to avoid further complications and legal ramifications [10].

### 4. Conclusion

Gossypibona is a frequent complication in abdominal surgery; however, precautions must be taken to avoid the retention of surgical sponge during surgical procedures because the consequences can endanger the patient's life if the diagnosis and treatment are not adapted in time.

Strict adherence to swab counts, and the avoidance of change of staff during procedures is important in decreasing the incidence. Minimally invasive accesses, simple precautions such as theater staff regular education, following the WHO checklist should be the way to reduce the incidence of gossypiboma.

#### Declaration of competing interest

The authors declare no conflicts of interest.

# Acknowledgements

The authors are grateful to Dr. Franck Katembo SIKAKULYA for his input during revision and proof reading of this manuscript.

# Sources of funding

There was no external funding sourced for this report.

#### Ethical approval

Not applicable.

#### Consent

Written informed consent was obtained from the patient for publication of this case report and accompanying images. A copy of the written consent is available for review by the Editor-in-Chief of this journal on request.

# Author contribution

JBM managed the patient and wrote the first draft. MVM, MNW helped in editing and reviewing the paper. All authors read and approved the final version to be published.

#### Research registration

Not applicable.

Guarantor

Jeannot Baanitse Munihire.

#### Provenance and peer review

Not commissioned, externally peer-reviewed.

## References

- [1] George Ryan, Michal Kawka, G. Janakan, Y. Vincent, Presentation and surgical management of a gossypiboma presenting with small bowel obstruction, <sb: contribution><sb:title>Clin. J.</sb:title></sb:contribution><sb:host><sb: issue><sb:series><sb:title>Gastroenterol.</sb:title></sb:series></sb:issue></ sb:host> 14 (2021) 1067–1070.
- V.C. Gibbs, F.D. Coakley, H.D. Reines, Preventable errors in the operating room: [2] retained foreign bodies after surgery, Curr. Probl. Surg. 44 (2007) 281-337, https://doi.org/10.1067/j.cpsurg.2007.03.002.
- [3] A.R. O'Connor, F.V. Coakley, M.V. Meng, S.C. Eberhardt, Imaging of retained surgical sponges in the abdomen and pelvis, AJR Am. J. Roentgenol. 180 (2) (2003 Feb) 481-489.
- [4] A.A. Gawande, D.M. Studdert, E.J. Orav, et al., Risk factors for retained instruments and sponges after surgery, N. Engl. J. Med. 348 (2003) 229-235.
- R.A. Agha, T. Franchi, C. Sohrabi, G. Mathew, for the SCARE Group, The SCARE [5] 2020 guideline: updating consensus Surgical CAse REport (SCARE) guidelines, Int. J. Surg. 84 (2020) 226–230.
- [6] Y. Zantvoord, R.M. van der Weiden, M.H. van Hooff, Transmural migration of retained surgical sponges: a systematic review, Obst. Gyn. Surv. 63 (2008) 465-471.
- [7] R.J. Cruz Jr., L.F. Poli de Figueiredo, L. Guerra, Intracolonic obstruction induced by a retained surgical sponge after trauma laparotomy, J. Trauma 55 (2003) 989–991.
- [8] Neeraj Saxena, Rohit Chauhan, Tayod Chaudhary, Gossypiboma successful
- retrieval through laparoscopy: a case report, Int.J.Surg. 84 (July 2021), 106109.
  [9] A. Sozutek, T. Karabuga, A.D. Bozdag, et al., Asymptomatic gossypiboma mimicking a liver mass, Turk. J. Surg. 26 (2010) 225–228.
- [10] K. Kato, K. Suzuki, S. Sai, T. Murase, J. Haruta, A case of paravesical foreign body granuloma due to surgical sponge retained for 40 years, Hinyokika Kiyo 46 (2000) 491–494.