

Research Article

Sonographic and Clinical Features of Upper Extremity Deep Venous Thrombosis in Critical Care Patients

Michael Blaivas,¹ Konstantinos Stefanidis,² Serafim Nanas,² John Poularas,³
Mitchell Wachtel,⁴ Rubin Cohen,⁵ and Dimitrios Karakitsos³

¹Department of Emergency Medicine, North Side Hospital Forsyth, Cumming, GA 30041, USA

²Radiology and 1st Critical Care Departments, Evangelismos University Hospital, 10676 Athens, Greece

³Intensive Care Unit, General State Hospital of Athens, 10676 Athens, Greece

⁴Department of Biostatistics, Texas Tech University, Lubbock, TX 79409, USA

⁵Division of Pulmonary and Critical Care Medicine, Hofstra North Shore-LIJ School of Medicine, The Long Island Jewish Medical Center, New York, NY 11549, USA

Correspondence should be addressed to Michael Blaivas, mike@blaivas.org

Received 23 February 2012; Accepted 5 March 2012

Academic Editor: Apostolos Papalois

Copyright © 2012 Michael Blaivas et al. This is an open access article distributed under the Creative Commons Attribution License, which permits unrestricted use, distribution, and reproduction in any medium, provided the original work is properly cited.

Background-Aim. Upper extremity deep vein thrombosis (UEDVT) is an increasingly recognized problem in the critically ill. We sought to identify the prevalence of and risk factors for UEDVT, and to characterize sonographically detected thrombi in the critical care setting. **Patients and Methods.** Three hundred and twenty patients receiving a subclavian or internal jugular central venous catheter (CVC) were included. When an UEDVT was detected, therapeutic anticoagulation was started. Additionally, a standardized ultrasound scan was performed to detect the extent of the thrombus. Images were interpreted offline by two independent readers. **Results.** Thirty-six (11.25%) patients had UEDVT and a complete scan was performed. One (2.7%) of these patients died, and 2 had pulmonary embolism (5.5%). Risk factors associated with UEDVT were presence of CVC [(odds ratio (OR) 2.716, $P = 0.007$)], malignancy (OR 1.483, $P = 0.036$), total parenteral nutrition (OR 1.399, $P = 0.035$), hypercoagulable state (OR 1.284, $P = 0.045$), and obesity (OR 1.191, $P = 0.049$). Eight thrombi were chronic, and 28 were acute. We describe a new sonographic sign which characterized acute thrombosis: a double hyperechoic line at the interface between the thrombus and the venous wall; but its clinical significance remains to be defined. **Conclusion.** Presence of CVC was a strong predictor for the development of UEDVT in a cohort of critical care patients; however, the rate of subsequent PE and related mortality was low.

1. Introduction

Upper extremity deep venous thrombosis (UEDVT) may be underdiagnosed as imaging of these vessels is not a routine part of pulmonary embolism (PE) investigation [1]. Moreover, PE is thought to occur at low rates (7 to 9%) in patients with UEDVT [1–3]. The clinical significance of UEDVT remains uncertain and much variability in reported treatment [4]. Nevertheless, current guidelines recommend that UEDVT should be treated similarly to lower extremity deep venous thrombosis [5]. In various series, 35 to 75% of patients who have upper extremity, neck, or torso central venous catheters (CVCs) develops thrombosis, with 75% being asymptomatic [6–10]. CVCs have been increasingly used

in the intensive care unit (ICU) hence there is rationale to further investigate UEDVT [11–15]. CVC-associated UEDVT may be related to the material the catheter is made of and its diameter [11–17]. Other commonly reported risk factors for development of UEDVT are malignancy and thrombophilia. Less frequently reported risk factors include an obstructing tumor, pregnancy, and estrogen use [1, 18–21]. However, it is difficult to find extensive data on the incidence and clinical characteristics of UEDVT in the ICU [9, 10, 12].

The situation is further complicated by the use of different imaging techniques to diagnose UEDVT such as radionuclide scanning, ultrasound, magnetic resonance imaging (MRI), computed tomography (CT), and contrast

venography. Venography remains the reference standard but cannot be used readily in the critically ill and has a small incidence of complications [10, 22]. Ultrasonography is considered the initial imaging test of choice as it can exclude deep venous thrombosis and identify proximal venous obstruction [1, 3, 8–11, 21, 23]. The advantages of this test include its noninvasiveness, portability, lack of ionizing radiation, and high sensitivity and specificity [23].

In this study, we aimed to clarify the clinical uncertainties and risk factors associated with the diagnosis and significance of UEDVT by retrospectively analyzing ultrasound data derived from a cohort of critical care patients. Moreover, we analyzed the sonographic features of detected thromboses in order to assess thrombus age.

2. Materials and Methods

We extracted data from the archives of previously registered trials, which were conducted by our team and concerned subclavian (SCV) and internal jugular vein (IJV) ultrasound-guided cannulation (ISRCTN-61258470) [24, 25]. The present study was approved by the General State Hospital of Athens ethical committee. Three hundred and twenty critical care patients, who were hospitalized in a multipurpose intensive care unit (ICU) from 2006 to 2012, and in whom complete sonographic records were available for retrieval, were enrolled. All patients were sedated and mechanically ventilated (Servo-I ventilator, Maquet Inc., Bridgewater, NJ, USA). All patients were routinely scanned before, during and after ultrasound-guided IJV and SCV cannulation by means of a portable HD11 XE ultrasound machine (Philips, Andover, MA, USA) equipped with a high-resolution 7.5–12 MHz transducer, as described in detail elsewhere [1, 2]. When an UEDVT was identified, a complete scanning protocol was initiated [23, 26]. In brief, the IJV was examined from the level of the mandible to the point at which it traveled under the clavicle. The junction of the SCV and IJV originating at the innominate vein is difficult to visualize, therefore Doppler was utilized to provide indirect information regarding the patency of the veins in this area. Next, the SCV was followed in the direction of the clavicle distally until it anatomically changed to the axillary vein, which in turn was followed in the direction of the upper arm where the brachial vein was identified. The latter was followed distally until the junction of the radial and ulnar veins, which in turn were followed until the region of the wrist. Thus, a complete assessment of the deep veins of the upper extremity and torso was completed. Ultrasound scanning included utilization of two-dimensional (2D) scanning with compression testing and Color-Doppler modes. Venous thromboses were identified according to American College of Radiology criteria [23].

All ultrasound data were stored in a computerized off-line system. Sonographic images were reviewed retrospectively by one independent radiologist and one intensivist trained in vascular ultrasound, both of whom were blinded to the subjects' clinical characteristics. When a visible intraluminal thrombus was identified, several of its characteristics were evaluated to determine its relative age. Sonographic

features suggesting chronic thrombosis were a contracted venous segment, thrombus adherence to the venous wall, hyperechoic and heterogeneous appearance of the clot, partial recanalization of the vessel, and presence of venous collaterals. Features suggestive of acute thrombosis were venous distention, a partially compressible or noncompressible lumen, hypoechoic, homogeneous appearance of clots, and presence of free floating thrombi [26–35]. UEDVT was characterized either as spontaneous if no intravascular catheters were related to the thrombus or as CVC associated [1, 8, 9, 21, 24]. The segmental location of thrombosis was analyzed according to the affected veins (IJV, SCV, innominate, axillary and brachial veins). All ultrasound images were analytically reviewed to investigate whether any other sonographic findings related to thrombosis age existed.

Clinical parameters included: patient age, diagnosis upon admission, days of hospitalization, CVC insertion location, type of CVC (triple lumen, double-lumen catheter used for hemodialysis), other indwelling vascular devices (i.e., pacemakers), administration of total parenteral nutrition (TPN), known anatomic vascular anomaly and hypercoagulable disorder, untreated coagulopathy, increased (≥ 35 kg/m²) body mass index (BMI), and known malignancy [1, 2, 8, 12, 14–21]. Use of prophylactic treatment with low molecular weight heparin (LMWH) and subsequent incidence of PE and ICU death was investigated [1–3]. Moreover, we analyzed the sonographic features of recorded thrombosis in an effort to assess the relative age of the thrombus.

3. Statistical Analysis

Continuous data were expressed as mean \pm standard deviation (SD). The student's *t*-test or Fisher's exact test was used as appropriate to compare group means for patient data. A two-sided *P* value of <0.05 was considered significant. Agreement between the two observers in the evaluation of sonographic data was evaluated by Cohen's weighted κ , with 2.5th and 97.5th percentiles of 5,000 bootstrap replicates estimated, using 95% confidence intervals [13]. Multivariate logistical regression in determining potential risk factors facilitating the development of UEDVT, as well as all other statistical analyses, was performed using the R2.10.1 statistical package (R Development Core Team, 2009. R: A language and environment for statistical computing. R Foundation for Statistical Computing, Vienna, Austria).

4. Results

Demographic and clinical characteristics of the total study population are presented in Table 1. Thirty-six cases of UEDVT were recorded out of 320 patients reviewed (11.25%). The vast majority of patients in this cohort were trauma victims. All patients had CVC inserted and received prophylactic treatment with LMWH (Table 1).

Clinical and sonographic characteristics of the 36 cases identified with UEDVT are shown in Table 2. UEDVT was most commonly observed in the SCV and IJV sites, while the number of veins involved was usually 1 to 3. The vast majority of UEDVTs recorded were CVC-associated

TABLE 1: Baseline characteristics of the study population.

Characteristics	Patients <i>n</i> = 320
Age (years)	51 ± 15.5
Gender (male/female ratio)	0.52 ± 0.4
APACHE II score	20.2 ± 3.1
Diagnosis upon admission	
Trauma	205 (64%)
Burn	12 (3.75%)
ARDS	26 (8.12%)
Sepsis	48 (15%)
Postsurgical complications	29 (9.13%)
Body mass index (kg/m ²)	27.2 ± 10.3
Anatomic vascular abnormality (%)	6 (1.87%)
Untreated coagulopathy (%)	0 (0%)
Prophylactic treatment with LMWH (%)	320 (100%)
Hypercoagulable state (%)	16 (5%)
Malignancy (%)	23 (7.18%)
Total number of UEDVT (%)	36 (11.25%)
Central venous catheters	177 (55.3%)
Other intravascular devices	16 (5%)
Days of hospitalization	59 ± 26

Abbreviations are: APACHE II: acute physiology and chronic health evaluation score; ARDS: acute respiratory distress syndrome; LMWH: low molecular weight heparin; UEDVT: upper extremity deep venous thrombosis.

thromboses (91.7%). Acute thromboses (77.8%) were more commonly observed compared to chronic ones (Table 2) (Figures 1 and 2). UEDVT was mainly symptomatic (55.6%) presenting with edema (20/20) and erythema (5/20) of the affected extremity; however, some asymptomatic cases were noted (Table 2). Other factors that also predisposed to thromboses such as obesity, TPN, and malignancy; these parameters are presented in Table 2. Six of the 9 thromboses associated with TPN were catheter associated. Eight cases of thrombophilia were recorded in patients with UEDVT, which were attributed to mutations of factor V and prothrombin gene (6 cases) and to protein C and S deficiency (2 cases), following laboratory investigation. Notably, only two cases of subsequent PE (5.5%) and one death were recorded in patients with UEDVT (Table 2). All critical care patients with UEDVT received full anticoagulation treatment (unfractionated or LMWH) with no side effects noted.

Table 3 presents the typical sonographic features of UEDVT as registered by the two independent observers. Clot adherence to the venous wall, partial recanalization of the lumen, and presence of venous collaterals was associated with chronic thrombosis; while free-floating thrombi with echolucent and homogeneous appearance, lack of compressibility and distended veins were observed in acute thrombosis (Figures 1 and 2). Notably, in 20 out of 28 cases of acute thrombosis a double hyperechoic line along the thrombus and wall interface was identified (Table 3, Figure 3). The overall agreement between the two observers who reviewed

TABLE 2: Characteristics of the 36 cases with upper extremity deep venous thrombosis (UEDVT).

Characteristics	Number (percent)
<i>Location of UEVT</i>	
Internal jugular vein	25
Subclavian vein	27
Innominate vein	9
Axillary vein	11
Brachial	6
<i>Number of venous segments involved</i>	
Single segment	14
Two segments	12
Three segments	10
Four segments	4
Five segments	2
<i>Clinical characteristics</i>	
Spontaneous thrombosis	3 (8.3%)
Catheter-associated thrombosis	33 (91.7%)*
Triple-lumen catheter	14 (38.8%)
Hemodialysis (double-lumen catheter)	19 (52.7%)
Malignancy	14 (38.8%)
Hypercoagulable state	8 (22.2%)
Total parenteral nutrition	9 (25%)
Body mass index ≥35 kg/m ²	8 (22.2%)
Asymptomatic thrombosis	16 (44.4%)
Symptomatic thrombosis	20 (55.6%)
Subsequent pulmonary embolism	2 (5.5%)
ICU deaths	1 (2.7%)
Therapeutic anticoagulation	36 (100%)
<i>General sonographic characteristics</i>	
Acute thrombosis	28 (77.8%)**
Chronic thrombosis	8 (22.2%)

*Catheter-associated versus spontaneous thrombosis and

**acute versus chronic thrombosis (both *P* < 0.01; Fisher's test).

the sonographic findings was significant ($\kappa = 0.88$, 95% confidence intervals by bootstrap analysis = 0.85–0.93, *P* < 0.02).

Multivariate logistic regression analysis (Table 4) identified that insertion of CVC (both triple lumen and double-lumen catheters for hemodialysis), administration of TPN; presence of malignancy, presence of thrombophilia as well as body mass index ≥35 kg/m² were all significantly correlated with the occurrence of UEDVT (all *P* < 0.05). Notably, insertion of CVC was the factor with the strongest effect upon the incidence of UEDVT (odds ratio = 2.716, 95% confidence intervals = 2.312–2.911; *P* = 0.007).

5. Discussion

A rate of 11.25% of UEDVT in patients being examined for CVC placement was detected in this study, consistent with previously published series [1, 2, 9, 20, 21, 36]. Ultrasound

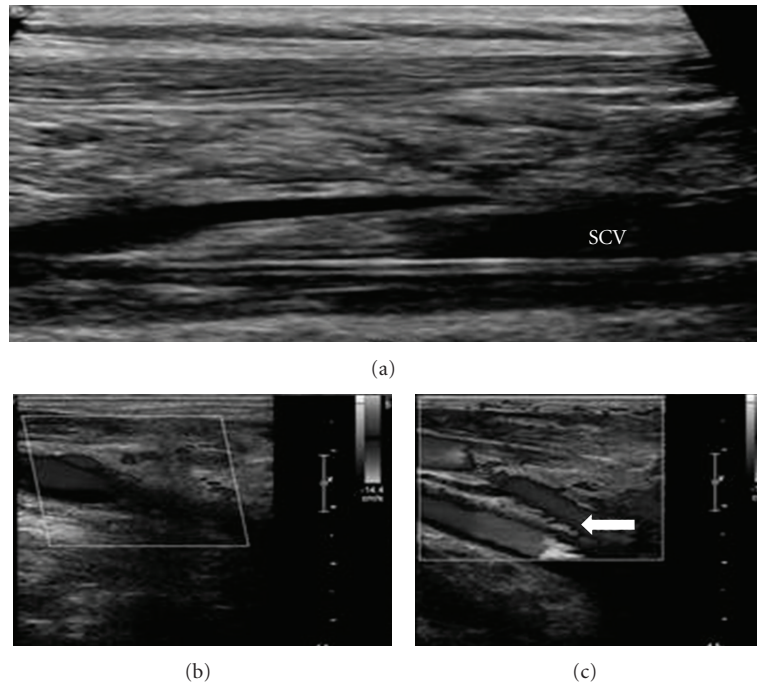

FIGURE 1: Left subclavian vein catheter-associated chronic thrombosis with partial recanalization (a); proximal right internal jugular vein (b) and ipsilateral subclavian vein (c) with associated collateral flow (arrow) in a patient with chronic spontaneous thrombosis. SCV: Subclavian Vein.

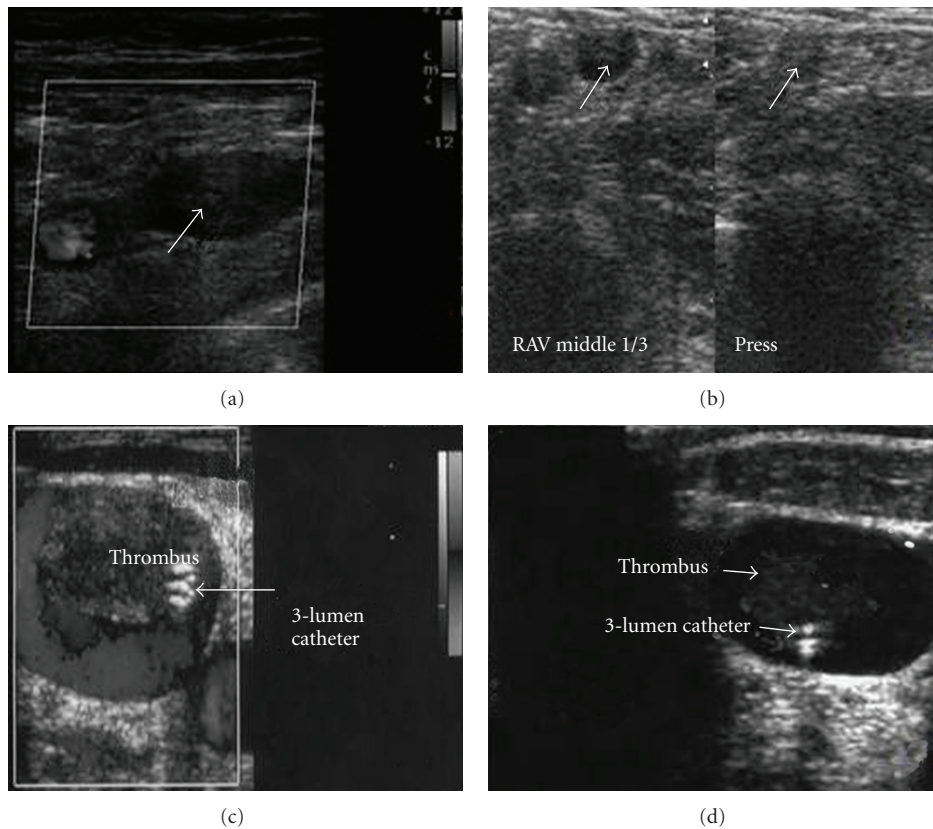

FIGURE 2: Incompressible proximal right and medial left axillary veins (arrows) in two cases of spontaneous acute thrombosis, respectively ((a), (b)); two cases of catheter-associated thrombosis of the right internal jugular vein with fresh clots obstructing almost totally the venous lumen (c); one of the three lumens of the catheter (in this case delivering total parenteral nutrition, (d)).

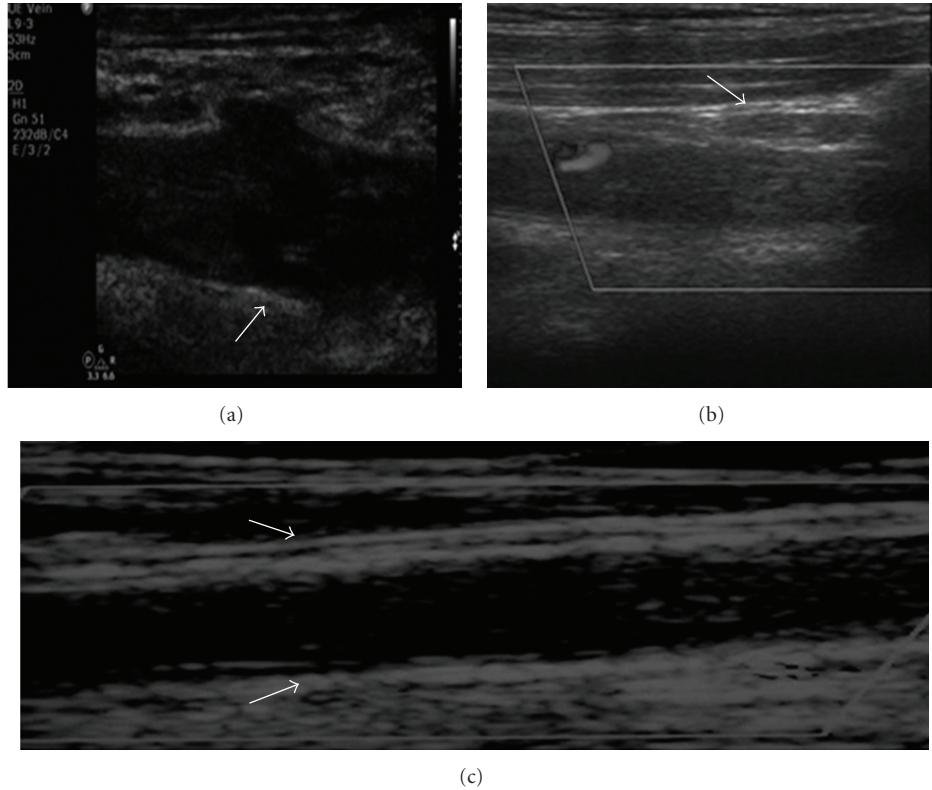

FIGURE 3: Double hyperechoic line along fresh thrombus/wall interface (arrows) in limited segments of the subclavian vein ((a), (b)) and in extended segments of the left brachial vein (panoramic view with zoom, (c)).

TABLE 3: Estimating the relative age of venous thrombus by ultrasound.

Characteristics	Number/total cases
<i>Chronic thrombosis (n = 8)</i>	
Contracted venous segment	6/8
Clot adherence	8/8
Free-floating thrombi	1/8
Hyperechoic thrombi	4/8
Homogeneous thrombi	1/8
Partial recanalization	7/8
Venous collaterals	7/8
<i>Acute thrombosis (n = 28)</i>	
Venous distention	22/28
Lumen partially and/or noncompressible	26/28
Hypoechoic thrombi	18/28
Homogeneous thrombi	22/28
Free-floating thrombi	20/28
Double hyperechoic line along the thrombus/wall interface	20/28

was able to diagnose UEDVT and a high agreement was registered between the two independent observers as previously suggested [8, 11, 22, 23, 26, 28–30, 32, 36]. The sensitivity of Doppler sonography in the diagnosis for UEDVT has been

reported to range from 78% to 100% and its specificity from 82% to 100% in various series [8–11, 22, 23, 32, 36]. Our results add to the prior literature on detection of UEDVT in ICU patients.

The subsequent rate of PE was on the low end of previously published data [1–4, 12, 20, 21, 36, 37]. The reasons for this are not entirely clear; however, we note that in this study, all patients with UEDVT were fully anticoagulated as per recommended guidelines [5]. Notably, in the study of Mustafa et al., all patients with symptomatic UEDVT received anticoagulant therapy and none developed PE [9]. However, despite guideline recommendations, prescribing full anticoagulation for UEDVT remains controversial [1–3].

The highest risk for UEDVT was having a CVC. Of note, these were all critically ill patients who were being examined for CVC insertion. Risk factors have been established for catheter-related DVT which include catheter material, diameter, and position of the catheter. Clinical and in vitro studies have demonstrated that both polyurethane and silicone catheters are associated with a lower rate of catheter-related DVT as compared with polyethylene or Teflon-coated catheters [16, 17]. In our study all CVCs were polyurethane.

The pathogenesis of thrombosis is multifactorial and ICU patients may have a higher incidence of risk factors than the general population. We confirmed previously published data which suggested that obesity, malignancy, a hypercoagulable state, and administration of TPN are potential risk factors for UEDVT [9, 12, 14, 15, 37, 38]. Obesity may

TABLE 4: Multivariate logistical regression correlating various parameters with the incidence of upper extremity deep venous thrombosis.

Effect	Odds ratio estimates		
	Point estimate	95% confidence limits	P
Central venous catheter	2.716	2.312–2.911	0.007
Triple lumen catheter	1.515	1.108–2.166	0.035
Hemodialysis (double-lumen) catheter	1.823	1.245–2.344	0.024
Malignancy	1.483	1.107–1.746	0.036
Total parenteral nutrition	1.399	1.066–1.699	0.042
Hypercoagulable state	1.284	1.108–1.382	0.045
Body mass index ≥ 35 kg/m ²	1.191	1.079–1.402	0.049

predispose to DVT via several mechanisms, including the physical effects of body fat inhibiting venous return as well as endocrine changes and changes in signaling molecules. Obesity is a proinflammatory, prothrombotic, and hypofibrinolytic state with increased concentrations of coagulation factors and plasminogen activator inhibitor-1 [39]. Out of the 9 patients who had thromboses associated with TPN, 6 were catheter associated. Infusion of TPN may be irritating to veins causing vascular injury and inflammation that is prothrombotic [40].

It is increasingly noted that venous thrombosis is associated with an inflammatory response which plays an essential role in both formation and resolution. This could explain why ICU patients are at higher risk of thrombosis. Thrombus generation is dependent on adhesion molecules such as the selectin family. These molecules are critical for recruitment and attachment of inflammatory cells and fibrin deposition within the thrombus. The mechanism of delivery of the components necessary for thrombus formation is via microparticles shed from the plasma membrane of various cells. Leukocytes and cytokines associated with inflammation are also essential to angiogenesis and fibrinolysis of thrombus resolution. Outlining the inflammatory mechanisms involved in the genesis and resolution response may lead to potential treatments for venous thromboembolism. Current anticoagulation therapies primarily that prevent thrombus propagation are associated with bleeding risk, and do not directly modulate the associated inflammation [41–46].

We also found that the most common location of UEDVT was in the IJV and SCV sites as observed by others [1, 2, 7, 9, 10, 12, 18, 20, 36, 37] and that UEDVT may involve several venous segments [1, 2, 9, 10, 12, 37]. Since femoral catheters were not placed in this study, our data do not challenge prior evidence that femoral CVCs have the highest thrombotic risk [47].

In addition to detecting thromboses, ultrasound facilitated the estimation of the relative age of clots in this cohort. Cases of acute thrombosis were more commonly observed than cases of chronic thrombosis. Clot adherence to the venous wall, partial recanalization of the lumen, and presence of venous collaterals were commonly observed in chronic thrombosis; while free-floating thrombi with echolucent and homogeneous appearance as well as noncompressible, distended veins were observed in acute thrombosis, respectively [26–30].

We also described a new sonographic sign in 2D images that was present in 20 out of 28 cases of acute thrombosis: a double hyperechoic line at the interface between the thrombus and the venous wall. Histology studies show that a smooth coat of fibrin lines the external surface of an acute thrombus [48]. The latter are three-dimensional networks of fibrin fibers stabilized by factor XIIIa. Fibrin fibers are long, thin fibers that easily bend rather than stretch; however, fibrin itself is very dense and stiff thus exhibiting high acoustic impedance [26–30]. We speculate that this double hyperechoic line might represent fibrin fibers coating acute clots. If confirmed in other studies, this finding may assist in determining thrombus age. Recently, Rubin et al. suggested that sonographic elasticity imaging, a technique measuring tissue hardness, can discriminate between acute and chronic thrombi [49, 50].

There were several limitations in this study. First, the study was performed retrospectively solely in patients receiving a CVC and may not be extrapolated to all critically ill patients. Second, ultrasound is an operator-dependent technique, and the amount of training required to become facile at upper extremity DVT examination is unknown. Third, there were a small number of cases of UEDVT, confirming previously reported studies. The small numbers precluded subgroup analyses. However, despite the small numbers we were able to find various parameters that were significantly related to thrombosis. Fourth, our cohort consisted of a high percentage of trauma patients which may affect the generalizability of our findings. Further prospective studies would be required to confirm that a strategy of universal anticoagulation is correct for all ICU patients with this problem.

6. Conclusions

The present study characterized the incidence of UEDVT in a mixed ICU population. We confirmed risk factors associated with UEDVT including presence of a CVC, BMI > 35, a hypercoagulable state, malignancy, and use of TPN. We have fully characterized the locations, extent, and ultrasound findings of UEDVTs in an ICU population. In this study, a clinical strategy of universal anticoagulation led to favorable outcomes. We also describe a new ultrasound finding of acute thrombosis: a double hyperechoic line at the interface between the thrombus and the venous wall. Further studies

are required to document the utility of this sign as well as the best methods to diagnose and treat UEDVT in ICU patients.

References

- [1] M. Monreal, E. Lafoz, J. Ruiz, R. Valls, and A. Alastrue, "Upper-extremity deep venous thrombosis and pulmonary embolism: a prospective study," *Chest*, vol. 99, no. 2, pp. 280–283, 1991.
- [2] D. M. Becker, J. T. Philbrick, and F. B. Walker IV, "Axillary and subclavian venous thrombosis: prognosis and treatment," *Archives of Internal Medicine*, vol. 151, no. 10, pp. 1934–1943, 1991.
- [3] J. A. Lee, B. K. Zierler, and R. E. Zierler, "The risk factors and clinical outcomes of upper extremity deep venous thrombosis," *Vascular and Endovascular Surgery*, vol. 46, no. 2, pp. 139–144, 2012.
- [4] I. H. Thomas and B. K. Zierler, "An integrative review of outcomes in patients with acute primary upper extremity deep venous thrombosis following no treatment or treatment with anticoagulation, thrombolysis, or surgical algorithms," *Vascular and Endovascular Surgery*, vol. 39, no. 2, pp. 163–174, 2005.
- [5] C. Kearon, S. Kahn, G. Agnelli et al., "Antithrombotic therapy for VTE disease: antithrombotic therapy and prevention of thrombosis, 9th ed: american college of chest physicians evidence-based clinical practice guidelines," *Chest*, vol. 141, pp. e351S–e418S, 2012.
- [6] F. Bonnet, J. F. Loriferne, J. P. Texier, M. Texier, A. Salvat, and N. Vasile, "Evaluation of Doppler examination for diagnosis of catheter-related deep vein thrombosis," *Intensive Care Medicine*, vol. 15, no. 4, pp. 238–240, 1989.
- [7] J. J. McDonough and W. A. Altemeier, "Subclavian venous thrombosis secondary to indwelling catheters," *Surgery, Gynecology & Obstetrics*, vol. 133, pp. 397–400, 1971.
- [8] A. Luciani, O. Clement, P. Halimi et al., "Catheter-related upper extremity deep venous thrombosis in cancer patients: a prospective study based on Doppler US," *Radiology*, vol. 220, no. 3, pp. 655–660, 2001.
- [9] S. Mustafa, P. D. Stein, K. C. Patel, T. R. Otten, R. Holmes, and A. Silbergleit, "Upper extremity deep venous thrombosis," *Chest*, vol. 123, no. 6, pp. 1953–1956, 2003.
- [10] H. J. Baarslag, E. J. R. van Beek, M. M. W. Koopman, and J. A. Reekers, "Prospective study of color duplex ultrasonography compared with contrast venography in patients suspected of having deep venous thrombosis of the upper extremities," *Annals of Internal Medicine*, vol. 136, no. 12, pp. 865–872, 2002.
- [11] K. Kroger, C. Schelo, C. Gocke, and G. Rudofsky, "Colour Doppler sonographic diagnosis of upper limb venous thromboses," *Clinical Science*, vol. 94, no. 6, pp. 657–661, 1998.
- [12] J. F. Timsit, J. C. Farkas, J. M. Boyer et al., "Central vein catheter-related thrombosis in intensive care patients: incidence, risks factors, and relationship with catheter-related sepsis," *Chest*, vol. 114, no. 1, pp. 207–213, 1998.
- [13] W. D. Haire, R. P. Lieberman, J. Edney et al., "Hickman catheter-induced thoracic vein thrombosis. Frequency and long-term sequelae in patients receiving high-dose chemotherapy and marrow transplantation," *Cancer*, vol. 66, no. 5, pp. 900–908, 1990.
- [14] J. A. Ryan Jr., R. M. Abel, W. M. Abbott et al., "Catheter complications in total parenteral nutrition. A prospective study of 200 consecutive patients," *The New England Journal of Medicine*, vol. 290, no. 14, pp. 757–761, 1974.
- [15] C. M. Dollery, I. D. Sullivan, O. Bauraind, C. Bull, and P. J. Milla, "Thrombosis and embolism in long-term central venous access for parenteral nutrition," *The Lancet*, vol. 344, no. 8929, pp. 1043–1045, 1994.
- [16] M. Borow and J. G. Crowley, "Evaluation of central venous catheter thrombogenicity," *Acta Anaesthesiologica Scandinavica*, vol. 29, supplement s81, pp. 59–64, 1985.
- [17] M. Boswald, S. Lugauer, T. Bechert, J. Greil, A. Regenfus, and J. P. Guggenbichler, "Thrombogenicity testing of central venous catheters *in vitro*," *Infection*, vol. 27, supplement 1, pp. S30–S33, 1999.
- [18] E. Bernardi, A. Piccioli, A. Marchiori, B. Girolami, and P. Prandoni, "Upper extremity deep vein thrombosis: risk factors, diagnosis, and management," *Seminars in Vascular Medicine*, vol. 1, no. 1, pp. 105–110, 2001.
- [19] H. Baarslag, M. Koopman, B. A. Hutten et al., "Long-term follow-up of patients with suspected deep vein thrombosis of the upper extremity: survival, risk factors and post-thrombotic syndrome," *European Journal of Internal Medicine*, vol. 15, no. 8, pp. 503–507, 2004.
- [20] M. Ellis, Y. Manor, and M. Witz, "Risk factors and management of patients with upper limb deep vein thrombosis," *Chest*, vol. 117, no. 1, pp. 43–46, 2000.
- [21] P. Prandoni, P. Polistena, E. Bernardi et al., "Upper-extremity deep vein thrombosis: risk factors, diagnosis, and complications," *Archives of Internal Medicine*, vol. 157, no. 1, pp. 57–62, 1997.
- [22] G. M. Baxter, W. Kincaid, R. F. Jeffrey, G. M. Millar, C. Porteous, and P. Morley, "Comparison of colour Doppler ultrasound with venography in the diagnosis of axillary and subclavian vein thrombosis," *British Journal of Radiology*, vol. 64, no. 765, pp. 777–781, 1991.
- [23] E. K. Yucel, J. D. Oldan, F. J. Rybicki et al., *Expert Panel on Vascular Imaging. ACR Appropriateness Criteria in Suspected Upper-Extremity Deep Vein Thrombosis*, American College of Radiology, Reston, Va, USA, 2008.
- [24] M. Fragou, A. Gravvanis, V. Dimitriou et al., "Real-time ultrasound-guided subclavian vein cannulation versus the landmark method in critical care patients: a prospective randomized study," *Critical Care Medicine*, vol. 39, no. 7, pp. 1607–1612, 2011.
- [25] D. Karakitsos, N. Labropoulos, E. De Groot et al., "Real-time ultrasound-guided catheterisation of the internal jugular vein: a prospective comparison with the landmark technique in critical care patients," *Critical Care*, vol. 10, no. 6, article R162, 2006.
- [26] J. Lohr, "Upper extremity venous imaging with duplex scanning," in *Vascular Diagnosis*, E. Bernstein, Ed., Mosby-Year Book, 4th edition, 1993.
- [27] R. White, J. McGahan, M. Daschbach, and R. P. Hartling, "Diagnosis of deep-vein thrombosis using duplex ultrasound," *Annals of Internal Medicine*, vol. 111, no. 4, pp. 297–304, 1989.
- [28] J. J. Cranley, "Diagnosis of deep venous thrombosis," in *Recent Advances in Noninvasive Diagnostic Techniques in Vascular Disease*, E. F. Bernstein, Ed., Mosby, St Louis, Mo, USA, 1990.
- [29] L. D. Flannagan, E. D. Sullivan, and J. J. Cranley, "Venous imaging of the extremities using real-time B-mode ultrasound," in *Surgery of the Veins*, E. Bernstein and J. S. T. Yao, Eds., Grune & Stratton, Orlando, Fla, USA, 1984.
- [30] W. S. Karkow, B. A. Ruoff, and J. J. Cranley, "B-mode venous imaging," in *Practical Noninvasive Vascular Diagnosis*, R. F. Kempeziński and J. S. T. Yao, Eds., Mosby, Chicago, Ill, USA, 1987.

- [31] T. M. Kerr, J. J. Cranley, J. R. Johnson et al., "Analysis of 1084 consecutive lower extremities involved with acute venous thrombosis diagnosed by duplex scanning," *Surgery*, vol. 108, no. 3, pp. 520–527, 1990.
- [32] T. M. Kerr, K. S. Lutter, D. M. Moeller et al., "Upper extremity venous thrombosis diagnosed by duplex scanning," *American Journal of Surgery*, vol. 160, no. 2, pp. 202–206, 1990.
- [33] L. A. Killewich, R. F. Macko, K. Cox et al., "Regression of proximal deep venous thrombosis is associated with fibrinolytic enhancement," *Journal of Vascular Surgery*, vol. 26, no. 5, pp. 861–868, 1997.
- [34] M. H. Meissner, "Propagation, rethrombosis and new thrombus formation after acute deep venous thrombosis," *Journal of Vascular Surgery*, vol. 22, no. 5, pp. 558–567, 1995.
- [35] P. Prandoni, A. W. A. Lensing, A. Cogo et al., "The long-term clinical course of acute deep venous thrombosis," *Annals of Internal Medicine*, vol. 125, no. 1, pp. 1–7, 1996.
- [36] H. V. Joffe, N. Kucher, V. F. Tapson, and S. Z. Goldhaber, "Upper-extremity deep vein thrombosis: a prospective registry of 592 patients," *Circulation*, vol. 110, no. 12, pp. 1605–1611, 2004.
- [37] M. M. Levy, C. Bach, R. Fisher-Snowden, and J. D. Pfeifer, "Upper extremity deep venous thrombosis: reassessing the risk for subsequent pulmonary embolism," *Annals of Vascular Surgery*, vol. 25, no. 4, pp. 442–447, 2011.
- [38] N. Isma, P. J. Svensson, A. Gottsäter, and B. Lindblad, "Upper extremity deep venous thrombosis in the population-based Malmö thrombophilia study (MATS). Epidemiology, risk factors, recurrence risk, and mortality," *Thrombosis Research*, vol. 125, no. 6, pp. e335–e338, 2010.
- [39] M. A. Allman-Farinelli, "Obesity and venous thrombosis: a review," *Seminars in Thrombosis and Hemostasis*, vol. 37, pp. 903–907, 2011.
- [40] F. Newall, C. Barnes, H. Savoia, J. Campbell, and P. Monagle, "Warfarin therapy in children who require long-term total parenteral nutrition," *Pediatrics*, vol. 112, no. 5, p. e386, 2003.
- [41] K. Ley, "The role of selectins in inflammation and disease," *Trends in Molecular Medicine*, vol. 9, no. 6, pp. 263–268, 2003.
- [42] J. Polgar, J. Matuskova, and D. D. Wagner, "The P-selectin, tissue factor, coagulation triad," *Journal of Thrombosis and Haemostasis*, vol. 3, no. 8, pp. 1590–1596, 2005.
- [43] R. P. McEver, "Adhesive interactions of leukocytes, platelets, and the vessel wall during hemostasis and inflammation," *Thrombosis and Haemostasis*, vol. 86, no. 3, pp. 746–756, 2001.
- [44] D. D. Myers Jr., D. Farris, A. Hawley et al., "Selectins influence thrombosis in a mouse model of experimental deep venous thrombosis," *Journal of Surgical Research*, vol. 108, no. 2, pp. 212–221, 2002.
- [45] D. D. Myers Jr., J. E. Rectenwald, P. W. Bedard et al., "Decreased venous thrombosis with an oral inhibitor of P selectin," *Journal of Vascular Surgery*, vol. 42, no. 2, pp. 329–336, 2005.
- [46] D. D. Myers Jr., A. E. Hawley, D. M. Farris et al., "P-selectin and leukocyte microparticles are associated with venous thrombogenesis," *Journal of Vascular Surgery*, vol. 38, no. 5, pp. 1075–1089, 2003.
- [47] J. Merrer, B. De Jonghe, F. Golliot et al., "Complications of femoral and subclavian venous catheterization in critically III patients: a randomized controlled trial," *Journal of the American Medical Association*, vol. 286, no. 6, pp. 700–707, 2001.
- [48] J. P. Collet, H. Shuman, R. E. Ledger, S. Lee, and J. W. Weisel, "The elasticity of an individual fibrin fiber in a clot," *Proceedings of the National Academy of Sciences of the United States of America*, vol. 102, no. 26, pp. 9133–9137, 2005.
- [49] J. M. Rubin, H. Xie, K. Kim et al., "Sonographic elasticity imaging of acute and chronic deep venous thrombosis in humans," *Journal of Ultrasound in Medicine*, vol. 25, no. 9, pp. 1179–1186, 2006.
- [50] J. M. Rubin, S. R. Aglyamov, T. W. Wakefield, M. O'Donnell, and S. Y. Emelianov, "Clinical application of sonographic elasticity imaging for aging of deep venous thrombosis: preliminary findings," *Journal of Ultrasound in Medicine*, vol. 22, no. 5, pp. 443–448, 2003.