

Head and voice tremor improving with immunotherapy in an anti-NF155 positive CIDP patient

Cèlia Painous¹ (b), M^a Ángeles López-Pérez², Isabel Illa^{1,3} & Luis Querol^{1,3} (b)

¹Neuromuscular Diseases Unit, Department of Neurology, Hospital de la Santa Creu i Sant Pau, Universitat Autònoma de Barcelona, Barcelona, Spain ²Department of Neurology, Hospital San Pedro, Logroño, Spain

³Centro para la Investigación Biomédica en Red en Enfermedades Raras, CIBERER (Centre for Biomedical Network Research on Rare Diseases), Madrid, Spain

Correspondence

Luis Querol, Neuromuscular Diseases Unit, Department of Neurology, Hospital de la Santa Creu i Sant Pau, Avda Sant Antoni Maria Claret, 167, 08025 Barcelona, Spain. Tel: +34 935565986; Fax: +34 935565602; E-mail: Iquerol@santpau.cat

Funding Information

This report was funded by the PI16/000627 grant of the Fondo de Investigaciones Sanitarias – Instituto de Salud Carlos III (fondos FEDER) and the "Paranodal autoimmunity in CIDP: diagnostic and therapeutic value" project of the GBS-CIDP Foundation International.

Received: 29 December 2017; Accepted: 10 January 2018

Annals of Clinical and Translational Neurology 2018; 5(4): 499–501

doi: 10.1002/acn3.539

Introduction

Chronic inflammatory demyelinating polyradiculoneuropathy (CIDP) is an autoimmune neuropathy displaying a heterogeneous clinical spectrum.¹ Recent description of pathogenic antibodies against neural cell-adhesion molecules, such as contactin-1^{2,3} and neurofascin,^{4,5} has allowed the description of specific clinical phenotypes within the CIDP spectrum.⁶ CIDP associated with NF155 antibodies (anti-NF155+) constitutes a specific CIDP subset with predominantly distal weakness, high incidence of low-frequency and high-amplitude postural and intentional limb tremor, poor response to intravenous immunoglobulin (IVIg),⁴ good response to B-cell depleting therapies⁷ and association to the human leukocyte antigen (HLA) class II allele DRB1*15.⁸ Although tremor is a frequent finding in inflammatory neuropathies,⁹ head

Abstract

Chronic inflammatory demyelinating polyradiculoneuropathy with NF155 antibodies (anti-NF155+) constitutes a specific chronic inflammatory demyelinating polyradiculoneuropathy subset with a high incidence of limb's tremor and poor response to conventional therapies. We report a patient with chronic inflammatory demyelinating polyradiculoneuropathy anti-NF155+ with a severe tremor involving limbs, head and voice that responded very well to rituximab. This response correlated with a sharp decrease in the anti-NF155 titers. This case is the first report associating head and voice tremor to chronic inflammatory demyelinating polyradiculoneuropathy, reinforces the hypothesis of the cerebellar origin of this tremor and provides indirect evidence that the antibodies may be the cause of the tremor in these patients.

and voice tremor have never been described in CIDP patients. We report a patient with an anti-NF155+ CIDP that presented head, voice and limb tremor that improved with immunotherapy.

A 64-year-old man with unremarkable medical history, presented at the age of 61 with progressive distal paresthesia and gait ataxia which notably worsened during the first month. Action tremor involving voice, head and limbs appeared 2 months after first symptoms developed. Cephalic tremor was changing in direction (yes-yes and no-no tremor) and limb's tremor, more severe in the upper limbs, showed low-frequency (4 Hz) and high-amplitude and determined significant disability in his daily activities. Intentional tremor and dysmetria were prominent, despite normal proprioception in the upper limbs, and did not worsen in the finger to nose test with eyes closed. Proprioceptive sensation in lower extremities was severely impaired. Muscle strength was almost normal in upper limbs (5/5 proximal, 4+/5 distal) and moderately weak in legs (4/5 proximal, 3/5 distal). The neurological examination also showed areflexia in legs, hyporeflexia in upper limbs, and a severe truncal and gait ataxia. The EMG showed features of acquired demyelination (Tables 1 and 2) fulfilling CIDP diagnostic criteria¹⁰ and his cerebrospinal fluid demonstrated albumin-cytologic dissociation (1 cell/mm³–135 mg/dL proteins titer). HLA class II testing revealed the DRB1*15:01/DRB1*01:02 alleles. Brain magnetic resonance imaging was normal. A first course of IVIg was ineffective. The weakness, ataxia and tremor worsened significantly, and the patient eventually become wheelchair bound. He received six plasmapheresis cycles that were also ineffective and oral corticosteroids (1 mg/Kg) were started with mild improvement. During corticosteroid tapering the patient developed a severe relapse and was referred to our center.

Five plasma exchange cycles followed by rituximab $(375 \text{ mg/m}^2, 6 \text{ doses})$ were added to the corticosteroids.

 Table 1. Electrophysiological study, 9 months after the onset of CIDP.

Motor conduction study										
Nerve	Distal Motor Latency, ms		Amplitude, mV		Conduction velocity, m/sec					
	Values	Normal values	Values	Normal values	Values	Normal values				
Median, right/left	6.4/7.1	<3.9	7.8/7	>6	27.4/27.2	>50				
Ulnar right/left	5.3/5.9	<3.3	7.5/6	>5	21.7/24	>48				
Peroneal, right/left	16.4/18.8	<5	1.2/0.1	>2	15/14	>42				

Motor conduction study.

500

Sensory conduction study								
	Amplitude, μ V	Normal values	Conduction velocity, m/sec	Normal values				
Nerve								
Median, right/left	NR/NR	>16	NA/NA	>44				
Ulnar, right/left	NR/NR	>15	NA/NA	>42				
Radial, right/left	NR/NR	>14	NA/NA	>51				
Superficial peroneal, right	NR/NR	>6	NA/NA	>39				

Sensory conduction study. NR, No response; NA not applicable.

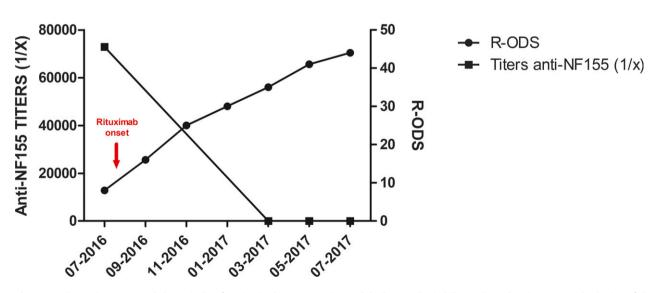

Figure 1. The patient improved dramatically after rituximab treatment in Rasch-built Overall Disability Scale and anti-NF155 antibody titers fell from 1/72,900 to become undetectable.

3 months later the weakness, ataxia and tremor, including the head and voice tremor, started to improve greatly. Six months later the patient was able to walk unaided. Voice tremor improved substantially, and limb and cephalic tremor resolved (Video S1). The anti-NF155 antibody titers fell from 1/72,900 pre-rituximab to become undetectable (Fig. 1).

Neuropathic tremor (NT) involving limbs is a wellknown accompanying feature of peripheral neuropathies⁹ but, to the best of our knowledge, this is the first report of a CIDP patient presenting with treatment-responsive head and voice tremor.

Tremor in patients with inflammatory neuropathies was traditionally considered of peripheral origin. However, the disproportion of the tremor and the ataxia to the degree of joint position sensation involvement and the presence of head and voice tremor in our patient, as it happens in essential tremor, suggest cerebellar involvement in these patients. The involvement of cerebellum in neuropathic tremor was proposed in a study in which patients with inflammatory neuropathy with and without tremor differed in their performance on diverse cerebellar tests.¹¹ This study also showed a lack of correlation between the development of tremor and the severity of the neuropathy. To further support this hypothesis, selective knockout of the 155 isoform of neurofascin in mice causes degenerative changes in Purkinje neurons, leading to prominent tremor and ataxia.¹² Finally, we showed in the original description of the association of NF155 antibodies to tremor in CIDP that sera of four anti-NF155+ CIDP patients react intensely with the neuropil of rat brain, with a pattern of immunostaining of hippocampus and cerebellum that was identical in all cases,⁴ suggesting that NF155 in the central nervous system may also be targetted in these patients.

In conclusion, this first description of an anti-NF155+ CIDP patient with treatment-responsive head, voice and limb postural and action tremor provides additional evidence on the likely involvement of cerebellum in anti-NF155+ CIDP pathogenesis.

Conflicts of Interest

LQ has provided expert testimony for Grifols and CSL Behring and received research funds from Novartis Spain and Grifols (Spin Award). II provided expert testimony and received speaking fees and travel grants from Pfizer. All other authors do not have any conflicts to declare.

References

1. Mathey EK, Park SB, Hughes RAC, et al. Chronic inflammatory demyelinating polyradiculoneuropathy: from

pathology to phenotype. J Neurol Neurosurg Psychiatry 2015;89:1–13.

- 2. Querol L, Nogales-Gadea G, Rojas-Garcia R, et al. Antibodies to contactin-1 in chronic inflammatory demyelinating polyneuropathy. Ann Neurol 2013;73:370–380.
- 3. Manso C, Querol L, Mekaouche M, et al. Contactin-1 IgG4 antibodies cause paranode dismantling and conduction defects. Brain 2016;139(Pt 6):1700–1712.
- 4. Querol L, Nogales-Gadea G, Rojas-Garcia R, et al. Neurofascin IgG4 antibodies in CIDP associate with disabling tremor and poor response to IVIg. Neurology 2014;82:879–886.
- Delmont E, Manso C, Querol L, et al. Autoantibodies to nodal isoforms of neurofascin in chronic inflammatory demyelinating polyneuropathy. Brain 2017;140:1851–1858 in press.
- Querol L, Devaux J, Rojas-Garcia R, et al. Autoantibodies in chronic inflammatory neuropathies: diagnostic and therapeutic implications. Nat Rev Neurol 2017;13:533–547.
- 7. Querol L, Rojas-Garcia R, Diaz-Manera J, et al. Rituximab in treatment-resistant CIDP with antibodies against paranodal proteins. Neurol Neuroimmunol Neuroinflamm 2015;2:e149.
- Martinez-Martinez L, Lleixà MC, Boera-Carnicero G, Cortese A, Devaux J, Siles A, Rajabally Y, et al. Anti-NF155 chronic inflammatory demyelinating polyradiculoneuropathy strongly associates to HLA-DRB15. J Neuroinflammation. 2017;14:224.
- Saifee TA, Schwingenschuh P, Reilly MM, et al. Tremor in inflammatory neuropathies. J Neurol Neurosurg Psychiatry. 2012;84:1–6.
- 10. Joint Task Force of the EFNS and the PNS. European Federation of Neurological Societies/Peripheral Nerve Society Guideline on management of paraproteinemic demyelinating neuropathies. Report of a Joint Task Force of the European Federation of Neurological Societies and the Peripheral Nerve Society. J Peripher Nerv Syst. 2010;15:185–195.
- Schwingenschuh P, Saifee T, Katschnig-Winter P, et al. Cerebellar learning distinguishes inflammatory neuropathy with and without tremor. Neurology 2013;80(20):1867–1873.
- Pillai AM, Thaxton C, Pribisko AL, et al. Spatiotemporal ablation of myelinating glia-specific neurofascin (Nfasc NF155) in mice reveals gradual loss of paranodal axoglial junctions and concomitant disorganization of axonal domains. J Neurosci Res 2009;87:1773–1793.

Supporting Information

Additional Supporting Information may be found online in the supporting information tab for this article:

Video S1. The video summarizes main findings in the neurological exam of the patient before and after ritux-imab treatment.