



Normosmic idiopathic hypogonadotropic hypogonadism due to a novel *GNRH1* variant in two siblings

Satyanarayana V Sagi¹, Hareesh Joshi¹, Emily Whiles¹, Mondy Hikmat¹, Vijith R Puthi², Jane MacDougall³, Sarah L Spiden⁴, Gavin Fuller⁴, Soo-Mi Park⁵ and Samson O Oyibo¹

¹Department of Diabetes and Endocrinology, Peterborough City Hospital, Peterborough, UK, ²Department of Paediatrics, Peterborough City Hospital, Peterborough, UK, ³Department of Reproductive Medicine, Cambridge University Hospitals NHS Foundation Trust, Cambridge, UK, ⁴East Midlands and East of England NHS Genomic Laboratory Hub, Cambridge University Hospital NHS Foundation Trust, Cambridge Biomedical Campus, Cambridge, UK, and ⁵Department of Clinical Genetics Service, Cambridge University Hospital NHS Foundation Trust, Cambridge, UK

Correspondence
should be addressed
to S Oyibo
Email
samoyibo@yahoo.co.uk

Summary

Hypogonadotropic hypogonadism is characterised by insufficient secretion of pituitary gonadotropins resulting in delayed puberty, anovulation and azoospermia. When hypogonadotropic hypogonadism occurs in the absence of structural or functional lesions of the hypothalamic or pituitary gland, the hypogonadism is defined as idiopathic hypogonadotropic hypogonadism (IHH). This is a rare genetic disorder caused by a defect in the secretion of gonadotropin releasing hormone (GHRH) by the hypothalamus or a defect in the action of GHRH on the pituitary gland. Up to 50% of IHH cases have identifiable pathogenic variants in the currently known genes. Pathogenic variants in the *GHRHR* gene encoding the GHRH receptor are a relatively common cause of normosmic IHH, but reports of pathogenic variants in *GNRH1* encoding GHRH are exceedingly rare. We present a case of two siblings born to consanguineous parents who were found to have normosmic idiopathic hypogonadotropic hypogonadism due to homozygosity of a novel loss-of function variant in *GNRH1*. Case 1 is a male who presented at the age of 17 years with delayed puberty and under-virilised genitalia. Case 2 is a female who presented at the age of 16 years with delayed puberty and primary amenorrhoea.

Learning points:

- IHH is a genetically heterogeneous disorder which can be caused by pathogenic variants affecting proteins involved in the pulsatile gonadotropin-releasing hormone release, action, or both.
- Currently known genetic defects account for up to 50% of all IHH cases.
- *GNRH1* pathogenic variants are a rare cause of normosmic IHH.
- IHH is associated with a wide spectrum of clinical manifestations.
- IHH can be challenging to diagnose, particularly when attempting to differentiate it from constitutional delay of puberty.
- Early diagnosis and gonadotrophin therapy can prevent negative physical sequelae and mitigate psychological distress with the restoration of puberty and fertility in affected individuals.



Background

Hypogonadotropic hypogonadism is characterised by low levels of testosterone or oestradiol in the presence of impaired or defective secretion of luteinizing (LH) and follicle stimulating hormone (FSH) from the pituitary gland. In the absence of any anatomical or functional lesions of the pituitary or hypothalamic gland, the hypogonadotropic hypogonadism is referred to as idiopathic hypogonadotropic hypogonadism (IHH).

The defect in the synthesis and secretion of pituitary hormones is intricately linked to the release and action of gonadotropin releasing hormone (GNRH) from the hypothalamus. GNRH is the central regulator in reproductive function and sexual development. The secretion of GNRH is pulsatile in nature, being suppressed in childhood and activated with progression into and through puberty. The key factors responsible for successful pulse-generator activation of sexual development are the frequency and amplitude of the GNRH pulses. The failure to activate pulsatile secretion leads to hypogonadotropic hypogonadism (1). The clinical manifestations can range from incomplete or failure to go through puberty, cryptorchidism, micropenis, and infertility in males to primary amenorrhoea, failure to go through puberty, growth retardation, and infertility in females. Osteoporosis can result from untreated hypogonadism, and bimanual synkinesis (mirror movements) has also been reported in some individuals. Syndromic IHH, such as those caused by pathogenic variants in the *FGFR1* gene, can be associated with dysmorphic and other clinical features such as hypodontia, cleft lip and palate, and digital anomalies such as syndactyly and ectrodactyly are other clinical manifestations.

Idiopathic hypogonadotropic hypogonadism with normal sense of smell (normosmic IHH) or with hyposmia or anosmia (Kallman syndrome) is a complex and rare disorder characterised by insufficient GNRH neuronal action on an otherwise normal hypothalamo-pituitary-gonadal axis. This could be due to defective development or migration of GNRH neurones, impaired secretion of GNRH from neurons, disrupted interaction between the GNRH ligand and its receptor, or impaired secretion of LH and FSH (2, 3). To date, pathogenic variants in around 50 genes have been reported to cause IHH which account for up to 50% of IHH cases, suggesting that further genes remain to be discovered (4). IHH has an incidence of 1–10 in 100,000 live births with a variable mode of inheritance and five-fold male predominance (2).

Kallman syndrome is genetically heterogeneous: the *ANOS1* gene has been implicated in 10–20% of cases.

Normosomic IHH is also genetically heterogeneous, of which pathogenic variants in *GNRHR* and *TACR3* are the most frequent cause (in two-thirds of variants detected) (4). We report a rare case of normosmic IHH in two siblings from a consanguineous family caused by homozygosity for a novel frameshift likely pathogenic variant in the *GNRH1* gene.

Case presentation

Case 1

Medical history and demographics

A 17-year-old male presented with a history of delayed puberty. He was born to healthy second-cousin parents of Pakistani origin from a family with multiple consanguineous relationships. Two paternal aunts were said to be infertile. He did not report any headache or visual disturbances. His sense of smell was intact. He was born 3 months prematurely by caesarean section. The patient had normal development and growth with no learning difficulties. He was not allergic to any medications. On examination, he was found to be overweight with a weight of 86.4 kg (BMI of 27.3) and height of 178 cm (50th percentile). Mid-parental target height (based on maternal height of 162 cm and paternal height of 185 cm) was 172–189 cm. His right testis was small and his left testis was not palpable. He had hypoplastic scrotum, micro-penis, and bilateral gynaecomastia.

Investigation

The results of the baseline blood tests with normal reference levels are shown in Table 1. Results demonstrated low testosterone and oestradiol levels with inappropriately low gonadotrophin levels consistent with hypogonadotropic hypogonadism. Gonadotropin releasing hormone stimulation test illustrated low testosterone levels and no elevation of basal gonadotropins levels. Ultrasound of the testes revealed small avascular testes (right testis measuring 11.2 mm x 6.5 mm x 10.8 mm; left testis measuring 13.2 mm x 5.7 mm x 6.8 mm). The corresponding testicular volumes were 0.56 mL and 0.36 mL, respectively. An MRI pituitary contrast scan showed a pituitary gland of normal size and appearance. A bone density scan revealed a low for age value in the lumbar spine (z-score of -2.5 s.d., 0.766 g/cm²) and neck of femur (z-score of -1.7 s.d., 0.795 g/cm²). Subsequent chromosomal analysis revealed 46 XY karyotype.

Next Generation Sequencing (NGS) of the coding region (± 5 bp) of the following genes (reference sequences) using the Illumina TruSight One sequencing panel was

Table 1 Baseline blood results for both patients with laboratory reference ranges.

Endocrine test	Reference range	Case 1 (M)	Case 2 (F)
Testosterone, nmol/L	10–38 nmol/L	0.3	–
Oestradiol, pmol/L	100–750 pmol/L	–	<37
Prolactin, mU/L	<500 mU/L	144	217
LH, U/L (basal)	1–9 U/L	<1	<1
FSH, U/L (basal)	1–14 U/L	<1	<1
Stimulated LH, mU/L*			
20 min	M: 13–58; F: 15–42	<1	<1
60 min	M: 11–48; F: 12–35	<1	<1
Stimulated FSH, mU/L*			
20 min	M: 1–7; F: 1–11	<1	<1
60 min	M: 1–5; F: 1–25	1	1
Free thyroxine, pmol/L	12–22 pmol/L	13.1	13.5
TSH, mU/L	0.3–4.2 mU/L	2.42	1.30
Sodium, mmol/L	133–146 mmol/L	140	140
Potassium, mmol/L	3.5–5.3 mmol/L	4.1	4.3
Haemoglobin, g/L	M: 130–180; F: 115–165	146	132
Haematocrit	M: 0.400–0.530; F: 0.360–0.460	0.424	0.387

*After an i.v. injection of gonadotrophin-releasing hormone (Gonadorelin 100 µg) as part of the GnRH stimulation test
F, female; FSH, follicle stimulating hormone; LH, luteinizing hormone; M, male; TSH, thyroid stimulating hormone.

arranged: *CHD7* (NM_017780.3); *FGF8* (NM_033163.3); *FGFR1* (NM_001174067.1); *GNRH1* (NM_000825.3); *GNRHR* (NM_000406.2); *KAL1* (NM_000216.2); *KISS1* (NM_002256.3); *KISS1R* (NM_032551.4); *PROK2* (NM_001126128.1); *PROKR2* (NM_144773.2); *TAC3* (NM_013251.3); and *TACR3* (NM_001059.2). Additionally, 97.73% of the target sequence within this panel was sequenced to a depth of 20 fold or more, with analytical sensitivity of 98.3%–100% (95% CI). An apparent homozygous likely pathogenic variant in the *GNRH1*

gene was detected and confirmed *via* Sanger sequencing: (NM_000825.3 (GNRH1-v001):c.119_122dupGAGA p.(Asp37GlufsTer8)). This is demonstrated in Fig. 1.

This *GNRH1* variant is considered extremely rare as it is absent from known disease database (ClinVar and Human Gene Mutation Database (HGMD)) and the population frequency database (Genome Aggregation Database (GnomAD)). The c.119_122dup *GNRH1* variant leads to the insertion of a GAGA tetra-nucleotide, which alters the reading frame of the protein and leads to a premature STOP codon in the *GNRH1* gene. This is predicted to cause loss of normal protein function either through protein truncation or nonsense-mediated mRNA decay. Other small deletions and insertions, which are similarly predicted to shift the reading frame and result in a premature STOP codon, have been reported as pathogenic in association with hypogonadotropic hypogonadism.

Subsequently, the parents of these siblings were tested for the familial likely pathogenic c.119_122dup *GNRH1* variant and each shown to be heterozygous. This confirms bi-parental inheritance of the likely pathogenic c.119_122dup p.(Asp41GlufsTer8) *GNRH1* variant in the affected siblings and is consistent with a diagnosis of autosomal recessive IHH in this family.

Treatment

The patient was started on an i.m. injection of testosterone (Sustanon 50 mg) once every 4 weeks with a gradual increase in dose. He was also started on calcium and vitamin D supplements and advised to maintain a healthy lifestyle with regular exercise.

Outcome and Follow-up

The patient's testosterone levels improved with hormone replacement therapy. He has shown progression with sexual development and is being regularly followed up in the Endocrine clinic. The patient has received counselling concerning infertility.

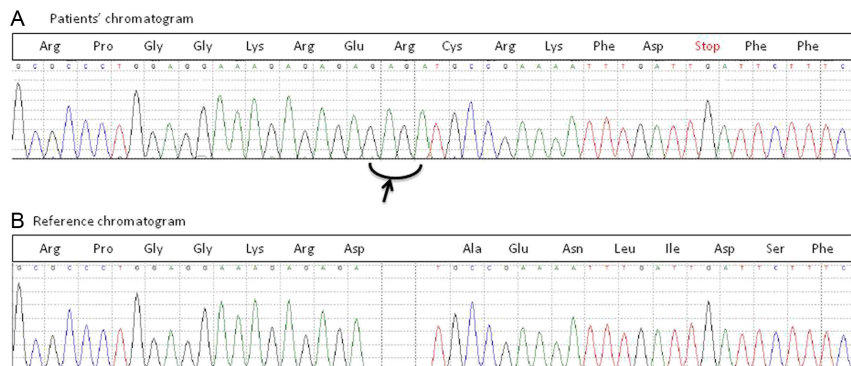

Figure 1

Chromatogram of the Sanger sequencing. (A) Patients' chromatogram showing the duplicated tetra-nucleotide base (arrow) and glutamate (Glu) replacing the wild-type aspartate (Asp) at position 37 and the STOP 8 amino acids downstream. (B) Normal reference chromatogram.



Case 2

Medical history and demographics

A 16-year-old female (sibling to case 1) presented with a history of delayed puberty and primary amenorrhoea. She had no headaches or visual disturbance. She was born at term by normal vaginal delivery. She had a cleft palate at birth which was repaired with no adverse effect on speech and feeding. On examination, she had a weight of 53.5 kg (BMI of 20.9) and height of 160 cm (30th percentile). Mid-parental target height was 159–176 cm. She had hyperpigmented linear rashes over her arms and chest (thought to be a lichenoid reaction). She had chest adiposity, but breast buds were difficult to palpate. Her axillary hair was Tanner stage 1 and pubic hair Tanner stage 2. She reported a normal sense of smell.

Investigation

The results of the baseline blood tests with normal reference levels are shown in Table 1. Results demonstrated low estradiol levels with inappropriately low gonadotropin levels consistent with hypogonadotropic hypogonadism. Gonadotropin releasing hormone stimulation test produced no elevation of basal gonadotropins. Ultrasound of the pelvis demonstrated a small infantile uterus measuring 3.5 cm x 1.2 cm x 1.9 cm; both ovaries were not demonstrated due to bowel shadowing, and endometrial lining was not visible. An MRI pituitary contrast scan showed a pituitary gland of normal size and appearance. A bone density scan revealed levels in the lower end of the normal range for age in the lumbar spine (z-score of -1.2 s.d., 0.842 g/cm²) and neck of femur (z-score of -1.5 s.d., 0.70 g/cm²). Subsequent chromosomal analysis revealed a 46 XX karyotype. She was tested for the familial *GNRH1* variant detected in her brother and was confirmed as being homozygous for the same variant (NM_000825.3 (*GNRH1*-v001):c.119_122dupGAGA p.(Asp37Glu/Ter8)).

Treatment

The patient was started on a pubertal induction regimen with ethinyl estradiol 2 µg daily. The dose was increased by 2 µg every six months. She progressed through puberty well and had break-through vaginal bleeding on a dose of 12 µg daily. At this stage, her treatment was changed to the combined oral contraceptive pill (Loestrin 20) to induce regular withdrawal bleeding.

Outcome and follow-up

The patient had progression in terms of puberty (breast: stage 2–3, pubic hair: stage 2–3, axillary hair: stage 1).

She was counselled about fertility and is being regularly followed up in the Gynaecological Endocrine clinic.

Discussion

Idiopathic hypogonadotropic hypogonadism (IHH) is a complex genetic disorder that is characterised by genetic heterogeneity, variable expression, penetrance, and modes of inheritance. Classically, IHH has been categorized into two distinct clinical entities: Kallmann syndrome and normosmic IHH. IHH can also be syndromic. More recently, it has been noted that the IHH phenotype is variable, partially due to oligo-genic mode of inheritance and gene–environment interactions (1, 2).

The *GNRH1* (OMIM number 614841) gene is located on the short arm of chromosome 8 at position 21.2. It encodes a preproprotein (progonadoliberin-1, pro-GNRH1), which after proteolytic splicing releases the active decapeptide GNRH1 and the GNRH-associated peptide. The decapeptide GNRH1 triggers the release of luteinizing hormone and follicle stimulating hormone from the pituitary gland. The *GNRH1* gene is expressed in a select population of hypothalamic neurones and a defect results in hypogonadotropic hypogonadism.

Pathogenic variants have been reported in many different genes in patients with IHH, but those in one of the most obvious candidate gene, *GNRH1*, have rarely been reported. In a study involving 310 patients with normosmic idiopathic hypogonadotropic hypogonadism (normosmic IHH), five patients were identified with rare bi-allelic variants in *GNRH1* consisting of missense, nonsense, and frameshift variants (5). In another cohort of 130 unrelated patients with IHH, a novel homozygous splice site variant was detected in *GNRH1* in a single case (6). Another case of normosmic IHH due to a single nucleotide insertion resulting in a frameshift variant in the *GNRH1* gene was identified in a brother and sister of non-consanguineous parents of Romanian origin (7). The clinical consequence of these inactivating variants in the *GNRH1* gene is an absence of the intact GNRH1 protein and resultant failure to stimulate gonadotropin release from the pituitary gland.

The diagnosis of IHH and differentiating it from constitutional delay of puberty can be very challenging. A timely diagnosis and treatment to induce puberty can be beneficial for sexual, bone, and metabolic health and might help minimize some of the psychological effects of this rare condition (8). If patients wish to conceive, ovulation or spermatogenesis can be induced using gonadotropins.



We report two siblings with non-syndromic IHH born of a consanguineous union who were found to be homozygous for a novel likely pathogenic frameshift variant in the *GNRH1* gene resulting in low gonadotropin levels. Parental testing has confirmed bi-parental inheritance. It is uncertain whether the cleft palate in the female patient is related to IHH, as cleft palate in itself is a relatively common congenital anomaly (affecting 1 in 2500 births) and is not a reported feature in previous cases of *GNRH1*-related IHH. The autosomal recessive inheritance confirms a recurrence risk of one in four for each future pregnancy for the parents, who are still of reproductive age, and an increased risk to any future consanguineous relationships within the family.

In conclusion, we have presented a case of normosmic IHH in two siblings from a consanguineous family due to a novel frameshift variant in the *GNRH1* gene. We hope that this case report not only adds to the existing literature but also contributes to gaining insight into a complex genetic condition.

Declaration of interest

The authors declare that there is no conflict of interest that could be perceived as prejudicing the impartiality of the research reported.

Funding

This research did not receive any specific grant from any funding agency in the public, commercial, or not-for-profit sector.

Patient consent

Written informed consent for publication of their clinical details and/or clinical images was obtained from both patients.

Author contribution statement and acknowledgements

S V Sagi, E whites, H Joshi, M Hikmat, V R Puthi, S M Park, J MacDougall, S Spiden, G Fuller, and S O Oyibo were all involved in the writing of this case report and critically revised the final manuscript for submission.

This case was presented in abstract form at the Society for Endocrinology BES 2019 meeting. V R Puthi and S V Sagi identified these cases. S M Park undertook genetic testing in case 1 and the parents after the diagnosis was established in case 2, and J MacDougall manages case 2, and all were the named physicians for the patients.

References

- 1 Beate K, Joseph N, Nicolas de R & Wolfram K Genetics of isolated hypogonadotropic hypogonadism: role of GnRH receptor and other genes. *International Journal of Endocrinology* 2012 **2012** 147893. (<https://doi.org/10.1155/2012/147893>)
- 2 Bonomi M, Libri DV, Guizzardi F, Guarducci E, Maiolo E, Pignatti E, Asci R, Persani L & Idiopathic Central Hypogonadism Study Group of the Italian Societies of Endocrinology and Pediatric Endocrinology and Diabetes New understandings of the genetic basis of isolated idiopathic central hypogonadism. *Asian Journal of Andrology* 2012 **14** 49–56. (<https://doi.org/10.1038/aja.2011.68>)
- 3 Chelaghma N, Rajkanna J, Trotman J, Fuller G, Elsey T, Park SM & Oyibo SO Normosmic idiopathic hypogonadotropic hypogonadism due to a rare KISS1R gene mutation. *Endocrinology, Diabetes and Metabolism Case Reports* 2018 **2018** 18-0028. (<https://doi.org/10.1530/EDM-18-0028>)
- 4 Topaloglu AK Update on the genetics of idiopathic hypogonadotropic hypogonadism. *Journal of Clinical Research in Pediatric Endocrinology* 2017 **9** 113–122. (<https://doi.org/10.4274/jcrpe.2017.S010>)
- 5 Chan YM, de Guillebon A, Lang-Muritano M, Plummer L, Cerrato F, Tsiaras S, Gaspert A, Lavoie HB, Wu CH, Crowley WF, *et al.* *GNRH1* mutations in patients with idiopathic hypogonadotropic hypogonadism. *PNAS* 2009 **106** 11703–11708. (<https://doi.org/10.1073/pnas.0903449106>)
- 6 Amato LGL, Montenegro LR, Lerario AM, Jorge AAL, Guerra Junior G, Schnoll C, Renck AC, Trarbach EB, Costa EMF, Mendonca BB, *et al.* New genetic findings in a large cohort of congenital hypogonadotropic hypogonadism. *European Journal of Endocrinology* 2019 **181** 103–119. (<https://doi.org/10.1530/EJE-18-0764>)
- 7 Bouligand J, Ghervan C, Tello JA, Brailly-Tabard S, Salenave S, Chanson P, Lombes M, Millar RP, Guiochon-Mantel A & Young J Isolated familial hypogonadotropic hypogonadism and a *GNRH1* mutation. *New England Journal of Medicine* 2009 **360** 2742–2748. (<https://doi.org/10.1056/NEJMoa0900136>)
- 8 Boehm U, Bouloux PM, Dattani MT, de Roux N, Dodé C, Dunkel L, Dwyer AA, Giacobini P, Hardelin JP, Juul A, *et al.* Expert consensus document: European Consensus Statement on congenital hypogonadotropic hypogonadism – pathogenesis, diagnosis and treatment. *Nature Reviews: Endocrinology* 2015 **11** 547–564. (<https://doi.org/10.1038/nrendo.2015.112>)

Received in final form 5 February 2020

Accepted 14 February 2020