

Recurrent corneal ulceration in presence of synthetic microfibrils

A Barsam¹
N Patel¹
H Laganowski²
HD Perry³

¹Moorfields Eye Hospital, London, UK;
²Department of Ophthalmology,
Queen Mary's Hospital, Sidcup,
Kent, UK; ³Ophthalmic Consultants
of Long Island, Nassau University,
Long Island, NY, USA

Abstract: Recurrence of microbial keratitis in the presence of protozoal infection is very rare and infrequently reported unless predisposing factors are present. The association of recurrent microbial keratitis and synthetic microfibrils has never previously been reported to our knowledge. This single interventional case study describes the clinical course and treatment of a contact lens wearer who was treated for *Acanthamoeba* keratitis with superinfection from bacterial organisms in the presence of synthetic microfibrils. The presence of synthetic fibrils on a corneal ulcer base may act as a nidus for pathological organisms and interfere with normal corneal healing. This may result in infection recurrence and the growth of resistant opportunistic organisms.

Keywords: *Acanthamoeba*, microbial keratitis, cornea ulcer, contact lens infection, synthetic microfibrils

Case report

A 72-year-old man presented with a two-week history of a red painful right eye. He was a soft contact lens wearer and wore his lenses for one month at a time, taking them out at the end of each day and disposing of the lenses at the end of the month. He had no past ocular, medical, or drug history of note. On examination his right visual acuity was 6/60. He had an inflamed eye with a central corneal epithelial defect 3.0 mm × 3.5 mm in size, with surrounding superficial and midstromal infiltration. The left eye was normal, with aided vision of 6/6. A corneal scrape of the right eye was performed for Gram staining and cultures were obtained on blood, chocolate, and Sabouraud's agar, as well as non-nutrient agar overlaid with *Escherichia coli*. The Gram stain showed white blood cells only, and no organisms.

He was started on empirical antimicrobial treatment with topical ofloxacin hourly by day and night. *Acanthamoeba* was isolated from the non-nutrient plate after 72 hours. There was no growth of any other organisms, and the topical ofloxacin was discontinued. His treatment was switched to topical, ie, hourly polyhexamethylene biguanide 0.02%, hourly propamidine isethionate 0.1% (Brolene[®]), prednisolone 0.5% four times daily, and atropine 1% three times daily. Over the following three months, his treatment was slowly tapered to topical, ie, polyhexamethylene biguanide four times daily, Brolene four times daily, and prednisolone 0.1% twice daily as his clinical picture improved.

At three months after initial diagnosis he complained of the right eye being red and sore again for several days. On examination he had an infiltrate in the center of a previously healing epithelial defect. A corneal scrape was sent for Gram staining and

Correspondence: A Barsam
Moorfields Eye Hospital, London, UK
Tel +1 207 253 3411
Fax +1 207 253 3412
Email abarsam@hotmail.com

cultures were obtained. The Gram stain showed Gram-positive cocci in chains and he was empirically commenced on topical penicillin hourly, which was added to his prophylactic treatment for *Acanthamoeba*. After 48 hours, the blood agar grew *Streptococcus viridans* which was shown to be sensitive to penicillin. There was no growth on other culture media. Topical penicillin was tapered down to twice daily as his condition improved over the following month.

Four months after initial diagnosis, he again complained of a red painful right eye for one week. On examination he had an inferior corneal abscess and an intense anterior chamber reaction. Fine debris and hairs were noted in the base of the abscess and were removed by scraping (Figure 1). Culture revealed growth of *Pseudomonas* species. The penicillin drops were stopped and he was treated with topical ofloxacin initially hourly and then tapered off over one month. Five months after initial diagnosis he complained of a one-day history of a painful right eye. Fine strands were noted on the surface of a central corneal abscess and were removed during the corneal scrape. These fibrils were present at follow-up despite removal (Figure 2). Microbiology revealed growth of *Stenotrophomonas* species. He was treated with topical ofloxacin and gentamicin, to which the organism was found to be sensitive. The organism was resistant to ciprofloxacin, chloramphenicol, penicillin, cefuroxime, and fusidic acid. As he improved, fine fibrils were again seen in the healing cornea and were removed and sent for microscopy. This confirmed that the fibrils were synthetic and were not observed in previous/present cultures, and presumed to be derived from tissues which the patient was constantly using to wipe his eye. The patient was advised not to use tissues to wipe his eyes. The cornea continued to heal and topical treatment for *Acanthamoeba* (including steroids and ofloxacin) were continued and tailed off over a further three months.

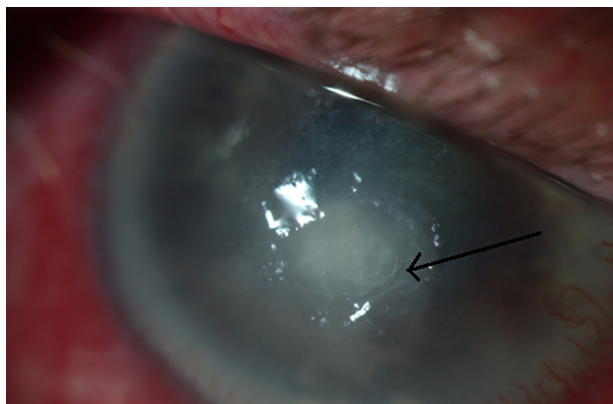

Figure 1 Photograph showing active ulceration and presence of fibrils on ulcer base (indicated by arrow head).

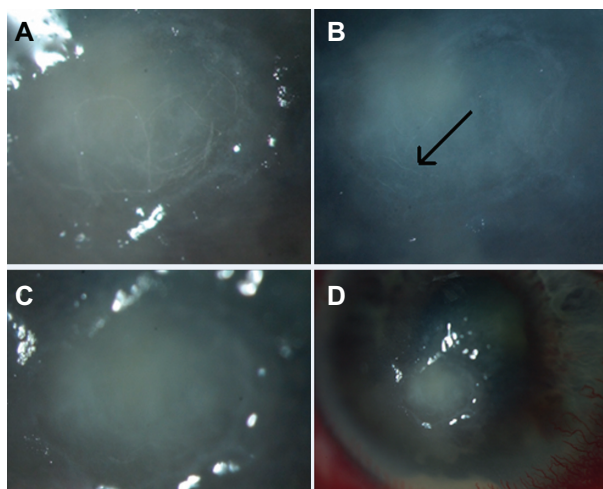

Figure 2 (A) Magnified view of fibrils at the ulcer base at four months. (B) which were absent after immediate removal. (C) shows presence of fibrils (indicated by arrow head) the following week. (D) shows resolution of hypopyon with infiltration and injection of the globe in absence of fibrils.

In all episodes of infection, antibiotic sensitivities were determined using disc diffusion susceptibility testing. In all episodes of reinfection, scraping for *Acanthamoeba* was performed to exclude reactivation of the initial infection. One year following presentation, the right vision had improved to 6/18. The eye was quiet, with a residual corneal scar (Figure 3). There have not been any further corneal problems.

Discussion

This patient had *Acanthamoeba* keratitis secondary to contact lens wear and then developed three episodes of bacterial keratitis. Microbial keratitis results from the interaction of a broad spectrum of pathogens and a diverse range of host responses. Recurrence is rare in the absence of predisposing factors, such as contact lens wear, ocular surface and corneal



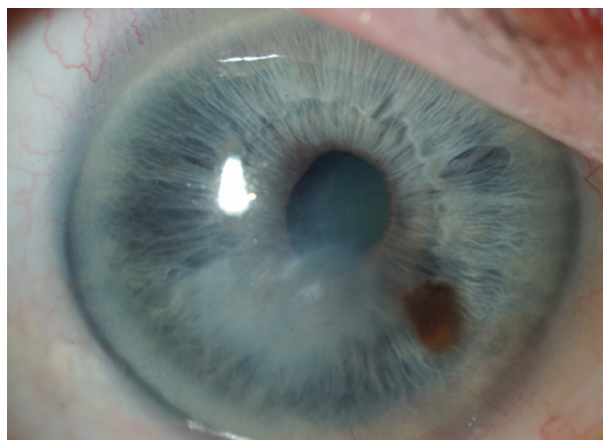

Figure 3 Complete resolution with a central corneal scar one year later.

disease, corneal anesthesia, exposure, trauma, or previous corneal surgery.¹ When suspected, corneal scraping is mandatory in order to provide material for a microbiological diagnosis, debride necrotic tissue, and enhance antibiotic penetration. Corneal biopsy may be necessary in some cases of recurrence. The initial bacterial infection in this patient presumably was facilitated by the underlying *Acanthamoeba* keratitis and the use of corticosteroids.^{2,3} The presence of synthetic fibrils on the ulcer base presumably contributed to the infection recurrences by acting as a nidus for organisms and by interfering with corneal healing. It is noteworthy that the cornea finally healed with no further infections once the patient was instructed not to wipe his eye with a paper tissue.

Unfortunately it was not possible to obtain cultures directly from the tissue fibrils to confirm their direct association with the infective organisms. The first two bacterial infections were due to virulent organisms, such as pseudomonas and streptococcus. The culture of *Stenotrophomonas maltophilia* from the third corneal abscess was feasible because this is an opportunistic organism and infections typically occur in patients with compromised ocular surface and trauma.^{4,5} It has been reported previously in patients following penetrating keratoplasty.^{3,6,7} This is the first case report of *Acanthamoeba* keratitis occurring in a contact lens wearer with preceding protozoal and bacterial keratitis.

The characteristically resistant antibiogram of *S. maltophilia* may limit the therapeutic options. Fortunately in this patient treatment was adequately achieved with ofloxacin and fortified gentamicin.⁸

Disclosure

The authors report no conflicts of interest in this work.

References

1. Bennett HG, Hay J, Kirkness CM, et al. Antimicrobial management of presumed microbial keratitis: guidelines for treatment of central and peripheral ulcers. *Br J Ophthalmol*. 1998;82(2):137–145.
2. Davis RM, Schroeder RP, Rowsey JJ, et al. Acanthamoeba keratitis and infectious crystalline keratopathy. *Arch Ophthalmol*. 1987;105(11):1524–1527.
3. Loffler KU, Witschel H. Whitish crystalloid corneal deposits. Infectious crystalline keratopathy in amoebic keratitis. *Ophthalmologie*. 1998;95(8):576–577. German.
4. Ramos-Esteban JC, Jeng BH. Posttraumatic *Stenotrophomonas maltophilia* infectious scleritis. *Cornea*. 2008;27(2):232–235.
5. Schaumann R, Stein K, Eckhardt C, et al. Infections caused by *Stenotrophomonas maltophilia* – a prospective study. *Infection*. 2001;29(4):205–208.
6. Fernandes M, Gangopadhyay N, Sharma S. *Stenotrophomonas maltophilia* keratitis after penetrating keratoplasty. *Eye*. 2005;19(8):921–923.
7. Chen YF, Chung PC, Hsiao CH. *Stenotrophomonas maltophilia* keratitis and scleritis. *Chang Gung Med J*. 2005;28(3):142–150.
8. Penland RL, Wilhelmus KR. *Stenotrophomonas maltophilia* ocular infections. *Arch Ophthalmol*. 1996;114(4):433–436.

Clinical Ophthalmology

Publish your work in this journal

Clinical Ophthalmology is an international, peer-reviewed journal covering all subspecialties within ophthalmology. Key topics include: Optometry; Visual science; Pharmacology and drug therapy in eye diseases; Basic Sciences; Primary and Secondary eye care; Patient Safety and Quality of Care Improvements. This journal is indexed on

Submit your manuscript here: <http://www.dovepress.com/clinical-ophthalmology-journal>

Dovepress

PubMed Central and CAS, and is the official journal of The Society of Clinical Ophthalmology (SCO). The manuscript management system is completely online and includes a very quick and fair peer-review system, which is all easy to use. Visit <http://www.dovepress.com/testimonials.php> to read real quotes from published authors.