



RESEARCH

Open Access

Expression and role of fibroblast activation protein-alpha in microinvasive breast carcinoma

Xing Hua^{1,2}, Lina Yu^{3,4*}, Xiaoxiao Huang^{1,2}, Zexiao Liao^{1,2} and Qi Xian^{1,2}

Abstract

Background: Diagnosis of ductal carcinoma in situ (DCIS) in breast cancer cases is challenging for pathologist due to a variety of in situ patterns and artefacts, which could be misinterpreted as stromal invasion. Microinvasion is detected by the presence of cytologically malignant cells outside the confines of the basement membrane and myoepithelium. When malignant cells invade the stroma, there is tissue remodeling induced by perturbed stromal-epithelial interactions. Carcinoma-associated fibroblasts (CAFs) are main cells in the microenvironment of the remodeled tumor-host interface. They are characterized by the expression of the specific fibroblast activation protein-alpha (FAP- α), and differ from that of normal fibroblasts exhibiting an immunophenotype of CD34. We hypothesized that staining for FAP- α may be helpful in determining whether DCIS has microinvasion.

Methods: 349 excised breast specimens were immunostained for smooth muscle actin SMA, CD34, FAP- α , and Calponin. Study material was divided into 5 groups: group 1: normal mammary tissues of healthy women after plastic surgery; group 2: usual ductal hyperplasia (UDH); group 3: DCIS without microinvasion on H & E stain; group 4: DCIS with microinvasion on H & E stain (DCIS-MI), and group 5: invasive ductal carcinoma (IDC). A comparative evaluation of the four immunostains was conducted.

Results: Our results demonstrated that using FAP- α and Calponin adjunctively improved the sensitivity of pathological diagnosis of DCIS-MI by 11.29%, whereas the adjunctive use of FAP- α and Calponin improved the sensitivity of pathological diagnosis of DCIS by 13.6%.

Conclusions: This study provides the first evidence that immunostaining with FAP- α and Calponin can serve as a novel marker for pathologically diagnosing whether DCIS has microinvasion.

Keywords: fibroblast activation protein-alpha, microinvasion breast carcinoma, diagnosis

Background

With widespread use of mammographic screening, many cases of breast cancer are now detected at an early stage. This has led to an increased incidence of not only in situ but also microinvasive carcinoma. Today, ductal carcinoma in situ (DCIS) accounts for 25% to 30% of breast cancer cases that are detected in the population-screening programs [1,2]. In contrast, DCIS with microinvasion (DCIS-MI) is an uncommon pathologic entity that represents < 1% of breast cancers [2,3].

In the histological examination of DCIS-MI, the main objective is to identify invasive focus or foci, because the

therapy for patients with pure in situ carcinoma differs from that of patients with in situ carcinoma associated with microinvasive breast cancer [4]. Microinvasion is detected with the presence of cytologically malignant cells outside the confines of the basement membrane and myoepithelium [5]. Histological evaluation of minuscule foci of microinvasion is often difficult for the pathologist, because a variety of in situ patterns and artefacts could be misinterpreted as stromal invasion [6-9]. However, during the carcinogenesis of DCIS-MI, there is tissue remodeling induced by the perturbed stromal-epithelial interactions. Stromal fibroblasts in the microenvironment of the remodeled tumor-host interface are known as carcinoma-associated fibroblasts (CAFs) [9]. They are the main cells in the stroma and are characterized by the expression of the specific fibroblast activation protein-alpha (FAP- α),

* Correspondence: nana1800@sohu.com

³Department of Pathology, College of Basic Medicine, Southern Medical University, 510515 Guangzhou, China

Full list of author information is available at the end of the article

thereby differing from that of normal fibroblasts that exhibit a CD34 immunophenotype [10,11].

The purpose of this study is to screen the expression of FAP- α around minuscule foci of microinvasion and investigate its functional role in the immunohistochemical diagnosis of DCIS-MI.

Methods

We used the surgical oncology breast cancer database to retrospectively evaluate 349 patients who had undergone mastectomy between March 1994 and March 2010. Archival material was obtained from the files of the Department of Pathology and Medical Records Room, the Forth Affiliated Hospital of Jinan University, Guangzhou, China. All specimens were formalin-fixed and paraffin-embedded. All the available slides were reviewed blindly by five pathologists simultaneously and a consensus report of the diagnosis was obtained. To test the validity of immunostains and for comparative evaluation, study cases were divided into 5 groups: group 1: normal mammary tissues from healthy women after plastic surgery, 20 cases; group 2: usual ductal hyperplasia (UDH), 72 cases; group 3: DCIS without microinvasion on H& E stain, 109 cases; group 4: DCIS with microinvasion on H & E stain (DCIS-MI) utilizing the AJCC criteria, 81 cases; group 5: invasive ductal carcinoma (IDC), 67 cases. This study was approved by our hospital review board.

Four sections of 4 μ thickness were cut from the paraffin blocks of those breast lesions. Consecutive sections were used for a better comparison between morphology and protein expression. Immunohistochemical staining for CD34, smooth muscle actin (SMA), Calponin, and FAP-a was done as described elsewhere [12]. The primary antibodies against FAP- α (clone 427819, 1:50 dilution) and SMA (clone 1A4, 1:100 dilution) were obtained from R & D systems. The primary antibodies against Calponin (clone CALP, 1:50 dilution) was obtained from Abcam company, while that for CD34 (clone QBEnd10, 1:100 dilution) was obtained from Dako Corporation. Appropriate positive and negative controls were run in each case. In group 1, group 4, and group 5, staining was interpreted as positive only when cytoplasm staining was detected in more than 10% of stromal fibroblasts in the microenvironment of the tumor-host interface. In group 2 and 3, staining was interpreted as positive only when more than 10% of stromal fibroblasts cells in the microenvironment of the tumor-host interface or at the invasive front showed cytoplasm staining. Positive staining for Calponin in the myoepithelial cells (MECs) of breast duct was interpreted as continuously, discontinuously, scattered positive or negative.

Results

Distinct immunohistochemical staining of CD34, SMA, Calponin and FAP-a was detected in all the 349 cases of

this study. The association of the immunophenotype of stromal fibroblasts with various clinicopathological parameters is listed in Table 1.

Group 1 (normal mammary tissues): As shown in Figure 1, CD34 protein expression was detected mainly in the cytoplasm of stromal fibroblasts in 18 (90%) of 20 cases. SMA protein expression was detected mainly in the cytoplasm of stromal fibroblasts in 4 (20%) of the total 20 cases. None of the 20 cases in this group showed positivity for FAP-a in the stroma. Calponin protein expression was detected continuously in the cytoplasm of MECs of breast duct in all the 20 cases.

Group 2 (usual ductal hyperplasia, UDH): As shown in Figure 2, CD34 protein expression was detected mainly in the cytoplasm of stromal fibroblasts in 68 (94.44%) of the 72 cases. SMA protein expression was detected mainly in the cytoplasm of stromal fibroblasts in 11 (15.28%) of 72 cases. But only one (1.39%) of the 72 cases showed positivity for FAP-a in the stromal fibroblasts. Calponin protein expression was detected continuously in the cytoplasm of MECs of breast duct in all the cases.

Group 3 (DCIS without microinvasion on H & E stain): As shown in Figure 3, CD34 protein expression was detected mainly in the cytoplasm of stromal fibroblasts in 13 (11.93%) of the total 109 cases. SMA protein expression was detected mainly in the cytoplasm of stromal fibroblasts in 81 (74.31%) of 109 cases. 21 (19.27%) of 109 cases showed fibroblasts that were FAP-a positive in the microenvironment of the tumor-host interface. Calponin protein expressed continuously in the cytoplasm of MECs of breast duct in 87 (79.82%) of 109 cases, whereas 3 (2.75%) cases showed scattered expression of Calponin. On the other hand, 19 (14.73%) cases showed Calponin negative. It was worth noting that of the 19 cases, especially in the region of the tumor-host interface where Calponin was negatively expressed, 19 (100%) cases showed FAP-a positive and 12 (63.16%) showed SMA positive, but 17 (89.47%) of these 19 cases reported negative for CD34 protein. Reexamination of these 19 cases was done blindly by the five pathologists using the technique of H & E and immunohistochemical staining. This led to the pathologists to change the diagnosis of 18 of these 19 cases to DCIS-MI.

Group 4 (DCIS with microinvasion on H & E stain, DCIS-MI): As shown in Figure 4, stromal fibroblasts in the tumor-host interface at the invasive front of DCIS-MI lesions were diagnosed. 16 (19.75%) of 81 cases showed CD34 positivity, whereas 77 (95.06%) of 81 cases showed SMA positivity, and 67 (82.72%) of 81 cases showed significant FAP-a positivity. In the tumor-host interface at the invasion front of all the 81 cases, 64 (79.01%) showed Calponin negative, 3 (3.70%) showed Calponin expression as scattered, and 17 (20.99%)

Table 1 Levels of markers' expression in relation to clinicopathologic variables

Diagnostic group	Total cases	CD34		SMA		Calponin	FAP- α	
		Positive	%	Positive	%		Positive	%
Group 1	20	19	95.00	2	10.00	continuous (20)	0	0
Group 2	72	68	94.44	11	15.27	continuous (72)	1	1.39
Group 3	109	13	11.93	81	74.31	continuous (87) discontinuous (3) negative (19)	21	19.27
Group 4	81	16	19.75	77	95.06	continuous (0) discontinuously (17) scattered (3) negative (64)	67	82.72
Group 5	67	7	10.45	63	94.03	scattered (11) negative (56)	67	100

showed Calponin discontinuously expressed in the crush artifactual and inflammatory remodeled stroma. Therefore, reexamination of the 17 cases was done on the basis of H & E and immunohistochemical staining. This led to the pathologists change the diagnosis of 13 of these 17 cases to DCIS without microinvasion.

Group 5 (invasive ductal carcinoma, IDC): As shown in Figure 5, stromal fibroblasts of 7 (10.45%) of 67 IDC cases showed CD34 positivity, while 63(94.03%) of 67 IDC cases showed significant SMA positivity. Moreover, all cases of IDC showed intense FAP- α staining of stromal fibroblasts. Calponin protein expression was detected sporadically positive or negative in the stroma of all the IDC cases.

Discussion

DCIS-MI is a rare histological subtype of breast carcinoma. The cells deemed to be invasive must be distributed either singly or as small groups in a non-organoid pattern having irregular shapes that are reminiscent of the conventional invasive carcinoma with no particular orientation [4]. In the fourth edition of the *European guidelines for quality assurance in breast cancer screening and diagnosis* published in 2006 [13] and in the 2010 edition of the American Joint Committee on Cancer staging system [14], the diagnosis of microinvasive carcinoma of the breast (T1mic) is applied to those invasive carcinomas with no focus measuring > 1 mm. The current staging manual states that microinvasive carcinoma is

nearly always encountered in a setting of DCIS [or, less often, lobular carcinoma in situ (LCIS)] in which small foci of tumor cells have invaded through the basement membrane into the surrounding stroma [15]. Although some authors have required that such invasive foci extend beyond terminal ductal lobular unit (TDLU) stroma into the interlobular tissue [16], this is not supported by the ultrastructural confirmation of intralobular capillaries in close proximity to the delimiting fibroblastic layer of terminal ducts [17,18]. Furthermore, DCIS often unfolds the TDLU externalizing the once intralobular stroma. Any distinctive feature of the TDLU stroma is often masked by an inflammatory infiltrate and/or stromal fibrosis. In the presence of DCIS, the TDLU stroma may not be distinguishable from the interlobular stroma [19].

In this study, all the cases were classified within the context of a study and were classified by the same pathologists repeatedly. Pathologists made the pathological diagnosis mainly based on morphological characteristics and the immunohistochemical staining according to that diagnostic criteria and the pathological diagnosis conclusion was unaffected by the archived diagnoses which had already reported to the clinician. In order to minimize the diagnostic subjectivity, we asked five experienced pathologists who had received the same training and mastered the diagnostic criteria, to review all the available slides and asked them to classify double-blindly. If their diagnoses

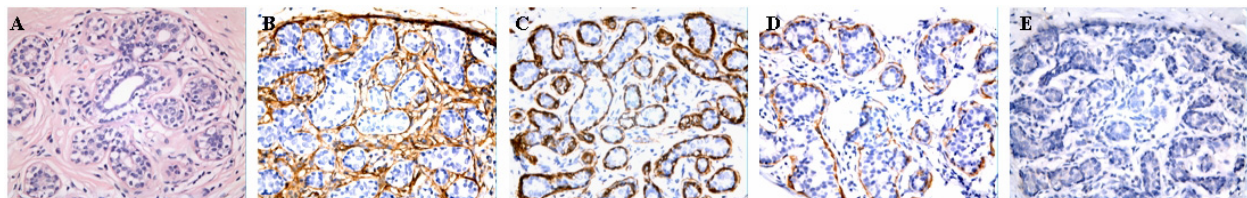

Figure 1 Representative immunohistochemical staining results (magnification \times 100). (a) HE; (b) CD34 positive; (c) SMA negative; (d) Calponin continuously positive; (e) FAP-a negative. The virtual slide for this article can be found here: <http://www.diagnosticpathology.diagnomx.eu/vs/7086274655925365/1>.

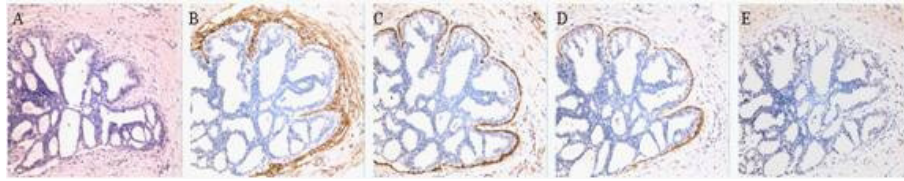

Figure 2 Representative immunohistochemical staining results (magnification $\times 100$). (a) HE; (b) CD34 positive; (c) SMA negative; (d) Calponin continuously positive; (e) FAP-a negative. The virtual slide for this article can be found here: <http://www.diagnosticpathology.diagnomx.eu/vs/7086274655925365/2>.

are inconsistent, they would discuss together and make the final diagnosis. In this way, we kept our diagnostic results reliable.

But various patterns in DCIS may be mis-interpreted as stromal invasion, including the cases where there is degenerative appearance of the dislodged tumour cells, chronic inflammatory reaction, crush artefacts, cautery effects, and distortion or entrapment of involved ducts or acini by fibrosis [6-8,20]. As reported earlier [4], it is difficult to determine whether in-situ breast carcinoma is associated with microinvasion, even with the help of immunohistochemistry techniques.

The absence of basement membrane material around nests of tumor cells defines the process as being invasive. Immunohistochemistry for basement membrane components (laminin and type IV collagen) is helpful in detecting the presence or absence of basement membrane. However, cells of invasive cancer can still synthesize components of basement membrane around invasive nests. Therefore, the use of basement membrane markers for the detection of stromal invasion is not recommended [4,21].

The presence of MECs around nests of carcinoma cells defines the process as being in situ. Immunohistochemistry for P63, S100 and smooth-muscle myosin heavy chain (SMM-HC) for MECs has been used in determining whether a process represents in situ carcinoma or stromal invasion. But, those antibodies occasionally form an apparently discontinuous myoepithelial layer around nests of in situ lesions, and they also react with a small but significant subset of breast carcinoma tumor cells

[4,21,22]. While MECs are retained around ductal-lobular spaces containing DCIS, molecular studies have indicated that MECs surrounding with mammary ducts and lobular acini have important roles in the development and physiology of normal mammary glands, including maintenance of the basement membrane around ductal-lobular structures, providing a physical barrier between epithelial cells and the surrounding stroma, and maintaining epithelial cell polarity. Furthermore, experimental evidence has indicated that MECs produce factors that, through paracrine effects, to inhibit tumor growth, invasion, and angiogenesis [23-26]. Recently, more and more attention has been paid to the potential role of the MECs in the progression of DCIS to invasive breast carcinoma. Though MECs that surround spaces involved by DCIS differ substantially from normal MECs in several respects [25-29], Calponin is a contractile element that expressed in differentiated smooth muscle cells and is highly sensitive to normal noninvasive MECs and breast MECs [30].

In this study, our diagnosis mainly based on morphological characteristics, while referring the expression of SMA, CD34 and FAP- α of stromal fibroblasts besides integrity of MECs. CD34 is a transmembrane glycoprotein expressed by haematopoietic stem cells, endothelial cells and mesenchymal cells in different tissues including breast that is thought to be involved in the modulation of cell adhesion and signal transduction. CD34⁺ fibrocytes/fibroblasts derive from myeloid precursors, besides its function as a matrix-production cell, it is a potent antigen-presenting cell and therefore it has been claimed that CD34⁺ may play a role in host response to tissue damage

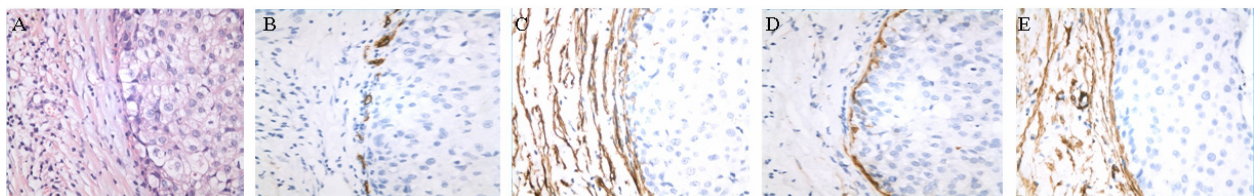

Figure 3 Representative immunohistochemical staining results (magnification $\times 200$). (a) HE; (b) CD34 negative; (c) SMA positive; (d) Calponin continuously positive; (e) FAP-a positive. The virtual slide for this article can be found here: <http://www.diagnosticpathology.diagnomx.eu/vs/7086274655925365/3>.

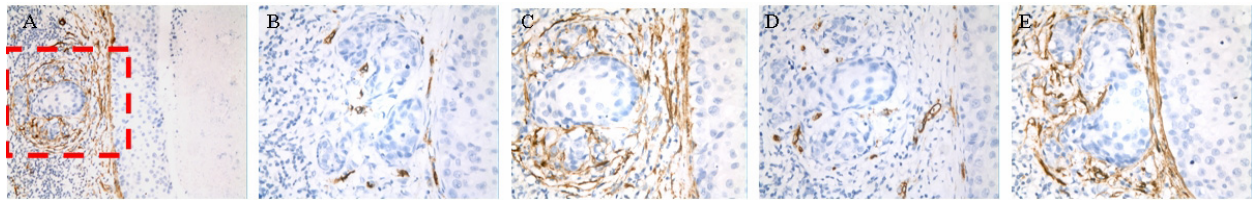

Figure 4 Representative immunohistochemical staining results (magnification $\times 200$). (a) HE; (b) CD34 negative; (c) SMA positive; (d) Calponin negative; (e) FAP-a positive. The virtual slide for this article can be found here: <http://www.diagnosticpathology.diagnomx.eu/vs/7086274655925365/4>.

[31-33]. Different studies have shown that the presence or absence of this population of cells might be useful in distinguishing benign from malignant lesions of the skin [34] and gastrointestinal tract [35,36]. The stroma of normal mammary gland contains many CD34 positive fibroblasts/fibrocytes and the presence of stromal positive CD34 fibroblasts has been shown to be associated with benign lesions [31,32,37]. In malignant tumors it was noticed a loss of CD34 positive cells and gain of smooth muscle cell actin positive myofibroblasts [33,38,39] and this is in keeping with our findings. In our study, stromal fibroblasts in the normal mammary tissues and UDH showed mainly immunophenotype of $\text{SMA}^- \text{CD34}^+ \text{FAP-}\alpha^-$. In the tumor-host interface of DCIS and IDC, stromal fibroblasts exhibited mainly immunophenotype of $\text{SMA}^+ \text{CD34}^- \text{FAP-}\alpha^+$. In the tumor-host interface of DCIS-MI, stromal fibroblasts exhibited $\text{SMA}^- \text{CD34}^+ \text{FAP-}\alpha^-$, however, in the tumor-host interface at the invasive front of DCIS-MI lesions, stromal fibroblasts exhibited mainly immunophenotype of $\text{SMA}^+ \text{CD34}^- \text{FAP-}\alpha^+$.

To the best of our knowledge, there is no study evaluating the role of FAP- α with reference to microinvasion of DCIS.

FAP- α is a cell surface glycoprotein belonging to the serine protease family, is expressed by the CAFs in over 90% of human epithelial cancers including breast, ovarian, bladder, colorectal, and lung cancers, but it is not expressed in epithelial cancer cells, normal fibroblasts, and other normal tissues except the transient expression in healing wounds [40-45]. In this study, at the invasion front of all the DCIS-MI, stromal fibroblasts expressed FAP- α and there was significant statistical difference in the

expression of FAP- α protein in groups 3 and 4, but no statistical difference was reported in the FAP- α protein expression for groups 4 and 5. FAP- α plays an important role in tumor growth and metastasis, as its expression on CAFs may create an environment permissive for cancer growth and invasion via collagenase and dipeptidyl peptidase activities [10,11,46,47]. We suggested the possibility of FAP- α promoting the formation of microemboli that facilitates the metastasis of breast cancer. Thus, FAP- α can serve as a novel marker for pathologically determining whether DCIS has microinvasion.

Based on immunohistochemical staining, we found that some initially diagnosed DCIS-MI had discontinuously MECs around the so-called invasive foci without stromal reaction ($\text{SMA}^- \text{CD34}^+ \text{FAP-}\alpha^-$). In such condition, we changed the original diagnosis of DCIS-MI to DCIS. In the same way, some of the DCIS cases were re-diagnosed as DCIS-MI. In the study group 3, at the invasive front of the 18 re-examined DCIS-MI, 12 cases showed SMA positive, while 5 cases showed CD34 positive. 17 cases showed Calponin negative, and one Calponin negative case was still diagnosed as DCIS, but all of the 18 re-examined cases showed negative expression of FAP- α in the stromal fibroblasts. The sensitivity of SMA, CD34, Calponin and FAP- α in diagnosis of DCIS is 75%, 78%, 98% and 98%, respectively. In the study group 4, in the tumor-host interface of the 13 re-examined DCIS cases, 8 cases showed SMA positive, while 7 cases showed CD34 negative. 4 cases showed Calponin negative, and 12 cases showed FAP- α negative. The sensitivity of SMA, CD34, Calponin and FAP- α in diagnosis of DCIS-MI is 77%, 71%, 97% and 98%, respectively. In our study, using

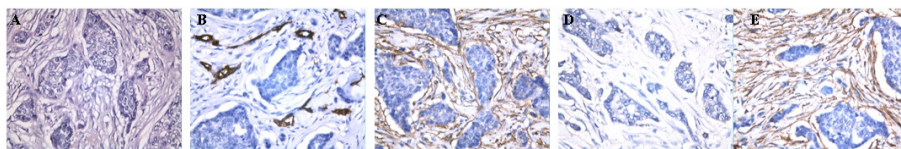

Figure 5 Representative immunohistochemical staining results (magnification $\times 200$). (a) HE; (b) CD34 negative; (c) SMA positive; (d) Calponin negative; (e) FAP-a positive. The virtual slide for this article can be found here: <http://www.diagnosticpathology.diagnomx.eu/vs/7086274655925365/5>.

Calponin and FAP- α adjunctively improved the sensitivity of pathological diagnosis of DCIS by 13.6%, whereas the adjunctive use of Calponin and FAP- α improved the sensitivity of pathological diagnosis of DCIS-MI by 11.29%.

In conclusion, this study provides the first evidence that immunostaining with FAP- α and Calponin can serve as a novel marker for pathologically diagnosing whether DCIS has microinvasion. We also suggested the possibility of FAP- α promoting the formation of microemboli, which facilitate the metastasis of breast cancer.

Acknowledgements

This work was supported by grants from medical and health science and technology projects of Guangzhou city (No. 2009-YB-057) and the Medical Research Foundation of Guangdong Province (No. B2010271).

Author details

¹Department of Pathology, the Forth Affiliated Hospital of Jinan University, 510220 Guangzhou, China. ²Department of Pathology, Guangzhou Red Cross Hospital, 510220 Guangzhou, China. ³Department of Pathology, College of Basic Medicine, Southern Medical University, 510515 Guangzhou, China. ⁴Department of Pathology, Nanfang Hospital, Southern Medical University, 510515 Guangzhou, China.

Authors' contributions

XH and LNY participated in the design of the study and wrote the manuscript. XXH, ZXL and QX carried out the H&E and IHC staining. XH and LNY collected the clinical data and reviewed H&E and IHC slides. All authors read and approved the final manuscript.

Competing interests

The authors declare that they have no competing interests.

Received: 2 September 2011 Accepted: 8 November 2011

Published: 8 November 2011

References

- Jemal Ahmedin, Siegel Rebecca, Ward Elizabeth, Murray Taylor, Xu Jiaquan, Smigal Carol, Michael J: **Thun Cancer statistics, 2006.** *CA Cancer J Clin* 2006, **56**:106-30.
- Yi M, Krishnamurthy S, Kuerer HM, Meric-Bernstam F, Bedrosian I, Ross MI, Ames FC, Lucci A, Hwang RF, Hunt KK: **Role of primary tumor characteristics in predicting positive sentinel lymph nodes in patients with ductal carcinoma in situ or microinvasive breast cancer.** *The American Journal of Surgery* 2008, **196**:81-7.
- Silverstein JMelvin, Lagios DMichael, Craig HPamela, Waisman RJames, Lewinsky SBernard, Colburn JWilliam, Poller NDavid: **A prognostic index for ductal carcinoma in situ of the breast.** *Cancer* 1996, **77**:2267-74.
- Bianchi Simonetta, Vezzosi Vania: **Microinvasive Carcinoma of the Breast.** *Pathol Oncol Res* 2008, **14**:105-11.
- Hoda , Prasad , Moore , Hoda , Gir : **Microinvasive carcinoma of the breast: can it be diagnosed reliably and is it clinically significant?** *Histopathology* 1999, **35**:468-70.
- Vieira , Cristina C, Mercado , Cecilia L, Cangiarella , Joan F, Linda , Toth , Hildegard K, Guth , Amber A: **Microinvasive ductal carcinoma in situ: clinical presentation, imaging features, pathologic findings, and outcome.** *Eur J Radiol* 2010, **73**:102-7.
- Prasad , Manju L, Osborne , Michael P, Giri , Dilip D, Hoda , Syed A: **Microinvasive carcinoma (T1mic) of the breast: clinicopathologic profile of 21 cases.** *Am J Surg Pathol* 2000, **24**:422-8.
- De Mascarel I, MacGrogan G, Mathoulin Pelissier S, Soubeyran I, Picot V, Coindre JM: **Breast Ductal Carcinoma In Situ with Microinvasion.** *Cancer* 2002, **94**:2134-42.
- Goetz GJacky, Minguet Susana, Navarro-Lérida Inmaculada, José Lazzcano Juan, Samaniego Rafael, Calvo Enrique, Tello Marta, Osteso-Ibáñez Teresa, Pellinen Teijo, Echarri Asier, Cerezo Ana, Klein-Szanto JPAndres, Garcia Ricardo, Keely JPatricia, Sánchez-Mateos Paloma, Cukierman Edna, Del Pozo AMiguel: **Biomechanical Remodeling of the Microenvironment by Stromal Caveolin-1 Favors Tumor Invasion and Metastasis.** *Cell* 2011, **146**:148-63.
- Henry LR, Lee HO, Lee JS, Klein-Szanto A, Watts P, Ross EA, Chen WT, Cheng JD: **Clinical implications of fibroblast activation protein in patients with colon cancer.** *Clin Cancer Res* 2007, **13**:1736-41.
- Cheng JD, Valianou M, Canutescu AA, Jaffe EK, Lee HO, Wang H, Lai JH, Bachovchin : **Abrogation of fibroblast activation protein enzymatic activity attenuates tumor growth.** *Mol Cancer Ther* 2005, **4**:351-60.
- He Jiehua, Peng Roujun, Yuan Zhongyu, Wang Shusen, Peng Jiewen, Lin Guinan, Jiang Xiaomei, Qin Tao: **Prognostic value of androgen receptor expression in operable triple-negative breast cancer: a retrospective analysis based on a tissue microarray.** *Med Oncol* 2011, **VN**.
- Perry N, Broeders M, de Wolf C, rnsberg ST, Holland R, von Karsa L: **European guidelines for quality assurance in breast cancer screening and diagnosis. Fourth edition—summary document.** *Ann Oncol* 2008, **19**:614-22.
- AJCC Cancer Staging Manual.** Edited by: Edge SB, Byrd DR, Compton CC, et al. New York: Springer; , 7 2010:347-76, Breast.
- Ross SDara, Hoda ASyed: **Microinvasive (T1mic) Lobular Carcinoma of the Breast: Clinicopathologic Profile of 16 Cases.** *Am J Surg Pathol* 2011, **35**:750-6.
- Page DL, Anderson TJ, Connolly JL, Schnitt SJ: **Miscellaneous features of carcinoma.** In *Diagnostic histopathology of the breast.* Edited by: Page DL, Anderson TJ. New York: Churchill Livingstone Inc.; 1987:269-99.
- Stirling JW, Chandler JA: **The fine structure of the normal, resting terminal ductal-lobular unit of the female breast.** *Virchows Arch A Pathol Anat Histol* 1976, **372**:205-26.
- Tavassoli FA: **Pathology of the breast.** Norwalk, CT: Appleton and Lange; 1992.
- Silver ASusan, Tavassoli AFattaneh: **Mammary Ductal Carcinoma In Situ with Microinvasion.** *Cancer* 1998, **82**:2382-90.
- Schnitt SJ: **Microinvasive carcinoma of the breast: a diagnosis in search of a definition.** *Adv Anat Pathol* 1998, **5**:367-72.
- Yaziji H, Gown AM, Sneige N: **Detection of stromal invasion in breast cancer: the myoepithelial markers.** *Adv Anat Pathol* 2000, **7**:100-9.
- Werling RW, Hwang H, Yaziji H, Gown AM: **Immunohistochemical distinction of invasive from non-invasive breast lesions. A comparison study of p63 versus Calponin and smooth muscle myosin heavy chain.** *Am J Surg Pathol* 2003, **27**:82-90.
- Lakhani SR, O'Hare MJ: **The mammary myoepithelial cell - Cinderella or ugly sister?** *Breast Cancer Res* 2001, **3**:1-4.
- Barsky SH, Karlin NJ: **Mechanisms of disease: breast tumor pathogenesis and the role of the myoepithelial cell.** *Nat Clin Pract Oncol* 2006, **3**:138-51.
- Polyak K, Hu M: **Do myoepithelial cells hold the key for breast tumor progression?** *J Mammary Gland Biol Neoplasia* 2005, **10**:231-47.
- Schnitt JStuart: **The transition from ductal carcinoma in situ to invasive breast cancer: the other side of the coin.** *Breast Cancer Research* 2009, **11**:101-2.
- Allinen M, Beroukhim R, Cai L, Brennan C, Lahti-Domenici J, Huang H, Porter D, Hu M, Chin L, Richardson A, Schnitt S, Sellers WR, Polyak K: **Molecular characterization of the tumor microenvironment in breast cancer.** *Cancer Cell* 2004, **6**:17-32.
- Adriance CMelissa, Inman LJJamie, Petersen WOle, Bissell J Mina: **Myoepithelial cells: good fences make good neighbors.** *Breast Cancer Res* 2005, **7**:190-7.
- Hu M, Yao J, Cai L, Bachman KE, van den Brule F, Velculescu V, Polyak K: **Distinct epigenetic changes in the stromal cells of breast cancers.** *Nat Genet* 2005, **37**:899-905.
- Dewar R, Fadare O, Gilmore H, Gown AM: **Best practices in diagnostic immunohistochemistry: myoepithelial markers in breast pathology.** *Arch Pathol Lab Med* 2011, **135**:422-9.
- Chesney Jason, Bacher Michael, Bender Armin, Bucala Richard: **The peripheral blood fibrocyte is a potent antigen-presenting cell capable of priming naïve T cells in situ.** *Proc Natl Acad Sci USA* 1997, **94**:6307-12.
- Moore T, Lee AHS: **Expression of CD34 and bcl-2 in phyllodes tumors, fibroadenomas and spindle cell lesions of the breast.** *Histopathol* 2001, **38**:62-76.

33. Cimpean Anca Maria, Narita Diana: **Diagnostic significance of the immunoeexpression of CD34 and smooth muscle cell actin in benign and malignant tumors of the breast.** *Romanian Journal of Morphology and Embryology* 2005, **46**:123-9.
34. Swanson PE, Fitzpatrick MM, Ritter JH, Glusac EJ, Wick MR: **Immunohistologic differential diagnosis of basal cell carcinoma, squamous cell carcinoma, and trichoepithelioma in small cutaneous biopsy specimens.** *J Cutan Pathol* 1998, **25**:153-9.
35. Nakayama H, Enzan H, Miyazaki E, Kuroda N, Naruse K, Hiroi M: **Differential expression of CD34 in normal colorectal tissue, peritumoral inflammatory tissue, and tumor stroma.** *J Clin Pathol* 2000, **53**:626-9.
36. Nakayama H, Enzan H, Miyazaki E, Kuroda N, Naruse K, Kiyoku H, Toi M, Hiroi M: **CD34 positive stromal cells in gastric adenocarcinomas.** *J Clin Pathol* 2001, **54**:846-8.
37. Magro Gaetano, Bisceglia Michele, Michal Michal, Eusebi Vincenzo: **Spindle cell lipoma-like tumor, solitary fibrous tumor and myofibroblastoma of the breast: a clinicopathological analysis of 13 cases in favor of a unifying histogenetic concept.** *Virchows Arch* 2002, **440**:249-60.
38. Chauhan H, Abraham A, Phillips JRA, Pringle JH, Walker RA, Jones JL: **There is more than one kind of myofibroblasts: analysis of CD34 expression in benign, in situ, and invasive breast lesions.** *J Clin Pathol* 2003, **56**:271-6.
39. Yazhou C, Wenlv S, Weidong Z, Licun W: **Clinicopathological significance of stromal myofibroblasts in invasive ductal carcinoma of the breast.** *Tumour Biol* 2004, **25**:290-5.
40. Welt S, Divgi CR, Scott AM, Garin-Chesa P, Finn RD, Graham M, Carswell EA, Cohen A, Larson SM, Old LJ: **Antibody targeting in metastatic colon cancer: a phase I study of monoclonal antibody F19 against a cell-surface protein of reactive tumor stromal fibroblasts.** *J Clin Oncol* 1994, **12**:1193-203.
41. Park John E, Lenter Martin C, Zimmermann Rainer N, Pilar Garin-Chesa, Old Lloyd J, Rettig Wolfgang J: **Fibroblast activation protein, a dual specificity serine protease expressed in reactive human tumor stromal fibroblasts.** *J Biol Chem* 1999, **274**:36505-12.
42. Scanlan MJ, Raj BK, Calvo B, Garin-Chesa P, Sanz-Moncasi MP, Healey JH, Old LJ, Rettig WJ: **Molecular cloning of fibroblast activation protein, a member of the serine protease family selectively expressed in stromal fibroblasts of epithelial cancers.** *Proc Natl Acad Sci USA* 1994, **91**:5657-61.
43. Niedermeyer J, Scanlan MJ, GarinChesa P, Daiber C, Fiebig HH, Old LJ, Rettig WJ, Schnapp A: **Mouse fibroblast activation protein. Molecular cloning, alternative splicing and expression in the reactive stroma of epithelial cancers.** *Int J Cancer* 1997, **71**:383-9.
44. Goldstein LA, Gherzi G, Pieiro-Sánchez ML, Salamone M, Yeh Y, Flessate D, Chen WT: **Molecular cloning of seprase: a serine integral membrane protease from human melanoma.** *Biochim Biophys Acta* 1997, **1361**:11-19.
45. Cheng DJonathan, Weiner MLouis: **Tumors and Their Microenvironments: Tilling the Soil.** *Clin Cancer Res* 2003, **9**:1590-5.
46. Kelly T: **Fibroblast activation protein-alpha and dipeptidyl peptidase IV (CD26): cell-surface proteases that activate cell signaling and are potential targets for cancer therapy.** *Drug Resist* 2005, **8**:51-8.
47. Cheng JD, Dunbrack RL Jr, Valianou M, Rogatko A, Alpaugh RK, Weiner LM: **Promotion of tumor growth by murine fibroblast activation protein, a serine protease, in an animal model.** *Cancer Res* 2002, **62**:4767-72.

doi:10.1186/1746-1596-6-111

Cite this article as: Hua et al.: Expression and role of fibroblast activation protein-alpha in microinvasive breast carcinoma. *Diagnostic Pathology* 2011 **6**:111.

**Submit your next manuscript to BioMed Central
and take full advantage of:**

- Convenient online submission
- Thorough peer review
- No space constraints or color figure charges
- Immediate publication on acceptance
- Inclusion in PubMed, CAS, Scopus and Google Scholar
- Research which is freely available for redistribution

Submit your manuscript at
www.biomedcentral.com/submit

