Original Article

JOURNAL OF Veterinary Science

Biceps femoris muscle transposition for treatment of cranial cruciate ligament rupture in small breed dogs

Roberto Tamburro^{*}, Stefania Pinna, Anna Maria Tribuiani, Alessandra Panacea, Fabio Carli, Antonio Venturini

Department of Veterinary Medical Sciences, University of Bologna, 40064 Ozzano dell'Emilia (Bologna), Italy

The purpose of this study was to evaluate a new extracapsular surgical technique for the treatment of cranial cruciate ligament rupture in small breed dogs. Nine small breed dogs (seven females and two males) weighing ≤ 15 kg were treated with biceps femoris muscle transposition (BFT). The duration of the BFT procedure was 20 min. Each patient underwent a standard clinical protocol and a questionnaire for the owners. Follow-up (at 1, 3, and 12 months postoperative) confirmed significant improvement in all patients, especially at 1 month postoperatively (p < 10.01) and again after complete stifle joint assessment at 3 months postoperatively. After 12 months, only two patients showed a slight increase in osteoarthritis. According to our results, BFT is a simple extracapsular surgical technique that can be used for the treatment of cranial cruciate ligament rupture in small breed dogs.

Keywords: biceps femoris, cranial cruciate ligament, small breed dog, stifle, transposition

Introduction

Cranial cruciate ligament (CrCL) rupture is the most common cause of lameness in dogs [13,14,21]. In large breed dogs, many surgical treatments have been proposed; however, few reports exist in the literature regarding CrCL rupture in small breed dogs in which, conservative management was the preferred method of treatment. Along this same line, Vasseur [31] showed that conservative management has beneficial effects in 85.7% of patients.

Due to the long recovery period of conservative management techniques, however, surgery is now preferred for the treatment of CrCL rupture in small breed dogs [17]. The goal of surgery is to stabilize the stifle joint, preserve

range of motion, and prevent osteoarthritis (OA) [22]. Intracapsular, extracapsular, and tibial osteotomy procedures have been described [2,5,6,8,12,16-18,26-28,33]. Indeed, many surgical methods have been proposed, but no specific procedure is considered optimal [1].

Gait evaluation of dogs is generally obtained using qualitative analysis methods through direct inspection examination and/or video recording [20]. Further, gait analysis can be carried out using a system featuring multimodal (kinetic, kinematic and electromyographic) evaluation and three-dimensional measurements [34]. Even though investigations obtained using force platforms are the most reliable, it is also possible to obtain important quantitative data supporting the clinical evaluation of patients by using specific questionnaires completed by the owners [11,30].

The aims of this paper were to describe a new surgical technique for the extracapsular stabilization of the CrCL rupture through transposition of a strip of biceps femoris and to objectively evaluate the results by using specific questionnaires focused on the stifle joint.

Materials and Methods

Clinical data were obtained from dogs that were presented in 2009. The inclusion criteria were based on the diagnosis of CrCL insufficiency in small breed dogs (weight ≤ 15 kg).

Each patient underwent the same protocol: orthopaedic evaluation, preoperative X-ray examination, surgery, and clinical follow-up carried out at 1, 3, and 12 months. Postoperative radiographs were performed at 3 (nine patients) and 12 months (six patients). Medical records including all clinical data were compiled for each dog. During the follow-up evaluation, a multiple-choice

*Corresponding author: Tel: +39-051-2097531; Fax: +39-051-2097593; E-mail: roberto_tamburro@hotmail.com

© 2012 The Korean Society of Veterinary Science

This is an Open Access article distributed under the terms of the Creative Commons Attribution Non-Commercial License (http://creativecommons.org/licenses/by-nc/3.0) which permits unrestricted non-commercial use, distribution, and reproduction in any medium, provided the original work is properly cited.

questionnaire was completed by the owners.

Surgical technique

All patients were anesthetized and placed in lateral recumbency with the affected side uppermost. A craniolateral approach to the stifle joint was carried out; the incision extended from the distal third of the femur to the proximal third of the tibia. The aponeurotic portion of the biceps femoris muscle was exposed, and the margin between the biceps femoris and fascia lata was recognized. This was followed by identification of the cranial insertion of the biceps femoris muscle, after which two incisions were made through the flap that would be used subsequently (Fig. 1A).

A triangular pedicle flap was prepared; one side was the cranial margin of the biceps muscle separated from the caudal margin of the vastus lateralis by a 3 cm incision, whereas the other side was formed by a 2 or 3 cm incision along the muscle fibers of the caudal portion of the distal biceps itself (Fig. 1B). The resulting flap was moved up, and by applying gradual traction in a cranial-medial-distal direction, it was transposed towards the tibial tuberosity and maintained extension of the limb. The flap was located next to the patellar ligament, where it was sutured with a 2-0 monofilament glycomer (Fig. 2A). In this manner, the biceps femoris muscle assumed a portion of its contractile fibers, and the slope was similar to that of the CrCL.

Intraoperatively, both tibial thrust and drawer tests were carried out to assess the degree of cranial shift of the tibia. If the drawer sign was still evident, tension of the biceps femoris flap was increased so as to completely counter the cranial displacement of the tibia towards the femur. The flap was sutured to the lateral margin of the patellar ligament as close as possible to the tuberosity. Neither arthrotomy nor arthrocentesis were carried out, and routine suturing was performed. All patients underwent antibiotic and analgesic therapy, and a soft bandage was placed over the wound. The owners were instructed to limit physical activity of the dogs to a minimum for approximately 15 days before allowing resumption of normal levels of activity.

Medical records and owner questionnaire

Medical records compiled by the clinician included various parameters: stifle pain, patellar-femoral crepitus, joint stability, range of motion, swelling, muscle mass, and lameness. These parameters were divided into three different subscales: visual examination, manual examination, and X-ray evaluation of OA.

Each owner completed a questionnaire [4] consisting of 24 questions divided into three subscales: pain, stiffness, and limb function. Five choices were given for each of the six subscales (three medical record and three questionnaire subscales) regarding the presence of clinical signs (4: always, 3: obvious/often, 2: moderate/sometimes, 1: mild/rarely, 0: absent/never).

Data processing

The data were normalized using a standardization test and were transformed into a score from 0 to 100.

The normalized score was calculated as shown below:

Normalized score = 100 - total score of each subscale × 100 / possible maximum score for the subscale

Our results were classified as: excellent $(81 \sim 100)$, good $(61 \sim 80)$, poor $(41 \sim 60)$, or failed $(0 \sim 40)$. The score obtained for each subscale was added to that of the same subscale for each clinical case, and the mean values, calculated at each postoperative examination, were plotted on a graph to assess healing.

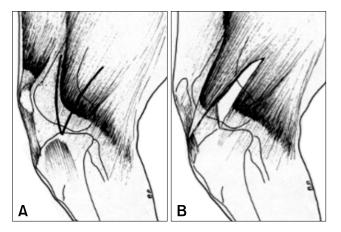

Fig. 1. (A) Preparation of a triangular flap taken from biceps femoris muscle. (B) Transposition in a distal and medial direction.

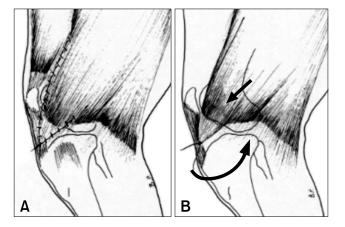

Fig. 2. (A) Flap is sutured on patellar ligament. (B) Transposed biceps muscle (small arrow) acts on the tibial tuberosity with a force directed caudally and externally (big arrow).

Finally, to statistically analyze the significance of the differences between the mean \pm SD of each pre and postoperative variable, Student's *t*-test was applied. Values of p < 0.01 were considered significant.

Results

Nine monolateral BFTs were performed on nine small dogs (seven females and two males) of different breeds (one miniature Pinscher, one Epagneul Breton, and seven mixed breeds) with a mean weight of 11.48 kg (range: 6 to 15 kg) and a mean age of 7.77 years (range: 4 to 11 years) (Table 1).

Table 1. Clinical cases

N. cases	Breed	Sex	Age	Weight (kg)
1	Pinscher	F (s)	9 yr 5 mo	15
2	Mixed	М	7 yr	12
3	Mixed	F	7 yr 2 mo	6
4	Mixed	F (s)	7 yr 5 mo	15
5	Mixed	F (s)	8 yr	7
6	Mixed	F (s)	11 yr 4 mo	11
7	Epagneul	F	18 mo	15
	Breton			
8	Mixed	М	8 yr 4 mo	7
9	Mixed	F	10 yr 1 mo	14.5

M: male, F: female, s: sterilized, yr: year, mo: month.

Table 2. Preoperative (Preop) and postoperative (p.o.) normalized scores obtained from medical records and questionnaire

	Preop score	1 mo p.o. score	3 mo p.o. score	12 mo p.o. score
Medical records				
Visual exam	48.15	76.85	98.15	100.00
	± 10.02	± 5.55	± 5.56	± 0.00
Manual exam	66.60	88.22	96.03	97.62
	± 6.60	± 4.19	± 1.19	± 1.84
X-ray evaluation		86.11		83.33
		± 13.18		± 20.41
Questionnaire				
Pain	71.84	88.66	96.06	97.92
	± 10.85	± 3.77	± 2.43	± 1.81
Stiffness	68.33	85.56	94.44	97.22
	± 12.50	± 8.08	± 1.67	± 2.64
Limb function	48.41	82.21	97.62	98.81
-	± 20.05	± 8.02	± 3.57	± 2.52

Score evaluation: excellent ($81 \sim 100$), good ($61 \sim 80$), poor ($41 \sim 60$), and failed ($0 \sim 40$). All data are represented as the mean \pm SD.

All BFTs were performed by the same experienced surgeon, and the procedure required, on average, 20 min.

There were no recorded intraoperative complications, and only two patients (cases 5 and 7) postoperatively had a subcutaneous seroma, which was subsequently drained.

All nine interventions resulted in complete healing with good postoperative results at 3 months; cases 6, 7, 8, and 9 showed only mild lameness after prolonged movement within the first postoperative month. At all time points during the 1-year follow-up (1, 3, and 12 months), no recurrences of stifle instability were reported (Figs. 3 and 4).

The results for medical records and owner questionnaire are shown in Table 2.

In assessing the overall outcome of the questionnaire as well as the clinical evaluation for each patient, six out of nine were judged as excellent at 1 month after surgery (from 83.67 to 90.01). This figure increased to nine dogs at 3 months (from 91.26 to 98.29) and was maintained at 12 months (from 95.26 to 100) (Table 3). In this specific evaluation, the X-ray-score was not included since its high value prior to surgery could modify the clinical score.

Both the mean value of each item as well as the overall scores of each dog recorded before surgery and at 1, 3, and 12 months postoperatively showed statistically significant

Table 3. Total patient score: for each patient, the mean value obtained from the six subscale scores

	Preop score	1 mo p.o. score	3 mo p.o. score	12 mo p.o. score
Case 1	68.41	85.33	97.45	97.64
	± 10.90	± 6.38	± 2.38	± 2.51
Case 2	56.22	79.18	96.45	98.45
	± 17.46	± 7.80	± 4.10	± 2.13
Case 3	57.46	88.30	97.16	98.57
	± 15.07	± 2.79	± 1.90	± 1.96
Case 4	57.41	84.50	96.32	98.58
	± 14.79	± 6.61	± 2.34	± 2.20
Case 5	57.13	90.01	97.16	98.29
	± 15.73	± 5.69	± 1.90	± 2.40
Case 6	55.82	87.05	97.45	98.45
	$\pm 19,34$	± 6.81	± 2.38	± 2.13
Case 7	77.56	83.67	98.29	± 100.00
	\pm 8.06	± 7.02	± 2.40	± 0.00
Case 8	61.10	79.69	91.26	95.26
	± 11.52	± 8.19	± 5.10	± 2.54
Case 9	54.90	80.96	96.62	96.94
	± 23.77	± 10.33	± 3.54	± 2.68

Score evaluation: excellent $(81 \sim 100)$, good $(61 \sim 80)$, poor $(41 \sim 60)$, and failed $(0 \sim 4)$. All data are represented as the mean \pm SD for score. Significant improvement was shown at 1 month (mo) p.o.; at 12 mo, follow-up showed excellent scores for all dogs.

96 Roberto Tamburro et al.

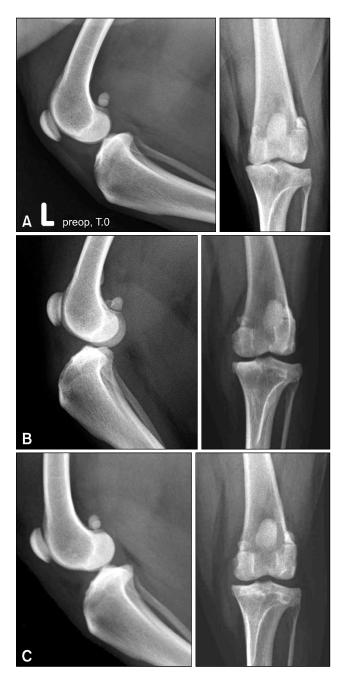

Fig. 3. Dog No. 2. Caudocranial (right panel) and lateromedial (left panel) radiographs were taken preoperatively (A), 3 (B), and 12 months (C) after surgery. Mild signs of osteoarthritis (OA) at each time point.

improvements (p < 0.01).

Discussion

Extracapsular surgical methods performed for stabilization of the stifle joint aim to restore the functions of the ligament without its anatomical replacement. Further, these surgical

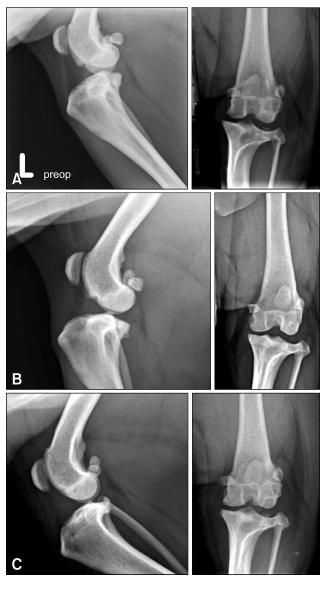

Fig. 4. Dog No. 4. Preoperative X-rays (A) evaluated signs of OA, including the presence of osteophytes, effusion synovial, and subchondral bone sclerosis. At 3 (B) and 12 months (C), there were signs of slow OA progression. Right panel: caudocranial view, left panel: lateromedial view.

procedures are all aimed at limiting mechanical cranial displacement of the tibia towards the cranial direction [30].

The main extracapsular stabilization procedures described in the literature are Flo technique, widely used in dogs of all sizes, fibular head transposition, and the anchoring system in dogs and cats [5,8,17,28].

The inclusion criteria of this paper included all dogs weighing ≤ 15 kg in which cranial cruciate ligament insufficiency was diagnosed. The mean age of the patients was 7 years and 8 months, confirming studies on incidence of the disease [7,35]. All dogs included in the study had no

concomitant orthopaedic diseases, although CrCL rupture is often associated with medial patella luxation [3]. In this study, we only tested patients presenting with CrCL rupture in order to evaluate the outcome of BFT.

The main mechanism of BFT is to limit laxity of the stifle joint, during both the static and dynamic phases, by offering a new anchor on the tibial tuberosity. BFT had a dual effect; static stabilization was applied to simulate the direction of the CrCL, and active contraction of the biceps femoris prevented slipping of the cranial tibial plateau, resulting in dynamic stabilization. In addition, the muscle acted on the tibial tuberosity with a force directed caudally and externally, and the transposed muscle flap held the tibia and prevented cranial slippage and intrarotation.

Preoperative X-ray examination showed mild signs of OA in cases 2, 4, 6, 8, and 9. In addition, a 3 month X-ray re-check showed no progression of OA, whereas at 12 months, X-ray evaluation showed a slight increase in case 4.

Radiographic examination is an objective measure of OA secondary to joint instability [32]. X-ray examination performed at 1 year after surgery (case 2) showed small apical patellar osteophytes, which implies that OA progression was very slow. On the other hand, X-ray sessions on case 4 indicated no OA progression at 1 year after surgery as result of good joint stability.

As reported previously, there is no relationship between the functional capacity of dogs presenting with OA and radiographical evidence of disease [9]. Therefore, correct therapeutic planning should consider the numerous factors that cause disability [15]. In the present study, lack of lameness was indicative of joint stability achieved after surgery. However, the tibia was in the cranial position in some cases (cases 2 and 4) after surgery. This could be the consequence of decreased tension of the muscle-tendon flap on the patellar ligament following surgery, and could not be attributed to discomfort, lameness, or joint instability. Besides, active contraction of the biceps femoris could provide dynamic stabilization.

At 3 and 12 months, none of the dogs showed lameness, and all presented with good joint stability, absence of crepitus, and satisfactory recovery of muscular tone. At 12 months, cases 1, 8, and 9 were checked by means of a telephone questionnaire and interview, and the owners noted no complications.

The use of questionnaires derives from human medicine and aims to evaluate patients presenting with joint disease [1,4,10,19,24]. Questionnaires represent an effective and rapid detection method that is also easy to administer on a large-scale, although it requires the cooperation of the patient (human medicine) or owner (veterinary medicine) [25]. Regarding pets, it is essential that the questionnaire be completed by whoever is most familiar with the animal since he/she is the only one who can detect slight changes in appearance and behavior [30]. Constant monitoring of normal animal behaviors is considered to be simple, safe, and of prognostic relevance to the survey.

Based on our outcomes, we could confirm that BFT led to complete recovery of the stifle joint within 3 months. During the follow-up, an improved clinical condition was notable in the first month, followed by normalization within the next 2 months.

Medial meniscus injuries and CrCL rupture often occur in combination in large dogs [12,23,29]. However, in small dogs, the incidence of meniscal injury is not defined [17]. In a recent paper, Kunkel *et al.* [17] did not find any meniscal disorders in 16 small dogs and cats treated for CrCL rupture. Despite the small study population, Kunkel *et al.* [17] considers meniscal injuries to be less frequent in small dogs. In addition, full examination of the joint is often difficult and incomplete in small dogs.

In this report, arthrotomy was not performed, and we were limited by the small study population. Therefore, further studies should be carried out based on recently developed extracapsular techniques. However, these procedures are often more invasive, involving the drilling of holes in the condyles and tibial plateau in order to permit the passage of anchor wires [5,17]. Further, additional studies on a larger population should be carried out.

Acknowledgments

The authors wish to thank Mrs. Barbara Pinna for her generous contribution to the drawings included in this manuscript.

References

- 1. Aragon CL, Budsberg SC. Applications of evidence-based medicine: cranial cruciate ligament injury repair in the dog. Vet Surg 2005, 34, 93-98.
- 2. Arnoczky SP, Tarvin GB, Marshall JL, Saltzman B. The over the top procedure: a technique for anterior cruciate ligament substitution in the dog. J Am Anim Hosp Assoc 1979, **15**, 283-290.
- 3. Arthurs GI, Langley-Hobbs SJ. Patellar luxation as a complication of surgical intervention for the management of cranial cruciate ligament rupture in dogs. A retrospective study of 32 cases. Vet Comp Orthop Traumatol 2007, 20, 204-210.
- 4. Brown DC. Outcomes based medicine in veterinary surgery: getting hard measures of subjective outcomes. Vet Surg 2007, 36, 289-292.
- 5. Cook JL, Luther JK, Beetem J, Karnes J, Cook CR. Clinical comparison of a novel extracapsular stabilization procedure and tibial plateau leveling osteotomy for treatment of cranial cruciate ligament deficiency in dogs. Vet Surg 2010, **39**, 315-323.
- 6. Curtis RJ, Delee JC, Drez DJ Jr. Reconstruction of the anterior cruciate ligament with freeze dried fascia lata allografts in dogs. A preliminary report. Am J Sports Med

98 Roberto Tamburro et al.

1985, **13**, 408-414.

- 7. Duval JM, Budsberg SC, Flo GL, Sammarco JL. Breed, sex, and body weight as risk factors for rupture of the cranial cruciate ligament in young dogs. J Am Vet Med Assoc 1999, 215, 811-814.
- Flo GL. Modification of the lateral retinacular imbrication technique for stabilizing cruciate ligament injuries. J Am Anim Hosp Assoc 1975, 11, 570-576.
- Gordon WJ, Conzemius MG, Riedesel E, Besancon MF, Evans R, Wilke V, Ritter MJ. The relationship between limb function and radiographic osteoarthrosis in dogs with stifle osteoarthrosis. Vet Surg 2003, 32, 451-454.
- Hercock CA, Pinchbeck G, Giejda A, Clegg PD, Innes JF. Validation of a client-based clinical metrology instrument for the evaluation of canine elbow osteoarthritis. J Small Anim Pract 2009, 50, 266-271.
- Innes JF, Barr AR. Can owners assess outcome following treatment of canine cruciate ligament deficiency? J Small Anim Pract 1998, 39, 373-378.
- Jackson J, Vasseur PB, Griffey S, Walls CM, Kass PH. Pathologic changes in grossly normal menisci in dogs with rupture of the cranial cruciate ligament. J Am Vet Med Assoc 2001, 218, 1281-1284.
- 13. Jerram RM, Walker AM. Cranial cruciate ligament injury in the dog: pathophysiology, diagnosis and treatment. N Z Vet J 2003, **51**, 149-158.
- Johnson JM, Johnson AL. Cranial cruciate ligament rupture. Pathogenesis, diagnosis, and postoperative rehabilitation. Vet Clin North Am Small Anim Pract 1993, 23, 717-733.
- 15. Johnston SA, McLaughlin RM, Budsberg SC. Nonsurgical management of osteoarthritis in dogs. Vet Clin North Am Small Anim Pract 2008, **38**, 1449-1470.
- Kim SE, Pozzi A, Kowaleski MP, Lewis DD. Tibial osteotomies for cranial cruciate ligament insufficiency in dogs. Vet Surg 2008, 37, 111-125.
- 17. Kunkel KAR, Basinger RR, Suber JT, Gerard PD. Evaluation of a transcondylar toggle system for stabilization of the cranial cruciate deficient stifle in small dogs and cats. Vet Surg 2009, **38**, 975-982.
- Lafaver S, Miller NA, Stubbs WP, Taylor RA, Boudrieau RJ. Tibial tuberosity advancement for stabilization of the canine cranial cruciate ligament-deficient stifle joint: surgical technique, early results, and complications in 101 dogs. Vet Surg 2007, 36, 573-586.
- Laflamme D. Development and validation of a body condition score system for dogs. Canine Pract 1997, 22, 10-15.
- Marsolais GS, Dvorak G, Conzemius MG. Effects of postoperative rehabilitation on limb function after cranial cruciate ligament repair in dogs. J Am Vet Med Assoc 2002, 220, 1325-1330.
- 21. Ness MG, Abercromby RH, May C, Turner BM, Carmichael S. A survey of orthopaedic conditions in small

animal veterinary practice in Britain. Vet Comp Orthop Traumatol 1996, **9**, 43-52.

- 22. Piermattei DL, Flo GL, Decamp CE. Handbook of Small Animal Orthopaedics and Fracture Repair. 4th ed. pp. 461-511, Saunders Elsevier, St. Louis, 2006.
- Ralphs SC, Whitney WO. Arthroscopic evaluation of menisci in dogs with cranial cruciate ligament injuries: 100 cases (1999-2000). J Am Vet Med Assoc 2002, 221, 1601-1604.
- 24. Roos EM, Lohmander LS. The knee injury and osteoarthritis outcome score (KOOS): from joint injury to osteoarthritis. Health Qual Life Outcomes 2003, 1, 64.
- 25. Sackett DL, Rosenberg WMC, Gray JAM, Haynes RB, Richardson WS. Evidence-based medicine: what is it and what it isn't. BMJ 1996, **312**, 71-72.
- Shires PK, Hulse DA, Liu W. The under-and-over fascial replacement technique for anterior cruciate ligament rupture in dogs: a retrospective study. J Am Anim Hosp Assoc 1984, 20, 69-77.
- Slocum B, Slocum TD. Tibial plateau leveling osteotomy for repair of cranial cruciate ligament rupture in the canine. Vet Clin North Am Small Anim Pract 1993, 23, 777-795.
- Smith GK, Torg JS. Fibular head transposition for repair of the cruciate-deficient stifle in the dog. J Am Vet Med Assoc 1985, 187, 375-383.
- Thieman KM, Pozzi A, Ling HY, Lewis D. Comparison of contact mechanics of three meniscal repair techniques and partial meniscectomy in cadaveric dog stifles. Vet Surg 2010, 39, 355-362.
- Tivers MS, Commerford EJ, Owen MR. Does a fabella-tibial suture alter the outcome for dogs with cranial cruciate ligament insufficiency undergoing arthrotomy and caudal pole medial meniscectomy? Vet Comp Orthop Traumatol 2009, 22, 283-288.
- Vasseur PB. Clinical results following nonoperative management for rupture of the cranial cruciate ligament in dogs. Vet Surg 1984, 13, 243-246.
- Vasseur PB, Berry CR. Progression of stifle osteoarthrosis following reconstruction of the cranial cruciate ligament in 21 dogs. J Am Anim Hosp Assoc 1992, 28, 129-136.
- Vezzoni A, Bohorquez Vanelli A, Modenato M, Dziezyc J, Devine Slocum T. Proximal tibial epiphysiodesis to reduce tibial plateau slope in young dogs with cranial cruciate ligament deficient stifle. Vet Comp Orthop Traumatol 2008, 21, 343-348.
- Voss K, Imhof J, Kaestner S, Montavon PM. Force plate gait analysis at the walk and trot in dogs with low-grade hindlimb lameness. Vet Comp Orthop Traumatol 2007, 20, 299-304.
- Whitehair JG, Vasseur PB, Willits NH. Epidemiology of cranial cruciate ligament rupture in dogs. J Am Vet Med Assoc 1993, 203, 1016-1019.