

Giant Parathyroid Adenoma versus Parathyroid Carcinoma: Differentiating Two Entities

Hazwani Aziz¹ and Zanariah Hussein²

¹Hospital Tuanku Jaafar, Ministry of Health Malaysia

²Hospital Putrajaya, Ministry of Health Malaysia

Abstract

Giant parathyroid adenoma (GPA) is defined as adenoma larger than 3.5 g. Twenty-one cases of parathyroid mass >3.5 g in patients with primary hyperparathyroidism who underwent parathyroidectomy in Hospital Putrajaya, Malaysia were identified. Most cases presented with nephrolithiasis. Two cases are reported as parathyroid cancer. GPA has significantly higher serum calcium and iPTH levels and can be asymptomatic. Parathyroid carcinoma patients are frequently symptomatic, with large tumors. Differentiating GPA from parathyroid cancer is important as it determines the subsequent surgical intervention.

Key words: hyperparathyroidism, primary, parathyroid neoplasm, parathyroidectomy, calcium, adenoma

INTRODUCTION

Primary hyperparathyroidism is a common endocrine disorder with a reported incidence of 25 per 100,000 in the general population.¹ Only less than 1% of cases of primary hyperparathyroidism are due to parathyroid cancer, and 85% are due to parathyroid adenoma.² Giant parathyroid adenoma is a rare condition as parathyroid adenomas are commonly reported as small lesions, weighing less than 1 gram.¹ Giant parathyroid adenoma is defined as an adenoma of more than 3.5 g weight.³ There has been no reported prevalence data of giant parathyroid adenoma among ASEAN countries. This case series adds to the body of knowledge generally lacking in the incidence of parathyroid disease in the Asian population.

This case series describes the different demographics, clinical presentations, laboratory data, tumor sizes and histopathological reports of patients who underwent parathyroidectomy in Hospital Putrajaya, Malaysia with parathyroid mass larger than 3.5 g.

CASE SERIES

Twenty-one cases of parathyroid mass larger than 3.5 g in patients with primary hyperparathyroidism who underwent parathyroidectomy in Hospital Putrajaya, Malaysia from 2012 till 2019 were identified from the electronic medical records. A total of 87 patients with primary hyperparathyroidism were collected and 21 of the patients (24%) had large parathyroid mass. The majority of patients were male (62%), and between 50 to 65 years old (62%) at presentation (Table 1).

Eleven cases (52%) presented with nephrolithiasis. Six cases had osteoporosis and two were asymptomatic. A case of severe parathyroid bone disease with osteoporotic fracture occurred in a 17-year-old female with markedly elevated serum parathyroid hormones (iPTH) of 89.8 pmol/L. Two cases presented with pancreatitis and severe hypercalcaemia of 3.21 mmol/L and 4.0 mmol/L.

Average serum calcium at presentation was 3.2 mmol/L, with only 2 cases having serum calcium levels of less than 3.0 mmol/L. Average iPTH level was 71.5 pmol/L, with highest iPTH level of 176.6 pmol/L. The tumor sizes ranged from 3.5 g to 38 g.

Two cases developed hungry bone syndrome post-surgery. The first case was a patient with an adenoma size of 32.4 g, with serum calcium of 3.14 mmol/L and serum alkaline phosphatase (ALP) of 3046 U/L at presentation. The second case was a patient with an adenoma size of 6 g, and serum calcium of 3.22 mmol/L and serum ALP of 405 U/L.

Upon histopathological review, two cases were reported as parathyroid cancer and a single case was classified with atypical histology suggestive of cancer. Both had significantly high iPTH levels.

The first case was a 28-year-old female, presenting with nephrocalcinosis and chronic pancreatitis, with serum calcium of 4.0 mmol/L, iPTH level of 176 pmol/L and tumor size of 4.2 g. The second case was a 78-year-old female who presented with symptomatic hypercalcemia and osteoporosis, with serum calcium of 3.61 mmol/L, iPTH level of 88.2 pmol/L and tumor size of 38 g. A case

Table 1. The summarized relevant data of all the patients with parathyroid mass of more than 3.5 g, with relevant laboratory investigations; serum calcium, serum inorganic phosphate, serum alkaline phosphatase (ALP), serum parathyroid hormone (iPTH), their clinical presentations, associated syndromes and the results of their biopsies

Case	Age/ Gender	Calcium (mmol/L)	Inorganic Phosphate (mmol/L)	ALP (U/L)	iPTH (pmol/L)	Clinical presentations/ associated syndromes	Weight (g)	HPE
1	50/M	3.70	0.81	101	67.2	Nephrolithiasis	14.2	Adenoma
2	35/M	3.05	0.90	78	16.8	Recurrent PHPT Nephrolithiasis Osteoporosis	4.3	Adenoma
3	61/M	3.34	0.81	179	113.5	Assymptomatic	9.1	Adenoma
4	57/M	3.26	0.85	77	37.1	Nephrolithiasis	4.9	Adenoma
5	63/M	4.23	0.90	95	67.0	Nephrolithiasis	5.8	Adenoma
6	53/F	3.21	0.69	139	34.1	Pancreatitis Osteoporosis	10.1	Adenoma
7	63/F	3.26	1.00	80	83.5	Constipation Nephrolithiasis	8.7	Adenoma
8	53/F	3.85	0.64	194	99.2	Osteoporosis Nephrolithiasis/MEN1	15.6	Adenoma
9	48/M	3.06	0.68	171	28.5	Nephrolithiasis	3.7	Adenoma
10	63/F	3.00	0.51	204	50.3	Nephrolithiasis	5.3	Adenoma
11	28/F	4.00	0.69	173	176.0	Nephrolithiasis Pancreatitis	4.2	Carcinoma
12	58/M	3.22	0.56	405	40.4	Polyuria Osteoporosis	6.0	Adenoma
13	37/M	3.00	0.89	73	36.5	Constipation Nephrolithiasis/MEN1	4.1	Hyperplasia
14	60/M	3.59	0.60	142	40.8	Confusion	5.8	Adenoma
15	17/F	3.14	0.40	3046	89.8	Fractures Osteoporosis	32.4	Adenoma
16	24/M	2.60	0.60	142	63.7	Abdominal pain	3.9/1.0	Hyperplasia
17	51/M	3.03	0.57	90	56.8	Nephrolithiasis	3.5	Adenoma
18	52/F	2.77	0.50	1396	87.8	Constipation Bone pain	6.9	Atypical adenoma
19	59/M	3.21	0.56	143	41.2	Assymptomatic	7.6	Adenoma
20	39/M	4.64	0.66	388	176.6	Lethargy Polyuria	14.6	Adenoma
21	78/F	3.61	0.67	146	88.2	Confusion Osteoporosis	38.0	Carcinoma

Abbreviations: M, male; F, female; ALP, alkaline phosphatase; iPTH, intact parathyroid hormones; HPE, histopathological examination; MEN, multiple endocrine neoplasia.

of atypical parathyroid adenoma with focal capsular and perivascular invasion occurred in a 52-year-old female with serum calcium of 2.77 mmol/L, serum iPTH of 87.8 pmol/L and tumour size of 6.9 g.

Two cases were associated with Multiple Endocrine Neoplasm 1 (MEN1), each showed histopathological features of parathyroid hyperplasia with tumor size of 15.6 g and 4.1 g, respectively (Figures 1-4).

DISCUSSION

Differentiating giant parathyroid adenoma and parathyroid carcinoma is a diagnostic challenge. It is important to determine the risk of parathyroid carcinoma in all giant parathyroid tumour as this will determine the surgical approach of the tumour, including the resection margin and the possibility of ipsilateral thyroidectomy in the presence of nodular thyroid disease.

Giant parathyroid adenoma and parathyroid cancer share some of the common characteristics including significantly large tumour size, higher serum calcium and higher iPTH levels.^{3,4}

One of the distinct properties of giant parathyroid adenoma is it can be asymptomatic³ as presented by two cases of giant parathyroid adenoma despite high calcium and large

adenoma. Thus, it can be concluded that in patients with giant parathyroid tumours with significantly high serum calcium, in the absence of symptoms, the likely diagnosis is giant parathyroid adenoma rather than parathyroid cancer.⁵ However, this subject requires further evaluation.

Parathyroid carcinoma patients are frequently symptomatic with more severe symptoms.⁴ Two cases with parathyroid cancer presented with severe symptoms requiring admission with significantly high calcium of 3.61 mmol/L and 4.0 mmol/L, with one of them having the largest tumour in our series weighing 38 g.

It is important to differentiate the clinical presentations of both conditions prior to surgery as fine needle aspiration is not recommended due to low discriminatory capacity and risk of dissemination.^{5,6} Absence of adjacent structural invasion and distant metastases made the diagnosis even more challenging. Ultrasound plays an important part in discriminating giant parathyroid adenoma and parathyroid cancer as parathyroid cancers have lobulated and heterogenous appearance but giant adenomas have smooth borders and homogenous echogenicity.⁷ The depth/width ratio is greater than 1 in 95% of parathyroid cancers and less than 1 in 94% of giant adenomas.⁷

Only histopathology examinations will confirm parathyroid carcinoma. Presence of dense fibrous bands,

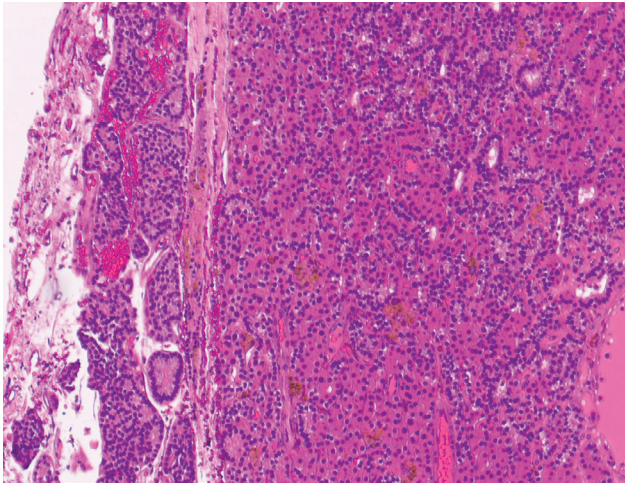

Figure 1. Case 21. Neoplastic cells arranged in compactly arranged trabecular pattern and pseudo-follicular configurations. The tumor cells are extending beyond the capsule into the attached adipose tissue (H&E, 40x).

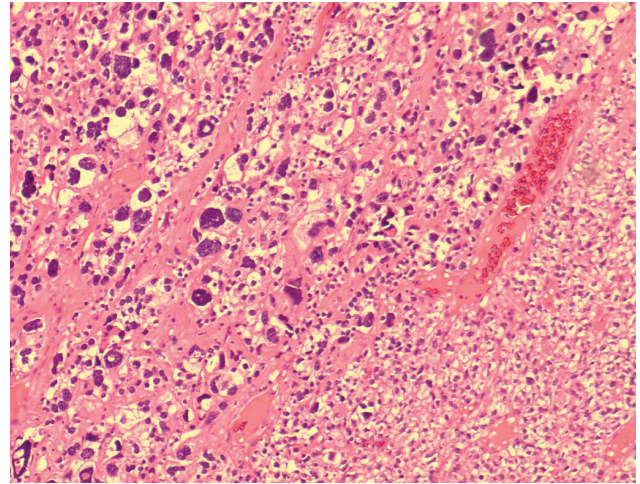

Figure 3. Case 15. Tumour cells with clear cytoplasm that are arranged in sheets and cords traversed by delicate blood vessels (right lower) and some cells with bizarre enlarged nuclei (left) (H&E, 100x).

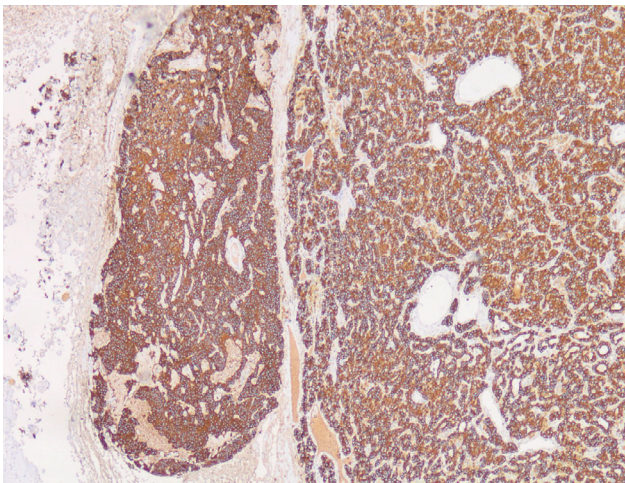

Figure 2. Case 21. Immunohistochemical studies chromogranin stain shows the tumour cells are expressing chromogranin (40x).

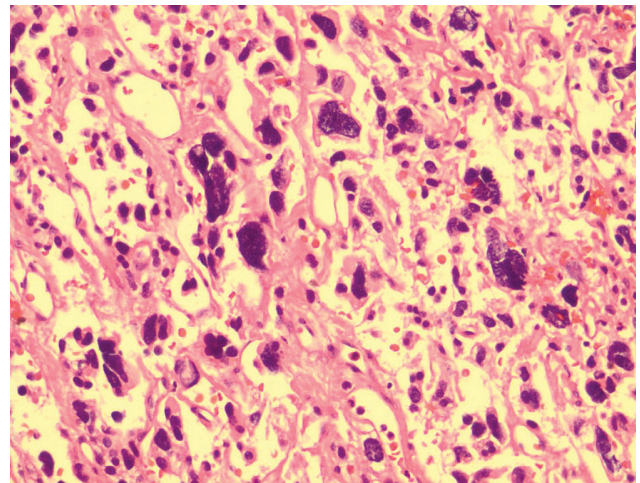

Figure 4. Case 15. Tumour cells exhibit enlarged hyperchromatic nuclei (H&E, 400x).

trabecular architecture, vascular and capsular invasion, and mitotic activity are proposed morphology criteria to identify parathyroid carcinoma although sensitivity and specificity of each isolated criterion is limited.⁸ Loss of staining for parafibromin and Ki-67 of more than 5% are good indicators for parathyroid carcinoma.⁹

Another entity that is described in this case series is atypical parathyroid adenoma. Atypical parathyroid adenoma is defined by a group of intermediate form of parathyroid neoplasms of uncertain malignant potential which show some atypical histological features that represent a challenge for the differential diagnosis with parathyroid carcinomas.¹⁰ The described atypical features include solid growth pattern, fibrous bands, and cellular atypia.¹⁰ In our featured case, the atypical features are presence of focal capsular and perivascular invasion.

In contrast to parathyroid carcinoma, atypical parathyroid adenoma has no evidence of local invasion or metastases.¹⁰ The outcome of patients with atypical para-

thyroid adenoma are less severe compared to patients with parathyroid carcinoma.¹⁰ Reported median size and weight of atypical parathyroid adenomas by Cetani et al., are 2.5 cm (range 0.7–7.2 cm) and 4.15 g (range 0.3–101 g),¹⁰ which is more than the weight definition of giant parathyroid adenoma (Table 2). Interestingly, O'Neal et al., reported that presence of atypical parathyroid adenoma was significantly higher than that of carcinoma among tumors weighting ≥ 2 g (17.5% vs 1.3%, $P < 0.05$).¹¹

Study Limitations

Our case series is limited by the information gained from the electronic medical record review. Prospective case study is the optimal research methodology to further assess the differentiating criteria, the proper diagnostic approaches prior to surgery and the outcome of the approaches for better understanding of giant parathyroid adenoma and parathyroid carcinoma.

The major issue in this case series is the ethical considerations during electronic medical record review

Table 2. Clinical, radiographic and histomorphological features comparing giant parathyroid adenoma and parathyroid carcinoma

Criteria	Giant parathyroid adenoma	Parathyroid carcinoma
Clinical Features		
Symptomatology	Can be asymptomatic	Frequently symptomatic with severe symptoms
Tumour Size	Large	Large
Serum Calcium	High	High
Serum iPTH	High	High
Ultrasonography		
Features	Smooth borders and homogenous echogenicity	Lobulated and heterogenous appearance
Depth/width ratio	Less than 1	Greater than 1
Histomorphologic features		
	Well circumscribed, with thin fibrous capsule, absent of fat cells within the mass, absent of lobular pattern ¹²	Dense fibrous bands, trabecular architecture, vascular and capsular invasion and mitotic activity
Staining for parafibromin	Present	Loss
Ki-67	Less than 5%	More than 5%

and publication as there were no consent procurement from all the patients. No identifiable information was exposed. However, we had obtained approval for the publication of this case series from our local institutional review board as stated above.

CONCLUSIONS

It is important to differentiate giant parathyroid adenoma and parathyroid cancer as the clinical diagnosis will determine further surgical intervention and approach. Presence and severity of symptoms, serum calcium level, iPTH level and ultrasound features are vital aspects in discriminating giant parathyroid adenoma and parathyroid cancer prior to surgery.

Acknowledgment

The authors would like to thank the Director General of Health Malaysia for the permission to publish this paper.

Ethical Consideration

Patient consent was not obtained during the course of electronic medical record review. The authors sought ethical clearance from the National Institute of Health, Malaysia (Ref : NIH.800-4/4/1 Jld. 82 (24) to conduct the study and publish the case series.

Statement of Authorship

All certified fulfilment of ICMJE authorship criteria.

Author Disclosure

The authors declared no conflict of interest.

Funding Source

None.

References

- Gauger PG, Doherty GM, Parathyroid gland. In: Townsend CM, Evers BM, Beauchamp RD, Maddox KL, eds. Sabiston's textbook of surgery, 17th ed. Saunders/Elsevier, Philadelphia;2004.
- Fraser WD. Hyperparathyroidism. *Lancet*. 2009;374(9684):145–58. PMID: 19595349. [https://doi.org/10.1016/S0140-6736\(09\)60507-9](https://doi.org/10.1016/S0140-6736(09)60507-9).
- Spanheimer PM, Stoltze AJ, Howe JR, Sugg SL, Lal G, Weigel RJ. Do giant parathyroid adenomas represent a distinct clinical entity? *Surgery*. 2013 154(4):714-9. PMID: 23978594. PMID: PMC3787983. <https://doi.org/10.1016/j.surg.2013.05.013>.
- Wynne AG, van Heerden J, Carney JA, Fitzpatrick LA. Parathyroid carcinoma: Clinical and pathologic features in 43 patients. *Medicine (Baltimore)*. 1992;71(4):197–205. PMID: 1518393.
- Castro MA, López AA, Fraguero LM, García NP. Giant parathyroid adenoma: Differential aspects compared to parathyroid carcinoma. *Endocrinology Diabetes Metab Case Rep*. 2017;17-0041. <https://doi.org/10.1530/EDM-17-0041>.
- Kassahun WT, Jonas S. Focus on parathyroid carcinoma. *Int J Surg*. 2011;9(1):13-9. PMID: 20887820. <https://doi.org/10.1016/j.ijssu.2010.09.003>.
- Hara H, Igarashi A, Yang Y, et al. Ultrasonographic features of parathyroid carcinoma. *Endocrine J*. 2001;48(2):213–7. PMID: 11456270. <https://doi.org/10.1507/endocrj.48.213>.
- Smith JF, Coombs RRH. Histological diagnosis of carcinoma of the parathyroid gland. *J Clin Pathol*. 1984;37(12):1370–8. PMID: 6511982. PMID: PMC499033. <https://doi.org/10.1136/jcp.37.12.1370>.
- Karaarslan S, Yurum FN, Kumbaraci BS, et al. The role of parafibromin, galectin-3, HBME-1 and ki-67 in the differential diagnosis of parathyroid tumors. *Oman Med J*. 2015;30(6):421–7. PMID: 26675091. PMID: PMC4678448. <https://doi.org/10.5001/omj.2015.84>.
- Cetani F, Marcocci C, Torregrossa L, Pardi E. Atypical parathyroid adenoma: Challenging lesions in the differential diagnosis of endocrine tumors. *Endocr Relat Cancer*. 2019;26(7):R441-64. PMID: 31085770. <https://doi.org/10.1530/ERC-19-0135>.
- O'Neal P, Mowschenson P, Connolly J, Hasselgren PO. Large parathyroid tumours have an increased risk of atypia and carcinoma. *Am J Surg*. 2011; 202(2):146-50. PMID: 21256474. <https://doi.org/10.1016/j.amjsurg.2010.06.003>.
- Ghandur-Mnaymneh L, Kimura N. The parathyroid adenoma. A histopathologic definition with a study of 172 cases of primary hyperparathyroidism. *Am J Pathol*. 1984;115(1):70-83. PMID: 6711681. PMID: PMC1900356.

Authors are required to accomplish, sign and submit scanned copies of the JAFES Author Form consisting of: (1) Authorship Certification, that authors contributed substantially to the work, that the manuscript has been read and approved by all authors, and that the requirements for authorship have been met by each author; (2) the Author Declaration, that the article represents original material that is not being considered for publication or has not been published or accepted for publication elsewhere, that the article does not infringe or violate any copyrights or intellectual property rights, and that no references have been made to predatory/suspected predatory journals; (3) the Author Contribution Disclosure, which lists the specific contributions of authors; (4) the Author Publishing Agreement which retains author copyright, grants publishing and distribution rights to JAFES, and allows JAFES to apply and enforce an Attribution-Non-Commercial Creative Commons user license; and (5) the Conversion to Visual Abstracts (*optional for original articles only) to improve dissemination to practitioners and lay readers. Authors are also required to accomplish, sign, and submit the signed ICMJE form for Disclosure of Potential Conflicts of Interest. For original articles, authors are required to submit a scanned copy of the Ethics Review Approval of their research as well as registration in trial registries as appropriate. For manuscripts reporting data from studies involving animals, authors are required to submit a scanned copy of the Institutional Animal Care and Use Committee approval. For Case Reports or Series, and Images in Endocrinology, consent forms, are required for the publication of information about patients; otherwise, appropriate ethical clearance has been obtained from the institutional review board. Articles and any other material published in the JAFES represent the work of the author(s) and should not be construed to reflect the opinions of the Editors or the Publisher.