

# SCIENTIFIC REPORTS



OPEN

## KRAS<sup>G12D</sup> and TP53<sup>R167H</sup> Cooperate to Induce Pancreatic Ductal Adenocarcinoma in *Sus scrofa* Pigs

Daniel R. Principe<sup>1</sup>, Nana Haahr Overgaard<sup>2,3</sup>, Alex J. Park<sup>4</sup>, Andrew M. Diaz<sup>4</sup>, Carolina Torres<sup>4</sup>, Ronald McKinney<sup>4</sup>, Matthew J. Dorman<sup>4</sup>, Karla Castellanos<sup>4</sup>, Regina Schwind<sup>5</sup>, David W. Dawson<sup>6</sup>, Ajay Rana<sup>7</sup>, Ajay Maker<sup>7</sup>, Hidayatullah G. Munshi<sup>8</sup>, Lauretta A. Rund<sup>3,9</sup>, Paul J. Grippo<sup>4</sup> & Lawrence B. Schook<sup>3,5</sup>

Although survival has improved in recent years, the prognosis of patients with advanced pancreatic ductal adenocarcinoma (PDAC) remains poor. Despite substantial differences in anatomy, physiology, genetics, and metabolism, the overwhelming majority of preclinical testing relies on transgenic mice. Hence, while mice have allowed for tremendous advances in cancer biology, they have been a poor predictor of drug performance/toxicity in the clinic. Given the greater similarity of *sus scrofa* pigs to humans, we engineered transgenic *sus scrofa* expressing a LSL-KRAS<sup>G12D</sup>-TP53<sup>R167H</sup> cassette. By applying Adeno-Cre to pancreatic duct cells *in vitro*, cells self-immortalized and established tumors in immunocompromised mice. When Adeno-Cre was administered to the main pancreatic duct *in vivo*, pigs developed extensive PDAC at the injection site hallmarked by excessive proliferation and desmoplastic stroma. This serves as the first large animal model of pancreatic carcinogenesis, and may allow for insight into new avenues of translational research not before possible in rodents.

Genetically modified mouse models have revolutionized cancer research, allowing for faithful and reproducible histotypes closely representing those observed in human patients. This is particularly true in recent years, largely attributed to the availability of mix-and-match systems such as Cre/lox and tTA/TRE<sup>1</sup>. These respective technologies continue to provide tissue specific recombination and gene inducibility, while allowing for more clinically relevant models of non-syndromic cancers. By employing such model systems, mice have offered invaluable and unprecedented insight into the etiology of diseases that generally present in late stages, such as pancreatic ductal adenocarcinoma (PDAC)<sup>2</sup>. However, while mice have inarguably allowed for tremendous advances in cancer, they have considerable limitations as a disease model due to vastly different physiology<sup>3</sup>, and the conceptual leap from mouse to human has been a culprit in the failure of many promising preclinical therapies.

The most obvious of these limitations is the mouse anatomy. The average human is roughly 2,500–3,000 times the size of an average mouse, severely limiting the use of mice for studies focused on surgical or radiologic interventions. Importantly, the domestic pig (*sus scrofa*) is now emerging as a viable model for cancer and many other human diseases. While the mouse (*Mus musculus*) genome is approximately 14% smaller than that of humans (2.5 Gb compared to 2.9 Gb)<sup>4</sup>, the *sus scrofa* genome is more similar at 2.7 Gb<sup>5,6</sup>. Furthermore, the linkage conservation between humans and pigs is considerably more extensive than that between humans and mice<sup>7</sup>. As a result, pigs are more closely related to humans with respect to anatomy, physiology, and immunology<sup>8</sup>, and have the potential to more accurately represent a variety of human diseases, particularly those affecting the pancreas.

<sup>1</sup>Medical Scientist Training Program, University of Illinois College of Medicine, Chicago, IL, USA. <sup>2</sup>Department of Immunology and Vaccinology, National Veterinary Institute, Technical University of Denmark Copenhagen, Copenhagen, Denmark. <sup>3</sup>University of Illinois Department of Animal Sciences, Urbana-Champaign, IL, USA. <sup>4</sup>Department of Medicine, University of Illinois at Chicago, Chicago, IL, USA. <sup>5</sup>Department of Radiology, University of Illinois at Chicago, Chicago, IL, USA. <sup>6</sup>Department of Pathology and Laboratory Medicine, Jonsson Comprehensive Cancer Center, David Geffen School of Medicine at UCLA, Los Angeles, California, USA. <sup>7</sup>Department of Surgery, University of Illinois at Chicago, Chicago, IL, USA. <sup>8</sup>Department of Medicine, Northwestern University, Chicago, IL, USA. <sup>9</sup>Institute for Genomic Biology, University of Illinois, Urbana-Champaign, IL, USA. Paul J. Grippo and Lawrence B. Schook contributed equally. Correspondence and requests for materials should be addressed to P.J.G. (email: pgrippo@uic.edu) or L.B.S. (email: schook@illinois.edu)

The porcine pancreas is far more human-like than that of rodents, with comparable anatomical orientation and localization<sup>9</sup>. For instance, pig pancreata generally exhibit three distinct lobes, with the duodenal lobe corresponding to the head of the human pancreas, the connecting lobe being analogous to the uncinata process, and the splenic lobe corresponding to the tail/body of the pancreas<sup>9</sup>. In light of these many similarities, modeling pancreatic cancer in pigs would provide the opportunity to conduct surgical and radiologic studies never before possible, and may offer additional insight into disease pathogenesis due to the size and composition of the gland.

Currently, the most widely used mouse model of pancreatic cancer consists of concurrent KRAS<sup>G12D</sup> and TP53<sup>R167H</sup> mutations targeted to the exocrine pancreas under the Pdx-1 promoter<sup>10</sup>. This model (KPC) has been used extensively and is considered a gold standard within the field. We sought to generate a similar histotype in *sus scrofa* pigs to provide a more physiologically and anatomically relevant model. We first generated pigs harboring analogous KRAS<sup>G12D</sup> and TP53<sup>R167H</sup> mutations, which are observed in approximately 95% and 50% of human PDAC patients respectively<sup>11,12</sup>. After demonstrating the ability of these transgenes to induce adenocarcinomatous transformation of pig duct cells *ex vivo*, we administered an Adenoviral Cre Recombinase (Adeno-Cre) to the pig pancreas *in vivo*. Following refinement of the delivery system, these mutations successfully induced pancreatic neoplasms and cancer in the pig, providing the first documented large animal model of pancreatic carcinoma.

## Materials and Methods

**Transgenesis.** LSL-KRAS<sup>G12D</sup>-TP53<sup>R167H</sup> pigs were generated as previously described<sup>13</sup>.

**Pigs and *In Vivo* Imaging.** All animal procedures were approved by the University of Illinois Institutional Animal Care and Use Committee. All pigs used were of the LSL-KRAS<sup>G12D</sup>-TP53<sup>R167H</sup> transgenic line. LSL-KRAS<sup>G12D</sup>-TP53<sup>R167H</sup> pigs were dosed with  $4 \times 10^9$  PFU of Ad5CMVCre-eGFP (Adeno-Cre), either directly into the body of the pancreas or into the pancreatic duct pushed toward the pancreas. For all cases the pancreas was accessed surgically through a ventral midline incision. Anesthesia was induced with TKX (Telazol, Ketamine, Xylazine), intubated and maintained in a surgical plane of anesthesia with Isoflurane.

Following recovery, all animals were monitored for general health, weight and periodic blood chemistry evaluation. For euthanasia, each animal was sedated and euthanized with sodium pentobarbital overdose (Fatal plus 10 cc/100 lbs.). All animals underwent gross and histopathologic evaluation. Tissues were then collected and subject to gross and histopathologic analysis.

For *in vivo* imaging, animals were sedated as described previously and 120 ml of the contrast agent Iohexal (Omnipaque) was delivered intravenously, allowing for visualization of potential pathologies by contrast computed tomography (CT). Scans were limited to the cranial abdomen.

**Cell Culture.** The pancreas from a two-month old female pig was collected and immediately cut into 1 mm<sup>3</sup> pieces in ice cold DMEM/F12 media with 20% animal serum complex, penicillin (100 units/mL), and streptomycin (100 µg/mL). Tissue was transferred to 50 ml conical tubes and washed with cold media and transferred to a sterile hood. Tissues were washed again and incubated with Collagenase Ia (1 mg/ml) and 0.25 mg/ml of trypsin inhibitor for five minutes at 37 °C. The Collagenase reaction was quenched with PBS with 20% animal serum complex and the cells washed. The reaction was similarly quenched with PBS with 20% animal serum complex and the cells washed in fresh culture media with 20% heat-inactivated fetal bovine serum (FBS), penicillin (100 units/mL), and streptomycin (100 µg/mL). The cells were then seeded on six well plates and allowed to adhere. Once the cells were seeded, they were infected with Adeno-Cre at a 200 to 500 MOI. The media was changed after six hours and cells maintained at 37 °C with 5% CO<sub>2</sub>.

**Mice.**  $5 \times 10^6$  PORC1 cells suspended in 100 µl of Matrigel (BD Biosciences, San Diego, CA, USA) and injected subcutaneously into 3 SCID mice (NOD.CB17-Prkdcscid/JAX, Bar Harbor, ME, USA). Tumor growth data was monitored for up to 100 days. SQ tumors were routinely measured and overall health was assessed by weight and visual inspection. Mice were sacrificed by cervical dislocation, and tissues collected and subject to histopathology. All animal procedures were approved by the University of Illinois Institutional Animal Care and Use Committee.

**RT-PCR.** RNA was extracted using Trizol (Fischer-Scientific, Waltham, MA). Quantity/quality was evaluated by spectrophotometer (Nanogen Inc, San Diego, CA) and integrity confirmed via gel electrophoresis. cDNA was then synthesized using the High-Capacity cDNA Reverse Transcription Kit per manufacturer specifications (Fischer-Scientific, Waltham, MA) and rtPCR was conducted with SYBR Green and commercially available TP53<sup>R167H</sup> and GAPDH primers (Fischer-Scientific, Waltham, MA). CAG-F: 5'-TCATATGCCAAGTACGCCCC-3'; CAG-R: 5'-CCCCATCGCTGCACAAAATA-3'; TP53-F: 5'-TGGCTC TCCTCAAGCGTATT-3'; TP53-R: 5'-ATTTTCATCCAGCCAGTTTCG-3'. Bands displayed were run as shown and without modification.

**Histology, immunohistochemistry, and immunofluorescence/immunocytochemistry.** LSL-KRAS<sup>G12D</sup>-TP53<sup>R167H</sup> pigs were euthanized and subjected to pathological examination the pancreas, small intestine, liver, bile duct, lymph nodes, spleen, omentum, colon, thyroid, lung, heart, kidneys, diaphragm, esophagus, bladder, and stomach. Similarly, mice were sacrificed via cervical dislocation and xenograft tumors collected. Tissues were fixed in 10% formalin, paraffin-embedded, and sections at 4 µm interval were cut from each tissue, and stained with H&E, trichrome (Sigma Aldrich, St. Louis, MO), or via immunohistochemistry (IHC)/immunofluorescence (IF).

For IHC, slides were deparaffinized and heated in a pressure cooker using DAKO retrieval buffer (DAKO, Carpinteria, CA). Endogenous peroxidases were quenched in DAKO peroxidase block for 20 min. Tissues were blocked with 0.5% BSA in PBS for 30 min and exposed a primary antibodies against RAS<sup>G12D</sup> (NewEast Biosciences, King of Prussia, PA), PCNA (Santa Cruz, Santa Cruz, CA), αSMA, Synaptophysin, Pancreatic

amylase (abcam, Cambridge, MA), Vimentin, E-Cadherin, mutant P53, and pERK (Cell Signaling, Danvers, MA) at 1:50–1:400 overnight at 4 °C. Slides were developed using an HRP-conjugated secondary antibody followed by DAB substrate/buffer (DAKO).

For IF, slides were deparaffinized and heated in a pressure cooker using DAKO retrieval buffer (DAKO, Carpinteria, CA). Endogenous peroxidases were quenched in DAKO peroxidase block for 20 min. Tissues were blocked with 0.5% BSA in PBS for 30 min and exposed a primary antibodies against CK19 (University of Iowa Hybridoma Bank, Iowa City, IA), pPancreatic amylase,  $\alpha$ SMA, PCNA, (Santa Cruz), Vimentin, or pERK (Cell Signaling) at 1:100 overnight at 4 °C. Slides were visualized using an Alexaflour-488 or 594 conjugated secondary (abcam).

For cultured cells, cells were grown on chamber slides and fixed with ice-cold methanol at –20 °C for 10 minutes. Cells were blocked for 1 hour at room temperature with 0.5% BSA in PBS, and incubated with primary antibodies against CK19 (University of Iowa Hybridoma Bank), E-Cadherin, pERK, (Cell Signaling) or PCNA (Santa Cruz) at 1:50–100 overnight at 4 °C. Slides were visualized using an Alexaflour-488 or 594 conjugated secondary antibody (abcam).

**Western blot and immunoprecipitation/RBD Assay.** Cell or tissue lysates were lysed in 4% SDS buffer followed by needle homogenization. Equal amounts of protein (15–40  $\mu$ g) were mixed with loading dye, boiled for 8 min, separated on a denaturing SDS–PAGE gel and transferred to a PVDF membrane. The membrane was blocked in 5% milk/TBS/0.1% Tween for 1 h and incubated with antibodies against pERK, ERK, Vimentin, (Cell Signaling, Danvers, MA, USA),  $\alpha$ SMA (abcam),  $\beta$ -Actin (Santa Cruz Biotech, Santa Cruz, CA, USA). The membrane was washed with TBS-0.1% Tween and then incubated with HRP conjugated secondary antibody (Santa Cruz Biotech) at room temperature for 1 h and rewashed. Protein bands were visualized by an enhanced chemiluminescence method (Thermo, Waltham, MA, USA) and resolved digitally per the manufacturer's specifications. For RAS activation assay, a standard kit was purchased and used per manufacturer specification (Thermo). All experiments were performed in triplicate unless otherwise specified.

**Flow cytometry.** Cultured pancreas cells were seeded into a round-bottom 96-well plate, washed in PBS, and stained with anti-RAS<sup>G12D</sup> antibody (New East Biosciences) 1:100 in PBS with 1% BSA over ice for 20 minutes. Cells were analyzed with a BD Fortessa. All flow plots correspond to size appropriate single cells and are representative of 100,000 events unless otherwise stated.

**Study approval.** All experiments involving the use of mice were performed following protocols approved by the Institutional Animal Care and Use Committee at the University of Illinois. Patient slides and information was obtained in a de-identified fashion from the Northwestern University Pathcore, following local IRB approval. All patients offered informed consent for study participation. All methods were performed in accordance with the relevant guidelines and regulations

## Results

**KRAS and TP53 mutations induce metastatic behavior in porcine pancreatic duct cells.** To assess the viability of *loxP*-STOP-*loxP* (LSL)-KRAS<sup>G12D</sup>-TP53<sup>R167H</sup> pigs as a potential model of PDAC, we first compared the microscopic anatomy of the human, murine, and porcine pancreas. Despite the described structural differences, we found that the gland histology was remarkably similar among the three species (Fig. S1). In light of these similarities, we next euthanized a 2-month-old female LSL-KRAS<sup>G12D</sup>-TP53<sup>R167H</sup> pig and removed the pancreas gland. We then extracted and digested the main pancreatic duct to isolate duct cells, and infected them with  $1 \times 10^6$  units of Adeno-Cre *in vitro*. Cells displayed normal ductal morphology and negligible proliferation 24 hours after transduction. However, 7 days following transduction, LSL-KRAS<sup>G12D</sup>-TP53<sup>R167H</sup> expressing duct cells had self-immortalized, now displaying spindle shaped morphology consistent with malignant transformation (Fig. 1A). Additionally, transduced cells also demonstrated robust expression of the TP53<sup>R167H</sup> transcript/protein (Figs 1B,C and S2A), as well as the mutant RAS<sup>G12D</sup> protein as determined by immunocytochemistry and verified by both western blot and flow cytometry (Figs 1D,E and S2A). These transformed cells, named Porcine Carcinoma 1 (PORC1), strongly expressed E-cadherin and CK19, affirming their ductal lineage. Consistent with a tumorigenic phenotype, PORC1 cells also displayed increased RAS activation, as well as strong expression of the KRAS effector pERK1/2 and proliferation surrogate PCNA (Figs 1F and S2B).

We next injected  $5\text{--}10 \times 10^6$  PORC1 cells either subcutaneously (SQ) or intraperitoneally (IP) into SCID mice (N = 7 per group). Mice with SQ injection developed large masses under the skin at each injection site (Fig. S3A), while mice with IP injection developed several large focal plaques on the abdominal viscera that were easily palpable (Fig. 1G). SQ tumors were routinely measured and overall health was assessed by weight (Fig. S3B). Like human PDAC, these tumors had a dense, cellular stroma, with cancer cells staining for E-cadherin, indicating an epithelial origin. These epithelial cells were distinct from the fibrous component, which was evaluated by Masson's Trichrome staining. Furthermore, like the PORC1 cells *in vitro*, xenograft tumors were highly positive for CK19, affirming a ductal lineage and expressed mutant RAS<sup>G12D</sup>. Also consistent human PDAC tumors, the stroma had strong expression of  $\alpha$ SMA, a marker of pancreatic stellate cells (Figs 1G and S3A).

**Restriction of Adeno-Cre to the Main Pancreatic Duct Leads to a Predominantly Pancreatic Ductal Adenocarcinoma Histotype.** Given the sufficiency of KRAS<sup>G12D</sup> and TP53<sup>R167H</sup> mutations to transform pancreatic duct cells *in vitro*, we initiated autochthonous porcine pancreatic tumor formation *in vivo*. Our first attempts of intraparenchymal delivery of Adeno-Cre resulted in a mixed histotype of leiomyosarcoma and duct-derived neoplasms akin to those seen in human patients (N = 3, Figs S4 and S5, and Supplementary Results). Given the presence of clinically relevant pancreatic neoplasms, we next attempted to recreate the described duct-derived pancreas histotype while avoiding the leiomyosarcoma phenotype observed in our initial experiments. Therefore, we repeated the above experiment focusing on transformation of ductal





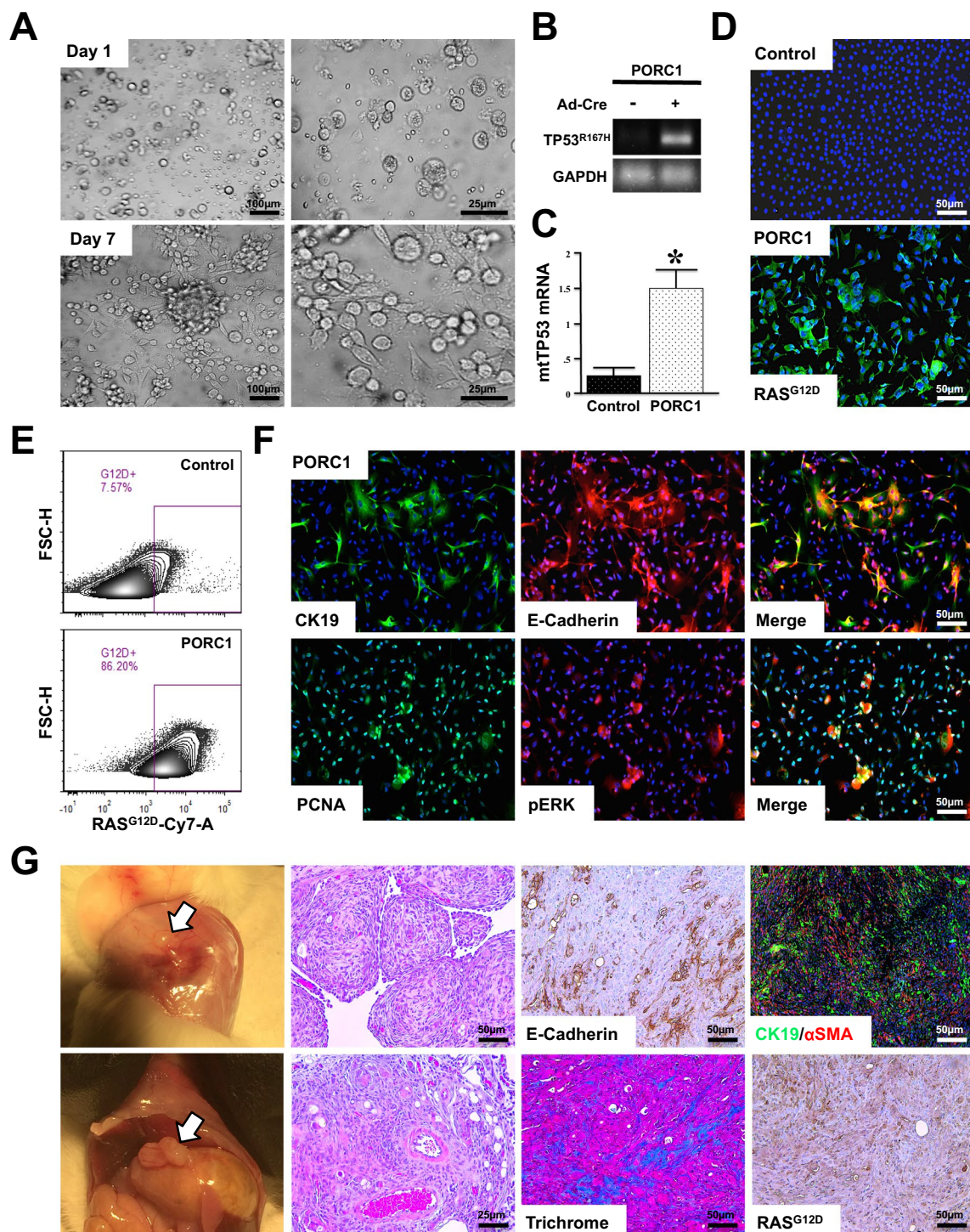

**Figure 1.** Concomitant *KRAS*<sup>G12D</sup> and *TP53*<sup>R167H</sup> Mutations Induce Metastatic behavior in Porcine Pancreatic Duct Cells *ex vivo*. (A) Primary pancreatic duct cells were isolated, placed into culture, and incubated with  $1 \times 10^6$  units of Adenoviral-Cre. After 7 days the cells, designated Porcine Carinoma 1 or PORC1, self-immortalized and displayed more spindle shaped morphology (B,C) PORC1 cells were evaluated by RT-PCR for the *TP53*<sup>R167H</sup> transcript. (D,E) Mutant *RAS*<sup>G12D</sup> expression in PORC1 cells was confirmed using immunocytochemistry and flow cytometry. (F) PORC1 cells were validated using immunocytochemistry for the duct marker CK19, epithelial marker E-cadherin, as well as proliferation surrogate PCNA and the *RAS* effector pERK. (G)  $5 \times 10^6$  PORC1 cells were injected intraperitoneally into severe combined immunodeficient (SCID) mice. After 16 days, the mice presented with gross tumors at the site of injection, which were sectioned and stained with H&E, Masson's Trichrome, or via immunohistochemistry for E-cadherin, CK19/ $\alpha$ SMA, and *RAS*<sup>G12D</sup> (N = 7).

epithelial cells rather than mesenchyme by surgically injecting  $4 \times 10^9$  units of Adeno-Cre directly into the main pancreatic duct.

One year following injection, there were no overt signs of illness or pancreatic insufficiency as observed in the previous cohort. Similarly, contrast-enhanced computed tomography (CT) showed no evidence of gross tumor formation at the injection site or near the pancreas. Additionally, the hepatobiliary tract, spleen, liver, and regional lymph nodes appeared normal with no sign of lesions. The stomach was moderately filled with gas and fluid with a mild amount of hyper-attenuating material in the dependent region of the fundus, though there was no clear sign of overt abnormality (Fig. S6A). Furthermore, upon euthanasia, the pancreas displayed no overt signs of sarcoma and had three distinct lobes. However, on dissection, the main pancreatic duct was large and firm with several large, nodular tumors with a pronounced fibrous component at the site of cannulation (Fig. S6B).

Tumors were then fixed and sectioned, and compared directly to human PDAC samples. Upon histological evaluation of several geographically separate areas, porcine tumors consistently displayed morphological features consistent with human PDAC (Fig. 2A,B). In addition to having no evidence of sarcoma or smooth muscle abnormality, there were several areas consisting of luminal masses with considerable cellular atypia and invasion through the basement membrane (Fig. 2B). Like human PDAC, these lesions were accompanied by a dense and desmoplastic tumor stroma rich with leukocytes (Fig. 2A,B).

Consistent with a PDAC phenotype, porcine tumor sections were positive for both E-cadherin and CK19 (Fig. 2C). Though the predominant histotype was derived from exocrine pancreas, there were distinct and geographically separate areas that appeared to have a phenotype more similar to pancreatic neuroendocrine tumors (PNET). We therefore compared these areas directly to human PNET sections, and found that they shared several histological features, including a less pronounced desmoplastic tumor stroma (Fig. S7A,B) and stained positive for the neuroendocrine marker Synaptophysin (Fig. S7C).

**LSL-KRAS<sup>G12D</sup>-TP53<sup>R172H</sup>-Induced PDAC Displays Excessive Proliferation.** To assess changes in KRAS activity, we first performed a RAS activation assay using control and tumor tissues. As expected, in PDAC tissues, KRAS protein had increased GTP binding ratio compared to control tissues, and exhibited robust expression of KRAS<sup>G12D</sup> and P53<sup>R172H</sup> proteins. These were accompanied by enhanced ERK activation as determined by western blotting (Fig. S8) and confirmed by immunohistochemistry, localizing pERK to areas suspect for PDAC (Figs 3A and S9A). These areas also stained strongly for PCNA, a surrogate marker of cell proliferation (Figs 3B and S9B), whereas adjacent normal tissue had little to no PCNA staining (data not shown). To affirm that these proliferating regions were indeed those previously identified as PDAC, we dual-stained tissues for both the ductal marker CK19 and PCNA. Regions proliferating most strongly were also CK19 positive, indicative of PDAC (Fig. 3C). Similarly, areas suspect for PNET also displayed robust ERK activation as well as PCNA staining, further suggesting the presence of endocrine-derived neoplasms (Fig. S7D).

**Porcine PDAC Develops a Desmoplastic Stroma Analogous to Human Patients.** As the pancreatic cancer stroma is not only a near uniform histological feature but also a key component of disease progression and chemo-resistance<sup>14,15</sup>, we analyzed the tumor microenvironment of both human and porcine PDAC sections. As expected, all human PDAC samples examined had a dense, desmoplastic tumor stroma that stained positive with Masson's Trichrome (Fig. 4A). Porcine tumors were similarly desmoplastic with increased Collagen IA expression (Fig. S8) and also stained positive with Masson's Trichrome (Fig. 4B). Similarly, expression of the mesenchymal marker Vimentin was increased (Fig. S8) and localized exclusively to the tumor stroma (Fig. 4C). As pancreatic stellate cells are considered the critical mediator of tumor-associated fibrosis<sup>16</sup>, we next assessed tumor sections for expression of  $\alpha$ SMA, which was also localized to the stroma and was associated with areas of CK19-positive PDAC (Fig. 4D).

## Discussion

The poor survival associated with pancreatic cancer stems largely from the fact that most patients initially present with highly advanced disease. As most of these patients are not candidates for surgical intervention and there is no effective pharmacological therapy, there is an urgent need to develop new therapeutic approaches. To do so, investigators have relied almost exclusively on genetically engineered mouse models. For example, the Pdx promoter has been used to drive Cre expression in the progenitor cells of the pancreas, which when crossed to a *loxP-STOP-loxP* (LSL) cassette resulted in a faithful recapitulation of the more common PanIN histotype<sup>17</sup>. Combining this model with an LSL-TP53<sup>R172H</sup> cassette resulted in a metastatic model of PDAC with histology closely resembling that observed in human patients<sup>10</sup>. These KPC mice have been favored by a number of investigators for this reason, and have provided a reliable and accurate model of human PDAC for over a decade. However, despite the success of the KPC mice, there are still the inherent limitations of the mouse anatomy and physiology that must be considered.

Importantly, the mouse pancreas has significant micro and macroscopic differences to that of humans. The human pancreas is a firm organ that is segmented into three borderless, yet distinct parts: the head, body, and tail<sup>18</sup>. In contrast, the mouse pancreas is soft and diffuse with three poorly defined lobes<sup>19</sup>. There are also pronounced differences of the ductal tree between the two species. In humans, the pancreatic acini are the predominant exocrine cell type and are organized into lobules that secrete to a small, intercalated duct. These intercalated ducts drain to a larger, interlobular duct that join to form the large, main pancreatic duct which empties to the duodenum adjacent to the common bile duct<sup>18</sup>. In mice, however, a large interlobular duct drains the three respective lobes. Ducts from the splenic and gastric lobes then merge with the common bile duct far more proximal to the duodenum than in humans<sup>18</sup>.

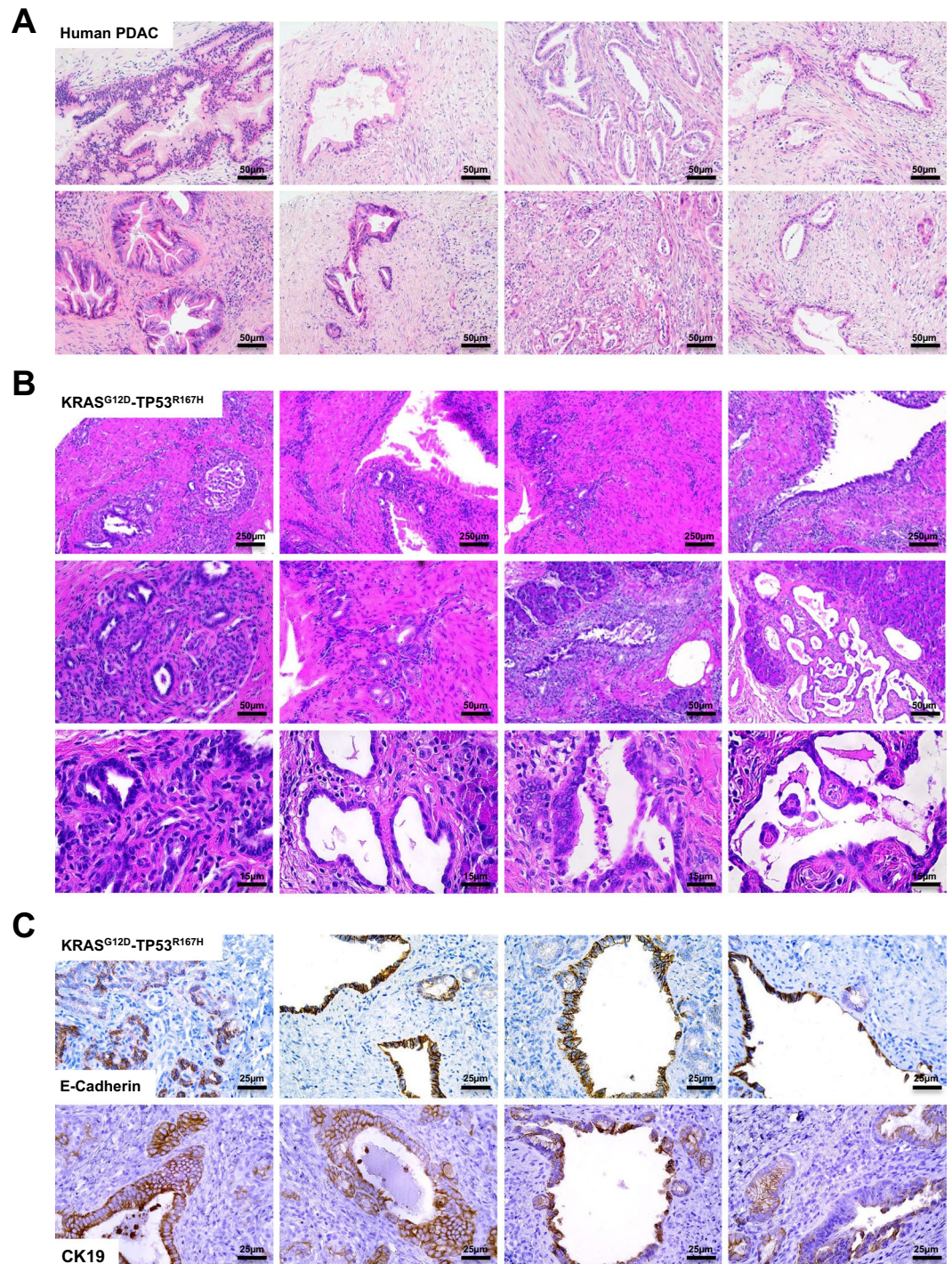

**Figure 2.** Restriction of Adeno-Cre to the Main Pancreatic Duct Leads to a Predominantly Pancreatic Ductal Adenocarcinoma Histotype. (A) Sections from human PDAC patients were stained with H&E demonstrating varied tissue architecture with common features including ductal lesions with cellular atypia and a dense tumor stroma. (B) Tumors from the LSL-KRAS<sup>G12D</sup>-TP53<sup>R167H</sup> pig delivered an Adeno-Cre injection into the main pancreatic duct were sectioned and stained with H&E showing several histologic features consistent with PDAC. (C) Porcine tumors were next stained for the pan-epithelial marker E-cadherin or the duct marker CK19, affirming a PDAC histotype.

In addition to these structural variances, there are several genetic factors that account for further differences in mouse and human carcinogenesis. Despite sharing a similar number of protein coding genes<sup>20</sup>, the mouse genome is substantially different from that of humans. Though much is shared, there is significant variance in transcriptional regulation and chromatin organization between the two species<sup>21</sup>. This is particularly true of genes



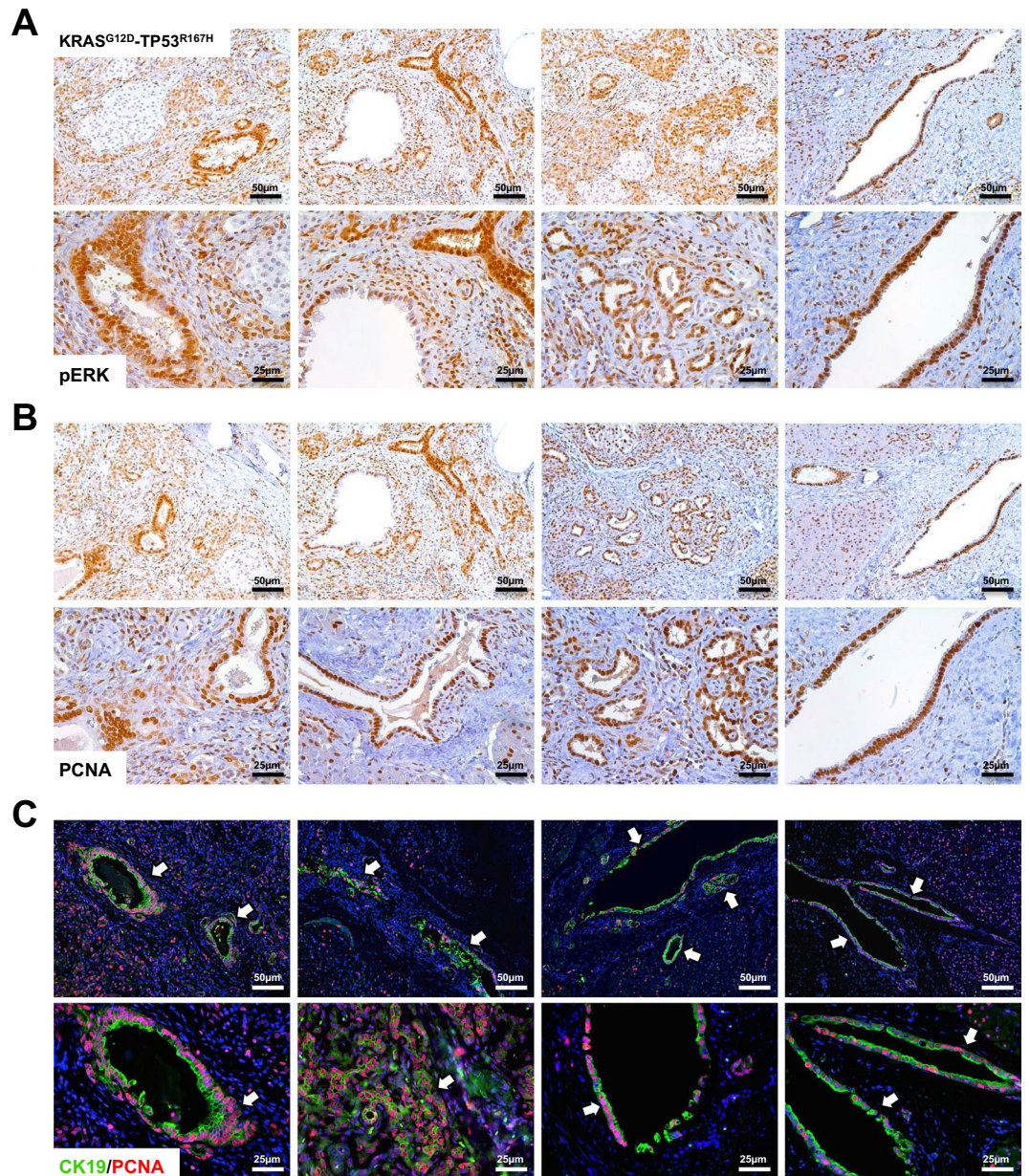

**Figure 3.** LSL-KRAS<sup>G12D</sup>-TP53<sup>R167H</sup>-Induced PDAC Displays Excessive Proliferation. (A,B) To assess downstream RAS activity and cell proliferation, porcine tissues were stained via immunohistochemistry for pERK or PCNA, and compared to non-infected pancreas tissue of LSL-KRAS<sup>G12D</sup>-TP53<sup>R167H</sup> pigs. Sections stained for pERK were scored based on intensity and scores averaged, showing increased ERK phosphorylation. Similarly, PCNA<sup>+</sup> cells were quantified per 40X and compared to non-infected controls, indicating an increase in cell proliferation. (C) Sections were dual stained for CK19 and PCNA to localize cell proliferation to areas of PDAC. Dual positive cells per 40X field were then quantified and compared to non-infected pancreas tissue of LSL-KRAS<sup>G12D</sup>-TP53<sup>R167H</sup> pigs.

involved in the inflammatory response<sup>22</sup>, indicating that mice may have limited utility in inflammation-associated diseases such as pancreatic cancer<sup>23</sup>. Another notable disparity between mouse and human genetics is the failure of mutations in Cystic Fibrosis Transmembrane Regulator (CFTR) gene to induce significant pancreatic disease as it does in humans<sup>24</sup>. These issues were resolved by modeling the disease in pigs, which lead to a more faithful recapitulation of the disease pathology and destruction of the exocrine pancreas<sup>25,26</sup>. We therefore attempted to recreate the success of the KPC model in the more genetically and anatomically similar *sus scrofa* domestic pig, in order to provide a more clinically relevant model of PDAC.

Initial attempts at intrapancreatic delivery of Adeno-Cre resulted in a mixed histotype. While the pigs developed PanIN lesions within 16 days, we also observed lethal smooth muscle derived leiomyosarcoma, likely due to the malignant transformation of vascular smooth muscle infected with Adeno-Cre. These two cancer types generally do not present simultaneously. Therefore, it was necessary to refine our approach in order to generate a

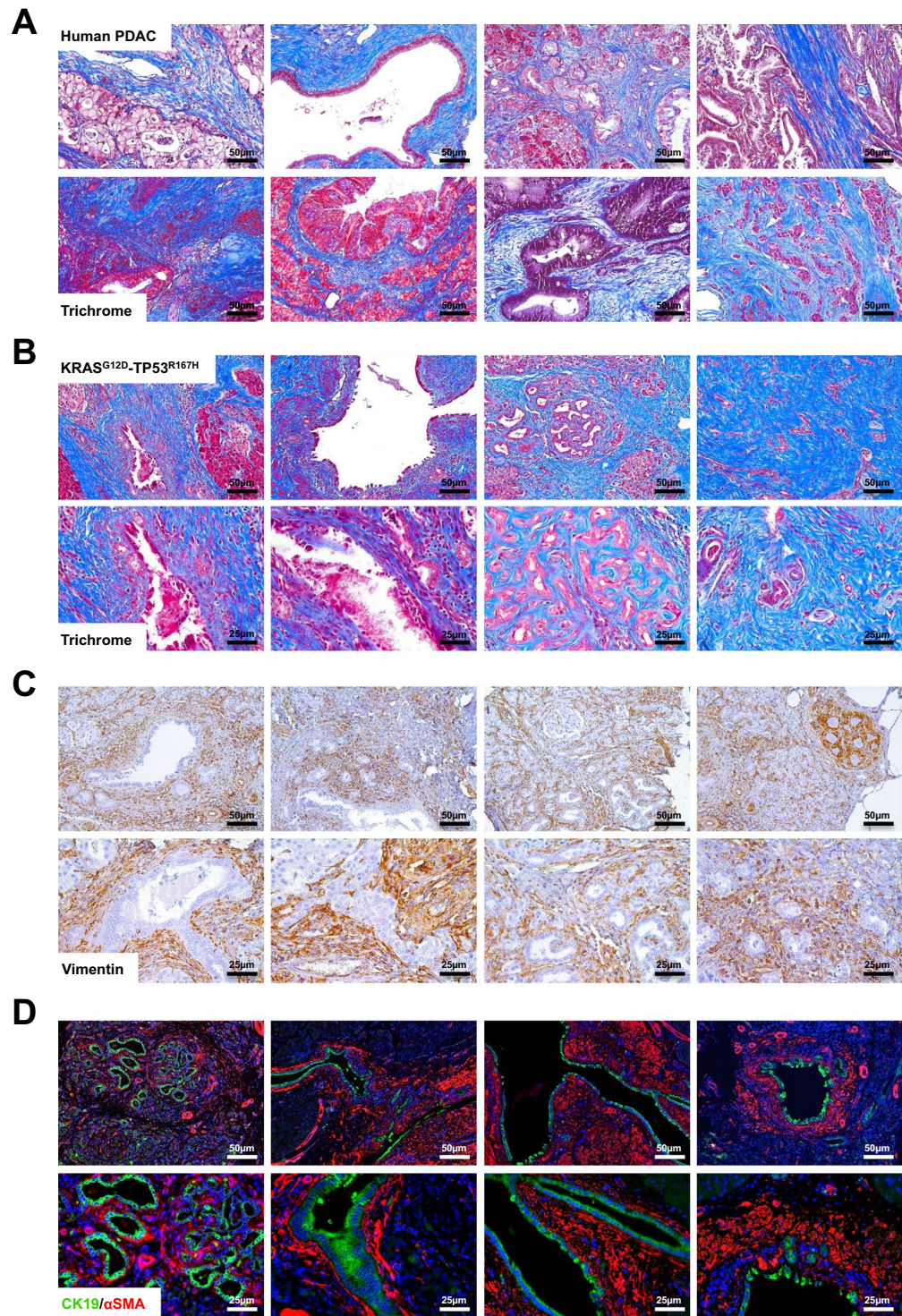

**Figure 4.** Porcine PDAC Develops a Desmoplastic Stroma Analogous to Human Patients. (A,B) The tumor microenvironment from human PDAC patients and duct-injected LSL-KRAS<sup>G12D</sup>-TP53<sup>R167H</sup> pigs were assessed via Masson's Trichrome staining. (C) Pig tissue sections were stained for the mesenchymal marker Vimentin. (D) Sections were dual stained for CK19/αSMA to evaluate the presence of pancreatic stellate cells surrounding PDAC lesions.

clinically relevant PDAC histotype. By restricting the delivery of our Cre using an intraductal injection, we were able to induce locally invasive PDAC without the presence of an underlying sarcoma. Interestingly, this approach also resulted in a somewhat mixed histotype, this time consisting of PDAC as well as rare and geographically isolated regions of PNET.





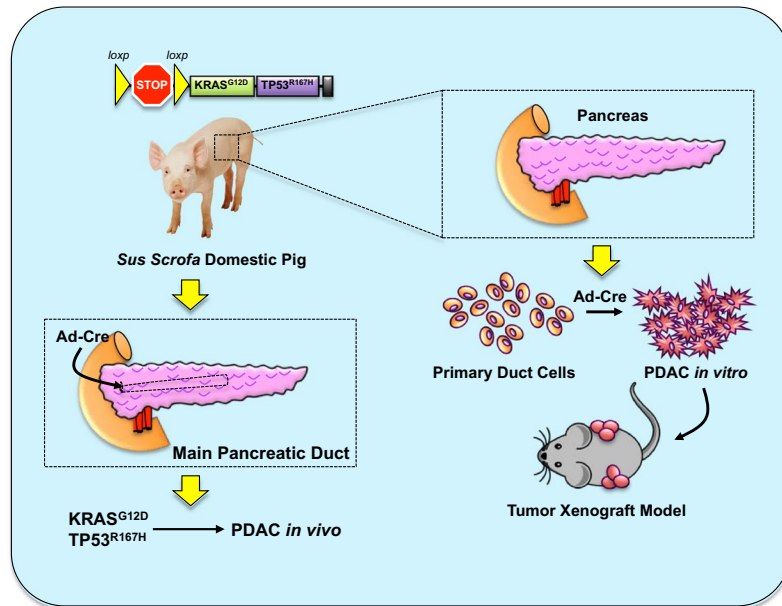

**Figure 5.** Schema Summarizing the LSL-KRAS<sup>G12D</sup>-TP53<sup>R167H</sup> porcine model of PDAC. By isolating pancreatic duct cells from LSL-KRAS<sup>G12D</sup>-TP53<sup>R167H</sup> pigs and transducing with Adeno-Cre *in vitro*, cells self-immortalized and were able to established tumors in xenograft experiments using immunocompromised mice. Similarly, when Adeno-Cre was administered to the main pancreatic duct *in vivo*, LSL-KRAS<sup>G12D</sup>-TP53<sup>R167H</sup> pigs developed extensive PDAC along the injection site.

Mixed tumors and mixed adenoneuroendocrine carcinomas (MANEC) of the gastrointestinal tract and pancreas have been well described by our group as well as many others<sup>27</sup>. They are commonly aggressive tumors most frequently occurring in the head of the gland and management is often a combination of surgery and platinum-based chemotherapy. At the present time, this may be the most appropriate category for tumors induced by LSL-KRAS<sup>G12D</sup>-TP53<sup>R167H</sup> pigs, though PDAC appeared to predominate, particularly in sections closest to the main pancreatic duct. Therefore, future work will employ improved exocrine targeting to exclude the neuroendocrine compartment.

Based on the size and anatomy of the pig, this model may allow for insight into surgical and interventional radiology techniques never before possible in rodents. Pigs and humans also have largely analogous Cytochrome P450 enzymes, allowing for better pre-clinical evaluation of drug metabolism and therapy<sup>28</sup>. Additionally, given the profound similarity between human and pig immune systems, these LSL-KRAS<sup>G12D</sup>-TP53<sup>R167H</sup> pigs may provide an improved platform for preclinical immunotherapy. Given these advantages, several porcine models of cancer are emerging. These include a mutant APC porcine model of familial adenomatous polyposis (FAP), a heterozygous TP53 knockout model of spontaneous osteosarcomas, and a chemically induced hepatocellular carcinoma (HCC) model<sup>29</sup>. Similarly, our inducible LSL-KRAS<sup>G12D</sup>-TP53<sup>R167H</sup> model has successfully generated soft tissue sarcomas and HCC<sup>13,29,30</sup>.

By demonstrating sufficiency of the LSL-KRAS<sup>G12D</sup>-TP53<sup>R167H</sup> pig to model a human-like pancreatic carcinoma both *in vitro* and *in vivo* (Summarized in Fig. 5), we substantiate the pig as a more physiologically relevant platform in which to model the two predominant pancreatic cancer histotypes, allowing for novel research approaches and bridging the gap from bench to bedside.

## References

- DeCant, B. T., Principe, D. R., Guerra, C., Pasca di Magliano, M. & Grippo, P. J. Utilizing past and present mouse systems to engineer more relevant pancreatic cancer models. *Front Physiol* **5**, 464, <https://doi.org/10.3389/fphys.2014.00464> (2014).
- DiMagno, E. P. Pancreatic cancer: clinical presentation, pitfalls and early clues. *Ann Oncol* **10**(Suppl 4), 140–142 (1999).
- Rangarajan, A. & Weinberg, R. A. Opinion: Comparative biology of mouse versus human cells: modelling human cancer in mice. *Nat Rev Cancer* **3**, 952–959, <https://doi.org/10.1038/nrc1235> (2003).
- Mouse Genome Sequencing, C. *et al.* Initial sequencing and comparative analysis of the mouse genome. *Nature* **420**, 520–562, <https://doi.org/10.1038/nature01262> (2002).
- Humphray, S. J. *et al.* A high utility integrated map of the pig genome. *Genome Biol* **8**, R139, <https://doi.org/10.1186/gb-2007-8-7-r139> (2007).
- Schmitz, A. *et al.* Swine chromosomal DNA quantification by bivariate flow karyotyping and karyotype interpretation. *Cytometry* **13**, 703–710, <https://doi.org/10.1002/cyto.990130706> (1992).
- Johansson, M., Ellegren, H. & Andersson, L. Comparative mapping reveals extensive linkage conservation—but with gene order rearrangements—between the pig and the human genomes. *Genomics* **25**, 682–690 (1995).
- Meurens, F., Summerfield, A., Nauwynck, H., Saif, L. & Gerdtts, V. The pig: a model for human infectious diseases. *Trends Microbiol* **20**, 50–57, <https://doi.org/10.1016/j.tim.2011.11.002> (2012).
- Ferrer, J. *et al.* Pig pancreas anatomy: implications for pancreas procurement, preservation, and islet isolation. *Transplantation* **86**, 1503–1510, <https://doi.org/10.1097/TP.0b013e31818bfd1> (2008).

10. Hingorani, S. R. *et al.* Trp53R172H and KrasG12D cooperate to promote chromosomal instability and widely metastatic pancreatic ductal adenocarcinoma in mice. *Cancer Cell* **7**, 469–483, <https://doi.org/10.1016/j.ccr.2005.04.023> (2005).
11. Casey, G. *et al.* p53 mutations are common in pancreatic cancer and are absent in chronic pancreatitis. *Cancer Lett* **69**, 151–160 (1993).
12. Bryant, K. L., Mancias, J. D., Kimmelman, A. C. & Der, C. J. KRAS: feeding pancreatic cancer proliferation. *Trends Biochem Sci* **39**, 91–100, <https://doi.org/10.1016/j.tibs.2013.12.004> (2014).
13. Schook, L. B. *et al.* A Genetic Porcine Model of Cancer. *PLoS One* **10**, e0128864, <https://doi.org/10.1371/journal.pone.0128864> (2015).
14. Whatcott, C. J., Posner, R. G., Von Hoff, D. D. & Han, H. In *Pancreatic Cancer and Tumor Microenvironment* (eds P. J. Grippo & H. G. Munshi) (2012).
15. Principe, D. R. *et al.* TGFbeta Signaling in the Pancreatic Tumor Microenvironment Promotes Fibrosis and Immune Evasion to Facilitate Tumorigenesis. *Cancer Res* **76**, 2525–2539, <https://doi.org/10.1158/0008-5472.CAN-15-1293> (2016).
16. Phillips, P. In *Pancreatic Cancer and Tumor Microenvironment* (eds P. J. Grippo & H. G. Munshi) (2012).
17. Hingorani, S. R. *et al.* Preinvasive and invasive ductal pancreatic cancer and its early detection in the mouse. *Cancer Cell* **4**, 437–450 (2003).
18. Dolensek, J., Rupnik, M. S. & Stozer, A. Structural similarities and differences between the human and the mouse pancreas. *Islets* **7**, e1024405, <https://doi.org/10.1080/19382014.2015.1024405> (2015).
19. Liu, X. Y., Xue, L., Zheng, X., Yan, S. & Zheng, S. S. Pancreas transplantation in the mouse. *Hepatobiliary Pancreat Dis Int* **9**, 254–258 (2010).
20. Mural, R. J. *et al.* A comparison of whole-genome shotgun-derived mouse chromosome 16 and the human genome. *Science* **296**, 1661–1671, <https://doi.org/10.1126/science.1069193> (2002).
21. Yue, F. *et al.* A comparative encyclopedia of DNA elements in the mouse genome. *Nature* **515**, 355–364, <https://doi.org/10.1038/nature13992> (2014).
22. Seok, J. *et al.* Genomic responses in mouse models poorly mimic human inflammatory diseases. *Proc Natl Acad Sci USA* **110**, 3507–3512, <https://doi.org/10.1073/pnas.1222878110> (2013).
23. Farrow, B. & Evers, B. M. Inflammation and the development of pancreatic cancer. *Surg Oncol* **10**, 153–169 (2002).
24. Wilschanski, M. & Novak, I. The cystic fibrosis of exocrine pancreas. *Cold Spring Harb Perspect Med* **3**, a009746, <https://doi.org/10.1101/cshperspect.a009746> (2013).
25. Meyerholz, D. K., Stoltz, D. A., Pezzulo, A. A. & Welsh, M. J. Pathology of gastrointestinal organs in a porcine model of cystic fibrosis. *Am J Pathol* **176**, 1377–1389, <https://doi.org/10.2353/ajpath.2010.090849> (2010).
26. Rogers, C. S. *et al.* Disruption of the CFTR gene produces a model of cystic fibrosis in newborn pigs. *Science* **321**, 1837–1841, <https://doi.org/10.1126/science.1163600> (2008).
27. August, C., Maker, A. V. & Weisenberg, E. Simultaneous Occurrence of Glandular and Neuroendocrine Components in Lymph Node Metastasis of Gastric MANEC. *Int J Surg Pathol* **23**, 375–376, <https://doi.org/10.1177/1066896915578474> (2015).
28. Zuber, R., Anzenbacherova, E. & Anzenbacher, P. Cytochromes P450 and experimental models of drug metabolism. *J Cell Mol Med* **6**, 189–198 (2002).
29. Schachtschneider, K. M. *et al.* The Oncopig Cancer Model: An Innovative Large Animal Translational Oncology Platform. *Front Oncol* **7**, 190, <https://doi.org/10.3389/fonc.2017.00190> (2017).
30. Schachtschneider, K. M. *et al.* A validated, transitional and translational porcine model of hepatocellular carcinoma. *Oncotarget* **8**, 63620–63634, <https://doi.org/10.18632/oncotarget.18872> (2017).

## Acknowledgements

This work is dedicated to the memory of our friend and mentor Dr. Howard Ozer MD, PhD, who challenged us to create a more physiologically relevant platform to answer important questions in the field of oncology. This work was supported by grants from the Cooperative Research Program for Agriculture Science & Technology Development (PJ009103) of the Rural Development Administration, Republic of Korea and The Edward William and Jane Marr Gutsell Foundation to LBS, by NIH R01-CA161283-01A1 to PG, by the University of Illinois College of Medicine Hazel I. Craig Fellowship to DP, and by Veterans Affairs Merit Award grants BX002703 and BX002355 to AR.

## Author Contributions

D.P. designed the *ex vivo* study, performed many of the experiments, assimilated the data, assembled the figures, and drafted the manuscript. N.O., A.P., A.D., C.T., R.M., and M.D. performed experiments. K.C. and R.S. provided technical and/or administrative support. D.D. aided with pathological analysis of tissues. A.R. aided with data interpretation. A.M. performed surgeries. L.R. maintained the animals, performed experiments, and provided oversight with lab personnel. H.M. edited the manuscript. P.G. and L.S. designed the *in vivo* study, funded the study, provided oversight with lab personnel, data interpretation, and edited the manuscript.

## Additional Information

**Supplementary information** accompanies this paper at <https://doi.org/10.1038/s41598-018-30916-6>.

**Competing Interests:** The authors declare no competing interests.

**Publisher's note:** Springer Nature remains neutral with regard to jurisdictional claims in published maps and institutional affiliations.



**Open Access** This article is licensed under a Creative Commons Attribution 4.0 International License, which permits use, sharing, adaptation, distribution and reproduction in any medium or format, as long as you give appropriate credit to the original author(s) and the source, provide a link to the Creative Commons license, and indicate if changes were made. The images or other third party material in this article are included in the article's Creative Commons license, unless indicated otherwise in a credit line to the material. If material is not included in the article's Creative Commons license and your intended use is not permitted by statutory regulation or exceeds the permitted use, you will need to obtain permission directly from the copyright holder. To view a copy of this license, visit <http://creativecommons.org/licenses/by/4.0/>.

© The Author(s) 2018