



CASE REPORT

Extraocular Muscles Involvement as the Initial Presentation in Metastatic Breast Cancer

Inês Coutinho, Marco Marques¹, Rui Almeida², Sofia Custódio, Teresa Simões Silva², Fernanda Águas

Departments of Gynaecology, ¹Ophthalmology, and ²Pathological Anatomy, Coimbra University Hospital Centre, Coimbra, Portugal

Orbital metastasis is a rare event, and metastatic disease affecting the extraocular muscles is an even less frequent complication of solid tumors. Herein, we report an unusual case of ptosis as the initial presentation of an invasive breast cancer. A 68-year-old woman presented with III and VI partial nerve paresis, secondary to a compressive retrobulbar mass. Magnetic resonance imaging revealed an infiltrative lesion involving the extraocular muscles. Tissue biopsy yielded a result compatible with metastasis to the orbit, with immunohistochemistry analysis suggesting breast as the primary organ. Mammography identified an

area of architectural distortion; stereotactic wire-guided biopsy confirmed the result of the previous orbital biopsy. A positron emission tomography scan demonstrated disseminated disease. Palliative chemotherapy with bone-modulating agents and subsequent hormonal therapy was proposed. Unfortunately, the patient did not respond to therapy and died 38 months after diagnosis.

Key Words: Breast neoplasms, Neoplasm metastasis, Oculomotor muscles, Orbital neoplasms

INTRODUCTION

Orbital metastasis occurs in 2%–3% of patients with disseminated disease; notably, extraocular muscle (EOM) involvement is an even more uncommon complication of solid tumors [1,2]. Orbital metastasis is an unusual event in breast cancer and its presentation as an early symptom is exceptional [3]. The clinical picture is frequently nonspecific, posing a diagnostic challenge [4]. Palliative care is offered in this setting, as overall prognosis is generally poor [5,6]. Our case report describes an atypical presentation of breast cancer, highlighting the importance of its inclusion in the differential diagnosis of an orbital mass, particularly for patients who are middleaged or elderly women.

CASE REPORT

A 68-year-old Caucasian woman presented with a 12-month history of horizontal diplopia, progressive unilateral ptosis, and retrobulbar tenderness. During the month prior to pre-

Correspondence to: Inês Coutinho

Department of Gynaecology, Coimbra University Hospital Centre, Praceta Prof. Mota Pinto, Coimbra 3000-075, Portugal Tel: +351-239-400-400, Fax: +351-239-721-478 E-mail: ines.mcoutinho@gmail.com

Received: April 24, 2018 Accepted: June 2, 2018

sentation, she also experienced fatigue and 8-kg weight loss. Physical examination revealed left ptosis with a vertical eyelid cleft of 6 mm (10 mm in the fellow eye), reduced visual acuity (20/32, Snellen visual acuity chart), and restricted horizontal eye movements, including diplopia in the conjugate look to the left. Her pupils were symmetrical and reactive to light. No relative afferent pupillary defect was noted. Slit lamp examination of the anterior segment, as well as tonometry and fundoscopy of the left eye, were unremarkable. The fellow eye presented no clinically relevant features on examination.

The remaining physical examination, including a breast examination, appeared normal. Complete blood count showed anemia, thrombocytopenia, and increased cancer antigen 15-3 titer (124 U/mL). Computed tomography (CT) and magnetic resonance imaging (MRI) of the orbits revealed a left intraconal infiltrative process involving the upper and lateral rectus muscles, as well as the upper oblique muscle (Figure 1). Biopsy was subsequently performed, revealing connective tissue with extensive infiltration by cords and isolated epithelial neoplastic cells (Figure 2A). Immunohistochemical analysis revealed positivity for GATA-binding protein 3, mouse monoclonal cytokeratin antibody 116, cytokeratin 7, estrogen receptors, progesterone receptors, and E-cadherin; it revealed negativity for human epidermal growth factor receptor 2 (HER2) (Figure 2B-2E). These findings suggested a likely orbital metastasis from a primary breast carcinoma.

340 Inês Coutinho, et al.

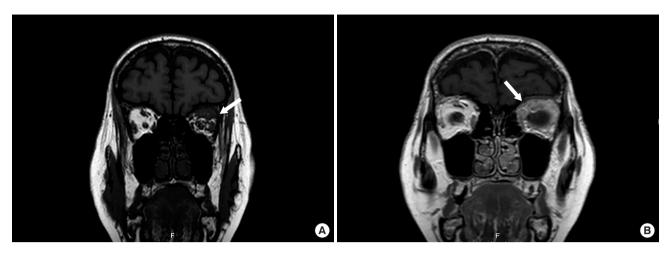

Figure 1. Magnetic resonance imaging of the orbit and brain. (A) T1 coronal without fat suppression revealing an intraorbital infiltrative process with homogeneous signal equal to the upper rectus, lateral and upper oblique muscles (arrow). (B) T1 coronal exposing a left intraconal mass (arrow), after intravenous administration of gadolinium (homogeneous contrast uptake).

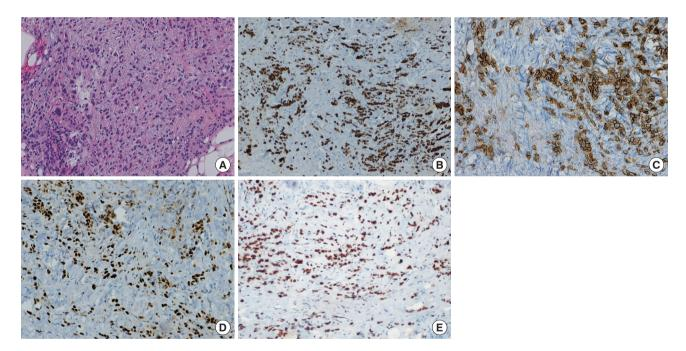

Figure 2. Histopathologic examination of the left orbital biopsy. (A) Connective tissue with diffuse and cordonal infiltrate of round and plasmacytoid neoplastic cells (H&E stain, ×200). (B) Epithelial nature confirmed by positivity for pankeratin mouse monoclonal cytokeratin antibody 116 (MNF116) (immunohistochemistry [IHC] for MNF116, ×100). (C) Neoplastic cells expressing E-cadherin (IHC for E-cadherin, ×200). (D) Strong and diffuse positivity for estrogen receptors (ER) (IHC for ER, ×200). (E) Neoplastic cells expressing GATA-binding protein 3 (GATA3) (IHC for GATA3, ×200).

Mammography showed an area of architectural distortion within the outer quadrant of the right breast. A stereotactic wire-guided biopsy was performed, enabling a diagnosis of invasive ductal carcinoma not otherwise specified with strong and diffuse positivity for estrogen and progesterone receptors; a 5% proliferative index (as evaluated by Ki-67); and HER2 negativity, subtype luminal A (Figure 3). A staging positron

emission tomography scan (PET/CT) demonstrated diffuse lymph node and bone metastases.

Systemic palliative chemotherapy was initiated with docetaxel (75 mg/m²) and epirubicin (75 mg/m²), every 21 days for six cycles, in combination with denosumab (120 mg, monthly). A PET/CT scan after the six cycles demonstrated a favorable response; therefore, chemotherapy was suspended

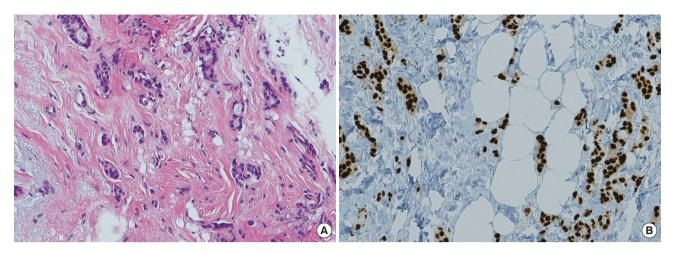

Figure 3. Histopathologic examination of the breast biopsy. (A) Invasive ductal carcinoma formed by tubular structures and isolated neoplastic cells with a hyalinized stroma (H&E stain, ×200). (B) Strong and diffuse positivity for estrogen receptors (ER) (immunohistochemical staining ER, ×200).

and hormonal therapy with anastrozole 2 mg/day was initiated, combined with denosumab. Due to hepatic metastases, a second-line chemotherapy regimen with capecitabine (1,000 mg/m² twice per day, days 1 and 14) and vinorelbine (60 mg/m², days 1 and 8), every 21 days, was proposed at 15 months after diagnosis. Best supportive care was chosen at 16 months after diagnosis, and the patient died at 38 months after diagnosis.

DISCUSSION

Orbital metastases from breast cancer are an uncommon event, ranging from 0% to 0.2% in the literature [7,8]. Indeed, the eye is a rare site for disseminated malignancy, comprising 0.07%–4.7% among patients with cancer [3,9]. Metastases of solid tumors to the orbit occur less often than metastases to the eye, ranging from 2% to 7% in a large series of orbital tumors [2]. Breast cancer is the most common primary tumor, responsible for up to 58% of ocular metastases, followed by the lungs, skin (melanoma), and genitourinary and gastrointestinal tracts [2,3,8,10].

Metastases to ocular structures occur by hematogenous spread; therefore, the most vascularized parts of the eye are most likely to be affected. Ophthalmic disease tends to be predominately located at the uvea, particularly the choroid, comprising 81% of all ocular metastases [6,7,11]. EOM involvement is a less frequent complication of solid tumors, comprising only 9% of orbital metastases [2,9]. Typically, only one muscle is affected [12]; the involvement of two or more muscles, as presented in our case, is an even more uncommon manifestation.

Typical signs and symptoms include limited ocular mobil-

ity, proptosis, palpable mass, blurred or decreased vision, pain, and chemosis [5,13]. These have been systematized in the literature into four generalized syndromes: infiltrative, mass, inflammatory, and functional [4]. The infiltrative and inflammatory syndromes are the initial manifestation in nearly 54% of cases [14]. Diplopia and ptosis as a presenting symptom, as reported in this case, are an infrequent event: these are present in only 9% of such patients [13]. Another notable aspect of our case is the fact that ophthalmic symptoms were the presenting manifestation of a non-diagnosed metastatic breast cancer. Typically, orbital metastases develop 20 to 40 months after primary tumor diagnosis and are generally a feature of widespread disease, as shown by further staging procedures in our patient [6,10,11]. Indeed, the majority of orbital metastases of breast cancer occur in patients with a history of breast cancer [8] and are rarely the first sign.

Breast cancer is currently considered a compilation of intrinsic subtypes, each characterized by unique clinicopathologic features, with unique patterns of metastatic spread and a distinct prognosis. Another relevant aspect in this case is the presence of a diffuse metastasis in the presence of a molecular subtype luminal A breast cancer, which typically demonstrates a good prognosis [15].

CT and MRI are the preferred imaging diagnostic methods, which detect more than 95% of orbital tumors [2]. However, careful anamnesis and physical examination are of utmost importance. In this case, breast examination failed to detect the cancer, and mammography identified an architectural distortion. Notably, mammography in the setting of an invasive lobular carcinoma is challenging, due to the infiltrative growth pattern of the neoplasm, resulting in less characteristic mammographic patterns and false negative rates between 8% and

342 Inês Coutinho, et al.

19%. In this patient, previous cancer screening mammography (1 year prior) was negative.

As orbital involvement is a manifestation of disseminated disease, treatment is generally palliative. No data currently support the superiority of any particular chemotherapy regimen, and surgical intervention to the orbit merely serves a diagnostic purpose [5]. Radiotherapy is reserved for symptomatic control. Regardless of multimodal treatment applied in our case, disease progression occurred; the patient died 38 months after diagnosis. This is in agreement with existing literature: the overall prognosis of patients with orbital metastases is poor, with a mean survival of 18 to 24 months [5,6,11].

Here, we have reported a case of atypical presentation of breast cancer, noting the diagnostic importance of the presence of a metastatic orbital tumor, especially in middle-aged and elderly women. Ophthalmic manifestations can play an important role in the detection of metastatic spread of an occult breast cancer.

CONFLICT OF INTEREST

The authors declare that they have no competing interests.

REFERENCES

- 1. Capone A Jr, Slamovits TL. Discrete metastasis of solid tumors to extraocular muscles. Arch Ophthalmol 1990;108:237-43.
- Weiss R, Grisold W, Jellinger K, Mühlbauer J, Scheiner W, Vesely M. Metastasis of solid tumors in extraocular muscles. Acta Neuropathol 1984;65:168-71.
- 3. Cohen VM. Ocular metastases. Eye (Lond) 2013;27:137-41.

- Goldberg RA, Rootman J. Clinical characteristics of metastatic orbital tumors. Ophthalmology 1990;97:620-4.
- 5. Eckardt AM, Rana M, Essig H, Gellrich NC. Orbital metastases as first sign of metastatic spread in breast cancer: case report and review of the literature. Head Neck Oncol 2011;3:37.
- Park YM, Park JH, Lee SU, Lee JS. Metastatic breast cancer presenting as a subconjunctival mass. J Breast Cancer 2014;17:88-90.
- 7. Tamura M, Tada T, Tsuji H, Tamura M, Yoshimoto M, Takahashi K, et al. Clinical study on the metastasis to the eyes from breast cancer. Breast Cancer 2004;11:65-8.
- Gupta S, Bhatt VR, Varma S. Unilateral orbital pain and eyelid swelling in a 46-year-old woman: orbital metastasis of occult invasive lobular carcinoma of breast masquerading orbital pseudotumour. BMJ Case Rep 2011;2011. pii: bcr1220103580.
- Souayah N, Krivitskaya N, Lee HJ. Lateral rectus muscle metastasis as the initial manifestation of gastric cancer. J Neuroophthalmol 2008;28: 240-1.
- Ferry AP, Font RL. Carcinoma metastatic to the eye and orbit. I. A clinicopathologic study of 227 cases. Arch Ophthalmol 1974;92:276-86
- 11. Shah RK, Lamichhane S. Ocular metastasis from breast carcinoma simulating anterior scleritis: a case report. J Med Case Rep 2017;11:249.
- 12. Leung V, Wei M, Roberts TV. Metastasis to the extraocular muscles: a case report, literature review and pooled data analysis. Clin Exp Ophthalmol 2018;46:687-94.
- Shields JA, Shields CL, Scartozzi R. Survey of 1264 patients with orbital tumors and simulating lesions. The 2002 Montgomery Lecture, part 1. Ophthalmology 2004;111:997-1008.
- 14. Kadivar M, Joulaee A, Kashkouli MB, Kharazi HH, Kalantari M, Kumar PV. Orbital metastasis as the first presentation of nonpalpable invasive lobular carcinoma of the breast. Breast J 2006;12:75-6.
- Ignatov A, Eggemann H, Burger E, Ignatov T. Patterns of breast cancer relapse in accordance to biological subtype. J Cancer Res Clin Oncol 2018;144:1347-55.