Case Report

Status epilepticus in a patient with intractable epilepsy caused by renal colic due to a ureter stone

Koei Torii,¹ Vosuke Ikegami,^{1,2} Maria Aoki,¹ Kato,¹ Kato,¹ Kato,¹ Kato,¹ Kato,³ Tetsuji Maruyama¹ and Takahiro Yasui⁴

Departments of, ¹Urology, and ²Urogynecology, Nagoya City University East Medical Center, and ³Department of Urology, Nagoya City University West Medical Center, and ⁴Department of Nephro-urology, Nagoya City University Graduate School of Medical Sciences, Nagoya, Aichi, Japan

Correspondence: Yosuke Ikegami M.D., Ph.D., Department of Urology, Nagoya City University East Medical Center, 1-2-23 Wakamizu, Chikusa-ku, Nagoya, Aichi 464-8547, Japan. Email: urouroyokun@yahoo.co.jp

How to cite this article: Torii K, Ikegami Y, Aoki M, *et al.* Status epilepticus in a patient with intractable epilepsy caused by renal colic due to a ureter stone. *IJU Case Rep.* 2022; **5**: 85–87.

This is an open access article under the terms of the Creative Commons Attribution License, which permits use, distribution and reproduction in any medium, provided the original work is properly cited.

Received 6 July 2021; accepted 1 November 2021. Online publication 6 December 2021 **Introduction:** Epilepsy has a variety of seizure-inducing factors. Epileptic seizures caused by renal colic are extremely rare.

Case presentation: A 22-year-old woman with intractable epilepsy was brought to our hospital as an emergency case, because of vomiting and status epilepticus. She had implanted a vagus nerve stimulator in the left anterior chest at the age of 20 years. Computed tomography showed a ureter stone in the right distal ureter. On the second day of hospitalization, ureteroscopic lithotripsy was performed under general anesthesia. The patient's seizures were controlled to a frequency of once a month or less in the four months after discharge.

Conclusion: We encountered a rare case of the frequency of status epilepticus increased by renal colic due to a ureter stone. Ureteroscopic lithotripsy was effective in controlling the frequency of status epilepticus increased by renal colic.

Key words: renal colic, seizure-inducing factors, status epilepticus, ureter stone, ureteroscopic lithotripsy.

Keynote message

Renal colic due to ureter stones rarely causes status epilepticus. Ureteroscopic lithotripsy may be effective in controlling status epilepticus caused by renal colic due to ureter stones. In patients with epilepsy, renal colic due to ureter stones may cause epileptic seizures, and ureteroscopic lithotripsy can be performed to control status epilepticus.

Introduction

Convulsive seizures can be triggered by various inducing factors. However, there are no reports of renal colic induced by ureter stones. Herein, we report a rare case of status epilepticus caused by renal colic due to a ureter stone.

Case presentation

A 22-year-old Japanese woman visited our hospital with a chief complaint of vomiting and convulsive seizures for a month and sudden status epilepticus. She had a history of intractable epilepsy, diagnosed at the age of 18 years and had undergone tracheostomy and gastrostomy management in the same year. It was an intractable epilepsy called acute encephalitis with refractory, repetitive partial seizures. She had been confined to the bed for a long period of time due to intractable epilepsy, and a vagus nerve stimulator had been implanted in the left anterior chest at the age of 20 years. She was taking multiple antiepileptic drugs, none of which were prone to causing the formation of ureter stones. On admission, her blood pressure was 125/93 mmHg, heart rate was 106 beats/min, oxygen saturation was 95% with room air, respiration rate was 20 breaths/min, and temperature was 36.9°C. The Glasgow Coma Scale score was E1VTM4. Her white blood cell count was 6,850 cells/µL, hemoglobin level was 13.8 g/dL, and C-reactive protein level was 3.1 mg/dL. Urine analysis revealed mild pyuria, but no hematuria. A simple computed tomography scan of the head showed no abnormalities, and chest radiography showed a vagus nerve stimulator implanted in the left anterior chest. A computed tomography scan of her abdomen revealed a ureter stone in the right distal ureter and hydronephrosis (Fig. 1a,b). The diameter of the longest ureter stone was 10 mm. We hypothesized that ureter stone-induced renal colic was the cause of status epilepticus and performed ureteroscopic lithotripsy under general anesthesia on the second day in the hospital. The ureteral stone component was calcium oxalate. The patient did not have status epilepticus or fever from the day after surgery and was discharged on the 8th day of hospitalization. The patient's seizures were controlled to a frequency of once a month or less in the 4 months after discharge.

Discussion

Convulsive seizures have seizure-inducing factors, and there have been a few systematic reports on the types of their factors.^{1,2}

Mattson *et al.* reported certain seizure-inducing factors for convulsive seizures, namely physical fatigue, mental stress, fever, infection, and neglected medication.^{3,4} In this case, since there was no fever, infection was unlikely to have occurred, and renal colic due to ureter stones was suggested to be the cause of status epilepticus.

Kanemoto *et al.* reported somatosensory stimulation such as rubbing and tapping induced seizures, and Suzuki *et al.* reported that pain or fear of pain-induced seizures, but there are no reports renal colic-induced seizures.^{5,6} Therefore, this is the first report of renal colic due to ureteral stones being an inducing factor for status epilepticus.

In this case, a vagus nerve stimulator was implanted in the left anterior chest 2 years previously. Vagus nerve stimulation therapy is a palliative surgical treatment for intractable epilepsy that can suppress convulsive seizures by stimulating the vagus nerve in the neck.

Hassert et al. and Ben et al. reported that the anticonvulsant effect worked by increasing the release of the neurotransmitters, such as norepinephrine and gamma-amino butvric acid.^{7,8} In addition, Henry et al. and Vonck et al. reported that increased cerebral blood flow to the thalamus and cerebral cortex, suppressed convulsive seizures.^{9,10} In this case, the frequency of convulsive seizures decreased to once a month or less for 2 years due to the use of a vagus nerve stimulator. However, the frequency of convulsive seizures gradually increased over the past month, suggesting that convulsive seizures were poorly controlled due to new factors. Renal pain fibers are primarily preganglionic sympathetic nerves that reach spinal cord levels T-10 to L-2 through the dorsal nerve roots, and renal swelling with capsular stretching stimulates the sympathetic nervous system.^{11,12} We believe the sympathetic system dominated the parasympathetic system, and the vagus nerve stimulator could not suppress the patient's convulsive seizures.

It is not uncommon for patients with intractable epilepsy to be confined to the bed for long periods of time. In addition, the risk of stone formation is not low because of the chronic lack of

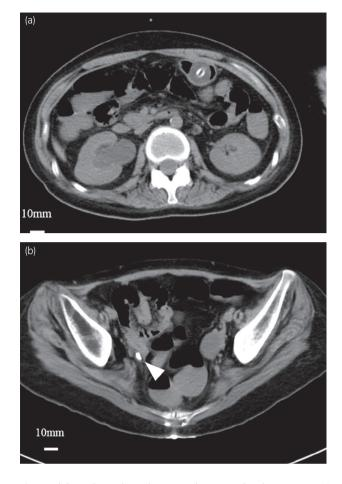

Fig. 1 Abdominal unenhanced computed tomography demonstrates (a) hydronephrosis and (b) ureteral stone in the right distal ureter (white arrows).

fluid intake caused by gastrostomy management.^{13–15} Moreover, since the patient was vomiting, an abdominal computed tomography scan was performed in the emergency room, which enabled the diagnosis of ureter stones. In this case, poorly controlled status epilepticus occurred despite the implantation of a vagus nerve stimulator. Furthermore, since the size of the ureter stone was too large to be passed out spontaneously, ureteroscopic lithotripsy was performed.¹⁶ As a result, the patient's seizures were controlled to a frequency of once a month or less after discharge. In addition, increased fluid intake and a moderate frequency of repositioning were considered necessary to prevent stone formation in the future, and advised accordingly.

Conclusion

We encountered a rare case of the frequency of status epilepticus increased by ureter stone-induced renal colic. Ureteroscopic lithotripsy was effective in controlling the frequency of status epilepticus increased by renal colic.

Ethical approval

This study was approved by the Nagoya City University East Medical Center Institutional Review Board (approval number 21-04-304).

Acknowledgment

The authors thank Editage (www.editage.com) for English language editing.

Author Contribution

Koei Torii: Conceptualization; Data curation; Formal analysis; Funding acquisition; Investigation; Methodology; Project administration; Writing-original draft. Yosuke Ikegami: Writing-review & editing. Maria Aoki: Supervision. Taiki Kato: Supervision. Takashi Hamakawa: Supervision. Tetsuji Maruyama: Supervision. Takahiro YASUI: Supervision; Writing-review & editing.

Conflict of interest

The authors declare no conflict of interest.

Approval of the research protocol by an institutional reviewer board

Not applicable.

Informed consent

Written informed consent was obtained from the patient's family for publication of this case report and accompanying images.

Registry and the registration no. of the study/trial

Not applicable.

References

 Mattson RH, Lerner E, Dix G. Precipitating and inhibiting factors in epilepsy: a statistical study. *Epilepsia* 1974; 15: 271–2.

- 2 Mellor DH. Precipitating factors in epilepsy. Dev. Med. Child Neurol. 1970; 12: 800–2.
- 3 Mattson RH, Lerner E, Dix G. Precipitating and inhibiting factors in epilepsy: a statistical study. *Epilepsia* 1974; 15: 271–2.
- 4 Konishi T, Naganuma Y, Hongo K, Murakami M, Yamatani M, Okada T. Seizure-inducing factors in the patients with childhood epilepsy. *No to Hattatsu* 1992; 24: 238–43.
- 5 Kanemoto K, Watanabe Y, Tsuji T, Fukami M, Kawasaki J. Rub epilepsy: a somatosensory evoked reflex epilepsy induced by prolonged cutaneous stimulation. J. Neurol. Neurosurg. Psychiatry 2001; 70: 541–3.
- 6 Suzuki Y, Kato T, Okada S, Inoue R. A case of oligoepilepsy induced by "fear of pain". *Juntendo Med. J.* 1990; **35**: 525-8.
- 7 Hassert DL, Miyashita T, Williams CL. The effects of peripheral vagal nerve stimulation at a memory-modulating intensity on norepinephrine output in the basolateral amygdala. *Behav. Neurosci.* 2004; **118**: 79–88.
- 8 Ben-Menachem E, Hamberger A, Hedner T et al. Effects of vagus nerve stimulation on amino acids and other metabolites in the CSF of patients with partial seizures. *Epilepsy Res.* 1995; 20: 221–7.
- 9 Henry TR, Bakay RA, Pennell PB, Epstein CM, Votaw JR. Brain blood-flow alterations induced by therapeutic vagus nerve stimulation in partial epilepsy: II. prolonged effects at high and low levels of stimulation. *Epilepsia* 2004; 45: 1064–70.
- 10 Vonck K, De Herdt V, Bosman T, Dedeurwaerdere S, Van Laere K, Boon P. Thalamic and limbic involvement in the mechanism of action of vagus nerve stimulation, a SPECT study. *Seizure* 2008; 17: 699–706.
- Shokeir AA. Renal colic: pathophysiology, diagnosis and treatment. *Eur.* Urol. 2001; 39: 241–9.
- 12 Bueschen AJ. Flank pain. In: Walker HK, Hall WD, Hurst JW (eds). Clinical methods: the history, physical, and laboratory examinations, 3rd edn. Butterworths, Boston, MA, 1990; 845–6.
- 13 Okada A, Ohshima H, Itoh Y, Yasui T, Tozawa K, Kohri K. Risk of renal stone formation induced by long-term bed rest could be decreased by premedication with bisphosphonate and increased by resistive exercise. *Int. J. Urol.* 2008; 15: 630–5.
- 14 Taylor EN, Stampfer MJ, Curhan GC. Dietary factors and the risk of incident kidney stones in men: new insights after 14 years of follow-up. J. Am. Soc. Nephrol. 2004; 15: 3225–32.
- 15 Curhan GC, Willett WC, Speizer FE, Spiegelman D, Stampfer MJ. Comparison of dietary calcium with supplemental calcium and other nutrients as factors affecting the risk for kidney stones in women. *Ann. Intern. Med.* 1997; 126: 497–504.
- 16 Skolarikos A, Laguna MP, Alivizatos G, Kural AR, de la Rosette JJ. The role for active monitoring in urinary stones: a systematic review. *J. Endourol.* 2010; 24: 923–30.