



Pulmonary Eosinophilic Inflammatory Infiltration Post-Intensive Care in a Nearly Drowned Young Man with Papillary Fibroelastoma: A Rare Complication Discovered by Forensic Autopsy

Gelsomina Mansueto1*, Emanuele Capasso2, Claudio Buccelli2 and Massimo Niola2

¹ Department of Advanced Biomedical Sciences-Pathology Section, University of Naples Federico II, Napoli, Italy, ²Legal Medicine Section, University of Naples Federico II, Napoli, Italy

OPEN ACCESS

Edited by:

Laura Rubbia-Brandt, Geneva University Hospitals (HUG), Switzerland

Reviewed by:

Renato Franco, Università degli Studi della Campania Luigi Vanvitelli Caserta, Italy Paulo Hilario Nascimento Saldiva, University of São Paulo, Brazil

*Correspondence:

Gelsomina Mansueto mansueto.g@inwind.it

Specialty section:

This article was submitted to Pathology, a section of the journal Frontiers in Medicine

Received: 23 August 2017 Accepted: 21 December 2017 Published: 15 January 2018

Citation:

Mansueto G, Capasso E, Buccelli C and Niola M (2018) Pulmonary Eosinophilic Inflammatory Infiltration Post-Intensive Care in a Nearly Drowned Young Man with Papillary Fibroelastoma: A Rare Complication Discovered by Forensic Autopsy. Front. Med. 4:253. doi: 10.3389/fmed.2017.00253 Papillary fibroelastoma is a rare benign lesion of heart (1). It is the second most common primary cardiac neoplasm, accounting for 4.4–8% of all tumors of the heart (2). We described a forensic autopsy of a nearly drowned young man with cardiac papillary fibroelastoma who died because of a pulmonary inflammatory infiltration rich in granulocytes after intensive care. This occurrence is rare but possible and should be kept in mind because a lung inflammatory infiltrate rich in eosinophilic granulocytes can be present in different pathological conditions and differential diagnoses are often difficult to do.

Keywords: papillary fibroelastoma, eosinophilic inflammatory infiltration, nearly drowned, intensive care, syncope

INTRODUCTION

A 17-year-old man was sent in intensive care because of drowning. Cranium, chest, and abdomen CT was negative. The hemogasanalysis showed hypercapnia and respiratory acidosis. Therefore, he underwent mechanical ventilation, but in spite of this, his acidosis grew worse, and he was intubated. The patient's situation worsened a day after, because of the onset of hypotension (PA = 79/40 mmHg), tachyarrhythmia (HR = 128 bpm), and $PaO_2 < 79\%$. He died about 36 h after admission. Forensic autopsy was requested to identify the time, cause, and means of the death. Toxicology was negative for all drugs. Autopsy showed focal sub-meningeal hemorrhage and outer inspection of neck, chest, and abdomen instead was negative. By opening the thorax, the surface of lungs was congested and sub-pleural spots were recognized as Tardieu's spots, a well-known sign of asphyxia. The silhouette of heart was preserved, and the coronary vessels were not occluded; but the thickness of the ventricles was increased, both in the left one (2.3 cm; normal 1.3-1.5 cm) and right one (1.3 cm; normal 0.3–0.5 cm), and in the septum (1 cm) and in their lumen a big blood clot was found (Figures 1A,B). After removing the clot, we found a papillary, whitish, multifocal lesion, the base of which was in the wall of the ventricle (Figures 1C,D). Histologically, in both the ventricles and the interventricular sept the number of muscle cells was increased, with an interposition of fibrous tissue confirming the cardiac hypertrophy (Figure 2A). Samples of the multiple papillary lesions were taken, and the hematoxylin and eosin stain (H&E) showed an extracellular fibrous matrix with elastic component and few cells interposed, while a single layer of cells covered the

1

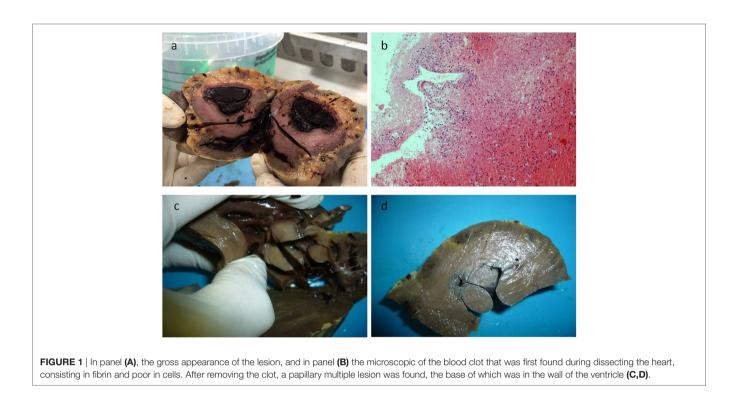

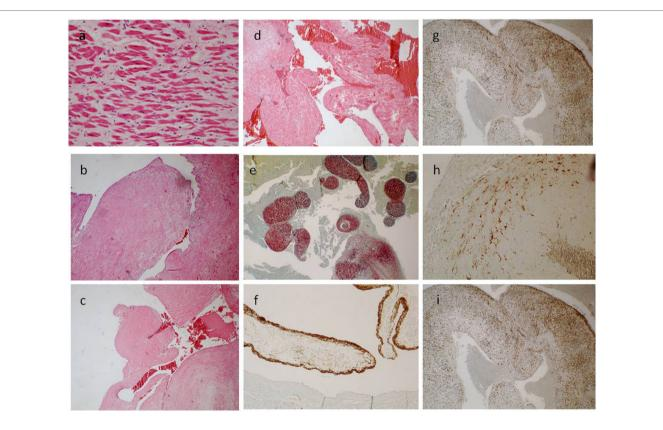

FIGURE 2 | (A) The ventricle hypertrophy (E/E 63x). (B–D) The papillary ventricular lesion consisted mainly in connective tissue, poor in cells [E/E 20x in (B), 10x in (C,D)]. (E) Collagen and elastic fibers (special stain. Sirius Red 10x). (F) The surface was positive for anti-FVIII (40x); and a diffuse, sparse positivity for anti-CD34 [20x in (G)] and anti-S-100 superficial and spars [20x in (I)] was found; few cells instead were positive for anti-Actin [40x in (H)].

structure (Figures 2B-D). We performed histochemical special stains that confirmed the presence of mainly collagen and elastic fibers (Figure 2E). Immunohistochemistry showed a positivity for anti-CD34 and anti-S-100 in the whole lesion, positivity for anti-FVIII on the surface and focal positivity for actin (Figures 2F-I). This morphology and immunophenotype were compatible with a cardiac papillary fibroelastoma. Histology of the lungs showed an irregular emphysema (Figure 3A), congested vessels, and the hemorrhagic spots in pleura, typical aspects of asphyxia and hypoxia. Furthermore, the alveoli were filled by proteinaceous exudates with eosinophilic granulocytes and erythrocyte extravasation (Figures 3B-D). Moreover, brain, liver, and multiorgan edema, congestion, and erhitrocyte extravasation were detected (Figures 4A-D). Our final diagnosis was of a death by eosinophilic pneumonia post-intensive care in a nearly drowned young man affected by cardiac papillary fibroelastoma.

DISCUSSION

Papillary fibroelastoma, also called fibropapilloma, or fibroelastic hamartoma, or Lambl's excrescence, is a rare benign lesion of heart (1). It is the second most common primary cardiac neoplasm, accounting for 4.4–8% of all tumors of the heart (2). The incidence is relatively low, but statistic dates are actually quite different from hospital to hospital. It is usually found accidentally in patients, either during magnetic resonance imaging, echocardiography, during cardiac surgery or autopsy (3, 4). The lesion can be seen at any age (mean: 60 years). Papillary fibroelastomas can be either single or multiple, the latter possibility especially if it develops on a damaged tissue, with valvular or ventricular or atrium location (5, 6). Clinically, the biggest lesions cause an obstruction of cardiac valves, where the lesion usually develops, or take a variable space in the atria or ventricles, so that symptoms that we can found are mainly related to defects of ejection of blood, i.e., hypertension in the pulmonary circle (for fibropapillomas that occur in the left sections of heart) or the systemic one (if they develop in the right sections). Smaller lesions can be asymptomatic even during the whole of patient's life and be found only accidentally during an imaging test or an autopsy, but they can easily break up with subsequent embolization. The consequences, therefore, can be extremely variable, from mesenteric angina to transient ischemic attacks, from claudicatio intermittens of limbs to arrhythmias and syncope or stroke. Therefore, irrespective of the size, papillary fibroelastoma can have a severe prognosis quoad valetudinem or quoad vitam (7). Histologically the papillary neoplasm is composed of variably thickened, broad papillae of varying lengths, lined by endothelial cells, with avascular connective tissue stroma, with variable, myxoid, fibrosis, or collagen (5). Immunohistochemical markers included, collagen type IV, muscle-specific actin, desmin, factor VIII-related antigen, CD34, S-100 protein, and calretinine. The cells covering the surface are positive for factor VIII-related antigen and CD34, in keeping with their presumed vascular endothelial origin, but also the S-100 protein may be positive (8).

In our case, we formulated the hypothesis of an arrhythmia, consequent to ventricles impairment, that caused a syncope and an accidental nearly drowning. Once rescued, the young man was admitted to hospital. He died after the intensive care, 36 h after the accident. Histology of the lungs, as described previously, showed irregular emphysema, congested vessels,

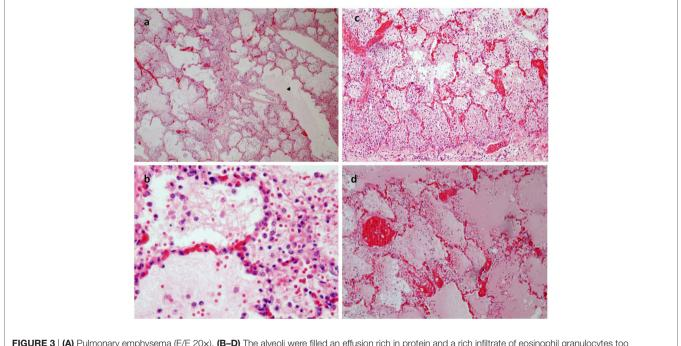

FIGURE 3 | (A) Pulmonary emphysema (E/E 20x). (B–D) The alveoli were filled an effusion rich in protein and a rich infiltrate of eosinophil granulocytes too [E/E 63x in (B); 40x in (C)]. (D) The congestion of pulmonary vessels and proteinaceus aedema (E/E 40x).

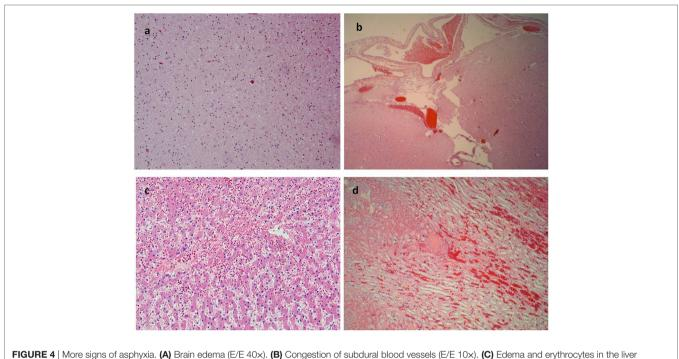



hemorrhagic aspects, and a proteinaceous edema with eosinophilic granulocytes. The presence of a pulmonary emphysema was compatible with a death by drowning and, therefore, by asphyxia, because in the first phase of nearly all the asphyctic conditions, one of the main mechanisms is a series of contractions of diaphragm, that let intrathoracic pressure increase, thus rupturing the alveolar septa and causing emphysema. The marked vascular congestion and extravasation of erythrocytes are compatible with asphyxia and hypoxia. In this case, a special feature consisted in pulmonary eosinophilia. Pulmonary eosinophilia is a rare condition but its diagnosis is challenging, because it can have the same diverse clinical and radiographic presentations seen in other common pulmonary conditions. Radiological manifestations show pulmonary infiltrates, characterized by foci of air-space consolidation and focal groundglass opacities, can be seen in pulmonary eosinophilia of all causes (9). Clinicians should be alert to these syndromes and must think of them in any lung disease differential diagnoses. In fact, apart idiopathic eosinophlilic pneumonia, we know many diseases in which an infiltration rich in eosinophils is found and the epidemiologic factors to be considered include exposure to certain parasites, toxic inhalation, medications and illicit drugs, as well as a history of asthma and atopy (10-12). Laboratory findings with peripheral eosinophilia occur in virtually all cases, either in the initial presentation or during the course of the disease, but are not always severe, or it can even lack since the initial clinical presentation, thereby making diagnosis difficult. In our case, at admission in the intensive care, imaging was negative as well as toxicology and laboratory finding. Peripheral eosinophilia was lacking, as pathological features associated did, like a granulomatous reaction that usually occurs in infections. This excluded a lung injury induced by pathogens or drugs. Histopathology showed the alveoli filled by proteinaceous exudates with eosinophilic granulocytes without evidence of parasitosis (no evidence of neutrophylic elements or granulomatous flogosis) or other clues for use of drugs such as amphetamine, heroin, or cocaine too (pneumocytes hyperplasia), or IgE-mediated damage (vasculitis). This confirmed an acute lung injury with hypoxia-related eosinophils. This could be due to the recent drowning, as described in literature (13, 14).

CONCLUDING REMARKS

Our diagnosis was a death by an eosinophilic pneumonia, which developed 36 h after nearly drowning in a subject with papillary fibroelastoma. This complicance is rare but possible. The case that we are reporting is important to know pathologies that are not frequent and that can lead to death, and because the microscopic tests are often important in solving the cases that come in forensic setting. The fall in the sea was due to an accidental cardiac event and there was no crime of murder or suicide or professional misconduct by intensive care physicians.

AUTHOR CONTRIBUTIONS

GM, EC, CB, and MN contributed equally to the manuscript.

REFERENCES

- Heath D, Thompson IM. Papillary "tumours" of the left ventricle. Br Heart J (1967) 29(6):950–4. doi:10.1136/hrt.29.6.950
- Shi J, Bai ZX, Zhang BG, Guo YQ. Papillary fibroelastoma of the aortic valve in association with rheumatic heart disease: a case report. *J Cardiothorac Surg* (2016) 16(11):6. doi:10.1186/s13019-016-0410-6
- Cianciulli TF, Soumoulou JB, Lax JA, Saccheri MC, Cozzarin A, Beck MA, et al. Papillary fibroelastoma: clinical and echocardiographic features and initial approach in 54 cases. *Echocardiography* (2016) 33(12):1811–7. doi:10.1111/echo.13351
- Steger CM, Hager T, Ruttmann E. Primary cardiac tumours: a single-center 41-year experience. ISRNCardiol (2012) 2012:906109. doi:10.5402/2012/906109
- Karimi M, Vining M, Pellenberg R, Jajosky R. Papillary fibroelastoma of tricuspid valve in a pediatric patient. *Ann Thorac Surg* (2013) 96(3):1078–80. doi:10.1016/j.athoracsur.2012.12.043
- Outomuro D, del Riego H, Grana DR, Milei J. Unusual location in the left ventricular outflow tract and atypical symptoms of cardiac papillary fibroelastoma. J Cardiovasc Med (Hagerstown) (2006) 7(10):768–70. doi:10.2459/01. JCM.0000247325.03278.39
- Val-Bernal JF, Mayorga M, Garijo MF, Val D, Nistal JF. Cardiac papillary fibroelastoma: retrospective clinicopathologic study of 17 tumors with resection at a single institution and literature review. *Pathol Res Pract* (2013) 209(4):208–14. doi:10.1016/j.prp.2013.02.001
- Rubin MA, Snell JA, Tazelaar HD, Lack EE, Austenfeld JL, Azumi N. Cardiac papillary fibroelastoma: an immunohistochemical investigation and unusual clinical manifestations. *Mod Pathol* (1995) 8(4):402–7.

- Price M, Gilman MD, Carter BW, Sabloff BS, Truong MT, Wu CC. Imaging of eosinophilic lung diseases. *Radiol Clin North Am* (2016) 54(6):1151–64. doi:10.1016/j.rcl.2016.05.008
- Cottin V. Eosinophilic lung diseases. Clin Chest Med (2016) 37(3):535–56. doi:10.1016/j.ccm.2016.04.015
- Hayakawa H, Sato A, Toyoshima M, Himokawa S, Taniguchi M. A clinical study of idiopathic eosinophilic pneumonia. *Chest* (1994) 105(5):1462–6. doi:10.1378/chest.105.5.1462
- Larrañaga JM, Marcos PJ, Pombo F, Otero-González I. Acute eosinophilic pneumonia as a complication of influenza A (H1N1) pulmonary infection. *Sarcoidosis Vasc Diffuse Lung Dis* (2016) 33(1):95–7.
- Bigatello LM, Zapol WM. New approaches to acute lung injury. Br J Anaesth (1996) 77(1):99–109. doi:10.1093/bja/77.1.99
- 14. Dani S. Pulmonary Pathology. London: Churchill Livingstone (2008).

Conflict of Interest Statement: The authors declare that the research was conducted in the absence of any commercial or financial relationships that could be construed as a potential conflict of interest.

Copyright © 2018 Mansueto, Capasso, Buccelli and Niola. This is an open-access article distributed under the terms of the Creative Commons Attribution License (CC BY). The use, distribution or reproduction in other forums is permitted, provided the original author(s) or licensor are credited and that the original publication in this journal is cited, in accordance with accepted academic practice. No use, distribution or reproduction is permitted which does not comply with these terms.