

## RESEARCH ARTICLE

# Assessing lumbar paraspinal muscle cross-sectional area and fat composition with T1 versus T2-weighted magnetic resonance imaging: Reliability and concurrent validity

J. R. Cooley<sup>1\*</sup>, J. J. Hebert<sup>1,2</sup>, A. de Zoete<sup>3</sup>, T. S. Jensen<sup>4,5,6</sup>, P. R. Algra<sup>7</sup>, P. Kjaer<sup>5,8</sup>, B. F. Walker<sup>1</sup>

**1** College of Science, Health, Engineering and Education, Murdoch University, Murdoch, Western Australia, Australia, **2** Faculty of Kinesiology, University of New Brunswick, Fredericton, New Brunswick, Canada, **3** Department of Health Sciences, Faculty of Science and Amsterdam Movement Science Research Institute, Vrije Universiteit, Amsterdam, The Netherlands, **4** Department of Diagnostic Imaging, Regional Hospital Silkeborg, Silkeborg, Denmark, **5** Department of Sports Science and Clinical Biomechanics, University of Southern Denmark, Odense M, Denmark, **6** Nordic Institute of Chiropractic and Clinical Biomechanics, Odense M, Denmark, **7** Noordwest Ziekenhuisgroep, Alkmaar, The Netherlands, **8** Health Sciences Research Centre, UCL University College, Odense M, Denmark

\* [J.Cooley@murdoch.edu.au](mailto:J.Cooley@murdoch.edu.au)



## OPEN ACCESS

**Citation:** Cooley JR, Hebert JJ, de Zoete A, Jensen TS, Algra PR, Kjaer P, et al. (2021) Assessing lumbar paraspinal muscle cross-sectional area and fat composition with T1 versus T2-weighted magnetic resonance imaging: Reliability and concurrent validity. *PLoS ONE* 16(2): e0244633. <https://doi.org/10.1371/journal.pone.0244633>

**Editor:** Zorica Buser, University of Southern California Keck School of Medicine, UNITED STATES

**Received:** July 8, 2020

**Accepted:** December 14, 2020

**Published:** February 5, 2021

**Copyright:** © 2021 Cooley et al. This is an open access article distributed under the terms of the [Creative Commons Attribution License](https://creativecommons.org/licenses/by/4.0/), which permits unrestricted use, distribution, and reproduction in any medium, provided the original author and source are credited.

**Data Availability Statement:** Data generated from this study are accessible at DOI: [10.5281/zenodo.3923621](https://doi.org/10.5281/zenodo.3923621).

**Funding:** This project was partially funded through a PhD scholarship (JRC) from the Chiropractic Australia Research Foundation (formerly COCA Research Ltd.) <https://chiropracticaustralia.org.au/research/> The funders had no role in study design,

## Abstract

### Purpose

Studies using magnetic resonance imaging to assess lumbar multifidus cross-sectional area frequently utilize T1 or T2-weighted sequences, but seldom provide the rationale for their sequence choice. However, technical considerations between their acquisition protocols could impact on the ability to assess lumbar multifidus anatomy or its fat/muscle distinction. Our objectives were to examine the concurrent validity of lumbar multifidus morphology measures of T2 compared to T1-weighted sequences, and to assess the reliability of repeated lumbar multifidus measures.

### Methods

The lumbar multifidus total cross-sectional area of 45 patients was measured bilaterally at L4 and L5, with histogram analysis determining the muscle/fat threshold values per muscle. Images were later re-randomized and re-assessed for intra-rater reliability. Matched images were visually rated for consistency of outlining between both image sequences. Bland-Altman bias, limits of agreement, and plots were calculated for differences in total cross-sectional area and percentage fat between and within sequences, and intra-rater reliability analysed.

### Results

T1-weighted total cross-sectional area measures were systematically larger than T2 (0.2 cm<sup>2</sup>), with limits of agreement  $\pm 10\%$  at both spinal levels. For percentage fat, no systematic bias occurred, but limits of agreement approached  $\pm 15\%$ . Visually, muscle outlining was

data collection and analysis, decision to publish, or preparation of the manuscript.

**Competing interests:** The authors have declared that no competing interests exist.

**Abbreviations:** LM, lumbar multifidi/multifidus; CSA, cross-sectional area.

consistent between sequences, with substantial mismatches occurring in <5% of cases. Intra-rater reliability was excellent (ICC: 0.981–0.998); with bias and limits of agreement less than 1% and  $\pm 5\%$ , respectively.

## Conclusion

Total cross-sectional area measures and outlining of muscle boundaries were consistent between sequences, and intra-rater reliability for total cross-sectional area and percentage fat was high indicating that either MRI sequence could be used interchangeably for this purpose. However, further studies comparing the accuracy of various methods for distinguishing fat from muscle are recommended.

## 1. Introduction

Over the last three decades, there has been a rapid increase in research interest regarding the role paraspinal muscles, and in particular the lumbopelvic stabilizing lumbar multifidi (LM), may play in relation to low back and leg pain. Most of this research has utilized diagnostic and functional imaging methods, including diagnostic ultrasound [1–4], computed tomography (CT) [5–7], and magnetic resonance imaging (MRI) [8–10]. From a previous systematic review [11], a comprehensive literature search from 1980–2017, focusing on imaging studies evaluating paraspinal muscles for various clinical, surgical, pathological, or anatomical reasons, identified an exponentially increasing use of advanced imaging to evaluate the paraspinal muscles (Fig 1). The majority of this research utilized MRI, particularly when looking at static evaluation of muscle.

Various MRI methods have been employed to assess the LM, ranging from the standard T1-weighted and T2-weighted spin-echo (spin echo) imaging sequences, to more sophisticated approaches such as functional [12, 13], opposed-phase [14], or chemical-shift MR [15], and MR spectroscopy [16]. However, spin echo (including fast/turbo spin echo) sequences are the most common methods used for MR imaging of the spine [17]. Studies incorporating spin echo imaging have utilised either T1-weighted [9, 18–21] or T2-weighted [8, 10, 22–25] sequences, but seldom provided the rationale for their sequence choice. There are, however, important technical considerations between T1 and T2-weighted sequences that could affect their ability to assess the anatomy or fat/muscle distinction within the LM.

Traditionally, T1-weighted sequences are described as providing greater anatomical detail than T2-weighted sequences (as T2-weighted sequences are more susceptible to motion artifact and lower signal-to-noise ratios) and better distinction between fat and fluid signal, due to the different T1 relaxation times of these two tissue types. Conversely, due to the longer T2 relaxation times for fat and fluid, the signals for these two tissues can both be high on T2-weighted sequences. Since muscle signal tends to be comparatively lower on T2 than on T1-weighted sequences, the signal difference between fat and muscle may be naturally greater on T2-weighted sequences [17, 26].

The question is whether these inherent differences are sufficient to negate our ability to apply these two sequences interchangeably, or even to compare outcomes between the two sequences. Suh et al. [27] compared the reliability of histographic analysis for T1 and T2-weighted sequences and found equivalent intra- and inter-rater reliability. However, this study did not include comparisons of muscle outlines, cross-sectional area (CSA) measures, or histographic outcomes between sequences.



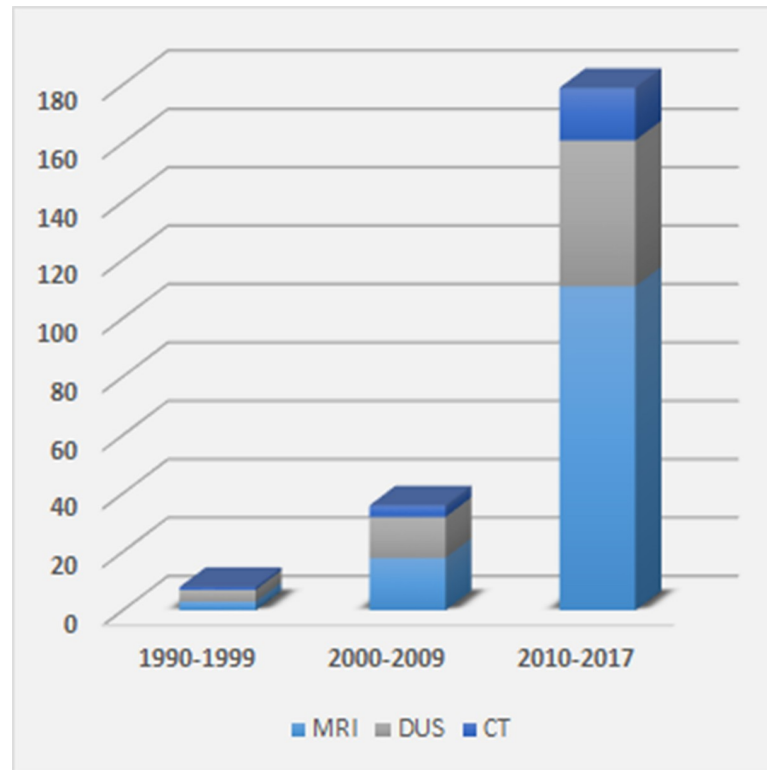

**Fig 1. Number of imaging-related lumbar multifidus muscle research publications by decade: 1990–2017.** MRI: magnetic resonance imaging; DUS: diagnostic ultrasound; CT: computed tomography [Databases: PubMed, Web of Science, Embase, SPORTDiscus, PEDro, CINAHL].

<https://doi.org/10.1371/journal.pone.0244633.g001>

While early evidence suggests that T1 and T2-weighted sequences are interchangeable for measuring paraspinal muscle morphology and atrophy, based on our literature search the validity of this assumption has not been previously tested. Therefore, the primary study objective was to examine the concurrent validity of LM morphology measures acquired from T2-weighted MR sequences compared to matched T1-weighted sequences. The secondary objective was to assess the intra-rater reliability of repeated LM measures for both T1 and T2-weighted imaging sequences.

## 2. Methods

Images accessed for this project were acquired within a general Dutch hospital population during 2009–2010. Authorization to access and evaluate images of the lumbar spine from this population, de-identified for all patient information, was provided by the head of the radiology department and the medical ethical committee of the Medical Centre Alkmaar, The Netherlands. Overall project approval was received from the Human Research and Ethics Committee at Murdoch University (approval: 2013/145). As the images were fully de-identified, no patient demographics or clinical details were available for analysis.

### 2.1 Imaging parameters

MR images were acquired on 1.5T Siemens Symphony and Espree scanners, using the following parameters: T1 (TR/TE 411–610/12 msec, flip angle 150°) and T2-weighted (TR/TE 3230–5630/88–104 msec, flip angle 170°) axial turbo spin echo images; 4mm slice thickness; image

resolution: 256 x 256 (T1), 320 x 320 (T2). Manual image angulation through the abnormal disc was made on the T1-weighted sequence, then copied for T2 image acquisition. To ensure muscle anatomy was directly matched across selected sequences, the location of axial slices was matched between the T1 and T2-weighted sequences by cross-referencing with the sagittal slices and confirming that the table and image slice location protocols were identical. Sequences that could not be precisely matched were excluded from analysis.

## 2.2 Image selection

Based on sample size calculations for agreement studies ( $\alpha = 0.05$ ;  $\beta = 0.90$ ;  $k = 0$ ) [28], 45 cases were required for analysis. These were randomly selected from a pool of 100 non-surgical MRI cases allocated for use by the Medical Centre, using a random number generator [29]. As the two imaging sequences of each patient were only being directly compared to each other, neither the presence or absence of surrounding pathology, nor the type of pathologies present were used for inclusion/exclusion purposes. Cases were included as long as they were of sufficient quality and scope to demonstrate the LM at L4/5 (L4) and L5/S1 (L5) bilaterally on both sequences, and did not demonstrate primary paraspinous muscle disease that would affect comparison (e.g., diffuse muscle edema). A total of 51 cases were randomly selected and reviewed, with exclusion of six cases which either did not demonstrate the required anatomical landmarks (3), demonstrated quality issues significant enough to affect measurement accuracy (e.g., abnormal alignment, severe pathology) (2), or failed to align the slice levels between the two sequences (1). The 45 cases included were sub-divided by spinal level (L4 and L5) and imaging sequence (T1 and T2) into 180 images and assessed bilaterally.

Image slice selection for each spinal level was based on the image that best demonstrated the following anatomical landmarks bilaterally: facet joints / articular processes, laminae, spinous process, and the lateral border of the LM on the same slice, as determined by the lead examiner (JC). Although this approach resulted in some between-case variation in slice levels, it did ensure the slices with the clearest LM boundaries were included. Once selected, each image was randomly assigned and encoded with a sequential image number by an assistant not associated with the project. This ensured the examiners were blinded to the randomization process and that the individual cases, spinal levels, and imaging sequences were assessed randomly. To undertake a second round of measurements, all images were re-randomized as above, with only the new image code included on the images.

## 2.3 Muscle morphology measurement procedures

The images selected were used to quantify muscle area versus fatty infiltrated tissue of the LM on T1 and T2-weighted sequences. Measures of LM morphology included: total CSA; total muscle (i.e., fat-free) CSA; and, total fat CSA. Measurement procedures were undertaken in a three-step process (described below) by the lead examiner (JC), who had over 30 years of experience in MRI interpretation as well as previous experience using sliceOmatic software.

To perform the measurements, we utilized sliceOmatic v5.0.7d [TomoVision, Magog, Canada]; it compared favourably in comparison studies with several of the above programs for adipose tissue assessment on MRI [19], and has been used extensively in adipose tissue and muscle quantification analysis research throughout the body [30] and specifically for evaluating cross-sectional LM morphology on MRI [20, 31]. This system allows for outlining muscle CSA and specific quantification of the fat and muscle tissue, including inbuilt calculation protocols which automatically adjusted for the different matrix sizes between the MR sequences used.

**2.3.1. Determining the muscle/fat transition value.** For this study, we needed to account for variations between signal intensity and image acquisition size to compare different spin echo sequences, as well as considering the variations in image intensity from superficial to deeper structures, or from side to side, that can be present within an image. To identify a threshold value between muscle and fat also requires accounting for the fact that as muscle degrades towards fat it may do so gradually rather than fully, such that a broad grey-scale transition is present on the image. To attempt to account for each of the above variables, a protocol was developed using a histogrammic threshold analysis procedure, as this was considered to be the most efficient and consistent method to apply.

To determine the muscle/fat threshold value to apply bilaterally across the full depth of each muscle, the lead examiner acquired an initial histogram for each image by first outlining both multifidus muscles (connected via the subcutaneous fat but excluding any vertebral structures—see [Fig 2A and 2B](#)). The threshold was then determined by identifying the point at which the histogram curve intersected the X-axis to the nearest value of ten (see inset within [Fig 2B](#)). As this was a new cut-off determination method, the mean of two measures was acquired. The initial outline was deleted and a second outline acquired as described above, with the new intersecting value recorded. The average of these two values was inputted into a spreadsheet as the muscle/fat segmentation threshold.

For 25 images (14%), there was an insufficient amount of lean muscle mass on one or both sides of the image to acquire a valid histogram reading. In those instances, a visual estimation of the transition value between muscle and fat was determined by moving the cursor over pixels of muscles on each side and selecting a grey level image value that the examiner felt best represented the transition threshold. Although this process introduced a subjective element into the procedure, this scenario reflects clinical practice and represents a pragmatic solution to the interpretation of challenging images.

**2.3.2. Total CSA outlining procedure.** Left and right multifidus outlines were individually traced with a computer mouse to create regions of interest corresponding to the cross-section of the muscle at that spinal level. For each measurement, the entire muscle boundary was manually outlined up to, but excluding, the cortical margins of the vertebral arch and supraspinous ligament medially and anteriorly, and posteriorly up to, but excluding, the superficial fascia. The clearest evidence of a fat/fascial boundary between the LM and erector spinae was used for the lateral margin. All muscle and fat within these boundaries were included. These measurement parameters accord with recent recommendations for assessing paraspinous muscle morphology [11, 15]. A detailed description of the outlining parameters applied, including methods for addressing variations from the “normal” boundary appearances, can be found in [S1 File](#).

To assess qualitatively the similarity of anatomical outlines between imaging sequences, a snapshot of the initial outlined image was saved for later comparison of the muscle outlines between imaging sequences. Once all CSA measures were completed, the matching images between each sequence were overlaid (by making one image partially transparent), and the muscle boundaries divided into approximate quadrants. Screen magnification was set at 200%, and each quadrant’s outline between images rated as 0 = perfect/near perfect; 1 = mild mismatch; or, 2 = significant mismatch. Each muscle quadrant was rated individually and separately by two different examiners (JC, ADZ) for consistency of anatomical outlining between sequences (see [Fig 2C](#)). The protocols used to determine CSA outlining consistency were tested on five cases by each examiner, revised for clarity by consensus, and then performed on all cases. The final protocols used, including the criteria for qualitative agreement, can be found in [S2 File](#). Once all ratings were initially completed, a follow-up consensus meeting was



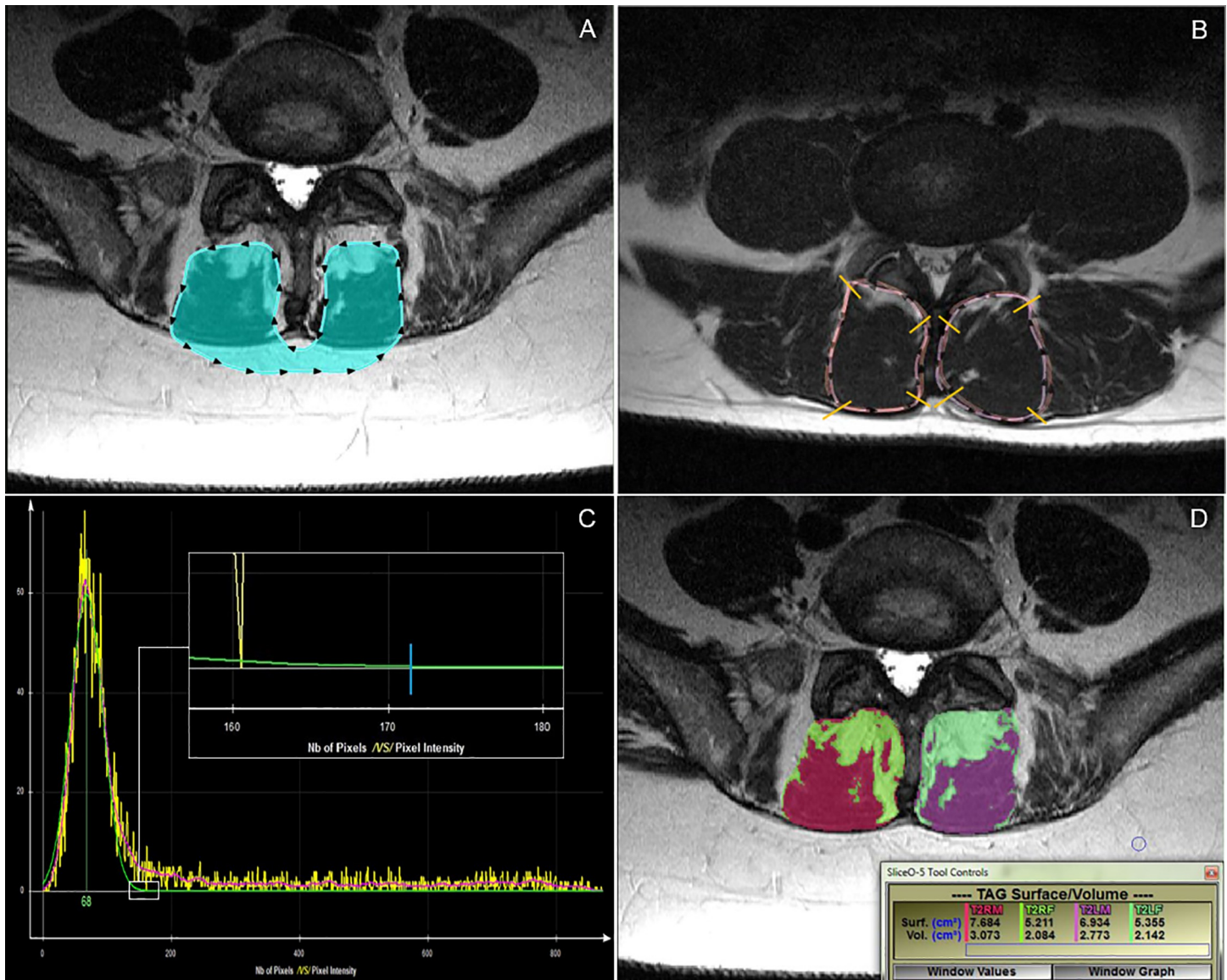

**Fig 2. Different measurement procedure examples.** A: Histogram outlining process. B: Histogram from A. Small white box indicates the region of intersection of the green histogram line with the X-axis at "0". Note: to identify the point at which the histogram curve contacted the X-axis to the nearest value of 10, one must zoom in on the histogram within the sliceOmatic program. The inset box shows the point of intersection of the green histogram line with the X-axis, indicated by the blue line. In this example, the cut-off point would be 170. C: Overlapped T1-weighted and T2-weighted total cross-sectional area outlines for visual comparison. D: Fat (bright green/pale green) and muscle (red/purple) tissue highlighted, with related measurement outcomes [surf. measures (cm<sup>2</sup>) apply].

<https://doi.org/10.1371/journal.pone.0244633.g002>

held and any discrepancies between examiner ratings discussed to reach final agreement on each rating.

**2.3.3. CSA measurements.** Fat and muscle tissues were color-tagged by side and by imaging sequence for assigning measurement values (e.g., T2 right muscle = red; T2 left muscle = purple). The right and left-sided muscle outlines were then filled in with their corresponding color tag, creating total area and tissue-specific cross-sectional measurements that were exported to a spreadsheet for later analysis (see Fig 2D). SliceOmatic has the capacity for multiple images to be opened simultaneously, which allowed for assessment of images in groups of five. Once all images in a group were measured and the data exported, the outlines

for each image were deleted. Those five images were then randomly reassessed by the same examiner and the measurement data exported. The means of these two measurements were used to analyse the CSA.

**2.3.4. Intra-rater analysis.** To assess intra-rater reliability of the CSA measures, all 180 images were re-randomized and recoded, histogram analysis repeated, and muscles measured preformed bilaterally by JC at L4 and L5. To provide a period of time to reduce the likelihood of memory carryover, this phase started three weeks after all initial measurements had been completed.

## 2.4. Statistical analyses

Cross-sectional area measurements were recorded by level, side, and imaging sequence. Data were checked for non-plausible entries. Bland-Altman (BA) analysis (bias and limits of agreement (with 95% CIs)) and plots were calculated to compare T1 with T2-weighted outcomes for total CSA and percentage fat CSA. As percentage muscle CSA was merely the inverse result of percentage fat CSA, this measure was not reported.

While understanding the potentially arbitrary nature of establishing limits of agreement (LOA) for this study, an *a priori* range for acceptable variations in LOA of  $\pm 10\%$  was set, based on previous studies on differences in multifidus CSA between symptomatic and normal/asymptomatic low back pain subjects [20, 32–36]. To apply this threshold to CSA values, the overall means for total CSA at L4 and L5 were calculated (based on the average of the means between the first and second measures of both sequences), with a mean total CSA at L4 of 10.0 cm<sup>2</sup>, and at L5, 10.8 cm<sup>2</sup>. For consistency of interpretation, the LOA 10% variability threshold for total CSA was set at  $\pm 1.0$  cm<sup>2</sup> for both spinal levels.

For the second round of measures, CSA was recorded by level and side, then the muscle CSA, fat CSA, total CSA, and percentage fat CSA quantitatively analysed against the initial measurements using two-way mixed effects, absolute agreement, single-rater intraclass correlation coefficients (ICC (3,1)); intra-rater ICC values greater than 0.90 were considered excellent [37]. Standard error of measurement and minimal detectable difference [ $1.96 \times \text{SQRT}(2) \times \text{SEM}$ ] were determined.

To look more precisely at the distribution of any measurement variability relating to total CSA, percentage fat CSA and percentage muscle CSA, BA bias and 95% LOA statistics and plots were calculated for T1 and T2-weighted intra-rater measures. The *a priori* LOA threshold of  $\pm 10\%$  (see above) was applied.

As there was a minimal difference in outcomes between sides for all analyses, right and left-sided outcomes were assessed together; agreement and reliability outcomes were reported bilaterally. The ICCs were calculated using SPSS v24 [IBM, Illinois, USA], while bias and LOA were calculated with STATA 15.1 [StataCorp LLC, Texas, USA] (for STATA coding, see [S3 File](#)).

## 3. Results

We included data from 45 participants (age and sex data excluded from cases), totalling 360 individual muscles analysed. The mean ( $\pm$ SD) total CSA at L4 was 10.06 ( $\pm 2.06$ ) cm<sup>2</sup> (range: 5.98–17.23 cm<sup>2</sup>) on T1-weighted sequences and 9.84 ( $\pm 2.07$ ) cm<sup>2</sup> (range: 5.80–16.65 cm<sup>2</sup>) on T2-weighted sequences; at L5, 10.92 ( $\pm 1.84$ ) cm<sup>2</sup> (range: 7.29–15.32 cm<sup>2</sup>) on T1-weighted and 10.71 ( $\pm 1.91$ ) cm<sup>2</sup> (range: 7.24–15.47 cm<sup>2</sup>) on T2-weighted sequences.

### 3.1 Levels of agreement between imaging sequences

The statistical outcomes and BA plots are provided in [Table 1](#) and [Fig 3](#), respectively. For total CSA measurements at L4 and L5, T1-weighted sequences systematically measured 0.2 cm<sup>2</sup>

**Table 1. Bland-Altman analysis: T1 and T2-weighted measures for total cross-sectional area (TCSA) and percentage fat (Fat %).**

Bilateral (CSA)	N	Bias [cm <sup>2</sup> ]	[95% CI]	Upper LOA	[95% CI]	Lower LOA	[95% CI]	Bias (Range) [cm <sup>2</sup> ]	Magnitude (Range) [cm <sup>2</sup> ]
T1 vs T2 TCSA L4	90	0.23	[0.13, 0.32]	1.11	[0.96, 1.29]	-0.66	[-0.48, -0.80]	-0.69, 2.31	5.90, 16.94
T1 vs T2 TCSA L5	90	0.21	[0.13, 0.29]	0.96	[0.83, 1.11]	-0.54	[-0.39, -0.66]	-1.10, 2.21	7.27, 15.40
Bilateral (Fat % of CSA)*	N	Bias [%]	[95% CI]	Upper LOA	[95% CI]	Lower LOA	[95% CI]	Bias (Range) [cm <sup>2</sup> ]	Magnitude (Range) [cm <sup>2</sup> ]
T1 vs T2 Fat % L4	90	-0.86	[-2.46, 0.74]	14.29	[11.78, 17.35]	-16.02	[-12.96, -18.53]	-10.14, 30.56	8.94, 75.29
T1 vs T2 Fat % L5	90	0.59	[-1.10, 2.29]	16.64	[13.99, 19.88]	-15.46	[-12.22, -18.12]	-10.77, 29.50	12.86, 80.53

CI: confidence interval; LOA: limits of agreement.

\*All % muscle results were inversely identical to % fat results so were not included.

<https://doi.org/10.1371/journal.pone.0244633.t001>



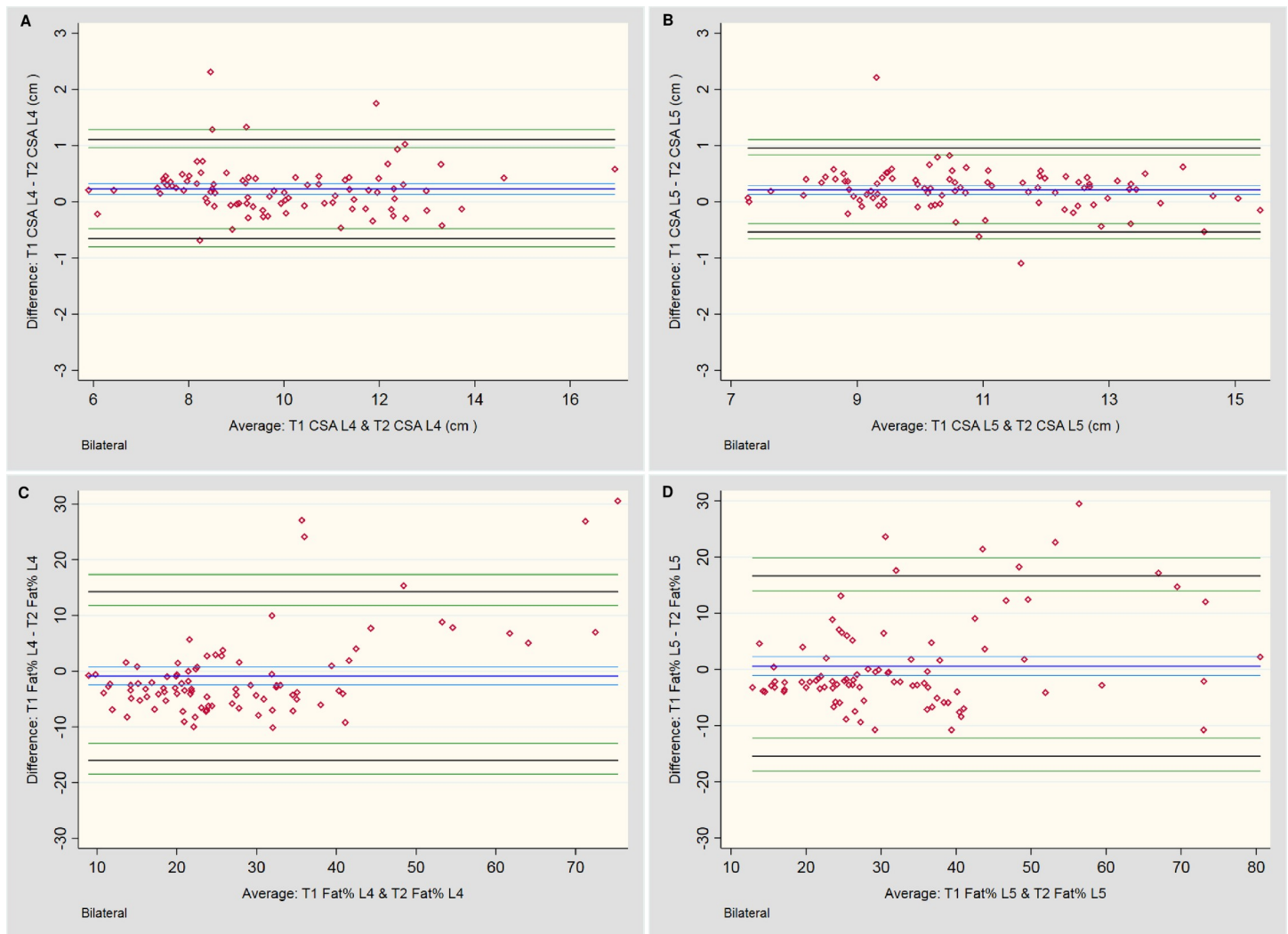

**Fig 3. Bland-Altman plots for between-sequence measures. A & B:** Total cross-sectional area (CSA) measures of the lumbar multifidi bilaterally at L4 and L5, respectively. **C & D:** Total fat area as a percentage of Total CSA (Fat %) bilaterally at L4 and L5, respectively.

<https://doi.org/10.1371/journal.pone.0244633.g003>



Table 2. Ratings for visual assessment of muscle outline.

	Right-sided ratings = 2*	Right-sided ratings = 1	Right-sided ratings = 0	Totals	Left-sided ratings = 2	Left-sided ratings = 1	Left-sided ratings = 0	Totals
<b>L4</b>								
Anterior	3	9	33	45	3	8	34	45
Medial	1	3	41	45	0	4	41	45
Posterior	1	6	38	45	3	4	38	45
Lateral	5	6	34	45	7	2	36	45
Totals (%)	10 (6)	24 (13)	146 (81)	180	13 (7)	18 (10)	149 (83)	180
<b>L5</b>								
Anterior	2	6	37	45	2	11	32	45
Medial	0	7	38	45	1	1	43	45
Posterior	0	1	44	45	1	1	43	45
Lateral	3	11	31	45	3	6	36	45
Totals (%)	5 (3)	25 (14)	150 (83)	180	7 (4)	19 (11)	154 (86)	180

\* Ratings: 2 = significant mismatch between images; 1 = mild mismatch between images; 0 = perfect/ near perfect overlap between images

<https://doi.org/10.1371/journal.pone.0244633.t002>

larger than T2, although this would be an unimportant difference during practical application. Even with the small number of values outside the LOA range, the distribution of differences of the mean total CSA for the LM at both L4 and L5 appears relatively consistent across all measurement averages, falling within  $\pm 10\%$ . However, analysis of fat as a percentage of total CSA was less consistent. Although no systematic bias was noted between the two imaging sequences, the LOA for percentage fat approached  $\pm 15\%$  overall.

### 3.2. Muscle outlining consistency

Visual analysis of muscle outlining demonstrated perfect or nearly perfect consistency between sequences, at each level and bilaterally, in 83% of cases (Table 2). Conversely, significant outlining mismatches only occurred bilaterally along 4.8% of the muscle boundaries, being twice as common at L4, and much more likely to involve the anterior or lateral margins (80%).

Regarding the distribution of cases requiring consensus for agreement of ratings (Table 3), the spinal levels and sides were relatively equal; however, the anterior and lateral margins were more than twice as likely to require discussion to reach consensus. This corresponds with the higher levels of outlining variations at the anterior and lateral boundaries between imaging sequences noted in the visual analysis.

Table 3. Cases requiring consensus between raters for visual assessment of muscle outline.

	L4		L5		Totals	%*
	Right	Left	Right	Left		
Anterior	8	6	8	9	31	17
Medial	3	2	3	3	11	6
Posterior	4	5	2	1	12	7
Lateral	6	6	10	7	29	16
Totals	21	19	23	20	-	-
% totals*	12	11	13	11	-	-

\* Each % total is based on Total/180 rating pairs

<https://doi.org/10.1371/journal.pone.0244633.t003>

**Table 4. Intra-rater reliability for measurement of cross-sectional area (CSA).**

Tissue type (level)	N	Mean (SD)(cm <sup>2</sup> ) 1 <sup>st</sup> measures	Mean (SD)(cm <sup>2</sup> ) 2 <sup>nd</sup> measures	ICC (95% CI)*	SEM (cm <sup>2</sup> )	MDD (cm <sup>2</sup> )
<b>T1</b>						
Fat CSA (L4)	90	2.72 (1.68)	2.68 (1.64)	0.998 (0.995–0.998)	0.074	0.206
Fat CSA (L5)	90	3.56 (1.74)	3.51 (1.77)	0.996 (0.993–0.998)	0.111	0.308
Muscle CSA (L4)	90	7.34 (2.36)	7.36 (2.31)	0.993 (0.989–0.995)	0.195	0.541
Muscle CSA (L5)	90	7.36 (2.36)	7.39 (2.38)	0.995 (0.993–0.997)	0.168	0.465
Total CSA (L4)	90	10.06 (2.06)	10.04 (2.00)	0.988 (0.983–0.992)	0.222	0.615
Total CSA (L5)	90	10.92 (1.84)	10.90 (1.87)	0.990 (0.985–0.993)	0.186	0.514
<b>T2</b>						
Fat CSA (L4)	90	2.77 (1.29)	2.75 (1.28)	0.994 (0.990–0.996)	0.100	0.276
Fat CSA (L5)	90	3.46 (1.54)	3.45 (1.54)	0.988 (0.982–0.992)	0.169	0.468
Muscle CSA (L4)	90	7.07 (2.01)	7.11 (2.00)	0.990 (0.985–0.993)	0.200	0.555
Muscle CSA (L5)	90	7.24 (2.06)	7.19 (1.98)	0.981 (0.971–0.987)	0.278	0.772
Total CSA (L4)	90	9.84 (2.07)	9.86 (2.04)	0.989 (0.983–0.993)	0.216	0.598
Total CSA (L5)	90	10.71 (1.91)	10.64 (1.87)	0.984 (0.976–0.989)	0.239	0.663
Tissue type (level)	N	Mean (SD)(%) 1 <sup>st</sup> measures	Mean (SD)(%) 2 <sup>nd</sup> measures	ICC (95% CI)*	SEM (%)	MDD (%)
<b>T1**</b>						
Fat/CSA% (L4)	90	27.43 (16.55)	27.03 (16.26)	0.998 (0.996–0.999)	0.733	2.033
Fat/CSA% (L5)	90	33.12 (16.63)	32.62 (16.82)	0.997 (0.995–0.998)	0.916	2.539
<b>T2**</b>						
Fat/CSA% (L4)	90	28.29 (12.14)	28.08 (12.05)	0.993 (0.989–0.995)	1.012	2.805
Fat/CSA% (L5)	90	32.52 (14.07)	32.45 (13.62)	0.986 (0.978–0.990)	1.639	4.246

ICC: intraclass correlation coefficient; SD: standard deviation; CI: confidence interval; SEM: standard error of measurement; MDD: minimal detectable difference.

\* All ICC values significant at  $p = 0.000$ .

<https://doi.org/10.1371/journal.pone.0244633.t004>

### 3.3. Intra-rater reliability, bias, and limits of agreement

Reliability was excellent for all CSA measures, with ICC values ranging from 0.981–0.998 (Table 4). Neither location (L4 or L5) nor sequence (T1 or T2-weighted) resulted in any important reduction in reliability.

Table 5 and Fig 4 provide summaries of the descriptive outcomes and BA plots, respectively, for the total CSA. The initial measures were slightly larger (0.1 cm<sup>2</sup>) than the second,

**Table 5. Bland-Altman analysis: Intra-rater measurement of total cross-sectional area (TCSA) and percentage fat (Fat %).**

Bilateral (CSA)	N	Bias [cm <sup>2</sup> ]	[95% CI]	Upper LOA	[95% CI]	Lower LOA	[95% CI]	Bias (Range) [cm <sup>2</sup> ]	Magnitude (Range) [cm <sup>2</sup> ]
T1 vs T1 TCSA L4	90	0.02	[-0.04, 0.09]	0.63	[0.53, 0.75]	-0.58	[-0.46, -0.68]	-0.67, 1.16	6.03, 16.99
T1 vs T1 TCSA L5	90	0.02	[-0.03, 0.08]	0.54	[0.45, 0.65]	-0.50	[-0.40, -0.59]	-0.66, 1.23	7.29, 15.31
T2 vs T2 TCSA L4	90	-0.02	[-0.08, 0.04]	0.58	[0.48, 0.70]	-0.62	[-0.50, -0.72]	-1.67, 0.61	5.85, 16.61
T2 vs T2 TCSA L5	90	0.07	[-0.00, 0.14]	0.72	[0.61, 0.85]	-0.59	[-0.46, -0.70]	-0.66, 1.59	7.13, 15.36
Bilateral (Fat % of CSA)*	N	Bias [%]	[95% CI]	Upper LOA	[95% CI]	Lower LOA	[95% CI]	Bias (Range) [cm <sup>2</sup> ]	Magnitude (Range) [cm <sup>2</sup> ]
T1 vs T1 Fat % L4	90	0.40	[0.18, 0.62]	2.50	[2.15, 2.92]	-1.70	[-1.28, -2.05]	-2.12, 3.66	8.35, 88.99
T1 vs T1 Fat % L5	90	0.49	[0.24, 0.74]	2.82	[2.44, 3.29]	-1.84	[-1.37, -2.22]	-3.49, 4.03	10.78, 80.14
T2 vs T2 Fat % L4	90	0.21	[-0.09, 0.50]	2.99	[2.53, 3.55]	-2.58	[-2.01, -3.04]	-4.53, 5.05	9.45, 67.86
T2 vs T2 Fat % L5	90	0.07	[-0.42, 0.56]	4.70	[3.93, 5.64]	-4.56	[-3.63, -5.33]	-15.20, 4.37	11.60, 77.80

CI: confidence interval; LOA: limits of agreement.

\* Muscle % results were merely inversely proportional to fat % results, so are not included.

<https://doi.org/10.1371/journal.pone.0244633.t005>



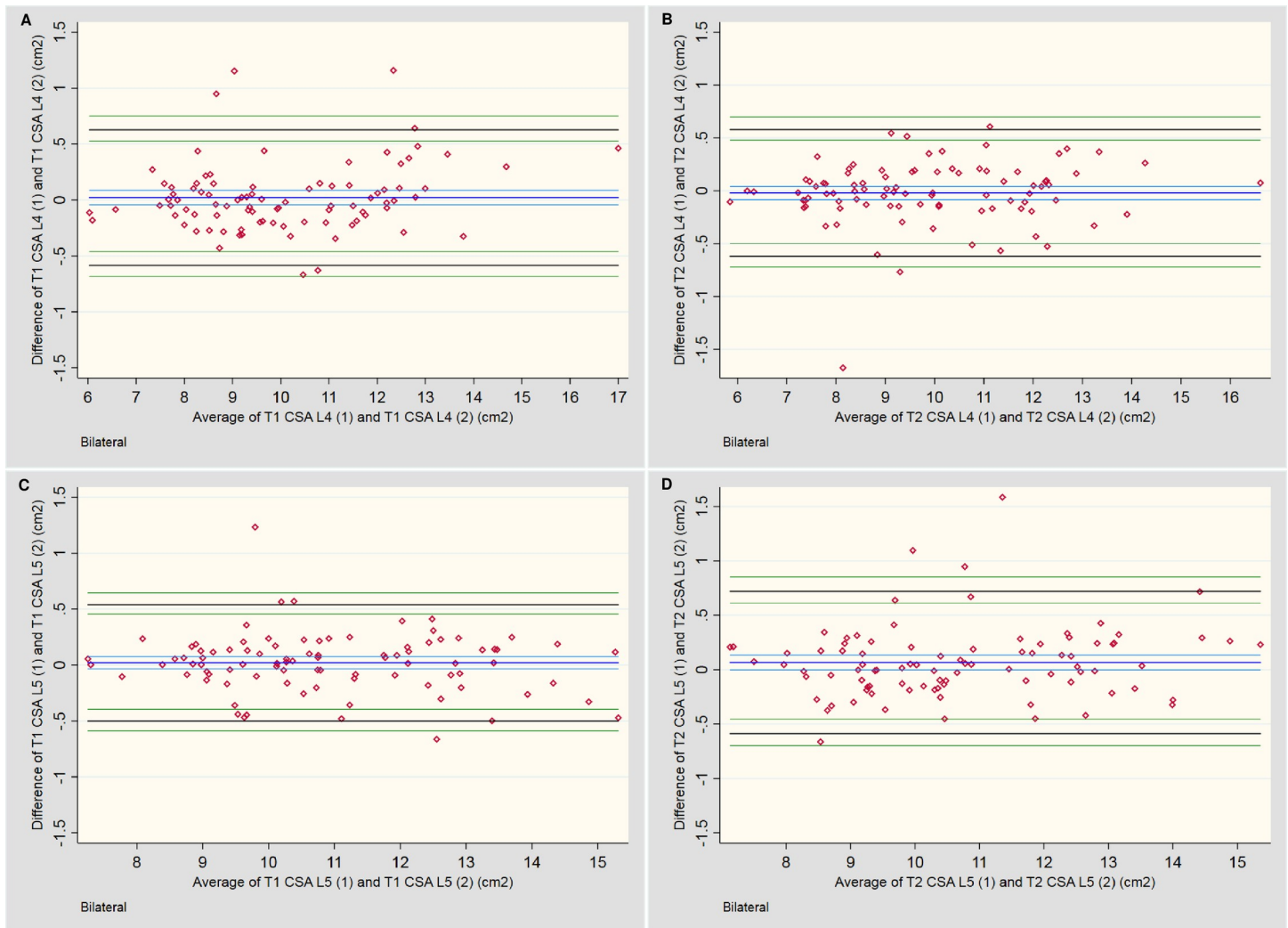

**Fig 4. Bland-Altman plots for intra-rater assessment of total CSA.** A & B: Measures of the lumbar multifidi at L4 for T1 and T2-weighted imaging, respectively. C & D: Measures of the lumbar multifidi at L5 for T1 and T2-weighted imaging, respectively.

<https://doi.org/10.1371/journal.pone.0244633.g004>

but the distribution was generally consistent across the range of measurements. Any larger variations tended to occur in muscles with a smaller total CSA.

Table 5 and Fig 5 provide the descriptive outcomes and BA plots, respectively, for the *percentage fat* CSA. A slight systematic bias was noted for two outcomes, with a tendency towards larger percentage outcomes for the first measures; however, this bias was less than 1.0% at either level and for either sequence. A mild increase in variability of measures occurred once ~60% fat was present. On the T2-weighted sequences at L5 (Fig 5D), two outcomes exceeded the 10% variability threshold between measures, which appears to have artificially increased the LOA compared to the other three plots. The remaining measures fell within  $\pm 5\%$ .

## 4. Discussion

When considering the interchangeability of T1 and T2-weighted sequences to measure the lower lumbar multifidus muscles, the total CSA would appear to be consistent between sequences, but not necessarily when measuring the CSA of different tissue types (e.g., fat)



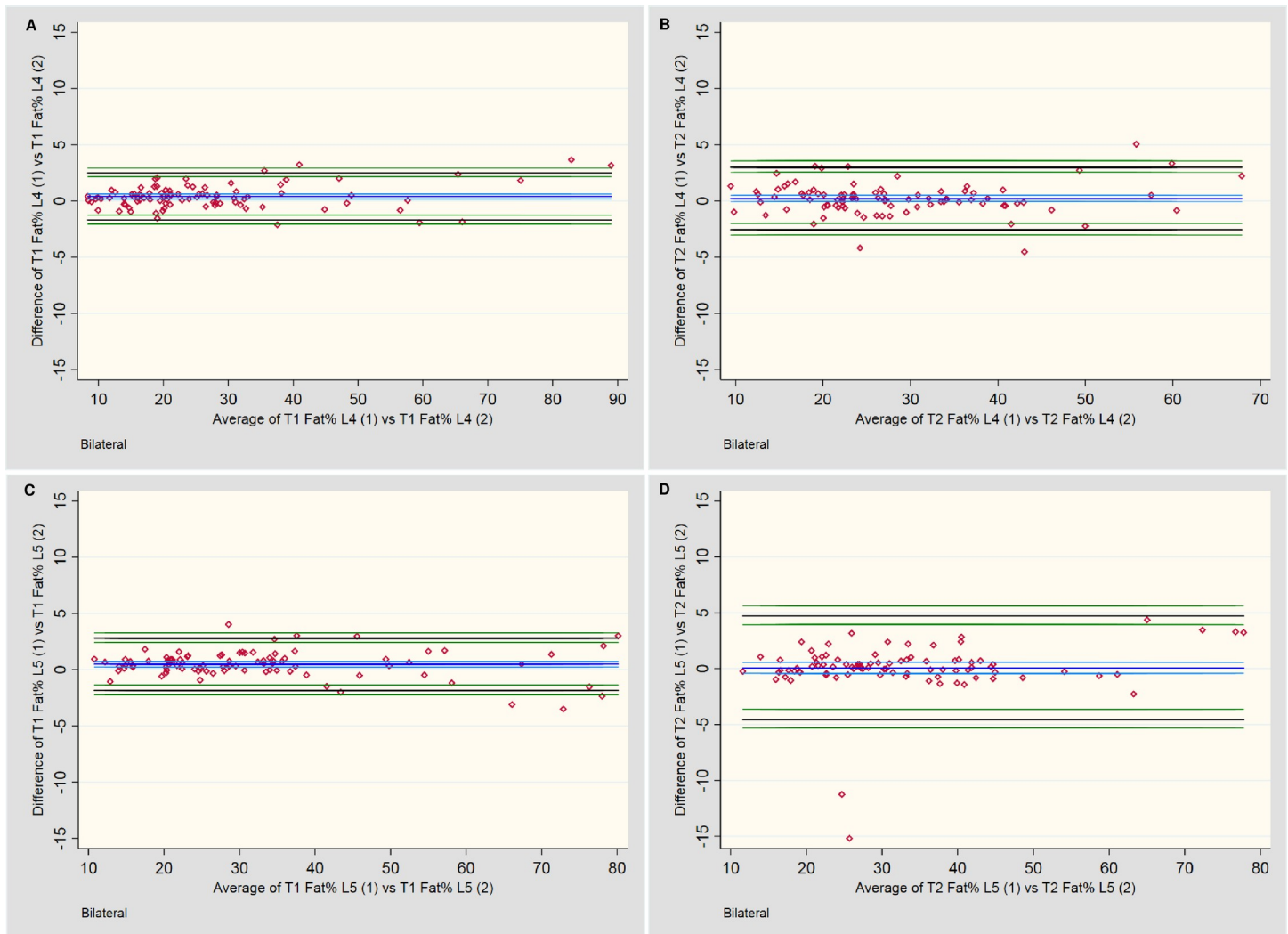

**Fig 5. Bland-Altman plots for intra-rater assessment of fat percentage (Fat %) of total CSA. A & B:** Measures of the lumbar multifidi Fat % at L4 for T1 and T2-weighted imaging, respectively. **C & D:** Measures of the lumbar multifidi Fat % at L5 for T1 and T2-weighted imaging, respectively.

<https://doi.org/10.1371/journal.pone.0244633.g005>

within the muscle boundaries. Although no systematic bias was present between the two sequences when assessing the percentage of fat within the total CSA, the differences between sequences became more variable when less muscle was present.

Contributing factors for the increased variability in distinguishing muscle from fat between sequences may include: 1) for a small percentage of cases, muscle outlining was substantially different between sequences; however, this affected cases with ample healthy muscle tissue as well as reduced muscle tissue, so would seem to be a small contributor; 2) the ability of the software's histogram tool to identify muscle and fat peaks when there were limited amounts of muscle was problematic, requiring visual estimation of the threshold values, which introduced potential for threshold value error between sequence; but cases assessed with the visual method only contributed to some of the outliers so this doesn't account for all variability; 3) T1-weighted sequences may inherently have higher fat signal than T2-weighted sequences, which could have accentuated the differences between T1 and T2-weighted tissue signal as the fat percentage increased; conversely, muscles with severe atrophy secondary to chronic muscle

edema may have been included, resulting in mild accentuation of T2-weighted versus T1-weighted muscle signal differences in a small number of cases.

Neither the spinal level nor body side had a notable impact on any measurement outcomes. Additionally, as ~95% of muscle outlines showed minimal to no difference between sequences, any agreement that was found in the total CSA measurements was based on direct matching of muscle outlines, not fortuitously similar cross-sectional measures of incorrectly outlined muscles. This confirms that outlining of muscles can also be performed consistently on either MR sequence—although the following limitations should be considered.

When outlining the muscle boundaries, adequate visualization of landmarks is crucial for consistency. Two key factors came into play in this regard: 1) the variability of anatomy between patients; 2) the variability of landmarks between MR sequences in the same patient. When considering “between patient” variability, the medial and posterior boundaries had relatively consistent margins to follow, with the spinous process and posterior fascial boundaries generally fully visible on every image. These two boundaries were the least likely to show a significant mismatch between sequences, or to require a consensus discussion to confirm an outline rating. For the anterior and lateral margins, this was not the case.

A protocol has been suggested to alleviate variations in outlining these margins [15], and we developed an additional protocol (see [S1 File](#)), which improved consistency; however, these accommodations are unable to address all potential variations in slice plane anatomy. Anteriorly, the laminar cortex may or may not be visible across the full margin, and the facet joint / articular process anatomy may be fully, or only partially, present; the presence of facet joint hypertrophy adds another layer of complexity.

Laterally, the margins between the multifidus and erector spinae muscles are often indistinct, particularly when the patient has less body fat to enhance the fascial boundaries. The upper and lower aspects of this margin are at times effectively invisible, with no adjacent reference points to assist. Each of these issues is likely to require the examiner to “estimate” the true boundaries.

When comparing the ability of T1 and T2-weighted sequences to assess the LM anatomy in the same patient, subtle variations in brightness or darkness of muscle boundary anatomy, difference in image matrix size (i.e., small differences in magnification when viewing the margins), and slight variations in slice location due to patient movement or breathing differences between slice acquisitions, may ultimately determine whether the muscle boundaries will be visible. This effect was most apparent at the anterior and lateral margins in a small number of cases in our study, due to the inherent challenges previously discussed. [Fig 6](#) exemplifies these issues.

Intra-rater agreement was excellent and consistent for both imaging sequences, with the small variations that did occur within the total and percentage fat CSA unlikely to represent a clinically important difference for multifidus measures. This indicates that the challenges in identifying LM boundaries can be substantially overcome by using a standardized approach, with the appropriate protocols in place to address issues of poor boundary visualization. Two prior studies utilizing the sliceOmatic software to measure the multifidus muscle morphology reported similarly high intra-rater reliability, although these studies only reported an overall outcome from a single MRI sequence [20, 31]. Our study is the first to use sliceOmatic to directly assess intra-rater reliability measures of the LM across different imaging sequences.

Some limitations with this study were identified and accounted for where feasible. First, as the images were accessed from an existing database, there was no control as to how the images were acquired. Additionally, muscles in a variety of states of health, and images that did not always clearly demonstrate all muscle boundaries, were included. These variables required occasional compromises when selecting cases for inclusion, with slices containing clear demonstrations of muscle boundaries bilaterally, at two spinal levels, across both imaging



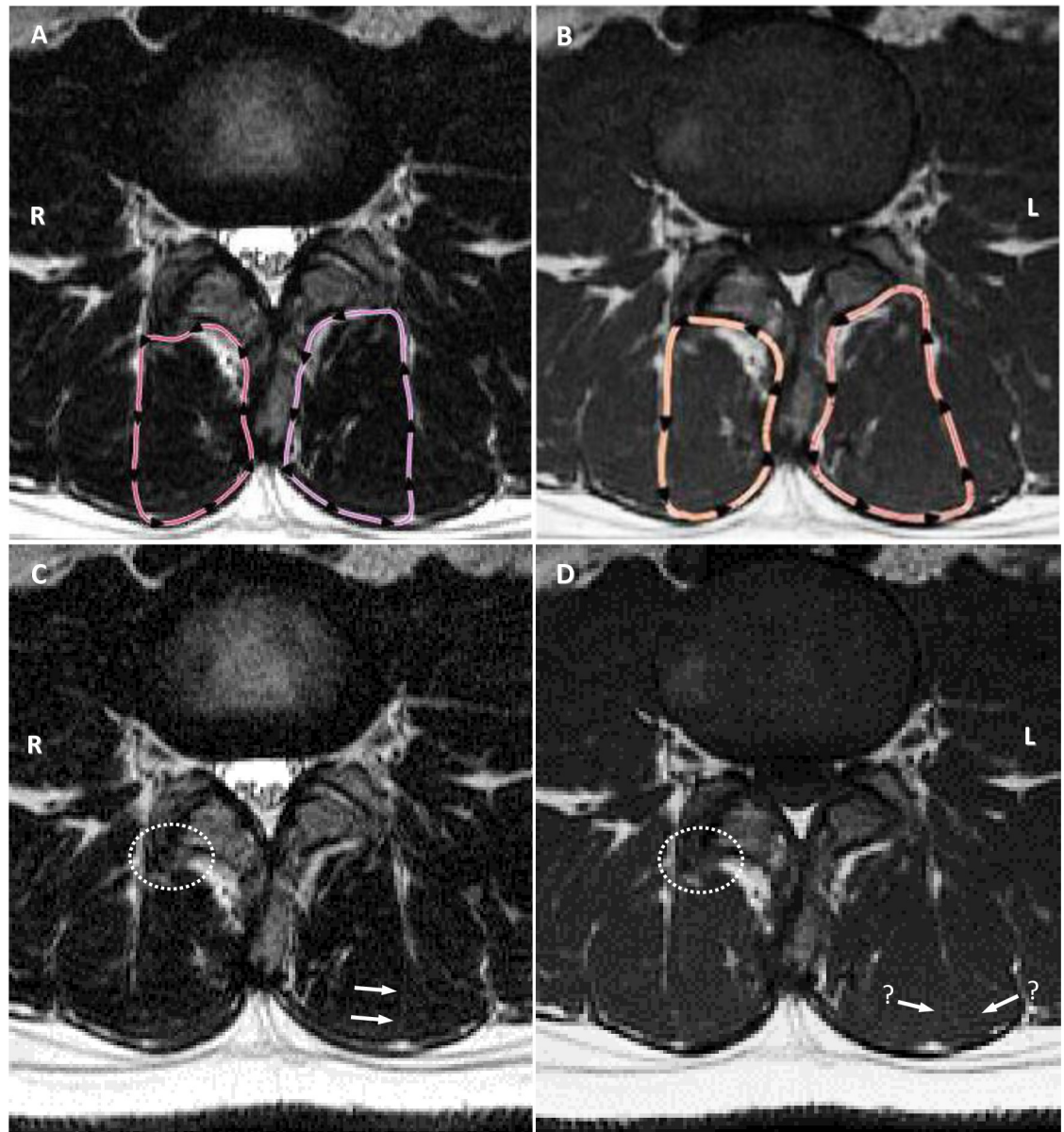

**Fig 6. Examples of subtle but important variations in appearance of anatomy.** A & B: T2-weighted and T1-weighted sequences with cross-sectional outlines. Note obvious differences in outlining adjacent to the facet joint on the right and lateral muscle margin on the left, both rated at 2 for mismatch. C: T2-weighted image (original). Arrows highlight the subtle fascial plane used by the examiner as the dividing line between multifidus and erector spinae muscle groups; white dotted circle highlights obvious bone hypertrophy from facet arthrosis, not included by the examiner. D: T1-weighted image (original). Arrows with “?” highlight the absence of a clear fascial plane, with two potential options open to the examiner—the outer option was used; white dotted circle highlights same region as image C, but the type of tissue is not as obvious, and was included as muscle on the T1 image.

<https://doi.org/10.1371/journal.pone.0244633.g006>

sequences not always possible to obtain. This contributed to some of the inconsistency in outlining muscles in a small number of cases; however, this would have impacted both sequences approximately the same. While many of the consistency issues we experienced may have been prevented by including only those images with the best overall quality, it was decided that that approach would not provide a realistic comparison for application in the clinical setting. Second, the examiner could not be blinded to the imaging sequence during measurements, as this

was evident on each image. There was, however, no apparent bias towards finding either sequence superior, so any negative effects should have been negligible. Third, using a histogram method to distinguish muscle from fat, although commonly used for this purpose, has inherent limitations in accuracy when one tissue type is mostly absent; this may be accentuated when adapting the process to compare different MR sequences. Alternative methods of distinguishing functional multifidus muscle from non-functional tissue (e.g., Beneck, Fortin [20, 23]) could be tested to see if this issue can be overcome. Fourth, only one examiner measured the CSA, which has the potential for measurement bias. This approach was used to efficiently address the primary aim of the study, being a basic comparison between the two imaging sequences rather than a more complex interrater reliability study. To help identify and/or reduce any bias, an experienced examiner used the means of two different measures on two different occasions, and an in-depth intra-rater analysis was implemented to look for areas of unreliability along the entire measurement spectrum. Where bias could not be adequately address (i.e., when assessing the outlining of muscle boundaries), a second examiner with no involvement in the measurement process and blinded to the measurement results was utilized. Finally, the establishment of a clinically relevant range for LOA needs to account for the inherent errors that occur with any manual measurement system. No comparable studies comparing the use of two spin echo sequences to measure multifidus muscle morphology were available to establish this range in an *a priori* manner, although it was deemed important to pre-determine this range. The potentially arbitrary nature of the value we established is acknowledged.

#### 4.1 Conclusions

In this study, total CSA measures and the outlining of LM muscle boundaries were consistent between sequences, indicating there are no important concerns with using T1 or T2-weighted sequences interchangeably for this purpose with an experienced examiner. Intra-rater reliability in measuring total CSA and the percentage of fat or muscle within the total CSA was also high, confirming either MRI sequence could be used reliably by the same assessor. However, we found inconsistent identification of the functional muscle and/or fat area within the total muscle CSA, with a reduction in consistency of tissue-specific measurements as the fat percentage increased, particularly at L5. Using a histogram method to determine the muscle/fat threshold value could have potentially affected the accuracy of outcomes, and further studies comparing the accuracy of the various methods available for this purpose are recommended. The effect on agreement between sequences by multiple examiners of different levels of experience could also be undertaken.

#### Supporting information

**S1 File. Criteria for outlining muscle boundaries for total CSA measures.**

(PDF)

**S2 File. T1/T2 qualitative (visual) muscle outlining comparison protocols.**

(PDF)

**S3 File. STATA coding formulas for Bland-Altman analysis.**

(PDF)

#### Acknowledgments

The authors would like to thank Dr Rogan Henderson for his invaluable assistance with the image randomization process.

## Author Contributions

**Conceptualization:** J. R. Cooley, J. J. Hebert, B. F. Walker.

**Data curation:** J. R. Cooley, A. de Zoete.

**Formal analysis:** J. R. Cooley, T. S. Jensen, P. Kjaer.

**Funding acquisition:** J. R. Cooley, J. J. Hebert.

**Investigation:** J. R. Cooley, A. de Zoete.

**Methodology:** J. R. Cooley, J. J. Hebert, T. S. Jensen, P. R. Algra, P. Kjaer, B. F. Walker.

**Project administration:** J. R. Cooley.

**Resources:** P. R. Algra.

**Supervision:** J. J. Hebert, B. F. Walker.

**Writing – original draft:** J. R. Cooley, P. R. Algra.

**Writing – review & editing:** J. R. Cooley, J. J. Hebert, A. de Zoete, T. S. Jensen, P. R. Algra, P. Kjaer, B. F. Walker.

## References

1. Hides JA, Stokes MJ, Saide M, Jull GA, Cooper DH. Evidence of lumbar multifidus muscle wasting ipsilateral to symptoms in patients with acute/subacute low back pain. *Spine*. 1994; 19(2):165–72. <https://doi.org/10.1097/00007632-199401001-00009> PMID: 8153825
2. Wallwork TL, Stanton WR, Freke M, Hides JA. The effect of chronic low back pain on size and contraction of the lumbar multifidus muscle. *Man Ther*. 2009; 14(5):496–500. <https://doi.org/10.1016/j.math.2008.09.006> PMID: 19027343
3. Cheng C, MacIntyre NJ. Real-time ultrasound imaging in physiotherapy evaluation and treatment of transversus abdominus and multifidus muscles in individuals with low-back pain. *Crit Rev Phys Rehabil Med*. 2010; 22(1–4):279–300.
4. Sions JM, Velasco TO, Teyhen DS, Hicks GE. Reliability of ultrasound imaging for the assessment of lumbar multifidus thickness in older adults with chronic low back pain. *J Geriatr Phys Ther*. 2015; 38(1):33–9. <https://doi.org/10.1519/JPT.0000000000000021> PMID: 24743751
5. Stokes MJ, Cooper RG, Morris G, Jayson MI. Selective changes in multifidus dimensions in patients with chronic low back pain. *Eur Spine J*. 1992; 1(1):38–42. <https://doi.org/10.1007/BF00302141> PMID: 20054946
6. Kamaz M, Kiresi D, Oguz H, Emlik D, Levendoglu F. CT measurement of trunk muscle areas in patients with chronic low back pain. *Diagn Interv Radiol*. 2007; 13(3):144–8. PMID: 17846989
7. Hyun SJ, Bae CW, Lee SH, Rhim SC. Fatty degeneration of the paraspinous muscle in patients with degenerative lumbar kyphosis: A new evaluation method of quantitative digital analysis using MRI and CT scan. *Clin Spine Surg*. 2016; 29(10):441–7. <https://doi.org/10.1097/BSD.0b013e3182aa28b0> PMID: 27879506
8. Battie MC, Niemelainen R, Gibbons LE, Dhillon S. Is level- and side-specific multifidus asymmetry a marker for lumbar disc pathology? *Spine J*. 2012; 12(10):932–9. <https://doi.org/10.1016/j.spinee.2012.08.020> PMID: 23084154
9. Kjaer P, Bendix T, Sorensen JS, Korsholm L, Leboeuf-Yde C. Are MRI-defined fat infiltrations in the multifidus muscles associated with low back pain? *BMC Med*. 2007; 5:2. <https://doi.org/10.1186/1741-7015-5-2> PMID: 17254322
10. Kim WH, Lee SH, Lee DY. Changes in the cross-sectional area of multifidus and psoas in unilateral sciatica caused by lumbar disc herniation. *J Korean Neurosurg Soc*. 2011; 50(3):201–4. <https://doi.org/10.3340/jkns.2011.50.3.201> PMID: 22102949
11. Cooley JR, Walker BF, E MA, Kjaer P, Jensen TS, Hebert JJ. Relationships between paraspinous muscle morphology and neurocompressive conditions of the lumbar spine: A systematic review with meta-analysis. *BMC Musculoskelet Disord*. 2018; 19(1):351. <https://doi.org/10.1186/s12891-018-2266-5> PMID: 30261870



12. Dickx N, Cagnie B, Achten E, Vandemaële P, Parlevliet T, Danneels L. Changes in lumbar muscle activity because of induced muscle pain evaluated by muscle functional magnetic resonance imaging. *Spine*. 2008; 33(26):E983–9. <https://doi.org/10.1097/BRS.0b013e31818917d0> PMID: 19092609
13. D'Hooge R, Cagnie B, Crombez G, Vanderstraeten G, Achten E, Danneels L. Lumbar muscle dysfunction during remission of unilateral recurrent nonspecific low-back pain: Evaluation with muscle functional MRI. *Clin J Pain*. 2013; 29(3):187–94. <https://doi.org/10.1097/AJP.0b013e31824ed170> PMID: 23369927
14. Paalanne N, Niinimäki J, Karppinen J, Taimela S, Mutanen P, Takatalo J, et al. Assessment of association between low back pain and paraspinal muscle atrophy using opposed-phase magnetic resonance imaging: A population-based study among young adults. *Spine*. 2011; 36(23):1961–8. <https://doi.org/10.1097/BRS.0b013e3181fef890> PMID: 21289551
15. Crawford RJ, Cornwall J, Abbott R, Elliott JM. Manually defining regions of interest when quantifying paravertebral muscles fatty infiltration from axial magnetic resonance imaging: A proposed method for the lumbar spine with anatomical cross-reference. *BMC Musculoskelet Disord*. 2017; 18(1):25. <https://doi.org/10.1186/s12891-016-1378-z> PMID: 28103921
16. Mengiardi B, Schmid MR, Boos N, Pfirrmann CW, Brunner F, Elfering A, et al. Fat content of lumbar paraspinal muscles in patients with chronic low back pain and in asymptomatic volunteers: Quantification with MR spectroscopy. *Radiology*. 2006; 240(3):786–92. <https://doi.org/10.1148/radiol.2403050820> PMID: 16926328
17. Jindal G, Pukenas B. Normal spinal anatomy on magnetic resonance imaging. *Magn Reson Imaging Clin N Am*. 2011; 19(3):475–88. <https://doi.org/10.1016/j.mric.2011.05.013> PMID: 21816326
18. Chen YY, Pao JL, Liaw CK, Hsu WL, Yang RS. Image changes of paraspinal muscles and clinical correlations in patients with unilateral lumbar spinal stenosis. *Eur Spine J*. 2014; 23(5):999–1006. <https://doi.org/10.1007/s00586-013-3148-z> PMID: 24395004
19. Bonekamp S, Ghosh P, Crawford S, Solga SF, Horska A, Brancati FL, et al. Quantitative comparison and evaluation of software packages for assessment of abdominal adipose tissue distribution by magnetic resonance imaging. *Int J Obes (Lond)*. 2008; 32(1):100–11. <https://doi.org/10.1038/sj.ijo.0803696> PMID: 17700582
20. Beneck GJ, Kulig K. Multifidus atrophy is localized and bilateral in active persons with chronic unilateral low back pain. *Arch Phys Med Rehabil*. 2012; 93(2):300–6. <https://doi.org/10.1016/j.apmr.2011.09.017> PMID: 22289241
21. Gille O, Jolivet E, Dousset V, Degrise C, Obeid I, Vital JM, et al. Erector spinae muscle changes on magnetic resonance imaging following lumbar surgery through a posterior approach. *Spine*. 2007; 32(11):1236–41. <https://doi.org/10.1097/BRS.0b013e31805471fe> PMID: 17495782
22. Kim H, Lee CK, Yeom JS, Lee JH, Cho JH, Shin SI, et al. Asymmetry of the cross-sectional area of paravertebral and psoas muscle in patients with degenerative scoliosis. *Eur Spine J*. 2013; 22(6):1332–8. <https://doi.org/10.1007/s00586-013-2740-6> PMID: 23515711
23. Fortin M, Battie MC. Quantitative paraspinal muscle measurements: Inter-software reliability and agreement using Osirix and ImageJ. *Phys Ther*. 2012; 92(6):853–64. <https://doi.org/10.2522/ptj.20110380> PMID: 22403091
24. Niemeläinen R, Briand MM, Battie MC. Substantial asymmetry in paraspinal muscle cross-sectional area in healthy adults questions its value as a marker of low back pain and pathology. *Spine*. 2011; 36(25):2152–7. <https://doi.org/10.1097/BRS.0b013e318204b05a> PMID: 21343855
25. Fan S, Hu Z, Zhao F, Zhao X, Huang Y, Fang X. Multifidus muscle changes and clinical effects of one-level posterior lumbar interbody fusion: Minimally invasive procedure versus conventional open approach. *Eur Spine J*. 2010; 19(2):316–24. <https://doi.org/10.1007/s00586-009-1191-6> PMID: 19876659
26. McMahon KL, Cowin G, Galloway G. Magnetic resonance imaging: The underlying principles. *J Orthop Sports Phys Ther*. 2011; 41(11):806–19. <https://doi.org/10.2519/jospt.2011.3576> PMID: 21654095
27. Suh DW, Kim Y, Lee M, Lee S, Park SJ, Yoon B. Reliability of histographic analysis for paraspinal muscle degeneration in patients with unilateral back pain using magnetic resonance imaging. *J Back Musculoskelet Rehabil*. 2017; 30(3):403–12. <https://doi.org/10.3233/BMR-150352> PMID: 27858677
28. Liao JJ. Sample size calculation for an agreement study. *Pharm Stat*. 2010; 9(2):125–32. <https://doi.org/10.1002/pst.382> PMID: 19507134
29. Stat trek: Random number generator. <https://stattrek.com/statistics/random-number-generator.aspx>. Date last accessed: 15 August 2018.
30. Tomovision: Sliceomatic list of publications. [http://www.tomovision.com/products/sliceo\\_paper.html](http://www.tomovision.com/products/sliceo_paper.html). Date last accessed: 5 February 2019.

31. Kulig K, Scheid AR, Beauregard R, Popovich JM Jr., Beneck GJ, Colletti PM. Multifidus morphology in persons scheduled for single-level lumbar microdiscectomy: Qualitative and quantitative assessment with anatomical correlates. *Am J Phys Med Rehabil.* 2009; 88(5):355–61. <https://doi.org/10.1097/phm.0b013e31819c506d> PMID: 19630124
32. Barker KL, Shamley DR, Jackson D. Changes in the cross-sectional area of multifidus and psoas in patients with unilateral back pain: The relationship to pain and disability. *Spine.* 2004; 29(22):E515–9. <https://doi.org/10.1097/01.brs.0000144405.11661.eb> PMID: 15543053
33. Danneels LA, Vanderstraeten GG, Cambier DC, Witrouw EE, De Cuyper HJ. CT imaging of trunk muscles in chronic low back pain patients and healthy control subjects. *Eur Spine J.* 2000; 9(4):266–72. <https://doi.org/10.1007/s005860000190> PMID: 11261613
34. Fortin M, Gibbons LE, Videman T, Battie MC. Do variations in paraspinal muscle morphology and composition predict low back pain in men? *Scand J Med Sci Sports.* 2014. <https://doi.org/10.1111/sms.12301> PMID: 25134643
35. Wan Q, Lin C, Li X, Zeng W, Ma C. MRI assessment of paraspinal muscles in patients with acute and chronic unilateral low back pain. *Br J Radiol.* 2015; 88(1053):20140546. <https://doi.org/10.1259/bjr.20140546> PMID: 26105517
36. Singh R, Yadav SK, Sood S, Yadav RK, Rohilla R. Magnetic resonance imaging of lumbar trunk parameters in chronic low backache patients and healthy population: A comparative study. *Eur Spine J.* 2016; 25(9):2864–72. <https://doi.org/10.1007/s00586-016-4698-7> PMID: 27421282
37. Koo TK, Li MY. A guideline of selecting and reporting intraclass correlation coefficients for reliability research. *J Chiropr Med.* 2016; 15(2):155–63. <https://doi.org/10.1016/j.jcm.2016.02.012> PMID: 27330520