Letter to the Editor



British Society for RHEUMATOLOGY Rheumatology Advances in Practice

Letter to the Editor (Case report)

Whole-body MRI revealed generalized subcutaneous oedema in a patient with juvenile dermatomyositis

Yuji Fujita D^{1,*}, Shigeko Kuwashima², Ryosuke Sakurai¹, Atsushi Suzuki², George Imataka¹, Hadzki Matsuda³, Kazuvuki Ishida³, Takashi Matsushita⁴, Ichizo Nishino D⁵, Shiqemi Yoshihara¹

¹Department of Paediatrics, Dokkyo Medical University, Tochigi, Japan

²Department of Radiology, Dokkyo Medical University, Tochigi, Japan

³Department of Diagnostic Pathology, Dokkyo Medical University, Tochigi, Japan

⁴Department of Dermatology, Faculty of Medicine, Institute of Medical, Pharmaceutical and Health Sciences, Kanazawa University, Kanazawa, Japan

⁵Department of Neuromuscular Research, National Institute of Neuroscience, National Center of Neurology and Psychiatry, Tokyo, Japan *Correspondence to: Yuji Fujita, Department of Paediatrics, Dokkyo Medical University, 880 Kitakobayashi, Mibu, Shimotsuga, Tochigi 321-0293, Japan. E-mail: fujitay@dokkyomed.ac.jp

Kev message

• Whole-body MRI is useful for detecting generalized s.c. oedema, an indicator of disease severity.

DEAR EDITOR, A 5-year-old girl developed difficulty in walking owing to muscle weakness and erythema of the face after coronavirus disease 2019. The patient had severe autism spectrum disorder, psychomotor retardation and an unbalanced diet. Erythematous eruptions were observed on the eyelids and midface, suggestive of heliotrope eruptions and malar rashes, respectively. No generalized oedema was observed upon physical examination. The following blood test results were obtained: creatinine kinase, 725 IU/l; aldolase, 17.3 mg/dl; C3, 76.9 mg/dl; C4, 38.9 mg/dl; and CH50, 44.1 U/ml. These cutaneous findings were suggestive of JDM. Short tau inversion recovery (STIR) MRI revealed high signal intensities for muscle and s.c. lesions in both thighs, consistent with myositis with s.c. oedema (Supplementary Fig. S1, available at Rheumatology Advances in Practice online). Whole-body MRI showed generalized myositis and s.c. oedema (Fig. 1). Chest radiography and CT revealed no abnormal findings. Myositis-specific antibodies were positive for antinuclear matrix protein 2 (NXP-2) autoantibodies. Pathological examination of the right thigh muscle showed mild to moderate variation in fibre size, clusters of necrotic/regenerated fibres, which are considered to reflect microinfarction, and expression of myxovirus resistance protein A, a diagnostic marker of DM (Supplementary Fig. S2A-C, available at Rheumatology Advances in Practice online) [1]. Pathological examination of the skin and s.c. tissue revealed no signs of inflammation suggestive of panniculitis, while lobular mucinosis

was present in s.c. adipose tissue. The intercellular space of adipocytes was widened (Supplementary Fig. S2D, available at Rheumatology Advances in Practice online). Finally, the patient was diagnosed with JDM, with anti-NXP2 autoantibodies. CSs were initiated, but the patient showed poor clinical improvement. After IVIG administration, the clinical symptoms improved markedly.

Here, we describe a paediatric case of JDM with anti-NXP2 autoantibodies complicated by generalized s.c. oedema that could not be observed upon physical examination but was detected by whole-body MRI. Localized oedema is common in DM, whereas generalized oedema is rare. Generalized s.c. oedema has been observed in $\sim 6\%$ of adult DM cases [2], but there are no reports in JDM. Generalized s.c. oedema can be an indicator of CS resistance and DM disease severity [2, 3]; however, it is rarely reported in [DM [4, 5]. In the Japanese JDM clinical practice guidelines, cases with generalized oedema are classified as severe or fulminant [6]. Paediatricians should consider that JDM with generalized oedema might be CS resistant and require additional treatment.

In recent years, whole-body MRI has been useful for the treatment of malignant tumours and rheumatic diseases. Moreover, it correlates well with muscle score and the childhood-myositis assessment scale [7]. In this case, whole-body MRI detected both generalized myositis and s.c. oedema. Therefore, wholebody MRI is useful in detecting generalized s.c. oedema that is not apparent upon physical examination.

Although the mechanism of generalized s.c. oedema remains unclear, some reports have suggested a pathological association between microinfarction [2] and microangiopathy owing to deposition of the membrane attack complex caused by complement activation on the vessel wall [4, 8]. Schildt

Accepted: 14 July 2023

[©] The Author(s) 2023. Published by Oxford University Press on behalf of the British Society for Rheumatology.

This is an Open Access article distributed under the terms of the Creative Commons Attribution-NonCommercial License (https://creativecommons.org/licenses/by-nc/4.0/), which permits non-commercial re-use, distribution, and reproduction in any medium, provided the original work is properly cited. For commercial re-use, please contact journals.permissions@oup.com

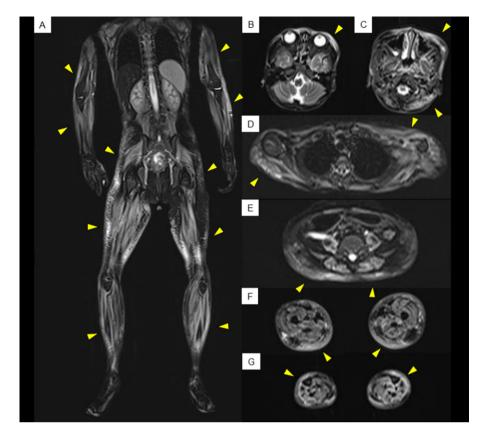

Figure 1. Whole-body MRI. Whole-body MRI on short T1 inversion recovery imaging shows generalized high-intensity signals in the generalized muscle and s.c. lesions (yellow arrow) suggestive of myositis and s.c. oedema. A, coronal view of the whole body. B and C, axial views of the head. D, axial view of the shoulder. E, axial view of the body trunk. F, axial view of the thigh. G, axial view of the lower leg

et al. [4] reported that s.c. oedema might be related to complement activation, because both cases in their study showed decreased C3 levels. Likewise, there is another case of generalized s.c. oedema in which the level of C3 decreased [3]. Here, our patient also showed a mild decrease in C3 levels, which might have been related to complement activation. In the future, it is desirable to investigate the pathology and treatment of generalized s.c. oedema.

Supplementary material

Supplementary material is available at *Rheumatology Advances in Practice* online.

Data availability

Data supporting the findings of this study are available from the corresponding author, Y.F., upon reasonable request.

Funding

No specific funding was received from any bodies in the public, commercial or not-for-profit sectors to carry out the work described in this article.

Disclosure statement: The authors have declared no conflicts of interest.

Consent: Written informed consent for publication has been obtained from the patient's legal guardians.

Acknowledgements

We would like to thank Editage (www.editage.com) for English language editing.

References

- 1. Uruha A, Nishikawa A, Tsuburaya RS *et al.* Sarcoplasmic MxA expression: a valuable marker of dermatomyositis. Neurology 2017; 88:493–500.
- Milisenda JC, Doti PI, Prieto-González S, Grau JM. Dermatomyositis presenting with severe subcutaneous edema: five additional cases and review of the literature. Semin Arthritis Rheum 2014;44:228–33.
- Shukla M, Patel R, Kuzyshyn H, Feinstein D. Subcutaneous oedema of upper limbs heralding an aggressive form of dermatomyositis. BMJ Case Rep 2018;2018:bcr2017221908.
- Schildt EE, De Ranieri D. Anasarca as the presenting symptom of juvenile dermatomyositis: a case series. Pediatr Rheumatol Online J 2021;19:120.
- Mitchell JP, Dennis GJ, Rider LG. Juvenile dermatomyositis presenting with anasarca: a possible indicator of severe disease activity. J Pediatr 2001;138:942–5.
- Kobayashi I, Akioka S, Kobayashi N *et al*. Clinical practice guidance for juvenile dermatomyositis (JDM) 2018-Update. Mod Rheumatol 2020;30:411–23.
- Malattia C, Damasio MB, Madeo A *et al.* Whole-body MRI in the assessment of disease activity in juvenile dermatomyositis. Ann Rheum Dis 2014;73:1083–90.
- Kissel JT, Mendell JR, Rammohan KW. Microvascular deposition of complement membrane attack complex in dermatomyositis. N Engl J Med 1986;314:329–34.