CORRECTION Open Access

# Correction to: Validity and diagnostic performance of fluorescence optical imaging measuring synovitis in hand osteoarthritis: baseline results from the Nor-Hand cohort



Øystein Maugesten<sup>1,2\*</sup>, Alexander Mathiessen<sup>1</sup>, Hilde Berner Hammer<sup>1,2</sup>, Sigrid Valen Hestetun<sup>1</sup>, Tore Kristian Kvien<sup>1,2</sup>, Till Uhlig<sup>1,2</sup>, Sarah Ohrndorf<sup>3</sup> and Ida Kristin Haugen<sup>1</sup>

# Correction to: Arthritis Res Ther 22, 98 (2020) https://doi.org/10.1186/s13075-020-02185-0

Following publication of the original article [1], the authors reported an error in Fig. 2 and the other is in the supplementary Figure 1.

- 1. In Fig. 2 the percentage of joints with MRI-defined synovitis grade 1–3 in the thumb base is reported as 81%. The correct number is 61%. As reported under "Results, Frequency distribution of synovitis according to FOI, MRI, and ultrasound" 81% of the participants demonstrated MRI enhancement in the CMC-1 and/or STT joint. However, 61% of the total STT and CMC-1 joints examined demonstrated MRI-defined synovitis.
- 2. Supplementary Figure 1: Erosive and remodeling phase is reported in two identical columns. The correct figure should have only one of the two columns representing joints in erosive and remodeling phase."

The original article has been corrected.

# **Supplementary Information**

The online version contains supplementary material available at https://doi.org/10.1186/s13075-021-02469-z.

**Additional file 1: Figure S1.** Distribution of FOI PVM enhancement in joints with increasing degree of osteoarthritis.

## Author details

The online version contains supplementary material available at https://doi.org/10.1186/s13075-021-02469-z.

<sup>1</sup>Department of Rheumatology, Diakonhjemmet Hospital, Diakonveien 12, 0370 Oslo, Norway. <sup>2</sup>Faculty of Medicine, University of Oslo, Oslo, Norway. <sup>3</sup>Department of Rheumatology and Clinical Immunology, Charite Universitatsmedizin Berlin, Berlin, Germany.

Published online: 17 March 2021

### Reference

 Maugesten Ø, Mathiessen A, Hammer HB, et al. Validity and diagnostic performance of fluorescence optical imaging measuring synovitis in hand osteoarthritis: baseline results from the Nor-Hand cohort. Arthritis Res Ther. 2020;22:98. https://doi.org/10.1186/s13075-020-02185-0.

The original article can be found online at https://doi.org/10.1186/s13075-020-02185-0.

<sup>&</sup>lt;sup>2</sup>Faculty of Medicine, University of Oslo, Oslo, Norway Full list of author information is available at the end of the article



© The Author(s). 2021 **Open Access** This article is licensed under a Creative Commons Attribution 4.0 International License, which permits use, sharing, adaptation, distribution and reproduction in any medium or format, as long as you give appropriate credit to the original author(s) and the source, provide a link to the Creative Commons licence, and indicate if changes were made. The images or other third party material in this article are included in the article's Creative Commons licence, unless indicated otherwise in a credit line to the material. If material is not included in the article's Creative Commons licence and your intended use is not permitted by statutory regulation or exceeds the permitted use, you will need to obtain permission directly from the copyright holder. To view a copy of this licence, visit http://creativecommons.org/licenses/by/4.0/. The Creative Commons Public Domain Dedication waiver (http://creativecommons.org/publicdomain/zero/1.0/) applies to the data made available in this article, unless otherwise stated in a credit line to the data.

<sup>\*</sup> Correspondence: oystein.maugesten@gmail.com

<sup>&</sup>lt;sup>1</sup>Department of Rheumatology, Diakonhjemmet Hospital, Diakonveien 12, 0370 Oslo, Norway

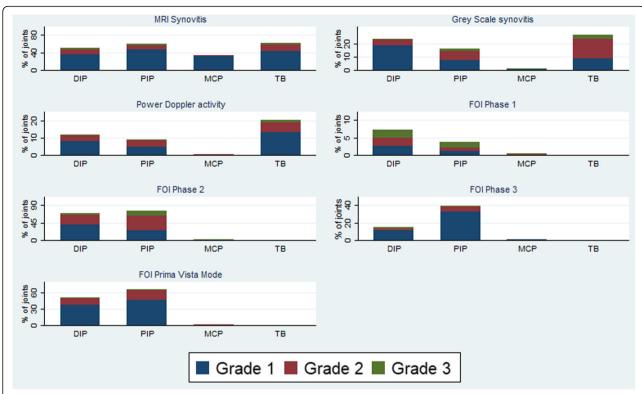

**Fig 2** Frequency distribution of FOI enhancement, MRI and gray-scale synovitis and power Doppler activity in hand OA patients. MRI, magnetic resonance imaging; DIP, distal interphalangeal joints; PIP, proximal interphalangeal joints; MCP, metacarpophalangeal joints; TB, thumb base. 1MRI findings from dominant hand only, FOI and ultrasound from bilateral hands.2The thumb base (TB) includes CMC-1 and/or STT synovitis for MRI and CMC-1 synovitis for ultrasound. The TB region is assessed as a whole for FOI, as the CMC-1 and STT joint cannot be distinguished