

CASE REPORT

Pulmonary hypertension and vasculopathy in incontinentia pigmenti: a case report

Abduljabbar Alshenqiti¹ Marwan Nashabat¹ Hissah AlGhoraibi¹ Omar Tamimi² Majid Alfadhel¹

Division of Genetics, Department of Pediatrics, King Abdullah International Medical Research Centre, King Saud bin Abdulaziz Uiversity for Health Sciences, King Abdulaziz Medical City, Ministry of National Guard Health Affairs (NGHA), Riyadh, Saudi Arabia; ²Department of Cardiology, King Abdullah International Medical Research Centre, King Saud bin Abdulaziz University for Health Sciences, King Abdulaziz Medical City, Ministry of National Guard-Health Affairs (NGHA), Riyadh, Saudi Arabia

Abstract: Incontinentia pigmenti (IP; Bloch–Sulzberger syndrome) is a rare, genetic syndrome inherited as an X-linked dominant trait. It primarily affects female infants and is lethal in the majority of males during fetal life. The clinical findings include skin lesions, developmental defects, and defects of the eyes, teeth, skeletal system, and central nervous system. Cardiovascular complications of this disease in general, and pulmonary hypertension in particular, are extremely rare. This report describes the case of a 3-year-old girl with IP complicated by pulmonary arterial hypertension. Extensive cardiology workup done to the patient indicates underlying vasculopathy. This report sheds light on the relationship between IP and pulmonary hypertension, reviews the previously reported cases, and compares them with the reported case.

Keywords: incontinentia pigmenti, *IKBKG*, pulmonary hypertension, vasculopathy, Bloch–Sulzberger syndrome, lines of Blaschko, hyperpigmentation

Introduction

Incontinentia pigmenti (IP; Bloch–Sulzberger syndrome; Online Mendelian Inheritance in Man [OMIM# 308300]) is a rare hereditary disease inherited as an X-linked dominant trait. It primarily affects female infants and is lethal in the majority of males during fetal life. Approximately 1,000 cases have been reported in the literature and the female: male ratio ranges from ~20–37:1.²

IP occurs due to a genetic mutation in the *IKBKG* gene (inhibitor of the kappa light polypeptide gene enhancer in B-cells, kinase gamma; NM_003639.4), which is located on the X chromosome at position q28.³ This gene is also known as nuclear factor-kappa B (NF-κB) essential modulator (NEMO). It encodes for regulatory NEMO/IKKγ (I-kappa B kinase), which causes phosphorylation and degradation of the inhibitor bound to NF-κB in the cytosol. The dissociated, active, NF-κB enters the nucleus and then assumes the role of a transcription factor.^{4,5} The NF-κB pathway plays an important role in the immune system and regulates the expression of many genes outside the immune system, including that involved in embryonic development and the development of bone, mammary glands, skin, and central nervous system (CNS).^{6,7}

IP has a broad spectrum of clinical features reflecting the involvement of different organs of the body, including the eyes, skeletal system, skin, and CNS. Landy and Donnai initially proposed the diagnostic criteria for IP.⁸ They divided patients into two groups based on the family history of IP in first-degree female relatives and set the major criteria as typical skin manifestations, which are usually the first sign to appear. In addition, they subdivided the skin manifestations into four stages comprising blisters preceded by erythema, hyperkeratotic verrucous lesions, hyperpigmentation, and finally, hypopigmentation and loss of hair stage. Minor criteria comprised dental

Correspondence: Majid Alfadhel
Division of Genetics, Department of
Pediatrics, King Abdullah International
Medical Research Centre, King Saud bin
Abdulaziz University for Health Sciences,
King Abdulaziz Medical City, PO Box
22490, Riyadh 11426, Saudi Arabia
Tel +966 118 011 111
Email dralfadhelm@gmail.com

manifestations and hair, nail, and retinal involvement. In the absence of familial history, the presence of at least one major criterion is required, while the presence of minor criteria further supports a diagnosis of IP. Complete absence of minor criteria leads to an uncertain diagnosis.

In 2014, Minic et al proposed the addition of CNS, palate, breast, and nipple anomalies, multiple male miscarriages, and pathohistological manifestations to the minor criteria for the disease. Skin manifestation stages appear sequentially over time, but patients might harbor variable stages simultaneously. In more uncommon cases, cardiac malformations may present as ventricular endomyocardial fibrosis, tricuspid insufficiency, and pulmonary hypertension. 10

This report describes a case of a 3-year-old girl diagnosed with IP complicated by pulmonary arterial hypertension.

Methods

Clinical evaluation

A retrospective chart review was undertaken for the patient, and all data were collected and summarized.

Analysis of gene mutation

Genomic DNA was screened by single-tier polymerase chain reaction (PCR) amplification for the common deletion of exons 4–10 in the *IKBKG* (NEMO) gene. The patient's specimen, along with control samples, was amplified by long-range PCR amplification with primers designed to produce DNA fragments of specific sizes in the presence of the concurrent deletion. Normal control samples analyzed concurrently on an agarose gel along with the patient's DNA were not expected to produce a visible band when amplified under the used PCR conditions. The result was confirmed in a new PCR amplicon/preparation of DNA by repeat analysis.¹¹

Case report

This report describes a 3-year-old girl who was a product of nonconsanguineous marriage, and who was born at full term by cesarean section owing to non-reassuring cardiotocography. The family history was negative for a similar condition, recurrent miscarriages, or neonatal deaths.

A few hours after birth, the newborn was taken to the neonatal intensive care unit (NICU) because of respiratory distress which necessitated intubation and mechanical ventilation.

Investigations including cardiac echo showed persistent pulmonary hypertension (PHTN) of the newborn. Throughout her stay in the NICU, she developed skin rash with vesicles and pustules, which were initially suspected to be herpes simplex or impetigo, but over time, the lesions became hyperpigmented. At 30 days of age, her condition improved; so she was extubated and discharged home without a definitive diagnosis. Her pulmonary hypertension persisted, and she started to develop episodes of cyanotic spells and exhibited decreased level of consciousness mainly with crying.

At 18 months of age, she had a viral illness, after which the cyanotic spells became more frequent. The patient was admitted and an echocardiogram was performed revealing persistent pulmonary hypertension; so she was started on diuretics (furosemide). Later, at the age of 2 years, phosphodiesterase-5 inhibitor (sildenafil) was added to the existing regimen. Thereafter, the patient was referred to the tertiary center at King Abdulaziz Medical City – because of complicated pulmonary hypertension – for further investigations and management.

On examination, she was found to have hyperpigmented skin over her chest, abdomen, and back which followed the lines of Blaschko (Figure 1). Hyperpigmented lesions were also found over her scalp. She had hypopigmentation over her lower limbs with atrophic scar (Figure 1) and had missing teeth, conoid teeth (Figure 1), and wooly hair. There were no noticeable changes in her nails. Her neurological examination was unremarkable; she had normal power, tone, and reflexes.

Laboratory investigations were normal with no eosino-philia. Her echocardiogram showed severe pulmonary, supra-systemic, hypertension; severe tricuspid regurgitation with peak gradient at 135 mmHg; D-shaped compressed left ventricle; severely dilated hypertrophied right ventricle; and atrial septal defect (5 mm) with mainly right-to-left shunt. The computed tomography (CT) angiogram of the chest showed that her pulmonary arteries were not dilated, which raised the concern of native pulmonary artery hypoplasia. Accordingly, cardiac catheterization was performed and showed distal bilateral pulmonary artery stenosis (type 5); left pulmonary artery, 7.9 mm; right pulmonary artery, 7.8 mm; and Nakata index, 203 (330±30 mm²/m²). The cardiac catheterization revealed collaterals from plural arteries and complete obstruction of some arterioles bilaterally (Figure 2).

Based on clinical findings, IP was suspected. Definitive diagnosis was reached by molecular investigation, as described in the "Analysis of gene mutation" section, which showed deletion of exons 4–10 on the *IKBKG* gene.

Now, she is a 3-year-old girl, and her developmental milestones are appropriate for her age. All her growth parameters are below the fifth percentile (height 88.7 cm, weight 11 kg, head circumference 44 cm). Her cardiovascular condition is stable on furosemide 6 mg once daily and sildenafil 9 mg once daily.

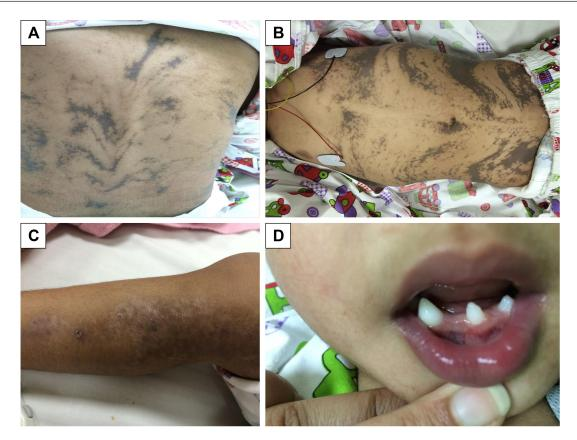

Figure 1 Patient's skin and teeth manifestations.

Notes: (A, B) Hyperpigmented lesions on the back and abdomen; (C) stage 4 hypopigmented lesion on the lower limbs; (D) conoid and missing teeth.

Discussion

IP is a rare inherited neurocutaneous disorder, distinguished by classical skin lesions with frequent multisystem involvement.

It primarily affects females, as in this case, because in affected hemizygous male fetuses the pregnancy will

terminate with spontaneous abortion owing to extensive apoptosis in fetal cells, although IP was reported previously in XXY male patients and males with somatic mosaicism. 1,13,14

In 80% of cases, there is a deletion of exons 4–10 on the IKBKG gene, 1,15,16 which was established in the present

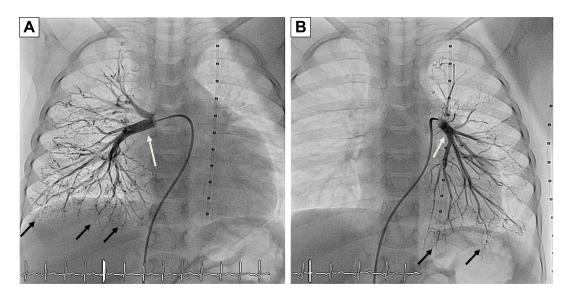

Figure 2 Cardiac catheterization.

Notes: (A) Right pulmonary artery; (B) left pulmonary artery. Black arrows point to collateral vessels; white arrows point to right and left pulmonary arteries.

case by molecular testing. Most cases develop skin lesions on the trunk, extremities, and scalp, which were spotted in the patient observed in this study. Characteristic skin lesions evolve through the following four known stages.¹⁷

Stage 1, known as the inflammatory or vesicular stage, is recognized by the development of papules, vesicles, and pustules on an erythematous base, spread linearly along the lines of Blaschko. In most patients (>90%), lesions present at birth or develop during the first 2 weeks of life and can be confused with herpes simplex or impetigo, which was the case with this study's patient too.^{18,19}

Stage 2, the verrucous stage, is characterized by plaques and warty papules. In most patients, these develop within 2–6 weeks and commonly vanish by 6 months of age.¹⁷

Stage 3, the hyperpigmented stage, is determined by the development of linear lesions with a brownish pigmentation, which will also follow the lines of Blaschko – as seen in this report (Figure 1).

Stage 4 is the atrophic or hypopigmented stage, which is characterized by areas of hypopigmentation, atrophy, and absence or loss of hair, most frequently observed on the lower extremities – as seen in the patient studied here also (Figure 1).^{20,21}

According to the diagnostic criteria described by Landy and Donnai,⁸ the patient in this study had three major and two minor criteria. She matched the trends in presentation of the IP patient registry described by Fusco et al²² in most of the domains, except for CNS and ophthalmological defects.

One extremely rare complication of IP is PHTN, which has been reported in only five cases worldwide (Table 1), and was not included in the clinical domain of Fusco et al's registry.²²

The first case that reported the association between primary PHTN and IP was published in 1992, where the meticulously described baby died at 2 months of age. In addition, he had convulsions on the fifth day of life and a brain CT scan showed diffuse hypodensities in the left hemisphere.²³

The second case was reported by Miteva and Nikolova.²⁴ The patient was a female, who presented after birth with typical skin manifestations with neurological and ophthalmological symptoms. The patient's cardiac anomalies included massive tricuspid insufficiency and abnormal shunt from the right pulmonary vein to the superior vena cava in addition to PHTN.

A third case reported by Hayes et al²⁵ was familial with a positive family history of IP. This case was characterized by unilateral acheiria and was associated with CNS manifestations. In addition to the early diagnosed PHTN at the age of 15 days,

she had right ventricular hypertrophy. Unfortunately, she died at 45 days of life.

Godambe et al¹⁰ reported the fourth case in the literature. The patient was a sporadic case in the family. She had typical skin lesions and developed cyanotic spells shortly after birth which led to a diagnosis of PHTN. Further investigations revealed ophthalmological manifestations. Follow-up echocardiography showed dilated right ventricle and marked tricuspid and pulmonary regurgitation. She received prostaglandin infusion initially followed by nitric oxide inhalation. The patient improved temporarily, then deteriorated again. Her condition continued to worsen despite treatment, and she died at 26 days of life.

The latest case was reported in 2016 by Yasuda et al. The case presented early in life with typical skin lesions, seizures, and multiple cerebral infarcts and encephalomalacia. She was found to have congenital heart disease and pulmonary hypertension at 2 months of age. Her case was unresponsive to medical treatment (oral bosentan) and she died at 5 months of age owing to severe pulmonary hypertensive crisis.²⁶

Compared with previous cases, the patient in this case report did not manifest any neurological or ophthalmological complications of the disease. She shared clinical features of the fourth case in terms of the cyanotic spells.

Apparently, the patient studied in this report is the only case among the other reported cases that responded well to medical treatment and remained stable.

Although the exact explanation of PHTN associated with IP remains unknown, many proposed explanations have been attributed to dysfunction in the NF-κB pathway. ^{27–29} However, the hypoplasia of the pulmonary arteries and the obstruction of the arterioles described in the cardiac catheterization for the patient in this study might indicate vasculopathy. This was proposed previously to be a cause of PHTN, CNS manifestations, ³⁰ and retinopathy, as described by Hennel et al, ³¹ and Yasuda et al ²⁶ proposed diffuse microvasculopathy. However, Maingay-de Groof et al ² postulated macrovasculopathy in the medium and small arteries.

The variability in phenotype among IP patients with PHTN could be explained by lionization, proposed previously to explain the partial involvement pattern found in the skin and other organs in IP patients.³²

Conclusion

In conclusion, there is growing evidence that IP can be associated with pulmonary hypertension of variable severity, which can be attributed to the dysfunction of the NF-κB pathway, resulting in progressive vasculopathy.

Table I Summary of IP cases with PHTN

Clinical	Triki et al ²³	Miteya and Nikolova ²⁴	Haves et al ²⁵	Godambe et al ¹⁰	Yasuda et al ²⁶	Present case
characteristics						
Family history	Not mentioned	Abortion of male at	Yes; mother and maternal	Negative	Yes	Negative
Age of diagnosis of PHTN	2 months	6 months	IS days	Immediately after birth	2 months	Immediately after birth
Other cardiac anomaly	°Z	Tricuspid insufficiency and abnormal shunt of right pulmonary artery to superior vena cava	Right ventricular hypertrophy	First echo: PHTN, small atrial septal defect Second echo: - Dilated right ventricle - Marked tricuspid and pulmonary regurgitation	Tricuspid valve regurgitation, severe right ventricular pressure elevation, patent foramen ovale	Atrial septal defect
Neurological	Convulsions on the fifth day of life. Brain CT scan showed diffuse hypodensities in the left hemisphere	Microcephaly, seizure, and hypotonia	Brain MRI showed multiple small areas of petechial hemorrhage. There was an area of cystic encephalomalacia in the right frontal lobe. The septum pellucidum was absent, with fusion of the fornices	Brain MRI showed polymicrogyria in the perisylvian area with cortical dysplasia	Neonatal seizures, multiple cerebral infarctions, multicystic encephalomalacia	Normal
Eyes	Not mentioned	Strabismus	Normal	Unilateral temporal avascular retina in zone III and bilateral peripheral straightened vessels and retinal hemorrhages	Not mentioned	Normal
Teeth Hair	Not mentioned Not mentioned	Not mentioned Normal	Not applicable Not mentioned	Not applicable Large patch of alopecia on the scalp	Not applicable Not mentioned	Missing teeth, conoid teeth Wooly hair
Nails Other anomalies or complications	Not mentioned Not mentioned	Normal Not mentioned	Not mentioned Right hand was absent (acheiria)	Not mentioned	Not mentioned	Normal GERD
Gene test Eosinophil	Not mentioned Not mentioned	Not mentioned 26%	Not mentioned Not mentioned	Confirmed Not mentioned	Confirmed Hypereosinophilia (34 500/µL)	Confirmed 1.40%
Mortality	Died at 2 months of age	Alive at 6/12 months (at the time of publication)	Died on day 47 of life	Died on day 26 of life	Died at 5 months of age	Still alive at 3 years of age

Abbreviations: IP, incontinentia pigmenti; PHTN, pulmonary hypertension; CT, computed tomography; MRI, magnetic resonance imaging; GERD, gastroesophageal reflux disease.

Acknowledgments

Written informed consent has been provided by the parents to have the case details and any accompanying images published. We are grateful to the family and patient reported in this article for their genuine support.

Disclosure

The authors report no conflicts of interest in this work.

References

- Smahi A, Courtois G, Vabres P, et al. Genomic rearrangement in NEMO impairs NF-kappaB activation and is a cause of incontinentia pigmenti. The International Incontinentia Pigmenti (IP) Consortium. *Nature*. 2000;405(6785):466–472.
- Maingay-de Groof F, Lequin MH, Roofthooft DW, et al. Extensive cerebral infarction in the newborn due to incontinentia pigmenti. Eur J Paediatr Neurol. 2008;12(4):284–289.
- Jin DY, Jeang KT. Isolation of full-length cDNA and chromosomal localization of human NF-kappaB modulator NEMO to Xq28. *J Biomed Sci*. 1999;6(2):115–120.
- Beinke S, Robinson MJ, Hugunin M, Ley SC. Lipopolysaccharide activation of the TPL-2/MEK/extracellular signal-regulated kinase mitogen-activated protein kinase cascade is regulated by IkappaB kinase-induced proteolysis of NF-kappaB1 p105. *Mol Cell Biol*. 2004;24(21):9658–9667.
- Zhou H, Wertz I, O'Rourke K, et al. Bc110 activates the NFkappaB pathway through ubiquitination of NEMO. *Nature*. 2004; 427(6970):167–171.
- Hayden MS, Ghosh S. Signaling to NF-kappaB. Genes Dev. 2004; 18(18):2195–2224.
- Nelson DL. NEMO, NFkappaB signaling and incontinentia pigmenti. Curr Opin Genet Dev. 2006;16(3):282–288.
- Landy SJ, Donnai D. Incontinentia pigmenti (Bloch–Sulzberger syndrome). J Med Genet. 1993;30(1):53–59.
- 9. Minic S, Trpinac D, Obradovic M. Incontinentia pigmenti diagnostic criteria update. *Clin Genet*. 2014;85(6):536–542.
- Godambe S, McNamara P, Rajguru M, Hellmann J. Unusual neonatal presentation of incontinentia pigmenti with persistent pulmonary hypertension of the newborn: a case report. *J Perinatol*. 2005; 25(4):289–292.
- Steffann J, Raclin V, Smahi A, et al. A novel PCR approach for prenatal detection of the common NEMO rearrangement in incontinentia pigmenti. *Prenat Diagn.* 2004;24(5):384–388.
- Nakata S, Imai Y, Takanashi Y, et al. A new method for the quantitative standardization of cross-sectional areas of the pulmonary arteries in congenital heart diseases with decreased pulmonary blood flow. *J Thorac Cardiovasc Surg.* 1984;88(4):610–619.
- Courtois G, Smahi A, Israel A. NEMO/IKK gamma: linking NFkappa B to human disease. *Trends Mol Med*. 2001;7(10):427–430.
- Buinauskaite E, Buinauskiene J, Kucinskiene V, Strazdiene D, Valiukeviciene S. Incontinentia pigmenti in a male infant with Klinefelter syndrome: a case report and review of the literature. *Pediatr Dermatol*. 2010;27(5):492–495.

- Poziomczyk CS, Recuero JK, Bringhenti L, et al. Incontinentia pigmenti. *An Bras Dermatol*. 2014;89(1):26–36.
- Fusco F, Paciolla M, Napolitano F, et al. Genomic architecture at the Incontinentia Pigmenti locus favours de novo pathological alleles through different mechanisms. *Hum Mol Genet*. 2012;21(6):1260–1271.
- 17. Berlin AL, Paller AS, Chan LS. Incontinentia pigmenti: a review and update on the molecular basis of pathophysiology. *J Am Acad Dermatol*. 2002;47(2):169–187; quiz 188–190.
- Okan F, Yapici Z, Bulbul A. Incontinentia pigmenti mimicking a herpes simplex virus infection in the newborn. *Childs Nerv Syst.* 2008;24(1):149–151.
- van Leeuwen RL, Wintzen M, van Praag MC. Incontinentia pigmenti: an extensive second episode of a "first-stage" vesicobullous eruption. *Pediatr Dermatol*. 2000;17(1):70.
- Hadj-Rabia S, Froidevaux D, Bodak N, et al. Clinical study of 40 cases of incontinentia pigmenti. Arch Dermatol. 2003;139(9):1163–1170.
- 21. Phan TA, Wargon O, Turner AM. Incontinentia pigmenti case series: clinical spectrum of incontinentia pigmenti in 53 female patients and their relatives. *Clin Exp Dermatol*. 2005;30(5):474–480.
- 22. Fusco F, Paciolla M, Conte MI, et al. Incontinentia pigmenti: report on data from 2000 to 2013. *Orphanet J Rare Dis*. 2014;9:93.
- Triki C, Devictor D, Kah S, et al. Cerebral complications of incontinentia pigmenti. A clinicopathological study of a case. *Rev Neurol (Paris)*. 1992;148(12):773–776.
- Miteva L, Nikolova A. Incontinentia pigmenti: a case associated with cardiovascular anomalies. *Pediatr Dermatol*. 2001;18(1):54–56.
- Hayes IM, Varigos G, Upjohn EJ, Orchard DC, Penny DJ, Savarirayan R. Unilateral acheiria and fatal primary pulmonary hypertension in a girl with incontinentia pigmenti. Am J Med Genet A. 2005;135(3): 302–303.
- Yasuda K, Minami N, Yoshikawa Y, Taketani T, Fukuda S, Yamaguchi S. Fatal pulmonary arterial hypertension in an infant girl with incontinentia pigmenti. *Pediatr Int.* 2016;58(5):394–396.
- Belaiba RS, Bonello S, Zahringer C, et al. Hypoxia up-regulates hypoxia-inducible factor-1alpha transcription by involving phosphatidylinositol 3-kinase and nuclear factor kappaB in pulmonary artery smooth muscle cells. *Mol Biol Cell*. 2007;18(12):4691–4697.
- Hamid R, Newman JH. Evidence for inflammatory signaling in idiopathic pulmonary artery hypertension: TRPC6 and nuclear factorkappaB. *Circulation*. 2009;119(17):2297–2298.
- Woods M, Wood EG, Bardswell SC, et al. Role for nuclear factorkappaB and signal transducer and activator of transcription 1/interferon regulatory factor-1 in cytokine-induced endothelin-1 release in human vascular smooth muscle cells. *Mol Pharmacol*. 2003;64(4):923–931.
- Ridder DA, Wenzel J, Muller K, et al. Brain endothelial TAK1 and NEMO safeguard the neurovascular unit. *J Exp Med*. 2015;212(10): 1529–1549.
- 31. Hennel SJ, Ekert PG, Volpe JJ, Inder TE. Insights into the pathogenesis of cerebral lesions in incontinentia pigmenti. *Pediatr Neurol*. 2003;29(2):148–150.
- 32. Rott HD. Extracutaneous analogies of Blaschko lines. *Am J Med Genet*. 1999;85(4):338–341.

Therapeutics and Clinical Risk Management

Publish your work in this journal

Therapeutics and Clinical Risk Management is an international, peerreviewed journal of clinical therapeutics and risk management, focusing on concise rapid reporting of clinical studies in all therapeutic areas, outcomes, safety, and programs for the effective, safe, and sustained use of medicines. This journal is indexed on PubMed Central, CAS, EMBase, Scopus and the Elsevier Bibliographic databases. The manuscript management system is completely online and includes a very quick and fair peer-review system, which is all easy to use. Visit http://www.dovepress.com/testimonials.php to read real quotes from published authors.

 $\textbf{Submit your manuscript here:} \ \texttt{http://www.dovepress.com/therapeutics-and-clinical-risk-management-journal} \\$

