Efficacy of intravenous dexmedetomidine on patient's satisfaction, comfort and sedation during awake fibre-optic intubation in patients with cervical spondylotic myelopathy posted for elective cervical fixation

Saikat Niyogi, Samir Basak¹, Amita Acharjee, Indrani Chakraborty Department of Anesthesia, Bangur Institute of Neurosciences, ¹Department of Anaesthesia, Central Hospital, Kolkata, West Bengal, India

ABSTRACT

Background and Aims: Various anaesthetic drugs, in addition to airway block, are used for producing favourable intubation conditions during awake fibre-optic intubation (AFOI), but most of them cause respiratory depression and hypoxaemia. The aim of this study was to evaluate the efficacy of intravenous (IV) dexmedetomidine (DEX) on sedation, patient comfort and cardiovascular responses during AFOI in patients with cervical spondylotic myelopathy (CSM). Methods: This randomised, placebo-controlled, double-blinded, prospective study was conducted on 56 adult patients with cervical spondylotic myelopathy (CSM) undergoing elective cervical fixation, who were randomly allocated into two groups - Group D and Group C. Group D patients received DEX infusion at a rate of 1 µg/kg for the first 10 min followed by 0.5 µg/kg/h and Group C received 0.9% normal saline infusion in the same manner. Airway blocks with lignocaine were given to all patients before undergoing AFOI. Patient's alertness, sedation and cardiorespiratory changes during the procedure were assessed by the Observer Assessment Awareness and Sedation (OAA/S) scale. On the 1st post-operative day, patient's' comfort during AFOI was assessed by visual analogue scale (VAS). Results: Patients of Group D had an acceptable level of sedation (OAA/S score: 20 to 17 with greater comfort and satisfaction (VAS: 40-60), compared to control group (VAS: 50–90, P < 0.001.). Moreover, haemodynamic parameters were less significantly altered in the DEX group during AFOI. Conclusions: IV DEX infusion during AFOI improves patient's tolerances with an acceptable level of sedation without significant haemodynamic instability and respiratory depression.

Key words: Airway block, awake fibre-optic intubation, intravenous dexmedetomidine

Address for correspondence: Dr. Saikat Niyogi, Flat 3A, 3rd Floor 4, OMM Tower, No MM Feeder Road, P.O. Belghoria, Kolkata - 700056, West Bengal, India. E-mail: saikatneuro1972@ gmail.com

	Access this article online		
	Website: www.ijaweb.org		
	DOI: 10.4103/0019-5049.199856		
	Quick response code		



INTRODUCTION

Cervical spondylotic myelopathy (CSM) occurs due to degenerative changes in the cervical spine leading to progressive spinal cord compression and dysfunction.^[1] Cervical fixation along with spinal cord decompression is the most commonly performed surgical procedure for medically intractable patients.^[2] As there is concern about the possibility of cervical spinal cord injury when extending the head and flexing the neck for direct laryngoscopic intubation, awake flexible fibre-optic intubation (AFOI) is often the preferred method for airway management in patients with CSM.^[3] The success of AFOI is highly dependent

This is an open access article distributed under the terms of the Creative Commons Attribution-NonCommercial-ShareAlike 3.0 License, which allows others to remix, tweak, and build upon the work non-commercially, as long as the author is credited and the new creations are licensed under the identical terms.

For reprints contact: reprints@medknow.com

How to cite this article: Niyogi S, Basak S, Acharjee A, Chakraborty I. Efficacy of intravenous dexmedetomidine on patient's satisfaction, comfort and sedation during awake fibre-optic intubation in patients with cervical spondylotic myelopathy posted for elective cervical fixation. Indian J Anaesth 2017;61:137-43.

on adequate preparation and sedation techniques. Adequate sedation with topical anaesthesia of the airway may minimise undue discomfort, anxiety and sympathetic surge during AFOI, but respiratory depression and hypoxaemia may occur with excessive sedation.^[4]

Although various pharmacological agents such as fentanyl, midazolam, ketamine, propofol and remifentanil have been used for conscious sedation during AFOI, most of them have respiratory depressant effect in higher doses.^[4,5] Hence, there is a need for the ideal sedative agent for AFOI that will not cause respiratory depression, and will allow patients to maintain spontaneous respiration and protect their own airway with full cooperation during the passage of fibre-optic scope. Dexmedetomidine (DEX) is a highly selective centrally acting a2-adrenoceptor agonist widely used in intensive care units for its sedative, hypnotic, anxiolytic, sympatholytic, antisecretory and analgesic properties. As it does not cause respiratory depression, the role of intravenous (IV) DEX for sedation during AFOI was assessed in this study.

The main objectives of this study were to assess the level of patient's satisfaction, comfort and sedation along with haemodynamic changes such as heart rate (HR) and mean arterial pressure (MAP) with pre-operative DEX infusion, compared to the placebo group during AFOI.

METHODS

randomised, double-blind, This prospective, controlled trial was conducted in our neurosurgical unit from March 2012 to February 2013. After Institutional obtaining the Ethics Committee clearance and written informed consent from each patient, 56 adult patients with CSM of American Society of Anesthesiologists (ASA) Physical Status I and II, aged 18-50 years, undergoing elective cervical fixation, were included in this study. Patients with higher degree atrioventricular block, obstructive sleep apnoea, morbid obesity and treated with angiotensin converting enzyme inhibitor, α -antagonist, and long-term use of benzodiazepines or tricyclic antidepressants were excluded from this study.

For the purpose of sample size calculation, the Observer Assessment Awareness and Sedation (OAA/S) scale was used as the primary outcome measure. The standard deviation (SD) for this parameter, when used as the marker for the success of premedication, was expected to be approximately 4 on the basis of a published study.^[6] It was calculated that 28 patients were required for the group to detect the difference of 3 in anxiety scoring with 80% power and 5% probability in Type I error, using SD of 4. The total number of patients in the study population was 56. Randomisation was done on the basis of a computer-generated random number list that was in the custody of a senior anaesthesiologist who was not otherwise involved in the day-to-day care and monitoring of the study participants. Once the details of a study participant were recorded, the designated study nurse had the responsibility of contacting the senior anaesthesiologist for obtaining the randomisation code and preparation of the study drug. The independent nurse who prepared the study drug refrained from further study participation. This randomisation schedule facilitated patient disposition into two equal groups; Group C (control group [n = 28]) and Group D (DEX group [n = 28]).

At pre-operative visit, the nature of OAA/S scale and visual analogue scale (VAS) were explained to each patient, and proper counselling for airway block was done. All patients fasted for at least 6 h, and tablet diazepam 10 mg and tablet ranitidine 150 mg were given orally, the night before surgery. In the operating, room after attaching standard ASA monitors, patient's' neck was immobilised with a semi-rigid cervical collar (Philadelphia cervical collar). Intravenous (IV) cannulation was done with 18-gauge IV cannula in a peripheral vein and IV glycopyrrolate 0.2 mg was administered. Group D patients had received DEX infusion through an infusion pump (200 μ g/2 ml DEX in 48 ml of 0.9% saline solution in a 50-ml syringe - concentration of 4 μ g/ml) at a rate of 1 μ g/kg for the first 10 min followed by 0.5 µg/kg/h. On the other hand, Group C patients received 0.9% normal saline infusion in the same manner to ensure blinding. After 15 min of administering the study drug and saline infusion, the nasal mucosa was packed with xylometazoline 0.05% and cotton-tipped applicator soaked in 2% lignocaine with adrenaline was applied to block the sphenopalatine ganglion and anterior ethmoidal nerve after performing a nasal patency test. The glossopharyngeal and superior laryngeal nerves were blocked bilaterally with 2 ml of 2% lignocaine and the recurrent laryngeal nerve was blocked by a transtracheal approach with 2 ml of 4% lignocaine. Then, an experienced anaesthesiologist performed nasotracheal fibre-optic intubation loaded with a lubricated flexo-metallic armoured endotracheal (ET) tube of appropriate size. After visualisation of the vocal cords, the bronchoscope was further advanced up to the level of the carina. Then, the armoured ET tube was introduced over the bronchoscope and fixed 3 cm above the carina. Confirmation of the tube position was done by chest auscultation bilaterally and by end-tidal CO, concentration. Patients' alertness and sedation during the procedure were assessed by the OAA/S scale by an anaesthesiologist who was blind to the study drug. HR, MAP, percentage saturation of oxygen (SpO₂) and respiratory rate (RR) were recorded at baseline, during study drug infusion at 3 min intervals until AFOI had been completed and then at 1 min interval up to 5 min after intubation. Hypotension (reduction of MAP > 20% from baseline) was treated with IV fluid and/or phenylephrine 50 µg IV bolus, repeated if necessary after 5 min. Bradycardia (HR <60 beats/min) was treated with atropine 0.6 mg IV. Oxygen desaturation $(SpO_{2} < 95\%$ for >10 s) was treated with oxygen supplementation either through a nasal cannula or the suction port of the bronchoscope. If the patient became uncomfortable during AFOI, additional IV fentanyl 25 µg was given. Then, induction of anaesthesia was done by IV propofol 2 mg/kg along with IV fentanyl 2 µg/kg and IV rocuronium bromide 0.6 mg/kg as the muscle relaxant. Maintenance of anaesthesia was with an oxygen: nitrous oxide mixture (3:5) along with isoflurane. Muscle relaxation was maintained with IV rocuronium 0.1 mg/kg as and when necessary. When the surgical procedure was completed, the residual neuromuscular block was reversed with IV neostigmine 0.05 mg/kg and glycopyrrolate 0.02 mg/kg. On the 1st post-operative day, patients' comfort during AFOI was assessed on a 100 mm VAS by an investigator blinded to the procedure. Primary outcomes of the study were patient's satisfaction and sedation during AFOI assessed by OAA/S scale based on speech, facial expression and eye movement (Score: 20-18 = responsereadily to name/alert, 17-15 = lethargic response/light sedation, 14-11 = response only after name spoken loudly/heavy sedation and under 10 = unable to respond) recorded from baseline before the study drug infusion up to ET intubation. Secondary outcomes were haemodynamic parameters such as HR and MAP which were measured from the baseline before the study drug infusion up to 5 min after intubation.

Demographic data were expressed as mean \pm SD (age, weight, height) or proportion (sex and ASA physical status). All the raw data were entered into a Microsoft Excel spread sheet and analysed using Statistica version 6 (StatSoft Inc., 2001, Tulsa, Oklahoma, USA), SPSS Statistics version 17 (SPSS Inc., 2008, Chicago, Illinois. USA) and Graph Prism version 5 (graph Pad Software Inc., 2005, San Diego, California, USA) software. Numerical parameters were compared between the two groups by Student's independent *t*-test if normally distributed or by Mann–Whitney U-test, if otherwise. Normality was tested using Kolmogorov–Smirnov goodness-of-fit test. Pearson's Chi-square test and Fisher's exact test were employed for intergroup comparison of categorical variables. All the analyses were two tailed, and confidence level was 95%. P < 0.001 was considered statistically significant.

RESULTS

In the final analysis, 56 patients were randomised for assessment, and Figure 1 illustrates the flow of patients. All the demographic data on patients' characteristics such as age, height, body weight, body mass index, sex and ASA status were comparable between the two groups.[Table 1] Figure 1: Consort transparent reporting of trials - Flow of patients in the trial. (AV, atrioventricular; DEX, dexmedetomidine)

All the patients of both groups were alert and awake at the beginning of the study i.e., comparable in terms of OAA/S scale. Each patient underwent successful fibre-optic intubation, but satisfaction score was more favourable in DEX group. Out of 28 patients in Group D, 75% of the patients were lightly sedated and 25% of the patients were alert. Despite sedation, all

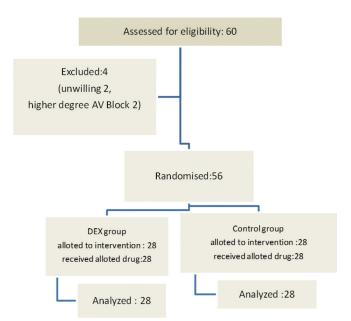

Figure 1: Consort transparent reporting of trials -- Flow of patients in the trial. (AV, atrioventricular; DEX, dexmedetomidine)

Table 1: Demographic characteristics of the patients in two groups			
Control groups (<i>n</i> =28)	Dexmedetomidine group (<i>n</i> =28)	Р	
41.179±10.781	35.536±10.980	0.058	
160.607±5.308	160. 0±5.070	0.663	
60.429±5.044	60.429±5.044	0.742	
23.446±1.947	23.821±2.071	0.488	
25:3	26:2	1	
13:15	20:8	0.102	
	two group Control groups (n=28) 41.179±10.781 160.607±5.308 60.429±5.044 23.446±1.947 25:3 13:15	two groups Control Dexmedetomidine groups (n=28) 41.179±10.781 35.536±10.980 160.607±5.308 160.0±5.070 60.429±5.044 60.429±5.044 23.446±1.947 23.821±2.071 25:3 26:2	

P<0.05 – Significant, ASA – American Society of Anesthesiologists'

patients in DEX group responded and cooperated well during AFOI with stable haemodynamics. In control group, the verbal response to the speech was more prominent, but comfort level and satisfaction were less with the haemodynamic surge.

In control group, total OAA/S score remained same (OAA/S score: 20) throughout the study period, but in Group D, the score was insignificantly decreased during fibre-optic bronchoscopy (FOB) (20 to 17, P = 0.328). The comparison of intergroup changes of OAA/S score was statistically significant (P < 0.001) from 9 min after the study drug infusion to ET tube introduction [Figure 2]. Patient's comfort level during the procedure was measured postoperatively after 24 h by VAS. Higher VAS score was found in the control group (50–90) than Group D (40–60), which was statistically significant at P < 0.001 [Figure 3].

In the control group, there was a significant increase in HR (92.67 + 11.47/min) during FOB from baseline value (74 + 14.54/min) (P < 0.001), whereas in Group D, HR was significantly decreased (64.25 ± 8.92/min) during FOB from baseline (72 + 12.54/min) (P < 0.001). The comparison of intergroup changes of HR during AFOB was also statistically significant (P < 0.001) [Figure 4]. In the control group, there was a significant rise of MAP during and after FOB (94.8–109.1 mmHg - P < 0.001), but changes in MAP in Group D were not statistically significant (94.8–101.1 mmHg - P = 0.129). The comparison of intergroup changes of MAP during AFOB was also statistically significant (P < 0.001) [Figure 5].

All the patients of both groups maintained arterial SpO₂ within the satisfactory level (98%–99%) during the study period and the changes were statistically insignificant (P = 0.321). There was a gradual increase in RR in the control group from baseline up to ET intubation which was statistically significant (14–23/min, P < 0.001), but in DEX group, the changes in RR were statistically

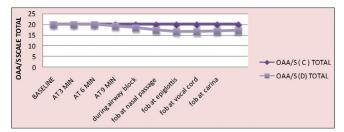

Figure 2: Procedural alertness and sedation assessed by OAA/S scale (OAA/S: Observer assessment of alertness /sedation scale, C-control; D-dexmedetomidine)

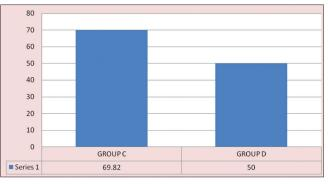

Figure 3: Comparison of procedural comfort by postoperative VAS (VAS = Visual analogue scale C-control;D-dexmedetomidine)

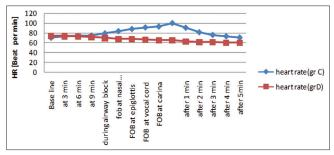

Figure 4: Comparison of procedural heart rate (HR= heart rate, C-control; D-dexmedetomidine)

insignificant (14–16/min, P = 0.328). Moreover, the comparison of intergroup changes of RR was statistically significant (P < 0.001) from FOB at the nasal passage to intubation. IV fentanyl 25 µg was required in 60% of the patients of control group during AFOI, but no patient in DEX group required IV fentanyl.

There was no incidence of hypoxia, respiratory depression (RR <8/min), significant bradycardia (HR <60/min) and hypotension (SBP <30% from baseline) in either group of patients.

DISCUSSION

In our study, we found that patients who received IV DEX in addition to airway block during AFOI remained

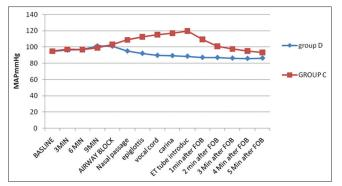

Figure 5: Comparison of procedural mean arterial pressure (MAP= mean arterial pressure, C-control; D-dexmedetomidine)

more comfortable than with airway block alone. During conventional direct laryngoscopy in sniffing position, there is an extension at the atlant-occipital joint and flexion of the cervical spine between C2 and C4.^[7] Many anaesthesiologists prefer AFOI as it minimises the cervical spine movement and prevents further neurological damage.^[8] Previously, awake flexible fibre-optic bronchoscope-aided intubation has been performed only with airway blocks by lignocaine without any sedation, but poor tolerance, patient's dissatisfaction and discomfort along with haemodynamic instability were frequently noted in these patients.^[9] The advantages of using sedation during AFOI has been documented in various studies.^[9,10]

Various drugs have been tried, to achieve conscious sedation during AFOI, but the incidence of hypoxaemia is high due to their respiratory depressant effect. The major advantage of DEX infusion during AFOI is a unique form of sedation where patients remain sleepy, but are easily aroused and cooperative with minimum respiratory impairment.^[11,12] Neurological assessment can be done immediately after intubation as patients remain awake throughout the procedure.^[13]

DEX, an $\alpha 2$ agonist, produces conscious sedation, hypnosis and analgesia with minimal effect on respiration. It produces sedation by pre-synaptic activation of $\alpha 2$ -adrenoceptor in the locus ceruleus that inhibits the release of norepinephrine (NE).^[14] Role of IV DEX for prevention of the conventional adrenergic surge during intubation has been well documented.^[15] There is no published study to establish the effect of IV DEX, in addition to airway block, on patient's satisfaction, comfort and sedation during AFOI in cervical fixation surgery. In this study, the efficacy of DEX infusion was evaluated using OAA/S scale. Our study indicates that the satisfaction score during AFOI is more favourable with DEX infusion at an acceptable level of sedation, in conformity with our study hypothesis. The secondary outcome haemodynamic parameters such as HR and MAP were more stable in patients with DEX premedication than in the placebo group. Post-operative VAS score for procedural comfort was also more favourable in DEX group.

One study reported that tolerance and cooperation to AFOI were better with DEX than placebo as assessed by less limb movement, and responsiveness to command was also satisfactory.^[16]

These findings are also supported by other studies.^[17,18] Our results are in concordance with these studies.^[19-22]

The respiratory depressant effect of DEX with different IV doses is well documented in various studies. Episodes of obstructive apnoea have been reported in one study when DEX was infused at 1 and 2 μ g/kg doses rapidly over 2 min.^[23] Episodes of loss of airway patency with higher (10 μ g/kg/h) doses of DEX infusion have been reported in another study.^[24] In our study, as lower maintenance dose of DEX (0.5 μ g/kg/h) was used, no such complication occurred.

Dose-dependent biphasic alteration of BP with DEX has been reported.^[25] It has been documented that hypertensive episodes are more frequent at higher doses (1–2 μ g/kg) and hypotension at lower doses (0.25–0.5 μ g/kg) when bolus infusions of DEX were given over 2 min.^[26] Initial increase in BP after the loading dose may be due to vasoconstriction caused by direct stimulation of α 1 receptors on blood vessels and decrease in BP in the subsequent period due to inhibition of norepinephrine release from sympathetic terminals.^[14] In our study, this biphasic BP response of DEX was decreased by increasing the duration of the loading dose (1 μ g/kg over 10 min) and lowering the maintenance dose (0.5 μ g/kg/h) of DEX.

It has been documented that higher doses of DEX may be used safely with minimal changes in haemodynamics when they are infused over 10 min.^[27] It is also recommended that the use of DEX at 1 µg/kg bolus over 15 min, with maintenance rates of 0.2–0.7 µg/kg/h, is safe and beneficial for surgical patients.^[28] On the other hand, patients in control group without DEX (Group C) have a significant rise in BP during AFOI (SBP > 30% from baseline) (P < 0.001) due to haemodynamic response to intubation. This study has demonstrated that there was a significant decrease in HR in Group D at different time intervals during and after AFOI compared to baseline parameters (P < 0.001). The potential causes of low HR may be due to increasing vagal tone, decreased circulating levels of NE and the baroreceptor response of high vascular tone that occurs with the loading dose.^[14] In our study, as all patients were pre-treated with IV glycopyrrolate, HR was not significantly decreased (<50) during the study period. In contrast, all the patients of the control group had a significant rise in HR during AFOI due to increasing sympathetic outflow (P < 0.001). These findings are closely corroborated with a similar previous study.^[28]

However, there are some limitations in this study. We enlisted our study nurse to maintain allocation concealment and ensure double blinding. However, we anticipate that this arrangement would be difficult to sustain for a large number of patients unless nursing staff specially trained in this methodology can be made available. Another possible confounding factor would be variation in the level of stress enforced on the patient by varying skill of AFOI. In our case, we ensured that AFOI was done by an experienced anaesthesiologist.

The serum stress hormone (cortisol and noradrenaline) level could not be estimated in our study.

The interpretation of the study is that only airway block is inadequate for patient satisfaction and comfort during AFOI, and combination of DEX infusion (1 μ g/kg for the first 10 min and followed by 0.5 μ g/kg/h) with airway block is preferable. It provides better intubation condition, improves patient tolerance and enhances patient comfort without respiratory depression and haemodynamic instability.

The minimal side effects observed in our study are not sufficient to justify conclusions on individual drug safety, and further study in a large patient population will be required to establish the safety profiles of IV DEX infusion along with airway block with lignocaine.

CONCLUSIONS

For successful awake fibreoptic intubation in patients with cervical spine myelopathy, only airway block is not sufficient. Additional dexmedetomidine infusion along with airway block effectively increases patient's satisfaction and comfort with acceptable level of sedation. It improves patient tolerance without respiratory depression and haemodynamic instability.

Financial support and sponsorship

Nil.

Conflicts of interest

There are no conflicts of interest.

REFERENCES

- 1. Montgomery DM, Brower RS. Cervical spondylotic myelopathy. Clinical syndrome and natural history. Orthop Clin North Am 1992;23:487-93.
- Lebl DR, Hughes A, Cammisa FP Jr., O'Leary PF. Cervical spondylotic myelopathy: Pathophysiology, clinical presentation, and treatment. HSS J 2011;7:170-8.
- Rosenblatt WH. Airway management. In: Barash PG, Cullen BF, Stoelting RK, editors. Clinical Anesthesia. 4th ed. Philadelphia: Lippincott Williams & Wilkins; 2001. p. 595-638.
- 4. Bailey PL, Pace NL, Ashburn MA, Moll JW, East KA, Stanley TH. Frequent hypoxemia and apnea after sedation with midazolam and fentanyl. Anesthesiology 1990;73:826-30.
- 5. Lallo A, Billard V, Bourgain JL. A comparison of propofol and remifentanil target-controlled infusions to facilitate fiberoptic nasotracheal intubation. Anesth Analg 2009;108:852-7.
- Bergese SD, Khabiri B, Roberts WD, Howie MB, McSweeney TD, Gerhardt MA. Dexmedetomidine for conscious sedation in difficult awake fiberoptic intubation cases. J Clin Anesth 2007;19:141-4.
- 7. American Society of Anesthesiologists Task Force on Management of the Difficult Airway. Practice guidelines for management of the difficult airway: An updated report by the American Society of Anesthesiologists Task Force on Management of the Difficult Airway. Anesthesiology 2003;98:1269-77.
- Meschino A, Devitt JH, Koch JP, Szalai JP, Schwartz ML. The safety of awake tracheal intubation in cervical spine injury. Can J Anaesth 1992;39:114-7.
- 9. Wahidi MM, Jain P, Jantz M, Lee P, Mackensen GB, Barbour SY, *et al.* American College of Chest Physicians consensus statement on the use of topical anesthesia, analgesia, and sedation during flexible bronchoscopy in adult patients. Chest 2011;140:1342-50.
- 10. Gonzalez R, De-La-Rosa-Ramirez I, Maldonado-Hernandez A, Dominguez-CheritG.Shouldpatientsundergoingabronchoscopy be sedated? Acta Anaesthesiol Scand 2003;47:411-5.
- Avitsian R, Lin J, Lotto M, Ebrahim Z. Dexmedetomidine and awake fiberoptic intubation for possible cervical spine myelopathy: A clinical series. J Neurosurg Anesthesiol 2005;17:97-9.
- Neumann MM, Davio MB, Macknet MR, Applegate RL 2nd. Dexmedetomidine for awake fiberoptic intubation in a parturient with spinal muscular atrophy type III for cesarean delivery. Int J Obstet Anesth 2009;18:403-7.
- 13. Stamenkovic DM, Hassid M. Dexmedetomidine for fiberoptic intubation of a patient with severe mental retardation and atlantoaxial instability. Acta Anaesthesiol Scand 2006;50:1314-5.
- 14. Hall JE, Uhrich TD, Barney JA, Arain SR, Ebert TJ. Sedative, amnestic, and analgesic properties of small-dose dexmedetomidine infusions. Anesth Analg 2000;90:699-705.
- 15. Sulaiman S, Karthekeyan RB, Vakamudi M, Sundar AS, Ravullapalli H, Gandham R. The effects of dexmedetomidine on attenuation of stress response to endotracheal intubation in

patients undergoing elective off-pump coronary artery bypass grafting. Ann Card Anaesth 2012;15:39-43.

- Tsai CJ, Chu KS, Chen TI, Lu DV, Wang HM, Lu IC. A comparison of the effectiveness of dexmedetomidine versus propofol target-controlled infusion for sedation during fibreoptic nasotracheal intubation. Anaesthesia 2010;65:254-9.
- 17. Chu KS, Wang FY, Hsu HT, Lu IC, Wang HM, Tsai CJ. The effectiveness of dexmedetomidine infusion for sedating oral cancer patients undergoing awake fibreoptic nasal intubation. Eur J Anaesthesiol 2010;27:36-40.
- Bergese SD, Patrick Bender S, McSweeney TD, Fernandez S, Dzwonczyk R, Sage K. A comparative study of dexmedetomidine with midazolam and midazolam alone for sedation during elective awake fiberoptic intubation. J Clin Anesth 2010;22:35-40.
- 19. Ryu JH, Lee SW, Lee JH, Lee EH, Do SH, Kim CS. Randomized double-blind study of remifentanil and dexmedetomidine for flexible bronchoscopy. Br J Anaesth 2012;108:503-11.
- 20. Hu R, Liu JX, Jiang H. Dexmedetomidine versus remifentanil sedation during awake fiberoptic nasotracheal intubation: A double-blinded randomized controlled trial. J Anesth 2013;27:211-7.
- 21. Mondal S, Ghosh S, Bhattacharya S, Choudhury B,

Mallick S, Prasad A. Comparison between dexmedetomidine and fentanyl on intubation conditions during awake fiberoptic bronchoscopy: A randomized double-blind prospective study. J Anaesthesiol Clin Pharmacol 2015;31:212-6.

- 22. Chopra P, Dixit MB, Dang A, Gupta V. Dexmedetomidine provides optimum conditions during awake fiberoptic intubation in simulated cervical spine injury patients. J Anaesthesiol Clin Pharmacol 2016;32:54-8.
- 23. Belleville JP, Ward DS, Bloor BC, Maze M. Effects of intravenous dexmedetomidine in humans. I. Sedation, ventilation, and metabolic rate. Anesthesiology 1992;77:1125-33.
- 24. Ramsay MA, Luterman DL. Dexmedetomidine as a total intravenous anesthetic agent. Anesthesiology 2004;101:787-90.
- 25. Bhana N, Goa KL, McClellan KJ. Dexmedetomidine. Drugs 2000;59:263-8.
- Bloor BC, Ward DS, Belleville JP, Maze M. Effects of intravenous dexmedetomidine in humans. II. Hemodynamic changes. Anesthesiology 1992;77:1134-42.
- 27. Venn RM, Grounds RM. Comparison between dexmedetomidine and propofol for sedation in the Intensive Care Unit: Patient and clinician perceptions. Br J Anaesth 2001;87:684-90.
- Jorden VS, Pousman RM, Sanford MM, Thorborg PA, Hutchens MP. Dexmedetomidine overdose in the perioperative setting. Ann Pharmacother 2004;38:803-7.

Author Help: Online submission of the manuscripts

Articles can be submitted online from http://www.journalonweb.com. For online submission, the articles should be prepared in two files (first page file and article file). Images should be submitted separately.

1) First Page File:

Prepare the title page, covering letter, acknowledgement etc. using a word processor program. All information related to your identity should be included here. Use text/rtf/doc/pdf files. Do not zip the files.

2) Article File:

The main text of the article, beginning with the Abstract to References (including tables) should be in this file. Do not include any information (such as acknowledgement, your names in page headers etc.) in this file. Use text/rtf/doc/pdf files. Do not zip the files. Limit the file size to 1 MB. Do not incorporate images in the file. If file size is large, graphs can be submitted separately as images, without their being incorporated in the article file. This will reduce the size of the file.

3) Images:

Submit good quality color images. Each image should be less than 4096 kb (4 MB) in size. The size of the image can be reduced by decreasing the actual height and width of the images (keep up to about 6 inches and up to about 1800 x 1200 pixels). JPEG is the most suitable file format. The image quality should be good enough to judge the scientific value of the image. For the purpose of printing, always retain a good quality, high resolution image. This high resolution image should be sent to the editorial office at the time of sending a revised article.

4) Legends:

Legends for the figures/images should be included at the end of the article file.