


# A Comparative Evaluation of 3 Different Free-Form Deformable Image Registration and Contour Propagation Methods for Head and Neck MRI: The Case of Parotid Changes During Radiotherapy

Technology in Cancer Research & Treatment  
2017, Vol. 16(3) 373–381  
© The Author(s) 2017  
Reprints and permission:  
sagepub.com/journalsPermissions.nav  
DOI: 10.1177/1533034617691408  
journals.sagepub.com/home/tct  


Sara Broggi, MSc<sup>1</sup>, Elisa Scalco, PhD<sup>2</sup>, Maria Luisa Belli, MSc<sup>1</sup>, Gerlinde Logghe, MSc<sup>3</sup>, Dirk Verellen, PhD<sup>4,5</sup>, Stefano Moriconi, MSc<sup>2</sup>, Anna Chiara, MD<sup>6</sup>, Anna Palmisano, MD<sup>7</sup>, Renata Mellone, MD<sup>7</sup>, Claudio Fiorino, MSc<sup>1</sup>, and Giovanna Rizzo, MSc<sup>2</sup>

## Abstract

**Purpose:** To validate and compare the deformable image registration and parotid contour propagation process for head and neck magnetic resonance imaging in patients treated with radiotherapy using 3 different approaches—the commercial MIM, the open-source Elastix software, and an optimized version of it. **Materials and Methods:** Twelve patients with head and neck cancer previously treated with radiotherapy were considered. Deformable image registration and parotid contour propagation were evaluated by considering the magnetic resonance images acquired before and after the end of the treatment. Deformable image registration, based on free-form deformation method, and contour propagation available on MIM were compared to Elastix. Two different contour propagation approaches were implemented for Elastix software, a conventional one (DIR\_Trx) and an optimized homemade version, based on mesh deformation (DIR\_Mesh). The accuracy of these 3 approaches was estimated by comparing propagated to manual contours in terms of average symmetric distance, maximum symmetric distance, Dice similarity coefficient, sensitivity, and inclusiveness. **Results:** A good agreement was generally found between the manual contours and the propagated ones, without differences among the 3 methods; in few critical cases with complex deformations, DIR\_Mesh proved to be more accurate, having the lowest values of average symmetric distance and maximum symmetric distance and the highest value of Dice similarity coefficient, although nonsignificant. The average propagation errors with respect to the reference contours are lower than the voxel diagonal (2 mm), and Dice similarity coefficient is around 0.8 for all 3 methods. **Conclusion:** The 3 free-form deformation approaches were not significantly different in terms of deformable image registration accuracy and can be safely adopted for the registration and parotid contour propagation during radiotherapy on magnetic resonance imaging. More optimized approaches (as DIR\_Mesh) could be preferable for critical deformations.

<sup>1</sup> Medical Physics Department, San Raffaele Scientific Institute, Milan, Italy

<sup>2</sup> Institute of Molecular Bioimaging and Physiology (IBFM), CNR, Segrate, Milan, Italy

<sup>3</sup> IBiTech-bioMMeda, University of Ghent, Ghent, Belgium

<sup>4</sup> Vrije Universiteit Brussel, Brussels, Belgium

<sup>5</sup> GZA Sint Augustinus – Iridium Kankernetwerk Antwerpen, Antwerp, Belgium

<sup>6</sup> Radiotherapy Department, San Raffaele Scientific Institute, Milan, Italy

<sup>7</sup> Clinical and Experimental Radiology, Experimental Imaging Center, San Raffaele Scientific Institute, Milan, Italy

## Corresponding Author:

Elisa Scalco, PhD, Institute of Molecular Bioimaging and Physiology (IBFM), CNR, Via Fratelli Cervi, 93, 20090 Segrate, Milan, Italy.

Email: elisa.scalco@ibfm.cnr.it



## Keywords

image registration, contour propagation, head and neck MRI, accuracy evaluation, Elastix, MIM

## Abbreviations

ADC, apparent diffusion coefficient; ASD, average symmetric distance; CBCT, cone-beam computed tomography; CT, computed tomography; 3D, 3-dimensional; DFS, deformable smoothness factor; DIR, deformable image registration; DSC, Dice similarity coefficient; FFD, free-form deformation; HN, head and neck; IGRT, image-guided radiotherapy; Incl, inclusiveness index; MRI, magnetic resonance imaging; MSD, maximum symmetric distance; MVCT, mega voltage computed tomography; NSA, Number of Signal Averages; PET, positron emission tomography; PG, parotid gland; ROC, receiver operating characteristic; RR, rigid registration; Sens, sensitivity index; TE, Echo Time; TR, Repetition Time

Received: September 7, 2016; Revised: December 6, 2016; Accepted: January 3, 2017.

## Introduction

Large anatomical variations can be observed during head and neck cancer intensity-modulated radiation therapy, such as weight loss, primary tumor shrinkage, parotid gland (PG) volume reduction, and decrease of the neck diameter.<sup>1-3</sup> Consequently, the actual (accumulated) delivered dose does not correspond to the planned one, with a risk of overdosing organs at risk, in particular PGs.<sup>4,5</sup>

The application of deformable image registration (DIR) has become increasingly present in modern image-guided radiation therapy (IGRT<sup>6-8</sup>)—for routine treatment planning, it is very common to register magnetic resonance imaging (MRI) or positron emission tomography (PET) images with planning computed tomography (CT) images for better tumor delineation. In stereotactic body radiotherapy for lung or liver lesions, DIR is used to propagate contours in 4-dimensional CT images to assess tumor motion and create internal target volumes.<sup>9</sup> Daily in-room images, such as cone-beam CT (CBCT) or mega voltage CT (MVCT) images, are usually fused with the planning CT image to verify and correct the patient setup during IGRT. Planning contours may be propagated to the CBCT or second planning CT image for adaptive treatment planning. In case of retreatment, both contours and radiation dose can be mapped from the previous treatment to the new set of planning images for optimizing the retreatment plan.

Besides CT images, MRI provides additional information related to anatomical, morphological, and functional properties of the considered structures that can be extracted using different image acquisition, such as T1- and T2-weighted (T1w- and T2w-) MRI, diffusion and perfusion MRI, and tractography. Magnetic resonance imaging may also be considered as a noninvasive marker for functional changes of PGs during and after RT treatments. In this context, although many efforts have been focused on developing and evaluating the accuracy of deformable algorithms by considering CT and/or CBCT images, few papers<sup>10-12</sup> dealt with DIR algorithms with MRI in the head and neck (HN) district. The latter may become increasingly important with the recent introduction of in-room MRI guidance techniques in radiotherapy.

Several DIR algorithms have been proposed in this context, including free-form deformation (FFD),<sup>13</sup> thin-plate spline,<sup>14</sup>

Thirion demon,<sup>15</sup> and viscous fluid.<sup>16</sup> Among them, FFD is one of the most used approaches, due to its ability in estimating a smoothed and regular vector field and its good performances.<sup>17</sup> However, many different implementations of this method are available, and results in terms of accuracy may vary depending on the clinical scenario, imaging modality, and also on the chosen DIR parameters.

Nowadays, these methods are commercially available and implemented in clinical software, and thus, they are widely used in clinical practice. This kind of software provides the advantage of being easily implemented in the clinical settings as well as a reduced time required for all processes, which makes this approach very feasible for use in daily routine. Moreover, they are built to be robustly effective in a large spectrum of different applications. At the same time, there is the potential risk that the desired reduction in computational time and the not specific setup could lead to a diminished DIR accuracy. In fact, it has been shown that, in critical situations (ie, large deformation, discrepancy between images, etc), commercial software can lose some DIR accuracy.<sup>18</sup> Among the available commercial software solutions, MIM (v6.3; MIM Software, Cleveland, Ohio) is increasing its relevance in radiotherapy applications, and many validation studies and clinical applications for CT/CT monomodality DIR have already been reported<sup>19,20</sup>; however, the registration between MRI acquired before and after the treatment has not been completely evaluated yet.

On the contrary, with an open-source software, it is possible to modify the algorithm in order to achieve an acceptable DIR accuracy, even in more critical situations. Moreover, these open-source packages can be even more optimized for a specific application, by their inclusion in homemade tools. However, this type of software is not so practical for use in daily routine due to a generally higher requirement of computational time, a less user-friendly interface, and a more difficult integration with the clinical workflows. There is an important balance between time and DIR accuracy that varies for the different approaches.

The aim of this work was thus to evaluate and compare the FFD approach and parotid contour propagation process for head neck T1w-MRI of patients treated with radiotherapy with 3 different tools—the commercial MIM, the open-source

**Table 1.** Main Patient Characteristics.

Characteristics	N
Age, years	
Median (range)	55 (33-79)
Sex (M/F)	7/5
Surgery (y/n)	1/11
Chemo	
Adjuvant	7 (58.3%)
Concomitant	12 (100%)
Tumor	
Oropharynx	7 (58.3%)
Nasopharynx	5 (41.7%)
Stage	
I-II	2 (16.7%)
III	10 (83.3%)

Abbreviations: F, female; M, male; n, no; y, yes.

Elastix software<sup>21</sup> in its conventional form, and an optimized version of it. In particular, this optimization concerns the contour propagation method, which was improved in a homemade version based on mesh deformation.

## Materials and Methods

### Patients and Imaging Data Set

Twelve patients (median age: 55 years; range: 33-79) previously treated with IGRT at our institute were selected for this study; at the time of treatment, all patients signed an informed consent form including the use of imaging information. All patients were treated with a simultaneous integrated boost approach, delivering 54 Gy to the elective lymph nodes, 61.5/66 Gy to the tumor bed/tumor, and 69 Gy to the PET-positive volume.<sup>22</sup> Seven oropharynx and 5 nasopharynx cases were considered; for 7 patients, the tumor was bilateral, whereas for 5, it was unilateral. Table 1 summarizes the main characteristics of the considered patients.

Deformable registration and contour propagation were evaluated by considering the MRI acquired before treatment (MRI\_1) and a MRI scan acquired 2 to 3 months after the end of the treatment (MRI\_2; days after end of RT: mean = 70, range = 42-99). Magnetic resonance imaging was performed using a 1.5-T scanner (Achieva Nova; Philips Medical Systems, Best, the Netherlands) equipped with HN combined coil. The MRI protocol included a fat-suppressed 3-dimensional (3D) T1w fast field echo sequences (Repetition Time [TR] and Echo Time [TE] shortest; field of view = 200 mm × 200 mm; matrix 224 × 221; slice thickness: 2 mm; Number of Signal Averages [NSA]: 1) acquired after the intravenous injection of gadobutrol (Gadovist; Bayer Schering, Germany) at a dose of 0.1 mmol/kg body weight. On both MRI scans, an expert radiation oncologist contoured the PGs.

### MIM Software

Version 6.3 of MIM was used in this work. First, the optimal setting and choice of parameters for the monomodal MRI rigid

registration (RR) and DIR were investigated and evaluated in a subset of 10 patients (see Supplemental Material for a detailed description).

Rigid registration uses an intensity-based algorithm with the maximization of the mutual information index, as its optimization routine. The DIR consists of an intensity-based FFD registration algorithm,<sup>13</sup> in which the similarity and the smoothness criteria were combined into an energy function that is minimized. Several different parameter settings were evaluated for RR and DIR in terms of accuracy. The best results were obtained by the combination of an RR focused on a user-defined region of interest, including PGs, and a DIR on the entire image, with a deformable smoothness factor (DFS) equal to 0.5 (default value). However, no significant differences were found among the evaluated settings. In 2 patients with very high deformations, the DFS was set equal to 2. In fact, as reported in the Supplementary Material, an increase in DFS effectively improves the DIR quality in patients who present relevant nonrigid transformations. The generated deformation field was then used for contour propagation.

### Elastix Software

The deformable transformation between MRI\_1 and MRI\_2 was estimated using the DIR method implemented in the open-source software Elastix. The chosen registration method is similar to the one implemented in MIM and consists of a rigid realignment followed by the classical FFD based on B-splines, with the parameters optimization available in the Elastix implementation. In particular, the following setup was optimized for a monomodal MRI registration—normalized MI was chosen as the similarity metric, the adaptive stochastic gradient descent as the adopted optimization algorithm, and the stopping criterion was the maximum number of iterations, which were chosen to be sufficiently high to guarantee registration convergence. The complete set of parameters is reported in Table 2.

Once the image registration step was performed, contours delineated on MRI\_1 were automatically propagated on MRI\_2 using 2 different approaches, both starting with the deformation field estimated by Elastix.

In the first one (named DIR\_Trx), the contour propagation method—as proposed in the Elastix toolbox—was adopted; in particular, the Transformix function was used to apply the deformation field estimated using MRI\_2 as fixed image and MRI\_1 as moving image to the binary segmentation of PGs made on MRI\_1.

The second approach (named DIR\_Mesh) was an optimized homemade version of the Transformix function, based on mesh deformation. This method was previously proposed and evaluated,<sup>23,24</sup> and it applied the deformation field (estimated using MRI\_1 as fixed image and MRI\_2 as moving image) to the vertices of a 3D mesh generated from the binary segmentation of PGs on MRI\_1. These meshes were constructed using a wavelet-based surface reconstruction method, where, starting from manual cross-sectional contours, image

**Table 2.** Parameters Chosen for Image Registration Algorithm Implemented in Elastix.

	Rigid Registration	Elastic Registration
Similarity metric	NMI	NMI + bending energy penalty
Number of histogram bin for NMI calculation	32	32
Transformation	Euler transform (6 parameters)	Free-form deformation based on cubic B-splines
Final grid dimension	–	10 mm
Optimization algorithm	Adaptive stochastic gradient descent	Adaptive stochastic gradient descent
Maximum number of iterations	1000	5000
Number of multiresolution levels	4	5

Abbreviations: NMI, normalized mutual information



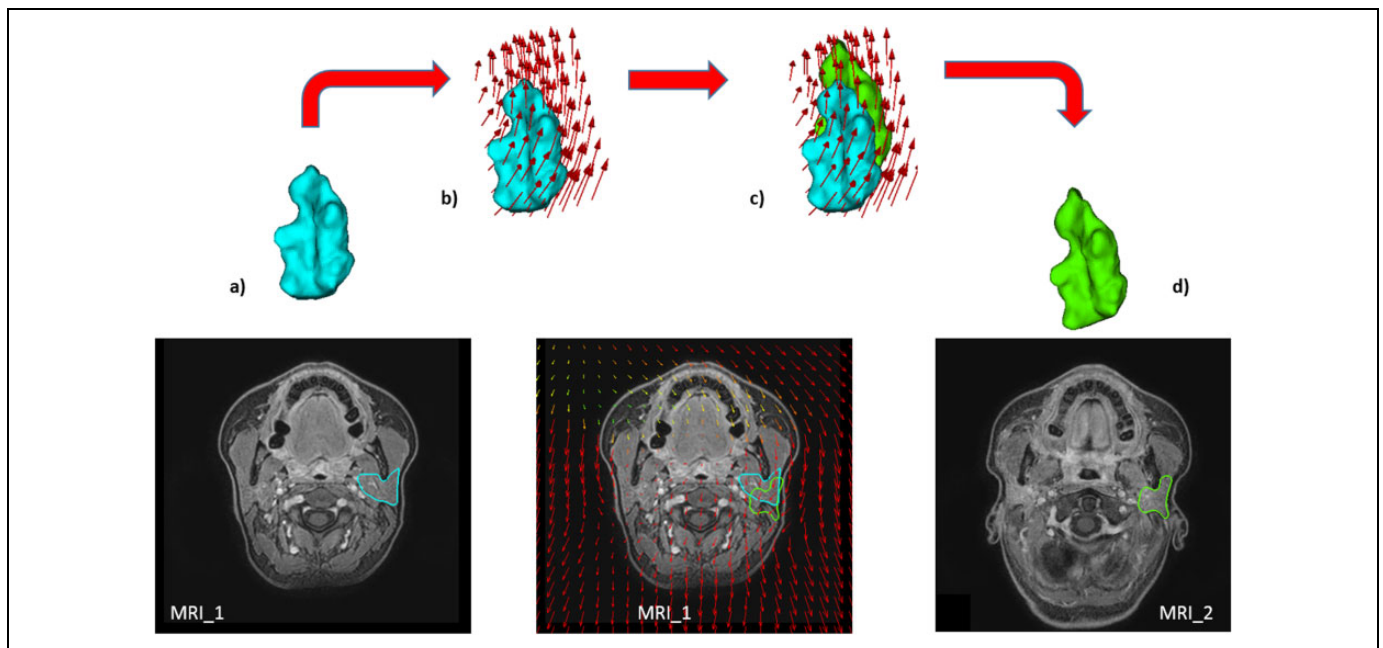

**Figure 1.** Schematic description of the DIR\_Mesh contour propagation algorithm. From the delineated contour on MRI\_1, a mesh was generated (A); the estimated vector field was applied to it (B) in order to deform the vertices of the mesh (C); the obtained deformed mesh (D) was finally cut on the correspondent slice on MRI\_2.

voxel segmentation processing was combined with implicit surface streaming methods using wavelets. This method was proved to generate smoothed and regular surfaces, with a mesh quality comparable or even better than other state-of-art methods.<sup>23</sup> Once the mesh was deformed, it was cut on the corresponding planes of MRI\_2 to obtain the propagated binary masks on each slice (see Figure 1). The method was implemented based on the open-source software packages Insight Segmentation and Registration Toolkit ([www.itk.org](http://www.itk.org))<sup>25</sup> and Visualization Toolkit ([www.vtk.org](http://www.vtk.org)).<sup>26</sup>

### Evaluation of the Contour Propagation Methods

In order to compare the accuracy of different DIR methods, classical indices of contours' distance and volume overlap were used. In particular, for each PG, the manually delineated contours on MRI\_2 (A) were compared to the automatically deformed binary masks (B); for this evaluation, the following indices were calculated:

- Average symmetric distance (ASD; mm): the average distance between 2 contours A and B, calculated as:

$$ASD(A, B) = \frac{1}{|C(A)| + |C(B)|} \left( \sum_{c_A \in C(A)} d(c_A, C(B)) + \sum_{c_B \in C(B)} d(c_B, C(A)) \right), \quad (1)$$

where  $C(A)$  and  $C(B)$  indicate the set of voxels belonging to contours A and B, respectively;  $d(v, C(A))$  and  $d(v, C(B))$  indicate the shortest distances between an arbitrary voxel and the contours A and B, respectively, calculated using a 3D Euclidean distance transform. Average symmetric distance is defined as symmetric, since it is first calculated from A to B, then from B to A, and finally averaged over both.<sup>27</sup>



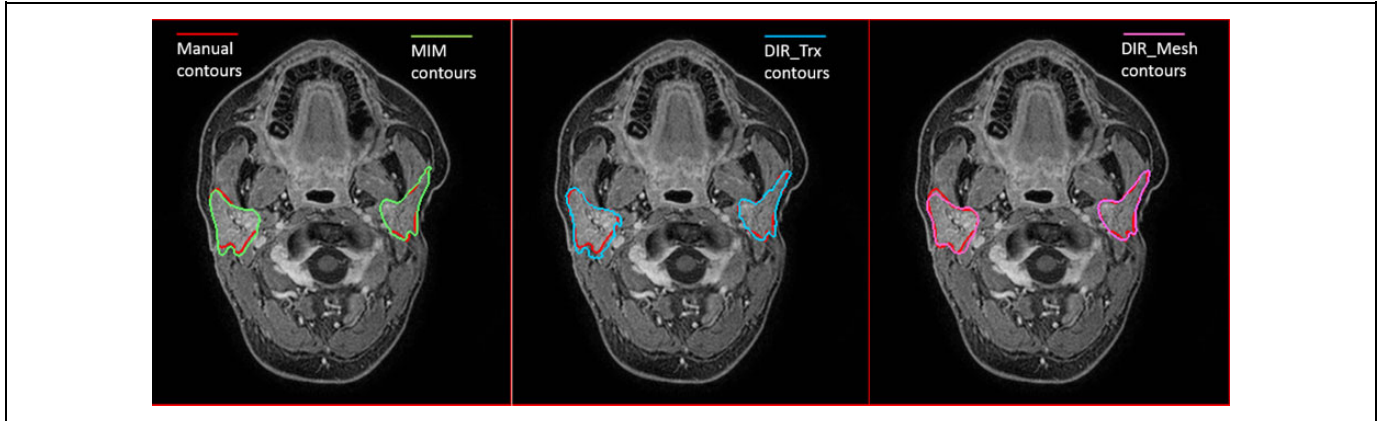

**Figure 2.** Examples of contour propagation using MIM (left), DIR\_Trx (center), and DIR\_Mesh (right) methods. Manual reference contours are also reported in red.

**Table 3.** Results of Contour Evaluation for the 3 Methods.<sup>a</sup>

	ASD, mm	MSD, mm	DSC	Sens	Incl
MIM	1.83 (1.03)	12.40 (5.37)	0.76 (0.10)	0.87 (0.07)	0.70 (0.14)
DIR_Trx	1.52 (0.56)	11.02 (4.25)	0.79 (0.06)	0.88 (0.06)	0.73 (0.09)
DIR_Mesh	1.46 (0.50)	10.00 (3.11)	0.81 (0.05)	0.85 (0.07)	0.78 (0.09)

Abbreviations: ASD, average symmetric distance; DSC, Dice similarity coefficient; Incl, inclusiveness index; MSD, maximum symmetric distance; Sens, sensitivity index.

<sup>a</sup>Values are reported as mean (standard deviation) within the considered population.

- Maximum symmetric distance (MSD; mm): the maximum distance (or Hausdorff distance) between 2 contours A and B, calculated as:
- Inclusiveness index (Incl): a surrogate of the specificity and reflects the probability that a voxel of the propagated mask is really a voxel of the manual mask<sup>29</sup>; it is defined as:

$$MSD(A, B) = \max\left\{ \max_{c_A \in C(A)} d(c_A, C(B)), \max_{c_B \in C(B)} d(c_B, C(A)) \right\}, \quad (2)$$

$$Incl = \frac{A \cap B}{B}. \quad (5)$$

- Dice similarity coefficient (DSC): the most widely used index for measuring the agreement between 2 volumes<sup>28</sup>, calculated as:

$$DSC(A, B) = \frac{2(A \cap B)}{A + B}. \quad (3)$$

Dice similarity coefficient ranges from 0 to 1, where 1 indicated a perfect overlap.

- Sensitivity index (Sens): it reflects the probability that the automatically propagated contours match the manual contour<sup>29</sup>; it is defined as:

$$Se = \frac{A \cap B}{A}. \quad (4)$$

From these 2 last indices, a modified version of the receiver operating characteristic (ROC) analysis was done, as proposed in La Macchia *et al.*<sup>29</sup> by plotting Sens versus 1-Incl.

The quantitative comparative analysis was performed using a homemade software implemented in Matlab (Release 8.5.0; The Mathworks Inc, Natick, Massachusetts).

A nonparametric Kruskal-Wallis test was performed for each calculated comparative index to determine whether significant differences were observed between the 3 considered methods, and a Dunn correction was eventually used to individuate which groups were significantly different.

## Results

Qualitative results of contour propagation using MIM, DIR\_Trx, and DIR\_Mesh are presented in Figure 2, showing a good agreement between the manual reference contours and the propagated ones, without evident differences among the 3 methods. Quantitative results of contours evaluation are reported in Table 3. Average symmetric distance, MSD, and



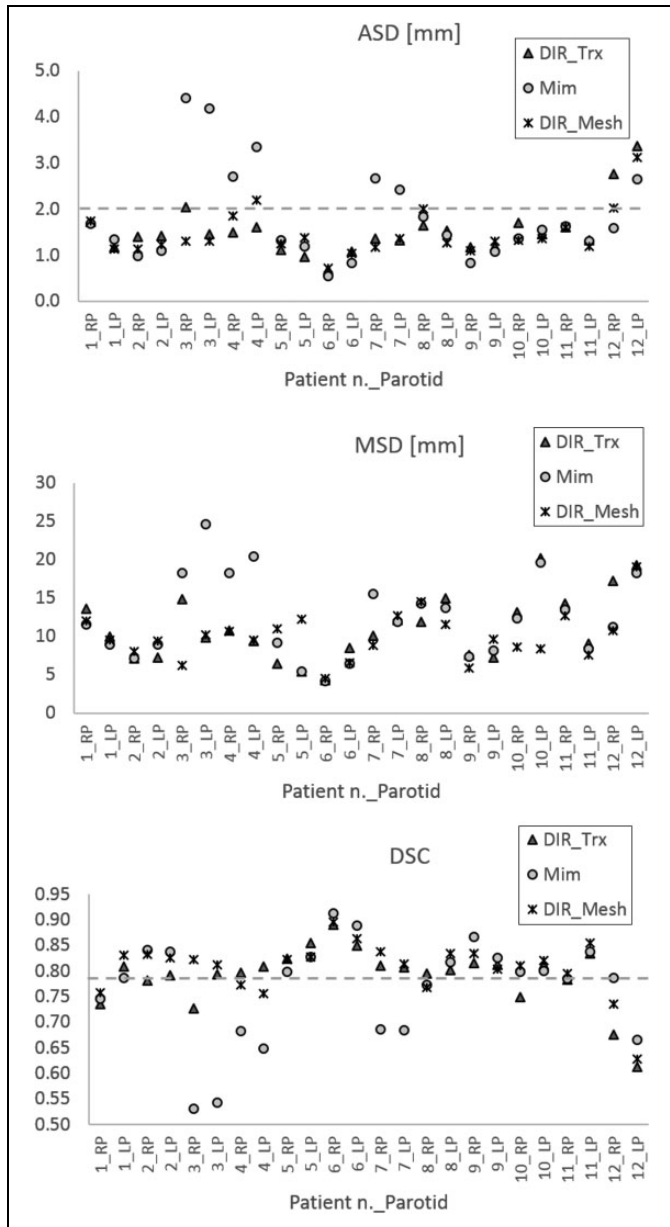

**Figure 3.** Average symmetric distance (ASD), maximum symmetric distance (MSD), and Dice similarity coefficient (DSC) indices calculated for each patient and each parotid with the 3 different DIR methods (MIM, DIR\_Trx, DIR\_Mesh). LP indicates left parotid; RP, right parotid.

DSC indices calculated on both PGs for all patients and for all 3 considered DIR methods are plotted in Figure 3. DIR\_Mesh presented the lowest average values of ASD and MSD and the highest average value of DSC over the population among the 3 methods, although nonsignificant ( $P$  values of the nonparametric Kruskal-Wallis test = 0.57, 0.40, and 0.27 for ASD, MSD, and DSC, respectively). The average propagation errors with respect to the reference contours are lower than the voxel diagonal (2 mm), and DSC is around 0.8, generally considered as the threshold for good agreement.



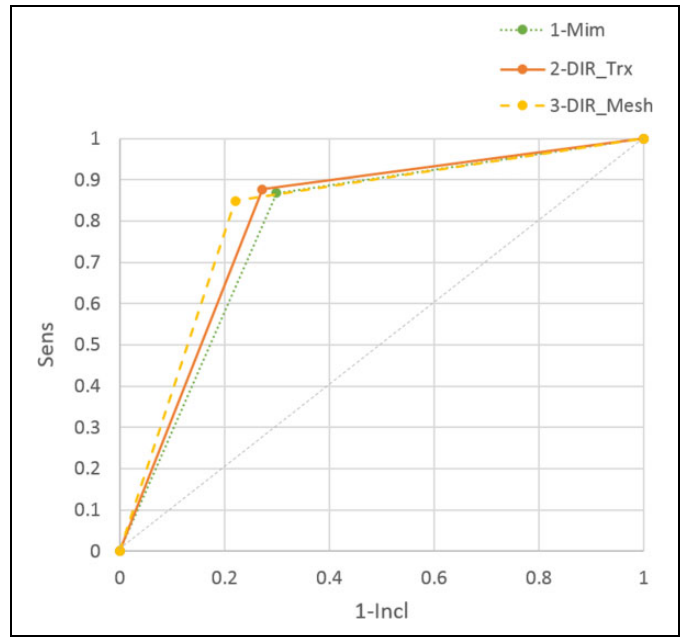

**Figure 4.** Modified receiver operating characteristic (ROC) curve for the 3 methods.

In Figure 4, the modified ROC curve is shown; as already reported in Table 3, DIR\_Mesh performed slightly better than the other 2 methods, having an area under the curve higher than the others, although nonsignificant ( $P$  value = .26).

In few cases, contour propagation failed, in particular when MIM was considered; this happened when big deformations and changes in parotid shape occurred (see Figure 5A and B, where a clear difference in head and parotid shape is shown). In this case, MIM had a greater difficulty in recovering parotid contours (green line in Figure 5C), with respect to the other 2 methods (light blue and purple line in Figure 5C).

### Discussion

Three different implementations of the FFD method for the MRI–MRI registration were qualitatively and quantitatively evaluated in the HN region, in terms of PGs contour propagation. The 3 methods resulted to be nearly comparable to each other, with a trend of the optimized homemade approach in better recovering strong deformations.

In general, the estimated DIR registration accuracy was in agreement with the results already published in the literature in the HN district. However, quantitative comparisons to other works are quite difficult due to the several DIR algorithms used and the different metrics and structures considered. Few papers<sup>10,30,31</sup> evaluated multimodal and multitemporal DIR accuracy by considering MRI for HN region—a Dice coefficient between 0.6 and 0.9 is reported on PGs and on other structures by using open-source and homemade DIR approaches. Regarding FFD approach, similar accuracy was reported by considering monomodality (CT–CT)<sup>32</sup> or quasi monomodality (CT–CBCT) studies,<sup>33</sup> by using both



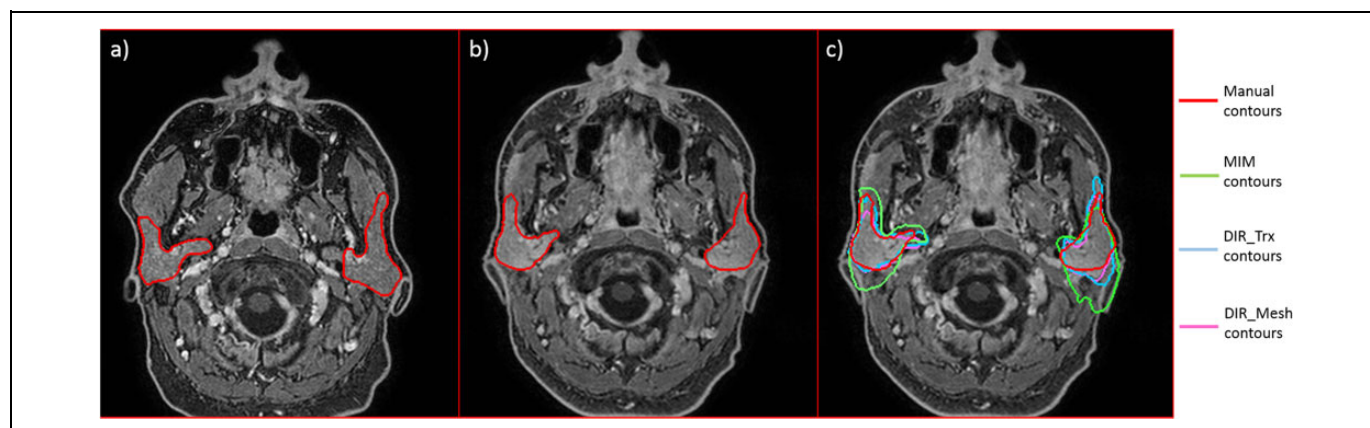

**Figure 5.** Example of a failed contour propagation, especially for MIM (green line). A, Magnetic resonance imaging (MRI) acquired before radiation therapy (RT) with manual parotid contours. B, Magnetic resonance imaging acquired after RT with manual parotid contours. C, Magnetic resonance imaging acquired after RT with manual and deformed contours.

open-source DIR approaches and commercial software. In these studies, a mean Dice value around 0.8 and a distance between contours of 2 mm are generally reported by considering soft tissues (as PGs), which are values similar to those found in our work.

Good results for DIR registration were also reported in studies where the performance of DIR algorithms was investigated in physical or virtual head–neck phantoms with known deformations,<sup>20,34,35</sup> especially by considering monomodality (CT–CT, MVCT–MVCT) or quasi monomodality (CT–CBCT) image acquisition. In addition to Dice analysis, the difference between the applied deformation vector field and the ground truth was evaluated voxel-by-voxel within the image set. A mean difference within 4 mm was reported for monomodality image registration; larger differences (up to 40 mm) were reported for different imaging modalities (as CT–MVCT) or in case of relevant neck deformations. In our study, we have found that values of mean distance are similar to the voxel diagonal, which is a result even better than those reported in these mentioned studies.

Looking at the differences among the 3 considered FFD implementations, when small deformations were present, they showed similar accuracy. On the contrary, MIM presented a worsening in DIR accuracy for patients with large deformations and discrepancy between images. In fact, as already mentioned, commercial packages are generally built to reach acceptable performance very fast and in many different situations with an easy and user-friendly parameter optimization. However, the setup, although possible, is limited and the complete implementation is unknown, as they are “black-box” tools; therefore, the accuracy in a specific application, as the MRI–MRI parotid registration, may be reduced in critical cases. For these specific patients, the optimized Elastix algorithm showed a slightly improved performance with better results in terms of parotids propagation, thanks to the integration of a homemade implementation in an open-source code. This suggests that the contour propagation method has a strong impact on the final accuracy, together with the image

registration algorithm. In fact, the choice of using a mesh-based deformation, combined with a mesh generation algorithm, which warrants regular and smoothed surfaces, has highlighted its ability in correctly deforming parotid contours, even in challenging cases.

In this work, we have found that the evaluated DIR methods were accurate for the specific registration of T1w-MRI acquired before and after RT. In this context, the use of MRI in the clinical practice seems to be very promising. In fact, there is a growing interest in further introducing multimodal and functional MRI into the patient’s treatment process. The additional and complementary information can be potentially used to improve and personalize the treatment strategies, by considering the patient’s biological characteristics. For example, target delineation, dose-painting applications, treatment strategies decision based on biological patient’s characteristics, outcome/toxicity predictive model assessment can take advantage by MRI. Moreover, MRI could provide a huge amount of information that can be extracted and used to correlate with the received physical dose and with the biological properties of the pretherapy tissue, in order to characterize and develop predictive models of treatment outcome.<sup>36</sup> Deformable image registration and contour propagation between MRI acquired before treatment start, during RT, and at follow-up can be widely used to evaluate the patient-specific treatment response, by considering morphological and functional properties evaluated on these images. For example, for salivary gland toxicity, Dirix *et al* and Zhang *et al*<sup>37,38</sup> showed that a variation of the apparent diffusion coefficient (ADC) value in diffusion-weighted MRI, measured before and after RT, is significantly correlated with the incidence of xerostomia. The ADC changes resulted also correlated with changes in saliva stimulation measurements, gustatory scores, and scintigraphy examination.

The major limitation of this study was the small number of patients, which limited the statistical power of the analysis. For the DIR validation, we have not performed any evaluation about vector field consistency and feasibility; however, we are confident that the adopted approach, based on FFD, B-splines,

and a regularization term, can ensure a smoothed and regular deformation field without folding, at least in the volume of interest. Finally, we have not evaluated the intra- and inter-observer variability in contouring PGs, due to the very long time needed on these high-resolution images. However, based on previous works reporting a DSC of 0.8,<sup>39</sup> a conformity index of 0.66<sup>40</sup> for the interobserver contouring of parotids in CT images, and an interobserver parotid volume variation of about 5% in MRI,<sup>41</sup> the accuracy found here can be considered acceptable.

## Conclusion

Based on the results reported in this study, we may state that a commercial clinical software such as MIM can reach adequate MRI–MRI registration accuracy. In fact, it combines the advantage of time saving (due to the fast DIR registration and contour propagation algorithm) with an easy, though reduced, setup and a user-friendly interface, which, most of the time, is already integrated in the clinical routine. For critical situations (ie, large deformations, discrepancy between images, significant noise), a customized software, such as the presented modified version of Elastix software, should be preferred. With this kind of approach, the increase in the required time and the major difficulty to find the optimal configuration and to introduce it in the clinical setting are counterbalanced by a gain in DIR and contour propagation accuracy.

## Declaration of Conflicting Interests

The author(s) declared no potential conflicts of interest with respect to the research, authorship, and/or publication of this article.

## Funding

The author(s) disclosed receipt of the following financial support for the research, authorship, and/or publication of this article: The work was supported by Ministero degli Affari Esteri e della Cooperazione Internazionale, Direzione Generale per la Promozione del Sistema Paese (MAECI-DGSP), Grant number PGR00203.

## Supplemental Material

The online supplemental material is available at <http://journals.sagepub.com/doi/suppl/10.1177/1533034617691408>.

## References

1. Barker JL, Garden AS, Ang KK, et al. Quantification of volumetric and geometric changes occurring during fractionated radiotherapy for head-and-neck cancer using an integrated CT/linear accelerator system. *Int J Radiat Oncol Biol Phys.* 2004; 59(4):960-970.
2. Nishi T, Nishimura Y, Shibata T, Tamura M, Nishigaito N, Okumura M. Volume and dosimetric changes and initial clinical experience of a two-step adaptive intensity modulated radiation therapy (IMRT) scheme for head and neck cancer. *Radiother Oncol.* 2013;106(1):85-89.
3. Lai YL, Yang SN, Liang JA, et al. Impact of body-mass factors on setup displacement in patients with head and neck cancer treated with radiotherapy using daily on-line image guidance. *Radiat Oncol.* 2014;9(1):19.
4. Hansen EK, Bucci MK, Quivey JM, Weinberg V, Xia P. Repeat CT imaging and replanning during the course of IMRT for head-and-neck cancer. *Int J Radiat Oncol Biol Phys.* 2006;64(2): 355-362.
5. Lee C, Langen KM, Lu W, et al. Assessment of parotid gland dose changes during head and neck cancer radiotherapy using daily megavoltage computed tomography and deformable image registration. *Int J Radiat Oncol Biol Phys.* 2008;71(5):1563-1571.
6. Olteanu LAM, Madani I, De Neve W, Vercauteren T, De Gerssem W. Evaluation of deformable image coregistration in adaptive dose painting by numbers for head-and-neck cancer. *Int J Radiat Oncol Biol Phys.* 2012;83(2):696-703.
7. Velec M, Moseley JL, Eccles CL, et al. Effect of breathing motion on radiotherapy dose accumulation in the abdomen using deformable registration. *Int J Radiat Oncol Biol Phys.* 2011;80(1): 265-272.
8. Hasan Y, Kim L, Wloch J, et al. Comparison of planned versus actual dose delivered for external beam accelerated partial breast irradiation using cone-beam CT and deformable registration. *Int J Radiat Oncol Biol Phys.* 2011;80(5):1473-1476.
9. Depuydt T, Duchateau M, Vandemeulebroucke J, Verellen D, De Ridder M. Validation of commercial deformable registration algorithms in a clinical environment using the POPI model. *Radiother Oncol.* 2013;106: S213.
10. Al-Mayah A, Moseley J, Hunter S, Brock K. Radiation dose response simulation for biomechanical-based deformable image registration of head and neck cancer treatment. *Phys Med Biol.* 2015;60(21):8481-8489.
11. Chawla S, Kim S. Pretreatment diffusion-weighted and dynamic contrast-enhanced MRI for prediction of local treatment response in squamous cell carcinomas of the head and neck. *Am J Roentgenol.* 2013;200(1):35-43.
12. Yang X, Wu N, Cheng G, et al. Automated segmentation of the parotid gland based on atlas registration and machine learning: a longitudinal MRI study in head-and-neck radiation therapy. *Int J Radiat Oncol.* 2014;90(5):1225-1233.
13. Rueckert D, Sonoda LI, Hayes C, Hill DL, Leach MO, Hawkes DJ. Nonrigid registration using free-form deformations: application to breast MR images. *IEEE Trans Med Imaging.* 1999;18(8): 712-721.
14. Venugopal N, McCurdy B, Hnatov A, Dubey A. A feasibility study to investigate the use of thin-plate splines to account for prostate deformation. *Phys Med Biol.* 2005;50(12):2871-2885.
15. Thirion JP. Image matching as a diffusion process: an analogy with Maxwell's demons. *Med Image Anal.* 1998;2(3):243-260.
16. D'Agostino E, Maes F, Vandermeulen D, Suetens P. A viscous fluid model for multimodal non-rigid image registration using mutual information. *Med Image Anal.* 2003;7(4):565-575.
17. Fortunati V, Verhaart RF, Angeloni F, et al. Feasibility of multimodal deformable registration for head and neck tumor treatment planning. *Int J Radiat Oncol Biol Phys.* 2014;90(1):85-93.
18. Kirby N, Chuang C, Ueda U, Pouliot J. The need for application-based adaptation of deformable image registration. *Med Phys.* 2013;40(1):11702.



19. Pirozzi S, Piper JW, Nelson AS, Duchateau M, Verellen D, De Ridder M. A novel framework for deformable registration evaluation and quality assurance. *Int J Radiat Oncol Biol Phys.* 2013; 87(2):S719.
20. Pukala J, Johnson PB, Shah AP, et al. Benchmarking of five commercial deformable image registration algorithms for head and neck patients. *J Appl Clin Med Phys.* 2016;17(3):25-40.
21. Klein S, Staring M, Murphy K, Viergever MA, Pluim JPW. Elastix: a toolbox for intensity-based medical image registration. *IEEE Trans Med Imaging.* 2010;29(1):196-205.
22. Fiorino C, Dell'Oca I, Pierelli A, et al. Simultaneous integrated boost (SIB) for nasopharynx cancer with helical tomotherapy: a planning study. *Strahlenther Onkol.* 2007; 183(9):497-505.
23. Moriconi S, Scalco E, Rancati T, et al. Application and evaluation of wavelet-based surface reconstruction for contour propagation in radiotherapy. In: *Proceedings of MICCAI Workshop on Imaging and Computer Assistance in Radiation Therapy (ICART)*; 9 October, 2015; Munich, Germany:58-65.
24. Moriconi S, Scalco E, Broggi S, Avuzzi B, Valdagni R, Rizzo G. High quality surface reconstruction in radiotherapy: cross-sectional contours to 3D mesh using wavelets. In: *Proceedings of Annual International Conference of the IEEE Engineering in Medicine and Biology Society*; 25-29 August, 2015; Milan, Italy:4222-4225.
25. Ibanez L, Schroeder W, Ng L, Cates J. *The ITK Software Guide: The Insight Segmentation and Registration Toolkit.* Albany, NY: Kitware, Inc; 2003:5.
26. Schroeder WJ, Avila LS, Hoffman W. Visualizing with VTK: a tutorial. *IEEE Comput Graph Appl.* 2000;20(5):20-27.
27. Faggiano E, Fiorino C, Scalco E, et al. An automatic contour propagation method to follow parotid gland deformation during head-and-neck cancer tomotherapy. *Phys Med Biol.* 2011;56(3): 775-791.
28. Dice L. Measures of the amount of ecologic association between species. *Ecology.* 1945;26(3):297-302.
29. La Macchia M, Fellin F, Amichetti M, et al. Systematic evaluation of three different commercial software solutions for automatic segmentation for adaptive therapy in head-and-neck, prostate and pleural cancer. *Radiat Oncol.* 2012;7:160.
30. Slagmolen P, Loeckx D, Roels S, et al. Nonrigid registration of multitemporal CT and MR images for radiotherapy treatment planning. In: *Proceedings of Third International Workshop, WBIR 2006, Utrecht, the Netherlands*; July 9-11, 2006; Berlin Heidelberg: Springer:297-305. Vol 4057.
31. Leibfarth S, Mönnich D, Welz S, et al. A strategy for multimodal deformable image registration to integrate PET/MR into radiotherapy treatment planning. *Acta Oncol (Madr).* 2013;52(7): 1353-1359.
32. Hardcastle N, Tomé WA, Cannon DM, et al. A multi-institution evaluation of deformable image registration algorithms for automatic organ delineation in adaptive head and neck radiotherapy. *Radiat Oncol.* 2012;7(1):90.
33. Veiga C, Lourenço AM, Mouinuddin S, et al. Toward adaptive radiotherapy for head and neck patients: uncertainties in dose warping due to the choice of deformable registration algorithm. *Med Phys.* 2015;42(2):760-769.
34. Varadhan R, Karangelis G, Krishnan K, Hui S. A framework for deformable image registration validation in radiotherapy clinical applications. *J Appl Clin Med Phys.* 2013;14(1):763-784.
35. Singhrao K, Kirby N, Pouliot J. A three-dimensional head-and-neck phantom for validation of multimodality deformable image registration for adaptive radiotherapy. *Med Phys.* 2014;41(12): 121709.
36. Vandecaveye V, De Keyzer F, Nuyts S, et al. Detection of head and neck squamous cell carcinoma with diffusion weighted MRI after (chemo)radiotherapy: correlation between radiologic and histopathologic findings. *Int J Radiat Oncol Biol Phys.* 2007; 67(4):960-971.
37. Dirix P, De Keyzer F, Vandecaveye V, Stroobants S, Hermans R, Nuyts S. Diffusion-weighted magnetic resonance imaging to evaluate major salivary gland function before and after radiotherapy. *Int J Radiat Oncol Biol Phys.* 2008;71(5):1365-1371.
38. Zhang Y, Ou D, Gu Y, et al. Diffusion-weighted MR imaging of salivary glands with gustatory stimulation: comparison before and after radiotherapy. *Acta Radiol.* 2013;54(8):928-933.
39. Mattiucci GC, Boldrini L, Chiloiro G, et al. Automatic delineation for replanning in nasopharynx radiotherapy: what is the agreement among experts to be considered as benchmark? *Acta Oncol.* 2013;52(7):1417-1422.
40. Loo SW, Martin WMC, Smith P, Cherian S, Roques TW. Inter-observer variation in parotid gland delineation: a study of its impact on intensity-modulated radiotherapy solutions with a systematic review of the literature. *Br J Radiol.* 2012;85(1016): 1070-1077.
41. Liu C, Kong X, Gong G, Liu T, Li B, Yin Y. Error in the parotid contour delineated using computed tomography images rather than magnetic resonance images during radiotherapy planning for nasopharyngeal carcinoma. *Jpn J Radiol.* 2014;32(4):211-216.