Control of pleural effusion with prednisolone in a patient with yellow nail syndrome: A case report

MANATO TAGUCHI¹, HIRONORI MASUKO¹, KAI KAWASHIMA¹, TETSUYA YAMAGISHI¹, YUKA KITAOKA¹, RIE SHIGEMASA¹, KAZUFUMI YOSHIDA¹, CHIKAKO TSURUSHIGE², HIROAKI SATOH³ and NOBUYUKI HIZAWA¹

 ¹Department of Pulmonary Medicine, Institute of Medicine, University of Tsukuba, Tsukuba, Ibaraki 305-8576;
²Department of Respiratory Medicine, Moriya Daiichi General Hospital, Moriya, Ibaraki 302-0102;
³Division of Respiratory Medicine, Mito Medical Center, University of Tsukuba-Mito Kyodo General Hospital, Mito, Ibaraki 310-0015, Japan

Received September 22, 2023; Accepted March 5, 2024

DOI: 10.3892/etm.2024.12512

Abstract. Yellow nail syndrome (YNS) can induce bilateral exudative pleural effusion; however, to the best of our knowledge, no standard treatment for YNS has been established. The present study describes a patient with YNS for whom the pleural effusion was controlled by prednisolone. A 73-year-old man was referred to the University of Tsukuba Hospital (Ibaraki, Japan) complaining of shortness of breath, which was diagnosed as being due to bilateral pleural effusion. Based on the presence of yellowing and growth retardation of the toenails, lymphedema, bilateral exudative pleural fluid of unknown etiology, and lymphatic congestion on lymphoscintigraphy, the patient was diagnosed with YNS. The pleural fluid was predominantly lymphocytic and responded to systemic steroid administration [prednisolone 30 mg/day (0.5 mg/kg) for 2 weeks, with subsequent weekly tapering]. The general condition of the patient and their dyspnea also improved with treatment. These findings indicated that systemic steroid administration should be considered as one of the treatment options for patients with YNS who are reluctant to undergo chest drainage or pleurodesis due to the potential for a decrease in their ability to perform daily activities and respiratory function.

Introduction

Yellow nail syndrome (YNS) is a relatively rare syndrome consisting of a triad of yellow, slow-growing nails;

lymphedema; and respiratory lesions (1). More than half of the patients with this syndrome have exudative pleural effusion, which may be attributed to lymphedema (2). At present, the etiology of this syndrome is unclear and no fundamental treatment has been established (1,3). Reportedly, control of the pleural effusion associated with YNS can be achieved with repeated thoracentesis, as well as pleurodesis (2,4,5). However, to the best of our knowledge, no standard therapy for pleural effusion has yet been established. Analysis of the pleural fluid in this syndrome has shown a high proportion of lymphocytes, suggesting that some lymphocytic abnormality may be involved in the development of pleural effusion (6-9). As previously shown, corticosteroids can be administered to reduce inflammation and suppress excessive immune responses in various lymphatic diseases, including lymphedema, lymphangitis and lymphoma (10).

The present study describes the case of a patient with YNS presenting with bilateral pleural effusion, whose disease was controlled with systemic corticosteroid administration. It is considered that this will provide useful information on the future treatment of patients with a similar course.

Case report

A 73-year-old man (height, 167.8 cm; weight, 64.8 kg) was referred to the University of Tsukuba Hospital (Ibaraki, Japan) in July 2017 with complaints of a cough and shortness of breath. The patient had noticed thickening, yellowing and poor growth of their nails ~5 years earlier, and subsequently became aware of a cough and dyspnea, which gradually worsened, for which the patient visited a nearby clinic. The patient had smoked 10 cigarettes/day for 60 years, but had no history of drinking alcohol. Chest radiography taken at a previous hospital indicated the presence of bilateral pleural effusion. Hence, the patient was admitted to the University of Tsukuba Hospital for further evaluation. Physical examination at admission revealed the following: Blood pressure, 140/63 mmHg (normal range, 90/60-120/60 mmHg); pulse rate, 117 beats/min (normal range, 60-100 beats/min); body temperature, 37.1°C

Correspondence to: Dr Hironori Masuko, Department of Pulmonary Medicine, Institute of Medicine, University of Tsukuba, 1-1-1 Tennodai, Tsukuba, Ibaraki 305-8576, Japan E-mail: hmasuko@md.tsukuba.ac.jp

Key words: yellow nail syndrome, pleural fluid, lymphedema, corticosteroid

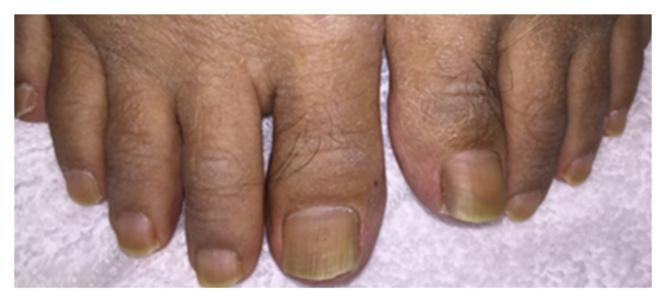

Figure 1. Image captured at the time of admission showing yellowish toe nails.

(normal range, 36.1-37.2°C); respiratory rate, 24 breaths/min (normal range, 12-18 breaths/min); and blood oxygen level, 92% (normal range, 95-100%) while breathing 3 l/min oxygen via a nasal cannula. Breath sounds were attenuated in both lower lungs. The fingernails and toenails of the patient were yellow and thickened (Fig. 1). Non-pitting edema was observed in both lower extremities, with no palpable lymph nodes in the neck, axilla or groin. Hematological evaluation revealed the following: White blood count (WBC) count, 8,700/µl (normal range, 3,700-9,400/µl) [neutrophils (Neu) 77%, lymphocytes (Lym) 12% and eosinophils (Eos) 2%]; hemoglobin, 17.9 g/dl (normal range, 14-18 g/dl); total proteins, 6.4 g/dl (normal range, 6.8-8.3 g/dl); albumin, 2.9 g/dl (normal range, 3.8-5.3 g/dl); aspartate aminotransferase, 21 U/l (normal range, 13-33 U/l); alanine transaminase, 10 U/l (normal range, 8-42 U/l); lactate dehydrogenase (LDH), 289 U/l (normal range, 101-193 U/l); blood urea nitrogen, 8.9 mg/dl (normal range, 8-20 mg/dl); creatinine, 0.87 mg/dl (normal range, 0.6-1.1 mg/dl); C-reactive protein, 1.87 mg/dl (normal range, <0.2 mg/dl); thyroid-stimulating hormone, 1.48 μ IU/ml (normal range, 0.45-4.5 μ IU/ml); triiodothyronine, 1.9 pg/ml (normal range, 1.7-4.0 pg/ml); and thyroxine, 1.2 mg/dl (normal range, 0.7-1.5 mg/dl). Rheumatoid factor and anti-nuclear antibodies were both negative, but soluble interleukin-2 receptor (sIL-2R) was elevated (845 U/ml; normal range, 122-496 U/ml). Analysis of pleural fluid showed the following: Protein, 3.9 g/dl; LDH, 120 U/l; WBC, 3,000/µl (Neu 17%, Lym 83% and Eos 2%); adenosine deaminase level, 12.9 U/l. According to Light's criteria, the pleural effusion was diagnosed as exudative. Evaluation for Mycobacterium tuberculosis was negative on smear, PCR (COBAS TaqMan 48; Roche Diagnostics) and culture tests. The PCR was performed according to the manufacturer's protocol and the sequences of the primers were not disclosed. Cytological examination of the pleural fluid showed no atypical cells. Chest computed tomography (CT) showed bilateral pleural effusion, diffuse pleural thickening and mediastinal lymphadenopathy (Fig. 2). Lymphatic scintigraphy confirmed congestion of lymphatic perfusion (Fig. 3).

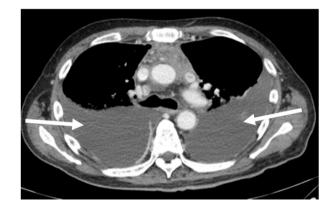

Figure 2. Chest computed tomography on admission showing bilateral pleural effusion (arrow).

To investigate the cause of the pleural effusion, bilateral thoracentesis was performed several times. In addition, CT-guided anterior mediastinal biopsy and thoracoscopic left pleural biopsy were performed for histological examination. However, all tests only showed infiltration of lymphocytes with poor atypia and no definitive diagnosis was made. Since the tuberculosis-specific enzyme-linked immunospot assay (T-SPOT.TB; LSI Medience Corporation; performed according to the manufacturer's protocol) was positive in this case, tuberculous pleurisy could not be ruled out and it was decided that anti-tuberculosis treatment was appropriate. However, despite attempts at anti-tuberculosis drug therapy, consisting of isoniazid (300 mg/day), rifampicin (600 mg/day), ethambutol (750 mg/day) and pyrazinamide (1,500 mg/day) for 6 weeks, along with antibiotics (0.5 g doripenem every 8 h for 2 weeks, followed by 4.5 g tazobactam/piperacillin every 8 h for 2 weeks), the pleural effusion showed an increasing tendency and the general condition worsened due to inadequate dietary intake caused as a side effect of anti-tuberculosis treatment. Finally, after blood tests and physical examination confirmed that the patient did not have autoimmune diseases, which can cause bilateral pleural effusions, and was not using

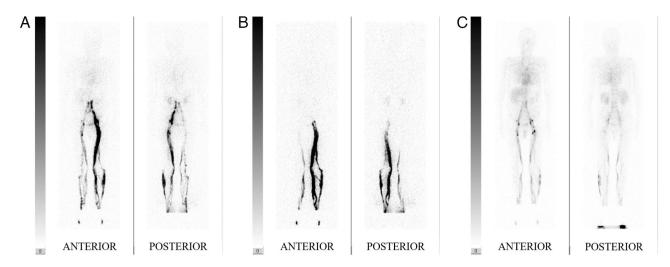

Figure 3. Lower limb lymphoscintigraphy images showing delay in drainage. (A) 30, (B) 60 and (C) 120 min following 99m Tc-HAS-D injection.

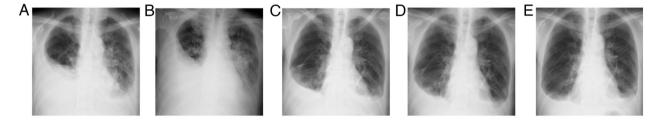

Figure 4. Chest radiographs (A) before starting anti-tuberculosis drugs, (B) before starting prednisolone and at (C) 3, (D) 4 and (E) 6 weeks after starting prednisolone.

drugs such as bucillamine, which can cause secondary YNS, and based on the aforementioned results and yellowing and growth retardation of the toenails, the patient was diagnosed with YNS. Since the general condition of the patient had worsened, pleurodesis for bilateral pleural effusion was considered to be dangerous due to the possibility of severe deterioration in respiratory function and further deterioration in their ability to perform daily activities. Hence, based on the high serum sIL-2R level and lymphocyte-dominant exudative pleural fluid, 30 mg/day prednisolone was initiated on the assumption that lymphatic congestion and lymphocyte activation were involved in the pathology. After continuing the initial prednisolone dose for 2 weeks, it was gradually tapered in 5 mg/day decrements every week for 3 weeks, to a dose of 15 mg/day. With this treatment, the bilateral pleural effusion, which had increased before starting prednisolone, showed a consistent decrease (Fig. 4), with an improvement in general condition and respiratory symptoms. The patient was subsequently transferred to Moriya Daiichi General Hospital (Ibaraki, Japan) for rehabilitation. The dose of prednisolone was finally reduced to 7.5 mg/day with good control of the disease with this dose. The patient has developed no apparent adverse effects, as far as have been observed until August 2023.

Discussion

YNS is a relatively rare syndrome proposed by Samman and White in 1964 (1). Administration of vitamin E and topical steroid injections have been reported to be effective for the treatment of vellowing nails (2). Although azole antifungal drugs (11), clarithromycin (12) and octreotide (13) have been reported to be potentially effective and safe systemic treatments, none of them are established treatments. YNS is a disease diagnosed by yellow nails with lymphedema and/or chronic respiratory findings, with no specific findings on hematologic examination. The present case exhibited mild hypoalbuminemia, but this is not necessarily a specific finding. Maldonado et al (14) reported that 97% of patients with YNS have normal albumin levels. In addition, bilateral pleural effusion has been observed in 68.3% of patients with YNS, with most being exudative pleural fluid with a predominant lymphocyte fraction (2). Although its exact etiology is unknown, lymphatic congestion is presumed to be the cause of the pleural effusion (2), and the lymphoscintigraphy performed in the present study showed delayed drainage of contrast media. However, similar findings are also seen in other diseases, such as lymphangiogenic dysplasia, impaired lymphatic transport and lymphatic disorders in congenital heart diseases (15).

Elevated serum sIL-2R levels are well known to be present in patients with malignant lymphoma and this test is used for the auxiliary diagnosis of malignant lymphoma (16). The mechanism by which the serum level of sIL-2R increases is supposedly derived from the extracellular release of sIL-2R and release of the α -chain of its soluble component when antigen-activated T cells express IL-2 (17). Therefore, an increase in serum sIL-2R is not specific for malignant lymphoma and it has been suggested to reflect activation of the immune defense mechanism in diseases involving T-cell activation (17). Elevated serum sIL-2R levels in association with T-cell activation have been reported in diseases such as sarcoidosis, rheumatoid arthritis, systemic lupus erythematosus and tuberculosis (6-8,18,19). In order to investigate the state of T-cell activation in the present patient, the serum sIL-2R levels were evaluated and their elevation was confirmed. To the best of our knowledge, there is only one previous report that investigated serum sIL-2R levels in a patient with YNS. Watanabe et al (9) detected elevated serum sIL-2R measurements (877 IU/ml) in a patient with YNS and pleural effusion. This previous study suggested that the mechanism of pleural fluid retention in YNS may involve activation of pleural fluid and blood lymphocytes, in addition to congestion of lymphatic perfusion. The serum sIL-2R level in the present patient was 845 U/ml. Considering the results of the previous study (9) and the course of the present patient, an increase in serum sIL-2R may be noteworthy from the viewpoint of the involvement of T cells and activation of the immune defense mechanism, although its disease specificity is low. In future, further research on the correlation between elevated serum sIL-2R and the etiology of YNS may be useful.

No standard therapy has been established for the treatment of pleural effusion associated with YNS. Although thoracentesis and pleurodesis have been performed (2,4,5,20,21), they are not curative and are known to have a number of possible complications. In particular, since there are patients who develop serious complications with pleurodesis (22), it is necessary to carefully consider the indications for this procedure. In the present case, it was decided that corticosteroids would be administered to the patient due to their poor physical condition and the possibility that pleurodesis would result in restrictive ventilatory impairment that would make discharge difficult. To the best of our knowledge, there is only one previous report of administration of corticosteroids to control bilateral pleural effusion in a patient with YNS, lymphatic congestion and activation of immune defense mechanisms (23). That patient had bucillamine-induced YNS (23). Since there was no improvement despite discontinuation of bucillamine administration, based on the histopathological findings showing a similarity to rheumatoid pleurisy, the patient was administered corticosteroid treatment, resulting in improvement in both pleurisy and lymphedema (23). The present patient was first treated with anti-tuberculosis drugs, but they were ineffective and were discontinued due to side effects. Thereafter, prednisolone was administered to the patient with caution, based on the evidence of bilateral lymphocyte-predominant exudative pleural effusion, pleural biopsy showing lymphocytic infiltration with poor atypia and high serum levels of sIL-2R. Taking these factors into consideration, it was concluded that the expected efficacy of steroid therapy well outweighed the risk of side effects. In the present patient, the bilateral pleural effusion decreased with corticosteroid therapy. It was thus hypothesized that steroid administration might have improved lymphatic congestion and suppressed lymphocyte activation.

There are several limitations to the present report. First, a single case study is not sufficient to establish the efficacy and safety of prednisolone as a treatment for the pleural pathology of YNS, since it is not representative of the entire population of patients with YNS and may not consider other factors that could affect the outcome. Second, it is possible that during

longer term follow-up, patients may develop adverse effects due to systemic steroid administration. For these reasons, further studies are needed to validate the efficacy of prednisolone as a treatment option for YNS.

It is clear that corticosteroids are not a treatment that should be selected lightly, considering the risk of exacerbation of infectious diseases caused by a number of pathogens due to the resultant immunosuppression. Therefore, if appropriate evaluation of the differential diagnosis is performed, and relief of lymphatic congestion and inhibition of activation of immune defense mechanisms are considered beneficial for the patient, steroids might be an option for the treatment of pleural fluid associated with YNS. The present study might provide useful information for physicians who encounter similar patients such us that described in the present case report.

Acknowledgements

Not applicable.

Funding

No funding was received.

Availability of data and materials

The data generated in the present study may be requested from the corresponding author.

Author's contributions

NH was responsible for treatment, scans and blood testing. MT, HM, KK, TY, YK, RS, KY, CT, HS and NH contributed to the planning, acquisition of data and drafting the manuscript. MT and HM confirm the authenticity of all the raw data. All authors read and approved the final manuscript.

Ethics approval and consent to participate

Not applicable.

Patient consent for publication

Written informed consent was obtained from the patient for publication of this case report and all accompanying images.

Competing interests

The authors declare that they have no competing interests.

References

- Samman PD and White WF: The 'Yellow Nail' Syndrome. Br J Dermatol 76: 153-157, 1964.
- Valdés L, Huggins JT, Gude F, Ferreiro L, Alvarez-Dobaño JM, Golpe A, Toubes ME, González-Barcala FJ, José ES and Sahn SA: Characteristics of patients with yellow nail syndrome and pleural effusion. Respirology 19: 985-992, 2014.
 Vignes S and Baran R: Yellow nail syndrome: A review. Orphanet
- Vignes S and Baran R: Yellow nail syndrome: A review. Orphanet J Rare Dis 12: 42, 2017.
- 4. Hillerdal G: Yellow nail syndrome: Treatment with octreotide. Clin Respir J 1: 120-121, 2007.

- 5. Glazer M, Berkman N, Lafair JS and Kramer MR: Successful talc slurry pleurodesis in patients with nonmalignant pleural effusion. Chest 117: 1404-1409, 2000.
- Symons JA, Wood NC, Di Giovine FS and Duff GW: Soluble IL-2 receptor in rheumatoid arthritis. Correlation with disease activity, IL-1 and IL-2 inhibition. J Immunol 141: 2612-2618, 1988.
- Takahashi S, Setoguchi Y, Nukiwa T and Kira S: Soluble interleukin-2 receptor in sera of patients with pulmonary tuberculosis. Chest 99: 310-314, 1991.
- 8. Dik WA and Heron M: Clinical significance of soluble interleukin-2 receptor measurement in immune-mediated diseases. Neth J Med 78: 220-231, 2020.
- 9. Watanabe E, Mochiduki Y, Nakahara Y, Kawamura T and Sasaki S: A case of yellow nail syndrome with bilateral pleural effusion. Nihon Kokyuki Gakkai Zasshi 48: 458-462, 2010 (In Japanese).
- 10. Hokari R and Tomioka A: The role of lymphatics in intestinal inflammation. Inflamm Regen 41: 25, 2021.
- Baran R and Thomas L: Combination of fluconazole and alpha-tocopherol in the treatment of yellow nail syndrome. J Drugs Dermatol 8: 276-278, 2009.
- 12. Suzuki M, Yoshizawa A, Sugiyama H, Ichimura Y, Morita A, Takasaki J, Naka G, Hirano S, Izumi S, Takeda Y, *et al*: A case of yellow nail syndrome with dramatically improved nail discoloration by oral clarithromycin. Case Rep Dermatol 3: 251-258, 2011.
- Lotfollahi L, Abedini A, Alavi Darazam I, Kiani A and Fadaii A: Yellow Nail Syndrome: Report of a case successfully treated with octreotide. Tanaffos 14: 67-71, 2015.
 Maldonado F, Tazelaar HD, Wang CW and Ryu JH: Yellow
- Maldonado F, Tazelaar HD, Wang CW and Ryu JH: Yellow nail syndrome: Analysis of 41 consecutive patients. Chest 134: 375-381, 2008.
- Gaber Y: Diseases of Lymphatics. In: Braun-Falco's Dermatology. Plewig G, French L, Ruzicka T, Kaufmann R, Hertl M (eds). Springer, Berlin, Heidelberg, 2020.
- Chrobák L: Clinical significance of soluble interleukin-2 receptor. Acta Medica (Hradec Kralove) 39: 3-6, 1996.

- Caruso C, Candore G, Cigna D, Colucci AT and Modica MA: Biological significance of soluble IL-2 receptor. Mediators Inflamm 2: 3-21, 1993.
- Ina Y, Takada K, Sato T, Yamamoto M, Noda M and Morishita M: Soluble interleukin 2 receptors in patients with sarcoidosis. Possible origin. Chest 102: 1128-1133, 1992.
- Rubin LA and Nelson DL: The soluble interleukin-2 receptor: Biology, function and clinical application. Ann Intern Med 113: 619-627, 1990.
- 20. Yamagishi T, Hatanaka N, Kamemura H, Nakazawa I, Hirano Y, Kodaka N, Miura A, Kitahara A, Sawata T, Hosaka K and Sanno K: Idiopathic yellow nail syndrome successfully treated with OK-432. Internal Med 46: 1127-1130, 2007.
- 21. Katsura H, Nakagawa K, Iwasaki T, Tamura M and Nakane S: Thoracoscopic assisted pleuro-peritoneal shunt placement procedure for patient having refractory pleural effusion: A case report of 'yellow-nail syndrome' Jpn J Chest Surg 21: 565-570, 2007 (in Japanese).
- 22. Mohs Z, DeVillers M, Ziegler S, Basson MD and Newman W: Management of malignant pleural effusions in U.S. Veterans: A retrospective review. Ann Thorac Cardiovasc Surg 28: 420-428, 2022.
- 23. Hase I, Kurasawa K, Takizawa H, Yamaguchi B, Sakuma H and Ishii Y: Hyperplasia of Lymphoid follicles and lymphangiectasia in the parietal pleura in bucillamine-induced yellow nail syndrome. Intern Med 57: 1887-1892, 2018.



Copyright © 2024 Taguchi et al. This work is licensed under a Creative Commons Attribution-NonCommercial-NoDerivatives 4.0 International (CC BY-NC-ND 4.0) License.