

CASE REPORT

Open Access

Testicular histological and immunohistochemical aspects in a post-pubertal patient with 5 alpha-reductase type 2 deficiency: case report and review of the literature in a perspective of evaluation of potential fertility of these patients

Lavinia Vija^{1,2,3,4}, Sophie Ferlicot⁵, Diana Paun³, Hélène Bry-Gauillard⁶, Gabriela Berdan⁷, Issam Abd-Alsamad⁸, Marc Lombès^{1,2,6} and Jacques Young^{1,2,6*}

Abstract

Background: Testicular morphology and immunohistochemical studies have never been reported in genetically documented adult patients with 5 alpha-reductase type 2 deficiency (5α-R2 deficiency).

Case presentation: We describe the testicular histopathology of a 17-year-old XY subject with 5α-R2 deficiency caused by the recurrent homozygous Gly115Asp loss of function mutation of the *SRD5A2* gene. We also performed an immunohistochemical analysis in order to further study the relationship between seminiferous tubules structure, Sertoli cell differentiation and androgenic signaling impairment in this case. We thus evaluated the testicular expression of the anti-Müllerian hormone (AMH), androgen receptor (AR) and 3β-hydroxysteroid dehydrogenase (3βHSD). Histological analysis revealed a heterogeneous aspect with a majority (92%) of seminiferous tubules (ST) presenting a mature aspect but containing only Sertoli cells and devoid of germ cells and spermatogenesis. Focal areas of immature ST (8%) were also found. Testicular AR and 3βHSD expression were detected in adult male control, 5α-R2 deficiency and CAIS subjects. However, AMH expression was heterogeneous (detectable only in few AR negative prepubertal ST, but otherwise repressed) in the 5α-R2 deficiency, conversely to normal adult testis in which AMH was uniformly repressed and to an adult CAIS testis in which AMH was uniformly and strongly expressed.

Conclusion: Intratesticular testosterone can repress AMH by itself, independently of its metabolism into dihydrotestosterone. We also compare our results to the few post pubertal cases of 5α-R2 deficiency with available histological testicular description, reported in the literature. We will discuss these histological findings, in the more general context of evaluating the fertility potential of these patients if they were raised as males and were azoospermic.

Keywords: 5α-reductase type 2 deficiency, Testicular histology, Sertoli cell, Anti-Müllerian hormone, Androgen receptor

* Correspondence: jacques.young@bct.aphp.fr

¹Faculté de Médecine Paris-Sud, Univ Paris-Sud, UMR-S693, Le Kremlin-Bicêtre F-94276, France

²Inserm, U693, Le Kremlin-Bicêtre F-94276, France

Full list of author information is available at the end of the article

Background

The 46, XY disorders of sex development (DSD) are presently classified in three main categories [1]: disorders of gonad development such as gonadal dysgenesis, disorders of androgen biosynthesis and metabolism and disorders related to androgen sensitivity (the androgen insensitivity syndrome, AIS). Within the second category, genetic causes have been identified, such as loss of function mutations of the LH receptor gene (*LHCGR*), 17 β hydroxysteroid dehydrogenase deficiency type 3, related to mutations of the *HSD17B3* gene and loss of function mutations of the *SRD5A2* gene, responsible for 5 α -reductase type 2 deficiency which is one of the three 5 α -reductase isoforms expressed in humans [2]. In the third category, androgen receptor (*AR*) mutations have been identified in patients with mild, partial or complete androgen insensitivity syndromes (AIS) [1].

AIS have variable phenotypic presentations, mainly related to the severity of the deleterious effects of AR mutations. Indeed, subjects with complete androgen insensitivity (CAIS) present as girls and women with feminine aspect of external genitalia but with absent pubic hair, blind ending vagina and uterine agenesis. In partial androgen insensitivity syndrome (PAIS) phenotypes, there are varying degrees of masculinization, ranging from perineoscrotal hypospadias to minor forms of male infertility, more or less associated with gynecomastia, undervirilization, hypotrophic gonads and micropenis [1].

5 α -R2 deficiency phenotype is also variable, ranging from a complete female phenotype at birth to a more or less complete virilization of genitalia [3]. In girls with 5 α -R2 deficiency, spontaneous virilization occurring at the onset of puberty usually reveals the condition [3].

In both pubertal and adult subjects with CAIS and 5 α -R2 deficiency, very few studies of testicular histology showed severely altered spermatogenesis [4,5]. The severe spermatogenesis impairment in CAIS and 5 α -R2 deficiency could be related in part to the bilateral cryptorchidism [6] found in both conditions, but also by either altered levels of testicular testosterone action or the lack of metabolic activation to a more active androgen due to mutated 5 α -reductase type 2.

An interesting cellular marker of Sertoli cells, used for the evaluation of the androgen signaling within seminiferous tubules is the anti-Müllerian hormone (AMH). AMH expression is usually recognized as a marker of differentiation of Sertoli cells and considered to be negatively regulated by androgens at puberty and adulthood [7,8].

The first objective of this work was to evaluate the contribution of testicular testosterone versus its 5 α -reduced metabolite, dihydrotestosterone (DHT), on AMH repression after puberty and its relation with spermatogenesis. We, therefore, compared the testicular morphology, as well as the AR and AMH expression in a postpubertal

case of genetically demonstrated 5 α -R2 deficiency with that of a postpubertal case of CAIS. We also compared our findings to published data describing the histological testicular features of post pubertal individuals considered to be 5 α -R2 deficient, but in which the diagnosis was not genetically confirmed. Finally, we discuss the testicular histological findings in the more general context of the fertility potential of these patients in adult life, if they were assigned to a male gender.

Case presentation

The testicular samples of the 5 α -R2 deficiency patient were obtained immediately after the bilateral gonadectomy performed when she was 17-years-old. The patient was a post-pubertal XY female with primary amenorrhea, failure of pubertal breast development and virilization, clitoromegaly and bilateral cryptorchidism, with testes located in the inguinal canals. This phenotype was related to a recurrent [3], homozygous, missense deleterious mutation in the exon 2 of the *SRD5A2* gene (c.344G > A; Gly115Asp). The residual 5 α -reductase type 2 activity in cells transfected with this mutant was of less than 0.2% [9]. The detailed clinical and hormonal characteristics of this patient (testosterone-T: 7.2 ng/mL (normal range in post-pubertal males: 3.5-8.5), DHT: 0.16 ng/mL (0.25-1.1), FSH: 14.5 IU/L (2.7-7.4), LH: 4.2 IU/L (2.6-6.5), AMH: 65 pmol/L (15-89) as well as the results of the pelvic magnetic resonance imaging (MRI) have been previously described [10].

We comparatively analyzed the testicular histological aspect of this case with those of a CAIS and in a man with obstructive azoospermia but normal testicular spermatogenesis (see below). The CAIS patient was an 18-year-old, XY female, with primary amenorrhea (FSH: 3 IU/L, LH: 18 IU/L) and absent axillary and pubic hair and high testosterone (19 ng/mL) and AMH (170 pmol/L) levels. On clinical and ultrasound examinations were observed a blind ending vagina, absent uterus and bilateral cryptorchidism (the left gonad was situated in the pelvis while the right one was located in the inguinal canal). In this patient, the diagnosis of CAIS was confirmed by the identification of a missense mutation in the exon 5 of the *AR* gene. This recurrent, loss of function mutation (c.2194G > A, p.Asp732Asn or D732N upon a previous classification), has already been reported in several CAIS patients [11] and its deleterious character has been previously demonstrated, as functional analysis revealed that this mutant had lost 95% of the wild-type transcriptional activity [11].

The testicular sample, used as a normal control, was obtained from a 29-year-old patient, with normal testosterone and gonadotropin levels (T: 6.8 ng/mL, FSH: 4.5 IU/L, LH: 4.2 IU/L, AMH: 33 pmol/L) undergoing testicular biopsy for obstructive azoospermia. Indeed, for ethical

reasons, it was not possible to perform testicular biopsies in healthy men. However, as already reported, more than 86% of patients with obstructive azoospermia present normal spermatogenesis on testicular biopsies [12]. For this patient, the histological analysis of the testicular biopsy showed, as expected, normal structures and ongoing spermatogenesis within seminiferous tubules.

Histology and immunohistochemistry

All subjects gave their informed written consent to allow the study of testicular samples. This study was approved by the corresponding local ethics committees and was in accordance with the French Bioethics law No.2004-800. All paraffin samples from the three patients were studied by the pathologist (SF), without knowledge of the underlying conditions. For each sample, testicular morphology was assessed on haematoxylin-eosin staining, followed by immunohistochemical analysis for the expression and localization of AR, AMH and β -hydroxysteroid dehydrogenase (β HSD). The immunohistochemistry techniques used were previously reported in detail [13-15]. Immunonegative controls were performed substituting primary antibodies with corresponding preimmune immunoglobulins from the same species. These sections were all immune-negative.

Macroscopic aspects

The adult testicular samples used as a control, were harvested from testes with intrascrotal localization, presenting normal volume (18 cm³) and morphology. Macroscopically, both testes of the patient with 5α -R2 deficiency exhibited a similar hypotrophic aspect. Thus, the left testis had a 6 cm³ volume and weighted 7 g while the right testis volume was 7 cm³ and weighted 7 g. The testicular samples of the patient with CAIS obtained after bilateral gonadectomy, exhibited similar size (11 and 9 cm³) and macroscopic aspect than the 5α -R2 deficiency patient's testis.

Histological aspects

Haematoxylin-eosin stained paraffin sections from the adult testicular biopsy showed large seminiferous tubules, outlined by spindle-shaped peritubular myoid cells. All seminiferous tubules contained mature Sertoli cells lining the basal membrane and ongoing spermatogenesis (Figure 1A).

In the 5α -R2 deficiency patient's testis, haematoxylin-eosin staining revealed heterogeneous seminiferous tubules, surrounded by few peritubular myoid cells and a thickened basement membrane (Figure 1B). The majority of these seminiferous tubules displayed central lumina and normal diameters for the age. They contained two types of Sertoli cells: either mature Sertoli cells, with limited borders and visible nucleoli, or involuting Sertoli

cells, with lobulated shapes, irregular borders and inconspicuous nucleoli (Figure 1B). Besides these mature tubules, there was a focal area of seminiferous tubules, representing 8% of the seminiferous tubules, with small tubular diameters and lack of central lumina consistent with an immature, prepubertal pattern (Figure 1B, thick black arrow). These immature seminiferous tubules were characterized by a pseudostratified distribution of Sertoli cells; this aspect was similar to the testicular histology described by Regadera et al. [16] in patients with secretory azoospermia caused by hypogonadotropic hypogonadism. Some prepubertal seminiferous tubules also contained few spermatogonia. In order to specify the nature of Sertoli cells histological aspects in this 5α -R2 deficiency patient, we performed a selected magnification (Figure 2). We thus observed some seminiferous tubules, with flattened aspect, where Sertoli cells exhibited an oncocyctic cytoplasm (Figure 1B, white arrow and Figure 2, black arrow). The interstitial space in this sample contained large areas of Leydig cells presenting an intense eosinophilic and granular cytoplasm and single round nuclei, consistent with Leydig cell hyperplasia (Figure 1B, thin black arrow).

In the CAIS patient, the testicular sample stained with haematoxylin-eosin showed dispersed seminiferous tubules with a homogeneous immature aspect characterized by small tubular diameters and lack of central lumina. All seminiferous tubules were surrounded by a thickened basal membrane (Figure 1C, thick black arrow) and by peritubular myoid cells. The majority of seminiferous tubules in this testicular sample contained exclusively Sertoli cells with a pseudostratified distribution, consistent with immature seminiferous tubules [16]. Spermatogenesis was absent in all seminiferous tubules in this CAIS subject; spermatogonia were present only in few tubules (data not shown). Likewise the testicular sample of the 5α -R2 deficiency patient, we observed few seminiferous tubules containing several Sertoli cells with an oncocyctic aspect (Figure 1C, white arrow). Finally, the interstitial space in the CAIS testis contained focal areas of important Leydig cell hyperplasia (Figure 1C, thin black arrow).

Immuno-histochemical studies

To clarify the relationship between abnormal Sertoli cell differentiation, androgen signaling and spermatogenesis defect, we studied the expression of two Sertoli cell markers, AR and AMH in testicular sections in both 5α -R2 deficiency and CAIS patients compared to the control sample (Figure 1, panels D to I).

The AR protein was expressed in Sertoli, Leydig and peritubular myoid cells in the control adult testis sample (Figure 1D) in accordance to previous data reported by us and others [7,8,15]. Similarly, AR was expressed in Sertoli, Leydig and peritubular myoid cells in both 5α -R2 deficiency (92% of tubules) and CAIS (100% of

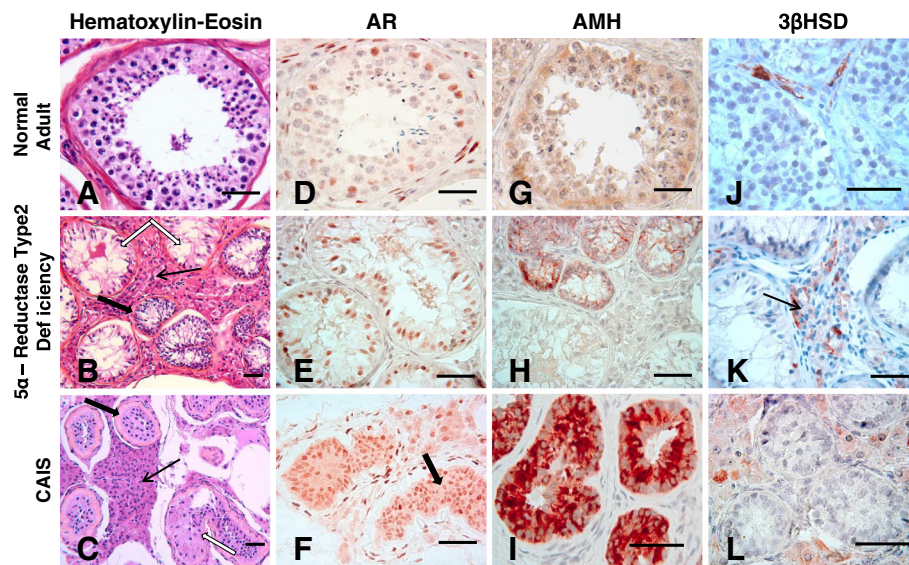

Figure 1 Histological characteristics and immunohistochemical detection for AR, AMH and 3βHSD expression, in testicular paraffin-embedded sections obtained from a 29 year old human adult with normal testicular structures (Figure 1: panels A, D, G, J), a 17 year-old teenager with 5 α-R2 deficiency (Figure 1: panels B, E, H, K) and a 18 year-old CAIS teenager (Figure 1: panels C, F, I, L). Panels A, B, C- histology of testicular samples on haematoxylin-eosin staining. Panel A shows complete spermatogenesis in a seminiferous tubule section of the normal adult testis; Panel B shows heterogeneous seminiferous tubules (ST), in the 5 α-R2 deficiency, such as tubules presenting large diameters and lumina (white arrows) and other tubules with small diameter lacking lumina (thick black arrow); Panel C, shows, in a CAIS patient, used for comparison, a homogeneous pattern, with small diameter, immature STs. In this CAIS patient, STs are delineated by a thickened basal membrane (thick black arrow). In one ST, Sertoli cells with an oncocyctic transformation of the cytoplasm are indicated (white arrow). The interstitial compartment contains an area of Leydig cell hyperplasia (thin black arrow). Panels D, E, F- show AR immune detection in testicular sections obtained from the three subjects. AR is immunodetected in Sertoli cells, Leydig cells and peritubular myoid cells. Panel F evidentiates positive AR immunostaining in ST of the CAIS patient's testicular sample. Panels G, H, I- show AMH immune detection in STs of the testicular sections obtained from the three subjects. Panels J, K, L- show 3βHSD immune detection in Leydig cells of the testicular sections obtained from the three subjects. Scale bars -50 μm.

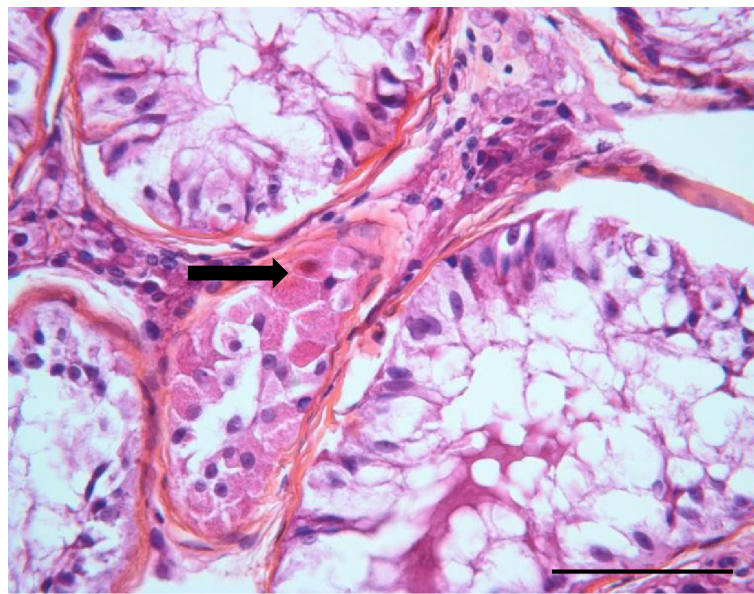

Figure 2 Testicular section magnification, on hematoxylin-eosin staining, of the 17 year-old teenager with 5 α-R2 deficiency. Seminiferous tubules with large diameter and containing only Sertoli cells, surround a flattened section of a tubule, containing Sertoli cells with oncocyctic transformation of the cytoplasm (thick black arrow). Scale bar-50 μm.

tubules) testes (Figure 1, panels E, F). However, in the 5 α -R2 deficiency patient's testis, the AR immuno-expression was absent in a minority (8%) of seminiferous tubules, with a prepubertal aspect.

As previously reported [7,13,17,18], AMH was barely detected in the normal adult seminiferous tubules with ongoing spermatogenesis (Figure 1G). In the 5 α -R2 deficiency patient's testis, AMH expression was heterogeneous, with no detectable immunostaining in 92% of tubules with larger lumina and AR expression. However, AMH was clearly expressed in focal areas (8% of tubules) corresponding to immature tubules with no AR expression (Figure 1H).

Contrasting with the morphological aspect of the 5 α -R2 deficiency patient's testis, all seminiferous tubules studied in the CAIS patient intensively expressed AMH (Figure 1I). This AMH expression pattern was similar to those previously described in CAIS patients by many groups [7,18].

Finally, in order to specify the Leydig cell steroidogenic status, we also evaluated the 3 β -hydroxysteroid dehydrogenase (3 β HSD) expression by immunostaining (Figure 1, panels J-L). Positive immunolabeling within interstitial Leydig cells was observed not only in the normal adult testicular sample (Figure 1 panel J), but also in the 5 α -R2 deficiency case (Figure 1 panel K) as well as in the CAIS sample (Figure 1 panel L).

Conclusions

Herein, we report the histological and immunohistochemical testicular analysis of a postpubertal patient with 5 α -R2 deficiency; the diagnosis was considered in front of the clinical presentation, associated with a high T/DHT ratio, and confirmed by the genetic analysis, which revealed a homozygous missense mutation in the *SRD5A2* gene (c.344G > A; Gly115Asp). The deleterious character of this recurrent mutation was clearly demonstrated by Wigley et al. [9] who showed a 99% loss of the enzymatic activity of the mutated protein. To our knowledge, we present the first testicular histological description in a postpubertal patient, with a genetic confirmation of the 5 α -R2 deficiency. Indeed, the eight previous publications (Table 1) describing with more or less details the testicular histology in postpubertal patients, putatively affected by this pathology, are relatively old and lack any information related to patients *SRD5A2* gene analysis [5,19-25].

Overall, histological features in those postpubertal patients with 5 α -R2 deficiency seem to be rather heterogeneous, varying from complete lack of spermatogenesis to apparently normal spermatogenesis (Table 1).

The histological analysis of the testicular samples obtained from our patient revealed a heterogeneous aspect with a wide majority of seminiferous tubules presenting

a mature aspect but a severely altered spermatogenesis, and containing only Sertoli cells. In a minority of seminiferous tubules of prepubertal appearance, where Sertoli cells exhibited a pseudostratified distribution, few germ cells were identified. Overall, the histological aspect of our patient's testicular samples was similar to that described by Steger et al. [5], in three postpubertal patients (Table 1, patients 2, 9 and 10), presenting with clinical features resembling a 5 α -R2 deficiency. The combined histological study of our case, and the analysis of the available literature (Table 1) also showed a strong percentage of impaired spermatogenesis (7/8, 87%) in cryptorchid 5 alpha-reductase type 2 deficiency patients [5,21,22]. These findings suggest that cryptorchidism by itself could be deleterious for spermatogenesis. Similarly, we compared serum dihydrotestosterone (DHT) levels in subjects with histologically normal spermatogenesis with those measured in patients presenting with impaired spermatogenesis (Table 1). Within the first group of patients (n = 4), mean DHT levels were of 0.26 \pm 0.05 ng/mL whereas in the second group mean DHT levels were 0.12 \pm 0.07 ng/mL. We therefore noticed a trend toward reduction in serum DHT levels in patients with impaired spermatogenesis suggesting that a more severe impairment in 5 alpha-reductase type 2 activity could also contribute to the spermatogenesis alteration.

Histological analysis of the testicular samples of the 5 α -R2 deficiency patient reported here also revealed an oncocyctic transformation of Sertoli cell cytoplasm in very few seminiferous tubules. This minority peculiar histological feature is similar to that described in several infertile subjects [26]. The pathophysiological significance of this feature is still unknown, but it remains to be determined whether this oncocyctic transformation may be associated to testis tumor development. Important areas of Leydig cell hyperplasia were also observed in our case; such morphological observation has been previously found in 5 α -R2 deficient testis [22,24,25].

Similarly, Leydig cell hyperplasia has been already reported in CAIS postpubertal patients [4], or in men with Klinefelter syndrome [27]. In all these different pathological conditions, Leydig cell hyperplasia could be related to chronic Leydig cell stimulation induced by the long-lasting LH excessive secretion [14,24,27,28]. The risk of progression of these lesions to a Leydig cell tumor is unknown in 5 α -R2 deficiency but deserves to be monitored if the testes are preserved.

The immunohistochemical analysis also revealed that in our patient, the androgen receptor (AR) was expressed in all three testicular compartments (Sertoli cells, Leydig cells and peritubular myoid cells), suggesting the possibility of a global cellular response to the intratesticular testosterone in this case of 5 α -R2 deficiency. Most notably, AR was expressed in 92% of the seminiferous tubules,

Table 1 Phenotypical and histological characteristics in postpubertal patients with 5 α -reductase type 2 deficiency

Patient number	Age (years)	Caryotype	Clinical presentation	TV (ml)/TW (g)*	FSH (IU/L)/(xULN)**	T (ng/ml)	T/DHT ratio***	SRD5A2 sequencing	Histology	Reference (publication year)
1	14	46,XY	Female PA; cryptorchidism	7/NA	20.0/(2.0)	3.6	36	NA	SGA	[22] (1986)
2	16	46,XY	Female PA; PPH; clitoromegaly cryptorchidism [§]	NA	38.3/(5.0)	NA	NA	NA	PST (1%) SCA (14%) SGA (25%) SCO (60%)	[5] (1999)
3	16	46,XY	Female PA; PPH; 4 cm phallus cryptorchidism [§]	3/ 15.5	1.0/(0.5)	5.8	29	NA	SCA SGA SCO	[22] (1986)
4	16	46,XY	Female PA; PPH; 3 cm phallus cryptorchidism	11/ 22	4.5/NA	11.4	34.5	NA	Normal	[22] (1986)
5	16	46,XY	Female PA; cryptorchidism	NA	8.7/(1.0)	9.0	225	NA	SGA	[22] (1986)
6	17	46,XY	Female PA; PPH; 3 cm phallus	3/NA	20/(1.0)	7.2	NA	NA	SCO	[24] (1980)
7	18	46,XY	Female PA; PPH; 3 cm phallus	3/NA	56/(3.1)	6.8	NA	NA	SCO	[24] (1980)
8	18	46,XY	Female PA; PPH; 1.5 cm phallus	15/NA	5.5/(1.1)	10	39	NA	Normal	[19] (1980)
9	18	46,XY	Female PA; PPH; clitoromegaly cryptorchidism [§]	NA	9.0/(1.3)	NA	NA	NA	PST (10%) SCO (90%)	[5] (1999)
10	18	46,XY	Female PA; PPH; clitoromegaly	NA	13.0/(2.0)	NA	NA	NA	PST (4%) SCO (96%)	[5] (1999)
11	25	46,XY	Female PA; PPH; 3 cm phallus	NA	NA	11	42	NA	Normal	[23] (1979)
12	35	46,XY	Female PA	8/NA	32.0/(3.2)	6.7	33.5	NA	Normal SCO	[22] (1986)
13	45	46,XY	NA	NA	NA	NA	NA	NA	Normal	[25] (1977)
14	65	46,XY	Male perineal hypospadias; 6 cm phallus cryptorchidism	NA	40/(4.0)	5.9	38	NA	SCO (100%)	[21] (1980)
15	NA	46,XY	NA	NA	NA	NA	NA	NA	Normal	[20] (1982)
Our case	17	46,XY	Female PA; PPH; clitoromegaly cryptorchidism	9/ 8	14.5/(2.0)	7.2	45	Gly115Asp	PST (8%) SCO (92%)	present paper

*TV /TW: mean testicular volume in milliliters/ mean testicular weight in grams; ** (xULN): ratio between the measured value and the upper limit of normal for the corresponding FSH assay; ***T/DHT ratio: testosterone/ dihydrotestosterone ratio; the ratio cutoff for the diagnosis of 5 α -reductase type 2 deficiency was set at 10 [3].

PA: primary amenorrhoea; PPH: pseudovaginal perineoscrotal hypospadias; [§]For these individuals cryptorchidism was not specified in the references, but it was suspected, given the female phenotype; NA: not available.

SGA: spermatogenic arrest at the level of spermatogonia; PST: prepubertal seminiferous tubules; SCA: spermatogenic arrest at the level of spermatocytes; SCO: Sertoli cell only; Normal: normal spermatogenesis.

namely in those with a mature aspect. However, AR expression was below detectable levels in 8% of the seminiferous tubules, specifically those with an immature aspect. Along this line, it is worth noting that AMH immunodetection was rather heterogeneous, as previously reported in a case of 5 α -R2 deficiency with "Sertoli cell only" histology [5]. We showed that AMH was repressed in the majority of the seminiferous tubules, whereas AMH was only detectable in immature tubules lacking AR expression. These results suggest that intratesticular testosterone seems sufficient to repress AMH, when AR is expressed, in spite of the 5 α -R2 deficiency, and thus irrespective of the conversion of testosterone into dihydrotestosterone. The absence of AMH repression in few seminiferous tubules, in which AR was lacking, is in accordance with previous data published [7,8], supporting the need of AR expression in Sertoli cells for AMH repression. Interestingly, in our patient, AMH was repressed in Sertoli cells harboring mature morphology, even in the absence of germ cells. This suggests that testosterone could exert direct inhibitory effects on AMH expression, independently from spermatogenesis initiation [29]. Alternatively, the absence of spermatogonia in most seminiferous tubules of our patient might have led to functional alterations in Sertoli cells, disrupting their ability to synthesize AMH.

In our patient with 5 alpha-Reductase type 2 Deficiency, serum AMH level was within normal range for postpubertal male as reported in few cases with this condition [30]. This contrasts with the very high serum AMH levels we observed in our CAIS patient, which were in line with the increase in AMH levels reported in adult CAIS patients [31]. This difference in serum AMH levels in 5 alpha-Reductase type 2 Deficiency versus CAIS reinforces the hypothesis that testosterone conversion into dihydrotestosterone seems not essential for AMH repression.

Identification of various spermatogenesis stages in patients with 5 α -R2 deficiency is of importance in the context of sex assignment and fertility preservation. Indeed, due to recent progress in the assisted reproduction techniques, successful results with testicular sperm extraction (TESE) and intracytoplasmic sperm injection (ICSI) are now reported in azoospermic patients, either with androgen insensitivity [14] or with Klinefelter syndrome [27]. Concerning 5 α -R2 deficient patients, normal spermatogenesis with spontaneous fertility is extremely rare (two published cases) [32]. On the same way, spermatozoa detection in the seminal fluid is also a very rare event, found in only nine 5 α -R2 deficient cases [33-35], allowing either intrauterine insemination of the partner in one case [33], or an in vitro fertilization by ICSI, as recently reported for two patients [34,35]. Except these uncommon cases, fertility remains an important issue for 5 α -R2 deficient patients, notably those harboring a severe enzymatic

defect that precludes spontaneous parenthood and sperm recovery in the ejaculate (i.e. azoospermic patients). In these latter cases, of unknown prevalence, the only fertility therapeutic possibility could be the testicular sperm extraction (TESE). This therapeutic option seems reasonable since as indicated above, TESE has been used as a successful therapeutic strategy in a number of patients with non obstructive azoospermia of various origins, including those with cryptorchidism [36]. In this context, a detailed testicular histological analysis is crucial since this is currently the only reliable method to know if there is spermatozoa in the testis and if spermatozoon are present, to carry out a cryopreservation for ICSI. Finally, a direct relationship between the *SRD5A2* gene mutation severity and the presence of spermatozoa still remains an unsolved question, opening further studies with regards to the prognostic and risk stratification in relation with the severity of the enzymatic defect.

Consent

Written informed consent was obtained from the patient with 5 α -R2 deficiency, as well as from both the CAIS patient and the individual with obstructive azoospermia, for genetic and histological analyses and for publication of this case report and the accompanying images. Copies of written consents are available upon request for review by the Journal Editor.

Abbreviations

5 α -R2 deficiency: 5 α -reductase type 2 deficiency; AIS: Androgen insensitivity syndromes; AMH: Anti-Müllerian hormone; AR: Androgen receptor; 3 β HSD: 3 β -hydroxysteroid dehydrogenase; TESE: Testicular sperm extraction; ICSI: Intracytoplasmic sperm injection.

Competing interest

The authors declare that they have no competing interests.

Authors' contributions

LV, ML and JY led the conception and design, acquisition of data, review of literature, and drafted the manuscript. HBG and DP critically reviewed the manuscript. SF, IAA and GB provided the paraffin embedded samples and advised on the pathology pictures. All authors read and approved the manuscript.

Author's information

LV is PhD student at INSERM-Paris Sud Research Unit U693 and assistant at Department of Biophysics and Nuclear Medicine at Bicêtre Hospital, France. ML is head of the INSERM-Paris Sud Research Unit U693, France. JY is Professor of Endocrinology at Université Paris-Sud and Medical practitioner at the Department of Reproductive Endocrinology, Bicêtre Hospital, France.

Acknowledgments

This work was supported by fundings from INSERM and Université Paris Sud. LV was supported by student fellowships from the French Government, Université Paris Sud as well as the Alfred Jost fellowship Merck-Serono Pharma, France. We are indebted to Geri Meduri for her excellent support and technical assistance, regarding the 3 β HSD immunostaining, and to Dr. Liviu Niculescu for having kindly provided us with paraffin-embedded testicular samples of the CAIS patient.

Author details

¹Faculté de Médecine Paris-Sud, Univ Paris-Sud, UMR-S693, Le Kremlin-Bicêtre F-94276, France. ²Inserm, U693, Le Kremlin-Bicêtre F-94276, France. ³Carol

Davila" University of Medicine and Pharmacy, Bucharest, Romania. ⁴Service de Biophysique et Médecine Nucléaire, Assistance Publique-Hôpitaux de Paris, Hôpital de Bicêtre, Le Kremlin-Bicêtre F-94275, France. ⁵Univ Paris-Sud, Assistance Publique-Hôpitaux de Paris, Service d'Anatomo-Pathologie, Hôpital Bicêtre, Le Kremlin-Bicêtre F-94276, France. ⁶Service d'Endocrinologie et maladies de la Reproduction, Assistance Publique-Hôpitaux de Paris, Hôpital de Bicêtre, 78, rue du Général Leclerc, Le Kremlin-Bicêtre F-94275, France. ⁷Department of Pathology, "Burghel" Hospital, Bucharest, Romania. ⁸Service d'Anatomo-Pathologie, Centre Hospitalier Intercommunal de Creteil, Creteil F-94276, France.

Received: 8 January 2014 Accepted: 6 May 2014

Published: 23 May 2014

References

- Hughes IA, Davies JD, Bunch TJ, Pasternski V, Mastroyannopoulou K, MacDougall J: **Androgen insensitivity syndrome.** *Lancet* 2012, **380**:1419–1428.
- Cantagrel V, Lefeber DJ, Ng BG, Guan Z, Silhavy JL, Bielas SL, Lehle L, Hombauer H, Adamowicz M, Swiezewska E, De Brouwer AP, Blümel P, Sykut-Cegielska J, Houliston S, Swistun D, Ali BR, Dobyns WB, Babovic-Vuksanovic D, van Bokhoven H, Wevers RA, Raetz CR, Freeze HH, Morava E, Al-Gazali L, Gleeson JG: **SRD5A3 is required for converting polyprenol to dolichol and is mutated in a congenital glycosylation disorder.** *Cell* 2010, **142**:203–217.
- Maimoun L, Philibert P, Cammas B, Audran F, Bouchard P, Fenichel P, Cartigny M, Pienkowski C, Polak M, Skordis N, Mazen I, Ocal G, Berberoglu M, Reynaud R, Baumann C, Cabrol S, Simon D, Kayemba-Kay's K, De Kerdanet M, Kurtz F, Leheup B, Heinrichs C, Tenoutasse S, Van Vliet G, Grüters A, Eunice M, Ammini AC, Hafez M, Hochberg Z, Einaudi S, et al: **Phenotypical, biological, and molecular heterogeneity of 5alpha-reductase deficiency: an extensive international experience of 55 patients.** *J Clin Endocrinol Metab* 2011, **96**:296–307.
- Hannema SE, Scott IS, Rajpert-De Meyts E, Skakkebaek NE, Coleman N, Hughes IA: **Testicular development in the complete androgen insensitivity syndrome.** *J Pathol* 2006, **208**:518–527.
- Steger K, Rey R, Louis F, Kliesch S, Behre HM, Nieschlag E, Hoepffner W, Bailey D, Marks A, Bergmann M: **Reversion of the differentiated phenotype and maturation block in Sertoli cells in pathological human testis.** *Hum Reprod* 1999, **14**:136–143.
- van Brakel J, Kranse R, de Muinck Keizer-Schrama SM, Hendriks AE, de Jong FH, Bangma CH, Hazebroek FW, Dohle GR: **Fertility potential in men with a history of congenital undescended testes: a long-term follow-up study.** *Andrology* 2013, **1**:100–108.
- Boukari K, Meduri G, Brailly-Tabard S, Guibourdenche J, Ciampi ML, Massin N, Martinerie L, Picard JY, Rey R, Lombes M, Young J: **Lack of androgen receptor expression in Sertoli cells accounts for the absence of anti-Müllerian hormone repression during early human testis development.** *J Clin Endocrinol Metab* 2009, **94**:1818–1825.
- Chemes HE, Rey RA, Nistal M, Regadera J, Musse M, Gonzalez-Peramato P, Serrano A: **Physiological androgen insensitivity of the fetal, neonatal, and early infantile testis is explained by the ontogeny of the androgen receptor expression in Sertoli cells.** *J Clin Endocrinol Metab* 2008, **93**:4408–4412.
- Wigley WC, Prihoda JS, Mowszowicz I, Mendonca BB, New MI, Wilson JD, Russell DW: **Natural mutagenesis study of the human steroid 5 alpha-reductase 2 isozyme.** *Biochemistry* 1994, **33**:1265–1270.
- Sarfati J, Trabado S, Rocher L, Mallet D, Betari-Tabet B, Morel Y, Young J: **Pelvic MRI in a 17-year-old XY girl with 5-alpha reductase deficiency and a homozygous Gly115Asp mutation in SRD5A2.** *Ann Endocrinol (Paris)* 2011, **72**:310–313.
- Hannema SE, Scott IS, Hodapp J, Martin H, Coleman N, Schwabe JW, Hughes IA: **Residual activity of mutant androgen receptors explains wolffian duct development in the complete androgen insensitivity syndrome.** *J Clin Endocrinol Metab* 2004, **89**:5815–5822.
- Pühse G, Hense J, Bergmann M, Kliesch S: **Bilateral histological evaluation of exocrine testicular function in men with obstructive azoospermia: condition of spermatogenesis and andrological implications?** *Hum Reprod* 2011, **26**:2606–2612.
- Boukari K, Ciampi ML, Guiochon-Mantel A, Young J, Lombes M, Meduri G: **Human fetal testis: source of estrogen and target of estrogen action.** *Hum Reprod* 2007, **22**:1885–1892.
- Massin N, Bry H, Vija L, Maione L, Constancis E, Haddad B, Morel Y, Claessens F, Young J: **Healthy birth after testicular extraction of sperm and ICSI from an azoospermic man with mild androgen insensitivity syndrome caused by an androgen receptor partial loss-of-function mutation.** *Clin Endocrinol* 2012, **77**:593–598.
- Vija L, Meduri G, Comperat E, Vasiliu V, Izard V, Ferlicot S, Boukari K, Camparo P, Viengchareun S, Constancis E, Dumitrache C, Lombès M, Young J: **Expression and characterization of androgen receptor coregulators, SRC-2 and HBO1, during human testis ontogenesis and in androgen signaling deficient patients.** *Mol Cell Endocrinol* 2013, **375**:140–148.
- Regadera J, Martinez-Garcia F, Paniagua R, Nistal M: **Androgen insensitivity syndrome: an immunohistochemical, ultrastructural, and morphometric study.** *Arch Pathol Lab Med* 1999, **123**:225–234.
- Maymon BB, Yogev L, Paz G, Kleiman SE, Schreiber L, Botchan A, Hauser R, Yavetz H: **Sertoli cell maturation in men with azoospermia of different etiologies.** *Fertil Steril* 2002, **77**:904–909.
- Rajpert-De Meyts E, Jorgensen N, Graem N, Muller J, Cate RL, Skakkebaek NE: **Expression of anti-Müllerian hormone during normal and pathological gonadal development: association with differentiation of Sertoli and granulosa cells.** *J Clin Endocrinol Metab* 1999, **84**:3836–3844.
- Cantu JM, Corona-Rivera E, Diaz M, Medina C, Esquinca E, Cortes-Gallegos V, Vaca G, Hernandez A: **Post-pubertal female psychosexual orientation in incomplete male pseudohermaphroditism type 2 (5 alpha-reductase deficiency).** *Acta Endocrinol* 1980, **94**:273–279.
- Imperato-McGinley J, Peterson RE, Gautier T, Cooper G, Danner R, Arthur A, Morris PL, Sweeney WJ, Shackleton C: **Hormonal evaluation of a large kindred with complete androgen insensitivity: evidence for secondary 5 alpha-reductase deficiency.** *J Clin Endocrinol Metab* 1982, **54**:931–941.
- Imperato-McGinley J, Peterson RE, Leshin M, Griffin JE, Cooper G, Draghi S, Berenyi M, Wilson JD: **Steroid 5 alpha-reductase deficiency in a 65-year-old male pseudohermaphrodite: the natural history, ultrastructure of the testes, and evidence for inherited enzyme heterogeneity.** *J Clin Endocrinol Metab* 1980, **50**:15–22.
- Johnson L, George FW, Neaves WB, Rosenthal IM, Christensen RA, Decristoforo A, Schweikert HU, Sauer MV, Leshin M, Griffin JE, Wilson JD: **Characterization of the testicular abnormality in 5 alpha-reductase deficiency.** *J Clin Endocrinol Metab* 1986, **63**:1091–1099.
- Kuttann F, Mowszowicz I, Wright F, Baudot N, Jaffiol C, Robin M, Mauvais-Jarvis P: **Male pseudohermaphroditism: a comparative study of one patient with 5 alpha-reductase deficiency and three patients with the complete form of testicular feminization.** *J Clin Endocrinol Metab* 1979, **49**:861–865.
- Okon E, Livni N, Rosler A, Yorkoni S, Segal S, Kohn G, Schenker JG: **Male pseudohermaphroditism due to 5 alpha-reductase deficiency. Ultrastructure of the gonads.** *Arch Pathol Lab Med* 1980, **104**:363–367.
- Peterson RE, Imperato-McGinley J, Gautier T, Sturla E: **Male pseudohermaphroditism due to steroid 5-alpha-reductase deficiency.** *Am J Med* 1977, **62**:170–191.
- Nistal M, Paniagua R: **Infertility in adult males with retractile testes.** *Fertil Steril* 1984, **41**:395–403.
- Aksglaede L, Juul A: **Testicular function and fertility in men with Klinefelter syndrome: a review.** *Eur J Endocrinol* 2013, **168**:R67–R76.
- Melo KF, Mendonca BB, Billerbeck AE, Costa EM, Inacio M, Silva FA, Leal AM, Latronico AC, Arnhold IJ: **Clinical, hormonal, behavioral, and genetic characteristics of androgen insensitivity syndrome in a Brazilian cohort: five novel mutations in the androgen receptor gene.** *J Clin Endocrinol Metab* 2003, **88**:3241–3250.
- Rey R, al-Attar L, Louis F, Jaubert F, Barbet P, Nihoul-Fekete C, Chaussain JL, Josso N: **Testicular dysgenesis does not affect expression of anti-müllerian hormone by Sertoli cells in premeiotic seminiferous tubules.** *Am J Pathol* 1996, **148**:1689–1698.
- Stuchi-Perez EG, Hackel C, Oliveira LE, Ferraz LF, Oliveira LC, Nunes-Silva D, Toralles MB, Steinmetz L, Damiani D, Maciel-Guerra AT, Guerra-Junior G: **Diagnosis of 5alpha-reductase type 2 deficiency: contribution of anti-Müllerian hormone evaluation.** *J Pediatr Endocrinol Metab* 2005, **18**:1383–1389.
- Rey R, Mebarki F, Forest MG, Mowszowicz I, Cate RL, Morel Y, Chaussain JL, Josso N: **Anti-müllerian hormone in children with androgen insensitivity.** *J Clin Endocrinol Metab* 1994, **79**:960–964.
- Ivarsson SA: **5-alpha reductase deficient men are fertile.** *Eur J Pediatr* 1996, **155**:425.

33. Katz MD, Kligman I, Cai LQ, Zhu YS, Fratianni CM, Zervoudakis I, Rosenwaks Z, Imperato-McGinley J: **Paternity by intrauterine insemination with sperm from a man with 5alpha-reductase-2 deficiency.** *New Engl J Med* 1997, **336**:994–997.
34. Matsubara K, Iwamoto H, Yoshida A, Ogata T: **Semen analysis and successful paternity by intracytoplasmic sperm injection in a man with steroid 5alpha-reductase-2 deficiency.** *Fertil Steril* 2010, **94**:2770. e2777-2710.
35. Kang HJ, Imperato-McGinley J, Zhu YS, Cai LQ, Schlegel P, Palermo G, Rosenwaks Z: **The first successful paternity through in vitro fertilization-intracytoplasmic sperm injection with a man homozygous for the 5alpha-reductase-2 gene mutation.** *Fertil Steril* 2011, **95**:2125. e2125-2128.
36. Raman JD, Schlegel PN: **Testicular sperm extraction with intracytoplasmic sperm injection is successful for the treatment of nonobstructive azoospermia associated with cryptorchidism.** *J Urol* 2003, **170**:1287–1290.

doi:10.1186/1472-6823-14-43

Cite this article as: Vija et al.: Testicular histological and immunohistochemical aspects in a post-pubertal patient with 5 alpha-reductase type 2 deficiency: case report and review of the literature in a perspective of evaluation of potential fertility of these patients. *BMC Endocrine Disorders* 2014 **14**:43.

Submit your next manuscript to BioMed Central and take full advantage of:

- Convenient online submission
- Thorough peer review
- No space constraints or color figure charges
- Immediate publication on acceptance
- Inclusion in PubMed, CAS, Scopus and Google Scholar
- Research which is freely available for redistribution

Submit your manuscript at
www.biomedcentral.com/submit

