



# Ipilimumab plus nivolumab for patients with metastatic uveal melanoma: a multicenter, retrospective study

Yana G Najjar <sup>1</sup>, Kristina Navrazhina,<sup>2</sup> Fei Ding,<sup>1</sup> Roma Bhatia,<sup>3</sup> Katy Tsai,<sup>4</sup> Kelly Abbate,<sup>5</sup> Barbara Durden,<sup>6</sup> Zeynep Eroglu,<sup>7</sup> Shailender Bhatia <sup>8</sup>, Song Park,<sup>8</sup> Akansha Chowdhary,<sup>9</sup> Sunandana Chandra,<sup>9</sup> Jonathan Kennedy,<sup>10</sup> Igor Puzanov,<sup>10</sup> Marc Ernstoff,<sup>10</sup> Pankit Vachhani,<sup>11</sup> Joseph Drabick,<sup>12</sup> Arun Singh,<sup>13</sup> Tan Xu,<sup>13</sup> Jessica Yang,<sup>5</sup> Richard Carvajal,<sup>14</sup> Daniel Manson,<sup>15</sup> John M Kirkwood,<sup>1</sup> Justine Cohen,<sup>16</sup> Ryan Sullivan,<sup>16</sup> Douglas Johnson,<sup>17</sup> Pauline Funchain,<sup>13</sup> Alexander Shoushtar<sup>2</sup>

**To cite:** Najjar YG, Navrazhina K, Ding F, *et al.* Ipilimumab plus nivolumab for patients with metastatic uveal melanoma: a multicenter, retrospective study. *Journal for ImmunoTherapy of Cancer* 2020;**8**:e000331. doi:10.1136/jitc-2019-000331

► Additional material is published online only. To view please visit the journal online (<http://dx.doi.org/10.1136/jitc-2019-000331>).

YGN and KN contributed equally.

PF and AS contributed equally.

Accepted 29 April 2020



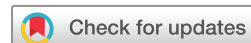

© Author(s) (or their employer(s)) 2020. Re-use permitted under CC BY-NC. No commercial re-use. See rights and permissions. Published by BMJ.

For numbered affiliations see end of article.

## Correspondence to

Dr Yana G Najjar;  
najjaryg@upmc.edu

## ABSTRACT

**Background** Uveal melanoma (UM) is the most common intraocular malignancy in adults. In contrast to cutaneous melanoma (CM), there is no standard therapy, and the efficacy and safety of dual checkpoint blockade with nivolumab and ipilimumab is not well defined.

**Methods** We conducted a retrospective analysis of patients with metastatic UM (mUM) who received treatment with ipilimumab plus nivolumab across 14 academic medical centers. Toxicity was graded using National Cancer Institute Common Terminology Criteria for Adverse Events V.5.0. Progression-free survival (PFS) and overall survival (OS) were calculated using Kaplan-Meier methodology.

**Results** 89 eligible patients were identified. 45% had received prior therapy, which included liver directed therapy (29%), immunotherapy (21%), targeted therapy (10%) and radiation (16%). Patients received a median 3 cycles of ipilimumab plus nivolumab. The median follow-up time was 9.2 months. Overall response rate was 11.6%. One patient achieved complete response (1%), 9 patients had partial response (10%), 21 patients had stable disease (24%) and 55 patients had progressive disease (62%). Median OS from treatment initiation was 15 months and median PFS was 2.7 months. Overall, 82 (92%) of patients discontinued treatment, 34 due to toxicity and 27 due to progressive disease. Common immune-related adverse events were colitis/diarrhea (32%), fatigue (23%), rash (21%) and transaminitis (21%).

**Conclusions** Dual checkpoint inhibition yielded higher response rates than previous reports of single-agent immunotherapy in patients with mUM, but the efficacy is lower than in metastatic CM. The median OS of 15 months suggests that the rate of clinical benefit may be larger than the modest response rate.

## INTRODUCTION

Uveal melanoma (UM) is the most prevalent primary intraocular malignancy in adults, accounting for approximately 85% of all ocular malignancies.<sup>1–3</sup> For patients

with non-metastatic disease, current treatment strategies include surgical enucleation and radiation therapy. However, up to 50% of patients will ultimately develop metastases.<sup>4</sup> The median overall survival (OS) from diagnosis of metastatic disease for patients with metastatic UM (mUM) is poor,<sup>5,6</sup> and recent meta-analyses of published trials in mUM have estimated median OS to be 10.2 months<sup>7</sup> to 1.07 years.<sup>8</sup> Currently, there are no effective systematic therapies for patients with mUM.<sup>9</sup>

Chemotherapy has largely been ineffective in mUM, most with response rates (RRs) of <5%.<sup>10–13</sup> Indeed, UM is biologically distinct from cutaneous and mucosal melanoma, as oncogenesis in the latter is spurred by BRAF and NRAS driver mutations that are rare in UM. Activating mutations in G-protein- $\alpha$  subunits GNAQ or GNA11 are observed in 83% of cases of primary UM,<sup>14,15</sup> leading to stimulation of the MAPK and PI3K/Akt pathways. However, pharmacologically targeting downstream effectors of these pathways have produced disappointing responses. A phase II randomized clinical trial of selumetinib, a competitive small molecule inhibitor of MEK1/2, or chemotherapy (temozolomide or dacarbazine) demonstrated a median progression-free survival (PFS) of 15.9 weeks with selumetinib compared with 7 weeks with chemotherapy ( $p < 0.001$ ). While this study was the first to demonstrate a prolonged PFS with selumetinib, there was no significant improvement in OS (11.8 vs 9.1 months,  $p = 0.09$ ).<sup>16</sup> A subsequent phase III trial comparing selumetinib plus dacarbazine to placebo plus dacarbazine demonstrated an overall RR (ORR) of 3% with selumetinib plus dacarbazine,

compared with 0% with placebo ( $p=0.36$ ), without a significant increase in PFS ( $p=0.32$ ).<sup>17</sup>

Other groups have explored the utility of immune-based modalities in mUM.<sup>18</sup> A phase II trial evaluated 21 mUM patients treated with lympho-depleting conditioning chemotherapy (intravenous cyclophosphamide followed by fludarabine) and a single intravenous infusion of autologous tumor-infiltrating lymphocytes (TILs) with high-dose interleukin-2. Seven (35%) patients demonstrated tumor regression, with six achieving a partial response (PR),<sup>19</sup> providing initial evidence justifying use of immune-based approaches in mUM. A follow-up clinical trial of TIL therapy in mUM is ongoing (NCT03467516).

Trials evaluating immune checkpoint blockade using ipilimumab, a monoclonal antibody against cytotoxic T-lymphocyte associated protein 4 (CTLA-4), as well as nivolumab and pembrolizumab, which target programmed cell death receptor 1 (PD-1), have led to a paradigm shift in treating patients with metastatic cutaneous melanoma.<sup>20–21</sup> To date, however, single-agent checkpoint blockade has failed to show meaningful objective clinical responses in mUM, with a <5% ORR, compared with up to 45% for metastatic cutaneous melanoma.<sup>22–23</sup> A recent retrospective study evaluated the efficacy and safety of combination ipilimumab plus anti-PD-1 inhibition in 64 patients with mUM, with an ORR of 15.6%.<sup>24</sup> Here, we present the real-world outcomes of the largest retrospective cohort of patients with mUM treated with combination immunotherapy, specifically ipilimumab and nivolumab.

## METHODS

After obtaining approval from each respective Institutional Review Board of the 14 medical centers (online supplementary table 1), we identified patients with mUM who received at least one dose of combination treatment with ipilimumab and nivolumab. Data points that were collected included patient sex, date of birth, race, date of diagnosis, stage at diagnosis (non-metastatic vs metastatic), molecular risk (high vs low), molecular risk test used, local treatment (enucleation vs plaque), date of local treatment, date of metastasis, metastatic sites, prior treatment (including type and date of initiation), Eastern Cooperative Oncology Group (ECOG) performance status at start of treatment, labs at start of treatment (lactate dehydrogenase (LDH), liver function tests, creatinine, complete blood count), total cycles of ipilimumab plus nivolumab, total cycles of nivolumab maintenance, toxicity (including grade) during induction and maintenance (each), treatment for toxicity, reason for discontinuation (toxicity vs progression), best response and date assessed, date of last recorded dose, continuing therapy (yes vs no) and vital status.

Adults with unresectable stage III or stage IV mUM, as defined by the American Joint Committee on Cancer Cutaneous Melanoma Staging Criteria,<sup>25</sup> were included

regardless of prior therapy. Toxicology grading was obtained from the medical records and graded according to the National Cancer Institute Common Terminology Criteria for Adverse Events (CTCAE) V.5.0. Best overall radiological response was assessed based on the Response Evaluation Criteria in Solid Tumors V.1.1 and was assessed by site investigators at each participating site.<sup>26</sup> Patients were typically restaged with CT scans and/or MRI every 12 weeks as part of routine clinical care. ORR was defined as the proportion of patients with PR and complete response (CR). The disease control rate (DCR) was defined as the proportion of patients with CR, PR and stable disease (SD). For OS and PFS, 95% CIs were constructed based on log-log transformation. Two-sided  $p$  values were assessed, wherein a  $p<0.05$  was considered statistically significant. OS and PFS were calculated from the initial date of receipt of nivolumab plus ipilimumab using Kaplan-Meier methodology. For the analysis of the number of induction doses on survival, OS was landmarked at 12 weeks.

## RESULTS

### Demographics

A total of 89 patients with mUM were identified across 14 academic medical centers. Forty-seven (53%) were male. The median age at diagnosis was 53, and at the time of treatment initiation was 60. The majority of patients (79%) were Caucasian. At the time of initial diagnosis, almost all patients (93%) had no metastatic disease. The median time to metastasis was 37.8 months (table 1). Forty (45%) patients had prior treatment. Of these patients, 26 (29%) had prior liver directed therapy, 14 (16%) had radiation therapy, 25 (28%) had prior systemic therapy, 9 (10%) had prior targeted therapy and 19 (21%) had prior immunotherapy. Of the 19 patients previously treated with immunotherapy, 14 were treated with nivolumab or pembrolizumab, 2 received treatment with ipilimumab, 2 had both ipilimumab and pembrolizumab, and one patient had tremilimumab.

### Treatment

Patients received a median of 3 cycles of combination ipilimumab and nivolumab. Thirty-seven patients (42%) received four cycles of ipilimumab plus nivolumab, 18 (20%) received three cycles, 20 (22%) received two cycles and 14 (16%) one cycle (table 2). Median follow-up was 9.2 months. Overall, 82 patients discontinued treatment: 51 patients (57%) discontinued combination treatment during induction: 29 for toxicity, 18 for progression and data not available for four patients. Twenty-nine patients went on maintenance treatment: 26 patients with nivolumab, 2 with pembrolizumab and one with ipilimumab. During maintenance, 16 discontinued due to progression and 5 due to toxicity, data not available for 6 patients. At time of data cut-off, one patient (1%) was still receiving induction treatment with ipilimumab plus nivolumab, and two were still on nivolumab maintenance

**Table 1** Patient demographics and clinical characteristics of patients at baseline (n=89)

Characteristic	N (%)
Median age at diagnosis, years (range)	53 (16–83)
Male	47 (53)
Race	
Caucasian	70 (79)
Other	4 (4)
Unknown	15 (17)
Eye	
Left	38 (43)
Right	37 (42)
Unknown	14 (16)
Stage at diagnosis	
Limited	83 (93)
Metastatic	5 (6)
Unknown	1 (1)
Molecular risk	
High	28 (31)
Low	3 (3)
Unknown	58 (65)
Time to metastasis, mo (range)	37.8 (3.7–212.7)
Median no of prior therapies, no (range)	0 (0–4)
Received prior therapy	
Any prior therapy	40 (45)
Liver directed therapy	26 (29)
Systemic therapy	25 (28)
Radiation	13 (15)
Immunotherapy	20 (22)
Targeted therapy	12 (13)
Chemotherapy	2 (2)
Performance status at treatment start	
0	50 (56)
1	21 (24)
2	4 (4)
Unknown	14 (16)
LDH at treatment start	
Normal	23 (26)
High	16 (18)
Unknown	50 (56)

therapy. The median number of administered nivolumab maintenance doses was 7 (range: 1–29 doses).

### Immune-related adverse events

The most common all grade toxicities (table 3) during induction treatment were diarrhea/colitis (28, 32%), fatigue (20, 23%), transaminitis (19, 21%), rash (19, 21%), hypothyroidism (17, 19%), hypophysitis (9, 10%),

**Table 2** Treatment outcomes of metastatic UM on combination ipilimumab and nivolumab

Total cycles of ipilimumab +nivolumab	
1	14 (16%)
2	20 (22%)
3	18 (20%)
4	37 (42%)
Median	3
Reason for ipilimumab +nivolumab discontinuation	
Progression	18 (35%)
Toxicity	29 (57%)
NA	4 (8%)
Maintenance therapy	
Ipilimumab	1 (1%)
Nivolumab	26 (29%)
Pembrolizumab	2 (2%)
No maintenance therapy	46 (52%)
NA	14 (16%)
Reason maintenance therapy discontinuation	
Progression	16 (55%)
Toxicity	5 (17%)
Still on nivolumab	2 (7%)
Unknown status	6 (21%)
Number of doses of nivolumab monotherapy	
Median	7
Range	1–29
NA	4

NA, not applicable; UM, uveal melanoma.

pneumonitis (6, 7%) and adrenal insufficiency (5, 6%) (table 4a). In addition, three patients had uveitis, two had acute kidney injury (AKI), one had diabetic ketoacidosis and one had myositis. Twenty-six (30%) of patients experienced grade 3/4 toxicity during induction treatment, and the most common grade 3/4 toxicities were diarrhea (11, 12%) and transaminitis (6, 7%). One-third of the toxicities reported during induction did not have grading information available. The most commonly reported all grade toxicities during maintenance treatment were similarly rash (4, 15%), transaminitis (3, 12%), fatigue (3, 12%), diarrhea/colitis (2, 8%) and hypothyroidism (2, 8%) (table 4b). Overall, 57 patients (64%) required steroids for treatment of immune-related adverse events (irAEs). There were no treatment-related deaths reported in this cohort.

### Treatment outcomes

Of the 89 patients in this analysis, 1 patient achieved a (CR, 1%), 9 patients experienced a (PR, 10%), 21 patients demonstrated (SD, 24%) and 55 patients had progression of disease (PD, 62%). Response data were not available for

**Table 3** (A) Toxicities observed during induction ipilimumab/nivolumab in metastatic UM

Toxicity	Grade					Total (%)
(A)	G1 (%)	G2 (%)	G3 (%)	G4 (%)	Unknown (%)	Total (%)
Diarrhea/colitis	5 (5.6)	4 (4.5)	10 (11.2)	1 (1.1)	8 (9.0)	28 (31.5)
Fatigue	8 (9.0)	4 (4.5)	1 (1.1)	0 (0.0)	7 (7.9)	20 (22.5)
Hypoadrenalism	0 (0.0)	1 (1.1)	2 (2.2)	0 (0.0)	2 (2.2)	5 (5.6)
Hypophysitis	0 (0.0)	1 (1.1)	3 (3.4)	0 (0.0)	5 (5.6)	9 (10.1)
Hypothyroid	1 (1.1)	9 (10.1)	0 (0.0)	0 (0.0)	7 (7.9)	17 (19.1)
Pneumonitis	0 (0.0)	2 (2.2)	2 (2.2)	0 (0.0)	2 (2.2)	6 (6.7)
Rash	8 (9.0)	3 (3.4)	3 (3.4)	0 (0.0)	5 (5.6)	19 (21.3)
Transaminitis	4 (4.5)	3 (3.4)	5 (5.6)	1 (1.1)	6 (6.7)	19 (21.3)

**Table 3** (B) Toxicities observed during maintenance immunotherapy in metastatic UM

(B)	G1 (%)	G2 (%)	G3 (%)	Unknown (%)	Total (%)
Diarrhea/colitis	0 (0.0)	1 (3.8)	0 (0.0)	1 (3.8)	2 (7.7)
Fatigue	2 (7.7)	0 (0.0)	0 (0.0)	1 (3.8)	3 (11.5)
Hypoadrenalism	0 (0.0)	0 (0.0)	0 (0.0)	1 (3.8)	1 (3.8)
Hypothyroid	1 (3.8)	0 (0.0)	0 (0.0)	1 (3.8)	2 (7.7)
Pneumonitis	0 (0.0)	0 (0.0)	0 (0.0)	1 (3.8)	1 (3.8)
Rash	2 (7.7)	0 (0.0)	0 (0.0)	2 (7.7)	4 (15.4)
Transaminitis	0 (0.0)	1 (3.8)	1 (3.8)	1 (3.8)	3 (11.5)

Twenty-eight patients also experienced toxicities other than those listed above. Three patients had uveitis, one had DKA, two had AKI, one had myositis.

Seven patients also experienced toxicities other than those listed above.

AKI, acute kidney injury; DKA, diabetic ketoacidosis; UM, uveal melanoma.

three patients. ORR, defined as CR +PR was 11.6% (95% CI 5.7% to 20.3%) and the DCR (defined as SD +CR+PR) was 36.0% (95% CI 26.0% to 47.1%) (table 4). Median duration of response was 6 months (3.0, 10.3), and 20 patients (22%) of the total cohort remained progression-free at 6 months. Ten (11%) patients had durable clinical benefit, defined as CR, PR or SD for 6 months or

**Table 4** Summary of best responses observed with ipilimumab plus nivolumab in metastatic UM

Characteristic	N (%) (95% CI)
CR	1 (1)
PR	9 (10)
SD	21 (24)
PD	55 (62)
Not available	3 (3)
ORR	10/86 (11.6) (5.7 to 20.3)
DCR	31/86 (36) (26.0 to 47.1)
Median duration of response	6.0 (3.0 to 10.3) months
OS, median, 95% CI	15 (10.9 to 21.6) months
PFS, median, 95% CI	2.7 (2.6 to 3.3) months

CR, complete response; DCR, disease control rate; ORR, overall response rate; OS, overall survival; PD, progression of disease; PFS, progression free survival; PR, partial response; SD, stable disease; UM, uveal melanoma.

more (figure 1). Median PFS was 2.7 months (95% CI 2.6 to 3.3 months) (figure 2). With a median follow-up of 9.2 months, median OS from the time of initiation of ipilimumab plus nivolumab was 15.0 months (95% CI 10.9 to 21.6 months) (figure 3). Normal LDH was associated with improved OS ( $p=0.026$ ) (figure 4). However, elevated LDH was not associated with significantly worse PFS. There was no significant difference in OS in patients who completed 3–4 cycles of ipilimumab plus nivolumab compared with those who received 1–2 cycles ( $p=0.12$ ) (online supplementary figure 1). Patients without liver metastases were not more likely to respond to therapy: of the six patients who did not have liver metastases, two had SD and three had PD. No statistically significant difference in PFS was observed between patients who underwent prior liver directed therapy ( $p=0.41$ ), prior systemic therapy ( $p=0.27$ ) or required steroids during treatment. As with PFS, no significant difference in OS was demonstrated in patients who had prior liver-directed therapy ( $p=0.2$ ) or prior systemic therapy ( $p=0.95$ ). There was also no significant difference in OS among patients who required steroids during their treatment ( $p=0.098$ ).

## DISCUSSION

There is a paucity of studies evaluating immune checkpoint blockade in UM. Most reports are retrospective or extrapolated from larger clinical trials encompassing



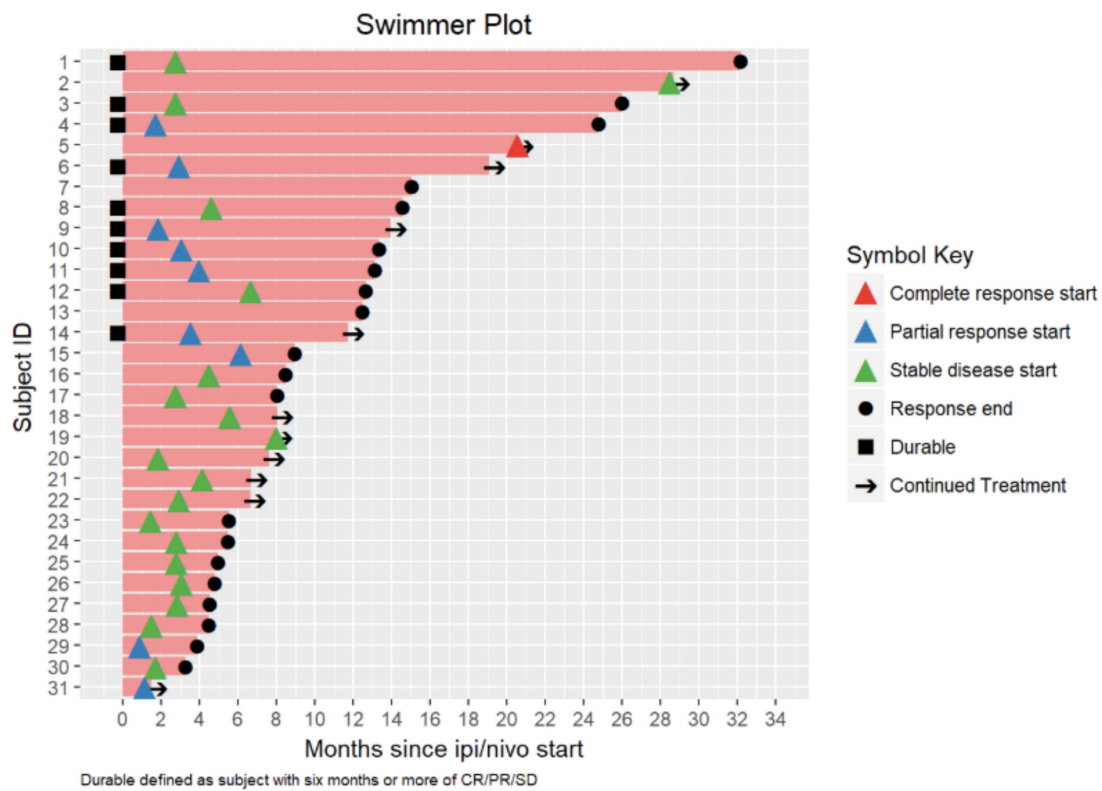

**Figure 1** Swimmer plot of patients with mUM treated with ipilimumab +nivolumab. CR, complete response; PR, partial response; SD, stable disease; mUM, metastatic uveal melanoma.

cutaneous melanoma. A retrospective study of 39 patients with mUM treated with ipilimumab achieved a 2.6% RR at 23 weeks, with a median OS of 9.6 months.<sup>27</sup> A retrospective, multi-institutional study of 56 patients with mUM treated with anti-PD-1 or anti PD-ligand 1 monotherapy found limited therapeutic benefit, with an ORR of 3.6%, and median OS and PFS of 7.6 and 2.6 months,

respectively.<sup>28</sup> A phase II study of 53 pretreated and treatment-naïve mUM patients treated with ipilimumab demonstrated median OS and PFS of 6.8 months and 2.8 months, respectively, with an ORR of 0%.<sup>29</sup> Another single arm, phase II (GEM-1) trial of 32 patients treated with ipilimumab showed 1 PR (7.7%) and 6 with (SD, 46.2%) of 13 patients evaluable for response.<sup>30</sup> In a small



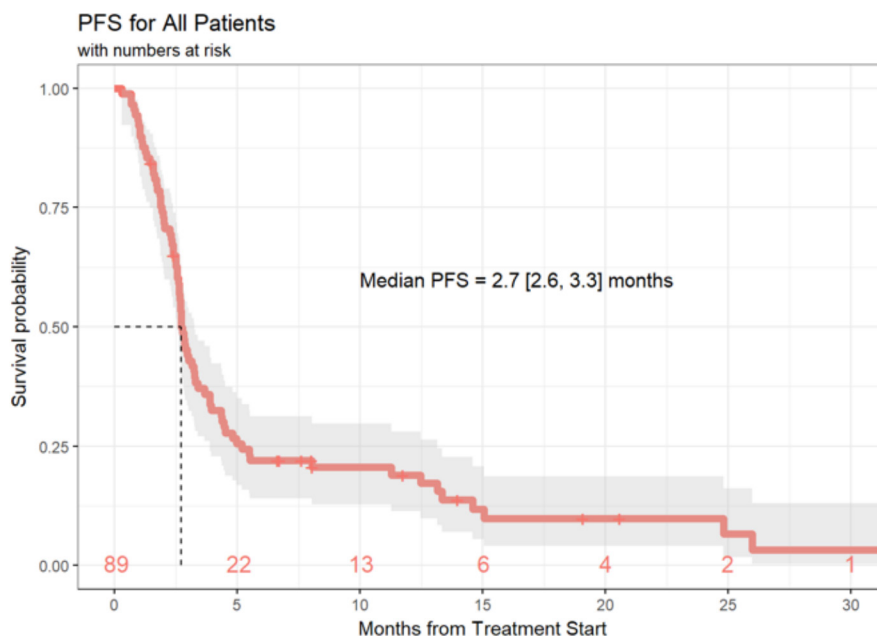

**Figure 2** PFS of patients with mUM treated with ipilimumab+nivolumab. PFS, progression free survival; mUM, metastatic uveal melanoma.

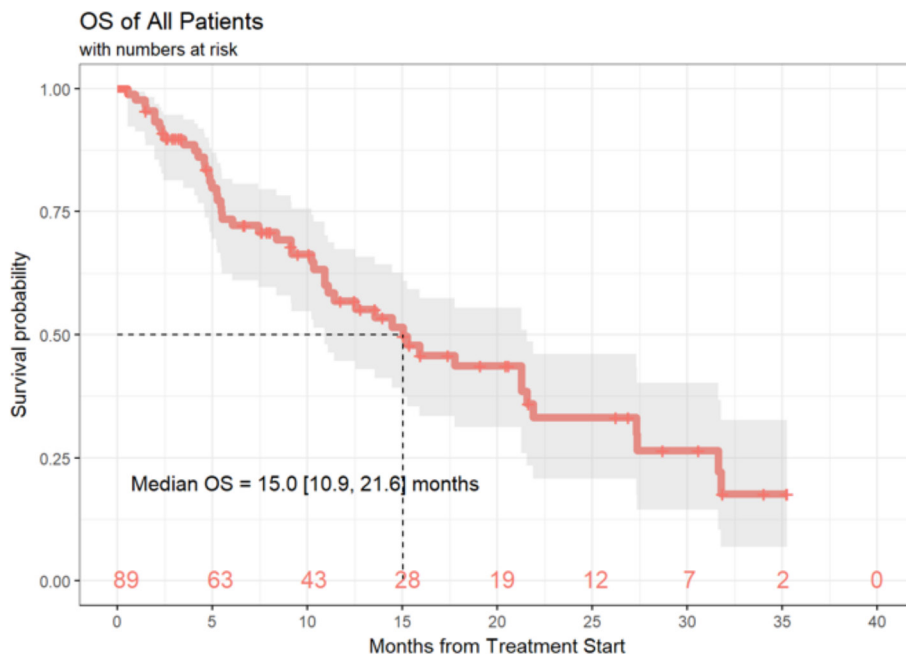

**Figure 3** OS of patients with mUM treated with ipilimumab+nivolumab. OS, overall survival; mUM, metastatic uveal melanoma.

series of five patients with mUM, one patient had a CR and two patients had SD, though it is interesting to note that the patients who benefited either had no liver metastases or a low burden of liver disease.<sup>31</sup>

Recent studies have demonstrated that combination therapy with nivolumab and ipilimumab is significantly more effective than monotherapy in untreated cutaneous metastatic melanoma, with median PFS of 11.5 months on combination therapy and ORR of 57.6%.<sup>21</sup> Updated results confirm a significant survival benefit at 4 years. However, mUM patients were excluded from these trials.<sup>9</sup> A retrospective analysis of patients with mUM included 15 patients

treated with concurrent ipilimumab and PD-1 inhibitor and demonstrated a PR in two cases.<sup>32</sup> GEM1402 was a Spanish phase II trial evaluating the efficacy of combination ipilimumab plus nivolumab therapy in 50 patients with treatment-naïve mUM. Patients were treated with ipilimumab 3 mg/kg and nivolumab 1 mg/kg every 3 weeks for four doses, followed by nivolumab 3 mg/kg every 2 weeks until progression, toxicity or withdrawal. In this trial, ORR was 12%, with SD in 52% of patients. Median PFS was 3.27 months, and median OS 12.7 months.<sup>33</sup> Grade  $\geq 3$  toxicities were reported in 54% of patients. The CA184-187 trial of four cycles of ipilimumab 3 mg/kg plus nivolumab 1 mg/kg,



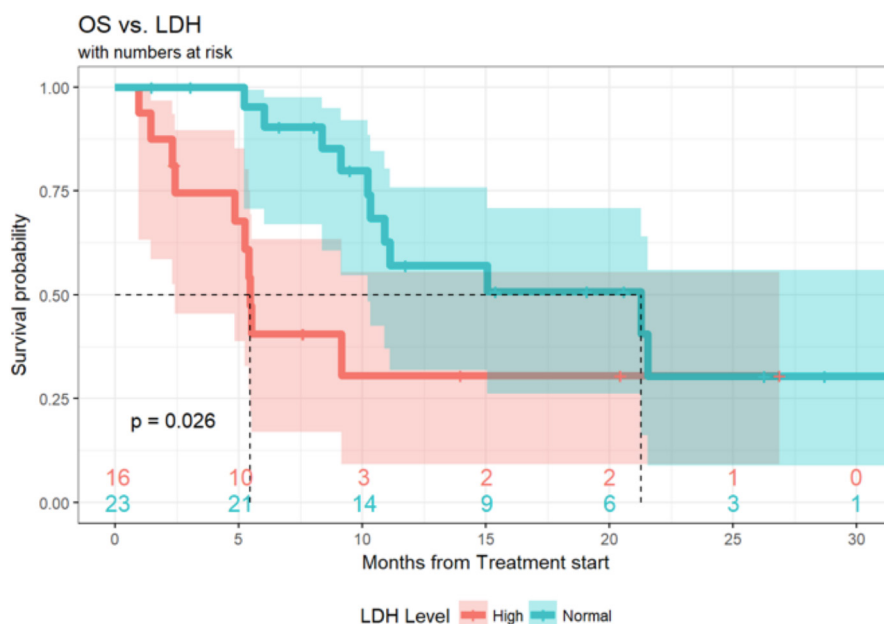

**Figure 4** OS in cohorts characterized by LDH at therapy initiation in patients with mUM treated with ipilimumab +nivolumab. OS, overall survival; mUM, metastatic uveal melanoma.

followed by nivolumab maintenance was recently presented. Of 39 patients enrolled, 35 were evaluable for toxicity and 30 were evaluable for efficacy. Grade 3/4 treatment-related AEs occurred in 14 patients (40%). The best ORR was PR in 5 (17%), SD in 16 (53%) and PD for 9 (30%). Median PFS and OS were 26 weeks and 1.6 years, respectively.<sup>34</sup> There has been a paucity of available published data evaluating the efficacy and safety of nivolumab plus ipilimumab in patients with mUM who are treated outside of a clinical trial. A recent retrospective study evaluated the clinical outcomes and safety of combination ipilimumab plus anti-PD-1 inhibition in 64 patients with mUM across 16 institutions in Germany.<sup>24</sup> The ORR was 15.6% (n=10), with 14 patients achieving SD, two patients achieving CR and eight a PR. The median duration of response was 25.5 months (9.0–65.0). Median PFS was 3.0 months (95% CI 2.4 to 3.6), and median OS was estimated to be 16.1 months (95% CI 12.9 to 19.3) with median follow-up of 9.2 months.<sup>24</sup>

To our knowledge, this analysis of patients with mUM receiving combination treatment with ipilimumab plus nivolumab outside of a clinical trial comprises the largest reported mUM cohort to date treated with checkpoint inhibitors. Our data demonstrate that in patients with mUM, combination ipilimumab plus nivolumab has a slightly higher RR than reported with single-agent PD-1<sup>29 30</sup> or CTLA-4 inhibition.<sup>32</sup> These data are in line with prospective reports of ipilimumab plus nivolumab<sup>9 34</sup> and with a large retrospective cohort of mUM patients treated with ipilimumab plus anti-PD-1 checkpoint blockade.<sup>24</sup> In our cohort, the median PFS of 2.7 months (95% CI 2.6 to 3.3 months) overlaps with the reported PFS of 3.0 months (95% CI 2.4 to 3.6) from the German retrospective cohort,<sup>24</sup> and similar to that from GEM1402,<sup>33</sup> suggesting patients are typically found to have progressed with initial restaging scans. The objective RRs across these three cohorts are modest, between 12% and 16%.<sup>24 33</sup>

Furthermore, while median OS in this population is shorter than in patients with cutaneous melanoma, it is longer than what has been reported with single agent PD-1 or CTLA4 inhibition in mUM.<sup>35 36</sup> It is interesting to note, also, that median OS in our cohort is 15 months (95% CI 10.9 to 21.6 months), whereas in a large meta-analysis of 912 patients from 29 trials, the median OS was 10.2 months (95% CI 9.5 to 11.0 months), suggesting that some patients may derive clinical benefit from this treatment regimen. Our median OS of 15 months is also comparable to the GEM1402 trial (12.7 months)<sup>33</sup> and 16.1 months reported by Heppt *et al*,<sup>24</sup> further solidifying the suggestion that combination ipilimumab plus nivolumab may confer a survival benefit to some patients. Interestingly, both median PFS (5.9 months) and median OS (19.1 months) were longer in the CA184-187 trial.<sup>34</sup>

Overall, the efficacy of nivolumab plus ipilimumab is modest for patients with mUM with regards to ORR and PFS, though the improved median OS in our study and others<sup>24 33</sup> suggests the rate of favorable clinical benefit is larger than the modest RR. Five of nine patients with unconfirmed PRs progressed after a median duration

of 6 months, suggesting that even those who respond initially may not experience the same durability of immunotherapy response seen in cutaneous melanoma cohorts. This finding suggests the biological interaction between combination immunotherapy and UM is distinct from the interaction seen with cutaneous melanoma. Conversely, patients who receive only 1–2 doses of induction nivolumab plus ipilimumab due to toxicity do not experience worse OS than those who tolerate 3–4 doses of induction, nor was treatment of irAEs with steroids associated with worse outcomes. This observation is consistent with prior analyzes of nivolumab plus ipilimumab in cutaneous melanoma, and suggests treatment can be withheld in the event of significant toxicities with minimal impact on outcomes.<sup>20 37</sup> Furthermore, in our cohort, normal LDH was associated with improved OS, as described in patients with metastatic cutaneous melanoma<sup>38</sup> and mUM,<sup>7</sup> though other reports did not note a similar association between LDH and OS in mUM.<sup>24</sup> We did not find a negative association between elevated LDH and PFS, as has previously been reported.<sup>7</sup> Though a recent report of five patients with mUM suggested that patients with minimal liver involvement have increased clinical benefit,<sup>31</sup> in our cohort, patients without liver metastases were not more likely to respond to therapy.

Despite the lower rate and magnitude of clinical benefit, the rate of irAEs in patients with mUM remains significant, similar to irAEs seen in patients treated with this regimen in cutaneous melanoma and other disease, and most patients will require steroids at some point. While steroid use was not associated with worse outcomes in our study, other studies have shown worse clinical outcomes with early steroid use, suggesting that steroids may abrogate the efficacy of immunotherapy.<sup>39</sup> Taken together, these data support the notion that the preferred frontline option for treatment advanced UM remains clinical trial participation. For patients who cannot or choose not to participate in clinical trials, standard nivolumab 1 mg/kg plus ipilimumab 3 mg/kg likely provides a modest improvement in efficacy with a much higher rate of immune-related AEs compared with single agent anti-PD-1.

These disparate outcomes necessitate further work exploring the tumor microenvironment of mUM to elucidate additional potential therapeutic targets. Known tumor-specific immunogenic factors (ie, tumor mutational burden) as well as organ-specific microenvironment (ie, the relative immunotolerance of the liver)<sup>40</sup> influence the degree of tumor immunogenicity as well as the immune response to the tumor.<sup>41</sup> Yet objective responses are seen with adoptive T cell therapy (which is currently available only on a clinical trial basis), and, within our study, with nivolumab plus ipilimumab, suggesting that UM is a heterogeneous disease that cannot be uniformly viewed as ‘non-immunogenic’.<sup>19 42</sup> These data argue that early phase clinical trials of novel agents outside of anti-PD-1 immunotherapy should not a priori exclude UM.

Our findings are subject to the inherent limitations of retrospective analyzes. We aimed to minimize selection



bias for this rare disease by assembling a multicenter series of patients. To minimize variability for AE reporting across centers, we focused on sequelae of irAEs such as steroid administration that were uniformly documented and asked centers to use CTC/AE grading when sufficient data were available. In spite of these efforts, conclusions drawn on AEs are based on patient-derived information during clinical visits, and outside of a clinical trial context, it is likely that this study underestimates the true rate of subjective AEs, such as fatigue and arthralgias/myalgias. Furthermore, milder toxicities and symptoms occurring between clinical visits may have been missed. However, all the patients in our study were on active treatment and thus seen at regular intervals, and information on toxicity was collected in a similar fashion across institutions. Furthermore, efficacy data was based on investigator assessment, which could increase variability with regard to clinical outcome reporting. Furthermore, treatment and follow-up details are missing for a portion of patients, impacting our overall findings.

Despite of these limitations, this is the largest reported analysis of mUM patients treated with combination checkpoint blockade immunotherapy. We conclude that the combination of ipilimumab plus nivolumab appears to be more effective than single-agent immune checkpoint blockade, but that ORR remains low in patients with mUM. Thus, the standard of care for advanced UM remains clinical trial participation, and collaborative efforts are warranted to identify improved therapeutic options. For patients who cannot or choose not to participate in a clinical trial, the risks and benefits of combination ipilimumab plus nivolumab, and the regimen's significant toxicities, should carefully be discussed.

#### Author affiliations

- <sup>1</sup>UPMC Hillman Cancer Center, Pittsburgh, Pennsylvania, USA
- <sup>2</sup>Memorial Sloan Kettering Cancer Center, Weill Cornell Medical College, New York, New York, USA
- <sup>3</sup>Beth Israel Medical Center, New York, New York, USA
- <sup>4</sup>UCSF Helen Diller Family Comprehensive Cancer Center, San Francisco, California, USA
- <sup>5</sup>Memorial Sloan Kettering Cancer Center, New York, New York, USA
- <sup>6</sup>USF Health Morsani College of Medicine, Tampa, Florida, USA
- <sup>7</sup>Moffitt Cancer Center, Tampa, Florida, USA
- <sup>8</sup>University of Washington, Seattle, Washington, USA
- <sup>9</sup>Northwestern University Feinberg School of Medicine, Chicago, Illinois, USA
- <sup>10</sup>Roswell Park Cancer Institute, Buffalo, New York, USA
- <sup>11</sup>University of Alabama, Birmingham, Alabama, USA
- <sup>12</sup>Penn State Cancer Institute, Hershey, Pennsylvania, USA
- <sup>13</sup>Cleveland Clinic Foundation, Cleveland, Ohio, USA
- <sup>14</sup>Herbert Irving Comprehensive Cancer Center, New York, New York, USA
- <sup>15</sup>Columbia University, New York, New York, USA
- <sup>16</sup>Massachusetts General Hospital Cancer Center, Boston, Massachusetts, USA
- <sup>17</sup>Vanderbilt University Medical Center, Nashville, Tennessee, USA

**Correction notice** This article has been corrected since it was published online. The author, Igor Puzanov, was missing from the article and has now been added.

**Twitter** Yana G Najjar @YanaNajjarMD

**Acknowledgements** YGN was supported by Cancer Center Support Grant P30CA047904. KN was supported by an MSTP grant from the NIH under award number T32GM007739 to the Weill Cornell/Rockefeller/Sloan-Kettering Tri-Institutional MDPhD Program.

**Contributors** Conception: YGN, PF and AS. Data analysis: YGN, KN, FD, PF and AS. Writing of manuscript: YGN, KN, PF and AS. Collection of data: all authors. Manuscript editing: all authors.

**Funding** The authors have not declared a specific grant for this research from any funding agency in the public, commercial or not-for-profit sectors.

**Competing interests** YGN: Research funding: Merck, Pfizer, BMS. Advisory Board: Array. KKS: Institutional funding: Oncosec, Regeneron. ZE: Research support: Novartis. Advisory board: Array, Regeneron. SC: Advisory Board and (non branded) Speaker's Bureau for BMS. RC: Consulting: Array, BMS, Castle Biosciences, Compugen, Immunocore, I-Mab, InxMed, Merck, Roche/Genentech, Pierre Fabre, PureTech Health, Sanofi Genzyme, Sorrento Therapeutics. Clinical/Scientific Advisory Boards: Aura Biosciences, Chimeron, Rgenix. Research Funding to Columbia University: Amgen, Array, Astellis, AstraZeneca, Bayer, Bellicum, BMS, Corvus, Eli Lilly, Immunocore, Incyte, Macrogenics, Merck, Mirati, Novartis, Pfizer, Plexxikon, Roche/Genentech. JMK: Grants and personal fees from Bristol-Myers Squibb and Immunocore; personal fees from Novartis, Iovance, and Elsevier; grants from Checkmate and Merck; Consulting or advisory role for Bristol-Myers Squibb, Novartis, Array BioPharma, Merck, Roche, Amgen, and Immunocore. RS: Consulting/Advisory Boards: Amgen, Array, BMS, Merck, Novartis, Genentech, Compugen, Replimmune. Research support: Merck, Amgen. DJ: Advisory boards for Array Biopharma, Bristol-Myers Squibb, Incyte, Merck, Novartis, and Genoptix. Research support from Bristol-Myers Squibb and Incyte. AS: Advisory Board: Bristol-Myers Squibb, Immunocore, Castle Biosciences Institutional Research Support: Bristol-Myers Squibb, Immunocore, XcoveryTravel; Parker Institute for Cancer Immunotherapy.

**Patient consent for publication** Not required.

**Ethics approval** This retrospective study was performed under IRB approval at each participating institution, per the institution's guidelines.

**Provenance and peer review** Not commissioned; externally peer reviewed.

**Data availability statement** Data are available on reasonable request. All data relevant to the study are included in the article or uploaded as online supplementary information. The corresponding author may be contacted with any requests. Relevant data are published in this manuscript.

**Open access** This is an open access article distributed in accordance with the Creative Commons Attribution Non Commercial (CC BY-NC 4.0) license, which permits others to distribute, remix, adapt, build upon this work non-commercially, and license their derivative works on different terms, provided the original work is properly cited, appropriate credit is given, any changes made indicated, and the use is non-commercial. See <http://creativecommons.org/licenses/by-nc/4.0/>.

#### ORCID iDs

Yana G Najjar <http://orcid.org/0000-0002-0138-1664>  
Shailender Bhatia <http://orcid.org/0000-0002-3816-2238>

#### REFERENCES

- 1 Chang AE, Karnell LH, Menck HR. The National cancer data base report on cutaneous and noncutaneous melanoma: a summary of 84,836 cases from the past decade. the American College of surgeons Commission on cancer and the American cancer Society. *Cancer* 1998;83:1664–78.
- 2 Heppt MV, Steeb T, Schlager JG, *et al*. Immune checkpoint blockade for unresectable or metastatic uveal melanoma: a systematic review. *Cancer Treat Rev* 2017;60:44–52.
- 3 Singh AD, Turell ME, Topham AK. Uveal melanoma: trends in incidence, treatment, and survival. *Ophthalmology* 2011;118:1881–5.
- 4 Diener-West M, Reynolds SM, Agugliaro DJ, *et al*. Screening for metastasis from choroidal melanoma: the Collaborative ocular melanoma Study Group report 23. *J Clin Oncol* 2004;22:2438–44.
- 5 Diener-West M, Reynolds SM, Agugliaro DJ, *et al*. Development of metastatic disease after enrollment in the COMS trials for treatment of choroidal melanoma: collaborative ocular melanoma Study Group report No. 26. *Arch Ophthalmol* 2005;123:1639–43.
- 6 Kuk D, Shoushtari AN, Barker CA, *et al*. Prognosis of mucosal, uveal, acral, Nonacral cutaneous, and unknown primary melanoma from the time of first metastasis. *Oncologist* 2016;21:848–54.
- 7 Khoja L, Atenafu EG, Suci S, *et al*. Meta-Analysis in metastatic uveal melanoma to determine progression free and overall survival benchmarks: an international rare cancers initiative (IRC) ocular melanoma study. *Ann Oncol* 2019;30:1370–80.



- 8 Rantala ES, Hernberg M, Kivelä TT. Overall survival after treatment for metastatic uveal melanoma: a systematic review and meta-analysis. *Melanoma Res* 2019;29:561–8.
- 9 Piulats JM, De La Cruz-Merino L, Curiel Garcia MT, et al. Phase II multicenter, single arm, open label study of nivolumab (NIVO) in combination with ipilimumab (IPI) as first line in adult patients (PTS) with metastatic uveal melanoma (MUM): GEM1402 NCT02626962. *JCO* 2017;35:9533
- 10 Bhatia S, Moon J, Margolin KA, et al. Phase II trial of sorafenib in combination with carboplatin and paclitaxel in patients with metastatic uveal melanoma: SWOG S0512. *PLoS One* 2012;7:e48787.
- 11 O'Neill PA, Butt M, Eswar CV, et al. A prospective single arm phase II study of dacarbazine and treosulfan as first-line therapy in metastatic uveal melanoma. *Melanoma Res* 2006;16:245–8.
- 12 Schmidt-Hieber M, Schmittl A, Thiel E, et al. A phase II study of bendamustine chemotherapy as second-line treatment in metastatic uveal melanoma. *Melanoma Res* 2004;14:439–42.
- 13 Schmittl A, Scheulen ME, Bechrakis NE, et al. Phase II trial of cisplatin, gemcitabine and treosulfan in patients with metastatic uveal melanoma. *Melanoma Res* 2005;15:205–7.
- 14 Van Raamsdonk CD, Bezrookove V, Green G, et al. Frequent somatic mutations of GNAQ in uveal melanoma and blue naevi. *Nature* 2009;457:599–602.
- 15 Van Raamsdonk CD, Griewank KG, Crosby MB, et al. Mutations in GNA11 in uveal melanoma. *N Engl J Med* 2010;363:2191–9.
- 16 Carvajal RD, Sosman JA, Quevedo JF, et al. Effect of selumetinib vs chemotherapy on progression-free survival in uveal melanoma: a randomized clinical trial. *JAMA* 2014;311:2397–405.
- 17 Carvajal RD, Piperno-Neumann S, Kapiteijn E, et al. Selumetinib in combination with dacarbazine in patients with metastatic uveal melanoma: a phase III, multicenter, randomized trial (SUMIT). *J Clin Oncol* 2018;36:1232–9.
- 18 Wessely A, Steeb T, Erdmann M, et al. The role of immune checkpoint blockade in uveal melanoma. *Int J Mol Sci* 2020;21. doi:10.3390/ijms21030879. [Epub ahead of print: 29 Jan 2020].
- 19 Chandran SS, Somerville RPT, Yang JC, et al. Treatment of metastatic uveal melanoma with adoptive transfer of tumour-infiltrating lymphocytes: a single-centre, two-stage, single-arm, phase 2 study. *Lancet Oncol* 2017;18:792–802.
- 20 Schadendorf D, Wolchok JD, Hodi FS, et al. Efficacy and safety outcomes in patients with advanced melanoma who discontinued treatment with nivolumab and ipilimumab because of adverse events: a pooled analysis of randomized phase II and III trials. *J Clin Oncol* 2017;35:3807–14.
- 21 Larkin J, Chiarion-Sileni V, Gonzalez R, et al. Combined nivolumab and ipilimumab or monotherapy in untreated melanoma. *N Engl J Med* 2015;373:23–34.
- 22 Buder K, Gesierich A, Gelbrich G, et al. Systemic treatment of metastatic uveal melanoma: review of literature and future perspectives. *Cancer Med* 2013;2:674–86.
- 23 Robert C, Long GV, Brady B, et al. Nivolumab in previously untreated melanoma without BRAF mutation. *N Engl J Med* 2015;372:320–30.
- 24 Heppt MV, Amaral T, Kähler KC, et al. Combined immune checkpoint blockade for metastatic uveal melanoma: a retrospective, multicenter study. *J Immunother Cancer* 2019;7:299.
- 25 Balch CM, Buzaid AC, Soong SJ, et al. Final version of the American joint Committee on cancer staging system for cutaneous melanoma. *J Clin Oncol* 2001;19:3635–48.
- 26 Eisenhauer EA, Therasse P, Bogaerts J, et al. New response evaluation criteria in solid tumours: revised RECIST guideline (version 1.1). *Eur J Cancer* 2009;45:228–47.
- 27 Luke JJ, Callahan MK, Postow MA, et al. Clinical activity of ipilimumab for metastatic uveal melanoma: a retrospective review of the Dana-Farber cancer Institute, Massachusetts General Hospital, Memorial Sloan-Kettering cancer center, and university hospital of Lausanne experience. *Cancer* 2013;119:3687–95.
- 28 Algazi AP, Tsai KK, Shoushtari AN, et al. Clinical outcomes in metastatic uveal melanoma treated with PD-1 and PD-L1 antibodies. *Cancer* 2016;122:3344–53.
- 29 Zimmer L, Vaubel J, Mohr P, et al. Phase II DeCOG-study of ipilimumab in pretreated and treatment-naïve patients with metastatic uveal melanoma. *PLoS One* 2015;10:e0118564.
- 30 Piulats Rodriguez JM, Ochoa de Olza M, Codes M, et al. Phase II study evaluating ipilimumab as a single agent in the first-line treatment of adult patients (PTS) with metastatic uveal melanoma (MUM): the GEM-1 trial. *JCO* 2014;32:9033
- 31 Johnson DB, Bao R, Ancell KK, et al. Response to anti-PD-1 in uveal melanoma without high-volume liver metastasis. *J Natl Compr Canc Netw* 2019;17:114–7.
- 32 Heppt MV, Heinzerling L, Kähler KC, et al. Prognostic factors and outcomes in metastatic uveal melanoma treated with programmed cell death-1 or combined PD-1/cytotoxic T-lymphocyte antigen-4 inhibition. *Eur J Cancer* 2017;82:56–65.
- 33 Piulats Rodriguez JM, De La Cruz Merino L, Espinosa E, et al. Phase II multicenter, single arm, open label study of nivolumab in combination with ipilimumab in untreated patients with metastatic uveal melanoma (GEM1402.NCT02626962). *Ann Oncol* 2018;29:viii443–66.
- 34 Pelster M, Gruschkus SK, Bassett R, et al. Phase II study of ipilimumab and nivolumab (ipi/nivo) in metastatic uveal melanoma (um). *JCO* 2019;37:9522
- 35 Flaherty KT, Robert C, Hersey P, et al. Improved survival with MEK inhibition in BRAF-mutated melanoma. *N Engl J Med* 2012;367:107–14.
- 36 Hodi FS, Chiarion-Sileni V, Gonzalez R, et al. Nivolumab plus ipilimumab or nivolumab alone versus ipilimumab alone in advanced melanoma (CheckMate 067): 4-year outcomes of a multicentre, randomised, phase 3 trial. *Lancet Oncol* 2018;19:1480–92.
- 37 Shoushtari AN, Friedman CF, Navid-Azarbaijani P, et al. Measuring toxic effects and time to treatment failure for nivolumab plus ipilimumab in melanoma. *JAMA Oncol* 2018;4:98–101.
- 38 Agarwala SS, Keilholz U, Gilles E, et al. Ldh correlation with survival in advanced melanoma from two large, randomised trials (Oblimersen GM301 and EORTC 18951). *Eur J Cancer* 2009;45:1807–14.
- 39 Arbour KC, Mezquita L, Long N, et al. Deleterious effect of baseline steroids on efficacy of PD-(L)1 blockade in patients with NSCLC. *JCO* 2018;36:9003.
- 40 Tumei PC, Hellmann MD, Hamid O, et al. Liver metastasis and treatment outcome with anti-PD-1 monoclonal antibody in patients with melanoma and NSCLC. *Cancer Immunol Res* 2017;5:417–24.
- 41 Furney SJ, Pedersen M, Gentien D, et al. Sf3B1 mutations are associated with alternative splicing in uveal melanoma. *Cancer Discov* 2013;3:1122–9.
- 42 Krauthammer M, Kong Y, Ha BH, et al. Exome sequencing identifies recurrent somatic Rac1 mutations in melanoma. *Nat Genet* 2012;44:1006–14.