ACG CASE REPORTS JOURNAL



CASE REPORT | BILIARY

Necrotizing Soft Tissue Infection Caused by Spilled Gallstones

Narendra Pandit, MS¹, Harjeet Singh, MCh², Hemanth Kumar, MS¹, and GR Verma, MS¹

Abstract

We report a case of a 57-year-old woman who presented with a necrotizing soft tissue infection of the right anterior abdominal wall, 1 year after open cholecystectomy for gallbladder perforation. Surgical exploration revealed pigmented gallstones along with pus in the abdominal wall and gallbladder fossa. Intraoperative spillage of gallstones is common during both open and laparoscopic cholecystectomy, but, in rare cases, can lead to serious complications including necrotizing infection of the abdominal wall.

Introduction

Cholecystectomy is the definitive treatment for gallstone disease. One major problem that can occur intraoperatively is the spillage of gallstones from the gall bladder. Initially, spilled gallstones were considered to be harmless, but with time, several studies, case reports, and reviews have outlined the wide variety of complications.²

Case Report

A 57-year-old woman presented with fever and right upper abdominal pain for 10 days. She underwent open cholecystectomy for gallbladder perforation 1 year prior. She was febrile and tachycardic, and abdominal examination revealed a large 15 x 15-cm parietal wall swelling with bullae and necrotic skin in right hypochondrium and lower chest. Laboratory work-up revealed white blood cell count of 32,000/mm³. Abdominal contrast-enhanced computed tomography (CT) showed a 17 x 10-cm collection of in right anterolateral abdominal wall with mottled air foci and surrounding fat stranding. The collection was abutting the right lobe of liver with an 8 x 4-cm subcapsular collection (Figure 1).

A diagnosis of necrotizing soft tissue infection of right anterior abdominal wall with subcapsular liver abscess, likely due to a gossypiboma was made. Surgical debridement and probing of the abdominal cavity through a defect in the rectus sheath led to the gallbladder fossa, where multiple pigmented stones and pus were found. (Figure 1). Cultures grew E. coli, and intravenous pipercillin/tazobactum and clindamycin were started. The patient subsequently improved and the wound healed successfully by secondary intention.

Discussion

Intraoperative spillage of stone and bile is encountered during laparoscopic cholecystectomy with an incidence ranging from 3.8% to 30%.^{3,4} If spillage occurs during open cholecystectomy, they are easily removed by irrigating the abdominal cavity or by collecting with forceps, but these spilled stones can be displaced to any part of abdominal cavity and missed during removal. A dropped stone is typically walled by omentum and local fibrosis, rendering it harmless.⁵ However, 2.3% to 7% of spilled gallstones lead to abscess formation, cutaneous sinus, and fistulae. 6.7 Risk factors for complications include acute cholecystitis, infected bile, spillage of pigmented

ACG Case Rep J 2016;3(3):212-213. doi:10.14309/crj.2016.53. Published online: April 15, 2016.

Correspondence: Correspondence: Harjeet Singh, GGS Medical College and Hospital, Unit Surgery 3, Faridkot, India (harjeetsingh1982@gmail.com).



Copyright: © 2016 Pandit et al. This work is licensed under a Creative Commons Attribution-NonCommercial-NoDerivatives 4.0 BY NC ND International License. To view a copy of this license, visit http://creativecommons.org/licenses/by-nc-nd/4.0.

¹Division of Surgical Gastroenterology, Department of General Surgery, Postgraduate Institute of Medical Education and Research, Chandigarh, India

²Department of Surgical Gastroenterology, GGS Medical College and Hospital, Faridkot, India

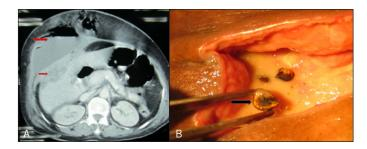

Figure 1. (A) Abdominal contrast-enhanced CT showing large pus cavity in right anterior abdominal wall with extensive surrounding fat stranding (large arrow) and a communicating subcapsular liver collection (small arrow). (B) Intraoperative photograph of debrided right anterolateral abdominal wall with pus cavity. Spilled pigmented gallstones retrieving from below the sheath from gallbladder fossa (arrow).

stones, multiple stones, and stone size of more than 1.5 cm.⁵ In a review of 127 cases of spilled gallstones requiring intervention, 44.1% presented with intraperitoneal abscess and 18.1% with abdominal wall abscess. The study also showed that around 20% of this population had thoracic abscess and retroperitoneal abscess.8 These complications usually occur in early postoperative period, though delayed presentations have been reported, usually in the elderly and immunocompromised patients.⁵

Our case is unique in regard to the timing and the extent of the soft tissue infection. To our knowledge, ours is one of few cases reporting delayed presentation of severe necrotizing soft tissue infection resulting from spilled stones, and only the second reporting necrotizing fasciitis.9 Patients should be informed postoperatively about the event of intraoperative stone spillage, possible long-term consequences, and active surveillance for complications.⁷

Disclosures

Author contributions: N. Pandit wrote the manuscript. H. Singh wrote and edited the manuscript, and is the article guarantor. H. Kumar collected the data. GR Verma approved the final manuscript and collected the data.

Financial disclosure: None to report.

Informed consent was obtained for this case report.

Received July 22, 2015; Accepted November 3, 2015

References

- Peters JH, Gibbons GD, Innes JT, et al. Complications of laparoscopic cholecystectomy. Surgery. 1991;110(4):769-78.
- Zehetner J, Shamiyeh A, Wayand W. Lost gallstones in laparoscopic cholecystectomy: All possible complications. Am J Surg. 2007;193(1):73–78.
- Eckhauser A, Sharo KW. Complications of laparoscopic cholecystectomy. In: Cameron JL, ed. Current Surgical Therapy. 9th ed. Mosby: Elsevier; 2008:427
- Brockmann JG, Kocher T, Senninger NJ, Schürmann GM. Complications due to gallstones lost during laparoscopic cholecystectomy: An analysis of incidence, clinical course, and management. Surg Endosc. 2002;16(8):1226-32.
- Shocket E. Abdominal abscess from gallstones spilled at laparoscopic cholecystectomy: Case report and review of the literature. Surg Endosc. 1995:9(3):344-47.
- Woodfield JC, Rodgers M, Windsor JA. Peritoneal gallstones following laparoscopic cholecystectomy: Incidence, complications, and management. Surg Endosc. 2004;18(8):1200-7.
- Tumer AR, Yuksek YN, Yasti AC, et al. Dropped gallstones during laparoscopic cholecystectomy: The consequences. World J Surg. 2005;29(4):437-40.
- Papasavas PK, Caushaj PF, Gagne DJ. Spilled gallstones after laparoscopic cholecystectomy. J Laparoendosc Adv Surg Tech A. 2002;12(5):383-6.
- Rehman A, Walker M, Kubba H. Necrotizing fasciitis following gallbladder perforation. J R Coll Surg Edinb. 1998;43(5):357.

Publish your work in ACG Case Reports Journal

ACG Case Reports Journal is a peer-reviewed, open-access publication that provides GI fellows, private practice clinicians, and other members of the health care team an opportunity to share interesting case reports with their peers and with leaders in the field. Visit http://acgcasereports.gi.org for submission guidelines. Submit your manuscript online at http://mc.manuscriptcentral.com/acgcr.