# **Clinical Investigation**

# A Report of Three Girls with Antithyroid Drug-Induced Agranulocytosis; Retrospective Analysis of 18 Cases Aged 15 Years or Younger Reported between 1995 and 2009

Kanshi Minamitani<sup>1</sup>, Junko Oikawa<sup>1</sup>, Kunio Wataki<sup>2</sup>, Kyoko Kashima<sup>1</sup>, Mari Hoshi<sup>2</sup>, Hiroaki Inomata<sup>1</sup>, and Setsuo Ota<sup>1</sup> <sup>1</sup>Department of Pediatrics, Teikyo University Chiba Medical Center, Chiba, Japan <sup>2</sup>Department of Pediatrics, Matsudo City Hospital, Chiba, Japan

**Abstract.** Agranulocytosis is an extremely serious, although rare, adverse effect of antithyroid drugs (ATDs), including methimazole (MMI) and propylthiouracil (PTU), in children and adolescents. There are few reports about the characteristics of ATD-induced agranulocytosis in Japanese children and adolescents. This report presents the cases of three girls with ATD-induced agranulocytosis and a retrospective analysis of 18 patients with ATD-induced agranulocytosis, whose cases had been referred to the drug manufacturer, Chugai Pharmaceutical Co., Ltd. Our 3 patients, ranging in age from 12 to 14 yr, developed ATD-induced agranulocytosis between the 15th and 57th day of ATD treatment for hyperthyroidism. Fever and sore throat were the earliest symptoms of agranulocytosis. The patients were rescued by ceasing ATD therapy and administering antibiotics, potassium iodide, glucocorticoid, immunoglobulin and granulocytosis treated with MMI in 16 cases and PTU in 2 cases. Twelve patients were treated with 20–45 mg/d MMI. Agranulocytosis developed between the 15th and 1,344th day of therapy. In conclusion, considering the risk of ATD-induced agranulocytosis, we recommend low-dose MMI therapy for treatment of Graves' disease.

Key words: hyperthyroidism, antithyroid drug, agranulocytosis, thyroidectomy, radioactive iodine therapy

# Introduction

Graves' disease is the most common cause of thyrotoxicosis in childhood, affecting 0.02% of children and adolescents (1). Current treatment

Accepted: December 15, 2010

Correspondence: Dr. Kanshi Minamitani, Department of Pediatrics, Teikyo University Chiba Medical Center, 3426-3 Anesaki, Ichihara-shi, Chiba 299-0111, Japan

E-mail: kminami@med.teikyo-u.ac.jp

approaches involve antithyroid medications, radioactive iodine and thyroidectomy. Antithyroid drugs (ATDs; methimazole (MMI), carbimazole and propylthiouracil (PTU)) have been widely used as a first-line therapy to treat hyperthyroidism in children and adults for more than 50 yr because they do not cause permanent hypothyroidism and limit patients' exposure to radiation (2, 3). Remission is achieved in less than 30% of children after treatment with ATDs; thus, long-term ATD treatment or an alternative therapy is required (4).

Received: July 16, 2010

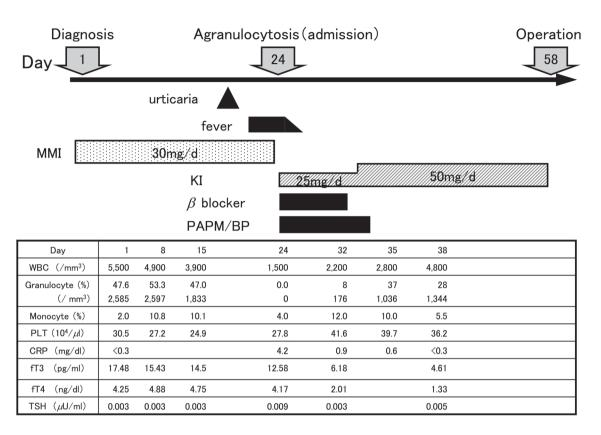

Fig. 1 Time course of the laboratory data in Case 1. PAPM/BP: panipenem/betamipron.

Agranulocytosis is an extremely serious adverse effect of ATDs, occurring in 0.1% to 0.2% of medicated children and adolescents with Graves' disease, whereas it occurs in 0.3% to 0.4% of adult patients (1). Nevertheless, there are few reports about the characteristics of ATDinduced agranulocytosis in Japanese children and adolescents. Our goals are to provide insights into ATD-induced agranulocytosis in Japanese children and adolescents. This report presents 3 cases of girls with ATD-induced agranulocytosis and includes a retrospective analysis of 18 patients (including the 3 whose reports are detailed here) with ATD-induced agranulocytosis between 1995 and 2009, whose cases were reported to Chugai Pharmaceutical Co., Ltd., the Japanese manufacturer of ATDs.

#### **Case Report 1**

A 12-yr-old girl was referred to our

department with a large diffuse goiter (Shichijo: grade III), palpitation and tremor. Laboratory investigations showed a serum free  $T_3$  level of 17.48 pg/ml (electrochemiluminescence immunoassay, ECLIA; reference value, 2.3 to 4.3 pg/ml), serum free  $T_4$  level of 4.25 ng/dl (ECLIA; reference value, 0.9 to 1.7 ng/dl), serum TSH level of  $<0.003 \ \mu U/ml$  (ECLIA; reference value, 0.5 to 5.0  $\mu$ U/ml) and serum TSH receptor antibody level of 50.9 IU/l (TRAb; radioreceptor assay based on a preparation of human recombinant TSH receptors; normal upper limit 1.0 IU/l). She was diagnosed with thyrotoxicosis and received MMI therapy with an initial dose of 30 mg (0.63 mg/kg) daily. She suddenly developed a high fever and sore throat on day 23 of MMI treatment and was admitted to our hospital (Fig. 1). Her white blood cell (WBC) count was 1,500/mm<sup>3</sup> with 0% granulocytes, hemoglobin level was 12.4 g/dl, platelet count

Diagnosi (admissio Day_1	`	lgranu	Ilocyt	osis		harge Ra	adioactive iodine
	feve	er			ur	ticaria	
PTU	500m	ig∕d		MMI			
C	PDX/	PR		ЖDI	_ST: n	egative for PTU or MMI	
Day	1	9	15	19	30	7 yr	9 yr
WBC (/ mm <sup>3</sup> )	6,300	5,400	2,000	3,200	8,200	2,900	2,000
Granulocyte (%)	53.0	59.0	21.0	28.0	48.0	60.4	53.0
(/ mm <sup>3</sup> )	3,339	3,186	420	832	3,936	1,740	1,060
Monocyte (%)	5.0	8.0	7.0	3.0	3.0	4.8	5.0
PLT (10 <sup>4</sup> /µl)	18.3	22.4	14.5	12.6	21.1	15.4	10.1
AST (U/I)	25	25	154	95	28	14	23
ALT (U/I)	29	33	183	178	70	17	25
CRP (mg/dl)	<0.3		<0.3	<0.3	<0.3	<0.3	<0.3
fT3 (pg/ml)	9.51	6.23		5.84	7.28	4.04	3.47
fT4 (ng/dl)	7.9	3.58		2.80	3.53	1.09	1.01
TSH ( $\mu$ U/ml)	<0.05	<0.05		<0.05	<0.05	<0.05	2.61

Fig. 2 Time course of the laboratory data in Case 2. CPDX/PR: cefpodoxime proxetil. DLST: drug-induced lymphocyte stimulation test.

was  $27.8 \times 10^4$ /mm<sup>3</sup> and serum C-reactive protein (CRP) level was 4.2 mg/dl. Following prompt discontinuation of MMI, she was treated with potassium iodide (KI), beta blocker, and antibiotics. Administration of granulocyte colony-stimulating factor (G-CSF) was refused by the parents out of concern regarding the risk of additional adverse events. The WBC count reached 2,800/mm<sup>3</sup> with 1,036/mm<sup>3</sup> granulocytes on the 11th day of admission. Twenty days later, total thyroidectomy was performed at Ito hospital.

### **Case Report 2**

A 13-yr-old girl was referred to our department with a large diffuse goiter (Shichijo: grade III), palpitation, nervousness, increased appetite and tremor. Laboratory investigations showed a serum free  $T_3$  level of 9.51 pg/ml, serum

free  $T_4$  level of 7.90 ng/dl, serum TSH level of  $<0.005 \,\mu$ U/ml and serum TRAb level of 11.6 IU/l. She was diagnosed with thyrotoxicosis and received PTU therapy with an initial dose of 500 mg (9.8 mg/kg) daily. She suddenly developed a high fever and sore throat on day 10 and was admitted to our hospital (Fig. 2). Her WBC count was 2,000/mm<sup>3</sup> with 420/mm<sup>3</sup> granulocytes, AST level was 154 U/l, ALT level was 183 U/l and serum CRP level was <0.3 mg/dl. PTU therapy was discontinued, and antibiotic therapy was initiated. Upon discontinuation of the medication, her fever resolved, and her WBC count reached 3,200/mm<sup>3</sup> with 832/mm<sup>3</sup> granulocytes. Two weeks later, she was changed to MMI therapy at a dose of 30 mg/d (0.59 mg/kg) and did not experience severe adverse events. Radioactive iodine was administered at the Ito hospital after 9.5 yr of ATD treatment.

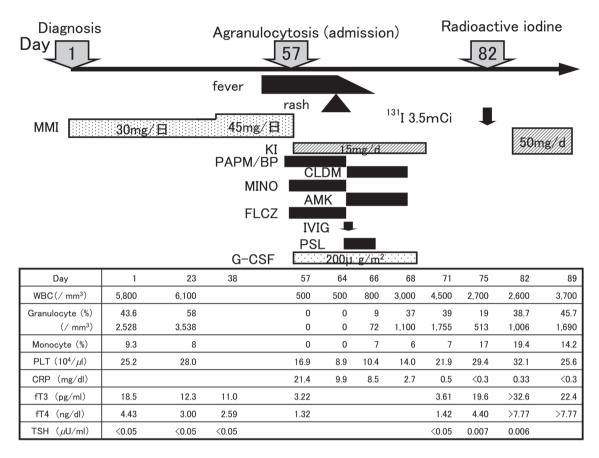

Fig. 3 Time course of the laboratory data in Case 3. CLDM: clindamycin. MINO: minocycline. AMK: amikacin. FLCZ: fluconazole, IVIG: intravenous immunoglobulin. PSL: prednisolone.

### **Case Report 3**

A 14-yr-old girl was referred to our department with a large diffuse goiter (Shichijo: grade III), fatigue and menstrual disturbances. Laboratory investigations showed a serum free  $T_3$  level of 18.5 pg/ml, serum free  $T_4$  level of 4.43 ng/dl, serum TSH level of  $<0.005 \ \mu$ U/ml and serum TRAb level of 89.9% (radioreceptor assay based on a preparation of the porcine thyroid membranes; normal upper limit 15%). She was diagnosed with thyrotoxicosis and received MMI therapy at an initial dose of 30 mg (0.64 mg/kg) daily. On the 42nd day after the initiation of MMI therapy, the dosage was increased to 45 mg/d (0.96 mg/kg) because the  $fT_3$  and  $fT_4$  levels remained high. On day 55 of treatment, she suddenly developed a high fever and sore throat

and was admitted to our hospital (Fig. 3). Her WBC count was 500/mm<sup>3</sup> with 0% granulocytes, platelet count was 16.9 \* 10<sup>4</sup>/mm<sup>3</sup> and serum CRP level was 21.4 mg/dl. Bone marrow examination revealed maturation arrest of myeloid and erythroid cells with hyperplasia of megakaryocytic series. Following prompt discontinuation of MMI, she was treated with KI, antibiotics, G-CSF, glucocorticoid and immunoglobulin. The WBC count reached 3,000/ mm<sup>3</sup> with 1,100/mm<sup>3</sup> granulocytes on the 11th day of admission. One month later, radioactive iodine was administered.

### Retrospective analysis of 18 cases

Eighteen patients with ATD-induced agranulocytosis referred to the drug

manufacturer, Chugai Pharmaceutical Co., Ltd. between 1995 and 2009, were evaluated. Agranulocytosis was defined as a granulocyte count at or below 500/mm<sup>3</sup>. Eighteen patients were treated for Graves' disease with MMI in 16 cases and PTU in 2 cases. The patients included 15 females and 3 males, ranging from 7 to 15 yr of age. The mean age was  $12.8 \pm 2.1$  yr. The characteristics of these patients are summarized in Table 1.

We retrospectively analyzed 15 cases of MMI-induced agranulocytosis, except case 14, for which detailed records were unavailable. The patients received MMI therapy with an initial dose of 10–30 mg daily. Three patients were treated with 7.5–10 mg/d, and 12 patients were treated with 20–45 mg/d prior to the onset of agranulocytosis. Agranulocytosis developed between the 21st and 1,344th day after initiation of MMI therapy. Agranulocytosis appeared in the first 21 to 90 d of MMI treatment in 8 cases, but in 2 cases, it occurred after 1 yr of MMI therapy. The onset of agranulocytosis in patients treated with small doses of ATD was delayed between the 237th and 1,344th day. All 15 patients were treated immediately after diagnosis of agranulocytosis. Following prompt discontinuation of MMI, they were treated with antibiotics in 12 cases, G-CSF in 12 cases, KI in 8 cases, beta blocker in 3 cases, glucocorticoid in 3 cases and immunoglobulin in 3 cases. For the 12 cases who received G-CSF therapy, the timing required for granulocyte recovery with G-CSF was between the 4th and 52nd day, and recovery without G-CSF was between the 3rd and 20th day. There was no significant difference between these groups. Granulocyte counts were elevated above 500/mm<sup>3</sup> between the 3rd and 52nd day. Of the 11 patients with available follow-up records, thyroidectomy was performed in 4 patients, and radioactive iodine was administered to 1 patient (aged 14 yr). Four patients were changed to PTU, and 2 were changed to KI. Unlike adult cases, which are often fatal, all 18 patients survived.

#### Discussion

Side effects of ATD are more common in children than adults. Agranulocytosis has been reported in 0.3% of adult patients taking MMI or PTU. The incidence of agranulocytosis in children is estimated to be very low. In adults, agranulocytosis is MMI dose-dependent and rarely occurs at low doses (2). When it develops, agranulocytosis occurs within the first 90 d of therapy initiation in most cases, but this complication can occur even a year or more after treatment. Mild leucopenia (WBC counts < 4,000/mm<sup>3</sup>) is a common complication of hyperthyroidism and may be exacerbated by treatment with ATD (3, 5). Agranulocytosis is thought to be autoimmune-mediated, and antigranulocyte antibodies are found in some cases (2). Agranulocytosis should prompt discontinuation of ATD therapy.

In the 3 patients we observed, high fever and sore throat were the earliest symptoms of agranulocytosis, which is similar to the observations in another published report (6). Weekly routine monitoring of the WBC and granulocyte counts failed to predict occurrences of agranulocytosis except in case 10. Our observations raise doubts about the utility of routine monitoring of hematological profiles or liver function tests in patients receiving ATD medications. Routine monitoring of WBC counts is not recommended because of the rarity of the condition and the lack of evidence to support the notion that routine monitoring of these parameters is effective in minimizing the risk of adverse events (2, 7). The clinical importance of routine granulocyte monitoring in early detection of ATD-induced agranulocytosis remains Tajiri et al. indicated that controversial. asymptomatic patients might be detected through routine granulocyte monitoring and rescued by stopping ATD therapy and administering G-CSF (11). Therefore, clinicians should warn patients of any symptoms and signs of fever or sore throat at the beginning of therapy with ATDs, and

13
$\mathbf{SC}$
Ť
ୂର୍
η
ũ
ra
gr
5
ĕ
ň
рr
÷Ę
E
_
1 P
Ę
E
ίΩ.
nt
ie
at
q
18
the
of
omes
on
ç
n
q
and
tics
$\mathbf{s}_{\mathbf{t}}$
.г.
fe
ac
ar
char
alc
сa
ni.
Cli
$\cup$
Г
le
Table
$\mathbf{T}\mathbf{a}$
•

First author, year (Ref.)		R. Sone, JJPS 1996;100:817.		J. Yamanaka, 2005. The 39th Annual Meeting of The JSPE.	M. Nakagawa, 2005. The 78th Annual Meeting of the JES.	M. Sato, 2007. The 41st Annual Meeting of The JSPE.					K. Ueno, JJPS2007;111:1215.		H. Sawada, 2007. The 42nd Annual Meeting of The JSPE.	J. Tajiri, Thyroid. 2004	J. Tajiri, Thyroid. 2004	Case 1, 2009. The 43th Annual Meeting of The JSPE.	Case 2, 2009. The 43th Annual Meeting of The JSPE.	Case 3, 2009. The 43th Annual Meeting of The JSPE.	the time of agranulocytosis onset. NR: not reported. JJPS: The Journal of the Japan Pediatric r Pediatric Endocrinology. JES: The Japan Endocrine Society.
Time to recovery (d)	3	10 I	20	31 2	11 /	11 $\begin{bmatrix} 1\\ 1 \end{bmatrix}$	×	52	15	33	16 1	4	NR 1	NR	NR	11	4	11	: The Jou
Minimum granulocyte count (/mm <sup>3</sup> )	19	0	39	0	273	70	11	0	0	140	0	0	67	NR	NR	0	420	0	he time of agranulocytosis onset. NR: not reported. JJPS. Pediatric Endocrinology JES: The Janan Endocrine Society
Minimum WBC count (/mm <sup>3</sup> )	1,800	570	1,300	920	1,300	1,000	1,170	700	800	1,400	480	1,710	NR	NR	NR	1,500	2,000	500	NR: not repo
Alternative therapy	NR	NR	KI, PTU	PTU	NR	KI	KI, $\beta$ -blocker, surgery	NR	KI, surgery	PTU, LT4	KI, $\beta$ -blocker, surgery	KI	PTU	NR	NR	KI, $\beta$ -blocker, surgery	$\mathrm{MMI} \Rightarrow ^{131}\mathrm{I}$	KI, <sup>131</sup> I	is onset. N.
Other treatment		IVIG		gluco- corticoid							gluco- corticoid, IVIG							gluco- corticoid, IVIG	nulocytos
G-CSF therapy		0		0	0	0	0	0	0	0	0	0	0					0	of agra
Antibio- tics	0	0	0	0	0		0	0	0		0	0				0	0	0	the time
Duration (d)	1,344	105	78	293	≤237	67	282	$\leq 61$	31	677	24	21	NR	NR	NR	24	15	57	Duration: Duration of ATD therapy at t
Dose at onset (mg/d)	7.5	25	20	20	10	45	10	20	20	40	30	30	45	NR	NR	30	500	45	ATD the
Initial dose (mg/d)	20	25	30	20	10	15	30	20	20	20	30	30	30	NR	NR	30	500	30	ion of A
Sex /Age	F/12	M/12	M/13	F/7	F/15	F/12	F/15	F/15	F/13	F/14	F/15	F/14	M/15	F/10	F/10	F/12	F/13	F/14	Durat
ATD	MMI	MMI	MMI	MMI	IMMI	MMI	IMM	IMMI	IMMI	IMMI	IMMI	IWWI	IMMI	IMMI	PTU	IMMI	PTU	IMM	tion:
Case	1	2	3	4	£	6	7	x	6	10	11	12	13	14	15	16	17	18	Dura

perform routine monitoring of granulocyte counts. Once any of the symptoms occur, all patients should contact a physician immediately. ATDs should be discontinued, and close monitoring of WBC counts should be considered.

Shirooze *et al.* (8) and Okamura *et al.* (9)reported that the effectiveness of low-dose MMI for treatment of hyperthyroidism was no less than that of 30 mg MMI in adults. Tsuboi *et al.* (5) and Takata *et al.* (10) reported that the incidence of agranulocytosis with low-dose MMI therapy was significantly lower than that of the high-dose regimen in adult patients. Most medical textbooks recommend an initial starting dose of PTU of 5–10 mg/kg/d, with a maximum of 300 mg/d, whereas that of MMI is 0.5–1.0 mg/ kg/d, with a maximum dose of 30 mg/d (1). In our series of 15 cases with MMI-induced agranulocytosis, 12 received MMI equal to or higher than 20 mg/d; only 3 patients were on MMI lower than 15 mg/d. In the 12 cases with a larger dosage, agranulocytosis developed between the 21st and 293rd day of MMI treatment. This finding is in agreement with previous reports as mentioned above (2, 5, 10). Our observations favor the use of low-dose MMI to reduce the risk of agranulocytosis in children with hyperthyroidism. With regard to treatment of patients with severe degrees of hyperthyroidism, large goiters or a high  $T_3$ -to- $T_4$  ratio in the serum, alternative regimens, such as a combination of a low-dose MMI plus KI, might be more desirable than a higher dose MMI to normalize thyroid function safely (11).

The administration of G-CSF may shorten the time to recovery in patients with ATDinduced agranulocytosis, and most authorities recommend using G-CSF (2, 12, 13). Our data, however, failed to support such treatment. For the 12 out of 15 patients who received G-CSF therapy, there was no difference between the time required for granulocyte recovery with G-CSF and without. Severe depression of myeloid precursors suggests a prolonged recovery time and a failure to respond to G-CSF (2), and Tajiri *et al.* reported that G-CSF therapy was ineffective in severe cases with granulocyte counts below 100/mm<sup>3</sup> and symptoms (14). In one case with a minimum granulocyte count of 140/mm<sup>3</sup> and administration of G-CSF, the recovery time from agranulocytosis was longer than 1 mo. In children, further study of the potential efficiency of G-CSF therapy in ATD-induced agranulocytosis is needed.

Because of the cross-reactivity between PTU and MMI for agranulocytosis, the use of an alternative ATD is contraindicated (2). Of the 11 cases with detailed clinical records, thyroidectomy was performed in 4 cases, and radioactive iodine was administered to 1 patient (aged 14 yr). In the remaining patients, adverse events were resolved after switching to an alternative ATD, PTU in 4 cases, raising doubts about the contraindication of use of an alternative ATD. In children, alternative treatment with surgery or radioactive iodine may be refused by the families. Although there is now an increasing tendency to advocate radioactive iodine as the treatment of choice in children because it carries a high rate of remission (3), it may be prudent to avoid radioiodine therapy in children under 18 yr of age considering the increscent risk of thyroid and nonthyroidal cancers, including those of the salivary glands, stomach and bladder.

#### Conclusion

On the basis of our analysis of these patients, the first and most important clinical signs of ATD-induced agranulocytosis were fever and sore throat, and routine WBC and granulocyte counts could not predict the occurrence of this adverse event. The efficacy of G-CSF treatment was not confirmed in our patients. Because data regarding the incidence of ATD-induced agranulocytosis in Japanese children is not available, a study of larger populations is needed to determine the true incidence and clarify the proper use of G-CSF. Considering the risk of serious side effects, we recommend low-dose MMI therapy for the treatment of Graves' disease.

## Acknowledgements

We appreciate the detailed information concerning 15 patients with ATD-induced agranulocytosis provided by the drug manufacturer, Chugai Pharmaceutical Co., Ltd.

## References

- Lafranchi S, Hanna CE. Graves' disease in the neonatal period and childhood. In: Braverman LE, Utiger RD, editors. Werner and Ingbar's The Thyroid 8th Edition. Philadelphia: Lippincott Williams and Wilkins; 2000.p.989–97.
- 2. Cooper DS. Antithyroid drugs. New Engl J Med 2005;352:905–17.
- 3. Rivkees SA, Sklar C, Freemark M. The management of Graves' disease in children, with special emphasis on radioiodine treatment. J Clin Endocrinol Metab 1998;83:3767–76.
- 4. Rivkees SA. The treatment of Graves' disease in children. J Pediatr Endocrinol Metab 2006;19:1095–111.
- 5. Tsuboi K, Ueshiba H, Shimojo M, Ishikawa M, Watanabe N, Nagasawa K, *et al*. The relationship of initial methimazole dose to the incidence of methimazole-induced agranulocytosis in patients with Graves' disease. Endocr J 2007;54:39–43.
- Dai WX, Zhang JD, Zhan SW, Xu BZ, Jin H, Yao Y, *et al.* Retrospective analysis of 18 cases of antithyroid drug (ATD)-induced agranulocytosis. Endocr J 2002;49:29–33.

- 7. Rivkees SA, Stephenson K, Dinauer C. Adverse events associated with methimazole therapy of Graves' disease in children. Int J Pediatr Endocrinol 2010;2010:176970. Epub.
- 8. Shirooze A, Okamura K, Ikenoue H, Sato K, Nakashima T, Yoshinari M, *et al.* Treatment of hyperthyroidism with a small single daily dose of methimazole. J Clin Endocrinol Metab 1986;63:125.
- 9. Okamura K. Ikenoue H, Shirooze A, Sato K, Yoshinari M, Fujishima M. Reevaluation of the effects of methylmercaptoimidazole and propylthiouracil in patients with Graves' hyperthyroidism. J Clin Endocrinol Metab 1987;65:719-23.
- Takata K, Kubota K, Fukata S, Kudo T, Nishihara E, Ito M, *et al.* Methimazole-induced agranulocytosis in patients with Graves' disease is more frequent with an initial dose of 30 mg daily than with 15 mg daily. Thyroid 2009;19:559–63.
- Takata K, Amino N, Kubota S, Sasaki I, Nishihara E, Kudo T, *et al.* Benefit of short-term iodide supplementation to antithyroid drug treatment of thyrotoxicosis due to Graves' disease. Clin Endocrinol 2010;72:845–50.
- 12. Tajiri J, Noguchi S. Antithyroid drug-induced agranulocytosis: special reference to normal white blood cell count agranulocytosis. Thyroid 2004:14;459–62.
- 13. Kohno H, Yanai S, Ohno Y, Ohgami H. Treatment of methimazole-induced agranulocytosis with granulocyte colony-stimulationg factor. Clin Pediatr Endocrinol 1994;3:31–3.
- 14. Tajiri J, Noguchi S. Antithyroid drug-induced agranulocytosis: How has granulocyte colonystimulating factor changed therapy? Thyroid 2005:15;292–6.