

Erratum for: Endobronchial ultrasound-guided transbronchial needle aspiration combined with either endoscopic ultrasound-guided fine-needle aspiration or endoscopic ultrasound using the EBUS scopeguided fine-needle aspiration for diagnosing and staging mediastinal diseases: a systematic review and meta-analysis

# CLINICS 2020;75:e1759err

Erratum for: doi: 10.6061/clinics/2020/e1759, published in 2020.

Replace the corresponding author: Yanhua Shen

For: Haixing Jiang\*

Replace the corresponding email: shenyanhua99@163.com

For: jihaxi@163.com

**Copyright** © 2020 **CLINICS** – This is an Open Access article distributed under the terms of the Creative Commons License (http://creativecommons.org/licenses/by/ 4.0/) which permits unrestricted use, distribution, and reproduction in any medium or format, provided the original work is properly cited.

No potential conflict of interest was reported.

DOI: 10.6061/clinics/2020/e1759err



Endobronchial ultrasound-guided transbronchial needle aspiration combined with either endoscopic ultrasound-guided fine-needle aspiration or endoscopic ultrasound using the EBUS scope-guided fine-needle aspiration for diagnosing and staging mediastinal diseases: a systematic review and metaanalysis

# Yanhua Shen<sup>(i)</sup>,<sup>1</sup> Shanyu Qin,<sup>11</sup> Haixing Jiang<sup>(i),\*</sup>

<sup>1</sup>Department of Endoscopy, The Affiliated Tumor Hospital of Guangxi Medical University, Nanning, Guangxi, China. <sup>II</sup>Department of Gastroenterology, First Affiliated Hospital of Guangxi Medical University, Nanning, Guangxi, China.

Shen Y, Qin S, Jiang H. Endobronchial ultrasound-guided transbronchial needle aspiration combined with either endoscopic ultrasound-guided fineneedle aspiration or endoscopic ultrasound using the EBUS scope-guided fine-needle aspiration for diagnosing and staging mediastinal diseases: a systematic review and meta-analysis. Clinics. 2020;75:e1759

\*Corresponding author. E-mail: jihaxi@163.com

The present systematic review and meta-analysis aimed to evaluate the available evidence base on endobronchial ultrasound-guided transbronchial needle aspiration (EBUS-TBNA) combined with either endoscopic ultrasound-guided fine-needle aspiration (EUS-FNA) or endoscopic ultrasound using the EBUS scopeguided fine-needle aspiration (EUS-B-FNA) for diagnosing and staging mediastinal diseases.

PubMed, Web of Science, and Embase were searched to identify suitable studies up to June 30, 2019. Two investigators independently reviewed articles and extracted relevant data. Data were pooled using random effect models to calculate diagnostic indices that included sensitivity and specificity. Summary receiver operating characteristic (SROC) curves were used to summarize the overall test performance.

Data pooled from up to 16 eligible studies (including 10 studies of 963 patients about EBUS-TBNA with EUS-FNA and six studies of 815 patients with EUS-B-FNA) indicated that combining EBUS-TBNA with EUS-FNA was associated with slightly better diagnostic accuracy than combining it with EUS-B-FNA, in terms of sensitivity (0.87, 95%CI 0.83 to 0.90 vs. 0.84, 95%CI 0.80 to 0.88), specificity (1.00, 95%CI 0.99 to 1.00 vs. 0.96, 95%CI 0.93 to 0.97), diagnostic odds ratio (413.39, 95%CI 179.99 to 949.48 vs. 256.38, 95%CI 45.48 to 1445.32), and area under the SROC curve (0.99, 95%CI 0.97 to 1.00 vs. 0.97, 95%CI 0.92 to 1.00).

The current evidence suggests that the combination of EBUS-TBNA with either EUS-FNA or EUS-B-FNA provides relatively high accuracy for diagnosing mediastinal diseases. The combination with EUS-FNA may be slightly better.

KEYWORDS: Endosonography; EUS-FNA; Mediastinal Diseases.

# ■ INTRODUCTION

Mediastinal diseases can be caused by lung cancer, tuberculosis, sarcoidosis, inflammation, and other malignant tumors (1). Proper treatment and management of a

**Copyright** © 2020 **CLINICS** – This is an Open Access article distributed under the terms of the Creative Commons License (http://creativecommons.org/licenses/by/ 4.0/) which permits unrestricted use, distribution, and reproduction in any medium or format, provided the original work is properly cited.

No potential conflict of interest was reported.

**Received for publication on** February 5, 2020. **Accepted for publication on** April 14, 2020

**DOI:** 10.6061/clinics/2020/e1759

mediastinal disease depends on accurate diagnosis and staging. Important minimally invasive methods for achieving this are endobronchial ultrasound-guided transbronchial needle aspiration (EBUS-TBNA) and endoscopy ultrasoundguided fine-needle aspiration (EUS-FNA), and combining the two is attractive because together they can cover nearly the entire mediastinum (2-5). More recently, EBUS scopeguided fine-needle aspiration (EUS-B-FNA) has emerged as a particularly convenient procedure (6,7). The combination of EBUS-TBNA and EUS-B-FNA can cover nearly the complete mediastinum and can be performed by one doctor using a single endoscope. International lung cancer staging guidelines recommend EBUS-TBNA combined with either EUS-FNA or EUS-B-FNA for diagnosing and staging mediastinal diseases (8-10).



To optimize such diagnosis and staging, we meta-analyzed the literature on the diagnostic accuracy of EBUS-TBNA combined with EUS-FNA or EUS-B-FNA.

### MATERIAL AND METHODS

To evaluate which method is better to combine with EBUS-TBNA and to provide a reference for clinical work, we searched PubMed, Web of Science, and Embase for studies that were published from January 2005 to July 2019 and that evaluated the accuracy of EBUS-TBNA combined with EUS-FNA or EUS-B-FNA for diagnosing and staging mediastinal diseases. Databases were searched using the following search string: ("endobronchial ultrasound-guided transbronchial needle aspiration" OR "EBUS-TBNA" OR "endobronchial ultrasonography" AND "endoscopy ultrasound-guided fineneedle aspiration" OR "EUS-FNA" OR "endoscopic ultrasound using the EBUS scope-guided fine-needle aspiration" OR "EUS-B-FNA" OR "endoscopic ultrasound using the EBUS bronchoscope" OR "transesophageal endoscopic ultrasound-guided needle aspiration" OR "transesophageal endoscopic ultrasound-guided fine-needle aspiration") AND ("mediastinal disease" OR "mediastinal tumor"). Only original reports in English published in peer-reviewed journals were included (11), as long as they ① were a clinical trial or cohort study, irrespective of whether they were randomized or not, retrospective or prospective, 2 compared EBUS-TBNA combined with EUS-FNA or EUS-B-FNA in patients with suspected mediastinal disease, irrespective of whether EBUS-TBNA was used first or second, and ③ reported sufficient data for calculating rates of true positives, false positives, true negatives, and false negatives.

We excluded studies if they ① were abstracts, reviews, comments, editorials, or studies involving fewer than 10 patients, ② sampled lesions outside the mediastinum, or ③ re-analyzed previously published data.

#### Data extraction

Two authors independently reviewed abstracts initially, and then read the full text of potentially eligible studies. Reference lists in relevant articles were cross-checked to find additional potentially eligible articles. All articles ultimately included in the systematic review were read in full.

The same two authors independently extracted data from the included studies on the study population, diagnostic methods, and diagnostic outcomes, including sensitivity, specificity, and positive and negative predictive values.

### Statistical analysis

Data from each study were pooled and used to calculate the following indices of diagnostic accuracy: sensitivity, specificity, positive predictive value, negative predictive value, positive likelihood ratio, and negative likelihood ratio. Publication bias was assessed with funnel plots, which demonstrate the relationship between the sample size of the studies and the precision in estimating the outcome. Study heterogeneity was assessed using a random effect model, and  $I^2$  was calculated to show the percentage of variability for between-study heterogeneity;  $I^2 > 50\%$  was deemed to represent substantial heterogeneity (12-13). Analyses were carried out using meta disc1.4 and STATA 15.0.

### RESULTS

We included 16 studies involving 1,778 patients who were diagnosed with mediastinal diseases based on the combination of EBUS-TBNA with EUS-FNA (10 studies, 963 patients) or EUS-B-FNA (six studies, 815 patients) (Table 1). We failed to identify systematic reviews on these combination modalities. The Q value of heterogeneity test of the combination of EBUS-TBNA with EUS-FNA is 0.143,  $I^2$ =0.0%, p > 0.05, 95%CI (0.00 to 100.00); and the Q value of heterogeneity test of the combination of EBUS-TBNA with EUS-FNA is 30.948,  $I^2$ =93.54%, p < 0.01, 95%CI (87.58 to 99.19). It shows the apparent heterogeneity in the studies of the combination of EBUS-TBNA with EUS-B-FNA.

The pooling of data across the 10 studies using the combination of EBUS-TBNA with EUS-FNA indicated a pooled sensitivity of 0.87 (95%CI 0.83 to 0.90), with sensitivity in individual studies ranging from 0.68 to 1.00. The pooled specificity was 1.00 (95%CI 0.99 to 1.00), and specificity in the individual studies ranged from 0.98 to 1.00.

Study/year	Patient Numbers	Method	ТР	FP	FN	TN	SEN	SPE	PPV	NPV
Vilmann P et al. (18)	28	EUS-FNA + EBUS-TBNA	28	0	0	28	1.00	1.00	1.00	1.00
Wallace MB et al. (19)	138	EBUS-TBNA + EUS-FNA	39	0	3	96	0.93	1.00	1.00	0.97
Szlubowski A et al. (20)	120	EUS-FNA + EBUS-TBNA	19	2	9	90	0.68	0.98	0.90	0.91
Annema JT et al. (21)	123	EUS-FNA + EBUS-TBNA	56	0	10	57	0.85	1.00	1.00	0.85
Herth FJ et al. (28)	139	EBUS-TBNA + EUS-B-FNA	72	0	3	57	0.96	1.00	1.00	0.95
Hwangbo B et al. (29)	143	EBUS-TBNA + EUS-B-FNA	41	0	4	98	0.91	1.00	1.00	0.96
Ohnishi R et al. (22)	110	EBUS-TBNA + EUS-FNA	28	0	11	71	0.72	1.00	1.00	0.87
Szlubowski A et al. (23)	110	EUS-FNA + EBUS-TBNA	55	1	5	49	0.92	0.98	0.98	0.91
Kang HJ (group A) et al. (24)	74	EBUS-TBNA + EUS-FNA	29	0	5	40	0.85	1.00	1.00	0.89
Kang HJ (group B) et al. (24)	74	EUS-FNA + EBUS-TBNA	23	0	2	49	0.92	1.00	1.00	0.96
Liberman M et al. (25)	166	EBUS-TBNA + EUS-FNA	41	0	5	120	0.89	1.00	1.00	0.96
Lee KJ et al. (30)	37	EBUS-TBNA + EUS-B-FNA	29	0	0	8	1.00	1.00	1.00	1.00
Oki M et al. (31)	146	EBUS-TBNA + EUS-B-FNA	24	0	9	113	0.73	1.00	1.00	0.93
Szlubowski A et al. (32)	106	EBUS-TBNA + EUS-B-FNA	38	2	18	48	0.68	0.96	0.95	0.73
Crombag LMM et al. (33)	244	EBUS-TBNA + EUS-B-FNA	84	19	19	122	0.82	0.87	0.82	0.87
Tutar N et al. (26)	20	EBUS-TBNA + EUS-FNA	10	0	1	9	0.91	1.00	1.00	0.90

 Table 1 - Summary of included studies.

FN, number of false negatives; FP, number of false positives; NPV, negative predictive value; PPV, positive predictive value; SEN, sensitivity; SPE, specificity; TN, number of true negatives; TP, number of true positives.



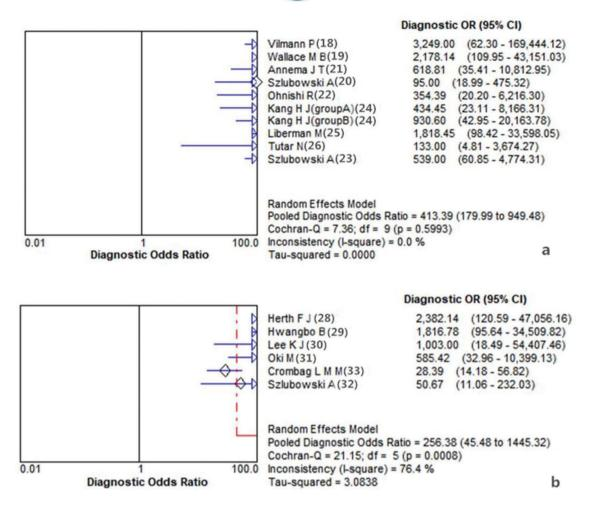

Figure 1 - Forest plot of diagnostic odds ratio for included studies using the combination of EBUS-TBNA with EUS-FNA(a) or EUS-B-FNA(b).

The pooling of data across the six studies using EBUS-TBNA with EUS-B-FNA indicated a pooled sensitivity of 0.84 (95%CI 0.80 to 0.88), with sensitivity in individual studies ranging from 0.68 to 0.96. The pooled specificity was 0.96 (95%CI 0.86 to 1.00), with specificity in individual studies ranging from 0.87 to 1.00.

The summary diagnostic odds ratio (DOR) for the combination of EBUS-TBNA with EUS-FNA was 413.39 (95%CI 179.99 to 949.48) (Figure 1a), higher than the DOR for the combination of EBUS-TBNA with EUS-B-FNA (256.38, 95% CI 45.48 to 1445.32) (Figure 1b). Similarly, the area under the summary receiver operator characteristic (SROC) curve was 0.99 (95%CI 0.98 to 1.00; Figure 2a) when EBUS-TBNA was combined with EUS-FNA, higher than when it was scombined with EUS-B-FNA (0.97, 95%CI 0.92 to 1.00; Figure 2b).

# **Publication bias**

Funnel plots of sensitivity as a function of sample size were symmetrical for the two modality combinations (Figures 3), suggesting no significant publication bias.

# DISCUSSION

Mediastinoscopy is considered the gold standard for diagnosis and staging of mediastinal masses and lymph nodes (14). However, it is an invasive technique that requires general anesthesia, cannot evaluate all the mediastinal and hilar lymph nodes (14-15), and cannot easily be repeated for restaging (16). The available literature suggests that combining EBUS-TBNA with either EUS-FNA or EUS-B-FNA provides relatively high accuracy when diagnosing mediastinal diseases, while the combination with EUS-FNA may be slightly better. Our analysis provides the first systematic support for recent guidelines (8-10) recommending the combination of EBUS-TBNA with either EUS-FNA or EUS-B-FNA over either test alone to diagnose and stage mediastinal diseases in a minimally invasive way.

Generally, EBUS-TBNA is used for real-time imaging and aspiration biopsy of mediastinal and hilar masses (in stations 2-4, 7, 10, and 11), while EUS-FNA is used to assess the posteroinferior mediastinum (in stations 4L, 5, and 7-9). Since the first report (17) of the combination of EBUS-TBNA and EUS-FNA for mediastinal staging, several studies (18-26) have found that it can provide high sensitivity and specificity, which we confirm in this pooled analysis. As another advantage, this modality combination is more cost-effective than either EBUS-TBNA or EUS-FNA alone (27).

On the other hand, this modality combination requires using both a bronchoscope for EBUS and an endoscope for EUS. A simpler, faster alternative is to combine EBUS-TBNA



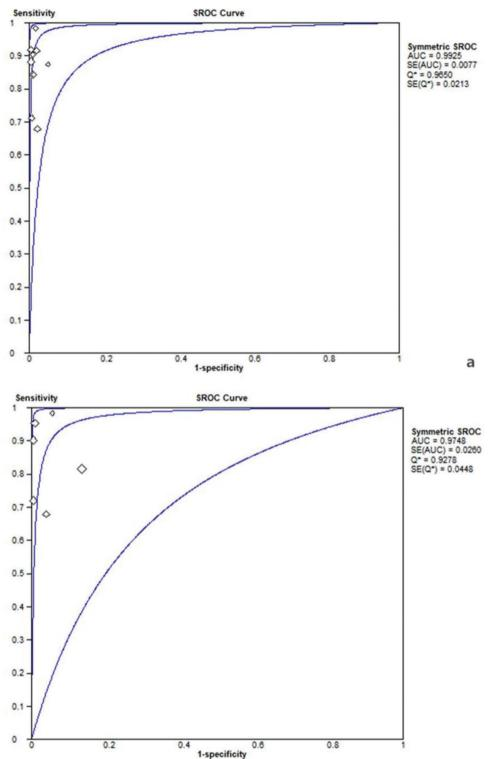

Figure 2 - Summary receiver operating characteristic curve for data pooled from studies using the combination of EBUS-TBNA with EUS-FNA(a) or EUS-B-FNA(b).

with EUS-B-FNA (6), which means that one clinician can perform all procedures using an EBUS bronchoscope. Our meta-analysis of published researches (28-33) indicates that this modality combination also allows high diagnostic accuracy, although potentially less than with EUS-FNA. As we showed heterogeneity in six studies of combined EBUS-TBNA with EUS-B-FNA, it is not rare in systematic reviews of diagnostic accuracy studies. The causes mainly are variability in the patient and study characteristics (34). In this meta-analysis, compared with the combined



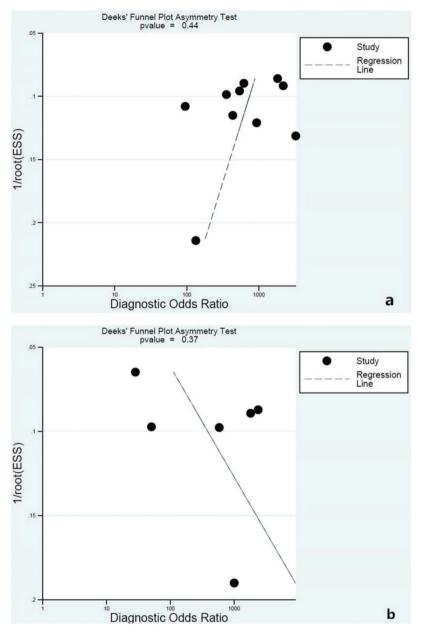

Figure 3 - Funnel plot to detect publication bias among studies involving the combination of EBUS-TBNA with EUS-FNA(a) or EUS-B-FNA(b).

EBUS-TBNA and EUS-FNA, the factors that mainly contributed to the high heterogeneity are the technical proficiency and the research quantity. We did not take these issues into account because this technology is not widely used over the world, and the studies are too rare to extract.

The combined methods of EBUS-TBNA with EUS-FNA or EUS-B-FNA are suitable for diagnosis and staging of mediastinal diseases, and EUS-B-FNA is more appropriate for patients with poor lung function. The usefulness of combining modalities for diagnosis and staging of a mediastinal disease poses a practical challenge since the clinician performing the techniques requires the skills and experience of both a pulmonologist and gastroenterologist. Experienced pulmonologists can safely and accurately perform EUS-B-FNA, and thereby detect lesions inside and outside the lymph nodes with high sensitivity (35), but pulmonologists are not routinely trained to perform EUS. In addition, EUS and EBUS instruments are not typically located together in hospitals. It is probably no coincidence that four of the six studies of combined EBUS-TBNA and EUS-B-FNA in our meta-analysis were published only within the last five years (30-33). At present, combined EBUS-TBNA and EUS-FNA maybe have better diagnostic efficiency for mediastinal diseases, but considering the advantages of combined EBUS-TBNA and EUS-B-FNA, medical schools and healthcare institutions may need to revise training programs for pulmonologists in light of official guidelines, which the present meta-analysis validates.



### ACKNOWLEDGMENTS

This study was supported by the Self Financing Research Project Funded by the Guangxi Health Committee (Z20190606), Guangxi Medical and Health Appropriate Technology Development and Application Project (S2017024), Important Project of Guangxi Health Department (grant S201515).

#### AUTHOR CONTRIBUTIONS

This research was initiated by Shen Y, and was completed by Shen Y and Qin S. The manuscript was written by Shen Y and Jiang H revised it.

#### REFERENCES

- Cameron SE, Andrade RS, Pambuccian SE. Endobrochial ultrasound-guided transbronchial needle aspiration cytology: a state of the art review. Cytopathology. 2010;21(1):6-26. https://doi.org/10.1111/j.1365-2303.2009. 00722.x
- Annema JT, Rabe KF. State of the art lecture: EUS and EBUS in pulmonary medicine. Endoscopy. 2006;38 Suppl 1:S118-22. https://doi.org/10.1055/ s-2006-946671
- Herth FJ, Rabe KF, Gasparini S, Annema JT. Transbronchial and transoesophageal (ultrasound-guided) needle aspirations for the analysis of mediastinal lesions. Eur Respir J. 2006;28(6):1264-75. https://doi.org/ 10.1183/09031936.00013806
- Vilmann P, Puri R. The complete "medical" mediastinoscopy (EUS-FNA + EBUS-TBNA). Minerva Med. 2007;98(4):331-8.
- Dhooria S, Agarwal R, Aggarwal AN, Bal A, Gupta N, Gupta D. Differentiating tuberculosis from sarcoidosis by sonographic characteristics of lymph nodes on endobronchial ultrasonography: a study of 165 patients. J Thorac Cardiovasc Surg. 2014;148(2):662-7. https://doi.org/10.1016/ j.jtcvs.2014.01.028
- Sharples LD, Jackson C, Wheaton E, Griffith G, Annema JT, Dooms C, et al. Clinical effectiveness and cost-effectiveness of endobronchial and endoscopic ultrasound relative to surgical staging in potentially resectable lung cancer: results from the ASTER randomised controlled trial. Health Technol Assess. 2012;16(18):1-75, iii-iv. https://doi.org/10.3310/hta16180
- Madan K, Garg P, Kabra SK, Mohan A, Guleria R. Transesophageal Bronchoscopic Ultrasound-guided Fine-needle Aspiration (EUS-B-FNA) in a 3-Year-Old Child. J Bronchology Interv Pulmonol. 2015;22(4):347-50. https://doi.org/10.1097/LBR.000000000000169
- Vilmann P, Frost Clementsen P, Colella S, Siemsen M, De Leyn P, Dumonceau JM, et al. Combined endobronchial and esophageal endosonography for the diagnosis and staging of lung cancer: European Society of Gastrointestinal Endoscopy (ESGE) Guideline, in cooperation with the European Respiratory Society (ERS) and the European Society of Thoracic Surgeons (ESTS). Eur J Cardiothorac Surg. 2015;48(1):1-15. https://doi.org/10.1093/ejcts/ezv194
   Silvestri GA, Gonzalez AV, Jantz MA, Margolis ML, Gould MK, Tanoue
- Silvestri GA, Gonzalez AV, Jantz MA, Margolis ML, Gould MK, Tanoue LT, et al. Methods for staging non-small cell lung cancer: Diagnosis and management of lung cancer, 3rd ed: American College of Chest Physicians evidence-based clinical practice guidelines. Chest. 2013;143(5 Suppl): e211S-e250S. https://doi.org/10.1378/chest.12-2355
- Majem M, Juan O, Insa A, Reguart N, Trigo JM, Carcereny E, et al. SEOM clinical guidelines for the treatment of non-small cell lung cancer (2018). Clin Transl Oncol. 2019;21(1):3-17. https://doi.org/10.1007/s12094-018-1978-1
- 11. Dong X, Qiu X, Liu Q, Jia J. Endobronchial ultrasound-guided transbronchial needle aspiration in the mediastinal staging of non-small cell lung cancer: a meta-analysis. Ann Thorac Surg. 2013;96(4):1502-7. https://doi.org/10.1016/j.athoracsur.2013.05.016
- DerSimonian Ř, Laird N. Meta-analysis in clinical trials. Control Clin Trials. 1986;7(3):177-88. https://doi.org/10.1016/0197-2456(86)90046-2
- Higgins JP, Thompson SG. Quantifying heterogeneity in a meta-analysis. Stat Med. 2002;21(11):1539-58. https://doi.org/10.1002/sim.1186
- Eapen GA, Shah AM, Lei X, Jimenez CA, Morice RC, Yarmus L, et al. Complications, consequences, and practice patterns of endobronchial ultrasound-guided transbronchial needle aspiration: Results of the AQUIRE registry. Chest. 2013;143(4):1044-53. https://doi.org/10.1378/ chest.12-0350
- Ernst A, Gangadharan SP. A good case for a declining role for mediastinoscopy just got better. Am J Respir Crit Care Med. 2008;177(5):471-2. https://doi.org/10.1164/rccm.200710-1605ED
- Khoo KL. Mediastinal re-staging of non small-cell lung cancer. Thorac Cancer. 2012;3(2):145-9. https://doi.org/10.1111/j.1759-7714.2011.00097.x
- Rintoul RC. Endobronchial and endoscopic ultrasound-guided real-time fine-needle aspiration for mediastinal staging. Eur Respir J. 2005; 25(3):416-21. https://doi.org/10.1183/09031936.05.00095404

- Vilmann P, Krasnik M, Larsen SS, Jacobsen GK, Clementsen P. Transesophageal endoscopic ultrasound-guided fine-needle aspiration (EUS-FNA) and endobronchial ultrasound-guided transbronchial needle aspiration (EBUS-TBNA) biopsy: a combined approach in the evaluation of mediastinal lesions. Endoscopy. 2005;37(9):833-9. https://doi.org/10.1055/s-2005-870276
- Wallace MB, Pascual JM, Raimondo M, Woodward TA, McComb BL, Crook JE, et al. Minimally invasive endoscopic staging of suspected lung cancer. JAMA. 2008;299(5):540-6. https://doi.org/10.1001/jama.299.5.540
- Szlubowski A, Zieli ski M, Soja J, Ånnema JT, So nicki W, Jakubiak M, et al. A combined approach of endobronchial and endoscopic ultrasoundguided needle aspiration in the radiologically normal mediastinum in non-small-cell lung cancer staging-a prospective trial. Eur J Cardiothorac Surg. 2010;37(5):1175-9. https://doi.org/10.1016/j.ejcts.2009.11.015
- Annema JT, van Meerbeeck JP, Rintoul RC, Dooms C, Deschepper E, Dekkers OM, et al. Mediastinoscopy vs endosonography for mediastinal nodal staging of lung cancer: a randomized trial. JAMA. 2010; 304(20):2245-52. https://doi.org/10.1001/jama.2010.1705
- Ohnishi R, Yasuda I, Kato T, Tanaka T, Kaneko Y, Suzuki T, et al. Combined endobronchial and endoscopic ultrasound-guided fine needle aspiration for mediastinal nodal staging of lung cancer. Endoscopy. 2011;43(12):1082-9. https://doi.org/10.1055/s-0030-1256766
- 23. Szlubowski A, Soja J, Kocon P, Talar P, Czajkowski W, Rudnicka-Sosin L, et al. A comparison of the combined ultrasound of the mediastinum by use of a single ultrasound bronchoscope versus ultrasound bronchoscope plus ultrasound gastroscope in lung cancer staging: a prospective trial. Interact Cardiovasc Thorac Surg. 2012;15(3):442-6. https://doi.org/10.1093/icvts/ivs161
- Kang HJ, Hwangbo B, Lee GK, Nam BH, Lee HS, Kim MS, et al. EBUScentred versus EUS-centred mediastinal staging in lung cancer: a randomised controlled trial. Thorax. 2014;69(3):261-8. https://doi.org/10.1136/ thoraxjnl-2013-203881
- Liberman M, Sampalis J, Duranceau A, Thiffault V, Hadjeres R, Ferraro P. Endosonographic mediastinal lymph node staging of lung cancer. Chest. 2014;146(2):389-97. https://doi.org/10.1378/chest.13-2349
- Tutar N, Yurci A, Güneş I, Gülmez İ, Gürsoy Ş, Önal Ö, et al. The role of endobronchial and endoscopic ultrasound guided fine needle aspiration for mediastinal nodal staging of non-small-cell lung cancer. Tuberk Toraks. 2018;66(2):85-92. https://doi.org/10.5578/tt.66866
- Harewood GC, Pascual J, Raimondo M, Woodward T, Johnson M, McComb B, et al. Economic analysis of combined endoscopic and endobronchial ultrasound in the evaluation of patients with suspected nonsmall cell lung cancer. Lung Cancer. 2010;67(3):366-71. https://doi.org/ 10.1016/j.lungcan.2009.04.019
- Herth FJ, Krasnik M, Kahn N, Eberhardt R, Ernst A. Combined endoscopic-endobronchial ultrasound-guided fine-needle aspiration of mediastinal lymph nodes through a single bronchoscope in 150 patients with suspected lung cancer. Chest. 2010;138(4):790-4. https://doi.org/10.1378/ chest.09-2149
- Hwangbo B, Lee GK, Lee HS, Lim KY, Lee SH, Kim HY, et al. Transbronchial and transesophageal fine-needle aspiration using an ultrasound bronchoscope in mediastinal staging of potentially operable lung cancer. Chest. 2010;138(4):795-802. https://doi.org/10.1378/chest.09-2100
- Lee KJ, Suh GY, Chung MP, Kim H, Kwon OJ, Han J, et al. Combined endobronchial and transesophageal approach of an ultrasound bronchoscope for mediastinal staging of lung cancer. PLoS One. 2014;9(3):e91893. https://doi.org/10.1371/journal.pone.0091893
   Oki M, Saka H, Ando M, Kitagawa C, Kogure Y, Seki Y. Endosco-
- Oki M, Saka H, Ando M, Kitagawa C, Kogure Y, Seki Y. Endoscopic ultrasound-guided fine needle aspiration and endobronchial ultrasound-guided transbronchial needle aspiration: Are two better than one in mediastinal staging of non-small cell lung cancer? J Thorac Cardiovasc Surg. 2014;148(4):1169-77. https://doi.org/10.1016/j.jtcvs.2014. 05.023
- Szlubowski A, Zielinski M, Soja J, Filarecka A, Orzechowski S, Pankowski J, et al. Accurate and safe mediastinal restaging by combined endobronchial and endoscopic ultrasound-guided needle aspiration performed by single ultrasound bronchoscope. Eur J Cardiothorac Surg. 2014;46(2): 262-6. https://doi.org/10.1093/ejcts/ezt570
- Crombag LMM, Dooms C, Stigt JA, Tournoy KG, Schuurbiers OCJ, Ninaber MK, et al. Systematic and combined endosonographic staging of lung cancer (SCORE Study). Eur Respir J. 2019;53(2):1800800. https://doi. org/10.1183/13993003.00800-2018
- Naaktgeboren CA, van Enst WA, Ochodo EA, de Groot JA, Hooft L, Leeflang MM, et al. Systematic overview finds variation in approaches to investigating and reporting on sources of heterogeneity in systematic reviews of diagnostic studies. J Clin Epidemiol. 2014;67(11):1200-9. https://doi.org/10.1016/j.jclinepi.2014.05.018
- Leong P, Deshpande S, Irving LB, Bardin PG, Farmer MW, Jennings BR, et al. Endoscopic ultrasound fine-needle aspiration by experienced pulmonologists: a cusum analysis. Eur Respir J. 2017;50(5):1701102. https:// doi.org/10.1183/13993003.01102-2017