AACE Clinical Case Rep. 7 (2021) 117-120

Contents lists available at ScienceDirect

## AACE Clinical Case Reports

journal homepage: www.aaceclinicalcasereports.com

Case Report

# Acute Sterile Meningitis as a Primary Manifestation of Pituitary Apoplexy

Gayane Tumyan, MD<sup>\*</sup>, Yogamaya Mantha, MD, Rahul Gill, MD, Mark Feldman, MD

Department of Internal Medicine, Texas Health Presbyterian Hospital of Dallas, Dallas, Texas

## ARTICLE INFO

*Article history:* Available online 27 November 2020

Key words: pituitary apoplexy pituitary adenoma sterile meningitis pituitary tumor macroadenoma

## ABSTRACT

*Objective:* We report a case of pituitary apoplexy (PA) with negative radiographic findings for PA and cerebrospinal fluid (CSF) analysis consistent with neutrophilic meningitis. PA is a rare endocrinopathy requiring prompt diagnosis and treatment. Presentation with acute neutrophilic meningitis is uncommon.

*Methods:* The diagnostic modalities included pituitary function tests (adrenocorticotropic hormone, thyroid-stimulating hormone, luteinizing hormone, prolactin), brain computed tomography and magnetic resonance imaging (MRI), and CSF analysis.

*Results:* A 67-year-old man presented with worsening headache, nausea, and retching. He was somnolent with an overall normal neurologic examination other than a peripheral vision defect in the left eye. MRI showed a pituitary mass bulging into the suprasellar cistern with optic chiasm elevation, consistent with pituitary macroadenoma. Laboratory evaluation revealed decreased levels of adrenocorticotropic hormone, random cortisol, thyroid-stimulating hormone, thyroxine, luteinizing hormone, and testosterone. He had worsening encephalopathy with left eye ptosis and decreased vision, prompting a repeat computed tomography and MRI, showing no interval change in the pituitary adenoma or evidence of bleeding. CSF analysis revealed a leukocyte count of 1106/mm<sup>3</sup> (89% neutrophils), a total protein level of 138 mg/dL, red blood cell count of 2040/mm<sup>3</sup> without xanthochromia, and glucose level of 130 mg/dL. The CSF culture result was negative. Transsphenoidal resection revealed a necrotic pituitary adenoma with apoplexy.

*Conclusions:* Including PA in the differential diagnosis of acute headache is important, particularly in patients with visual disturbances. PA can present with sterile meningitis, mimicking acute bacterial meningitis. While neuroimaging can help detect PA, the diagnosis of PA remains largely clinical.

© 2020 AACE. Published by Elsevier Inc. This is an open access article under the CC BY-NC-ND licenses (http://creativecommons.org/licenses/by-nc-nd/4.0/).

### Introduction

Pituitary apoplexy (PA) is a rare clinical syndrome that classically presents with findings of acute severe headache, ophthalmoplegia, vision loss, and pituitary insufficiency. While it is uncommon, PA can present with findings clinically indistinguishable from acute bacterial meningitis.<sup>1</sup> The mechanism of this finding is the expulsion of hemorrhagic or necrotic materials through the sellar diaphragmatic aperture that can lead to

Abbreviations: CSF, cerebrospinal fluid; CT, computed tomography; MRI, magnetic resonance imaging; PA, pituitary apoplexy.

E-mail address: GayaneTumyan@texashealth.org (G. Tumyan).

meningeal irritation, thereby causing chemical meningitis.<sup>2</sup> A false diagnosis of acute bacterial meningitis can be made because cerebrospinal fluid (CSF) analysis may show neutrophilic predominance.

### **Case Report**

A 67-year-old man with a history of hypertension, diabetes mellitus type 2, and chronic kidney disease presented to our hospital with a 2-week history of bilateral frontal headache, nausea, and retching. On admission, the patient was somnolent, with a Glasgow coma scale assessment score of 13 (eye, 2; verbal, 5; and motor, 6). The neurologic examination was benign overall, with normal ocular motion and intact cranial nerves, except for a peripheral vision defect in the left eye. There was no nuchal rigidity. Hemianopsia was not present, although a minor visual field defect

2376-0605/© 2020 AACE. Published by Elsevier Inc. This is an open access article under the CC BY-NC-ND license (http://creativecommons.org/licenses/by-nc-nd/4.0/).





<sup>\*</sup> Address correspondence and reprint requests to Dr. Gayane Tumyan, Department of Internal Medicine, Texas Health Presbyterian Hospital of Dallas, 8200 Walnut Hill Lane, Dallas, TX 75231.

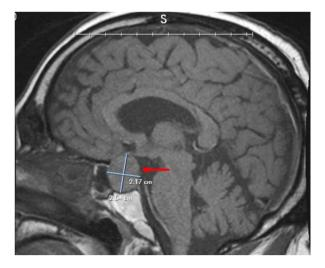

Fig. 1. Magnetic resonance imaging showing a pituitary macroadenoma (2.17  $\times$  2.54 cm) minimally elevating the optic chiasm and bulging into the right cavernous sinus (arrow).

could not be fully assessed due to the patient's decreased level of consciousness.

Laboratory evaluation revealed a normal white blood cell count (6490/µL, 55.5% neutrophils) and erythrocyte sedimentation rate (16 mm/hour) and an elevated C-reactive protein level (17.6 mg/dL [normal, <0.49 mg/dL]). Plain head computed tomography (CT) showed no intracranial hemorrhage but revealed sellar enlargement caused by a well-circumscribed ovoid mass, consistent with a pituitary macroadenoma. Sellar magnetic resonance imaging (MRI) showed an ovoid, well-circumscribed pituitary mass, roughly 2.0 × 1.9 × 2.4 cm, bulging into the suprasellar cistern and minimally elevating the optic chiasm (Fig. 1) without evidence of cavernous sinus invasion.

Analysis of pituitary function revealed a low adrenocorticotropic hormone concentration of 2.8 pg/mL (normal, 7.2-63.3 pg/mL), a random cortisol level of 1.7  $\mu$ g/dL (normal, 2.9-19.4  $\mu$ g/dL), a thyroid-stimulating hormone of <0.1  $\mu$ IU/mL (normal, 0.35-4.9  $\mu$ IU/mL), a thyroxine level of 0.72 ng/dL (normal, 0.77-1.48 ng/dL), a luteinizing hormone of 0.8 IU/L (normal, 1.7-8.6 IU/L), and a total testosterone level of <3 ng/dL (normal, 300-720 ng/dL), with normal prolactin, insulin-like growth factor 1, and growth hormone levels.

On hospital day 2, the patient started experiencing left eye ptosis, associated with decreased vision in the ipsilateral eye and progressive confusion. Repeat neuroimaging, including a noncontrast CT scan and MRI, showed no interval change in the pituitary adenoma and no evidence of bleeding. A lumbar puncture revealed an increased leukocyte count of 1106/mm<sup>3</sup> with 89% neutrophilic granulocytes and increased total protein of 138 mg/dL (normal, 15-40 mg/dL), red blood cell count of 2040/mm<sup>3</sup> without xanthochromia, and glucose of 130 mg/dL (normal 40-70 mg/dL). Empirical vancomycin, ceftriaxone, ampicillin, acyclovir, and dexamethasone were started for suspected bacterial meningitis. A Gram stain of the CSF showed numerous neutrophils, but the culture was negative.

Given the sudden visual impairment and neurologic deterioration, the patient underwent transsphenoidal resection of the tumor with free nasal mucosal graft reconstruction. A histopathological evaluation showed necrotic cells (Fig. 2 A) and nuclei that reacted with antibodies to synaptophysin on immunoperoxidase staining

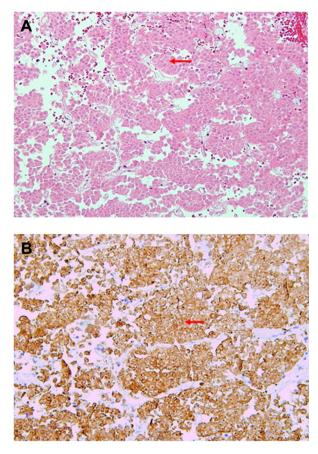

**Fig. 2.** *A*, Hematoxylin and eosin stain showing a necrotic pituitary adenoma lacking the characteristic hematoxylin staining pattern of the nuclei (arrow). *B*, Necrotic pituitary tumor demonstrating characteristic immunoperoxidase staining of synaptophysin (arrow).

(Fig. 2 *B*), which confirmed the diagnosis of necrotic pituitary adenoma.

Postoperatively, his neurologic examination greatly improved with resolution of ptosis and improvement to his vision. He was discharged 1 week after his neurosurgical procedure and is currently doing well 5 months after his diagnosis. He remains on hormone supplementation.

## Discussion

PA is a rare but potentially fatal condition that requires prompt diagnosis and treatment. It typically manifests as a sudden onset of headache, visual disturbance, encephalopathy, and endocrine dysfunction due to acute hemorrhage or ischemic infarction of the pituitary gland. While macroadenomas and prolactinomas are more likely to undergo changes consistent with apoplexy, PA can happen in a normal pituitary gland or microadenomas.<sup>3,4</sup> While PA may occur without inciting factors, some studies show associations with several possible trigger factors, including hypertension, surgical procedures, head trauma, hypothalamic/pituitary stimulation tests, anticoagulation use, and radiotherapy. These factors can be identified in 10% to 40% of cases of PA.4-6 Although there are multiple cases of PA described among patients of different age categories, PA seems to be more prevalent in patients in their fifth to sixth decades of life.<sup>7</sup> PA has a wide range of manifestations. A study investigated 64 patients with PA, concluding that headache was the most common symptom and

#### Table

Summary of 10 Previously	Published Cases o	f Aseptic	Meningitis in a	Setting of Pituitar	v Adodlexv

Case number	Demographics	Symptoms	CSF WBC count (/mm <sup>3</sup> )	CSF findings	Diagnostic imaging	Reference
1	42-year-old M	Headache and vomiting	260	Neutrophilic pleocytosis	MRI	11
2	59-year-old M	Headache, neck stiffness, and nausea	4375	Neutrophilic pleocytosis	Imaging was nondiagnostic	12
3	53-year-old M	Acute headache, fever, neck stiffness, and paresis of the left oculomotor and abducens nerves	Data unavailable	Neutrophilic pleocytosis	MRI	13
4	50-year-old M	Headache, vomiting, diplopia, and right eyelid droop	52	Lymphocytic pleocytosis	CT was nondiagnostic, MRI was not performed	14
5	45-year-old M	Headache, vomiting, confusion, visual impairment, and bilateral nerve VI palsies	900	Neutrophilic pleocytosis	CT was nondiagnostic, MRI was not performed	14
6	45-year-old M	Headache and sudden onset of confusion	174	Neutrophilic pleocytosis	MRI	15
7	61-year-old M	Headache, nausea, vomiting, and flu-like symptoms. Three days after admission: left-sided ptosis and left nerve VI palsy	156	Lymphocytic pleocytosis	MRI	16
8	32-year-old F	Headache, fever, photophobia, dysarthria, and diplopia	500	Neutrophilic pleocytosis	CT	17
9	51-year-old F	Headache, fever, nausea, and vomiting	70	Neutrophilic pleocytosis	MRI	17
10	46-year-old F	Left-sided headache, nausea, vomiting, and dysarthria	110	Neutrophilic pleocytosis	СТ	17

Abbreviations: CSF = cerebrospinal fluid; CT = computed tomography; F = female; M = male; MRI = magnetic resonance imaging; WBC = white blood cell.

was present in 93% of cases.<sup>3</sup> Other common symptoms were vomiting (51%) and signs and symptoms of endocrinopathy, including fatigue, reduced libido, oligomenorrhea, and amenorrhea (35%). Visual abnormalities were common (62%) and included pupil abnormalities (20%), oculomotor nerve palsy (34%), abducens nerve palsies (22%), visual acuity changes (40%), and visual field cuts (35%).<sup>3,4,8</sup>

Most patients presenting with headache and findings suspicious of subarachnoid bleed or PA undergo a noncontrast CT scan on an emergent basis. The sensitivity of noncontrast CT ranges between 21% and 46%.<sup>7</sup> MRI has a higher sensitivity (~90%) in detecting PA. MRI performed in the acute stage of PA can frequently show areas of hyperintensity along the periphery of the tumor, best visualized on T1-weighted imaging. Another important imaging finding that is considered highly specific for PA is the thickening of the sphenoid sinus mucosa.<sup>9</sup> Because PA frequently presents with symptoms that may overlap with presentations of subarachnoid hemorrhage and meningitis, the diagnosis of PA can often be challenging. Moreover, this leads to delayed diagnosis and treatment of PA, causing an increased rate of adverse outcomes.<sup>3</sup> CSF analysis may not be helpful in differentiating between suspected meningoencephalitis and PA. In some cases of PA, chemical meningoencephalitis may be present due to leakage of blood and necrotic debris into the subarachnoid space.<sup>1,10</sup> In our patient's case, while CSF studies were markedly abnormal, with findings suggestive of bacterial meningitis, the Gram stain was negative for microorganisms and the CSF culture did not show evidence of bacterial growth. Therefore, we concluded that the abnormal findings of the CSF examination were attributed to chemical meningitis.

There are a handful of published cases describing the presence of inflammatory changes in the CSF of patients with PA. The Table provides a summary of 10 previously published cases. Most of them describe middle-aged male patients. In the majority of the cases, the imaging findings resulted in a PA diagnosis. Lastly, the white blood cell count in most patients was in the hundreds or thousands, with either lymphocytic or neutrophilic predominance.<sup>11–17</sup>

The treatment of PA remains controversial. A surgical approach is preferred in patients with changes to the level of consciousness, rapid deterioration, severe visual loss, or optic chiasm compression.<sup>18</sup> If timely diagnosed and appropriately treated, the outcome for most patients with PA is excellent.<sup>8</sup>

## Conclusion

This case reinforces the importance of including PA in the differential diagnosis of acute headache, particularly in patients presenting with visual disturbances. Patients with PA can present with sterile meningitis due to increased debris and blood in the subarachnoid space, which closely mimics acute bacterial meningitis. Acute sterile meningitis is an uncommon manifestation of PA and has rarely been described in the literature. While MRI is a sensitive imaging modality for the detection of PA, diagnosis of PA remains clinical. Timely diagnosis with high clinical suspicion and treatment is essential.

#### Disclosure

The authors have no multiplicity of interest to disclose.

## References

- Huang WY, Chien YY, Wu CL, Weng WC, Peng TI, Chen HC. Pituitary adenoma apoplexy with initial presentation mimicking bacterial meningoencephalitis: a case report. Am J Emerg Med. 2009;27(4):517.e1-517.E4.
- Sadek AR, Gregory S, Jaiganesh T. Pituitary apoplexy can mimic acute meningoencephalitis or subarachnoid haemorrhage. Int J Emerg Med. 2011;4(1):63.
- Abbara A, Clarke S, Eng PC, et al. Clinical and biochemical characteristics of patients presenting with pituitary apoplexy. *Endocr Connect.* 2018;7(10): 1058–1066.
- Randeva HS, Schoebel J, Byrne J, Esiri M, Adams CB, Wass JA. Classical pituitary apoplexy: clinical features, management and outcome. *Clin Endocrinol (Oxf)*. 1999;51(2):181–188.
- Biousse V, Newman NJ, Oyesiku NM. Precipitating factors in pituitary apoplexy. J Neurol Neurosurg Psychiatry. 2001;71(4):542–545.
- Semple PL, Jane Jr JA, Laws Jr ER. Clinical relevance of precipitating factors in pituitary apoplexy. *Neurosurgery*. 2007;61(5):956–961.
- Briet C, Salenave S, Bonneville J-F, Laws ER, Chanson P. Pituitary apoplexy. Endocr Rev. 2015;36(6):622–645.
- Singh TD, Valizadeh N, Meyer FB, Atkinson JLD, Erickson D, Rabinstein AA. Management and outcomes of pituitary apoplexy. J Neurosurg. 2015;122(6): 1450–1457.
- 9. Boellis A, di Napoli A, Romano A, Bozzao A. Pituitary apoplexy: an update on clinical and imaging features. *Insights Imaging*. 2014;5(6):753–762.
- 10. Nawar RN, AbdelMannan D, Selman WR, Arafah BM. Pituitary tumor apoplexy: a review. J Intensive Care Med. 2008;23(2):75–90.
- Oh K, Kim JH, Choi JW, Kang JK, Kim SH. Pituitary apoplexy mimicking meningitis. *Brain Tumor Res Treat*. 2013;1(2):111–115.
- Myla M, Lewis J, Beach A, Sylejmani G, Burge MR. A perplexing case of pituitary apoplexy masquerading as recurrent meningitis. J Investig Med High Impact Case Rep. 2018;6:1–5.

G. Tumyan, Y. Mantha, R. Gill et al.

- 13. Valente M, Marroni M, Stagni G, Floridi P, Perriello G, Santeusanio F. Acute sterile meningitis as a primary manifestation of pituitary apoplexy. J Endocrinol Invest. 2003;26(8):754-757.
- Winer JB, Plant G. Stuttering pituitary apoplexy resembling meningitis. J Neurol Neurosurg Psychiatry. 1990;53(5):440.
  Sadek AR, Gregory S, Jaiganesh T. Pituitary apoplexy can mimic acute menin-goencephalitis or subarachnoid hemorrhage. Int J Emerg Med. 2011;4(1):63.
- 16. Ma RCW, Tsang MW, Ozaki R, Tong PC, Cockram CS. Fever, headache, and a stiff neck. Lancet. 2004;363(9424):1868.
- Jassal DS, McGinn G, Embil JM. Pituitary apoplexy masquerading as meningo-encephalitis. *Headache*. 2004;44(1):75–78.
- 18. Albani A, Ferraù F, Angileri FF, et al. Multidisciplinary management of pituitary apoplexy. Int J Endocrinol. 2016;2016:7951536.