

Alpha antagonists and intraoperative floppy iris syndrome: A spectrum

Sharif A Issa
Omar H Hadid
Oliver Baylis
Margaret Dayan

Department of Ophthalmology, Royal
Victoria Infirmary, Newcastle upon
Tyne, UK

Background: To determine occurrence of features of intraoperative floppy iris syndrome (IFIS) during cataract surgery in patients taking systemic alpha-antagonists (AA).

Methods: We prospectively studied patients on AA and who underwent phacoemulsification. The following were recorded: pupil diameter preoperatively, iris flaccidity, iris prolapse and preoperative miosis.

Results: We studied 40 eyes of 31 subjects. Mean age was 78 years. Overall, 14 eyes (13 patients) showed signs of IFIS: 9/13 (69%) eyes of patients on tamsulosin, 1/18 (6%) eyes in the doxazosin group, 2/2 prazosin patients, 1/4 eyes in the indoramin group, and 1/2 eyes in two patients on a combination of doxazosin and tamsulosin. Most cases (92%) had only one or two signs of IFIS. Bilateral cataract surgery was undertaken in 9 patients but only one patient (on tamsulosin) had features of IFIS in both eyes, while 4 patients (2 on tamsulosin and 2 on other AA) showed signs of IFIS in one eye only, and 4 patients did not show IFIS in either eye.

Conclusion: Most AA were associated with IFIS, but it tends to present as a spectrum of signs rather than full triad originally described. Tamsulosin was most likely to be associated with IFIS; however, its intake does not necessarily mean that IFIS will occur. For patients on AA, the behavior of the iris intraoperatively in one eye is a poor predictor of the other eye. Surgeons should anticipate the occurrence of IFIS in any patient on AA.

Keywords: alpha blocker, alpha antagonist, cataract surgery, intraoperative floppy iris syndrome, tamsulosin.

Introduction

Chang and Campbell (2005a) were the first to describe the intraoperative floppy iris syndrome (IFIS) which is characterized by the triad of: a flaccid iris stroma that undulates and billows in response to ordinary intraocular fluid currents, a propensity for the floppy stroma to prolapse towards the phaco and side-port incisions despite proper wound construction, and progressive intraoperative pupil constriction despite standard preoperative pharmacologic measures designed to prevent this. They, and later other authors, found a strong association between IFIS and systemic use of tamsulosin, a selective α_{1A} and α_{1D} adrenergic receptor antagonist (AA) (Parssinen 2005).

Schwinn and Afshari (2005a) later suggested that IFIS can be associated with other commercially available nonselective AA. Some case reports have implicated the use of alfuzosin and doxazosin with IFIS (Chang and Campbell 2005b; Settas and Fitt 2006). However, a recent study has reported that nonselective AA are unlikely to be associated with IFIS (Chadha et al 2007). In this prospective descriptive study, we aim to determine the occurrence of the features of IFIS during cataract surgery in patients taking all types of AA.

Methods

This is a prospective descriptive case series. Patients were enrolled at preoperative assessment for cataract surgery at a large university hospital ophthalmology department.

Correspondence: Sharif A Issa
Department of Ophthalmology, Royal
Victoria Infirmary, Newcastle upon Tyne,
NE1 4LP, UK
Tel +44 191 233 6161
Fax +44 191 282 5446
Email sharifissa@yahoo.co.uk

Inclusion criteria were patients on alpha-blockers. Exclusion criteria were previous ocular trauma, surgery or pseudoexfoliation. Surgery was carried under the care of 6 consultants between March and October 2006. A standard pupil dilation regimen of 1 drop of cyclopentolate 1% and phenylephrine 2.5% was used. Pupil diameters pre and post-dilation were measured by two observers (OH and SI) using a pupil gauge, in the same lighting conditions (mesopic). All patients underwent phacoemulsification. The surgeon was not masked to the type of AA the patient was using. A standard questionnaire (Figure 1) was filled in by the surgeon after the surgery. Data was recorded from this questionnaire and by review of hospital notes. All methods have followed the Tenets of the Declaration of Helsinki. Patients continued taking their regular AA medications as usual before the surgery.

Demographics and AA used were recorded. Outcome variables were pre- and post-dilation pupil size, and intraoperative evidence of IFIS (iris flaccidity, tendency of iris to prolapse and miosis during surgery). Peroperative complication rates were also recorded.

Data were stored and analyzed by Excel (2000; Microsoft Corporation, Redmond, WA). Differences between numerical data for pupil size were assessed by the unpaired Student two-tailed t-test. A P-value of less than 0.05 was considered statistically significant.

Results

Thirty-one patients (40 eyes) were included in this study. Mean age (\pm standard deviation [SD]) was 78 (\pm 7.4), and 58% were male and 42% were female. Only one patient was Asian and the rest were Caucasian.

Table 1 shows the use of alpha-blockers in these patients.

Pupil diameter

Pupil diameter means are shown in Table 2. There was no significant difference between the pre- and postdilation pupil sizes in the two groups (tamsulosin and nontamsulosin groups) (Table 2). There was no significant difference between diabetic and nondiabetic patients. However, the method used to measure pupil diameter in this study has

To be completed by surgeon.

Please answer these questions after the cataract surgery:

Date of surgery:.....	Right/ Left Phaco
1. Iris hooks used?	Yes/No
2. Other techniques used to dilate pupil? (eg, stretching / Healon-GV/ etc.)	Yes/No
Please Specify:.....	
3. Flaccid iris that undulates and billows in response to intraocular fluid currents during hydrodissection/ phaco/ I&A?	Yes/No
4. Iris prolapse towards phaco or side-port incisions?	Yes/No
5. Progressive intraoperative pupil constriction?	Yes/No
6. Other comments:.....	

Figure 1 Alpha-blockers and intraoperative floppy iris syndrome surgeon questionnaire.

Table 1 Alpha blocker treatment, indication, dosage, affinity to alpha receptor subtypes and gender

Medication	Number of patients (Number of eyes)	Male	Female	Indication for treatment	Daily dose	Relative affinity to α -receptor subtype
Doxazosin	15(18)	3	12	HTN	4–8 mg	$\alpha_{1A} = \alpha_{1B} = \alpha_{1D}$
Tamsulosin	9 (13)	9	0	BPH	0.4 mg	$\alpha_{1A} = \alpha_{1D} > \alpha_{1B}$
Indoramin	2 (4)	1	1	HTN	100 mg	$\alpha_{1A} = \alpha_{1B} = \alpha_{1D}$
Prazosin	2 (2)	2	0	HTN	5–10 mg	$\alpha_{1A} = \alpha_{1B} = \alpha_{1D}$
Alfuzosin	1 (1)	1	0	BPH	7.5 mg	$\alpha_{1A} = \alpha_{1B} = \alpha_{1D}$
Combination (Tamsulosin+ Doxazosin)	2 (2)	2	0	HTN + BPH	As above	
Total	31 (40)	18	13			

Abbreviations: BPH, benign prostatic hyperplasia; HTN, hypertension.

significant intra- and interobserver variability and this limits the reliability of our values. Furthermore, a larger number of patients are required to detect a statistically significant difference between pupil diameters in the two groups.

IFIS

Overall, 13 patients (14 eyes) showed some signs consistent with IFIS (Table 3) and (Figure 2). The majority of these patients (9 patients (10 eyes)) were on tamsulosin. The most frequent sign of IFIS was iris flaccidity; 11 of 14 cases, followed by iris prolapse 7 of 14 cases. In many cases intraoperative miosis was difficult to comment on as intraoperative intervention was used.

Tamsulosin

In the tamsulosin group (13 eyes), 9 eyes (69%) showed at least one of the signs of IFIS (Table 3). The majority (7 eyes) showed only one of the signs of IFIS and two eyes showed 2 signs. None of the tamsulosin eyes showed the full-blown syndrome (although iris intervention was used in several cases which would prevent all the signs of IFIS becoming manifest). Eight eyes in this group (62%) had some intraoperative intervention to minimize the effect of IFIS. Iris

Table 2 Mean pupil diameter (in millimeters) before and after dilation with cyclopentolate 1% and phenylephrine 2.5%

	Predilation Right eye	Predilation Left eye	Postdilation Right eye	Postdilation Left eye
Tamsulosin group	3.6 (± 1.3)	3.5 (± 1.3)	7.8 (± 1.1)	7.3 (± 0.9)
Nontamsu- losin group	3.5 (± 0.6)	3.6 (± 0.6)	7.1 (± 0.9)	7.2 (± 1.5)
P-value	0.655	0.915	0.095	0.692

hooks were used in 6 eyes and intracameral phenylephrine was used in 2 (including one patient as a precaution, who showed no signs of IFIS).

Nontamsulosin AA

In the doxazosin group (18 eyes), only 1 eye (6%) demonstrated the IFIS triad. The rest of the irides behaved normally intra-operatively. Interestingly, the two patients, who were taking prazosin, showed signs of IFIS and one of them needed intracameral phenylephrine to stabilize the iris. Only 1 eye (25%) in the indoramin group showed signs of IFIS that required insertion of iris hooks to minimize iris billowing. The only patient with a history of alfuzosin use in this series showed normal iris behavior intraoperatively.

Effect of simultaneous use of two alpha-blockers

Two patients were on both tamsulosin and doxazosin. One eye of one of these patients showed signs of IFIS.

Bilaterality of IFIS

Bilateral cataract surgery was undertaken in 9 patients (18 eyes) in this series. Only one patient showed signs of IFIS in both eyes and that patient was on tamsulosin. Four patients (62%) showed signs of IFIS in one eye only (2 on tamsulosin, 1 on doxazosin, and 1 on indoramin). Four patients did not show signs of IFIS in either eye (1 on tamsulosin, 2 on doxazosin, and 1 on indoramin) (Table 4).

Gender

Most patients who showed features of IFIS were male (92%). Only one female showed signs of IFIS (indoramin). All

Table 3 Patients who had features of intraoperative floppy iris syndrome

Age	Sex	Alpha-antagonist	DM	Iris flaccid	Iris prolapse	Intraoperative miosis	Intraoperative intervention
83	M	Doxazosin	N	Y	Y	Y	Nil
90	F	Indoramin	N	Y	N	Intraoperative intervention used	Iris Hooks
82	M	Prazosin	Y	Y	N	N	Nil
87	M	Prazosin	N	Y	N	Intraoperative intervention used	Intracameral Phenylphrine
73	M	Tamsulosin	N	Y	N	Intraoperative intervention used	Iris Hooks
75	M	Tamsulosin	N	Y	N	Intraoperative intervention used	Iris Hooks
88	M	Tamsulosin	N	N	Y	Intraoperative intervention used	Iris Hooks
74	M	Tamsulosin	N	Y	N	Intraoperative intervention used	Iris Hooks
87	M	Tamsulosin	N	Y	Y	N	Nil
73	M	Tamsulosin	N	N	Y	N	Nil
73	M	Tamsulosin	N	N	Y	N	Nil
77	M	Tamsulosin	N	Y	N	Intraoperative intervention used	Iris Hooks
85	M	Tamsulosin	N	Y	Y	Intraoperative intervention used	Intracameral Phenylphrine
70	M	Tamsulosin+doxazosin	Y	Y	Y	Y	Nil

Abbreviations: DM, Diabetes Mellitus; Y, yes; N, no.

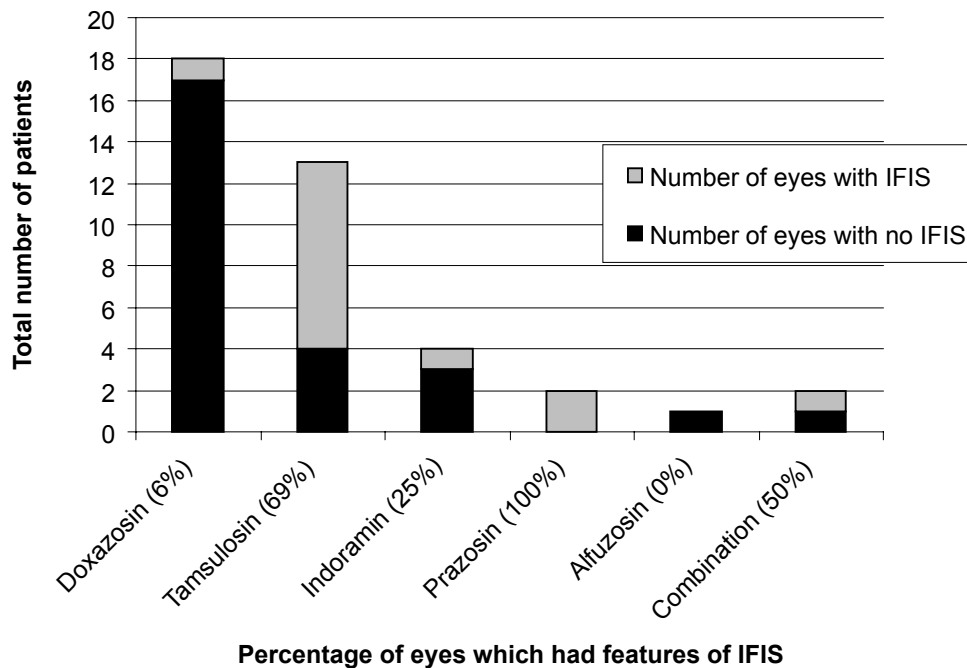

Figure 2 Incidence of intraoperative floppy iris syndrome (IFIS) with different alpha antagonists.

Table 4 Occurrence of intraoperative floppy iris syndrome (IFIS) in patients who had bilateral cataract surgery.

Medications	Bilateral IFIS	Unilateral IFIS	No signs of IFIS	Total number of patients
Tamsulosin	1	2	1	4
Doxazosin	0	1	2	3
Indoramin	0	1	1	2
Total	1	4	4	9

female patients were on doxazosin, except one who took indoramin (Table 1).

Diabetes mellitus

Two out of 13 (15%) patients with features of IFIS (one on prazosin and the other on combination of doxazosin and tamsulosin) had diabetes mellitus compared to 2/19 (10.5%) patients in the non-IFIS group. However, the number of subjects was too small to perform any meaningful statistical test.

Intraoperative complications

No significant complications were documented in our series.

Discussion

Our study confirms the association between tamsulosin and IFIS as was initially described (Chang and Campbell 2005a). Sixty-nine percent of eyes of patients on tamsulosin showed signs of IFIS which is similar to the incidence of 57% quoted by Chadha and colleagues (2007) but significantly less than the 100% risk quoted by Chang and Campbell (2005a) in their prospective study. The fact that 31% of eyes did not demonstrate any features of IFIS means that other cofactors (eg, physiological response to AA, pharmacodynamics, pharmacokinetics, systemic or ocular pathology) may play role in which patients get IFIS. IFIS cases could have been under-reported because of use of prophylactic intraoperative measures, short exposure to AA and different threshold of reporting IFIS by different surgeons. However, the rate of IFIS incidence in our study is similar to Chang's larger study, in which surgeons also were allowed to use intraoperative prophylactic measures.

Two recent studies have studied the effect of AA on pupil diameter. The first study showed that AA (alfuzosin, doxazosin, naftopidil, prazosin, tamsulosin, and terazosin) can inhibit the mydriatic effect of phenylephrine, *in vivo* in rabbits (Michel et al 2006). Moreover, this study showed that this inhibition can be achieved with AA doses very similar to those required to produce their desired therapeutic

effect on lowering the intraurethral pressure. Also in rabbits that did not receive phenylephrine, all AA induced miosis at considerably higher doses but tamsulosin was more potent than the others which could be attributed to its affinity to α_{1A} receptors. The second study looked at the effect of tamsulosin and alfuzosin effect on pupil diameter in humans. Pupil diameter decreased under mesopic and scotopic light after treatment with tamsulosin, but only scotopic pupil diameter decreased after treatment with alfuzosin (Altan-Yaycioglu 2007). Both drugs had no significant effect on dilated pupil measurements. In our study, there was no significant difference in the mesopic and dilated pupil diameter between the two groups (tamsulosin and other AA groups).

The association between IFIS and other commercially available AA (alfuzosin, doxazosin, indoramin, prazosin, and terazosin) is less clear due to the fact that these medications, with the exception of doxazosin, are less commonly used in clinical practice. There is one case report (Muqit and Menage 2006) and one case series (Chadha et al 2007) describing the association of IFIS with doxazosin. In our series, 4 out of 25 patients taking AA other than tamsulosin had features of IFIS. To our knowledge, this is the first study to show any association between IFIS and prazosin or indoramin. The numbers are small but may indicate a difference in the incidence of IFIS with different AA: both of the patients on prazosin had features of IFIS yet only one of 18 patients on doxazosin and one eye of two patients on indoramin had signs consistent with IFIS. The only patient on alfuzosin had stopped the drug a few months previously and did not have signs of IFIS. We did not have any patients on terazosin; however, in the Chadha and colleagues (2007) series there was one patient on this AA but they did not have IFIS.

Diabetes mellitus was slightly more prevalent in the IFIS group but we cannot comment on statistical significance due to the small numbers involved. Chadha and colleagues (2007) reported no evidence that diabetes contributes to features of IFIS although it was associated with small pupil. However, we did not find a significant difference in pupil size after dilation between diabetic and nondiabetic patients probably due to the small number of diabetic subjects.

There may be an important element of individual susceptibility to IFIS but is the occurrence of this syndrome consistent between eyes in any given individual? Interestingly, this does not seem to be the case. Of the four patients on tamsulosin undergoing bilateral cataract surgery, only one had IFIS in both eyes and two had IFIS in only one eye. Similarly, of the five patients on other alpha-blockers who underwent bilateral cataract surgery, the two who showed

features of IFIS had it in one eye only. This different behavior in the two eyes of the same patient has also been reported by other authors including Schwinn and Afshari (Manvikar and Allen 2006; Schwinn and Afshari 2006). It is difficult to explain given that individual susceptibility, drug kinetics, and drug dose would have been expected to be similar for both eyes. However, there could have been different surgical wound construction techniques and fluid flow mechanics since different surgeons have been involved and this could explain, in part, IFIS predisposition as a local event (Schwinn and Afshari 2006). Of the four patients who had bilateral cataract surgery and unilateral IFIS, 2 showed signs of IFIS in the first eye and 2 in the second. In all 4, the fellow eye showed no features of IFIS during surgery and required no prophylactic measures. These findings suggest that surgeons should be aware of the possible occurrence of IFIS in second eye surgery of patients on all types of AA even if there were no IFIS features in the first eye.

It is also of interest that only one of the two patients on combined tamsulosin and doxazosin treatment showed features of IFIS. There have been no previous reports regarding the occurrence of IFIS in patients receiving combinations of AA. However, the numbers are too small to reach any conclusion.

Some authors have suggested stopping AA before elective cataract surgery to reduce the risk of complications due to IFIS (Manvikar and Allen 2006; Schwinn and Afshari 2006). A recent survey reported that 68% of consultants in the UK had patients discontinue tamsulosin preoperatively, but they found no consistent benefit from this protocol (Nguyen 2007). In our series, all patients continued their AA treatment and there were no intraoperative complications. This is most likely due to the use of intraoperative measures (eg, iris hooks and intracameral phenylephrine) to limit the effect of IFIS features which is in agreement with other authors (Manvikar and Allen 2006; Nguyen 2007). Intraoperative prophylactic measures in our study were performed at the beginning of surgery which could have influenced the number of reported IFIS cases and their severity. However, in 8 of 14 eyes which developed IFIS, prophylactic measures were used but iris flaccidity and prolapse were still observed in some of these cases to make diagnosis of IFIS possible. Intraoperative measures were used only in 4 of 26 eyes which did not have IFIS.

The major limitations in our study include the factor that a number of different surgeons were involved who may have had different thresholds for diagnosing the features of IFIS. However, the fact that our IFIS incidence in the tamsulosin group is similar to the incidence quoted in the literature

suggests that we were diagnosing IFIS appropriately. Also, surgeons were allowed to use intraoperative prophylactic measures against IFIS which could have led to masking of IFIS signs in some patients. Again, however, the fact that our IFIS incidence in the tamsulosin group is similar to the literature suggests that this was not a problem. Another limitation was that the surgeon was not masked to the type of AA. This could have resulted in detection bias in the non-tamsulosin group because of a lower threshold for reporting IFIS in association with AA other than tamsulosin.

Other confounding factors can influence the occurrence of IFIS such as the duration of AA therapy. The preoperative questionnaire was taken at least four weeks before surgery. The actual duration of therapy was not included in our questionnaire. However, the actual minimum duration of exposure to AA that is required to cause IFIS is not known yet. This may explain the fact that not all patients on an AA developed IFIS. However, a recent report found that IFIS can happen after 2 weeks of starting tamsulosin treatment (Chang et al 2007). Finally, co-existing systemic illnesses other than diabetes (eg, cardiovascular diseases, autonomic nervous dysfunction) and other systemic medications that could have some side effects on iris behavior can influence IFIS presentation.

In conclusion, the trends suggest that a larger study into the incidence of IFIS in patients on alpha-blockers other than tamsulosin and doxazosin is warranted. In the meantime, all surgeons should be aware of the possible occurrence of IFIS in one of both eyes of any patient on AA.

Disclosure

The authors report no conflicts of interest in this work.

References

- Altan-Yaycioglu R, Yaycioglu O, Gul U, et al. 2007. The effects of two systemic alpha1-adrenergic blockers on pupil diameter: a prospective randomized single-blind study. *Naunyn Schmiedebergs Arch Pharmacol*, 375:199–203.
- Chadha V, Borooha S, Tey A, et al. 2007. Floppy iris behaviour during cataract surgery: associations and variations. *Br J Ophthalmol*, 91:40–2.
- Chang DF, Campbell JR. 2005a. Intraoperative floppy iris syndrome associated with tamsulosin. *J Cataract Refract Surg*, 31:664–73.
- Chang DF, Campbell JR. 2005b. Reply: Intraoperative floppy iris syndrome associated with tamsulosin [letter]. *J Cataract Refract Surg*, 31:2241.
- Chang DF, Osher RH, Wang L, et al. 2007. Prospective multicenter evaluation of cataract surgery in patients taking tamsulosin (flomax). *Ophthalmology*, 114:957–64.
- Manvikar S, Allen D. 2006. Cataract surgery management in patients taking tamsulosin staged approach. *J Cataract Refract Surg*, 32:1611–14.
- Michel MC, Okutsu H, Noguchi Y, et al. 2006. In vivo studies on the effects of alpha1-adrenoceptor antagonists on pupil diameter and urethral tone in rabbits. *Naunyn Schmiedebergs Arch Pharmacol*, 372:346–53.

- Muqit MM, Menage MJ. 2006. Intraoperative floppy iris syndrome [letter]. *Ophthalmology*, 113:1885–6.
- Nguyen DQ, Sebastian RT, Kyle G. 2007. Surgeon's experiences of the intraoperative floppy iris syndrome in the United Kingdom. *Eye*, 21:443–4.
- Parssinen O. 2005. The use of tamsulosin and iris hypotony during cataract surgery. *Acta Ophthalmol Scand*, 83:624–6.
- Schwinn DA, Afshari NA. 2005. α 1-Adrenergic antagonists and floppy iris syndrome: tip of the iceberg? *Am J Ophthalmol*, 112:2059–60.
- Schwinn DA, Afshari NA. 2006. Alpha(1)-Adrenergic receptor antagonists and the iris: new mechanistic insights into floppy iris syndrome. *Surv Ophthalmol*, 51:501–12.
- Settas G, Fitt AW. 2006. Intraoperative floppy iris syndrome in a patient taking alfuzosin for benign prostatic hypertrophy. *Eye*, 20:1431–2.

