89Zr-cetuximab PET imaging in patients with advanced colorectal cancer

Catharina Willemien Menke-van der Houven van Oordt^{1,*}, Elske C. Gootjes^{1,*}, Marc C. Huisman², Danielle J. Vugts², Chantal Roth¹, Anne Marije Luik¹, Emma R. Mulder², Robert C. Schuit², Ronald Boellaard², Otto S. Hoekstra², Guus AMS van Dongen², Henk M.W. Verheul¹

Correspondence to:

Henk M.W. Verheul, e-mail: h.verheul@vumc.nl

Keywords: immunoPET, cetuximab, colorectal cancer, ⁸⁹zirconium, treatment selection

Received: April 23, 2015 **Accepted:** July 10, 2015 **Published:** July 23, 2015

ABSTRACT

Monoclonal antibodies (mAbs) against the epidermal growth factor receptor (EGFR) are used in the treatment of advanced colorectal cancer (mCRC). Approximately 50% of patients benefit despite patient selection for RAS wild type (wt) tumors. Based on the hypothesis that tumor targeting is required for clinical benefit of anti-EGFR treatment, biodistribution and tumor uptake of 89Zr-cetuximab by Positron Emission Tomography (PET), combining the sensitivity of PET with the specificity of cetuximab for EGFR was evaluated. Ten patients with wt K-RAS mCRC received 37 ± 1 MBq 89Zr-cetuximab directly (<2 h) after the first therapeutic dose of cetuximab. PET-scans were performed from 1 hour to 10 days post injection (p.i.). Biodistribution was determined for blood and organs. Uptake in tumor lesions was quantified by Standardized Uptake Value (SUV) and related to response. In 6 of 10 patients 89Zr-cetuximab uptake in tumor lesions was detected. Four of 6 patients with 89Zr-cetuximab uptake had clinical benefit, while progressive disease was observed in 3 of 4 patients without 89Zr-cetuximab uptake. Taken together, tumor uptake of 89Zr-cetuximab can be visualized by PET imaging. The strong relation between uptake and response warrants further clinical validation as an innovative selection method for cetuximab treatment in patients with wt RAS mCRC.

INTRODUCTION

Systemic treatment for patients with RAS wild type (wt) colorectal cancer (mCRC) includes anti– epidermal growth factor receptor (EGFR) monoclonal antibody (mAb) treatment with either cetuximab or panitumumab as monotherapy or in combination with chemotherapy [1]. Binding of anti-EGFR mAb prevents ligand binding to its receptor, induces receptor internalization and causes inhibition of the receptor tyrosine kinase activity, thereby interfering with cell growth, differentiation, proliferation, apoptosis and cellular invasiveness [2]. Selection of patients who will benefit from this therapy remains an area of ongoing research. Patients with mCRC harboring a K-RAS mutation [3–5] or N-RAS mutation [6] do

not respond to anti-EGFR treatment. However, despite selection based on mutational status, clinical benefit (complete or partial resonse and stable disease according to RECIST 1.1) to single agent cetuximab is observed in approximately half of the patients with wt RAS mCRC [6]. Additional mutations (such as BRAF) may play a role, but have not proven to be definitive biomarkers for response [7]. Variability in pharmacokinetics of the antibody may also play a role in its clinical efficacy. It can be influenced by the expression level of the antigen throughout the body in addition to the expression level in tumor lesions. EGFR is highly expressed on hepatocytes, possibly leading to sequestration of anti-EGFR mAbs in normal liver tissue. This may result in insufficient circulating anti-EGFR mAbs to reach tumor lesions,

¹Dept of Medical Oncology, VU University Medical Center, Amsterdam, The Netherlands

²Dept of Radiology and Nuclear Medicine, VU University Medical Center, Amsterdam, The Netherlands

^{*}These authors have contributed equally to this work

prohibiting antitumor activity. Cetuximab through levels correlate with progression free survival, supporting the hypothesis that cetuximab availability is crucial for its antitumor activity [8]. The observation that increased skin toxicity is associated with a favorable response might also be explained by higher levels of circulating mAb. Indeed, dose escalation based on the level of skin toxicity showed a possible avenue for improved efficacy [9].

We hypothesize that response to treatment is dependent on uptake of cetuximab in tumor lesions. Differences in biodistribution and tumor uptake of the antibody can be evaluated by immunoPET imaging as demonstrated by successful proof-of-principle studies in humans [10, 11]. The half life of the radiotracer ⁸⁹Zr (t_{1/2} = 78.4 h) matches the biological half-life of intact antibodies with slow kinetics like cetuximab. In a preclinical study with tumor-bearing mice, ⁸⁹Zr-cetuximab uptake was demonstrated in EGFR-positive tumors. ⁸⁹Zr-cetuximab uptake did not correlate with EGFR expression levels, implying that pharmacokinetic and pharmacodynamic factors might influence cetuximab accumulation in the tumor [12].

We performed ⁸⁹Zr-cetuximab PET imaging in patients with wt K-RAS mCRC with an indication for anti-EGFR mAb monotherapy to investigate biodistribution and tumor uptake as well as to establish the optimal scanning time point to visualize tumor targeting. Most importantly, we evaluated whether uptake on ⁸⁹Zr-cetuximab PET imaging can discriminate between patients responding to treatment with cetuximab versus non-responding patients.

RESULTS

Ten patients with wt K-RAS mCRC and an indication for cetuximab monotherapy were enrolled. A table with patient characteristics is available online (S2).

No ⁸⁹Zr-cetuximab related toxicity was reported. Only known adverse events to cetuximab were observed, such as skin toxicity, hypomagnesaemia and infusion related reactions, none exceeding grade 2.

Whole body (WB) images, acquired at consecutive time points after administration of 89Zr-cetuximab (Figure 1 Timeline), showed radioactivity in blood pool, liver, kidney, spleen, intestine and bone marrow. We observed no visible uptake in the skin (Figure 2). The % injected dose (ID) (decay corrected) in spleen, kidneys and lungs as well as blood pool decreased in time. In liver, the %ID increased during the first two days, after which uptake plateaued at approximately 23% of ID (SD 4%) (Figure 3), with a marked increase in organ to blood pool ratio. Radioactivity concentration as measured in the blood samples correlated well with the image derived input ($R^2 = 0.97$; S3). At day 6 p.i. the total radioactivity retrieved from the WB PET images had decreased by 18.5% compared to the first scan due to gastrointestinal excretion, as no excretion via the bladder was observed.

In 6 out of 10 patients, target lesions were visually assessed positive for 89Zr-cetuximab uptake. Figure 4A and 4B shows examples of visible 89Zr uptake in a metastatic lesion of the iliac bone (patient 8) and the lung (patient 10). In Figure 4C, another lung lesion in patient 10 shows no uptake. Most tumor lesions showed increasing uptake in time, indicating accumulation of cetuximab. SUV_{peak} of these lesions varied between 2.2-7.5 on day 6 p.i.. Figure 4D illustrates the photopenic aspect of liver metastases within normal liver tissue accumulating high amounts of 89Zr-cetuximab. Two of the 3 patients who were scanned at day 10 p.i. had visible 89 Zr-cetuximab uptake. SUV $_{\rm peak}$ at day 10 increased compared to day 6 in patient 8 (from 7.3 to 10.3), but was comparable in patient 6 (3.17 and 3.36, Figure 4E Due to the physical half-life of 89Zr, image quality deteriorated over time, making day 6 p.i. the optimal scanning time

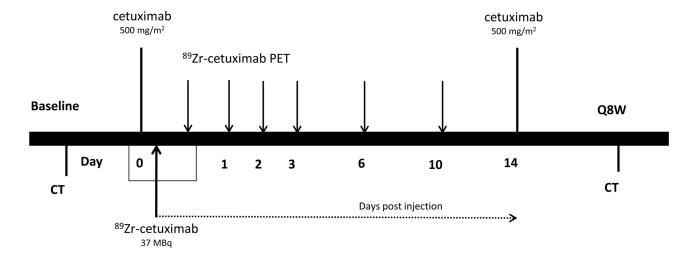

Figure 1: Timeline.

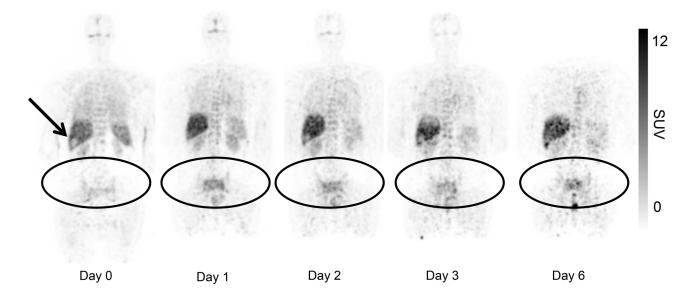

Figure 2: Uptake of ⁸⁹**Zr-cetuximab in patient 3 with tumor lesions in the pelvis and sacral bone.** Presented images are with equal SUV max (decay corrected). Visual inspection shows uptake in normal organs which is decreasing over time. ⁸⁹Zr-cetuximab is sequestered in liver, a relatively photopenic lesion is observed at the site of a liver metastasis (arrow). Accumulation of ⁸⁹Zr-cetuximab over time is demonstrated in the tumor lesions. On the last scan a rectal hotspot with excreted ⁸⁹Zr in feces is seen. Due to positioning of the patient in the scanner the head and neck region is not visible in this plane.

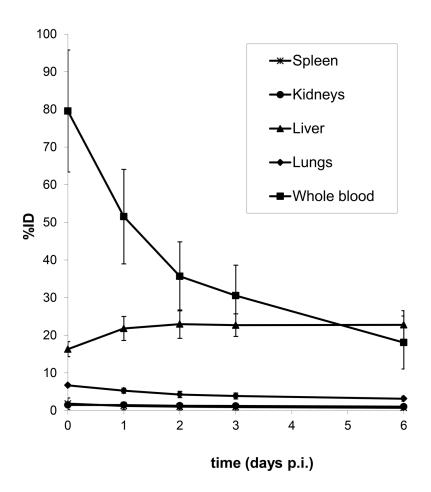

Figure 3: Biodistribution (%ID) of 89 Zr-cetuximab as a function of time (days p.i.) for kidney, liver, lung, spleen and whole blood. Data are image derived and decay corrected. Error bars denote the standard deviation. (n = 7)

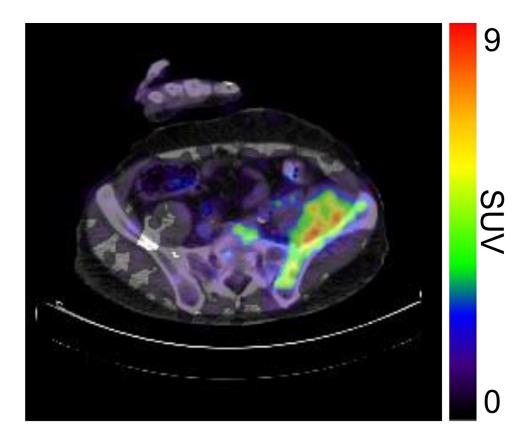

Figure 4A: 89Zr-cetuximab PET scan of patient 8 at day 6 p.i. with visible uptake in tumor lesion in the left iliac bone.

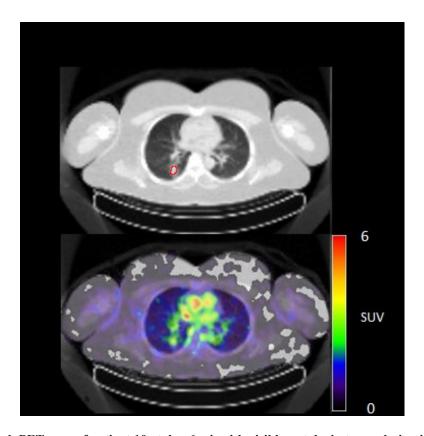

Figure 4B: ⁸⁹Zr-cetuximab PET scan of patient 10 at day 6 p.i. with visible uptake in tumor lesion in the lower lobe of the right lung and low accumulation in surrounding healthy lung tissue.

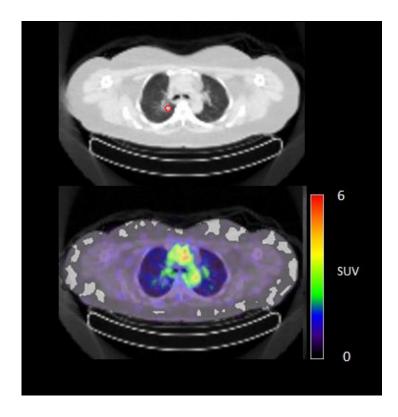

Figure 4C: ⁸⁹Zr-cetuximab PET scan of patient 10 at day 6 p.i. without visible uptake in tumor lesion in the upper lobe of the right lung.

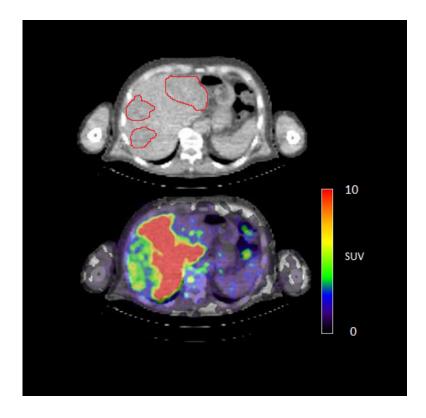

Figure 4D: ⁸⁹Zr-cetuximab PET scan of patient 3 at day 6 p.i. illustrating high accumulation in healthy liver with relative photopenic area's in metastases.

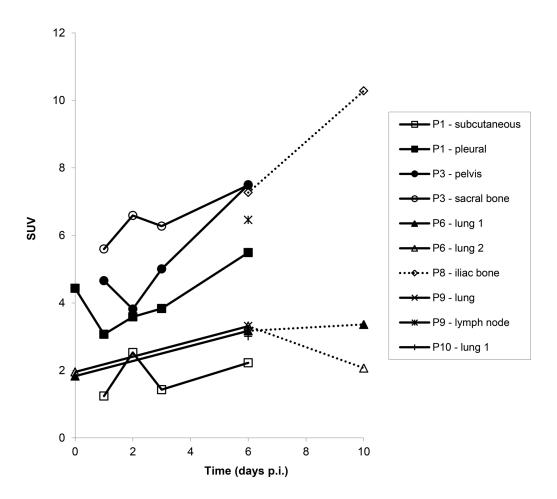

Figure 4E: SUV_{neak} calculated for tumor lesions with visible 89Zr-cetuximab uptake at sequential scanning time points.

point. Visually negative tumor sites had SUV_{mean} of 1.0–1.9 at day 6 p.i. (Figure 5).

The majority of patients had 2 evaluable lesions and in all but one patient, ⁸⁹Zr-cetuximab tumor uptake was either present or absent in both lesions. Five patients had stable disease according to RECIST 1.1. Of 6 patients with visible tumor uptake of ⁸⁹Zr-cetuximab, 4 experienced meaningful clinical benefit. Three of 4 patients without visible uptake had progressive disease at first evaluation at 8 weeks after start of treatment (Table 1).

DISCUSSION

We evaluated ⁸⁹Zr-cetuximab PET imaging in patients with wt K-RAS mCRC and found tumor uptake of ⁸⁹Zr-cetuximab in 6 out of 10 patients of whom 4 had clinical benefit of cetuximab treatment (Table 1). Based on the design of this clinical trial in which we expected uptake in ≥1 of 10 or ≤7 of 10 patients (power >90%, type I error <5%), our results indicate that tumor uptake of ⁸⁹Zr-cetuximab may be used to predict clinical benefit of cetuximab in patients with wt K-RAS mCRC, which should be further validated in a larger cohort of patients.

Previously, a dosimetry study of ^{99m}Tc-C225 (= cetuximab) in patients with squamous cell carcinoma of the head and neck showed reasonable dosimetric properties, however, tumor uptake was not evaluated in this trial [13].

In order to optimally reflect the biodistribution of the mAb in patients, immediate binding of the labeled mAb to easy accessible non tumor sites, e.g. liver, should be minimized. A study evaluating ¹¹¹In-C225 in patients with squamous cell lung carcinoma showed that liver sequestration of ¹¹¹In -C225 decreased from 32 to 21.6 %ID with increasing dose of unlabeled C225 (up to 300 mg). Furthermore, increasing doses of unlabeled C225 resulted in higher tumor uptake of ¹¹¹In-C225 [14]. Similar results were obtained with ⁸⁹Zr-trastuzumab directed against HER2. In trastuzumab-naive patients administration of only 10 mg unlabeled trastuzumab resulted in a relatively high uptake in the liver, whereas imaging characteristics were optimal when 50 mg unlabeled trastuzumab was administered [11].

As a proof of principle, we administered a scouting dose of 0,1 mg ⁸⁹Zr-cetuximab before the unlabeled therapeutic dose of cetuximab in three patients. In blood samples taken 2 and 3 hours after administration of the

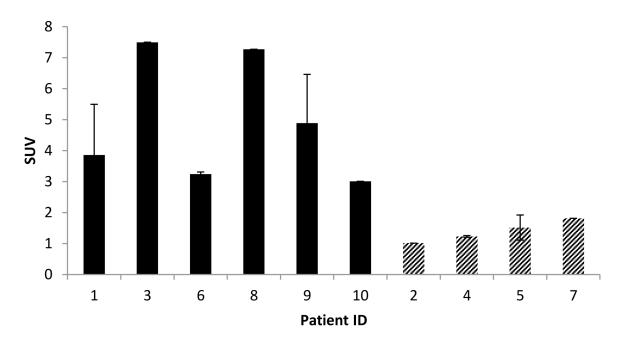

Figure 5: Average SUV_{peak} of target lesions on day 6 p.i. Filled bars represent patients with visible ⁸⁹Zr-cetuximab uptake, dashed bars represent lesions with no visible uptake. Patient ID based on chronological order of inclusion.

Table 1: 89Zr-cetuximab uptake in extrahepatic target lesions

Patient	Extrahepatic target lesions	89Zr uptake	Clinical benefit
1	Pleura	+	_
	Subcutaneous	+	
2	Lymphnode	_	-
	Lung	_	
3	Pelvic bone	+	+
	Sacral bone	+	
4	Adrenal gland	_	+
	Soft tissue	_	
5	Adrenal gland	_	-
	Lymph node	_	
6	Lung (1)	+	-
	Lung (2)	+	
7	Primary tumor	_	_
8	Iliac bone	+	+
9	Lymph node	+	+
	Lung	+	
10	Lung	+	+
	lung	_	

scouting dose, only <10 %ID ⁸⁹Zr-cetuximab could be detected. However, by administration of the therapeutic dose of 500 mg/m² cetuximab before the labeled fraction,

sufficient ⁸⁹Zr-cetuximab was found in the blood pool for tumor targeting (80% ID, see Figure 2). In addition, the half life of ⁸⁹Zr-cetuximab if co-administered with the

therapeutic dose, is comparable to unlabeled cetuximab, indicating that in our model ⁸⁹Zr-cetuximab reflects biodistribution of unlabeled cetuximab.

Tumor uptake was initially evaluated by visual assessment, which implies contrast with background activity. The optimal scanning time point appears to be day 6 p.i., which is in line with literature and our expectations, based on the $t\frac{1}{2}$ of ^{89}Zr [10]. The subsequently calculated SUV_{peak} at day 6 p.i. can discriminate between lesions with and without visible uptake (Figure 5) and suggests that a cut-off SUV_{peak} could be helpful in the determination of specific uptake versus background activity. Because a significant amount of the ID of 89Zr-cetuximab accumulated in the liver, hepatic metastases - although large enough for imaging purposes (diameter 4–14cm) - were unsuitable to evaluate tumor uptake as spill-over from uptake in adjacent normal liver tissue hampered adequate uptake evaluation of tumor sites. In addition, many large lesions have central necrosis with only a rim of viable tumor tissue, which is located immediately adjacent to healthy liver tissue accumulating very high levels of ⁸⁹Zr cetuximab. As liver is a common metastatic site of mCRC, we have attempted to quantify uptake in hepatic metastases. In 6 target lesions in 5 patients we observed transient accumulation of 89Zr-cetuximab with highest levels at day 2 pi showing a comparable pattern as healthy liver tissue (data not shown). As the uptake pattern largely followed normal liver tissue, quantification of hepatic lesions seems to be unreliable due to spill-over of adjacent liver tissue. With the liver being a common metastatic site of mCRC this can limit the use of 89Zr-cetuximab as a treatment selection tool.

The data in this study are too limited to draw conclusions on the correlation between blood concentration, liver uptake, tumor targeting and response. However, three patients who did not show uptake had progressive disease at first response evaluation. One could postulate that insufficient cetuximab was available for uptake in tumor lesions due to sequestration in the liver or other EGFR expressing organs. For example, one patient who had no visible $^{89}\text{Zr-cetuximab}$ uptake in target tumor lesions, had rather high liver uptake (29.0 %ID, average all patients 22.8 \pm 3.5 %ID) and relatively low plasma levels at day 6 p.i. (10.0 %ID, average all patients 18.1 \pm 6.5 %ID) suggesting possible inadequate availability in tumor tissue.

Of 6 patients showing ⁸⁹Zr-cetuximab uptake, 4 had clinical benefit. When comparing patient 6, 9 and 10 who all had lung metastases showing uptake, only patient 9 and 10 had clinical benefit. The lack thereof for patient 6 may be due to the multiple lines of previous therapy including radiotherapy on the lung metastases compared to 1–2 previous lines of therapy for the other two patients leading to a potential difference in tissue architecture and cellular content of these lesions. The absence of response may also be due to N-RAS or other mutations, however, unfortunately no adequate

tumor material was available for further assessment of the mutational status in these patients. One patient had clinical benefit, although ⁸⁹Zr-cetuximab uptake could not be visualized. Possibly, the amount of cetuximab that reached the tumor was insufficient for visual assessment, but did induce anti-tumor activity, for example by antibody-dependent cell-mediated cytotoxicity [15]. For 7 patients with two lesions available for quantification only patient 10 showed heterogeneous uptake of ⁸⁹Zr-cetuximab (Figure 4B and 4C). Although all lesions in this patient showed response to treatment, one of the lung lesion did not show visible uptake of ⁸⁹Zr cetuximab. This might be caused by a difference in size, the negative lesion is smaller compared to the others and thereby relatively unfavorable for ⁸⁹Zr PET imaging.

In conclusion, PET-imaging with ⁸⁹Zr-cetuximab is feasible. Despite relatively high liver uptake, variable tumor uptake can be demonstrated in extra-hepatic metastases of patients with wt K-RAS colorectal carcinoma by visual assessment of ⁸⁹Zr-cetuximab PET scans. The optimal scanning time point appears to be at day 6 post radiotracer injection. With 6 of 10 patients showing uptake, statistical conditions were met for ⁸⁹Zr-cetuximab imaging to qualify as a potential treatment selection tool, however additional data are needed to confirm this

We are currently investigating whether tumor uptake on ⁸⁹Zr-cetuximab PET scan could guide dose escalation to improve the clinical response (NCT02117466). Ultimately, we aim to develop a PET-imaging guided tool to select patients who could benefit from cetuximab treatment.

MATERIALS AND METHODS

Patients

Patients with histologically proven exon 2 K-RAS wt mCRC, were eligible if they had progressive disease after standard first and second line treatment (fluoropyrimidines, oxaliplatin and irinotecan) or had contra-indications to these agents. Only K-RAS exon 2 mutations were tested prior to inclusion because the trial was started prior to the publication on the importance of other K-RAS or N-RAS mutations [6]. Eligible patients had ECOG of 0-2, a life expectancy of at least 12 weeks, good end-organ function, and one or more measureable lesion outside the liver according to RECIST 1.1. Prior anti-EGFR therapy as well as skin conditions interfering with EGFR inhibition were exclusion criteria amongst others. The study (NCT01691391) was reviewed and approved by the Central Committee on Research Involving Human Subjects of the Netherlands and the Medical Research Ethics Committee of the VU University Medical Center, the Netherlands. All patients gave written informed consent prior to any study specific procedures.

89Zr-cetuximab

⁸⁹Zr has been produced and purified as described before and is coupled to mAbs via the bifunctional chelate desferal (Df), [16, 17] which has been safely used in the clinic before [10]. ⁸⁹Zr-cetuximab is produced in compliance with current Good Manufacturing Practice at the VU University Medical Center. The procedures for radiolabeling of cetuximab with ⁸⁹Zr have been validated with respect to the final quality of the prepared conjugate. Details can be found in supplementary data online (S1).

Treatment with cetuximab

Patients were treated with 500 mg/m² cetuximab administered intravenously every two weeks. Adverse events were graded according to CTCAE v4. Tumor response was analyzed every 8 weeks according to RECIST 1.1 (Figure 1). Treatment was ended in case of unacceptable adverse events, worsening symptoms of disease, clinical or radiological disease progression, request by the patient or death.

89Zr-cetuximab PET

Within 2 hours after the first administration of 500 mg/m² unlabeled cetuximab, 10 mg of 89Zr-cetuximab (37 ± 1 MBq) was injected. The injected dose 89Zr (MBq) was corrected for residual activity in the syringe and needle. Whole-body (WB) PET scans (mid-femur-skull vertex) were acquired 1–2 hours and 1, 2, 3 and 6 days post injection (p.i.) in 7 patients and 6 and 10 days p.i. in 3 patients (Figure 1). At every scanning time point, venous blood samples were taken for pharmacokinetic purposes. A 35 mAs low-dose (LD) CT scan was acquired for attenuation correction and localization purposes. PET scans consisted of 10–12 bed positions, of 5 min each. PET data were corrected for dead time, scatter, randoms, decay, and tissue attenuation and reconstructed according to Makris et al [18].

An [18F]-FDG PET/CT was performed at baseline to identify target lesions. 89Zr-cetuximab PET images were visually assessed for 89Zr-cetuximab uptake in target lesions. Images were evaluated by a nuclear medicine physician (OSH) and a medical oncologist (CWM). During the first reading session the nuclear medicine physician was blinded for clinical information on target lesion distribution. Tumors were scored as either positive or negative for 89Zr-cetuximab uptake by consensus, as a function of tracer uptake versus direct background.

Quantification of uptake

For quantification of radiotracer accumulation in organs, regions of interest (ROI) were drawn manually on the ⁸⁹Zr-cetuximab PET images or the co-registered LD CT scan if organ delineation was unclear on PET. Average

activity concentration (AC) was measured and percentage of injected dose (%ID) was calculated. Image derived AC in the blood pool was calculated from fixed-size ROI (total volume ~1.6 mL) placed in the middle of the aortic arch on LD CT, on 5 consecutive planes. AC was measured and %ID was calculated based on estimated blood volume.

Radiotracer accumulation in tumors was calculated by drawing ROIs on the PET images and Standardized Uptake Value (SUV) corrected for body weight was calculated from the measured AC. In tumors with visible uptake, SUV_{peak} was calculated [18, 19]. For tumor lesions without visible uptake, an average background activity was measured in a 5 cm diameter ROI in the area of the tumor lesion and SUV_{mean} was calculated. WB ROIs were drawn to calculate the total activity measured in the acquired PET images. Total activity measured on day 6 p.i. was compared to the activity at 1 hr p.i. to evaluate excretion of ⁸⁹Zr-cetuximab. AC was corrected for decay between the time of injection and the start time of the scan.

Statistics

Based on the clinical benefit rate of single agent therapy with cetuximab in wt K-RAS patients and the assumption that uptake is related to response, we hypothesized that 40% of patients would show 89 Zr-cetuximab uptake in tumor lesions [3–5]. If this is correct, we expected uptake in ≥ 1 of 10 or ≤ 7 of 10 patients (power $\geq 90\%$, type I error $\leq 5\%$).

ACKNOWLEDGMENTS

Not applicable.

CONFLICTS OF INTEREST

The authors have declared no conflicts of interest.

GRANT SUPPORT

Not applicable.

REFERENCES

- Vale CL, Tierney JF, Fisher D, Adams RA, Kaplan R, Maughan TS, Parmar MK, Meade AM. Does anti-EGFR therapy improve outcome in advanced colorectal cancer? A systematic review and meta-analysis. Cancer Treat Rev. 2012; 38:618–625.
- Heinemann V, Stintzing S, Kirchner T, Boeck S, Jung A. Clinical relevance of EGFR- and KRAS-status in colorectal cancer patients treated with monoclonal antibodies directed against EGFR. Canc Treat Rev. 2009; 35:262–271.
- 3. Khambata-Ford S, Garrett CR, Meropol NJ, Basik M, Harbison CT, Wu S, Wong TW, Huang X,

- Takimoto CH, Godwin AK, Tan BR, Krishnamurthi SS, Burris HA 3rd, Poplin EA, Hidalgo M, Baselga J, Clark EA, Mauro DJ. Expression of epiregulin and amphiregulin and K-ras mutation status predict disease control in metastatic colorectal cancer patients treated with cetuximab. J Clin Oncol. 2007; 25:3230–3237.
- Karapatis CS, Khambata-Ford S, Jonker DJ, O'Callaghan CJ, Tu D, Tebbutt NC, Simes RJ, Chalchal H, Shapiro JD, Robitaille S, Price TJ, Shepherd L, Au HJ, Langer C, Moore MJ, Zalcberg JR. K-ras mutations and benefit from cetuximab in advanced colorectal cancer. N Engl J Med. 2008; 359:1757–1765.
- De Roock W, Piessevaux H, De Schutter J, Janssens M, De Hertogh G, Personeni N, Biesmans B, Van Laethem JL, Peeters M, Humblet Y, Van Cutsem E, Tejpar S. KRAS wild-type state predicts survival and is associated to early radiological response in metastatic colorectal cancer treated with cetuximab. Ann Oncol. 2008; 19:508–515.
- 6. Douillard JY, Oliner KS, Siena S, Tabernero J, Burkes R, Barugel M, Humblet Y, Bodoky G, Cunningham D, Jassem J, Rivera F, Kocákova I, Ruff P, Błasińska-Morawiec M, Šmakal M, Canon JL, Rother M, Williams R, Rong A, Wiezorek J, Sidhu R, Patterson SD. Panitumumab-FOLFOX4 treatment and RAS mutations in colorectal cancer. N Engl J Med. 2013; 369:1023–1034.
- De Roock W, Claes B, Bernasconi D, De Schutter J, Biesmans B, Fountzilas G, Kalogeras KT, Kotoula V, Papamichael D, Laurent-Puig P, Penault-Llorca F,Rougier P, Vincenzi B, et al. Effects of KRAS, BRAF, NRAS, and PIK3CA mutations on the efficacy of cetuximab plus chemotherapy in chemotherapy-refractory metastatic colorectal cancer: a retrospective consortium analysis. Lancet Oncol. 2010; 11:753–762.
- Azzopardi N, Lecomte T, Ternant D, Boisdron-Celle M,Piller F, Morel A, Gouilleux-Gruart V, Vignault-Desvignes C, Watier H, Gamelin E, Paintaud G. Cetuximab pharmacokinetics influences progression-free survival. Clin Cancer. 2011; 17:6329–6337.
- Van Cutsem E, Tejpar S, Vanbeckevoort D, Peeters M, Humblet Y, Gelderblom H, Vermorken JB, Viret F, Glimelius B, Gallerani E, Hendlisz A, Cats A, Moehler M, et al. Intrapatient cetuximab dose escalation in metastatic colorectal cancer according to the grade of early skin reactions: the randomized EVEREST study. J Clin Oncol. 2012; 30:2861–2868.
- 10. Borjesson PK, Jauw YWS, Boellaard R, de Bree R, Comans EF, Roos JC, Castelijns JA, Vosjan MJ, Kummer JA, Leemans CR, Lammertsma AA, van Dongen GA. Performance of immune-positron emission tomography with zirconium-89-labeled chimeric

- monoclonal antibody U36 in the detection of lymph node metastasis in head and neck cancer patients. Clin Canc Res. 2006; 12:2133–2140.
- Dijkers EC, Oude Munnink TH, Kosterink JG, Brouwers AH, Jager PL, de Jong JR, van Dongen GA, Schröder CP, Lub-de Hooge MN, de Vries EG. Biodistribution of 89Zr-trastuzumab and PET imaging of HER2-positive lesions in patients with metastatic breast cancer. Clin Pharmacol Ther. 2010; 87:586–592.
- Aerts HJWL, Dubois L, Perk L, Vermaelen P, van Dongen GA, Wouters BG, Lambin P. Disparity between *in vivo* EGFR expression and 89Zr-labeled cetuximab uptake assessed with PET. J Nucl Med. 2009; 50:123–151.
- Schechter NR, Wendt RE, Yang DJ, Azhdarinia A, Erwin WD, Stachowiak AM, Broemeling LD, Kim EE, Cox JD, Podoloff DA, Ang KK. Radiation Dosimetry of 99mTc-Labeled C225 in Patients with Squamous Cell Carcinoma of the Head and Neck. J Nucl Med. 2004; 45:1683–1687.
- 14. Divgi CR, Welt S, Kris M, Real FX, Yeh SD, Gralla R, Merchant B, Schweighart S, Unger M, Larson SM, J. Mendelsohn. Phase I and imaging trial of indium 111-labeled anti-Epidermal Growth Factor Receptor monoclonal antibody 225 in patients with squamous cell lung carcinoma. J natl cancer institute. 1991; 83:97–104.
- 15. Bibeau F, Lopez-Crapez E, Di Fiore F, Thezenas S, Ychou M, Blanchard F, Lamy A, Penault-Llorca F, Frébourg T, Michel P, Sabourin JC, Boissière-Michot F. Impact of FcRIIa-FcRIIIa polymorphisms and KRAS mutations on the clinical outcome of patients with metastatic colorectal cancer treated with cetuximab plus irinotecan. J Clin Oncol. 2009; 27:1122–1129.
- Verel I, Visser GW, Boellaard R, Stigter-van Walsum M, Snow GB, van Dongen GA. 89Zr immuno-PET: comprehensive procedures for the production of 89Zr labeled monoclonal antibodies. J Nucl Med. 2003; 44:1271–1281.
- Lindmo T, Boven E, Cuttitta F, Fedorko J, Bunn PA Jr. Determination of the immunoreactive fraction of radiolabeled monoclonal antibodies by linear extrapolation to binding at infinite antigen excess. J Immunol Methods. 1984; 72:77–89.
- 18. Makris NE, Boellaard R, Visser EP, de Jong JR, Vanderlinden B, Wierts R, van der Veen BJ, Greuter HJ, Vugts DJ, van Dongen GA, Lammertsma AA, Huisman MC. Multi-center harmonization of 89Zr PET/CT performance. J Nucl Med. 2014; 55:264–267.
- Lodge MA, Chaudhry MA, Wahl RL. Noise considerations for PET quantification using maximum and peak Standardized Uptake Value. J Nucl Med. 2012; 53:1041–1047.