

# Left atrial access via an unroofed coronary sinus to eliminate fast/slow atypical AVNRT: A case report



Gustavo X. Morales, MD, Yousef H. Darrat, MD, Steve Leung, MD, Claude S. Elayi, MD

*From the Division of Cardiovascular Diseases, Department of Internal Medicine, University of Kentucky, Lexington, Kentucky.*

## Introduction

Unroofed coronary sinus is a rare congenital anomaly that may alter the complex anatomy of the atrioventricular (AV) node. Arrhythmia circuits occurring among these patients may not be located in the usual position, especially those circuits involving the AV node. We report a case of the coexistence of this uncommon coronary sinus (CS) anomaly and the atypical form of atrioventricular nodal reentrant tachycardia (AVNRT) that could not be ablated by the conventional right-sided slow pathway modification but required left-sided septal ablation through an unroofed CS.

## Case report

A 52-year-old female patient presented with recurrent intermittent palpitations and dyspnea for preoperative cardiovascular evaluation. A 2-dimensional echocardiogram revealed an enlarged right ventricle, and a dobutamine stress echocardiogram showed inducible wall motion abnormalities in the inferior wall. A cardiac computed tomography scan demonstrated no evidence of obstructive coronary artery disease but found, incidentally, a completely unroofed CS without persistence of left superior vena cava (Figure 1). Cardiac catheterization showed a small left-to-right shunt (pulmonary circulation to systemic circulation ratio [Qp/Qs] = 1.35) without pulmonary hypertension.

Subsequently, a 12-lead electrocardiogram captured a narrow-complex, long RP tachycardia that terminated with intravenous adenosine (Figure 2A). An electrophysiologic study (EPS) found evidence of dual AV nodal physiology,

**KEYWORDS** Ablation; Atypical AVNRT; AVNRT; Mapping; Unroofed coronary sinus

**ABBREVIATIONS** ABL = ablation catheter; AV = atrioventricular; AVNRT = atrioventricular nodal reentrant tachycardia; CS = coronary sinus; EPS = electrophysiologic study; HIS = His-bundle recording catheter; HRA = high right atrial recording catheter; LA = left atrium; LAO = left anterior oblique; PVC = premature ventricular contractions; RA = right atrium; RAO = right anterior oblique; RF = radiofrequency; RV = right ventricle; RVA = right ventricular apex; SVC = superior vena cava; SVT = supraventricular tachycardia (Heart Rhythm Case Reports 2015;1:457–460)

The authors have no conflicts of interest to declare. **Address reprint requests and correspondence:** Dr Gustavo X. Morales, 800 Rose Street G100, Lexington, KY 40536. E-mail address: Gmo225@uky.edu.

with a significant VA jump (retrograde slow pathway) during ventricular pacing. Right ventricular (RV) pacing induced the clinical tachycardia easily (Figure 2B). The tachycardia cycle length was 370 milliseconds, with long VA time (210 milliseconds) and concentric atrial activation. Attempts to entrain the arrhythmia with RV pacing continuously terminated the tachycardia without accelerating or advancing the atrial electrogram. A septal accessory pathway-mediated arrhythmia could not explain the arrhythmia, as it would be unusual to observe a long RP tachycardia in this situation. Furthermore, all the maneuvers performed in the study, such as PVC on His, as well as the mode of induction ruled out an accessory pathway-mediated arrhythmia. All these findings were consistent with the diagnosis of the fast/slow type of atypical AVNRT.

Radiofrequency (RF) energy applications with a 4-mm catheter at the anatomic slow pathway area in the right atrium between the CS and the tricuspid valve were unsuccessful despite the occurrence of slow junctional rhythm. A 3-dimensional electroanatomic mapping system (NavX; St Jude Medical, St Paul, MN) was used to create a right and left atria activation map during tachycardia. Left atrial access was obtained by advancing the ablation catheter through the unroofed CS to map the left atrial septal area (Figure 3A). The earliest atrial activation was found at the lower left septal area (Figure 3B). RF ablation at the earliest atrial activation site rendered the tachycardia not inducible, without arrhythmia recurrence for more than 18 months.

## Discussion

The prevalence of CS anomalies in patients with SVT has rarely been described. In a previous study including 408 patients with accessory pathways and AVNRT, significant CS abnormalities were found among only 12 patients (2.9%). In all, 6 patients had angulation of the CS, 4 patients had hypoplasia of the CS, 1 patient had narrowing of the proximal CS, and 1 patient had a fistula from a persistent left superior vena cava to the CS.<sup>1</sup> Another study evaluated the CS anatomy before EPS in 204 consecutive patients with SVT (43 with AVNRT). CS diverticula were found in 9 patients, with 5 patients having persistent left superior vena cava. An enlarged CS ostium (>25 mm) was seen in 9

## KEY TEACHING POINTS

- Recognize the importance of anatomic variations of the heart and thoracic vessels in the treatment of supraventricular tachycardias.
- Recognize that some atypical forms of AVNRT cannot be ablated successfully in the conventional slow pathway area at the low right atrial septum.
- Recognize that activation mapping of the insertion of the retrograde limb of atypical slow/fast forms of AVNRT may help to achieve ablation success when the conventional anatomic-based ablation fails.

patients, of whom 4 had AVNRT.<sup>2</sup> None of these studies, however, have reported unroofing of the CS as a congenital anomaly present in cohorts of patients with SVT.

Unroofed CS is a rare anomaly<sup>3</sup> in which the common wall between the CS and the left atrium is absent. The anatomic defect may range from fenestrations in the roof of the proximal CS to the complete absence of the wall of the CS in the left atrium, where the coronary veins drain directly to the left atrium. A persistent left superior vena cava (SVC) is often but not invariably associated with the unroofing of the CS. Four anatomic variants are described: completely unroofed CS with or without persistent left SVC (types I and II respectively) and partially unroofed CS in the midportion (type III) or terminal portion (type IV).<sup>4</sup> The association between unroofed CS and arrhythmia substrate is limited to 1 AV accessory pathway,<sup>5</sup> 1 atrial tachycardia with unsuccessful endocardial ablation,<sup>6</sup> and 1 case of typical AVNRT successfully ablated in the classic right posterior paraseptal area.<sup>7</sup>

To the best of our knowledge, the coexistence of atypical AVNRT and unroofed CS has not been previously reported, and it is likely a coincidental association; the

ablation in the left septum for atypical fast/slow AVNRT has not been previously reported either. During fast/slow AVNRT, the atrial activation is typically concentric (and is most commonly ablated at the low right septal area); nevertheless, an eccentric CS activation pattern has been observed in 18% of patients with fast/slow AVNRT requiring ablation up to  $15 \pm 4$  mm inside the CS ostium to achieve success.<sup>8</sup> This finding, although controversial for some investigators is probably explained by the presence of a left atrial extension of the slow pathway to the human AV node,<sup>9</sup> which constitutes the retrograde limb of some atypical forms of AVNRT. This left atrial slow pathway extension of the AV node has been proposed as the ablation target for typical AVNRT when right-sided slow pathway ablation has failed (<5% of typical forms of AVNRT)<sup>10</sup>; however, ablation of the left septal area has not been reported as an effective treatment for atypical AVNRT.

The anatomy of the slow pathway in CS anomalies such as unroofed CS remains unclear. In our case, since conventional right-sided slow pathway ablation was not successful in preventing the arrhythmia, the next step would have been to map the earliest retrograde atrial activation at the CS ostium or a few millimeters inside the CS. Since the initial portion of the CS is absent among patients with unroofed CS, the left-sided slow pathway (retrograde limb of the fast/slow AVNRT) may have relocated to the left inferoseptal area during fetal development, as suggested in our case, therefore requiring ablation in the low left septal area at the earliest site of atrial activation to render the tachycardia noninducible.

## Conclusion

We present an unusual case of the coexistence of a congenital anomaly of unroofing of the CS and atypical fast/slow AVNRT requiring RF slow pathway modification from the left septal area to achieve success.

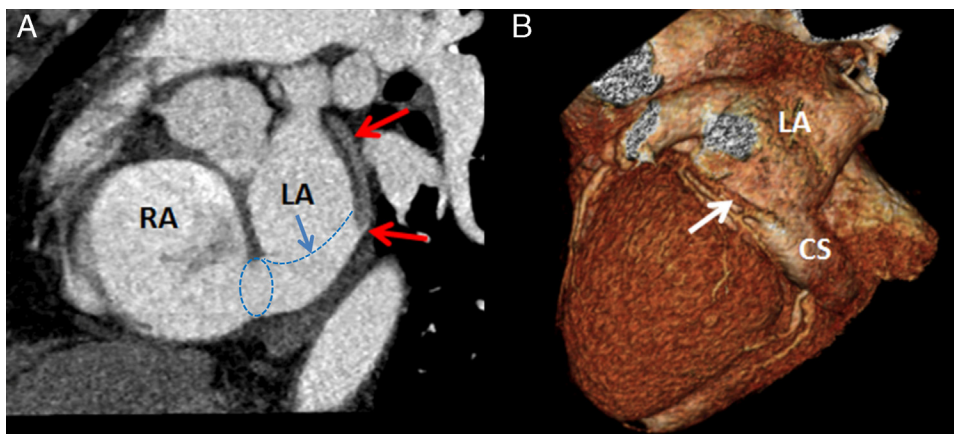

**Figure 1** Cardiac computed tomography angiogram. **A:** Multiplanar reconstruction at the level of the atrial septal defect demonstrating completely unroofed coronary sinus, with the cardiac vein (red arrows) draining noncontrasted blood directly into the left atrium. Blue dotted lines represent the coronary sinus ostium and the area of the absent coronary sinus (CS) roof. **B:** A 3-dimensional reconstruction demonstrating the cardiac vein (white arrow) entering into the coronary sinus. Notice that there is no definite separation between the mid CS and left atrium, confirming CS unroofing. LA = left atrium; RA = right atrium.



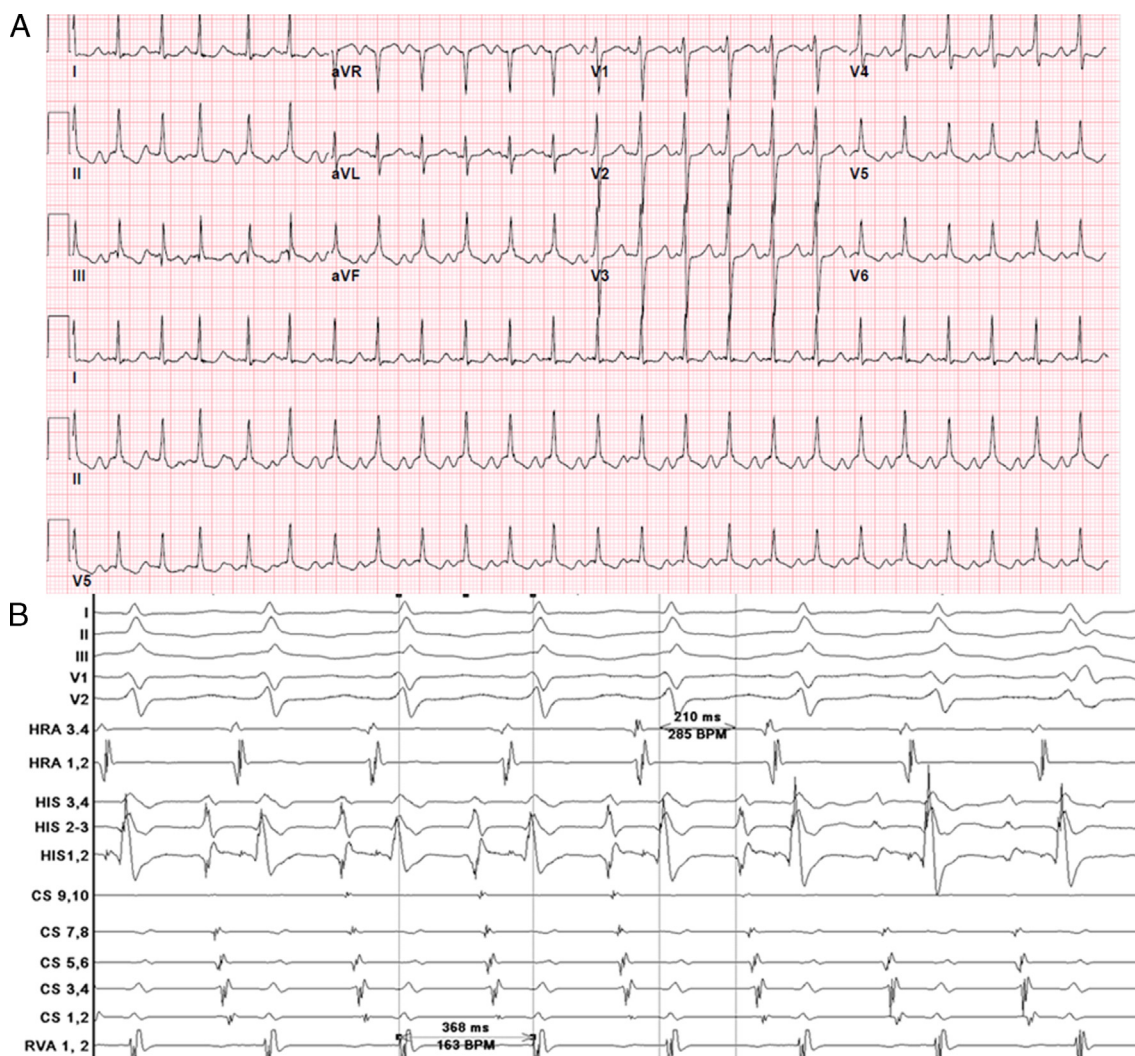

**Figure 2** A: A 12-lead electrocardiogram of the clinical arrhythmia. Notice a long RP tachycardia with superior P-wave axis. Note the irregularity of the fourth and fifth beats that appear more premature. Those beats were spontaneous atrial ectopic beats occurring frequently at baseline, during the electrophysiologic study and during arrhythmia. B: Intracardiac electrogram recorded during the electrophysiologic study. From top to bottom: 12 lead electrocardiogram leads I, II, III, V1, and V2; high right atrial recording catheter (HRA), His-bundle recording catheter (HIS), coronary sinus recording catheter (CS) from CS proximal (9,10) to distal (1,2), and right ventricular apex (RVA). The tachycardia cycle length is 368 milliseconds with a long VA time (210 milliseconds).





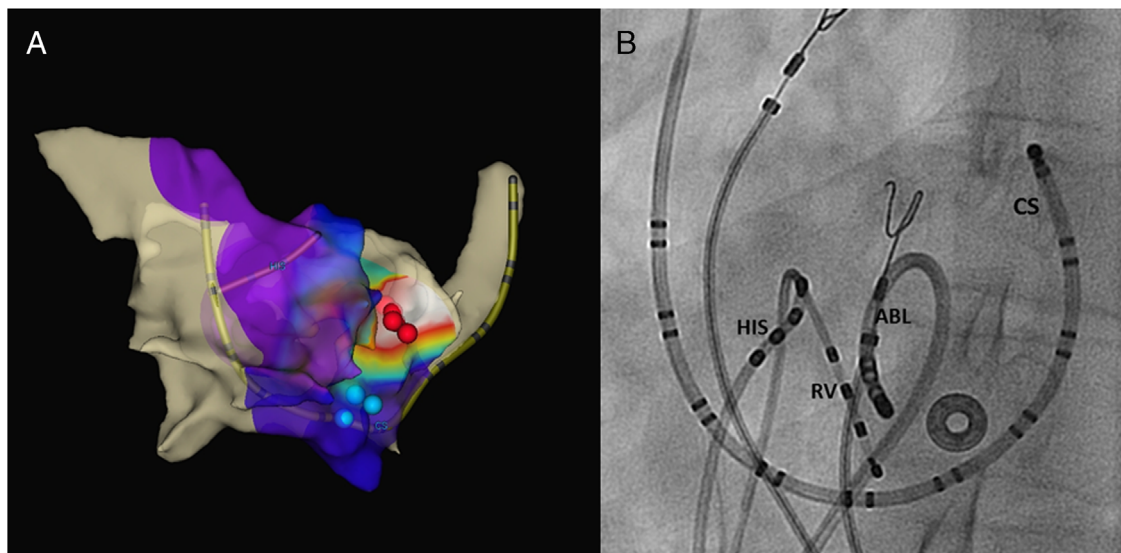

**Figure 3** **A:** Right anterior oblique (RAO) projection of electroanatomic map of the right and left atria with atrial activation sequence during arrhythmia. Blue dots represent the unsuccessful initial sites of radiofrequency (RF) ablation in the low right atrial septum at the typical anatomic location of the slow AV node pathway. Notice the earliest area of atrial activation (coded in white) corresponds to the left atrial septum level. Red dots represent RF ablation at the successful site. **B:** Left anterior oblique (LAO) fluoroscopic view of the successful ablation site. The ablation catheter (ABL) enters in the left atrium through the proximal unroofed coronary sinus. The other catheters are quadripolar His (HIS) and right ventricular (RV) catheters and the duodecapolar catheter located in the coronary sinus (CS).

## References

- Chiang CE, Chen SA, Yang CR, Cheng CC, Wu TR, Tsai DS, Chiou CW, Chen CY, Wang SP, Chiang BN. Major coronary sinus abnormalities: identification of occurrence and significance in radiofrequency ablation of supraventricular tachycardia. *Am Heart J* 1994;127:1279–1289.
- Weiss C, Cappato R, Willems S, Meinertz T, Kuck KH. Prospective evaluation of the coronary sinus anatomy in patients undergoing electrophysiologic study. *Clin Cardiol* 1999;22:537–543.
- Corno A. Unroofed coronary sinus. In: Corno A, ed. *Congenital Heart Defects: Decision Making for Surgery*, Vol. 1. Darmstadt, Germany: Steinkopff; 2003:21–23.
- Kouchoukos NT, Blackstone EH, Doty DB, Hanley FL, Karp RB. Unroofed coronary sinus syndromes. In: *Kirklin/Barratt-Boyes Cardiac Surgery*. 3<sup>rd</sup> ed. Philadelphia, PA: Churchill Livingstone; 2003:790–799.
- Catanchin A, Castellanos E, Marjan J, Ward D. Wolff-Parkinson-White syndrome with an unroofed coronary sinus without persistent left superior vena cava treated with catheter cryoablation. *Indian Pacing Electrophysiol J* 2008;8:227–233.
- Sato T, Suzuki K, Umemura J. Cor triatriatum with unroofed coronary sinus and persistent left superior vena cava associated with atrial tachycardia. *Pediatr Cardiol* 2003;24:520–523.
- Kawata H, Satomi K, Yamagata K, Kamakura S. Successful Slow Pathway Ablation in a Patient with a Rare Unroofed Type Coronary Sinus. *PACE* 2013;36:e100–e103.
- Otomo K, Okamura H, Noda T, Satomi K, Shimizu W, Suyama K, Kurita T, Aihara N, Kamakura S. “Left-variant” atypical atrioventricular nodal reentrant tachycardia: electrophysiological characteristics and effect of slow pathway ablation within coronary sinus. *J Cardiovasc Electrophysiol* 2006;17:1177–1183.
- Gonzalez MD, Contreras LJ, Cardona F, Klugewicz CJ, Conti JB, Curtis AB, Morey TE, Dennis DM. Demonstration of a left atrial input to the atrioventricular node in humans. *Circulation* 2002;106:2930–2934.
- Katritsis DG, Giazitoglou E, Zografos T, Ellenbogen KA, Camm AJ. An approach to left septal slow pathway ablation. *J Interv Card Electrophysiol* 2011;30:73–79.